



भारतीय विशिष्ट पहचान प्राधिकरण  
भारत सरकार  
Unique Identification Authority of India  
GOVERNMENT OF INDIA



பதிவேட்டு எண்/Enrollment No.: 0000/00269/12033

D. Thenmozhi (தேன்மொழி)

W/O,Dhandapani, Survey No.75, Plot No. Part Five,  
Jai Maruthi Nagar, Kathirvedu, Chennai, Kadhirvedu,  
Tiruvallur,  
Tamil Nadu - 600066

Date: 29/04/2016

தகவல்

- ஆதார் அடையாளத்திற்கான சான்று. குடியரிமைக்கு அல்ல.
- அடையாள சான்றை ஆன்லைன் ஆதர்ப்புகேஷன் மூலமாகப் பெறவும்.
- இது எலக்ட்ரானிக் செயல்முறை மூலம் தயாரிக்கப்பட்ட கடிதமாகும்.

INFORMATION

- Aadhaar is a proof of identity, not of citizenship.
- To establish identity, authenticate online.
- This is electronically generated letter.

உங்கள் ஆதார் எண்/Your Aadhaar No.:

8309 6638 9028



எனது ஆதார், எனது அடையாளம்.



1947



help@uidai.gov.in



www.uidai.gov.in

Validity unknown

Digitally signed by Unique Identification Authority of India  
Date: 2016.04.29 17:22:11 IST

- ஆதார் நாடு முழுவதிலும் செல்லுபடியாகும்.
- ஆதார் ஆதார் பெறுவதற்கு ஒரே ஒரு முறை மட்டுமே நீங்கள் விண்ணப்பத்தை பூர்த்தி செய்து பதிவு செய்ய வேண்டிய அவசியம் ஏற்படும்.
- தயவுசெய்து உங்களின் சமீபத்தைய புதிய மொபைல் நம்பர் மற்றும் e-மெயில் முகவரியை பதிவு செய்யவும். இதனால் உங்களுக்கு பல்வேறு வசதிகளை பெற்றுக் கொள்ளும் சௌகரியம் கிடைக்கும்.

- Aadhaar is valid throughout the country.
- You need to enrol only once for Aadhaar.
- Please update your mobile number and e-mail address. This will help you to avail various services in future.



भारत सरकार  
GOVERNMENT OF INDIA



भारतीय विशिष्ट पहचान प्राधिकरण  
UNIQUE IDENTIFICATION AUTHORITY OF INDIA



தேன்மொழி  
D. Thenmozhi  
பிறந்த நாள்/ DOB: 14/07/1975  
பெண் / FEMALE



முகவரி:

தண்டபாணி, ஸர்வே  
நோ.75, ப்ளாட் நோ. பார்ட்  
பின்பம், ஐடி மாருதி நகர்,  
கதிர்வேடு, சென்னை,  
கதிர்வேடு, திருவள்ளூர்,  
தமிழ் நாடு - 600066

Address:

W/O,Dhandapani, Survey No.75,  
Plot No. Part Five, Jai Maruthi  
Nagar, Kathirvedu, Chennai,  
Kadhirvedu, Tiruvallur,  
Tamil Nadu - 600066

8309 6638 9028

8309 6638 9028





# MURUGAN HOSPITALS

HEALING HANDS



## SCAN REPORT

**NAME** : MRS.THENMOZHI  
**AGE / SEX** : 46Y/FEMALE  
**CONSULTANT:** DR.ARUN PRAKASH

**UHID NO** :MH20210031216  
**IP / OP NO:**OUTPATIENT  
**DATE** :25.09.2021

### ULTRASOUND SCAN OF ABDOMEN

**LIVER:** Normal in size and normal in echotexture. No focal lesions are seen. No dilatation of intra-hepatic biliary radicals present. Hepatic veins and IVC appear normal. Portal vein is normal in caliber. Common bile duct is normal in caliber.

**GALL BLADDER:** Normal in size and wall thickness. No evidence of any calculus or mass present. No evidence of pericholecystic collections.

**PANCREAS:** Normal in size and echotexture. No focal lesions are seen. No evidence of calculi or calcifications. No evidence of pancreatic duct dilation.

**PARA AORTIC AREAS:** Aorta and IVC appear normal. No evidence of para aortic lymphadenopathy.

**SPLEEN:** Normal in size and measures- 8.0 cm . Normal in echotexture. No evidence of focal lesions.

**RIGHT KIDNEY:** Measures 10.0 x 3.8 cm and is normal in size and echotexture. Cortico medullary differentiation is well maintained. There is no hydronephrosis or mass. **Microlith noted in mid pole of right kidney.**

**LEFT KIDNEY:** Measures 10.0 x 3.6 cm and is normal in size and echotexture. Cortico medullary differentiation is well maintained. There is no calculus hydronephrosis or mass.

**Healing Hearts and Lives**

264/125, Kilpauk Garden Road, Kilpauk, Chennai - 600 010. Phone : +91 44 2644 8989 / 26440519

Email : admin@muruganhospitals.in | Website : www.muruganhospitals.in

**URINARY BLADDER:** Normal in size, contour and wall thickness. There is no evidence of calculus or mass. No vesical diverticulum present.

**UTERUS AND OVARIES:** Normal in size and measuring and normal in echotexture.  
ET- 5.2mm.

Both ovaries appears normal in size.

No ascites / pleural fluid at present.

**IMPRESSION:**

- *Right renal microlith.*
- *No other significant abnormality detected.*

  
**Dr. SATHI MDRD.,**  
**Consultant Radiologist.**





# MURUGAN HOSPITALS

HEALING HANDS



## SCAN REPORT

NAME :Mr.D.Thenmozhi

UHID NO: MH20210031214

AGE / SEX : 46/Y FEMALE

DATE : 25- 09- 2021

CONSULTANT: DR. ARUN PRAKSH

OP /IP :OUT PATIENT

### CHEST XRAY PA VIEW

- Trachea is in midline.
- Hila appear Normal.
- Mediastinal shadow appears normal.
- Costophrenic&Cardiophrenic angles appear free.
- Cardiothoracic ratio is within normal limits.
- Lungs fields appear clear
- Bony thorax and soft tissue appear normal

### IMPRESSION:

- No significant abnormality noted.



CONSULTANT RADIOLOGIST

**Healing Hearts and Lives**

264/125, Kilpauk Garden Road, Kilpauk, Chennai - 600 010. Phone : +91 44 2644 8989 / 26440519  
Email : admin@muruganhospitals.in | Website : www.muruganhospitals.in



**MURUGAN HOSPITALS**  
HEALING HANDS

Date : 25/09/2021

NAME OF PATIENT : Mrs.D.THENMOZHI

AGE : 46/ Y/FEMALE

● Nil visual complaints

O/E

V/A

OD : 6/6 N6

OS : 6/6 N6

Within normal limits in both eyes.

● **IMPRESSION :**

- Nil ophthalmic problem



**Medical Officer**



# MURUGAN HOSPITALS

HEALING HANDS

25/9/2021

Mrs. Tharmazhi.D | 46 | F

OK

-

• Tooth filling Right lower second + third molar

• No discolorisation

• Alignment +







# MURUGAN HOSPITALS

HEALING HANDS

Mrs. Thenmozhi. D / 46/A

ok

No ENT Complaints





# MURUGAN HOSPITALS

HEALING HANDS



## ECHO CARDIOGRAM REPORT

NAME : MRS. THENMOZHI

UHID NO: MH20210031214

AGE&SEX : 46Y /FEMALE

IP/OP : OUTPATIENT

CONSULTANT: DR. ARUN PRAKASH

DATE : 25-09-2021

### 2D PLAX (mm)

RV - 36 mm  
AO - 30 mm  
LA - 28 mm

### COLOR DOPPLER

Normal

### M-Mode (mm)

IVS - 09 mm  
PW - 10 mm  
LVD - 54 mm  
LVS - 35 mm  
EF - 64 %  
FS - 35 %

### DOPPLER (m/sec)

MITRAL E - 0.8 m/s  
MITRAL A - 0.7 m/s  
PULMONARY - 1.1 m/s  
AORTIC - 1.0 m/s  
TRICUSPID - 0.4 m/s

### IMPRESSION:

No RWMA  
Normal biventricular function  
No pulmonary hypertension  
No pericardial effusion  
No clot/ Vegetation.



DR. S. S. MATHAN MD.,DM.,  
CONSULTANT CARDIOLOGIST

Healing Hearts and Lives

264/125, Kilpauk Garden Road, Kilpauk, Chennai - 600 010.

Phone : +91 44 4644 8989 / 75500 53335 | Email : muruganhosp@gmail.com

Website : www.muruganhospitals.in



ID : 2109250003  
 Name : MRS THENMOZHI  
 Sex : Female  
 Divisions :  
 HR 70 bpm  
 P Dur /PR int 83 /115ms  
 QRS Dur 86 ms  
 QT/QTc int 374/405 ms  
 P/QRS/T axis 39/26/12 °

Date/Time : 2021-09-25 10:30  
 Age : 46  
 BP : 110/70 mmHg  
 Bed No. :  
 RV5 SV1 amp 0.991 0.653mV  
 RV5+SV1 amp 1.644mV  
 RV6/SV2 amp 1.331 0.429mV

Hospital : MURUGAN HOSPITALS  
 Height : 148 cm  
 Weight : 47 kg  
 Hospital No. :  
 Minnesota Code  
 1-2-8 (V2, V3)  
 9-4-2 (V4)

Diagnosis Info  
 800 : Sinus Rhythm  
 701 : Poor R Progression (V2, V3)

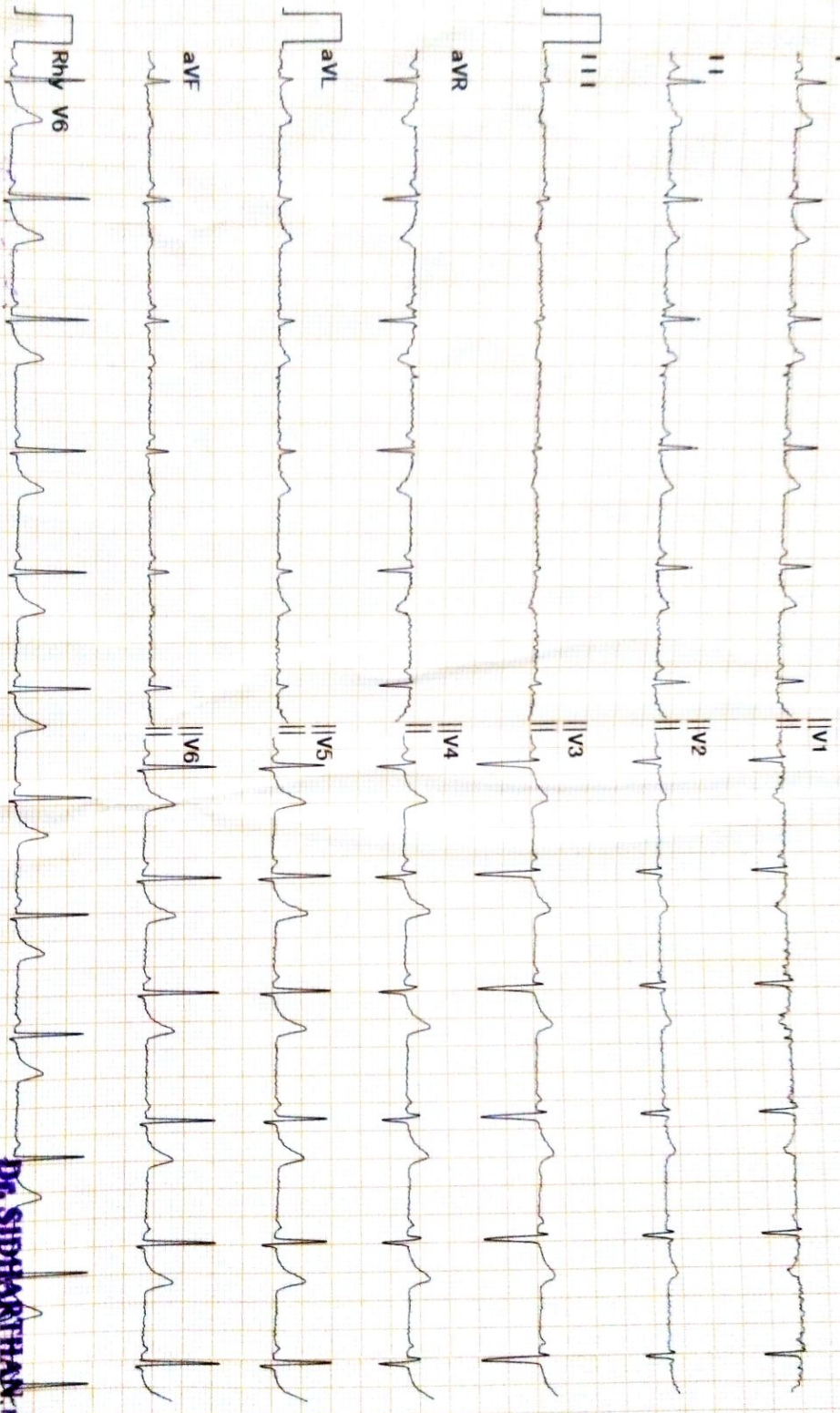

Diagnosis for reference, ask your doctor to confirm  
 AUTO PRINT 6X2+1R 70bpm 10 mm/mV 0.50Hz-45Hz AC 50Hz 25 mm/sec Confirmed By:

**Dr. SIDHARTHAN, MD, DM,**  
 Consultant Cardiologist  
 Reg. No. : 62979

*D. Heah*





# MURUGAN HOSPITALS

HEALING HANDS



## LAB REPORT

Patient Name : Mrs. THENMOZHID  
Age / Gender : 46-Years / Female  
UHID ID : MH20210031214  
Doctor Name : Dr. ARUN PRAKASH

OP Report No. : INVA2102493  
Bill No. : INV2104048  
Sample Date : 25/09/2021 - 11:31 AM  
Report Date : 25/09/2021 - 07:07 PM

Test Name	Result	Units	Reference Interval
<b><u>HAEMATOLOGY</u></b>			
<b>Complete Blood Cell Count(CBC)</b>			
HAEMOGLOBIN	12.8	gms/dl	male :13.0 - 17.0 female :12.0 - 15.0
PACKED CELL VOLUME	41.5	%	male : 40 - 50 female : 36 - 46
RBC COUNT	<b>5.43</b>	millions cells/cu.mm	female: 3.8 - 4.8 male : 4.5 - 5.5
TOTAL WBC	6,000	Cells/Cumm	4,000 - 11,000
<b>Differential Count</b>			
NEUTROPHILS	61	%	40 - 65
LYMPHOCYTES	32	%	30-50
EOSINOPHILS	05	%	01-06
MONOCYTES	02	%	1-10
BASOPHILS	00	%	0-2
ESR 60 MTS	07	mm	5 - 20
PLATELET COUNT	3.30	Lakhs/cumm	1.5 - 4.5
MCV	76.6	fL	76 - 96
MCH	<b>23.5</b>	pg	27 - 32
MCHC	30.8	gms/dl	30 - 36

INTERPRETATION: Test done on automated three part cell counter, all abnormal results are reviewed and confirmed microscopically.

**BLOOD GROUPING & RH TYPING** " O " POSITIVE

**Healing Hearts and Lives**





# MURUGAN HOSPITALS

HEALING HANDS



## LAB REPORT

Patient Name : Mrs. THENMOZHID  
Age / Gender : 46-Years / Female  
UHID ID : MH20210031214  
Doctor Name : Dr. ARUN PRAKASH

OP Report No. : INVA2102493  
Bill No. : INV2104048  
Sample Date : 25/09/2021 - 11:31 AM  
Report Date : 25/09/2021 - 07:07 PM

Test Name	Result	Units	Reference Interval
<b>BIO CHEMISTRY</b>			
BLOOD SUGAR FASTING	269	mgs/dl	70-110
BLOOD SUGAR POST PRANDIAL	<b>445</b>	mgs/dl	80- 160
SERUM URIC ACID	2.5	mg/dl	male 3.1-7.0 , female 2.5-5.6
<b>LIPID PROFILE</b>			
TOTALCHOLESTEROL	180	mg/dl	< 200
TRIGLYCERIDE	111	mg/dl	< 150
HDL	62	mg/dl	35 - 80
VLDL	22	mg/dl	2 to 30
LDL	96	mg/dl	<130
CHOLESTEROL/ HDL RATIO	2.9	mg/dl	



# MURUGAN HOSPITALS

HEALING HANDS



## LAB REPORT

Patient Name : Mrs. THENMOZHID  
Age / Gender : 46-Years / Female  
UHID ID : MH20210031214  
Doctor Name : Dr. ARUN PRAKASH

OP Report No. : INVA2102493  
Bill No. : INV2104048  
Sample Date : 25/09/2021 - 11:31 AM  
Report Date : 25/09/2021 - 07:07 PM

Test Name	Result	Units	Reference Interval
<b>LIVER FUNCTION TEST</b>			
BILLIRUBIN(TOTAL)	0.4	mg/dl	0.0 -1.0
BILLIRUBIN(DIRECT)	0.2	mg/dl	0.1- 0.30
BILLIRUBIN(INDIRECT)	0.2	mg/dl	0.2-0.8
SGOT	19	IU/L	0-38
SGPT	18	IU/L	0.0-40
ALKALINE PHOSPHATASE	63	IU/L	40-140 4-6Years 93-309 13-15Years 74-390
TOTAL PROTEIN	7.6	gm/dl	6.6-8.7
ALBUMIN	4.4	gm/dl	3.5 - 5.5
GLOBULIN	3.2	gm/dl	2.0-3.5
A/G RATIO	1.3		
GAMMA G T	15	U/L	male<49 female<32
BUN	08	mg/dl	7-21
HBA1C	11.9	%	normal: <6.0 good control: 6.1-7.0 fair control: 7.1- 8.0 poor control:8.1 -10.0 unsatisfactory: >10.0
<b>RENAL FUNCTION TEST (RFT)</b>			
SERUM CREATININE	0.7	mg/dl	0.7 - 1.4





# MURUGAN HOSPITALS

HEALING HANDS



## LAB REPORT

Patient Name : Mrs. THENMOZHID  
Age / Gender : 46-Years / Female  
UHID ID : MH20210031214  
Doctor Name : Dr. ARUN PRAKASH

OP Report No. : INVA2102493  
Bill No. : INV2104048  
Sample Date : 25/09/2021 - 11:31 AM  
Report Date : 25/09/2021 - 07:07 PM

Test Name	Result	Units	Reference Interval
<b><u>CLINICAL PATHOLOGY</u></b>			
URINE SUGAR (F)	(++)		
<b>URINE ROUTINE</b>			
COLOUR	PALE YELLOW		
APPEARANCE	CLEAR		
REACTION	ACIDIC		
ALBUMIN	NIL		
<b>DEPOSITES</b>			
PUS CELLS	2 - 3	/ HPF	
EPI CELLS	3 - 5	/ HPF	
RBC COUNT	NIL	/ HPF	
CAST	NIL		
CRYSTALS	NIL		
OTHERS	NIL		
<b><u>ENDOCRINOLOGY</u></b>			
T3	0.664	ng/ml	0.52-1.85
T4	5.899	ug/dl	5.0 -13.0 ug/dl
TSH	6.005	uIU/ml	0.39 - 6.16 uIU/ml
MALATHI			
Verified by			
	*** End of Report ***		



**Healing Hearts and Lives**



# MURUGAN HOSPITALS

HEALING HANDS



## LAB REPORT

**Reg.ID** : I - 29535  
**Patient Name** : MRS. THENMOZHI  
**Contact No** : -  
**Age** : 46 (Female)  
**Referral** : DR. ARUN PRAKASH S.  
**Source** : MURUGAN HOSPITALS  
**Report ID** : 41148

**Reg. Date** : Sep 26, 2021, 09:33 a.m.  
**Sample Date** : Sep 26, 2021, 09:33 a.m.  
**Report Date** : Sep 26, 2021, 02:42 p.m.  
**Print Date** : Sep 26, 2021, 04:06 p.m.  
**Sample ID** :



1921090881

Test Description	Value(s)	Reference Range
------------------	----------	-----------------

### TEST REPORT

#### CLINICAL PATHOLOGY

##### STOOL ANALYSIS

##### **MACROSCOPIC EXAMINATION**

Colour : Brownish  
Consistency : Semisolid  
Reaction (pH) : Alkaline  
Mucus : Absent  
Blood : Absent

##### **MICROSCOPIC EXAMINATION**

Pus cells : 1-2/hpf  
Epithelial cells : Nil  
Rbc : Nil  
Ova : Nil  
Cyst : Nil  
Trophozoites : Nil  
Others : Bacteria present

\*\*END OF REPORT\*\*

Dr. Hema Vaneeswari. C., MD  
CONSULTANT PATHOLOGIST

Note: All Lab test values are subjective and may have variation in context to age, gender and clinical status. The reference values given are a guidance, all variations in test values are to be interpreted with clinical correlation. **Healing Hearts and Lives**  
Verified By / Date Time : / Sep 26, 2021, 04:06 p.m.

264/125, Kilpauk Garden Road, Kilpauk, Chennai - 600 010.  
Phone : +91 44 4644 8989 / 75500 53335 | Email : muruganhosp@gmail.com  
Website : www.muruganhospitals.in





# MURUGAN HOSPITALS

HEALING HANDS



## LAB REPORT

Reg.ID : 1 - 29507  
Patient Name : MRS. THENMOZHI  
Contact No : -  
Age : 46 (Female)  
Referral : DR. ARUN PRAKASH S.  
Source : MURUGAN HOSPITALS  
Report ID : 41079

Reg. Date : Sep 25, 2021, 02:03 p.m.  
Sample Date : Sep 25, 2021, 02:07 p.m.  
Report Date : Sep 26, 2021, 09:45 a.m.  
Print Date : Sep 26, 2021, 10:39 a.m.  
Sample ID :



1921090857

Test Description	Value(s)	Reference Range
------------------	----------	-----------------

### TEST REPORT

LAB ID: PAP - 104/2021

SPECIMEN: Liquid based cytology.

SPECIMEN ADEQUACY: Satisfactory for evaluation without endocervical cells.

#### INTERPRETATION / RESULT:

- **NEGATIVE FOR INTRAEPITHELIAL LESION OR MALIGNANCY.**

\*\*END OF REPORT\*\*

Dr. PAVITHRA, MD,  
Pathologist  
Reg. No.: 78256

*P. Preetha*  
Dr.P.Preetha D.C.P.,D.N.B(Path)  
Consultant Pathologist

Note: All Lab test values are subjective and may have variation in context to age, gender and clinical status. The reference values given are a guidance, all variations in test values are to be interpreted with clinical correlation.

Healing Hearts and Lives

264/125, Kilpauk Garden Road, Kilpauk, Chennai - 600 010.  
Phone : +91 44 4644 8989 / 75500 53335 | Email : muruganhosp@gmail.com  
Website : www.muruganhospitals.in