

25mm/s 0.5-35Hz
10mm/mV



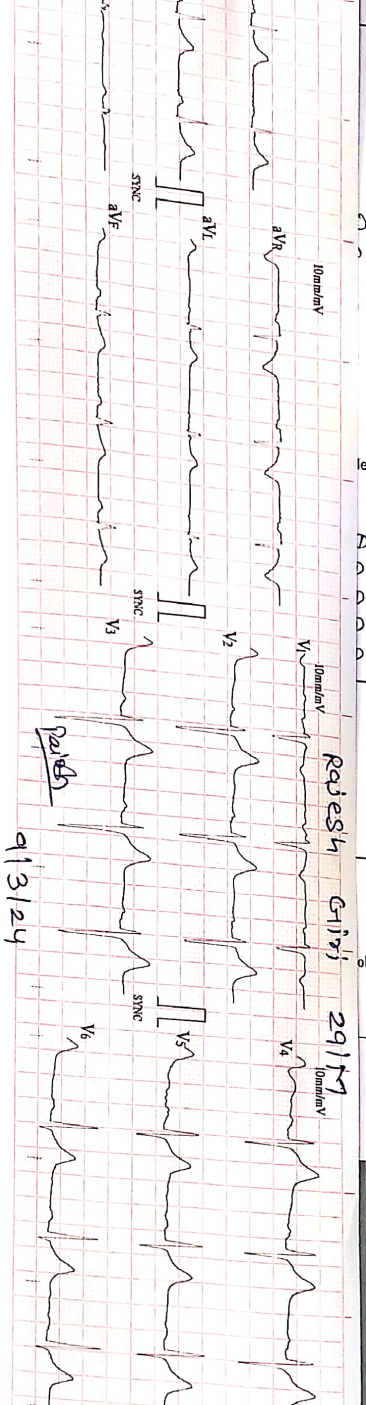

Rate 66
PR 163
QT/QTc : 381/399
P/QRS/T : 64/35/26
RV5/SV1 : 0.780/0.700
RV5/ST1 : 1.480

--- Sinus Rhythm

Dr. Krish P Vaidya
MD, PhD
Associate Consultant-Cardiology
Reg. No. G-50510

Unconfirmed Report verified by:

Rajesh Giri 29/1/17
9/3/24

V:\054\user\1.000\ 2011-01-01 02:19



भारत सरकार
Government of India

Rajesh Giri
Date of Birth/DOS: 28/12/1994
Male/ MALE

5458 5645 5768
VID: 9189 4494 4557 9758

मेरा आधार, मेरी पहचान

Rajesh Giri



B बैंक ऑफ बड़ोदा
Bank of Baroda
India's International Bank

नाम
Name RAJESH GIRI

कार्यवाही अंक
E.C. No. 183006

उत्पादन अधिकारी
Issuing Authority

Rajesh Giri

हस्ताक्षर
Signature Holder's

2D Echocardiography & Color Doppler Report

iCure Heart care, 301 Trivia Mall, Race course, Vadodara

Patient Name: Mr. Rajesh Giri
Age, Gender 29 Yrs male
Ref. by : Dr Krish Vaidya

Date: 09/ 03 / 2024

M. Mode Study:

LA	28	IVS	10	PWD	10
AO	20	LVDs	27	LVDd	42

Doppler Study:

Mitral Valve	E: 2.08 A: 1.24
Aortic Valve	NAD
Tricuspid Valve	NAD
Pulmonary Valve	NAD

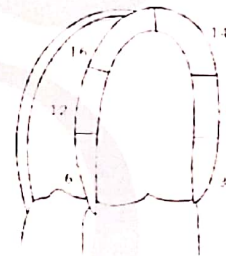

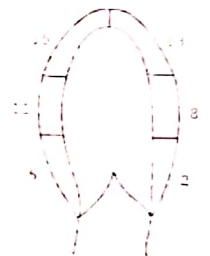

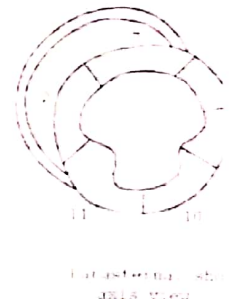

Conclusion:

- Normal LV Function , LVEF : 65 %
- No RWMA found
- Cardiac Chambers: Normal
- Diastolic function: Normal
- TR: No PAH: No , RVSP: 10 mmhg
- Trivial MR, No MS
- No AR , No AS
- ASD/VSD/PDA/Co-A : No
- No Clots or vegetations found
- IVC: Normal, (Size- 11 mm)

Note:

Normal 2D echo report does not rule out cardiac diseases this report shall not be used for Medico legal purposes, Clinical Correlation advisable.



Dr. Krish P. Vaidya
MD, PGDCC
Associate Consultant Cardiology
Reg. No. C-50510

Dr. Krish Vaidya
M.D. Physician

PGD Cardiology (Tex. American Univ.)
Fellow, Diabetology (Liv. Univ. U.K.)
Ex. Sterling hospital & Rhythm Heart Vadodara.
Reg. MCI : 13 / 51437, GMC : 501055

iCure Heart Care | Diet Clinic

301 Trivia Mall, Natubhai Circle, Racecourse Road, Vadodara - 07.

Contact: : +91 93274 13736

PARAMOUNT DIAGNOSTIC & RESEARCH CENTRE

(A Unit of Paramount Charity Trust)

Radiology ■ Pathology ■ Histopathology ■ Molecular Biology

NAME : RAJESH GIRI

AGE : 29 Y/M

DATE : 09/03/2024

ULTRASOUND WHOLE ABDOMEN

Liver is normal in size 14.5cm and shows raised parenchymal reflectivity. No focal lesion is seen. Hepatic veins appear normal. There is no evidence of any dilated intra hepatic biliary radicals.

Portal Vein appears normal in diameter. Common Bile Duct is of normal diameter.

Gallbladder is distended with normal wall thickness. There is no evidence of gallstones. No evidence of peri-cholecystic fluid or probe tenderness.

Pancreas is normal in size and shows homogenous reflectivity. There is no evidence of any calcification or ductal dilatation.

Spleen is enlarged size 14.8cm and shows a homogenous echotexture. There is no evidence of any focal lesion.

Both Kidneys are normal in position and size. They show normal cortical reflectivity and cortico-medullary distinction. Right kidney measures 107 x 57 mm. Left kidney measures 118 x 55 mm. There is no evidence of renal calculi, hydronephrosis or mass seen.

Bladder is distended and shows normal wall thickness. No evidence of intra-luminal mass or calculi.

Prostate gland is normal in size. It has smooth outlines and normal reflectivity. Estimated volume is around 17.4 cc.

There is no evidence of ascites.

No evidence of any gross bowel dilatation seen.

No evidence of any aorto-caval or mesenteric root lymphadenopathy.

Appendix cannot be imaged. No mass or collection in right iliac fossa.

CONCLUSION:

- Grade I fatty liver.
- Mild splenomegaly.
- No any other sonographic abnormality is seen.

Paramount Diagnostic &
Research Centre
Paramount Complex,
Near Natubhai Circle, Gotri Road
Baroda - 390 007.



Shaily
DR. SHAILY JANI (M.D., DNB)
CONSULTANT RADIOLOGIST

24 hours Emergency Service Available for CT Scan / MRI / Pathology AMBULANCE SERVICE AVAILABLE

Main Branch : Paramount Complex, Gotri Road, Race Course, Vadodara. Ph.: 0265 - 2395772, 2397433, +91 - 6352731483,
Path. Lab : 0265 - 6603900/901/902/903, +91 - 8160225911, +91 - 9099066029

City Branch : Opp. Brahman Sabha Hall, Pratap Road, Dandiabazar, Vadodara. Ph.: 0265 - 2423233, +91 - 6352734810



PARAMOUNT DIAGNOSTIC & RESEARCH CENTRE

(A Unit of Paramount Charity Trust)

Radiology ■ Pathology ■ Histopathology ■ Molecular Biology

NAME : RAJESH GIRI

AGE : 29 Y/M

DATE : 09/03/2024

X RAY CHEST (PA)

OBSERVATIONS:

Both the lung fields and apices appear clear.
Both the hilar shadow appears normal.
Cardiac silhouette appears normal.
Both the costophrenic sinuses are clear.
Mediastinal and tracheal shadows are normal.
Both the domes of diaphragm are normal.
Visualized rib cage and clavicle are normal.

COMMENTS:

No significant abnormality is seen.

Shaily
DR. SHAILY JANI (M.D., DNB)
CONSULTANT RADIOLOGIST

Paramount Diagnostic &
Research Centre
Paramount Complex,
Near Natubhai Circle, Gotri Road,
Baroda - 390 007.



24 hours Emergency Service Available for CT Scan / MRI / Pathology AMBULANCE SERVICE AVAILABLE

Main Branch : Paramount Complex, Gotri Road, Race Course, Vadodra. Ph.: 0265 - 2395772, 2397438, +91 - 6352731483,
Path. Lab : 0265 - 6603900/901/902/903, +91 - 8160225911, +91 - 9099066029

City Branch : Opp. Brahman Sabha Hall, Pratap Road, Dandiabazar, Vadodra. Ph.: 0265 - 2423233, +91 - 6352734810



301 Trivia complex, near Natubhai circle, Racecourse Road

Name : RAJESH GIRI
Ref By : ICURE HEART & DIET CLINIC

Age/Sex : 29 Yrs./M
Date : 09/03/2024
Report ID. : 6

HAEMOGRAM PROFILE

<u>TEST</u>	<u>RESULT</u>	<u>UNIT</u>	<u>METHOD</u>	<u>REFERENCE INTERVAL</u>
<u>BLOOD COUNTS & INDICES</u>				
Haemoglobin	: 16.60	gm%		13.5 - 17.0 gm%
Total RBC	: 5.57	mill/cmm		4.6 - 6.2 mill/cmm
PCV	: 50.00	%		40 - 54 %
MCV	: 89.76	fL		80 - 96 fL
MCH	: 29.70	pg		27 - 31 pg
MCHC	: 33.20	%		32 - 36 %
RDW	: 13.50	%		10 - 15 %
Total WBC	: 649,000	/cmm		4,000 - 11,000/cmm
Platelet Count	: 2,30,000	/cmm		1.5 - 4.0 Lac/cmm.
<u>DIFFERENTIAL LEUCOCYTES COUNT</u>				
Band Cells	: 00	%		00 - 06 %
Neutrophils	: 62	%		55 - 70 %
Lymphocytes	: 32	%		20 - 40 %
Eosinophils	: 2	%		01 - 06 %
Monocytes	: 4	%		02 - 08 %
Basophils	: 00	%		00 - 01 %
Platelet In Smear	: ADEQUATE			
<u>ERYTHROCYTES SEDIMENTATION RATE</u>				
ESR After 1st Hour	: 12	mm	Westergren	01 - 07 mm
Blood Group	: 'O'			
Rh Factor (Anti D.)	: 'POSITIVE'			

(By Fully Automated Cell Counter Sysmex KX-21, Japan)

END OF REPORT



301 Trivia complex, near Natubhai circle, Racecourse Road

Name : RAJESH GIRI
Ref By : ICURE HEART & DIET CLINIC

Age/Sex : 29 Yrs./M
Date : 09/03/2024
Report ID. : 6

BIOCHEMISTRY

<u>TEST</u>	<u>RESULT</u>	<u>UNIT</u>	<u>REFERENCE INTERVAL</u>
Blood Urea	: 19.00	mg/dL	10 - 50 mg/dL
Blood Urea Nitrogen - BUN	: 8.90	mg/dL	4.5 - 19.0 mg/dL
Serum Creatinine	: 0.89	mg/dL	0.6 - 1.4 mg/dL
Serum Uric Acid	: 6.00	mg/dL	3.4 - 7.0 mg/dL
<u>SERUM PROTEIN</u>			
Serum Protein Total	: 7.90	g/dL	6.6 - 8.3 g/dL
Albumin	: 3.90	g/dL	3.5 - 5.0 g/dL
Globulin	: 3.90	g/dL	2.3 - 3.5 g/dL
A/G Ratio	: 1.0	: 1	1.5 - 2.5 : 1
Bilirubin - Total	: 0.6	mg/dL	0.00 - 1.00 mg/dL
Bilirubin - Direct	: 0.3	mg/dL	Upto 0.30 mg/dL
Bilirubin - Indirect	: 0.3	mg/dL	0.1 - 1.0 mg/dL
SGPT	: 16.0	IU/L	10 - 40 IU/L
SGOT	: 21.0	IU/L	Upto 40 IU/L
Serum Alkaline Phosphatase	: 60.0	U/L	37 - 147 U/L
<u>FASTING (FBS)</u>			
Blood Glucose	: 110.0	mg/dL	70 - 110 mg/dL
<u>POST-PRANDIAL</u>			
Blood Glucose	: 130.0	mg/dL	80 - 140 mg/dL
<u>SPECIAL TESTS</u>			
GGTP	: 19	U/L	05 - 85 U/L
Gamma Glutamyltransferase			

Done By Fully Auto Analyzer MIURA, A-1004

END OF REPORT




Heart & General Clinic

301 Trivia complex, near Natubhai circle, Racecourse Road

Name : RAJESH GIRI
Ref By : ICURE HEART & DIET CLINIC

Age/Sex : 29 Yrs./M
Date : 09/03/2024
Report ID. : 6

LIPID PROFILE

<u>TEST</u>	<u>RESULT</u>	<u>UNIT</u>	<u>REFERENCE INTERVAL</u>
Total Lipid (Calculated)	: 437	mg/dL	350 - 750 mg/dL
Serum Cholesterol	: 130.0	mg/dL	130 - 200 mg/dL
Serum Triglyceride	: 100.0	mg/dL	60 - 165 mg/dL
HDL Cholesterol	: 42.0	mg/dL	30 - 70 mg/dL
LDL Cholesterol	: 68.0	mg/dL	Upto 150 mg/dL
CHOL./HDL Chol. Ratio	: 3.10	: 1	Less than 5
LDL Chol/HDL Chol Ratio	: 1.62	: 1	Less than 3.5
VLDL (Calculated)	: 20.00	mg/dL	Upto 30 mg/dL

Hb A1C REPORT

Hb A1C - Glycated Hb Glycated Haemoglobin	: 6.0	%	Non Diabetic : 4.3 - 6.3 % Good Control : 6.4 - 7.5 % Moderate Control : 7.5 - 9.0 % Poor Control : 9.0 % & Above
Avg. Blood Glucose Level	: 136	mg/dL	
Estimated Average Glucose eAG	: 126	mg%	

END OF REPORT



301 Trivia complex, near Natubhai circle, Racecourse Road

Name : RAJESH GIRI
Ref By : ICURE HEART & DIET CLINIC

Age/Sex : 29 Yrs./M
Date : 09/03/2024
Report ID. : 6

EXAMINATION OF URINE

<u>TEST</u>	<u>RESULT</u>	<u>UNIT</u>
Sample	: FASTING	
<u>PHYSICAL EXAMINATION</u>		
Quantity	: 15	mL
Colour	: YELLOW	
Transperancy	: CLEAR	
Specific Gravity	: 1.003	
Reaction	: ACIDIC	
Deposits	: ABSENT	
<u>CHEMICAL EXAMINATION</u>		
Albumin	: NIL	
Sugar	: NIL	
Acetone	: ABSENT	
Bile Salts	: ABSENT	
Bile Pigments	: ABSENT	
Urobilinogen	: NORMAL : ~ < 1.0 mg/dL	
Occult Blood	: ABSENT	
Nitrate	: ABSENT	
<u>MICROSCOPIC EXAMINATION</u>		
Pus Cells	: 0-1 / hpf	
RBC	: NIL	
Epithelial Cells	: NIL	
Crystals	: NIL	
Amorphous Phosphate	: NIL	
Cast	: NIL	

THYROID FUNCTIONS

Total Triiodothyronine - T3	: 1.93	ng/mL	0.58 - 1.59 ng/mL
Total Thyroxine - T4	: 9.05	ng/mL	4.87 - 11.72 microgram%
Thyroid Sti. Hormone -TSH	: 2.90	ng/mL	0.35 - 4.94 IU/mL

END OF REPORT