

Name : _____
 YRS _____ cm _____ kg BP _____

Pai Hi Ramjani
 SCW
 31/11/22
 Panchajanya

Wm

Heart Rate : 70 bpm

INTERVAL (ms)
 PR: 155 QRS: 50
 QT: 347 QTc: 379
 ST: 85

AXIS (deg)
 P : 26 QRS : 66
 T : 32



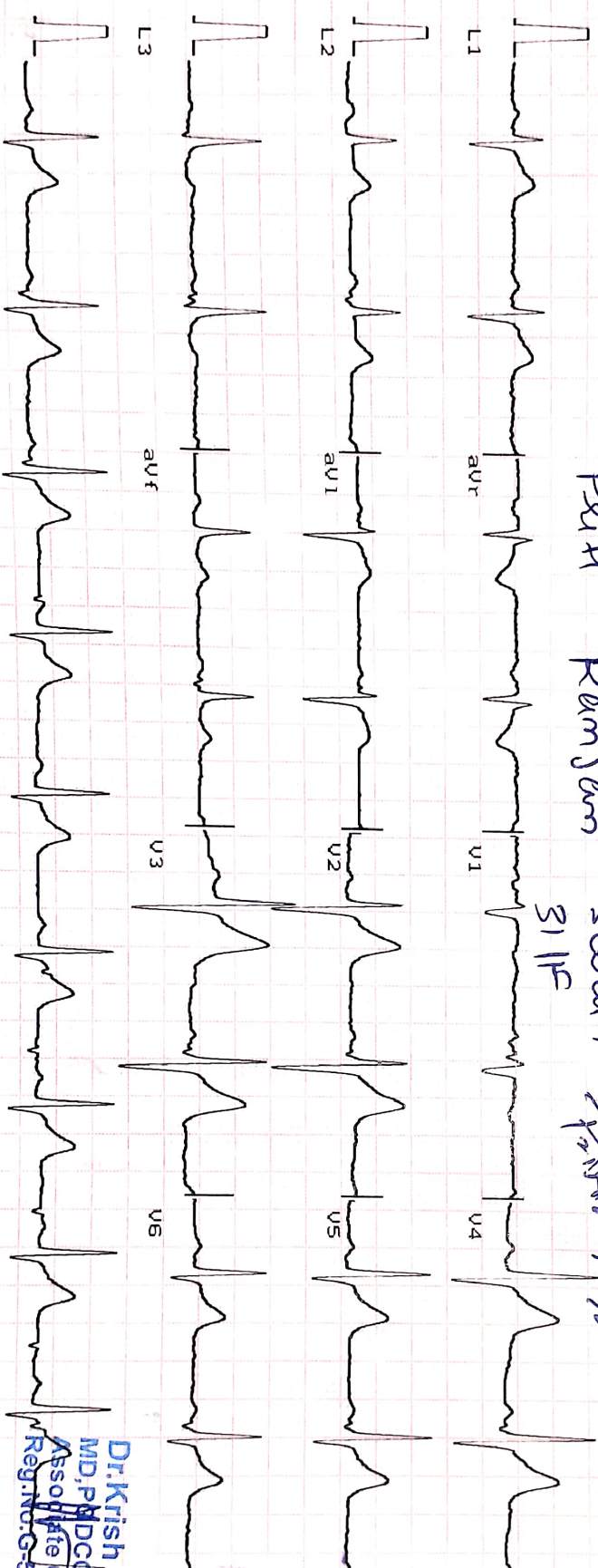

U6 10mm/mV
 Ver 25mm/sec
 1.9
 Time :
 Date :

14/15/22

Dr. Krish P. Vaidya
 MD, PHDCC
 Associate Consultant-Cardiology
 Reg. No. G-50510



Heart & General Clinic

iCure Heart & Diet Clinic, 402, Epsilon tower, opp Pasha bhai park, Race course, Vadodara

:: PERSONAL HEALTH REPORT ::

NAME Priiti Ramjani Savani DATE 14/05/22

SR. NO.
SEX. male,
AGE 34 m,
HEIGHT 165 cm,
WEIGHT 88 kg.

HISTORY

Present History : no
Past Illness History : Diabetes/Hypertension/Tuberculosis/Asthma/Epilepsy no
Past Occupational History : NO
Family History : mother. diabetic, father - Hypertension
Personal History : no
Addiction : Tobacco/Gutkha/Smoking/Alcohol no

GENERAL EXAMINATION

T.P.R. : B.P. : 126/80 mmHg mm Hg :

Pallor/Icterus/Cyanosis/Varicosity/Lymph Nodes/Thyroid/Oedema/NVE/Other :

SYSTEMIC EXAMINATION

R.S. : normal
C.V.S : Normal
C.N.S : Normal
A.S. : normal
Musculo-skelet System : Normal

		ACUITY OF VISION		RT EYE	LT EYE
		Without Glass	DISTANT	6/ 6	6/ 6
E.N.T. Ex.	<u>normal</u>		Near	6/ 6	6/ 6
Dental Ex.	<u>normal</u>	With Glass	DISTANT	6/ -	6/ -
Skin Ex.	<u>normal</u>		Near	6/ -	6/ -
Psychic Ex.	<u>Normal</u>	COLOUR BLINDNESS <u>NAD</u>			

REMARK

ADVICE

The Worker is FIT/UNFIT for the assigned job.



Dr. Krish P. Vaidya
MD, PGDC
Associate Consultant - Cardiology
Reg. No. 6-50510
DR. KRISH VAIDYA

INDIAN UNION DRIVING LICENCE

ODISHA STATE FORM-7

Number : OD-3320050136458
 Name : PRITIRANJAN SWAIN
 S/D/W of : RAJENDRA SWAIN
 Address : PLOT NO-217/927
 SATYANAGAR BHUBANESWAR,
 KHURDA 751007


Issued on : 19-11-2005
 DoB : 03-08-1987 **BG O+ve**

Is licence to drive

Vehicle Class	MCWG	LMV		
Date of Issue	19-11-2005	06-02-2015		

Valid till (Transport)
 Valid till (Non-Transport) 18-11-2025

 Signature of Licence Holder

 OD-3320150000003


 **बैंक ऑफ बड़ोदा**
Bank of Baroda
 India's International Bank

नाम : प्रिति रंजन स्वाइन
 Name : PRITI RANJAN SWAIN

कार्यकारी .मूद्रांक
 E.C. No. : 175474


 जारीकर्ता प्राधिकारी
 Issuing Authority


 धारक के हस्ताक्षर
 Signature Holder's



Prতিরাজন স্বাইন





JKV LABORATORY



Name : PRITI RANJAN SWAIN
Ref By : ICURE HEART & DIET CLINIC

Age/Sex : 34 Yrs./M
Date : 14/05/2022
Report ID. : 9

EXAMINATION OF URINE

TEST	RESULT	UNIT
Sample	: FASTING	
PHYSICAL EXAMINATION		
Quantity	: 20	mL
Colour	: YELLOW	
Transperancy	: CLEAR	
Specific Gravity	: 1.003	
Reaction	: ACIDIC	
Deposits	: ABSENT	
CHEMICAL EXAMINATION		
Albumin	: NIL	
Sugar	: NIL	
Acetone	: ABSENT	
Bile Salts	: ABSENT	
Bile Pigments	: ABSENT	
Urobilinogen	: NORMAL : ~ < 1.0 mg/dL	
Occult Blood	: ABSENT	
Nitrate	: ABSENT	
MICROSCOPIC EXAMINATION		
Pus Cells	: 0-1 / hpf	
RBC	: NIL	
Epithelial Cells	: NIL	
Crystals	: NIL	
Amorphous Phosphate	: NIL	
Cast	: NIL	

END OF REPORT



DR JIGAR SHAH (G23327)
M.D. Pathologist

Time : 7 a.m. to 9.00 p.m. ● Emergency 24 Hrs.

FF-5, Pancham Elite, Khodiyar Nagar, New V.I.P. Road, Vadodara-390 022
☎ 8320343731 / 9601969303 ✉ jkvlaboratory2021@gmail.com

Test Report are subject to technical limitations & should be clinically correlated. Laboratory may be contacted whenever required

Free Home Service



JKV LABORATORY



Name : PRITI RANJAN SWAIN
Ref By : ICURE HEART & DIET CLINIC

Age/Sex : 34 Yrs./M
Date : 14/05/2022
Report ID. : 9

HAEMOGRAM PROFILE

<u>TEST</u>	<u>RESULT</u>
Blood Group	: " O "
Rh Factor (Anti D.)	: " POSITIVE "

BIOCHEMISTRY

FASTING (FBS)

Blood Glucose : 96.0 mg/dL 70 - 110 mg/dL

POST-PRANDIAL

Blood Glucose : **163.0** mg/dL 80 - 140 mg/dL

Done By Fully Auto Analyzer MIURA, A-1004

END OF REPORT



DR JIGAR SHAH (G23327)
M.D. Pathologist

Time : 7 a.m. to 9.00 p.m. ● Emergency 24 Hrs.

FF-5, Pancham Elite, Khodiyar Nagar, New V.I.P. Road, Vadodara-390 022
☎ 6320343731 / 9601969303 ✉ jkvlaboratory2021@gmail.com

Test Report are subject to technical limitations & should be clinically correlated. Laboratory may be contacted whenever required.

Free Home Service

2D Echocardiography & Color Doppler Report

iCure Heart Care, 402 -Epsilon , opp Race course tower, Vadodara

Patient Name: Priti Ranjan Sawain

Date: 14/05/2022

Age, Gender: 34y / Female

Ref. by Doctor: BOB

M. Mode Study:

LA	34	IVS	08	PWD	09
AO	28	LVDs	35	LVDD	48

Doppler Study:

Mitral Valve	E: 0.98 A:0.45
Aortic Valve	Normal
Tricuspid Valve	Normal
Pulmonary Valve	Normal



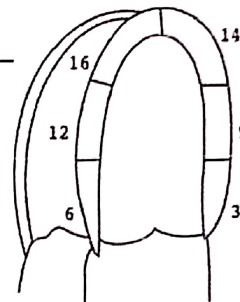

Apical
4 chamber view



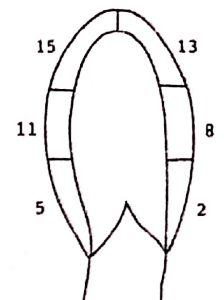

Apical
2 chamber view



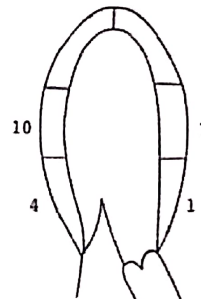

Apical
3 chamber view



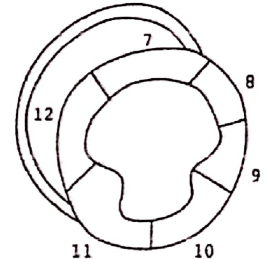

Parasternal short
axis view

Conclusion:

- **LV Function: Normal**
- **LVEF: 60-65%**
- **RWMA: NO RWMA**
- **Cardiac Chambers: Normal**
- **Diastolic function: No LVDD**
- **TR No PAH: No RVSP: 22 mmhg**
- **MR/ MS : No MR, NO MS**
- **AR/ AS : No AR, AS**
- **ASD/VSD/PDA/Co-A : Normal**
- **IVC: Normal and Collapsible**

Note:

Normal 2D echo report does not rule out cardiac diseases
this report shall not be used for Medico legal purposes,
Clinical Correlation advisable.

Dr. Krish P. Vaidya
MD, PGDCC
Associate Consultant-Cardiology
Reg. No. G-50510



Dr. Krish Vaidya
M.D. Physician
Fellow, Cardiology (Tex. American Univ.)
Fellow, Diabetology (Liv. Univ. U.K.)
Ex. Sterling hospital & Rhythm Heart Vadodara.
Reg. MCI : 13 / 51437, GMC : 501055



JKV LABORATORY



FF-5, Pancham Elite, Khodiyar Nagar, New V.I.P. Road, Vadodara-390 022.
8320343731 / 9601969303M jkvlaboratory2021@gmail.com

Patient's Name : PRITI RANJAN SWAIN
Referred by : I Cure Heart & Diet Clinic
Date : 14/05/2022 16:12

Ref. No. : 2852
Age : 34 Years
Sex : Male

HBA1C [Glycosylated Haemoglobin]

Test Name	Result	Units	Biological Reference Interval
Glycosylated Haemoglobin : (HBA1C)	4.3	%	Excellent control: 4.2-6.2 Good Control : 6.3-7.2 Fair Control : 7.3-8.2 Poor Control : >8.3
Estimated Average glucose :	76.71	mg/dl	

Comment : *As per the new 2009 update of American Diabetes Association regarding HbA1C & Mean Blood Glucose relationship.

NOTE: This test is used to monitor diabetic patients compliance with the therapeutic regimen and long term blood glucose control. It's level is proportional to both the average blood glucose concentration and the life span of the red blood cells (RBC) in circulation. HbA1c values are free of day to day glucose fluctuations and are unaffected by exercise or recent food intake.


DR. K. K. PATEL
Reg. No. G-28476
G-23327
CONSULTANT PATHOLOGIST
(Pathology)



J K V LABORATORY



FF-5, Pancham Elite, Khodiyar Nagar, New V.I.P. Road, Vadodara-390 022.
8320343731 / 9601969303M jkvlaboratory2021@gmail.com

Patient's Name : PRITI RANJAN SWAIN
Referred by : I Cure Heart & Diet Clinic
Date : 14/05/2022 16:12

Ref. No. : 2852
Age : 34 Years
Sex : Male

LIVER FUNCTION TEST

Test Name	Result	Units	Biological Reference Interval
S.G.P.T. (ALT) :	<u>52.10</u>	U/L	30- 65
S.G.O.T. (AST) :	<u>46.14</u>	IU/L	[Female: 0 - 31] [Male: 0 - 35]
S. Alkaline Phosphatase :	86	IU/L	[upto 15 yrs Female 50-162] [>20 yrs Female 42 - 141] [>20 yrs Male 53 - 119]
S. Bilirubin (Total) :	0.98	mg/dl	[0.1 to 1.2]
S. Bilirubin (Direct) :	0.36	mg/dl	[0.0 to 0.3]
S. Bilirubin (Indirect) :	0.62	mg/dl	[0.0 to 0.9]
S. Proteins: (Total) :	7.0	gm/dl	[6.6 to 8.8]
S. Albumin :	4.3	gm/dl	[3.5 to 5.2]
S. Globulin :	2.7	gm/dl	[2.5 to 3.0]
A/G Ratio :	1.6		
G.G.T. : (Gamma-Glutamyl Transferase)	66	IU/L	[8 to 78]


DR. K. K. PATEL
Reg. No. G-20476
CONSULTANT PATHOLOGIST



JKV LABORATORY



FF-5, Pancham Elite, Khodiyar Nagar, New V.I.P. Road, Vadodara-390 022.
8320343731 / 9601969303M jkvlaboratory2021@gmail.com

Patient's Name : PRITI RANJAN SWAIN
Referred by : I Cure Heart & Diet Clinic
Date : 14/05/2022 16:12

Ref. No. : 2852
Age : 34 Years
Sex : Male

BIOCHEMICAL TESTS

Test Name	Result	Units	Biological Reference Interval
Blood Urea :	34	mg/dl	10 - 50
Creatinine :	0.99	mg/dl	0.4 - 1.5
Blood Urea Nitrogen :	15.9	mg/dl	0 - 18
Uric Acid :	5.1	mg/dl	3.4 - 7.0

DR. K. K. PATEL

MD (G-20476)
Reg.

CONSULTANT PATHOLOGIST

M.D. (Pathologist)



J K V LABORATORY

FF-5, Pancham Elite, Khodiyar Nagar, New V.I.P. Road, Vadodara-390 022.
8320343731 / 9601969303M jkvlaboratory2021@gmail.com



Patient's Name : PRITI RANJAN SWAIN Ref. No. : 2852
Referred by : I Cure Heart & Diet Clinic Age : 34 Years
Date : 14/05/2022 16:12 Sex : Male

LIPID PROFILE

Test Name	Result	Units	Biological Reference Interval
Cholesterol :	141.2	mg/dl	Desirable level/low risk : < 200 Borderline level/moderate risk : 200-250 Elevated level/ high risk : > 250
Triglyceride :	92.90	mg/dl	Normal : <150 Borderline high :150-200 High : > 200
HDL Cholesterol :	51	mg/dl	Desirable level/low risk : >60 Borderline level/moderate risk : 35-60 Elevated level/ high risk : <35
LDL Cholesterol :	71.62	mg/dl	Desirable level/low risk : <130 Borderline level/moderate risk : 130-159 Elevated level/ high risk : >159
VLDL :	18.58	mg/dl	Upto 34
Chol./HDL Ratio :	2.8		
LDL/HDL Ratio :	1.4		Desirable level/low risk : 0.5-3.0 Borderline level/moderate risk : 3.0-6.0 Elevated level/ high risk : >6.0
Total Lipids :	575.3	mg/dl	400 - 1000


DR K. K. PATEL
MD (C-20476)
CONSULTANT PATHOLOGIST



JKV LABORATORY




FF-5, Pancham Elite, Khodiyar Nagar, New V.I.P. Road, Vadodara-390 022.
8320343731 / 9601969303M jkvlaboratory2021@gmail.com

Patient's Name : PRITI RANJAN SWAIN
Referred by : I Cure Heart & Diet Clinic
Date : 14/05/2022 16:12

Ref. No. : 2852
Age : 34 Years
Sex : Male

HEMOGRAM

Test Name	Result	Units	Biological Reference Interval
Hemoglobin :	13.8	g/dl	[13.0-18.0]
Total RBC Count :	4.93	mill/cmm	[4.7-6.0]
<u>Blood Indices</u>			
P.C.V :	43.4	%	[42-52]
M.C.V. :	88.03	femtolitre	[78-100]
M.C.H. :	27.99	pg	[27-31]
M.C.H.C. :	31.8	g/dl	[32-36]
R.D.W. :	13.5	%	[11.5-14.0]
Total WBC Count :	8700	/cmm	[4000-10000]
Platelet Count :	178000	/cmm	150000-450000
<u>Differential WBC Count</u>			
Polymorphs :	50	%	[60 - 70]
Lymphocytes :	45	%	[20 - 40]
Eosinophils :	02	%	[1 - 4]
Monocytes :	03	%	[2 - 6]
Basophils :	00	%	[0 - 1]
MPV :	12.1		
PDW-CV :	14.2		
PDW-SD :	13.4		
PCT :	0.21		
P-LCR :	42.9		
<u>Erythrocyte Sedimentation Rate</u> [Modified Westergren]			
After 1 hour :	06	mm	[M: 1 - 7 / F: 3 - 12]


DR. K.K. PATEL
Reg. No. 23327
MD (G-20476)
CONSULTANT PATHOLOGIST


Heart & General Clinic

iCure Heart & Diet Clinic, 402, Epsilon tower, opp Pasha bhai park, Race course, Vadodara

NAME : PRITI RANJAN SWAIN	AGE : 34 Y/M	DATE : 14/05/2022
---------------------------	--------------	-------------------

X RAY CHEST (PA)

OBSERVATIONS:

Both the lung fields and apices appear clear.

Both the hilar shadow appears normal.

Cardiac silhouette appears normal.

Both the costophrenic sinuses are clear.

Mediastinal and tracheal shadows are normal.

Both the domes of diaphragm are normal.

Visualized rib cage and clavicle are normal.

COMMENTS:

- **No significant abnormality is seen.**



DR. MEHUL PRAJAPATI
CONSULTANT RADIOLOGIST


Heart & General Clinic

iCure Heart & Diet Clinic, 402, Epsilon tower, opp Pasha bhai park, Race course, Vadodara

NAME : PRITI RANJAN SWAIN	AGE: 34Y/M	DATE : 14/05/2022
----------------------------------	-------------------	--------------------------

ULTRASOUND WHOLE ABDOMEN

(Screening Only)

Liver is normal in size and shows raised parenchymal reflectivity. No focal lesion is seen. Hepatic veins appear normal. There is no evidence of any dilated intra hepatic biliary radicals.

Portal Vein appears normal in diameter. **Common Bile Duct** is of normal diameter.

Gallbladder is distended with normal wall thickness. There is no evidence of gallstones. No evidence of peri-cholecystic fluid or probe tenderness.

Pancreas is normal in size and shows homogenous reflectivity. There is no evidence of any calcification or ductal dilatation.

Spleen is normal size and shows a homogenous echotexture. There is no evidence of any focal lesion.

Both Kidneys are normal in position and size. They show normal cortical reflectivity and cortico-medullary distinction. Right kidney measures 113x50mm. Left kidney measures 110x54mm. There is no evidence of renal calculi, hydronephrosis or mass seen.

Bladder is well distended and shows normal wall thickness. No evidence of intra-luminal mass or calculi.

Prostate gland is normal in size. It has smooth outlines and normal reflectivity.

There is no evidence of ascites.

No evidence of any gross bowel mass seen.

No evidence of any aorto-caval or mesenteric root lymphadenopathy.

Appendix cannot be imaged. No mass or collection in right iliac fossa.

CONCLUSION:

Fatty liver

No other sonographic abnormality is seen.



DR. MEHUL PRAJAPATI
CONSULTANT RADIOLOGIST



J K V LABORATORY



FF-5, Pancham Elite, Khodiyar Nagar, New V.I.P. Road, Vadodara-390 022.
8320343731 / 9601969303M jkvlaboratory2021@gmail.com

Patient's Name : PRITI RANJAN SWAIN
Referred by : I Cure Heart & Diet Clinic
Date : 14/05/2022 21:14

Ref. No. : 2852
Age : 34 Years
Sex : Male

THYROID FUNCTION TEST

Test Name	Result	Units	Biological Reference Interval
Serum T3 :	0.92	ng/ml	[0.60 - 1.81]
Serum T4 :	7.19	µg/dl	[4.50 - 12.6]
Serum TSH : (CHEMILUMINESCENCE)	4.18	µIU/ml	[0.55 - 4.78]

Thyroid stimulating hormone (TSH) is synthesized and secreted by the anterior pituitary in response to a negative feedback mechanism involving concentrations of FT3 (free T3) and FT4 (free T4). Additionally, the hypothalamic tripeptide, thyrotropin-releasing hormone (TRH), directly stimulates TSH production. TSH

stimulates thyroid cell production and hypertrophy, also stimulate the thyroid gland to synthesize and secrete T3 and T4.

Quantification of TSH is significant to

differentiate primary (thyroid) from secondary (pituitary) and tertiary (hypothalamus) hypothyroidism. In primary hypothyroidism, TSH levels are significantly

elevated, while in secondary and tertiary hypothyroidism, TSH levels are low.

TSH levels During Pregnancy :

- First Trimester : 0.1 to 2.5 µIU/mL
- Second Trimester : 0.2 to 3.0 µIU/mL
- Third trimester : 0.3 to 3.0 µIU/mL

Reference : Carl A.Burtis,Edward R.Ashwood,David E.Bruns. Tietz Textbook of Clinical Chemistry and Molecular Diagnostics. 5th Edition. Philadelphia: WB Saunders,2012:2170



DR. K. K. PATEL
MD (G-20476)

CONSULTANT PATHOLOGIST