
**Health Check up Booking Confirmed Request(36E1944),Package Code-
'KG10000488, Beneficiary Code-320134**

messages

mediwheel <wellness@mediwheel.in>
o: healthcare.medicals@gmail.com
c: customercare@mediwheel.in

Wed, Sep 4, 2024 at 7:00 P



Mediwheel
...Your wellness partner

011-41195959

Hi **Healthcare Medical Centre and Diagnostic**,

The following booking has been confirmed. It is requested to honor the said booking & provide priority services to our client

Hospital Package Name : Pre-employment Health Checkup H

Patient Package Name : Pre-Employment Health Checkup Male

Hospital Address : 76/754 Mahavir Suryadarshan Soc., Satyanagar Road, Mahavir Nagar, Kandivali (W)

Contact Details : 8169641677

Appointment Date : 09-09-2024

Confirmation Status : Booking Confirmed

Preferred Time : 08:30 AM - 09:00 AM

Member Information		
Booked Member Name	Age	Gender
Rajiv Khetan	32 year	Male

We request you to facilitate the employee on priority.

Thanks,
Mediwheel Team

Please Download Mediwheel App



You have received this mail because your e-mail ID is registered with **Arcofemi Healthcare Limited** This is a system-generated e-mail please don't reply to this message.

Please visit to our [Terms & Conditions](#) for more informaion. [Click here](#) to unsubscribe.

@ 2024 - 25, Arcofemi Healthcare Pvt Limited.(Mediwheel)

HEALTHCARE MEDICAL CENTRE & DIAGNOSTICS <healthcare.medicals@gmail.com>

Wed, Sep 4, 2024 at 7:2

: Mediwheel <wellness@mediwheel.in>

P

: customercare@mediwheel.in

DEAR TEAM IT WILL BE DONE AS PER SHEDULED

THANKS & REGARDS

JAYSHREE

[Quoted text hidden]

HEALTHCARE MEDICAL CENTRE DIAGNOSTICS
ISO 9001:2008 Certified



भारत सरकार
Government of India

भारतीय विशिष्ट पहचान प्राधिकरण
Unique Identification Authority of India

Enrollment No. : 2937/07405/02981

To
Rajiv Arun Khetan

C/O: Arun Khetan,
1502 Laxman Niwas Chsl,
Plot No 15 Pawan Baug Road,
Opp Witty International School,
Chincholi Phatak Malad West,
VTC: Mumbai, PO: Malad West Dely,
Sub District: Borivali, District: Mumbai Suburban,
State: Maharashtra, PIN Code: 400064.
Mobile: 8169641677

79955138



KF799551385FI



mk dani

DR. YOGESH J, MEHTA M.D
Physician & Cardiologist
Reg. No. - 71131

आपका आधार क्रमांक / Your Aadhaar No. :

2641 7543 8364

मेरा आधार, मेरी पहचान



भारत सरकार
Government of India



Issue Date: 19/08/2012



Rajiv Arun Khetan
DOB: 29/02/1992
Male

Healthcare
Mahavir Suryadarshan Soc.
Satya Nagar Road, Mahavir Nagar
Kandivall (W), Mumbai - 400 067
Tel. No. 2869 7808

2641 7543 8364

मेरा आधार, मेरी पहचान

Rajiv Khetan

- COMPU. PATHOLOGY • ALLERGY TESTING
- DIGITAL WHOLE BODY X-RAYS
- DIGITAL 3D SONOGRAPHY
- DIGITAL WHOLE BODY COLOUR DOPPLER
- DIGITAL 2-D ECHO WITH COLOUR DOPPLER
- E.C.G. • LUNG FUNCTION TEST
- MAMMOGRAPHY & BONE MINERAL DENSITOMETRY

- COMPUTERISED STRESS TEST
- DENTAL
- ADVANCED DENTISTRY
- PHYSIOTHERAPY
- AUDIOMETRY & SPEECH THERAPY
- FULL BODY HEALTH CHECK-UPS
- CORPORATE HEALTH CHECKUPS



HEALTHCARE

MEDICAL CENTRE & DIAGNOSTICS

EYE CHECK UP & COLOUR VISION

NAME: MR RAJIV KHETAN	DATE-09/09/2024	
REF. BY- MEDIWHEEL	AGE -32YRS	SEX: MALE

	RIGHT EYE	LEFT EYE
CORNEA	NORMAL	NORMAL
PUPIL	NORMAL	NORMAL
SCLERA	NORMAL	NORMAL
EYE MOVEMENTS	NORMAL	NORMAL
REFRACTIVE ERROR	CORR BY FAR LENS	CORR BY FAR LENS
COLOUR VISION	NORMAL	NORMAL

NO H/O GLAUCOMA, INFECTION, REDNESS, STYE, CHALAZION, CATARACT,
CONJUNCTIVITIS.
H/O RT EYE SQUINT IN 2015.

Healthcare
Mahavir Suryadarshan Soc,
Satya Nagar Road, Mahavir Nagar
Kandivalli (W), Mumbai - 400 067
Tel. No. 2869 7808

- COMPU. PATHOLOGY • ALLERGY TESTING
- DIGITAL WHOLE BODY X-RAYS
- DIGITAL 3D SONOGRAPHY
- DIGITAL WHOLE BODY COLOUR DOPPLER
- DIGITAL 2-D ECHO WITH COLOUR DOPPLER
- E.C.G. • LUNG FUNCTION TEST
- MAMMOGRAPHY & BONE MINERAL DENSITOMETRY

- COMPUTERISED STRESS TEST
- DENTAL
- ADVANCED DENTISTRY
- PHYSIOTHERAPY
- AUDIOMETRY & SPEECH THERAPY
- FULL BODY HEALTH CHECK-UPS
- CORPORATE HEALTH CHECKUPS



HEALTHCARE

MEDICAL CENTRE & DIAGNOSTICS

NAME:	MR RAJIV KHETAN	DATE	09/09/2024
HEIGHT: 169.5CM	WEIGHT: 69 KG	AGE:	32YRS
REFERRED BY:	MEDIWHEEL	SEX:	MALE
PRESENT COMPLAINT: NONE			
CURRENT MEDICATION: NONE			
PAST HISTORY: H/O FRACTURE OF LEFT HAND 20 YRS BACK			
FAMILY HISTORY: FATHER HAS HYPOTHYROID SINCE 10-15 YRS			
ALLERGY: NONE	HABITS: NONE	APPETITE: NORMAL	
SLEEP: NORMAL	BLADDER: NAD	BOWEL: NAD	
GENERAL EXAMINATION:		ADVICE	
P: 74/min BP: 110/70 mm of Hg			
ICTERUS: NIL		OEDEMA: NIL	
OTHERS: NAD			
RS: NAD			
CVS: NAD			
PA: NAD			
CNS: NAD			
DR. Y. J. MEHTA [M.D.]			
DR. YOGESH J. MEHTA M.D. Physician & Cardiologist Reg. No. - 71131			
INVESTIGATION:			

fit for employment

Healthcare
Mahavir Suryadarshan Soc,
Satya Nagar Road, Mahavir Nagar
Kandivali (W), Mumbai - 400 067
Tel. No. 2609 7808

- COMPU. PATHOLOGY • ALLERGY TESTING
- DIGITAL WHOLE BODY X-RAYS
- DIGITAL 3D SONOGRAPHY
- DIGITAL WHOLE BODY COLOUR DOPPLER
- DIGITAL 2-D ECHO WITH COLOUR DOPPLER
- E.C.G. • LUNG FUNCTION TEST
- MAMMOGRAPHY & BONE MINERAL DENSITOMETRY

- COMPUTERISED STRESS TEST
- DENTAL
- ADVANCED DENTISTRY
- PHYSIOTHERAPY
- AUDIOMETRY & SPEECH THERAPY
- FULL BODY HEALTH CHECK-UPS
- CORPORATE HEALTH CHECKUPS



HEALTHCARE

MEDICAL CENTRE & DIAGNOSTICS

NAME	MR RAJIV KHETAN	DATE	09.09.2024
		AGE	32 YRS
REF. BY DR	MEDIWHEEL	SEX	MALE

X-RAY CHEST (PAVIEW).

The lungs on the either side show equal translucency.

The pleural spaces are normal.

The cardiac size is normal.

The domes of the diaphragms are normal in position, and show smooth outline.

Ribs appear normal.

IMPRESSION :

NO EVIDENCE OF PLEURAL OR PARENCHYMAL PATHOLOGY IS NOTED.

Correlate clinically .

DR,SACHIN JADKAR
Consultant Radiologist

Note : Investigations have their limitations. Solitary radiological investigations never confirm the final diagnosis. They only help in diagnosing the disease in correlation to clinical symptoms and other related tests. Please interpret accordingly

- COMPU. PATHOLOGY
- DIGITAL X-RAY
- DIGITAL SONOGRAPHY
- DIGITAL COLOR DOPPLER
- 2D ECHO CARDIOGRAPHY
- MAMMOGRAPHY & BONE MINERAL DENSITOMETRY (BMD)
- ECG ■ PFT
- COMPU. TREADMILL TEST
- PHYSIOTHERAPY
- DENTAL
- HEALTH CHECK-UP



ELECTROCARDIOGRAM (ECG)

MIR RAJIV KHETAN
 EIC734 09-Sep-2024
 ECG

PATIENT MR RAJIV KHETAN AGE 32 SEX M
 REF. BY DR. MR WHEEL DATE 09-Sep-2024

INTERPRETATION : Within Normal limits.

Dr. Wheeler

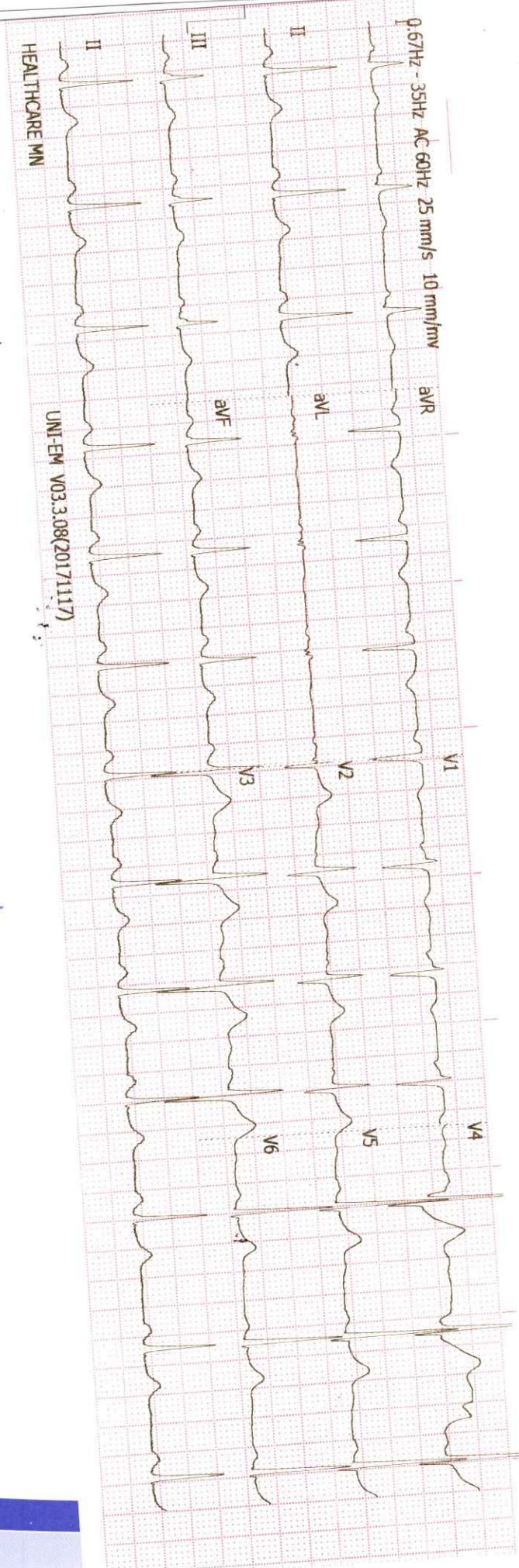

Signature



History :

B.P. :

Drugs :

Standard : 10 mm

Auricular Rate : 72 hds

Ventricular Rate : 79 /min

Rhythm : regular

Mechanism : Sinus

Voltage : N

Axis : + 70

P Waves : N

PR Interval : N

Q. Waves : —

QRS Interval : —

ST Segment : N

T. Waves : N

QT Interval : —

Extra Systoles : —

REMARKS & CONCLUSIONS : AVL