

Patient Name : Mr.DHARANI RAJ V	Collected : 08/Jul/2023 09:40AM
Age/Gender : 33 Y 5 M 20 D/M	Received : 08/Jul/2023 11:54AM
UHID/MR No : CVEL.0000136847	Reported : 08/Jul/2023 01:28PM
Visit ID : CVELOPV186609	Status : Final Report
Ref Doctor : Dr.SELF	Sponsor Name : ARCOFEMI HEALTHCARE LIMITED
Emp/Auth/TPA ID : bobS41798	

DEPARTMENT OF HAEMATOLOGY

ARCOFEMI - MEDIWHEEL - FULL BODY ANNUAL PLUS MALE - 2D ECHO - PAN INDIA - FY2324

PERIPHERAL SMEAR , WHOLE BLOOD-EDTA

METHODOLOGY	: Microscopic.
RBC MORPHOLOGY	: Predominantly normocytic normochromic RBC's noted.
WBC MORPHOLOGY	: Normal in number, morphology and distribution. No abnormal cells seen.
PLATELETS	: Adequate in number.
PARASITES	: No haemoparasites seen.
IMPRESSION	: Normocytic normochromic blood picture.
NOTE/ COMMENT	: Please correlate clinically.



SIN No:BED230157866

This test has been performed at Apollo Health and Lifestyle Ltd - Chennai, Diagnostics Laboratory.

Patient Name : Mr.DHARANI RAJ V	Collected : 08/Jul/2023 09:40AM
Age/Gender : 33 Y 5 M 20 D/M	Received : 08/Jul/2023 11:54AM
UHID/MR No : CVEL.0000136847	Reported : 08/Jul/2023 01:28PM
Visit ID : CVELOPV186609	Status : Final Report
Ref Doctor : Dr.SELF	Sponsor Name : ARCOFEMI HEALTHCARE LIMITED
Emp/Auth/TPA ID : bobS41798	

DEPARTMENT OF HAEMATOLOGY

ARCOFEMI - MEDIWHEEL - FULL BODY ANNUAL PLUS MALE - 2D ECHO - PAN INDIA - FY2324

Test Name	Result	Unit	Bio. Ref. Range	Method
-----------	--------	------	-----------------	--------

HEMOGRAM , WHOLE BLOOD-EDTA

HAEMOGLOBIN	13.2	g/dL	13-17	Spectrophotometer
PCV	38.90	%	40-50	Electronic pulse & Calculation
RBC COUNT	4.54	Million/cu.mm	4.5-5.5	Electrical Impedance
MCV	85.7	fL	83-101	Calculated
MCH	29.1	pg	27-32	Calculated
MCHC	33.9	g/dL	31.5-34.5	Calculated
R.D.W	13.2	%	11.6-14	Calculated
TOTAL LEUCOCYTE COUNT (TLC)	5,300	cells/cu.mm	4000-10000	Electrical Impedance

DIFFERENTIAL LEUCOCYTIC COUNT (DLC)

NEUTROPHILS	46.1	%	40-80	Electrical Impedance
LYMPHOCYTES	40.4	%	20-40	Electrical Impedance
EOSINOPHILS	3.5	%	1-6	Electrical Impedance
MONOCYTES	9.2	%	2-10	Electrical Impedance
BASOPHILS	0.8	%	<1-2	Electrical Impedance

ABSOLUTE LEUCOCYTE COUNT

NEUTROPHILS	2443.3	Cells/cu.mm	2000-7000	Electrical Impedance
LYMPHOCYTES	2141.2	Cells/cu.mm	1000-3000	Electrical Impedance
EOSINOPHILS	185.5	Cells/cu.mm	20-500	Electrical Impedance
MONOCYTES	487.6	Cells/cu.mm	200-1000	Electrical Impedance
BASOPHILS	42.4	Cells/cu.mm	0-100	Electrical Impedance

PLATELET COUNT	268000	cells/cu.mm	150000-410000	Electrical impedance
ERYTHROCYTE SEDIMENTATION RATE (ESR)	7	mm at the end of 1 hour	0-15	Modified Westergren

PERIPHERAL SMEAR				
-------------------------	--	--	--	--

METHODOLOGY : Microscopic.

RBC MORPHOLOGY : Predominantly normocytic normochromic RBC's noted.

WBC MORPHOLOGY : Normal in number, morphology and distribution. No abnormal cells seen.

PLATELETS : Adequate in number.

PARASITES : No haemoparasites seen.

Patient Name : Mr.DHARANI RAJ V	Collected : 08/Jul/2023 09:40AM
Age/Gender : 33 Y 5 M 20 D/M	Received : 08/Jul/2023 11:54AM
UHID/MR No : CVEL.0000136847	Reported : 08/Jul/2023 01:28PM
Visit ID : CVELOPV186609	Status : Final Report
Ref Doctor : Dr.SELF	Sponsor Name : ARCOFEMI HEALTHCARE LIMITED
Emp/Auth/TPA ID : bobS41798	

DEPARTMENT OF HAEMATOLOGY

ARCOFEMI - MEDIWHEEL - FULL BODY ANNUAL PLUS MALE - 2D ECHO - PAN INDIA - FY2324

Test Name	Result	Unit	Bio. Ref. Range	Method
-----------	--------	------	-----------------	--------

IMPRESSION : Normocytic normochromic blood picture.

NOTE/ COMMENT : Please correlate clinically.



SIN No:BED230157866

This test has been performed at Apollo Health and Lifestyle Ltd - Chennai, Diagnostics Laboratory.

Patient Name : Mr.DHARANI RAJ V	Collected : 08/Jul/2023 09:40AM
Age/Gender : 33 Y 5 M 20 D/M	Received : 08/Jul/2023 11:54AM
UHID/MR No : CVEL.0000136847	Reported : 08/Jul/2023 04:09PM
Visit ID : CVELOPV186609	Status : Final Report
Ref Doctor : Dr.SELF	Sponsor Name : ARCOFEMI HEALTHCARE LIMITED
Emp/Auth/TPA ID : bobS41798	

DEPARTMENT OF HAEMATOLOGY

ARCOFEMI - MEDIWHEEL - FULL BODY ANNUAL PLUS MALE - 2D ECHO - PAN INDIA - FY2324

Test Name	Result	Unit	Bio. Ref. Range	Method
-----------	--------	------	-----------------	--------

BLOOD GROUP ABO AND RH FACTOR , WHOLE BLOOD-EDTA

BLOOD GROUP TYPE	B			Microplate Hemagglutination
Rh TYPE	Positive			Microplate Hemagglutination

PLEASE NOTE THIS SAMPLE HAS BEEN TESTED ONLY FOR ABO MAJOR GROUPING AND ANTI D ONLY.



SIN No:BED230157866

This test has been performed at Apollo Health and Lifestyle Ltd - Chennai, Diagnostics Laboratory.

Patient Name : Mr.DHARANI RAJ V	Collected : 08/Jul/2023 09:40AM
Age/Gender : 33 Y 5 M 20 D/M	Received : 08/Jul/2023 11:41AM
UHID/MR No : CVEL.0000136847	Reported : 08/Jul/2023 12:07PM
Visit ID : CVELOPV186609	Status : Final Report
Ref Doctor : Dr.SELF	Sponsor Name : ARCOFEMI HEALTHCARE LIMITED
Emp/Auth/TPA ID : bobS41798	

DEPARTMENT OF BIOCHEMISTRY

ARCOFEMI - MEDIWHEEL - FULL BODY ANNUAL PLUS MALE - 2D ECHO - PAN INDIA - FY2324

Test Name	Result	Unit	Bio. Ref. Range	Method
GLUCOSE, FASTING , NAF PLASMA	88	mg/dL	70-100	HEXOKINASE

Comment:

As per American Diabetes Guidelines

Fasting Glucose Values in mg/d L	Interpretation
<100 mg/dL	Normal
100-125 mg/dL	Prediabetes
≥126 mg/dL	Diabetes



SIN No:PLF01996796

This test has been performed at Apollo Health and Lifestyle Ltd - Chennai, Diagnostics Laboratory.

Patient Name : Mr.DHARANI RAJ V	Collected : 08/Jul/2023 09:40AM
Age/Gender : 33 Y 5 M 20 D/M	Received : 08/Jul/2023 04:47PM
UHID/MR No : CVEL.0000136847	Reported : 08/Jul/2023 06:20PM
Visit ID : CVELOPV186609	Status : Final Report
Ref Doctor : Dr.SELF	Sponsor Name : ARCOFEMI HEALTHCARE LIMITED
Emp/Auth/TPA ID : bobS41798	

DEPARTMENT OF BIOCHEMISTRY

ARCOFEMI - MEDIWHEEL - FULL BODY ANNUAL PLUS MALE - 2D ECHO - PAN INDIA - FY2324

Test Name	Result	Unit	Bio. Ref. Range	Method
GLUCOSE, POST PRANDIAL (PP), 2 HOURS , NAF PLASMA	79	mg/dL	70-140	HEXOKINASE

Comment:

It is recommended that FBS and PPBS should be interpreted with respect to their Biological reference ranges and not with each other.

Conditions which may lead to lower postprandial glucose levels as compared to fasting glucose levels may be due to reactive hypoglycemia, dietary meal content, duration or timing of sampling after food digestion and absorption, medications such as insulin preparations, sulfonylureas, amylin analogues, or conditions such as overproduction of insulin.

Ref: Marks medical biochemistry and clinical approach



SIN No:PLP1346666

This test has been performed at Apollo Health and Lifestyle Ltd - Chennai, Diagnostics Laboratory.

Patient Name : Mr.DHARANI RAJ V	Collected : 08/Jul/2023 09:40AM
Age/Gender : 33 Y 5 M 20 D/M	Received : 08/Jul/2023 11:52AM
UHID/MR No : CVEL.0000136847	Reported : 08/Jul/2023 12:38PM
Visit ID : CVELOPV186609	Status : Final Report
Ref Doctor : Dr.SELF	Sponsor Name : ARCOFEMI HEALTHCARE LIMITED
Emp/Auth/TPA ID : bobS41798	

DEPARTMENT OF BIOCHEMISTRY

ARCOFEMI - MEDIWHEEL - FULL BODY ANNUAL PLUS MALE - 2D ECHO - PAN INDIA - FY2324

Test Name	Result	Unit	Bio. Ref. Range	Method
HBA1C, GLYCATED HEMOGLOBIN , WHOLE BLOOD-EDTA	5.9	%		HPLC
ESTIMATED AVERAGE GLUCOSE (eAG) , WHOLE BLOOD-EDTA	123	mg/dL		Calculated

Comment:

Reference Range as per American Diabetes Association (ADA):

REFERENCE GROUP	HBA1C IN %
NON DIABETIC ADULTS >18 YEARS	<5.7
AT RISK (PREDIABETES)	5.7 – 6.4
DIAGNOSING DIABETES	≥ 6.5
DIABETICS	
· EXCELLENT CONTROL	6 – 7
· FAIR TO GOOD CONTROL	7 – 8
· UNSATISFACTORY CONTROL	8 – 10
· POOR CONTROL	>10

Note: Dietary preparation or fasting is not required.

1. A1C test should be performed at least two times a year in patients who are meeting treatment goals (and who have stable glycemic control).
2. Lowering A1C to below or around 7% has been shown to reduce microvascular and neuropathic complications of type 1 and type 2 diabetes. When mean annual HbA1c is <1.1 times ULN (upper limit of normal), renal and retinal complications are rare, but complications occur in >70% of cases when HbA1c is >1.7 times ULN.
3. Falsely low HbA1c (below 4%) may be observed in patients with clinical conditions that shorten erythrocyte life span or decrease mean erythrocyte age. HbA1c may not accurately reflect glycemic control when clinical conditions that affect erythrocyte survival are present. Fructosamine may be used as an alternate measurement of glycemic control



SIN No:EDT230062217

This test has been performed at Apollo Health and Lifestyle Ltd - Chennai, Diagnostics Laboratory.

Patient Name : Mr.DHARANI RAJ V	Collected : 08/Jul/2023 09:40AM
Age/Gender : 33 Y 5 M 20 D/M	Received : 08/Jul/2023 11:43AM
UHID/MR No : CVEL.0000136847	Reported : 08/Jul/2023 12:42PM
Visit ID : CVELOPV186609	Status : Final Report
Ref Doctor : Dr.SELF	Sponsor Name : ARCOFEMI HEALTHCARE LIMITED
Emp/Auth/TPA ID : bobS41798	

DEPARTMENT OF BIOCHEMISTRY

ARCOFEMI - MEDIWHEEL - FULL BODY ANNUAL PLUS MALE - 2D ECHO - PAN INDIA - FY2324

Test Name	Result	Unit	Bio. Ref. Range	Method
-----------	--------	------	-----------------	--------

LIPID PROFILE , SERUM

TOTAL CHOLESTEROL	192	mg/dL	<200	CHO-POD
TRIGLYCERIDES	49	mg/dL	<150	GPO-POD
HDL CHOLESTEROL	47	mg/dL	40-60	Enzymatic Immuno-inhibition
NON-HDL CHOLESTEROL	145	mg/dL	<130	Calculated
LDL CHOLESTEROL	135.2	mg/dL	<100	Calculated
VLDL CHOLESTEROL	9.8	mg/dL	<30	Calculated
CHOL / HDL RATIO	4.09		0-4.97	Calculated

Comment:

Reference Interval as per National Cholesterol Education Program (NCEP) Adult Treatment Panel III Report.

	Desirable	Borderline High	High	Very High
TOTAL CHOLESTEROL	< 200	200 - 239	≥ 240	
TRIGLYCERIDES	<150	150 - 199	200 - 499	≥ 500
LDL	Optimal < 100 Near Optimal 100-129	130 - 159	160 - 189	≥ 190
HDL	≥ 60			
NON-HDL CHOLESTEROL	Optimal <130; Above Optimal 130-159	160-189	190-219	>220

Measurements in the same patient can show physiological and analytical variations.

NCEP ATP III identifies non-HDL cholesterol as a secondary target of therapy in persons with high triglycerides.



SIN No:SE04417222

This test has been performed at Apollo Health and Lifestyle Ltd - Chennai, Diagnostics Laboratory.

Patient Name : Mr.DHARANI RAJ V	Collected : 08/Jul/2023 09:40AM
Age/Gender : 33 Y 5 M 20 D/M	Received : 08/Jul/2023 11:43AM
UHID/MR No : CVEL.0000136847	Reported : 08/Jul/2023 12:42PM
Visit ID : CVELOPV186609	Status : Final Report
Ref Doctor : Dr.SELF	Sponsor Name : ARCOFEMI HEALTHCARE LIMITED
Emp/Auth/TPA ID : bobS41798	

DEPARTMENT OF BIOCHEMISTRY

ARCOFEMI - MEDIWHEEL - FULL BODY ANNUAL PLUS MALE - 2D ECHO - PAN INDIA - FY2324

Test Name	Result	Unit	Bio. Ref. Range	Method
-----------	--------	------	-----------------	--------

LIVER FUNCTION TEST (LFT) , SERUM

BILIRUBIN, TOTAL	0.73	mg/dL	0.3-1.2	DPD
BILIRUBIN CONJUGATED (DIRECT)	0.14	mg/dL	<0.2	DPD
BILIRUBIN (INDIRECT)	0.59	mg/dL	0.0-1.1	Dual Wavelength
ALANINE AMINOTRANSFERASE (ALT/SGPT)	23	U/L	<50	IFCC
ASPARTATE AMINOTRANSFERASE (AST/SGOT)	23.0	U/L	<50	IFCC
ALKALINE PHOSPHATASE	62.00	U/L	30-120	IFCC
PROTEIN, TOTAL	6.90	g/dL	6.6-8.3	Biuret
ALBUMIN	4.50	g/dL	3.5-5.2	BROMO CRESOL GREEN
GLOBULIN	2.40	g/dL	2.0-3.5	Calculated
A/G RATIO	1.87		0.9-2.0	Calculated



Patient Name : Mr.DHARANI RAJ V	Collected : 08/Jul/2023 09:40AM
Age/Gender : 33 Y 5 M 20 D/M	Received : 08/Jul/2023 11:43AM
UHID/MR No : CVEL.0000136847	Reported : 08/Jul/2023 12:42PM
Visit ID : CVELOPV186609	Status : Final Report
Ref Doctor : Dr.SELF	Sponsor Name : ARCOFEMI HEALTHCARE LIMITED
Emp/Auth/TPA ID : bobS41798	

DEPARTMENT OF BIOCHEMISTRY

ARCOFEMI - MEDIWHEEL - FULL BODY ANNUAL PLUS MALE - 2D ECHO - PAN INDIA - FY2324

Test Name	Result	Unit	Bio. Ref. Range	Method
-----------	--------	------	-----------------	--------

RENAL PROFILE/KIDNEY FUNCTION TEST (RFT/KFT) , SERUM

CREATININE	0.94	mg/dL	0.72 – 1.18	JAFFE METHOD
UREA	41.00	mg/dL	17-43	GLDH, Kinetic Assay
BLOOD UREA NITROGEN	19.2	mg/dL	8.0 - 23.0	Calculated
URIC ACID	6.10	mg/dL	3.5–7.2	Uricase PAP
CALCIUM	9.60	mg/dL	8.8-10.6	Arsenazo III
PHOSPHORUS, INORGANIC	3.90	mg/dL	2.5-4.5	Phosphomolybdate Complex
SODIUM	137	mmol/L	136–146	ISE (Indirect)
POTASSIUM	4.5	mmol/L	3.5–5.1	ISE (Indirect)
CHLORIDE	103	mmol/L	101–109	ISE (Indirect)



SIN No:SE04417222

This test has been performed at Apollo Health and Lifestyle Ltd - Chennai, Diagnostics Laboratory.

Patient Name : Mr.DHARANI RAJ V	Collected : 08/Jul/2023 09:40AM
Age/Gender : 33 Y 5 M 20 D/M	Received : 08/Jul/2023 11:43AM
UHID/MR No : CVEL.0000136847	Reported : 08/Jul/2023 12:42PM
Visit ID : CVELOPV186609	Status : Final Report
Ref Doctor : Dr.SELF	Sponsor Name : ARCOFEMI HEALTHCARE LIMITED
Emp/Auth/TPA ID : bobS41798	

DEPARTMENT OF BIOCHEMISTRY

ARCOFEMI - MEDIWHEEL - FULL BODY ANNUAL PLUS MALE - 2D ECHO - PAN INDIA - FY2324

Test Name	Result	Unit	Bio. Ref. Range	Method
GAMMA GLUTAMYL TRANSPEPTIDASE (GGT) , SERUM	15.00	U/L	<55	IFCC



SIN No:SE04417222

This test has been performed at Apollo Health and Lifestyle Ltd - Chennai, Diagnostics Laboratory.

Patient Name : Mr.DHARANI RAJ V	Collected : 08/Jul/2023 09:40AM
Age/Gender : 33 Y 5 M 20 D/M	Received : 08/Jul/2023 11:52AM
UHID/MR No : CVEL.0000136847	Reported : 08/Jul/2023 01:47PM
Visit ID : CVELOPV186609	Status : Final Report
Ref Doctor : Dr.SELF	Sponsor Name : ARCOFEMI HEALTHCARE LIMITED
Emp/Auth/TPA ID : bobS41798	

DEPARTMENT OF IMMUNOLOGY

ARCOFEMI - MEDIWHEEL - FULL BODY ANNUAL PLUS MALE - 2D ECHO - PAN INDIA - FY2324

Test Name	Result	Unit	Bio. Ref. Range	Method
-----------	--------	------	-----------------	--------

THYROID PROFILE TOTAL (T3, T4, TSH) , SERUM

TRI-IODOTHYRONINE (T3, TOTAL)	0.7	ng/mL	0.7-2.04	CLIA
THYROXINE (T4, TOTAL)	6.91	µg/dL	6.09-12.23	CLIA
THYROID STIMULATING HORMONE (TSH)	2.175	µIU/mL	0.34-5.60	CLIA

Comment:

Serum TSH concentrations exhibit a diurnal variation with the peak occurring during the night and the nadir occurring between 10 a.m. and 4 p.m. In primary hypothyroidism, thyroid-stimulating hormone (TSH) levels will be elevated. In primary hyperthyroidism, TSH levels will be low. Elevated or low TSH in the context of normal free thyroxine is often referred to as subclinical hypo- or hyperthyroid-ism, respectively. Physiological rise in Total T3 / T4 levels is seen in pregnancy and in patients on steroid therapy.

Recommended test for T3 and T4 is unbound fraction or free levels as it is metabolically active.

Note:

For pregnant females	Bio Ref Range for TSH in uIU/ml (As per American Thyroid Association)
First trimester	0.1 - 2.5
Second trimester	0.2 - 3.0
Third trimester	0.3 - 3.0



Patient Name : Mr.DHARANI RAJ V	Collected : 08/Jul/2023 09:40AM
Age/Gender : 33 Y 5 M 20 D/M	Received : 08/Jul/2023 12:02PM
UHID/MR No : CVEL.0000136847	Reported : 08/Jul/2023 01:24PM
Visit ID : CVELOPV186609	Status : Final Report
Ref Doctor : Dr.SELF	Sponsor Name : ARCOFEMI HEALTHCARE LIMITED
Emp/Auth/TPA ID : bobS41798	

DEPARTMENT OF CLINICAL PATHOLOGY

ARCOFEMI - MEDIWHEEL - FULL BODY ANNUAL PLUS MALE - 2D ECHO - PAN INDIA - FY2324

Test Name	Result	Unit	Bio. Ref. Range	Method
-----------	--------	------	-----------------	--------

COMPLETE URINE EXAMINATION (CUE) , URINE

PHYSICAL EXAMINATION

COLOUR	PALE YELLOW		PALE YELLOW	Visual
TRANSPARENCY	CLEAR		CLEAR	Visual
pH	5.5		5-7.5	DOUBLE INDICATOR
SP. GRAVITY	1.025		1.002-1.030	Bromothymol Blue

BIOCHEMICAL EXAMINATION

URINE PROTEIN	NEGATIVE		NEGATIVE	PROTEIN ERROR OF INDICATOR
GLUCOSE	NEGATIVE		NEGATIVE	GLUCOSE OXIDASE
URINE BILIRUBIN	NEGATIVE		NEGATIVE	AZO COUPLING REACTION
URINE KETONES (RANDOM)	NEGATIVE		NEGATIVE	SODIUM NITRO PRUSSIDE
UROBILINOGEN	NORMAL		NORMAL	MODIFIED EHRlich REACTION
BLOOD	NEGATIVE		NEGATIVE	Peroxidase
NITRITE	NEGATIVE		NEGATIVE	Diazotization
LEUCOCYTE ESTERASE	NEGATIVE		NEGATIVE	LEUCOCYTE ESTERASE

CENTRIFUGED SEDIMENT WET MOUNT AND MICROSCOPY

PUS CELLS	1-3	/hpf	0-5	Microscopy
EPITHELIAL CELLS	1-2	/hpf	<10	MICROSCOPY
RBC	NIL	/hpf	0-2	MICROSCOPY
CASTS	ABSENT		0-2 Hyaline Cast	MICROSCOPY
CRYSTALS	ABSENT		ABSENT	MICROSCOPY



SIN No:UR2143200

This test has been performed at Apollo Health and Lifestyle Ltd - Chennai, Diagnostics Laboratory.


Patient Name : Mr.DHARANI RAJ V	Collected : 08/Jul/2023 09:40AM
Age/Gender : 33 Y 5 M 20 D/M	Received : 08/Jul/2023 11:59AM
UHID/MR No : CVEL.0000136847	Reported : 08/Jul/2023 12:56PM
Visit ID : CVELOPV186609	Status : Final Report
Ref Doctor : Dr.SELF	Sponsor Name : ARCOFEMI HEALTHCARE LIMITED
Emp/Auth/TPA ID : bobS41798	

DEPARTMENT OF CLINICAL PATHOLOGY


ARCOFEMI - MEDIWHEEL - FULL BODY ANNUAL PLUS MALE - 2D ECHO - PAN INDIA - FY2324

Test Name	Result	Unit	Bio. Ref. Range	Method
URINE GLUCOSE(POST PRANDIAL)	NEGATIVE		NEGATIVE	Dipstick
URINE GLUCOSE(FASTING)	NEGATIVE		NEGATIVE	Dipstick

*** End Of Report ***



DR. R.SRIVATSAN
M.D.(Biochemistry)



Dr THILAGA
M.B.B.S, M.D(Pathology)
Consultant Pathologist



Patient Name : Mr. Dharani Raj V

Age/Gender : 33 Y/M

UHID/MR No. : CVEL.0000136847

OP Visit No : CVELOPV186609

Sample Collected on :

Reported on : 08-07-2023 16:13

LRN# : RAD2041790

Specimen :

Ref Doctor : SELF

Emp/Auth/TPA ID : bobS41798

DEPARTMENT OF RADIOLOGY

X-RAY CHEST PA

Both lung fields and hila are normal .

No obvious active pleuro-parenchymal lesion seen .

Both costophrenic and cardiophrenic angles are clear .

Both diaphragms are normal in position and contour .

Thoracic wall and soft tissues appear normal.

CONCLUSION :

No obvious abnormality seen



Dr. PASUPULETI SANTOSH KUMAR
M.B.B.S., DNB (RADIODIAGNOSIS)

Radiology

Patient Name : Mr. Dharani Raj V

Age/Gender : 33 Y/M

UHID/MR No. : CVEL.0000136847

OP Visit No : CVELOPV186609

Sample Collected on :

Reported on : 08-07-2023 14:19

LRN# : RAD2041790

Specimen :

Ref Doctor : SELF

Emp/Auth/TPA ID : bobS41798

DEPARTMENT OF RADIOLOGY

ULTRASOUND - WHOLE ABDOMEN

Liver appears normal in size (14.6 cms) and echotexture. No focal lesion is seen. No dilatation of the intrahepatic biliary radicals.

Gall bladder is well distended. No evidence of calculus. Wall thickness appears normal. No evidence of periGB collection. No evidence of focal lesion is seen. PV and CBD normal.

Spleen appears normal (8.7 cms). No focal lesion seen. Splenic vein appears normal.

Pancreas appears normal in echopattern. No focal/mass lesion/calcification.

No evidence of peripancreatic free fluid or collection. Pancreatic duct appears normal.

Both the kidneys appear normal in size, shape and echopattern. Cortical thickness and CM differentiation are maintained. No calculus / hydronephrosis seen on either side.

Right kidney - 10.4 x 4.3 cms. **Left kidney** - 9.8 x 5.1 cms.

Urinary Bladder is well distended and appears normal. No evidence of any wall thickening or abnormality. No evidence of any intrinsic or extrinsic bladder abnormality detected.

Prostate is normal in size 3.3 x 2.9 x 3.2 cms (Vol 17.2 ml) and echo texture.

IMPRESSION:- * NORMAL STUDY.

(The sonography findings should always be considered in correlation with the clinical and other investigation finding where applicable.) It is only a professional opinion, Not valid for medico legal purpose.



Dr. PASUPULETI SANTOSH KUMAR
M.B.B.S., DNB (RADIODIAGNOSIS)

Radiology

Name: Mr. Dharani Raj V
Age/Gender: 33 Y/M
Address: CHENNAI
Location: CHENNAI, TAMIL NADU
Doctor:
Department: GENERAL
Rate Plan: VELACHERY_03122022
Sponsor: ARCOFEMI HEALTHCARE LIMITED
Consulting Doctor: Dr. YASODHA KUMARA REDDY MOKKALA

MR No: CVEL.0000136847
Visit ID: CVELOPV186609
Visit Date: 08-07-2023 09:31
Discharge Date:
Referred By: SELF

HT-CHIEF COMPLAINTS AND PRESENT KNOWN ILLNESS

SYSTEMIC REVIEW

HT-HISTORY

PHYSICAL EXAMINATION

SYSTEMIC EXAMINATION

IMPRESSION

RECOMMENDATION

Doctor's Signature

Name: Mr. Dharani Raj V
Age/Gender: 33 Y/M
Address: CHENNAI
Location: CHENNAI, TAMIL NADU
Doctor:
Department: GENERAL
Rate Plan: VELACHERY_03122022
Sponsor: ARCOFEMI HEALTHCARE LIMITED
Consulting Doctor: Dr. YASODHA KUMARA REDDY MOKKALA

MR No: CVEL.0000136847
Visit ID: CVELOPV186609
Visit Date: 08-07-2023 09:31
Discharge Date:
Referred By: SELF

HT-CHIEF COMPLAINTS AND PRESENT KNOWN ILLNESS

SYSTEMIC REVIEW

HT-HISTORY

PHYSICAL EXAMINATION

SYSTEMIC EXAMINATION

IMPRESSION

RECOMMENDATION

Doctor's Signature

Name: Mr. Dharani Raj V
Age/Gender: 33 Y/M
Address: CHENNAI
Location: CHENNAI, TAMIL NADU
Doctor:
Department: GENERAL
Rate Plan: VELACHERY_03122022
Sponsor: ARCOFEMI HEALTHCARE LIMITED
Consulting Doctor: Dr. YASODHA KUMARA REDDY MOKKALA

MR No: CVEL.0000136847
Visit ID: CVELOPV186609
Visit Date: 08-07-2023 09:31
Discharge Date:
Referred By: SELF

HT-CHIEF COMPLAINTS AND PRESENT KNOWN ILLNESS

SYSTEMIC REVIEW

HT-HISTORY

PHYSICAL EXAMINATION

SYSTEMIC EXAMINATION

IMPRESSION

RECOMMENDATION

Doctor's Signature

Name: Mr. Dharani Raj V
Age/Gender: 33 Y/M
Address: CHENNAI
Location: CHENNAI, TAMIL NADU
Doctor:
Department: GENERAL
Rate Plan: VELACHERY_03122022
Sponsor: ARCOFEMI HEALTHCARE LIMITED
Consulting Doctor: Dr. YASODHA KUMARA REDDY MOKKALA

MR No: CVEL.0000136847
Visit ID: CVELOPV186609
Visit Date: 08-07-2023 09:31
Discharge Date:
Referred By: SELF

HT-CHIEF COMPLAINTS AND PRESENT KNOWN ILLNESS

SYSTEMIC REVIEW

HT-HISTORY

PHYSICAL EXAMINATION

SYSTEMIC EXAMINATION

IMPRESSION

RECOMMENDATION

Doctor's Signature

Established Patient: No

Established Patient: No

Established Patient: No

Established Patient: No

Measurement Results
 QRS : 98 ms
 QT/QTcB : 408 / 384 ms
 PR : (140) ms
 P : (88) ms
 RR/PP : 1130 / 1130 ms
 P/QRS/T : / 35/ 25 degrees
 QTd/QTcBd : 28 / 26 ms
 Sokolow : 1.6 mV
 NK : ?



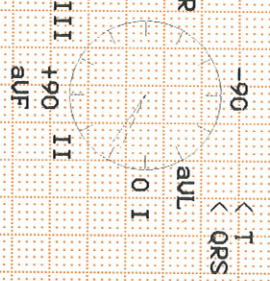

Interpretation:

Unconfirmed report.



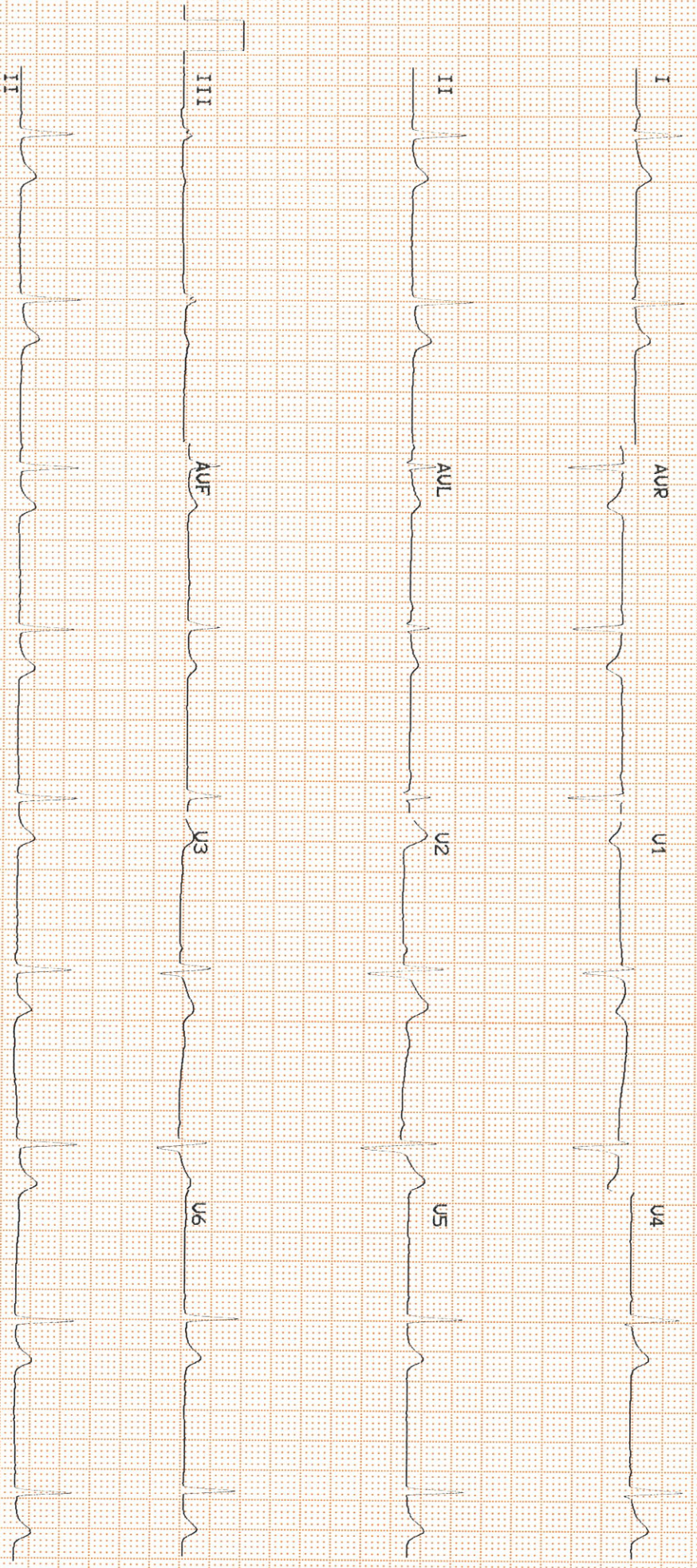

Date: 08/07/23

Ref. by:

Name: Dharani Ray
Consultant:

Age: 33y Sex: M/F
UHID: 136849

ALLERGIES :

Chief Complaints:

Pain Score : _____ Location : _____ Character : _____

Echoing in ear after
listening to songs.

Past History :

Nutritional assessment :

Build :

Social History : Smoking Ethanol Tobacco

Clinical Examination :

BLE Throat ok.

Nose
Throat / NAD

NOSE



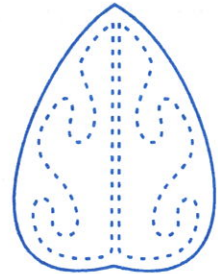

THROAT



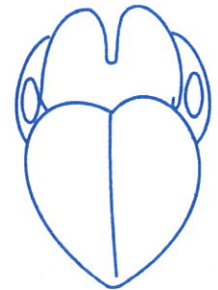

LARYNX



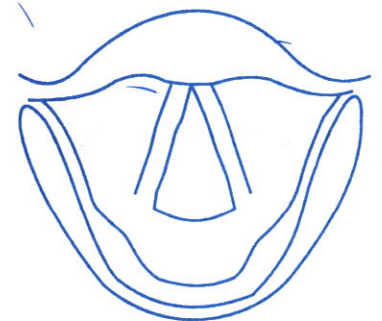

R



L



Name: <u>Mr. Dharamraj V</u>	Date: <u>08/07/2023</u>
Age: <u>33 yrs</u>	UHID No. <u>136847</u>
Sex: <input checked="" type="checkbox"/> Male <input type="checkbox"/> Female	

OPHTHAL FITNESS CERTIFICATE

	RE	LE
DV-UCVA :	<u>6/6</u>	<u>6/6</u>
DV-BCVA :		
NEAR VISION :	<u>N6</u>	<u>N6</u>
ANTERIOR SEGMENT :		
IOP :		
FIELDS OF VISION :		
EOM :		
COLOUR VISION :	<u>Normal</u>	<u>Normal</u>
FUNDUS :		
IMPRESSION :		
ADVICE :	<u>fit for work / R/A - 1 month</u>	

136847

37

Dear Dharani raj,

Please find the confirmation for following request.

Booking Date :06-07-2023
Package Name :Arcofemi MediWheel Full Body Annual Plus Male 2D ECHO
(Metro)
Name of Diagnostic/Hospital :Apollo Clinic - Velachary
Address of Diagnostic/Hospital :Apollo Clinic, Plot no:46, 7th street, Near Vijayanagar bus stand,
Tansi nagar, Velachery -600042
Contact Details :044 -22435370/7358392827
City :Chennai
State :Tamil Nadu
Pincode :600042
Appointment Date :08-07-2023
Confirmation Status :Confirmed
Preferred Time :8:00am-8:30am
Comment :APPOINTMENT TIME 9:00AM

Instructions to undergo Health Check:

1. Please ensure you are on complete fasting for 10-To-12-Hours prior to check.
2. During fasting time do not take any kind of medication, alcohol, cigarettes, tobacco or any other liquids (except Water) in the morning.
3. Bring urine sample in a container if possible (containers are available at the Health Check centre).
4. Please bring all your medical prescriptions and previous health medical records with you.
5. Kindly inform the health check reception in case if you have a history of diabetes and cardiac problems.

For Women:

1. Pregnant Women or those suspecting are advised not to undergo any X-Ray test.
2. It is advisable not to undergo any Health Check during menstrual cycle.

Request you to reach half an hour before the scheduled time.

In case of further assistance, Please reach out to Team Mediwheel.



இந்திய அரசாங்கம்

Government of India



தரணிராஜ் வெங்கடாசலம்
Dharaniraj Venkatachalam

பிறந்தவருடம் / Year of Birth : 1990
ஆண்பால் / Male



7444 3515 4489

ஆதார் - சாதாரண மனிதனின் அதிகாரம்

Patient Name : Mr. Dharani Raj V Age : 33 Y/M
UHID : CVEL.0000136847 OP Visit No : CVELOPV186609
Conducted By: : Dr. SHANMUGA SUNDARAM D Conducted Date : 08-07-2023 15:17
Referred By : SELF

2D-ECHO WITH COLOUR DOPPLER

Dimensions:

Ao (ed)	3.0 CM
LA (es)	2.9 CM
LVID (ed)	4.7 CM
LVID (es)	3.0 CM
IVS (Ed)	0.8 CM
LVPW (Ed)	1.0 CM
EF	64.00%
%FD	35.00%
MITRAL VALVE :	NORMAL
AML	NORMAL
PML	NORMAL
AORTIC VALVE	NORMAL
TRICUSPID VALVE	NORMAL
RIGHT VENTRICLE	NORMAL
INTER ATRIAL SEPTUM	INTACT
INTER VENTRICULAR SEPTUM	INTACT
AORTA	NORMAL
RIGHT ATRIUM	NORMAL
LEFT ATRIUM	NORMAL
Pulmonary Valve	NORMAL
PERICARDIUM	NORMAL
LEFT VENTRICLE:	

Patient Name : Mr. Dharani Raj V Age : 33 Y/M
UHID : CVEL.0000136847 OP Visit No : CVELOPV186609
Conducted By: : Dr. SHANMUGA SUNDARAM D Conducted Date : 08-07-2023 15:17
Referred By : SELF

NO REGIONAL WALL MOTION ABNORMALITY

Doppler studies

AV max 0.9 m/s; PG 3.6 mmHg;

PV max 0.8 m/s; PG 3.1 mmHg;

MV E 0.7 m/s; MV A 0.4 m/s;

TV E 1.8 m/s; TV A 11.1 m/s.

Impression;

*NO REGIONAL WALL MOTION ABNORMALITY;

*NORMAL LEFT VENTRICULAR IN SIZE AND SYSTOLIC FUNCTION;

* NO PERICARDIAL EFFUSION/PULMONARY ARTERY HYPERTENSION;



DR SHANMUGA SUNDARAM

Patient Name : Mr. Dharani Raj V Age : 33 Y/M
UHID : CVEL.0000136847 OP Visit No : CVELOPV186609
Conducted By: : Dr. SHANMUGA SUNDARAM D Conducted Date : 08-07-2023 15:17
Referred By : SELF

CONSULTANT CARDIOLOGIST