


 भारतीय विशिष्ट पहचान प्राधिकरण  
 Unique Identification Authority of India
 

पता: S/O: राजेश, हाउस नं. 536/225,  
 मदेयगंज, निराला नगर, लखनऊ, उत्तर प्रदेश,  
 226020  
 Address: S/O: Rajesh, House No. 536/225,  
 Madeyganj, Nirala Nagar, Lucknow, Uttar  
 Pradesh, 226020

Print Date: 30/04/2021



**7611 2087 0044**

 1947
  help@uidai.gov.in
  www.uidai.gov.in

श्री अरुण, श्री पहचान  
 7611 2087 0044




Issue Date: 11/01/2014  
 पंथ / MALE  
 जन्म तिथि / DOB : 08/03/1992  
 Prince  
 पंथ

Government of India  
 भारत सरकार

Age / Gender: 28/Male  
 Patient ID: CALI0041732122  
 Patient Name: Mr.PRINCE

Date and Time: 21st Jul 21 11:48 AM



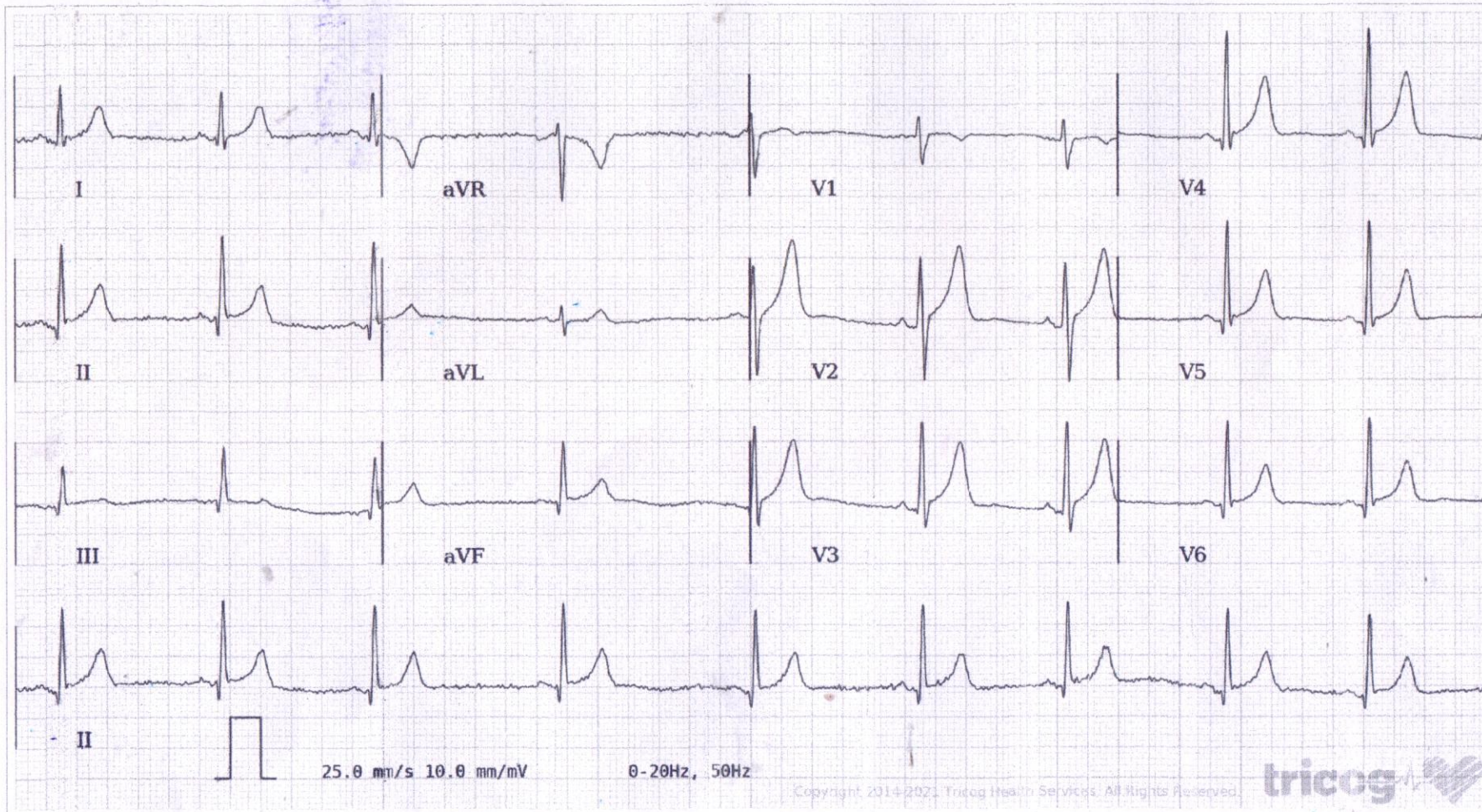

AR: 57 bpm VR: 57 bpm QRSD: 88 ms QT: 388 ms QTc: 377 ms PRI: 122 ms P-R-T: 15° 61° 39°

**Sinus Bradycardia, with Sinus Arrhythmia, Early Repolarization Pattern. This is a normal variant for Healthy Individuals. Hyperacute T waves in leads V2, V3. Please correlate clinically.**

AUTHORIZED BY

Dr. Charit  
 MD, DM: Cardiology

REPORTED BY

Dr Sadath Uzma

Disclaimer: Analysis in this report is based on ECG alone and should only be used as an adjunct to clinical history, symptoms and results of other invasive and non-invasive tests and must be interpreted by a qualified physician.

63382

72392