



# MURUGAN HOSPITALS

## HEALING HANDS



### SCAN REPORT

NAME	: MR.GEETHA RAJA	PATIENT ID	: MH20230043369
AGE/SEX	: 59 Years / MALE	IP / OP NO	: OP21039967
CONSULTANT	: DR.ARUN PRAKASH	DATE	: 24/01/2023

### ULTRA SOUND SCAN OF ABDOMEN

**LIVER:** Normal in size and normal in echotexture. No focal lesions are seen. No dilatation of intra-hepatic biliary radicals present. Hepatic veins and IVC appear normal. Portal vein is normal in caliber. Common bile duct is normal in caliber.

**GALL BLADDER:** Normal in size and wall thickness. No evidence of any calculus or mass present. No evidence of pericholecystic collections.

**PANCREAS:** Normal in size and echotexture. No focal lesions are seen. No evidence of calculi or calcifications. No evidence of pancreatic duct dilation.

**PARA AORTIC AREAS:** Aorta and IVC appear normal. No evidence of para aortic lymphadenopathy.

**SPLEEN:** Normal in size and measures-8.4 cm. Normal in echotexture. No evidence of focal lesions.

**RIGHT KIDNEY:** Measures 9.7 x 3.9 cm and is normal in size and echotexture. Cortico medullary differentiation is well maintained. There is no hydronephrosis or mass.

**LEFT KIDNEY:** Measures 10.0 x 4.7 cm and is normal in size and echotexture. Cortico medullary differentiation is well maintained. There is no calculus or hydronephrosis or mass.



**URINARY BLADDER:** Normal in size, contour and wall thickness. There is no evidence of calculus or mass. No vesical diverticulum present.

**UTERUS AND OVARIES :** Normal in size and measures- 6.4 x 3.2 cm echotexture. ET- thin , Bilateral ovaries atrophic.

No ascites present. No retroperitoneal lymphadenopathy present.

**IMPRESSION:**

***No significant abnormality detected in the visualized abdominal organs.***



**DR.SARAVANAN, MDRD.,**

**CONSULTANT RADIOLOGIST.,**



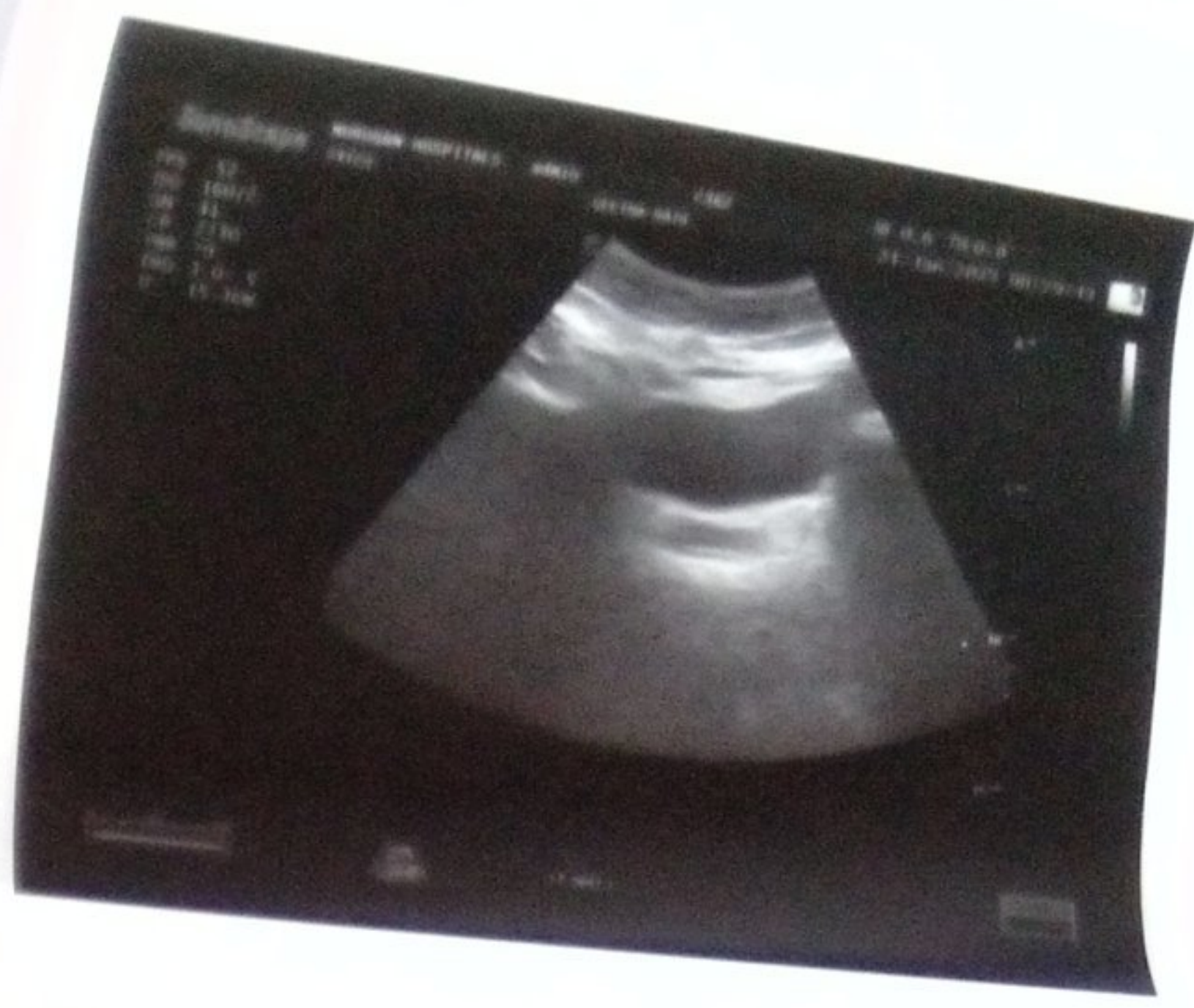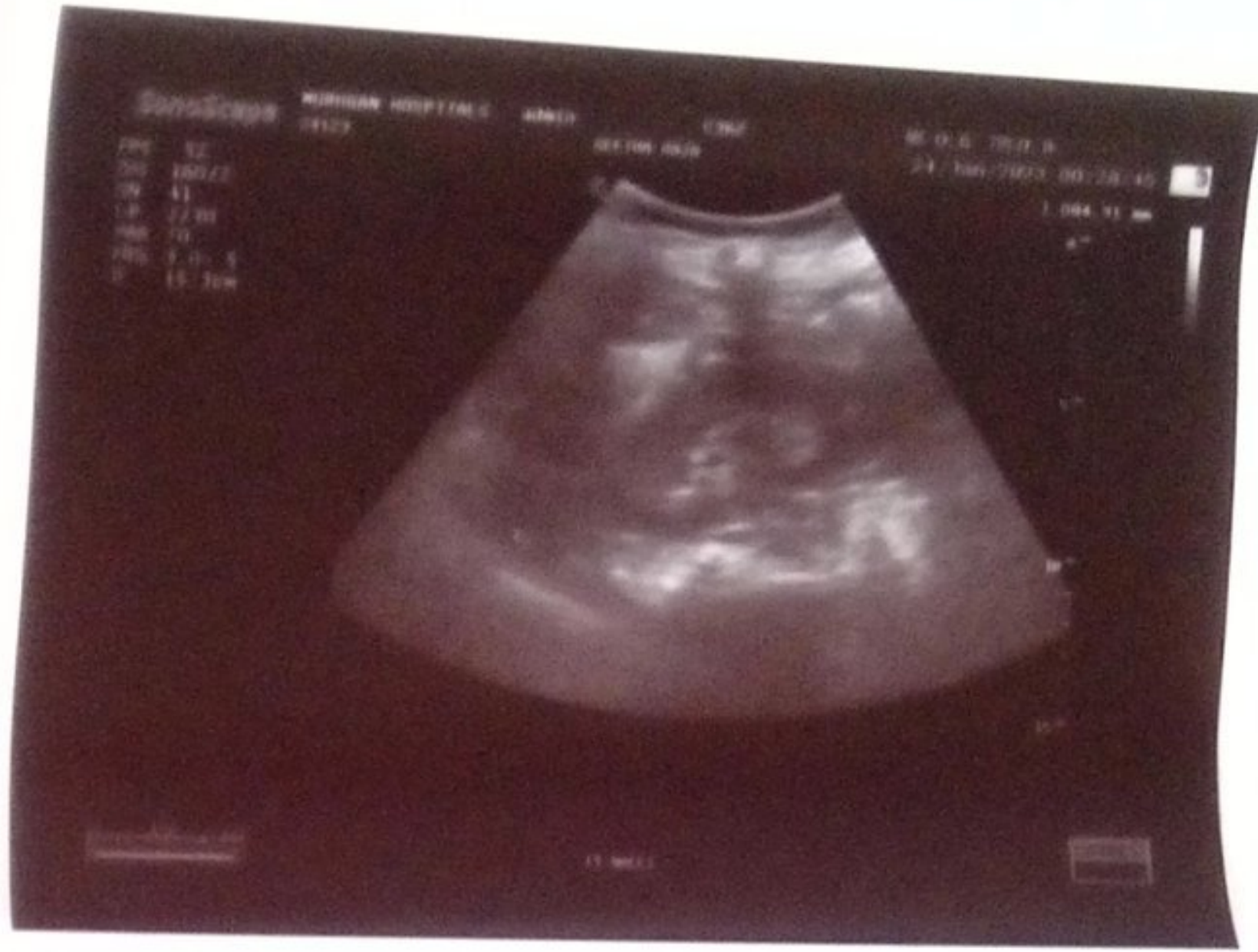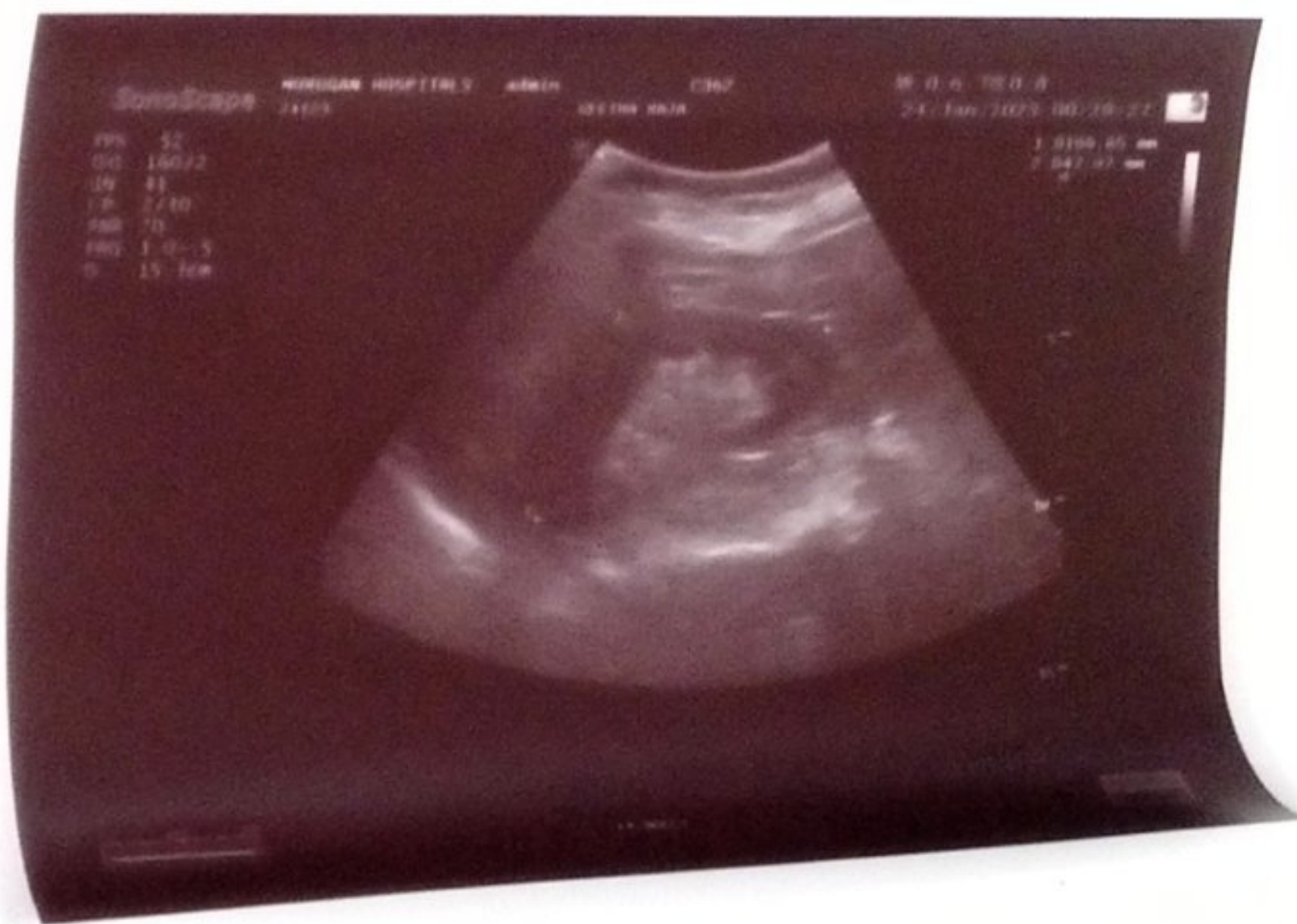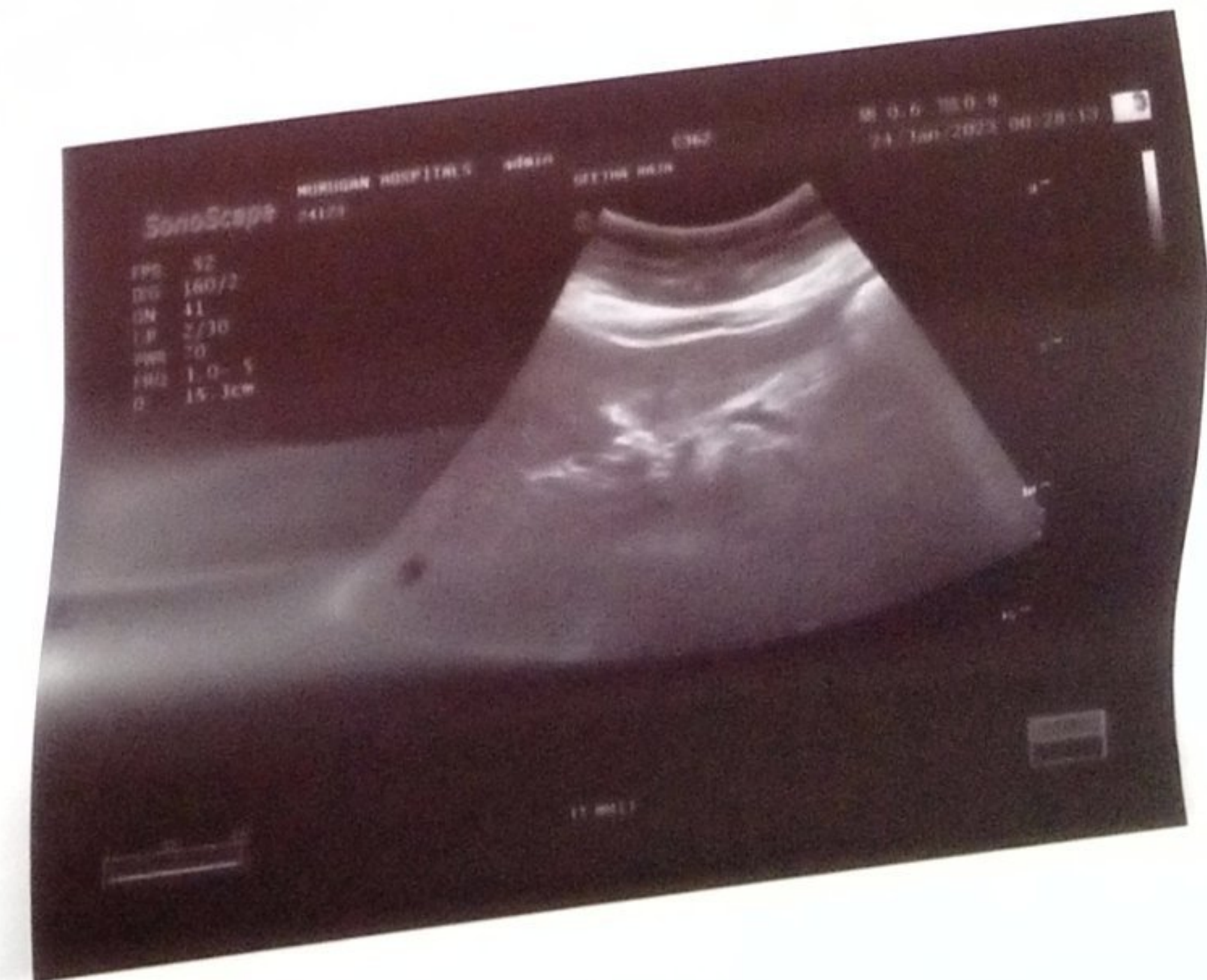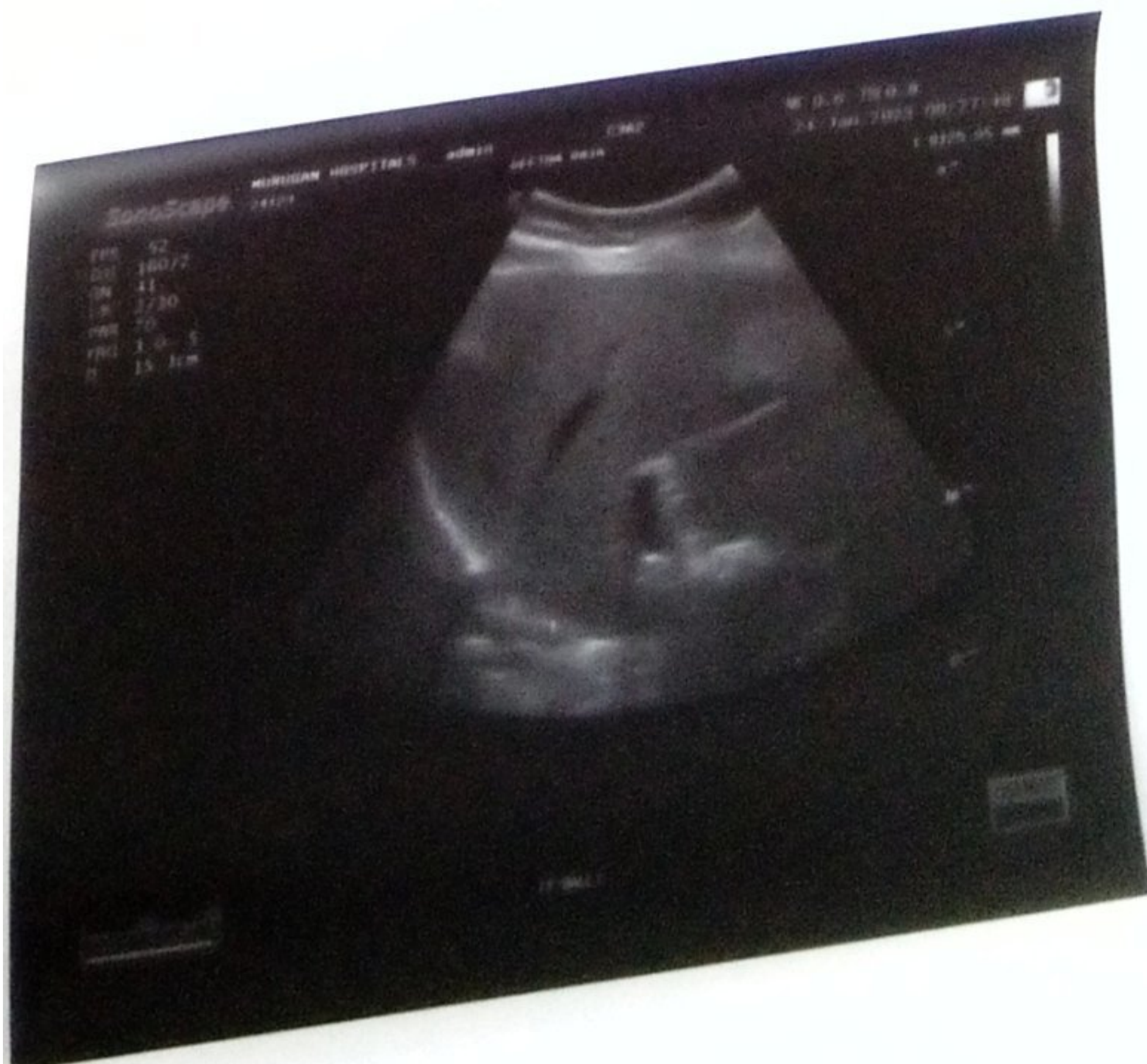

low  
PII  
DRT  
ENT ID  
NO  
3  
2  
S  
nnai  
rugar  
in  
60  
W





# MURUGAN HOSPITALS

HEALING HANDS



## ECHO CARDIOGRAM REPORT

NAME : MRS. GEETHA RAJA PATIENT ID : MH20230043369  
 AGE/SEX : 59 Years / FEMALE IP / OP NO : OP21039967  
 CONSULTANT : DR. ARUN PRAKASH DATE : 24/01/2023

### 2D PLAX (mm)

RV - 22 mm

AO - 30 mm

LA - 28 mm

### M-Mode (mm)

IVS - 06 mm

PW - 08 mm

LVD - 35 mm

LVS - 23 mm

EF - 68 %

FS - 38 %

### COLOR DOPPLER

Normal

### DOPPLER (m/sec)

MITRAL E - 0.7 m/s

MITRAL A - 0.6 m/s

PULMONARY - 1.0 m/s

AORTIC - 1.1 m/s

TRICUSPID - 0.3 m/s

### IMPRESSION:

No RWMA

Normal LV Systolic function

Grade I left ventricular diastolic dysfunction

Normal RV function

No pulmonary hypertension

No pericardial effusion

No clot/ Vegetation.



DR. SIDHARTHAN MD.DM.,  
CONSULTANT CARDIOLOGIST

Healing Hearts and Lives

264/125, Kilpauk Garden Road, Kilpauk, Chennai - 600 010.

Phone : +91 44 4644 8989 / 75500 53335 | Email : muruganhosp@gmail.com

Website : www.muruganhospitals.in



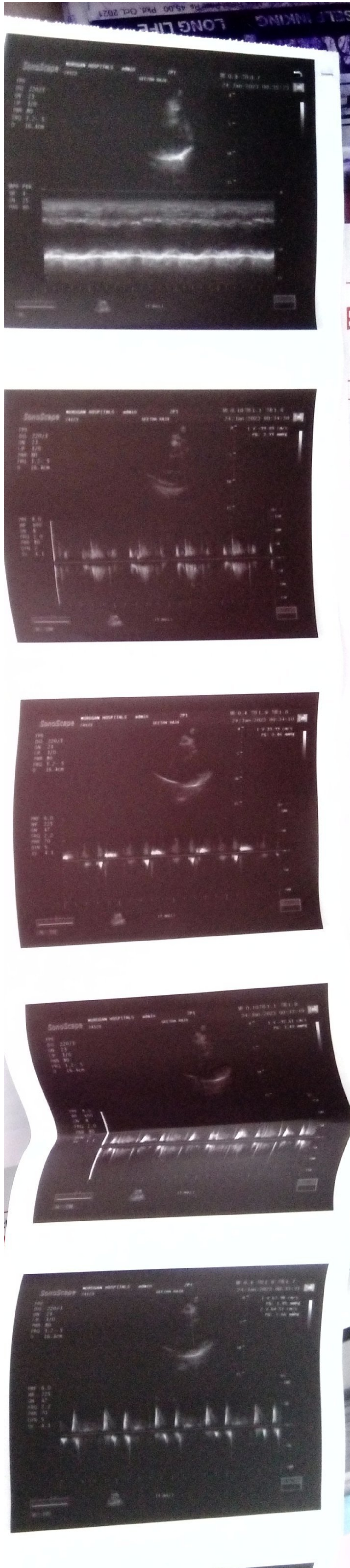



ID : 2301240001  
Name: MRS GEETHA RAJA  
Sex : Female  
Divisions:

DateTime: 2023-01-24 10:06  
Age : 59  
BP : 120 80 mmHg  
Bed No. :

PatientID: 153 cm  
Height : 65 kg  
Weight :  
Hospital No. :  
Minnesota Code  
4-5-0(11)  
5-4-0(V5)

Hospital: MURUGAN HOSPITAL  
Diagnosis Info  
800: Sinus Rhythm  
611: Flat T(V5)

HR : 97 bpm  
P Dur PR int 86 140ms  
QRS Dur : 94 ms  
QT QTC int 359 451 ms  
P-QRS-T axis 59 71 47°

RV5 SV1 amp 1.130 0.647mV  
RV5+SV1 amp 1.777mV  
RV6 SV2 amp 1.141 0.978mV

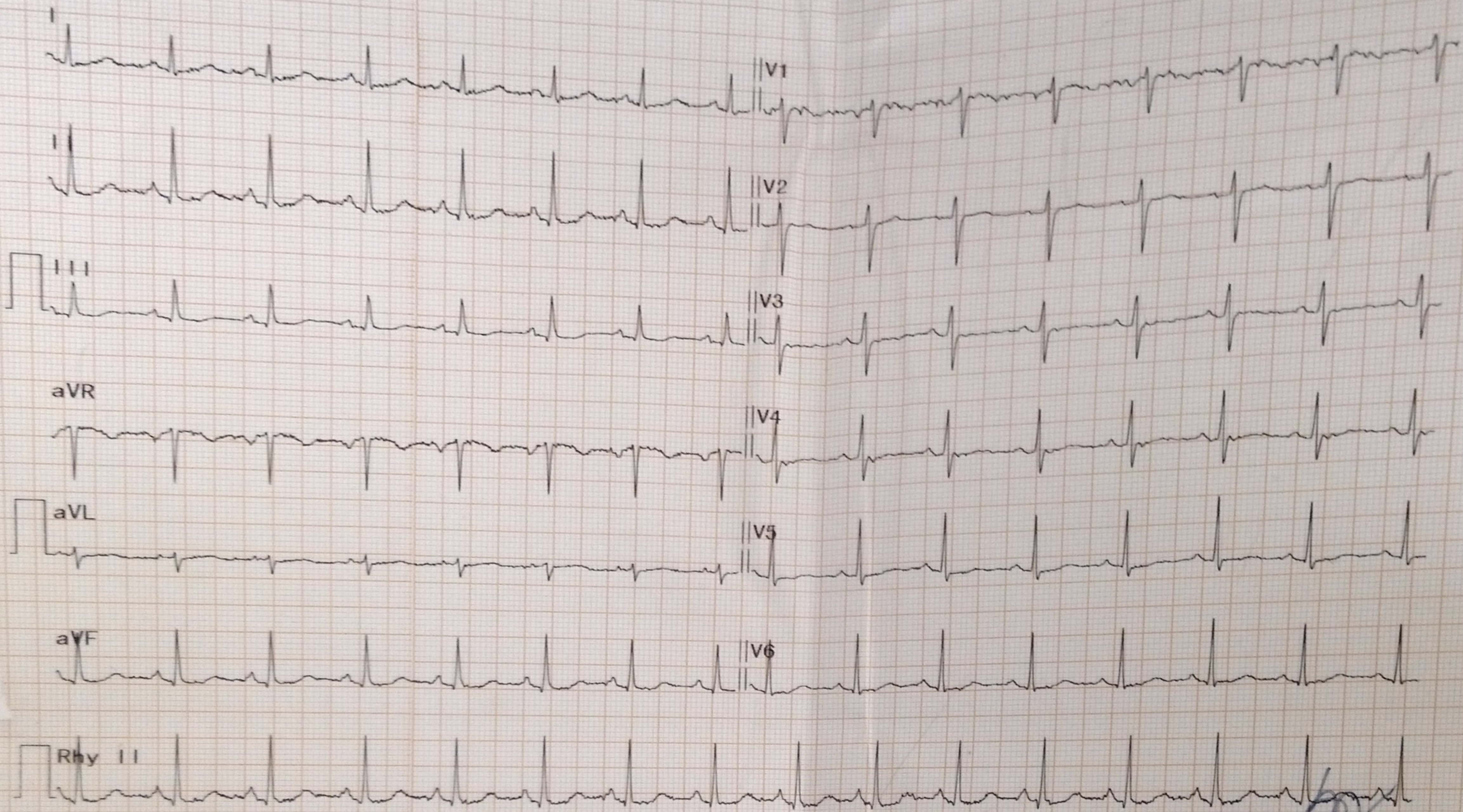

*Handwritten signature*

Diagnosis for reference. ask your doctor to confirm  
AUTO PRINT 6X2+1R, 97bpm 10 mm/mV 0.50Hz-45Hz AC 50Hz 25 mm/sec

Confirmed By: **SIDHARTHAN MD, DM**  
Consultant Cardiologist  
Reg. No.: 62979





# MURUGAN HOSPITALS

HEALING HANDS

## PRESCRIPTION

Name : Mrs. GEETHA RAJA  
 UHID : MH20230043369  
 Phone No. : 8939667877  
 Consultant : Dr. Vinod.B

Reg. No. : OP21039967  
 Reg. Date / Time : 24/01/2023-08:17  
 Age / Gender : 59 Yrs 10 Mns / Female

B.P.

Wt

Temp

PR

SPO2

700 - Acute ear pain  
 - No general ear complaints

O/E Ear

None

gummat

redness

dry

clarity

RAAS

NIC

Ear

healed &

at necessity.

264/125, Kilpauk Garden Road, Kilpauk, Chennai - 600 010.

☎ : +91 44 4644 8989 / 75500 53335 email : muruganhosp@gmail.com

Website : www.muruganhospitals.in





# MURUGAN HOSPITALS

HEALING HANDS



## LAB REPORT

Patient Name : Mrs. GEETHA RAJA  
Age / Gender : 59-Years / Female  
UHID ID : MH20230043369  
Doctor Name : Dr. ARUN PRAKASH

OP Report No. : INVA2108564  
Bill No. : INV2207138  
Sample Date : 24/01/2023 - 08:30 AM  
Report Date : 24/01/2023 - 03:18 PM

Test Name	Result	Units	Reference Interval
<b>HAEMATOLOGY</b>			
<b>Complete Blood Cell Count(CBC)</b>			
HAEMOGLOBIN	12.9	gms/dl	male :13.0 - 17.0 female :12.0 - 15.0
PACKED CELL VOLUME	41.0	%	male : 40 - 50 female : 36 - 46
RBC COUNT	4.78	millions cells/cu.mm	female: 3.8 - 4.8 male : 4.5 - 5.5
TOTAL WBC	7,600	Cells/Cumm	4,000 - 11,000
<b>Differential Count</b>			
NEUTROPHILS	<u>76</u>	%	40 - 65
LYMPHOCYTES	<u>20</u>	%	30-50
EOSINOPHILS	04	%	01-06
MONOCYTES	<u>00</u>	%	1-10
BASOPHILS	00	%	0-2
ESR 60 MTS	12	mm	5 - 20
PLATELET COUNT	2.00	Lakhs/cumm	1.5 - 4.5
MCV	85.8	fL	76 - 96
MCH	<u>26.9</u>	pg	27 - 32
MCHC	31.4	gms/dl	30 - 36

INTERPRETATION: Test done on automated three part cell counter, all abnormal results are reviewed and confirmed microscopically.

**BLOOD GROUPING & RH TYPING** " B " POSITIVE

**Healing Hearts and Lives**

264/125, Kilpauk Garden Road, Kilpauk, Chennai - 600 010.  
Phone : +91 44 4644 8989 / 75500 53335 | Email : muruganhosp@gmail.com  
Website : www.muruganhospitals.in





# MURUGAN HOSPITALS

HEALING HANDS



## LAB REPORT

Patient Name : Mrs. GEETHA RAJA  
Age / Gender : 59-Years / Female  
UHID ID : MH20230043369  
Doctor Name : Dr. ARUN PRAKASH

OP Report No. : INVA2108564  
Bill No. : INV2207138  
Sample Date : 24/01/2023 - 08:30 AM  
Report Date : 24/01/2023 - 03:18 PM

Test Name	Result	Units	Reference Interval
<b>BIO CHEMISTRY</b>			
BLOOD SUGAR FASTING	<u>121</u>	mgs/dl	70-110
BLOOD SUGAR POST PRANDIAL	<u>184</u>	mgs/dl	80- 160
SERUM CREATININE	0.8	mg/dl	0.6-1.4
SERUM URIC ACID	4.5	mg/dl	male 3.1-7.0 , female 2.5-5.6
<b>LIPID PROFILE</b>			
TOTALCHOLESTEROL	178	mg/dl	< 200
TRIGLYCERIDE	78	mg/dl	< 150
HDL	49	mg/dl	35 - 80
VLDL	16	mg/dl	2 to 30
LDL	113	mg/dl	<130
CHOLESTEROL/ HDL RATIO	3.6	mg/dl	

**Healing Hearts and Lives**

264/125, Kilpauk Garden Road, Kilpauk, Chennai - 600 010.  
Phone : +91 44 4644 8989 / 75500 53335 | Email : muruganhosp@gmail.com  
Website : www.muruganhospitals.in





# MURUGAN HOSPITALS

HEALING HANDS



## LAB REPORT

Patient Name : Mrs. GEETHA RAJA  
 Age / Gender : 59-Years / Female  
 UHID ID : MH20230043369  
 Doctor Name : Dr. ARUN PRAKASH

OP Report No. : INVA2108564  
 Bill No. : INV2207138  
 Sample Date : 24/01/2023 - 08:30 AM  
 Report Date : 24/01/2023 - 03:18 PM

Test Name	Result	Units	Reference Interval
<b>LIVER FUNCTION TEST</b>			
BILLIRUBIN(TOTAL)	0.7	mg/dl	0.0 -1.0
BILLIRUBIN(DIRECT)	0.2	mg/dl	0.1- 0.30
BILLIRUBIN(INDIRECT)	0.5	mg/dl	0.2-0.8
SGOT	17	IU/L	0-38
SGPT	15	IU/L	0.0-40
ALKALINE PHOSPHATASE	86	IU/L	40-140
			4-6Years 93-309
			13-15Years 74-390
TOTAL PROTEIN	7.2	gm/dl	6.6-8.7
ALBUMIN	4.0	gm/dl	3.5 - 5.5
GLOBULIN	3.2	gm/dl	2.0-3.5
AG RATIO	1.2		
BLOOD UREA NITROGEN	10.5	mg/dl	7-21
HBA1C	6.7	%	normal: <6.0 good control: 6.1-7.0 fair control: 7.1- 8.0 poor control:8.1 -10.0 unsatisfactory: >10.0

Healing Hearts and Lives

264/125, Kilpauk Garden Road, Kilpauk, Chennai - 600 010.  
 Phone : +91 44 4644 8989 / 75500 53335 | Email : muruganhosp@gmail.com  
 Website : www.muruganhospitals.in





# MURUGAN HOSPITALS

HEALING HANDS



## LAB REPORT

Patient Name : Mrs. GEETHA RAJA  
 Age / Gender : 59-Years / Female  
 UHID ID : MH20230043369  
 Doctor Name : Dr. ARUN PRAKASH

OP Report No. : INVA2108564  
 Bill No. : INV2207138  
 Sample Date : 24/01/2023 - 08:30 AM  
 Report Date : 24/01/2023 - 03:18 PM

Test Name	Result	Units	Reference Interval
-----------	--------	-------	--------------------

### CLINICAL PATHOLOGY

URINE SUGAR (F)	Nil		
URINE SUGAR (PP)	Nil		
URINE ROUTINE			
COLOUR	Straw yellow		
APPEARANCE	Clear		
REACTION	Acidic		
SUGAR	Nil		
ALBUMIN	Nil		
DEPOSITES			
PUS CELLS	3 - 5	/ HPF	
EPI CELLS	2 - 3	/ HPF	
RBC COUNT	Nil	/ HPF	
CAST	Nil		
CRYSTALS	Nil		
OTHERS	Nil		

### ENDOCRINOLOGY

T3	0.864	ng/ml	0.52-1.85
T4	7.928	ug/dl	5.0 -13.0 ug/dl
TSH	3.519	uIU/ml	0.39 - 6.16 uiu/ml

Healing Hearts and Lives

264/125, Kilpauk Garden Road, Kilpauk, Chennai - 600 010.  
 Phone : +91 44 4644 8989 / 75500 53335 | Email : muruganhosp@gmail.com  
 Website : www.muruganhospitals.in





# MURUGAN HOSPITALS

HEALING HANDS



## LAB REPORT

Patient Name : Mrs. GEETHA RAJA  
Age / Gender : 59-Years / Female  
UHID ID : MH20230043369  
Doctor Name : Dr. ARUN PRAKASH

OP Report No. : INVA2108564  
Bill No. : INV2207138  
Sample Date : 24/01/2023 - 08:30 AM  
Report Date : 24/01/2023 - 03:18 PM

Test Name	Result	Units	Reference Interval
-----------	--------	-------	--------------------

MALATHI  
Verified by

\*\*\* End of Report \*\*\*



**PAVITHRA**  
Pathologist  
Reg. No.: 78258



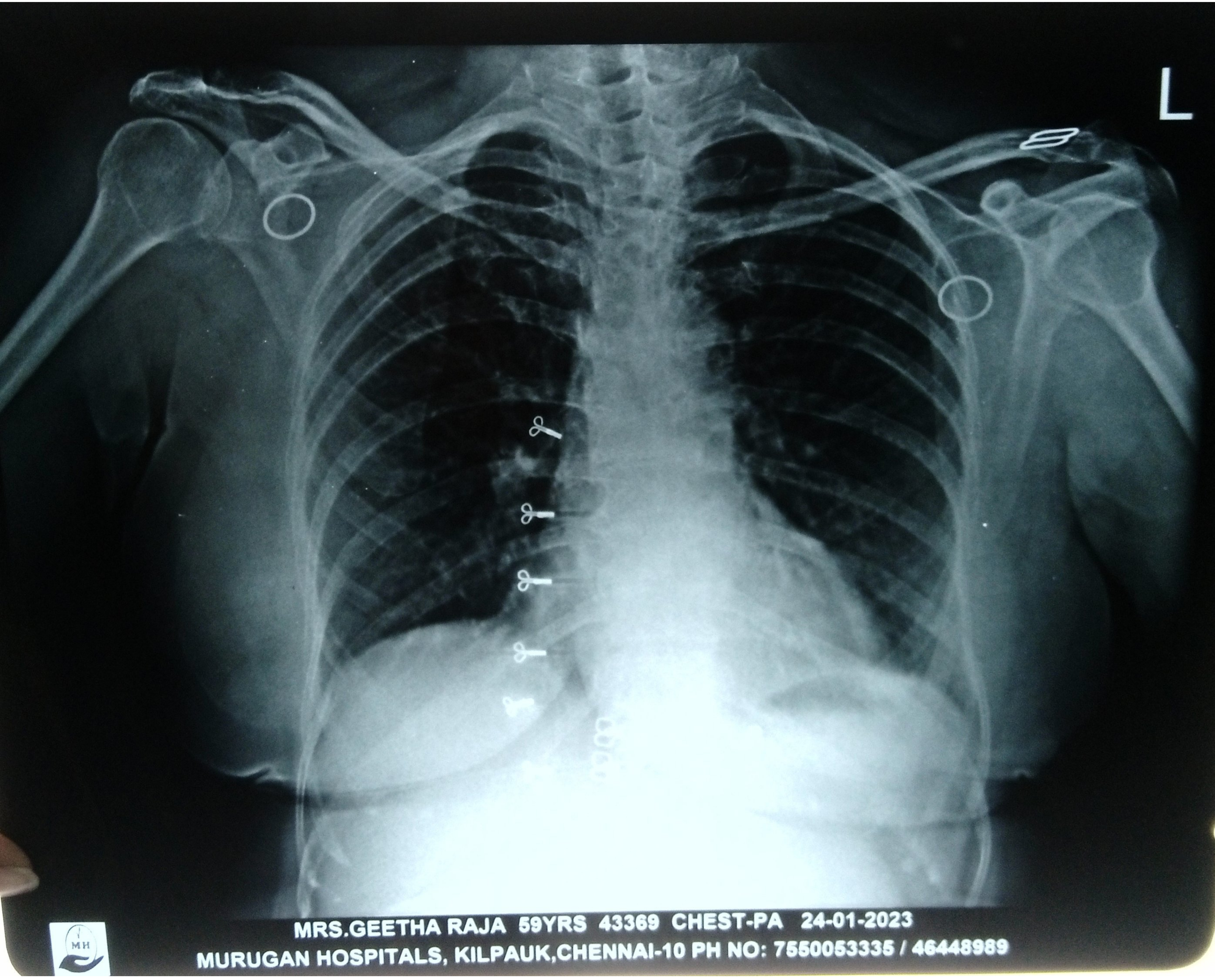





# MURUGAN HOSPITALS

HEALING HANDS

**NAME : MR. GEETHA RAJA**  
**AGE /GENDER:59YRS/ FEMALE**  
**CONSULTANT: DR.ARUNPRAKASH**

**UHID : MH20220043369**  
**IP/OP : OP**  
**DATE : 24.01.2023**

## X-RAY CHEST (PA VIEW)

- The cardio thoracic ratio is normal
- The heart size and configuration are within normal limits
- The aortic arch is normal
- The lung fields show normal broncho- Vascular markings
- Both the pulmonary hila are normal in size
- The costophrenic and cardiophrenic recesses and the domes of diaphragm are normal
- The bones and soft tissues of the chest wall show no abnormality

## **IMPRESSION:**

Normal Study

