## **Chandan Diagnostic**



Age / Gender: 35/Female Date and Time: 14th Sep 24 9:12 AM

Patient ID: CHL20207112425





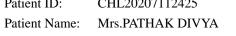

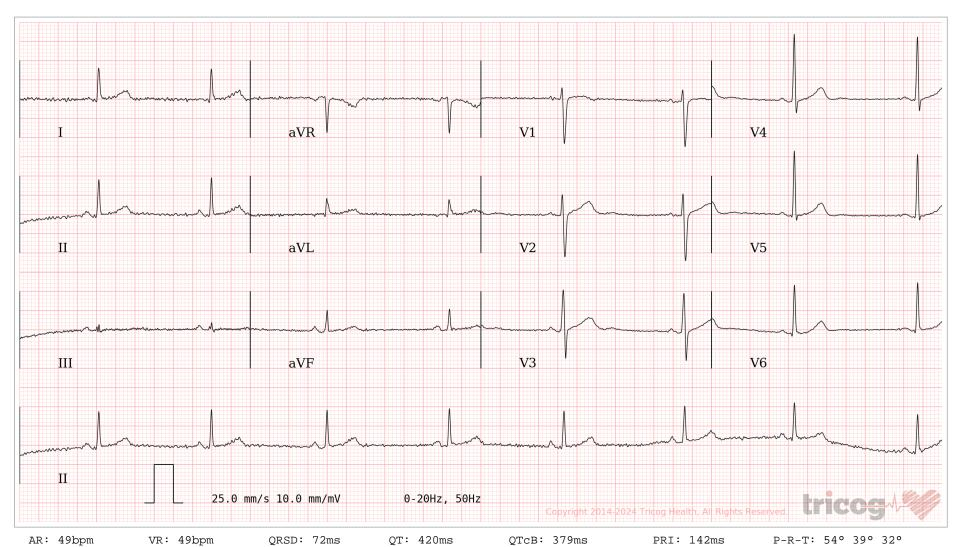

Abnormal: Sinus Bradycardia. Please correlate clinically.

AUTHORIZED BY

REPORTED BY



Dr. Charit MD, DM: Cardiology Dr. Prema S Shettar

63382

Disclaimer: Analysis in this report is based on ECG alone and should only be used as an adjunct to clinical history, symptoms and results of other invasive and non-invasive tests and must be interpreted by a qualified physician.