

| | | | |
|----------------|----------------------|---------|-------------------|
| Patient's name | : JAYSHREE A JETAWAT | Age/Sex | : 55 Years/Female |
| Referred by | : Self | Reg. No | : 3291 |
| Date | : 29/07/2021 | Mobile | : 9427954255 |
| Patient's Id | : JJ38 | Ref ID. | : |

Fitness Certificate

GENERAL EXAMINATION

Height (cms) : 160

Weight (kgs) : 80.5

Blood Pressure : 110/70 mmHg

Pulse : 78/Min

No Clubbing/Cynosis/Pallor/Pedel Oedem

Systemic Examination:

Cardio vascular System - S1,S2 Normal, No Murmur

Respiratory system - AEBE

Central Nervous System - No FND

Abdomen - Soft, Non Tender, No Organomegaly

----- End of Report -----

This is an electronically authenticated report.
Note:(LL-Very Low, L-Low, HH-Very High)

Approved On : 29/07/2021 2:25:00 PM
Generated On : 29/07/2021 15:25


Dr Jinen M Shah
DNB (Medicine)FCCS (USA)





सत्यमेव जयते
भारत सरकार



आधार

भारतीय विशिष्ट ओळखाय प्राधिकरण

भारत सरकार

Unique Identification Authority of India
Government of India

नोंदणीनी ओळख / Enrollment No.: 2142/46033/00240

07/06/2017

To.
जयश्रीबेन अे जेतावत
Jayshriben A Jetawat
W/O: Atulsinh Jaywant
Plot No. 1035/2
Hari Park Society
Sector-2/D
Gandhinagar
Gandhinagar Sector 7 Gandhinagar Gandhinagar
Gujarat 382007
9408228293

Ref: 205 / 21R / 75539 / 75660 / P



SB339392589FH



तमारे आधार नंबर / Your Aadhaar No. :

5731 9191 9120

मारे आधार, मारी ओळख



भारत सरकार

Government of India

जयश्रीबेन अे जेतावत
Jayshriben A Jetawat
जन्म तारीख : DOB 02/02/1965
सी / Female



5731 9191 9120

मारे आधार, मारी ओळख

ज. अे. जेतावत

Dr. Jinen M Shah
Registration No: G-20693



| | |
|--------------------------------------------|----------------------------------|
| Patient's name : JAYSHREE A JETAWAT | Age/Sex : 55 Years/Female |
| Referred by : Self | Reg. No : 3291 |
| Date : 29/07/2021 | Mobile : 9427954255 |
| Patient's Id : JJ38 | Ref ID. : |

HEMOGRAM REPORT

Performed on 5-Part Fully Auto Hematology Analyzer SIEMENS ADVIA 2120i)

| Test | Result | Unit | Biological Reference Interval |
|-----------------------------------------------------------------------|--------------------------------------|--------------------------|-------------------------------|
| Sample Type: | EDTA | | |
| Haemoglobin: | 9.3 | gm/dL | 12.5 - 16.0 |
| Total WBC Count: | 4400 | /microlitre | 4000 - 10500 |
| Platelets Count: | 275000 | /microlitre | 1,50,000 - 4,50,000 |
| Differential Count: | | | |
| Neutrophils: | 66 | % | 40-80 |
| Lymphocytes: | 30 | % | 20-40 |
| Eosinophils: | 02 | % | Upto 6 |
| Monocytes: | 02 | % | 2-10 |
| Basophils: | 00 | % | <1-2 |
| RBC indices: | | | |
| RBC Count: | 4.84 | *10 ⁶ /microL | 3.8 - 4.8 |
| HCT: | 30.3 | % | 36 - 46 |
| MCV: | 62.6 | fL | 83 - 101 |
| MCH: | 19.2 | pg | 27-32 |
| MCHC: | 30.7 | % | 31.5-34.5 |
| RDW: | 14.7 | % | 11.6 - 14.0 |
| Erythrocytes Sedimentation Rate(ESR): (By AUTO ESR-10, USA) | | | |
| ESR 1st Hr: | 10 | mm | 2 - 20 mm in 1Hr. |
| Thick Smear Preparation: | | | |
| Haemoparasite: | Malarial parasites are not seen. | | |
| Peripheral Smear Examination: | | | |
| RBCs: | Mild Microcytic & Hypochromic. | | |
| Platelet: | Platelet adequate & normal on smear. | | |

This is an electronically authenticated report.
Note:((LL-Very Low, L-Low, HH-Very High)

Approved On : 29/07/2021 18:35:00
Generated On : 30/07/2021 11:28




Dr. KEYUR Patel
M.B.DCP

| | |
|--------------------------------------------|----------------------------------|
| Patient's name : JAYSHREE A JETAWAT | Age/Sex : 55 Years/Female |
| Referred by : Self | Reg. No : 3291 |
| Date : 29/07/2021 | Mobile : 9427954255 |
| Patient's Id : JJ38 | Ref ID. : |

LIPID PROFILE

(Performed on Semi Auto Chemistry Analyzer BeneSphera)

| Test | Result | Unit | Biological Reference Interval |
|---------------------------------------------------|--------|-------|------------------------------------------------------------------------------------------------------------|
| Sample Type: Fasting Serum | | | |
| S.Cholesterol (Oxidase Peroxidase) | 175 | mg/dL | < 200 Desirable 200-239 Boderline High > 240 High |
| S.HDLC (Direct) (Phosphotungsstic Acid) | 51.4 | mg/dL | < 40 Low > 60 High |
| S.Triglyceride (GPO-POD) | 76.7 | mg/dL | < 150 mg/dl Normal 150-199 Boderline High 200-499 High > 500 Very High |
| S.VLDL (Calculated) | 15.34 | mg/dL | 10-40 Normal |
| S.LDLC (Calculated) | 108.26 | mg/dL | < 100 Optimal 100-129 Near to above optimal 130-159 Boderline high 160-189 High >190 Very High |
| S.Cholesterol / HDLC Ratio (Calculated) | 3.4 | | < 4 Normal 4-6 Borderline 6-8 Risklevel > 8 High Risk |
| S.LDLC / HDLC Ratio (Calculated) | 2.11 | | < 3 Normal 3-4 Borderline 4-6 Risk Level > 6 High Risk |
| Cholesterol / HDLC Ratio (Calculated) | 3.4 | | < 3.5 Normal |
| Triglyceride / HDLC Ratio (Calculated) | 1.49 | | < 2 Normal > 4 Risk Level > 6 High Risk |
| Non HDLC (Calculated) | 123.6 | | < 130 Normal 130 - 159 Near Normal 160 - 189 Borderline 190 - 219 Risklevel > 220 High Risk |

This is an electronically authenticated report.
Note:((LL-Very Low, L-Low, HH-Very High)

Approved On : 29/07/2021 18:35:00
Generated On : 30/07/2021 11:28




Dr. KEYUR Patel
M.B.DCP

| | |
|--------------------------------------------|----------------------------------|
| Patient's name : JAYSHREE A JETAWAT | Age/Sex : 55 Years/Female |
| Referred by : Self | Reg. No : 3291 |
| Date : 29/07/2021 | Mobile : 9427954255 |
| Patient's Id : JJ38 | Ref ID. : |

LIVER FUNCTION TEST

(Performed on Fully Auto DRY Chemistry Analyzer VITROS-250)

| Test | Result | Unit | Biological Reference Interval |
|--------------------------------------|--------|-------|-------------------------------|
| Sample Type: Serum | | | |
| S.Bilirubin | | | |
| Total Bilirubin | 0.52 | mg/dl | 0 - 1.2 |
| (Azobilirubin) | | | |
| Conjugated Bilirubin | 0.12 | mg/dl | 0 - 0.4 |
| (Dual Wavelength spectrophotometric) | | | |
| Unconjugated Bilirubin | 0.40 | mg/dl | 0.0 - 1.1 |
| (Dual Wavelength spectrophotometric) | | | |
| S.G.P.T. (ALT) | 13.5 | IU/L | 0 - 49 |
| (Kinetic with Pyridoxal 5-Phosphate) | | | |
| S.G.O.T. (AST) | 25.4 | IU/L | Up to 46 |
| (Kinetic with Pyridoxal 5-Phosphate) | | | |
| S.ALP (Alkaline Phosphatase) | 90.1 | U/L | 64 - 306 |
| (4-Nitrophenyl phosphate) | | | |
| S.Protein | | | |
| Total Protein | 7.24 | gm/dl | 6.3 - 8.2 |
| (Biuret) | | | |
| Albumin | 4.37 | gm/dl | 3.5 - 5.2 |
| (BCG) | | | |
| Globulin | 2.87 | gm/dl | 1.9 - 3.5 |
| (Calculated) | | | |
| Albumin Globulin Ratio | 1.52 | | |
| S.GammaGT | 40.1 | IU/L | 12-43 |
| (L-Gamma Glutamyl-4-Nitroanalide) | | | |

SERUM LDH LEVEL

| Test | Result | Unit | Biological Reference Interval |
|------------------------------------------------|--------|------|-------------------------------|
| Sample Type: Serum | | | |
| LDH Activity (Lactate Dehydrogenase): | 225.4 | U/L | 120 - 246 |
| Pyruvate to lactate Kinetic Method | | | |

#Tests Performed on Fully Auto DRY Chemistry Analyzer VITROS-250

This is an electronically authenticated report.
Note:((LL-Very Low, L-Low, HH-Very High)

Approved On : 29/07/2021 18:35:00
Generated On : 30/07/2021 11:28




Dr. KEYUR Patel
M.B.DCP

Patient's name : JAYSHREE A JETAWAT Age/Sex : 55 Years/Female
Referred by : Self Reg. No : 3291
Date : 29/07/2021 Mobile : 9427954255
Patient's Id : JJ38 Ref ID. :

GLYCOSYLATED HAEMOGLOBIN (HbA1C) ESTIMATION

| Test | Result | Unit | Biological Reference Interval |
|------------------------------------------------------|--------|------|----------------------------------------------------------------------------------------------------------|
| Sample Type: EDTA | | | |
| Glycosylated Haemoglobin (HbA1C) | 6.4 | % | Pre-Diabetic (Adult): 5.7 - 6.4 Diabetic (Adult): >6.5 Therapeutic goal for glycemic control: <7.0 |
| Mean Blood Glucose Level (An average of 2 -3 Months) | 136.98 | | |

Method : HPLC on D-10, Bio-Rad,USA

INTERPRETATION:

- * Blood sample can be drawn at any time. Fasting is not required.
- * Reflects average blood sugar levels for the 2 to 3 months period before the test.
- * Provides information for evaluating diabetic treatment modalities and tracks control of blood glucose of particular value in diabetic children, diabetics in whom the renal threshold for glucose is abnormal, unstable insulin dependent diabetics where blood sugars vary markedly from day to day.
- * High value in poorly controlled DM and moves towards normal in patients with optimal control.

This is an electronically authenticated report.
Note:(LL-Very Low, L-Low, HH-Very High)

Approved On : 29/07/2021 18:35:00
Generated On : 30/07/2021 11:28




Dr. KEYUR Patel
M.B.DCP

| | | |
|--------------------------------------------|---------|-------------------|
| Patient's name : JAYSHREE A JETAWAT | Age/Sex | : 55 Years/Female |
| Referred by : Self | Reg. No | : 3291 |
| Date : 29/07/2021 | Mobile | : 9427954255 |
| Patient's Id : JJ38 | Ref ID. | : |

BLOOD GLUCOSE LEVEL

| Test | Result | Unit | Biological Reference Interval |
|-----------------------------------------------------|----------|-------|-------------------------------|
| Sample Type: | Flouride | | |
| Fasting Blood Glucose (Hexokinase) | 100.4 | mg/dl | 70-110 |
| Collection Time: | | | |
| Collection Time: | | | |
| Post Prandial Blood Glucose (2 Hrs) (Hexokinase) | 124.5 | mg/dl | 80-140 |

Tests Performed on Fully Auto DRY Chemistry Analyzer VITROS-250

THYROID FUNCTION TEST (by CLIA on SIEMENS ADVIA Centaur XP)

| Test | Result | Unit | Biological Reference Interval |
|-------------------------------------------------------|--------|-----------|------------------------------------------------------------------------------------------------------------|
| Sample Type: Serum | | | |
| S.T3 (Total Triiodothyronine by CLIA) | 1.54 | ng/mL | 1 - 23 Months: 1.17 - 2.39 2 - 12 Years: 1.05 - 2.07 13 - 20 Years: 0.86 - 1.92 Adult: 0.6 - 1.81 |
| S.T4 (Total Thyroxine by CLIA) | 8.0 | mcg/dL | 3.2 - 12.6 |
| S.TSH (Thyroid Stimulating Hormone by CLIA) | 4.33 | microU/mL | 0-12 Yrs: 0.77 - 5.64 12-19 Yrs: 0.75-3.69 19-100 Yrs: 0.35 -5.50 |



Dr. KEYUR Patel
M.B.DCP

This is an electronically authenticated report.
Note: (LL-Very Low, L-Low, HH-Very High)

Approved On : 29/07/2021 18:35:00
Generated On : 30/07/2021 11:29



Patient's name : JAYSHREE A JETAWAT
Referred by : Self
Date : 29/07/2021
Patient's Id : JJ38
Age/Sex : 55 Years/Female
Reg. No : 3291
Mobile : 9427954255
Ref ID. :

BLOOD GROUP


Sample Type: EDTA
ABO Group : "AB"
Rh Type : Positive

RENAL FUNCTION TEST

(Performed on Fully Auto DRY Chemistry Analyzer VITROS-250)

| Test | Result | Unit | Biological Reference Interval |
|----------------------------------------------|--------|-------|--------------------------------------|
| Sample Type: Serum | | | |
| S.Urea (Urease with indicator dye) | 28.8 | mg/dl | Male: 19.6-43.6 Female: 15.2-37.0 |
| S.Creatinine (Enzymatic) | 0.87 | mg/dL | 0.55 - 1.30 |
| S.Uric Acid (Uricase) | 4.85 | mg/dL | Male: 3.5-8.5 Female: 2.5-6.2 |

----- End of Report -----


Dr. KEYUR Patel
M.B.DCP

This is an electronically authenticated report.
Note: (LL-Very Low, L-Low, HH-Very High)

Approved On : 29/07/2021 18:35:00
Generated On : 30/07/2021 11:29



| | |
|--------------------------------------------|----------------------------------|
| Patient's name : JAYSHREE A JETAWAT | Age/Sex : 55 Years/Female |
| Referred by : Self | Reg. No : 3291 |
| Date : 29/07/2021 | Mobile : 9427954255 |
| Patient's Id : JJ38 | Ref ID. : |

URINE ROUTINE ANALYSIS

Sample Type: Fresh Urine

Physical Examination

(Naked Eye Observation)

| | Result | Biological Ref. Value |
|------------|---------------|------------------------------|
| Amount | 20 ml | >10 ml |
| Colour | Pale Yellow | Pale Yellow |
| Appearance | Clear | Clear |

Chemical Examination

| | | |
|--------------------------------------------------|--------|-------------|
| pH (Dip stick) | 6.5 | 4.5-8.0 |
| Specific Gravity (Bromothymol Blue) | 1.020 | 1.002-1.030 |
| Albumin (Tetrabromophenol) | Absent | Absent |
| Glucose (Specific Glucose Oxidase/Peroxidase) | Absent | Absent |
| Bilirubin (Azo-coupling reaction) | Absent | Absent |
| Acetone (Sodium Nitroprusside Reaction) | Absent | Absent |
| Urobilinogen (Modified Ehrlich Reaction) | Absent | Absent |
| Nitrites (Diazotization Reaction) | Absent | Absent |

Microscopic Examination

(After centrifugation at 1500 RPM for 10min./hpf)

| | | |
|-----------------------|--------|--------|
| Pus Cells(WBCs) | 6 - 8 | Absent |
| Red Blood Cells(RBCs) | Absent | Absent |
| Epithelial cells | 1 - 2 | |
| T.Vaginals | Absent | Absent |
| Spermatozoa | Absent | Absent |
| Casts | Absent | Absent |
| Crystals | Absent | Absent |
| Amorphous Material | Absent | Absent |

This is an electronically authenticated report.
Note:((LL-Very Low, L-Low, HH-Very High)

Approved On : 29/07/2021 18:35:00
Generated On : 30/07/2021 11:28




Dr. KEYUR Patel
M.B.DCP

| | | | |
|----------------|----------------------|---------|-------------------|
| Patient's name | : JAYSHREE A JETAWAT | Age/Sex | : 55 Years/Female |
| Referred by | : Self | Reg. No | : 3291 |
| Date | : 29/07/2021 | Mobile | : 9427954255 |
| Patient's Id | : JJ38 | Ref ID. | : |

Electrocardiogram

Findings

Normal Sinus Rhythm.

Within Normal Limit.

----- End of Report -----



Dr Jinen M Shah
DNB (Medicine)FCCS (USA)

This is an electronically authenticated report.
Note: (LL-Very Low, L-Low, HH-Very High)

Approved On : 29/07/2021 2:25:00 PM
Generated On : 29/07/2021 15:26



Jayshree
 Jetawat
 10
 Female
 55 years
 160 cm / 80 kg

HR 78/min
 P 86 ms
 PR 128 ms
 QR5 82 ms
 QT 368 ms
 QTc 423 ms
 (Bazett)
 10 mm/mV

Raxis: P 40°
 QR5 32°
 T 64°

P (II) 0.12 mV
 S (U1) -1.02 mV
 R (U5) 0.73 mV
 Sokol. 2.32 mV



10 mm/mV
 25 mm/s
 0.05-25 Hz FS0 55F 585 29.07.2021 11:47:15
 CURIOUS HEALTHCARE
 Dr. S. S. S. S.
 RT-102plus 1.24 C

| | | | |
|----------------|----------------------|---------|-------------------|
| Patient's name | : JAYSHREE A JETAWAT | Age/Sex | : 55 Years/Female |
| Referred by | : Self | Reg. No | : 3291 |
| Date | : 29/07/2021 | Mobile | : 9427954255 |
| Patient's Id | : JJ38 | Ref ID. | : |

2D Echo Colour Doppler

OBSERVATION:

2 D Echo and color flow studies were done in long and short axis, apical and Sub costal views.

1. Normal LV size. No RWMA at rest.
2. Normal RV and RA. Concentric LVH.
3. All Four valves are structurally normal.
4. Good LV systolic function. LVEF = 55%.
5. Stage I diastolic dysfunction.
6. Trivial TR. Mild MR. No AR.
7. Mild PAH. RVSP = 46 mmHG.
8. Intact IAS and IVS.
9. No Clot, No Vegetation.
10. No pericardial effusion.

CONCLUSION

1. Normal LV size with Good LV systolic function.
2. Concentric LVH . Stage I diastolic dysfunction
3. Trivial TR with Mild PAH. Mild MR. No AR
4. No RWMA at rest.

This echo doesn't rule out any kind of congenital cardiac anomalies.

----- End of Report -----

This is an electronically authenticated report.
Note:((LL-Very Low, L-Low, HH-Very High)


Dr Jinen M Shah
DNB (Medicine) FCCS (USA)

Approved On : 29/07/2021 2:25:00 PM
Generated On : 29/07/2021 15:26



| | |
|--------------------------------------------|----------------------------------|
| Patient's name : JAYSHREE A JETAWAT | Age/Sex : 55 Years/Female |
| Referred by : Self | Reg. No : 3291 |
| Date : 29/07/2021 | Mobile : 9427954255 |
| Patient's Id : JJ38 | Ref ID. : |

BILATERAL MAMMOGRAM :-

Dedicated lowdose digital mammography with Craniocaudal and media lateral oblique view was performed.

Fibroglandular tissue partially replaced by fatty tissue.
No evidence of mass or architectural distortion is seen.
No evidence of skin thickening or nipple retraction is seen.
Vascular calcification seen on both side.
Bilateral axillary lymphnodes seen.

COMMENT :

- Fibroglandular tissue partially replaced by fatty tissue(changes due to menopausal changes)
- Vascular calcification seen on both side.
- Bilateral lymphnodes are enlarged.
- **No direct or indirect sign of malignancy seen.**

BIRADS Categories :

- 0 Need imaging evaluation.
I **Negative**
II Benign finding
III probably benign finding.
IV Suspicious abnormality.
V Highly suggestive of malignancy.

The false negative mammography is approximately 10%. Management of a palpable abnormality must be based upon clinical grounds.

----- End of Report -----

This is an electronically authenticated report.
Note:((LL-Very Low, L-Low, HH-Very High)


Dr. Jaimin Shah
DMRD
Consultant Radiologist

Approved On : 29/07/2021 3:04:00 PM
Generated On : 29/07/2021 15:04



| | | | |
|----------------|----------------------|---------|-------------------|
| Patient's name | : JAYSHREE A JETAWAT | Age/Sex | : 55 Years/Female |
| Referred by | : Self | Reg. No | : 3291 |
| Date | : 29/07/2021 | Mobile | : 9427954255 |
| Patient's Id | : JJ38 | Ref ID. | : |

X RAY CHEST PA

Both lung fields appear clear.

No evidence of any active infiltrations or consolidation.

Cardiac size appears within normal limits.

Both costo-phrenic angles appear free of fluid.


Both domes of diaphragm appear normal.

Bony thorax appears normal.

COMMENT: No significant abnormality is detected.

----- End of Report -----

This is an electronically authenticated report.
Note:((LL-Very Low, L-Low, HH-Very High)


Dr. Jaimin Shah
DMRD
Consultant Radiologist

Approved On : 29/07/2021 3:01:00 PM
Generated On : 29/07/2021 15:01



| | | | |
|-----------------------|----------------------|----------------|-------------------|
| Patient's name | : JAYSHREE A JETAWAT | Age/Sex | : 55 Years/Female |
| Referred by | : Self | Reg. No | : 3291 |
| Date | : 29/07/2021 | Mobile | : 9427954255 |
| Patient's Id | : JJ38 | Ref ID. | : |

USG ABDOMEN

Liver appears normal in size , show homogenous parenchymal echoy. No evidence of focal solid or cystic lesion seen. No evidence of dilatation of intra-hepatic biliary or portal radicals. PV is normal in caliber.

Gall bladder is normally distended. No evidence of calculus or mass seen. Gall bladder wall thickness appears normal.

Pancreas Visualized portion appears normal in size and echopattern. No evidence of focal lesions.

Spleen appears normal in size & echopattern. No evidence of focal lesions.

Both kidneys are normal in size, shape and position. C.M. differentiation on both sides is maintained. No evidence of hydronephrosis, calculus or solid mass on either side.

Urinary bladder is partially distended. No evidence of calculus or mass.

Uterus not seen. No adnexal mass is seen.

No evidence of free fluid in peritoneal cavity.

No evidence of para-aortic lymph adenopathy.

No evidence of dilated small bowel loops.

COMMENTS :

NO SIGNIFICANT ABNORMALITY DETECTED. Uterus not seen.

This is an electronically authenticated report.
Note:((LL-Very Low, L-Low, HH-Very High)

----- End of Report -----

Dr. Jainin Shah
Consultant Radiologist

CLIENT NAME: JAYSHREE JETAWAT.

AGE:- 55Y / F

DATE:- 29/07/2021

AUDIOGRAM



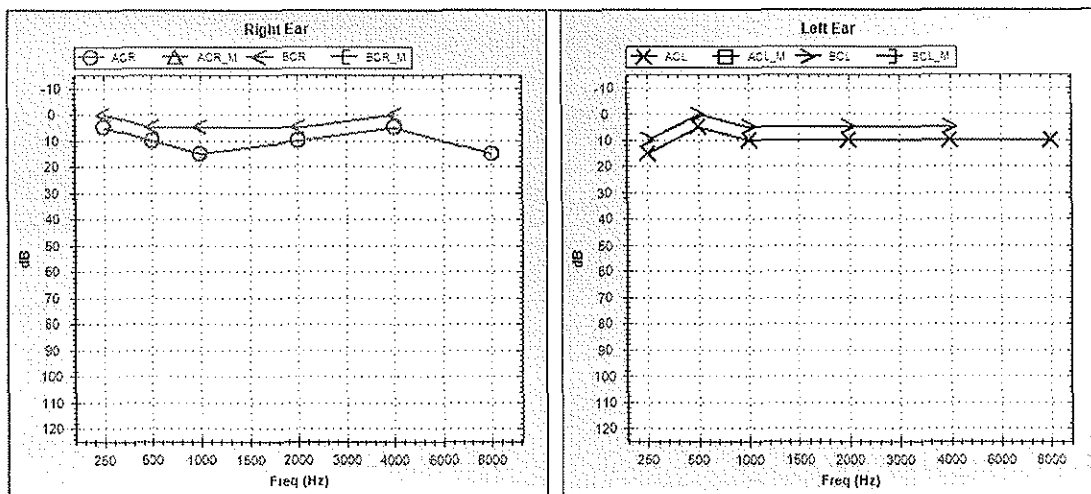

| EAR | MODE | Air Conduction | | Bone Conduction | | Colour Code | Threshold In dB | RIGHT | LEFT |
|--------------------------------------------------|------|----------------|----------|-----------------|----------|-------------|-----------------|-------|------|
| | | Masked | UnMasked | Masked | UnMasked | | | | |
| LEFT | | □ | × | ☐ | > | Blue | AIR CONDUCTION | 11.5 | 11.5 |
| RIGHT | | △ | ○ | ◻ | < | Red | BONE CONDUCTION | | |
| NO RESPONSE : Add ↓ below the respective symbols | | | | | | | SPEECH | | |

Comments:-

Bilateral Hearing Sensitivity Within Normal Limits.



| | |
|--------------------------------------------|----------------------------------|
| Patient's name : JAYSHREE A JETAWAT | Age/Sex : 55 Years/Female |
| Referred by : Self | Reg. No : 3291 |
| Date : 29/07/2021 | Mobile : 9427954255 |
| Patient's Id : JJ38 | Ref ID. : |

Eye Check - Up

RIGHT EYE

SP: +0.75
CY: +0.00
AX: 00

LEFT EYE

SP: +1.00
CY: -1.00
AX: 46

| | Without Glasses | With Glasses |
|------------------|------------------------|---------------------|
| Right Eye | 6/6 | N.A |
| Left Eye | 6/6 | N.A |

Near Vision: Right Eye -N/6, Left Eye - N/6

Fundus Examination: Within Normal Limits.

Colour Vision: Normal

Comments: Normal

Dr.Kejal Patel
MB,DO(Ophth)

Approved On : 29/07/2021 2:23:00 PM
Generated On : 29/07/2021 15:26



Gynaec Check Up

Name: Jayshree Jethavat

Children: 2 child

Deliveries: Both normal

Last Child: In 1992

Abortions: NO

Periods: NO

LMP: NO

Menopause: NO

G. Condition:

P/A:

S/E:

P/V:

P/R:

Impression:

Weight: 80.5

BP: 110/70 mm

Breasts: normal

Pap smear: NO

Previous Medical H/O:

HTN (since 7 yrs)
Tab name not remember

Previous Surgical H/O:

- family planning done before 20 yrs
- Hysterectomy done before 12 yrs

Doctor Signature

Date & Time 29/07/2011 - 11:00 AM

