

DEPARTMENT OF CARDIOLOGY

Patient Details : Mr. SANJEEV KUMAR | Male | 43Yr 10Mth 10Days

UHID : AHS.0000254948

Patient Location: OP

Patient Identifier: AHSOPP815255



DRN : 5622139542

Completed on : 12-NOV-2022 13:09

Ref Doctor : SELF REFERRAL

ECHO/TMT - OPTIONAL

MEASUREMENTS (M- MODE)

AO :3.0 cms LVID(d):5.22 cms
 LA :3.7 cms LVID(s):3.51 cms
 RVID :1.6 cms IVS (d):1.11 cms
 ESV : 53 ml IVS (s):1.21 cms
 EDV : 128 ml PW (d):1.12 cms
 EF : 60 % PW (s):1.25 cms

VALVES

Mitral Valve : Normal
 Aortic valve : Normal
 Tricuspid Valve : Normal.
 Pulmonary Valve : Normal.

CHAMBERS

Left Atrium : Normal .
 Right Atrium : Normal.
 Left Ventricle : Normal
 Right Ventricle : Normal.

IVS : Intact.

IAS : Intact.

Aorta : Normal.

Pulmonary Artery : Normal.

DOPPLER DATA

Mitral Valve : E: 0.78 m/sec A: 0.67 m/sec

CIN - L85110TN 1979PLC008035.

New No. 1, Old No. 28, Platform Road, Near Mantri Mall, Sheshadripuram, Bengaluru - 560 020. Ph : +91.80.46688999, 46688888

Regd. Off : No. 19, Bishop Garden, Annamalai Puram, Chennai - 600 028. bangalore.apollohospitals.com, www.apollohospitals.com

Printed on : 12-Nov-2022 15:10 To book appointments or Consult doctors online, visit www.askapollo.com Printed By : 713146 Reported By : 148189

Mr. SANJEEV KUMAR

AHS.0000254948

AHSOPP815255

ECHO/TMT - OPTIONAL

Aortic valve : 1.30 m/sec

Tricuspid Valve : Trivial TR Jet Gradient 20 mmHg, Pasp 30 mmHg

Pulmonary Valve : 1.02 m/sec

PULMONAR VEINS : Normal

SYSTEMIC VEINS : Normal

IVC : Normal

WALL MOTION ABNORMALITIES : Absent

PERICARDIUM : Normal

VEGETATION/THROMBUS : Normal

OTHER FINDINGS : Nil

FINAL IMPRESSION

NORMAL CHAMBER DIMENSIONS

NO REGIONAL WALL MOTION ABNORMALITY OF LV AT REST

NORMAL LV / RV FUNCTION

NO LV DIASTOLIC DYSFUNCTION

NO LV CLOT / VEGETATION / PE / COA / PAH

--- END OF THE REPORT ---



JAYARANGANATH M MBBS,MD,DM

CONSULTANT -CARDIOLOGY

Name : Mr. SANJEEV KUMAR Age : 43Yr 10Mth Gender : Male
 UHID : AHS.0000254948 / AHSOPP815255 W/BNo/RefNo : OP
 SIN \ LRN : 8196861 \ 8196859 \ 8196856 \ 3589393
 Specimen : Serum
 Ref Doctor : SELF REFERRAL



Collected on : 12-NOV-2022 10:07:30 AM Received on : 12-NOV-2022 10:19:55 AM Reported on : 12-NOV-2022 12:11:40 PM

MEDIWHEEL FULL BODY HC MALE ABOVE 40

TEST NAME	RESULT	BIOLOGICAL REFERENCE INTERVALS	UNITS
ALT(SGPT) - SERUM (IFCC without P5P - Photometric)	159 *	MALE < 50	U/L
ALBUMIN - SERUM (BCG method Photometric)	4.5	3.5-5.2	g/dL
GLOBULIN - SERUM - CALCULATED	3.0	Adult 2.0 - 4.0	g/dL
ALBUMIN:GLOBULIN (RATIO) - CALCULATED	1.5	0.8 - 2.0	U/L
ALKALINE PHOSPHATASE - SERUM (PNPP AMP Buffer Photometric)	78.8	Adult: 30.0 - 120.0	U/L
AST (SGOT) - SERUM (IFCC without P5P - Photometric)	73 *	< 50 U/L	U/L
BILIRUBIN, TOTAL - SERUM (DPD Photometric)	0.8	0.3- 1.2	mg/dL
CHLORIDE - SERUM (ISE INDIRECT)	102	101-109	mmol/L
CHOLESTEROL - SERUM (CHO-POD- Photometric)	210 *	Desirable : <200 Borderline High : >200 to <239 High : > 240	mg/dL
CREATININE - SERUM / PLASMA (Modified Jaffes Kinetic)	0.72	Male : 0.67 - 1.17	mg/dL
CREATININE - SERUM			

DEPARTMENT OF BIOCHEMISTRY



Name : Mr. SANJEEV KUMAR Age : 43Yr 10Mth Gender : Male
 UHID : AHS.0000254948 / AHSOPP815255 W/BN/RefNo : OP
 SIN \ LRN : 8196861 \ 8196859 \ 8196856 \ 3589393
 Specimen : Serum
 Ref Doctor : SELF REFERRAL



Collected on : 12-NOV-2022 10:07:30 AM Received on : 12-NOV-2022 10:19:55 AM Reported on : 12-NOV-2022 12:11:40 PM

GGTP: GAMMA GLUTAMYL TRANSPEPTIDASE - SERUM (IFCC-ENZYMATIC)	34	< 55	U/L
GLUCOSE - SERUM / PLASMA (FASTING) (Hexokinase - Photometric)			
GLUCOSE - PLASMA (FASTING)	148 *	Adult: 74 - 100	mg/dL
HDL CHOLESTEROL - SERUM / PLASMA (Immuno-inhibition - Enzymatic)			
HDL CHOLESTEROL - SERUM	41	Low : <40 High: >59	mg/dL
LDL CHOLESTEROL - SERUM (DIRECT LDL) (Enzymatic Selective Protection)			
LDL CHOLESTEROL - SERUM	165 *	<100	mg/dL
POTASSIUM - SERUM (ISE INDIRECT)	4.6	5-120y : 3.5-5.1	mmol/L
PROTEIN TOTAL - SERUM (Biuret -Photometric)	7.5	6.3 - 8.1	g/dL
SODIUM - SERUM (ISE INDIRECT)	139	136- 146	mmol/L
TRIGLYCERIDES - SERUM (GPO POD Photometric)	94	Adult Normal <150 High 150-199 Hypertriglyceridemic 200-499 Very high > 499	mg/dL
TOTAL CHOLESTEROL/HDL CHOLESTEROL RATIO(Calculated)	5.1	< 5.0	
UREA - SERUM / PLASMA	26.3 *	40 to 59yM :10-24	mg/dL

DEPARTMENT OF BIOCHEMISTRY

Name : Mr. SANJEEV KUMAR

Age : 43Yr 10Mth

Gender : Male

UHID : AHS.0000254948 / AHSOPP815255

W/BNo/RefNo : OP

SIN \ LRN : 8196861 \ 8196859 \ 8196856 \ 3589393

Specimen : Serum

Ref Doctor : SELF REFERRAL



Collected on : 12-NOV-2022 10:07:30 AM

Received on : 12-NOV-2022 10:19:55 AM

Reported on

: 12-NOV-2022 12:11:40 PM

Report Status:Final

* - Abnormal Value

* END OF REPORT *

CHECKED BY 1051824
724099

Printed On : 12-NOV-2022 03:37:58 PM

Jyothi B.

Dr. Jyothi Consultant



MC-4282

CLINICAL PATHOLOGY



Name : **Mr. SANJEEV KUMAR** Age : **43Yr 10Mth 10Days** Gender : **Male**
 UHID : **AHS.0000254948 / AHSOPP815255** W/BNo/RefNo : **OP**
 SIN \LRN : **8196860 \ 3589393**
 Specimen : **Urine**
 Ref Doctor : **SELF REFERRAL**



Collected on : **12-NOV-2022 10:07:30 AM** Received on : **12-NOV-2022 10:53:24 AM** Reported on : **12-NOV-2022 12:04:44 PM**

MEDIWHEEL FULL BODY HC MALE ABOVE 40

TEST NAME	RESULT	BIOLOGICAL REFERENCE INTERVALS	UNITS
URINE ROUTINE (CUE)			
MACROSCOPIC EXAMINATION			
Color : (Physical examination)	Pale yellow	Yellow	
Appearance (Physical examination)	Clear	Clear	ml
Volume : (Physical examination)	20	5.5-7.0	
pH (Double indicator- Automated)	6	1.005 - 1.025	
Specific Gravity (Pka change- Automated)	1.020		
CHEMICAL EXAMINATION			
Protein : (Protein error of indicator- Automated)	NEGATIVE	NEGATIVE	
Glucose: (GOD-POD - Automated)	NEGATIVE	NEGATIVE	
Ketone (Rothera - Automated)	NEGATIVE	NEGATIVE	
Bile Pigments: (Diazotization-Automated)	NEGATIVE	NEGATIVE	
Urobilinogen (Ehrlich reaction- Automated)	Normal		
Blood : (Peroxidase-Automated)	NEGATIVE	NEGATIVE	
Nitrate: (Greiss reaction- Automated)	NEGATIVE	NEGATIVE	
Leucocyte Esterases (Hydrolysis - Automated)	NEGATIVE	NEGATIVE	
MICROSCOPIC EXAMINATION			
RBC (Microscopy)	Nll	0 - 2	Cells/hpf
Pus Cells (Microscopy)	2-4 /h.p.f	0 - 5	/HPF
Epithelial Cells (Microscopy)	1-2 /h.p.f	Occasional - Few	



MC-4282

CLINICAL PATHOLOGY

Name : **Mr. SANJEEV KUMAR** Age : **43Yr 10Mth 10Days** Gender : **Male**
 UHID : **AHS.0000254948 / AHSOPP815255** W/BNo/RefNo : **OP**
 SIN \LRN : **8196860 \ 3589393**
 Specimen : **Urine**
 Ref Doctor : **SELF REFERRAL**



Collected on : **12-NOV-2022 10:07:30 AM** Received on : **12-NOV-2022 10:53:24 AM** Reported on : **12-NOV-2022 12:04:44 PM**

Casts: (Microscopy) **Nil**
 Crystals: (Microscopy) **Nil**
 Yeast Cells (Microscopy) **Nil**
 Bacteria (Microscopy) **Nil**
 Report Status: Final

* - Abnormal Value

* END OF REPORT *

CHECKED BY : **1148603**
153147



Dr. Priyanka More

Printed On : **12-NOV-2022 03:38:34 PM**



MC-4282

HAEMATOLOGY

Name : Mr. SANJEEV KUMAR Age : 43Yr 10Mth 10Days Gender : Male
 UHID : AHS.0000254948 / AHSOPP815255 W/BNo/RefNo : OP
 SIN ILRN : 8196855 \ 3589393
 Specimen : Whole Blood (EDTA)
 Ref Doctor : SELF REFERRAL



Collected on : 12-NOV-2022 10:07:30 AM Received on : 12-NOV-2022 10:18:21 AM Reported on : 12-NOV-2022 11:15:15 AM

MEDIWHEEL FULL BODY HC MALE ABOVE 40

TEST NAME	RESULT	BIOLOGICAL REFERENCE INTERVALS	UNITS
ERYTHROCYTE SEDIMENTATION RATE (ESR)			
ERYTHROCYTE SEDIMENTATION RATE (ESR) [Capillary photometry]	5	Adult Male- 0 - 10	mm/1st hr
CBC			
Hemoglobin (Photometry)	15	13-17	g/dL
RBC COUNT (Electrical impedance)	5.27	4.5 - 5.5	x(10) ¹² /l
Packed cell volume (Calculated)	45	40 - 50	%
WBC Count (Electrical impedance)	5.7	4 - 11	x(10) ⁹ /l
Differential Count (Flowcytometry/ Microscopy)			
Neutrophils	62	40 - 80	%
Lymphocytes	29	20 - 40	%
Monocytes	07	2 - 10	%
Eosinophils	02	1 - 6	%
Basophils	00	0 - 2	%
Platelet Count (Electrical impedance)	172	150 - 450	x(10) ⁹ /l

Report Status:Final

* - Abnormal Value

* END OF REPORT *

CHECKED BY : 147052
 153147

Dr. Priyanka More

Printed On : 12-NOV-2022 03:40:00 PM

Name : Mr. SANJEEV KUMAR Age : 43Yr 10Mth 10Days Gender : Male
 UHID : AHS.0000254948 / AHSOPP815255 W/BNo/RefNo : OP
 SIN ILRN : 8196858 \ 3589393
 Specimen : Blood
 Ref Doctor : SELF REFERRAL



Collected on : 12-NOV-2022 10:07:30 AM Received on : 12-NOV-2022 10:25:32 AM Reported on : 12-NOV-2022 11:52:51 AM

MEDIWHEEL FULL BODY HC MALE ABOVE 40

TEST NAME	RESULT
BLOOD GROUPING AND TYPING (ABO and Rh)	
BLOOD GROUP	B
Rh (D) Type:	POSITIVE
Method:	COLUMN AGGLUTINATION
Report Status:Final	

* - Abnormal Value

* END OF REPORT *

CHECKED BY : 1082051
 153147

Printed On : 12-NOV-2022 03:41:19 PM

Dr.Priyanka More

DEPARTMENT OF RADIOLOGY

Patient's Details	: Mr. SANJEEV KUMAR	M 43 Years
UHID	: AHS.0000254948	Ward/Bed No. : OP /
I.P.No./Bill No.	: AHSOPP815255	Scanned on : 12-Nov-2022 11:0
Accession Number	: 10391.122121444	Reported On : 12-Nov-2022 11:07
Referring Doctor	:	

X-RAY CHEST - PA VIEW

X-ray No: 579

Clinical Information: Health checkup.

FINDINGS:

Lung fields are clear.
Cardia appears normal.
Costophrenic angles appear normal on both sides.
Domes of the diaphragm appear normal.
Both hila are unremarkable.

IMPRESSION:

- No significant abnormality noted on the chest radiograph.

Dr. Mohammed Hashim Rashid
Radiologist
Dept. of Radiology & Imaging

---END OF THE REPORT---

N.B. : This is only a professional opinion and not the final diagnosis. Radiological investigations are subject to variations due to technical limitations. Hence, correlation with clinical findings and other investigations should be carried out to know true nature of illness.

DEPARTMENT OF RADIOLOGY

Patient's Details : Mr. SANJEEV KUMAR	M 43 Years
UHID : AHS.0000254948	Ward/Bed No. : OP /
I.P.No./Bill No. : AHSOPP815255	Scanned on : 12-Nov-2022 11:5
Accession Number : 10391.222098928	Reported On : 12-Nov-2022 12:07
Referring Doctor : SELF REFERRAL	

ULTRASOUND ABDOMEN AND PELVIS

Clinical information: Health checkup.

FINDINGS:

Liver appears enlarged in size measuring ~ 17.3 cm and shows diffuse increase in echogenicity. No focal parenchymal lesions identified. No evidence of intra / extrahepatic biliary tree dilatation noted. Portal vein appears to be of normal size.

Gall bladder is partially distended. CBD is normal.

Spleen appears normal in size, shape and echopattern measuring ~ 10.4 cm. No focal parenchymal lesions identified.

Visualized portion of pancreas appears normal in size, shape and echopattern. No definite calcification or ductal dilatation noted.

Both kidneys appear normal in size, shape and echopattern. Corticomedullary differentiation appears maintained. No evidence of calculi or hydronephrosis seen on either side.

Right kidney measures ~ 12.1 x 2.1 cm. Left kidney measures ~ 11.4 x 2.0 cm.

Urinary bladder distended and appears normal. No evidence of abnormal wall thickening noted.

Prostate appears normal in size (Volume 16 cc). Normal echopattern noted within the gland.

No evidence of ascites seen.

IMPRESSION:

- Hepatomegaly with grade II-III fatty changes.

(U)


Dr. Mohammed Hashim Rashid
Radiologist
Dept. of Radiology & Imaging

---END OF THE REPORT---

N.B. : This is only a professional opinion and not the final diagnosis. Radiological investigations are subject to variations due to technical limitations. Hence, correlation with clinical findings and other investigations should be carried out to know true nature of illness.

DEPT. OF APOLLO HEALTH CHECK



CASE RECORD

Name : Mr. Sanjeev kumar	Age : 43 y	Sex : M/F <input checked="" type="checkbox"/>
Age :		UHID : 254 948

Physical Examination

General : Build Height 180cms Weight 101.2 kgs BMI :

Anaemia Icterus Cyanosis Clubbing

Oedema Glands

HEAD & NECK :

Temp - 97.1 °F
 SpO₂ - 98 %

ENT :

CVS : Heart Rate & Rhythm 81 b/m

B.P. : Supine Sitting Standing

125/89

Chest shape

mmHg

Heart Sounds

Murmurs

Thrills

RS : Rate & Type

Breath Sounds

GE MAC1200 ST

APOLLO HOSPITAL SHESHADRIPURAM

HR 82 bpm

Mr. Sanjeev Kumar
AHS - 254948

AGE:
Interpretation:

M:

TEST:
 Measurement Results:
 QRS : 102 ms
 QT/QTcB : 380 / 445 ms
 PR : 140 ms
 P : 110 ms
 RR/PP : 730 / 740 ms
 P/QRS/T : 50 / 40 / 70 degrees
 QTd/QTcBD : 70 / 82 ms
 Sokolow : 2.0 mV
 NK : 12



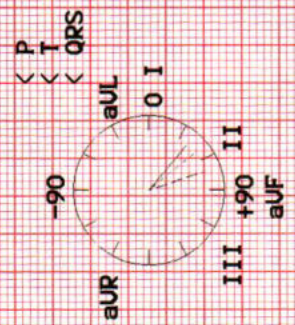

Unconfirmed report.

