

Age **29** **6** **10**
years months days

Gender **Male**

Heart Rate **77bpm**

Patient Vitals

BP: 110/70 mmHg

Weight: 70 kg

Height: 172 cm

Pulse: NA

Spo2: NA

Resp: NA

Others: _____

Measurements

QSRD: 82ms

QT: 330ms

QTc: 373ms

PR: 104ms

P-R-T: 59° 64° 65°



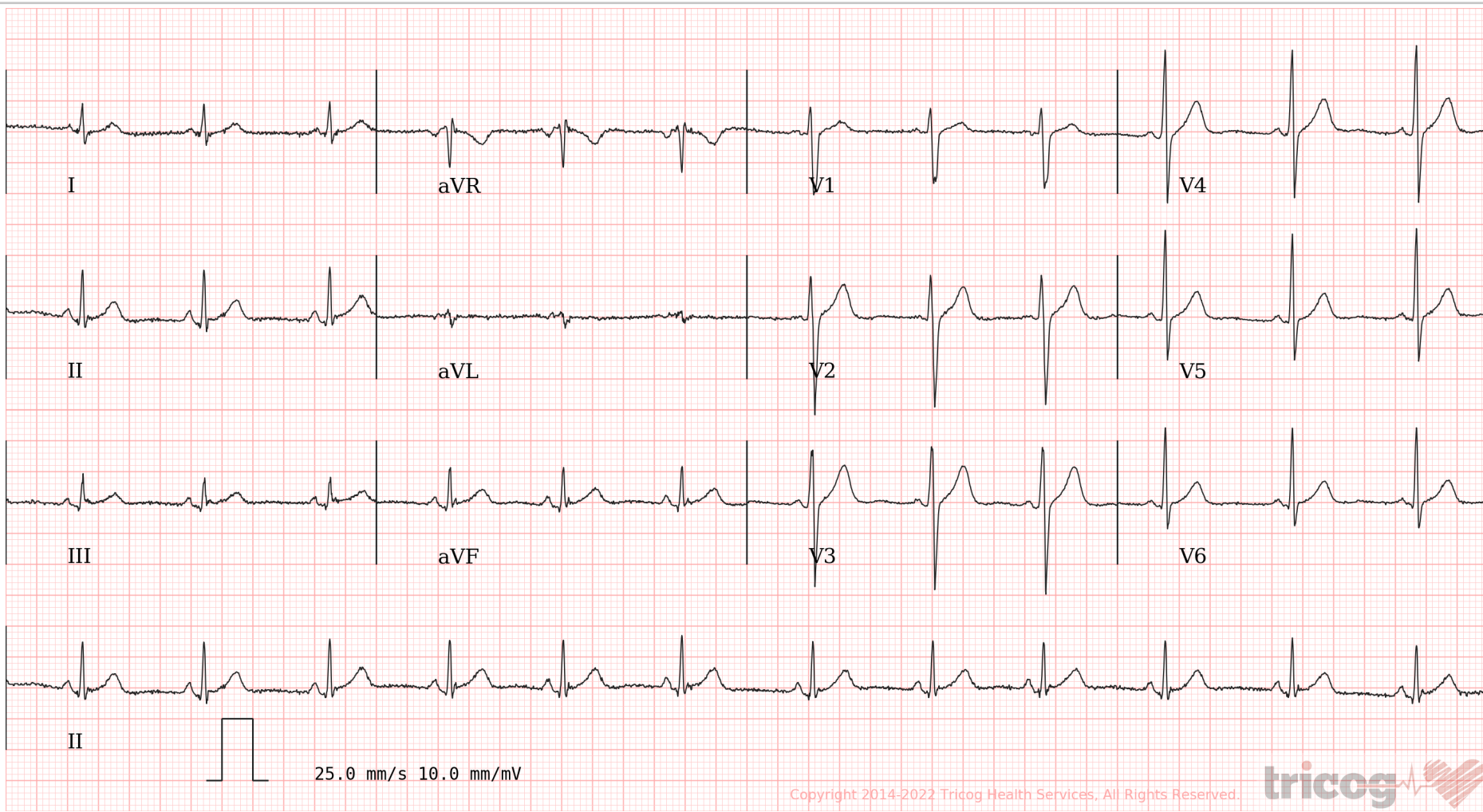

ECG Within Normal Limits: Sinus Rhythm, Normal Axis. Please correlate clinically.

REPORTED BY

DR RAVI CHAVAN
MD, D.CARD, D. DIABETES
Cardiologist & Diabetologist
2004/06/2468