

PASSIONATE ALT 76 @GMAIL.COM
(All Small letters)



Name : Mrs. Nazia Sultana	Age: 42 Y	UHID:CELE.0000127113
Address : e city	Sex: F	 *CELE.0000127113*
Plan : ARCOFEMI MEDIWHEEL FEMALE AHC CREDIT PAN INDIA OP AGREEMENT		OP Number:CELEOPV332715
		Bill No :CELE-OCR-54245
		Date : 20.01.2024 07:57

Sno	Service Type/ServiceName	Department
1	ARCOFEMI - MEDIWHEEL - FULL BODY ANNUAL PLUS CHECK ADVANCED - FEMALE - 2D ECHO - PAN INDIA - FY2324	
1	GAMMA GLUTAMYL TRANSFERASE (GGT) - 12	
2	2 D ECHO - 11	
3	LIVER FUNCTION TEST (LFT)	
4	GLUCOSE, FASTING	
5	HEMOGRAM + PERIPHERAL SMEAR	
6	GYNAECOLOGY CONSULTATION - 16	
7	DIET CONSULTATION	
8	COMPLETE URINE EXAMINATION	
9	URINE GLUCOSE(POST PRANDIAL)	
10	PERIPHERAL SMEAR	
11	ECG - 13 AP	
12	LBC PAP TEST- PAPSURE	
13	RENAL PROFILE/RENAL FUNCTION TEST (RFT/KFT)	
14	DENTAL CONSULTATION - 15 / 20	
15	GLUCOSE, POST PRANDIAL (PP), 2 HOURS (POST MEAL)	
16	URINE GLUCOSE(FASTING)	
17	SONO MAMOGRAPHY - SCREENING - 8	
18	HbA1c GLYCATED HEMOGLOBIN	
19	X-RAY CHEST PA - 9	
20	ENT CONSULTATION - 6 RE	
21	FITNESS BY GENERAL PHYSICIAN	
22	BLOOD GROUP ABO AND RH FACTOR	
23	LIPID PROFILE	
24	BODY MASS INDEX (BMI)	
25	OPHTHAL BY GENERAL PHYSICIAN - 5	
26	ULTRASOUND - WHOLE ABDOMEN - 8	
27	THYROID PROFILE (TOTAL T3, TOTAL T4, TSH)	

physisio - 14 audio - 3

DATE:

NAME: Mrs. Nazma Sultana AGE/SEX: 42yrs/F UHID:

CHIEF COMPLAINTS: - c/o Back pain, skin allergy - All
urges to defecate after every 10-12 hrs since 1 month

PAST/FAMILY HISTORY: Mother - Hypothyroidism (T2 DM, HTN)
Father - HTN

ALLERGIES:

- Allergic amoxycillin
- Allergic to fish

GENERAL EXAMINATION:

PULSE: 86	BP: 129/81	TEMP: 97.8 F	RR: 22/min
HT: 162	WT: 97.5	WAIST: 109	BMI: 36.0

Hip - 119

Vision	Rt	Lt	With Correction
DISTANT	6/6	6/6	-
NEAR	N6	N6	-
COLOUR	N	N	normal

SYSTEMIC EXAMINATION

Chest: B/L NVRS

Cvs: S₁S₂ heard

P/A: Periumbilical region tenderness (+) since 2-3 months

IMPRESSION:

FINAL RECOMMENDATION:

[Signature]

GENERAL PHYSICIAN

- USG uterus ovaries

- Dermatology
consultation
for skin allergy.

28/1/24.

Mazia Sultana 42 F.

Dr. KRISHNA SHAW
Gynaec.

HC + LBC.

Height :	Weight :	BMI :	Waist Circum :
Temp :	Pulse :	Resp :	B.P :

General Examination / Allergies
History

Clinical Diagnosis & Management Plan

PIH.
FIH.

LMP. 15/1/24.

R/L₂ - Both ND.

PIA - NAD.

PIB
PIV. | cm. (N)

B/L Br. - RD Inf.

Adv.

R/W Rupts.

Cap. sporidac - 0-1-0-0 (D) R
AF.

Follow up date:

Doctor Signature

Ms. Nabia Sultana
42y / F

20/1/24.

Height :	Weight :	BMI :	Waist Circum :
Temp :	Pulse :	Resp :	B.P :

General Examination / Allergies
History

Clinical Diagnosis & Management Plan

came for regular ENT
check-up.

O/E (R) (L)
EAC (N) (N)

TM (R) (L)

NOSE
Throat] NAD

Clinically ENT - NAD



Follow up date:

Doctor Signature

NAME:	MRS. NAZIA SULTANA
AGE / SEX:	42 YEARS/FEMALE
DATE:	20-01-2024
REFERRED BY:	ARCOFEMI HEALTHCARE

BILATERAL BREAST SCAN

All four Quadrants of each breast were scanned, followed by evaluation of the subareolar region and axillary tails.

Bilateral breast parenchyma display a uniform echogenicity and echo texture of the fibrofatty and glandular components, which are in normal proportion for this age and parity.

There is no evidence of any mass lesion, cysts or calcification seen in the bilateral breast.

Both Axillary tails are also normal.

No abnormal axillary lymphnodes noted.

Impression:

- **No definitive sonological abnormality detected in present scan.**
- **US BIRADS I (NORMAL).**

*To correlate clinically & with other investigations.
Not for medico-legal purpose*


For **DR. VIGNESH K**

CONSULTANT RADIOLOGIST

Apollo Health and Lifestyle Limited

(CIN - U85110TG2000PLC115819)

Regd. Office: 1-10-60/62, Ashoka Raghupathi Chambers, 5th Floor, Begumpet, Hyderabad, Telangana - 500 016.

Ph No: 040-4904 7777, Fax No: 4904 7744 | Email ID: enquiry@apollohl.com | www.apollohl.com

APOLLO CLINICS NETWORK KARNATAKA

Bangalore (Basavanagudi | Bellandur | Electronic City | Fraser Town | HSR Layout | Indira Nagar | JP Nagar | Kundalahalli | Koramangala | Sarjapur Road) **Mysore** (VV Mohalla)

Online appointments: www.apolloclinic.com

TO BOOK AN APPOINTMENT

 **1860 500 7788**

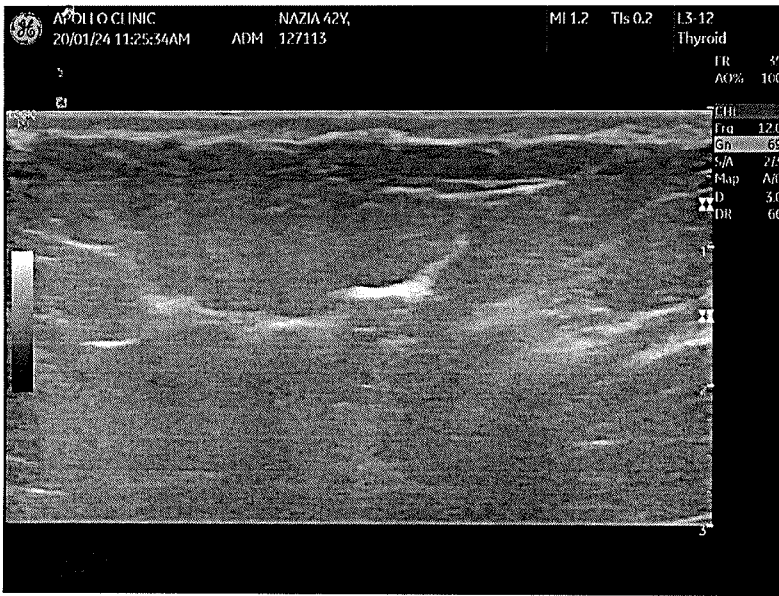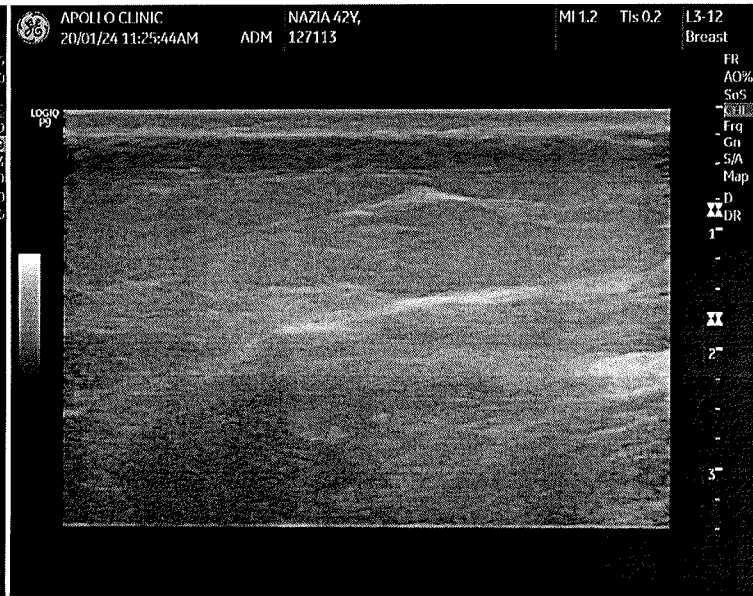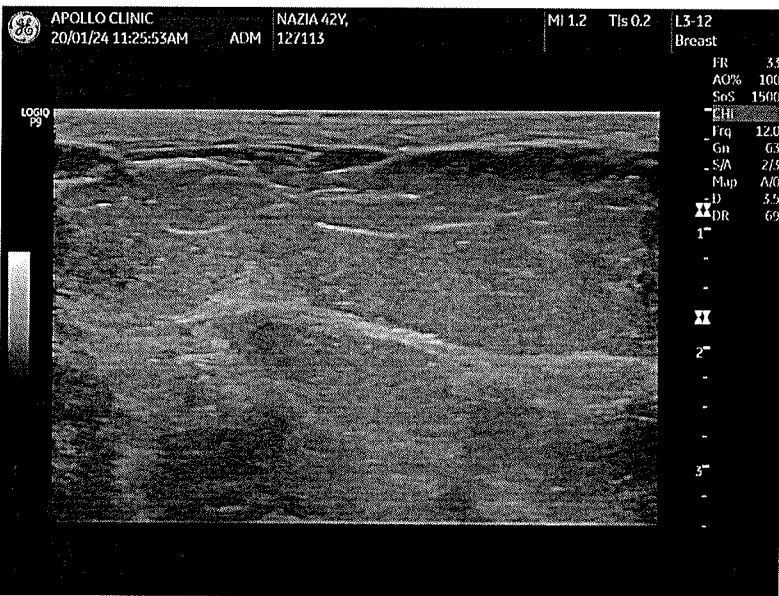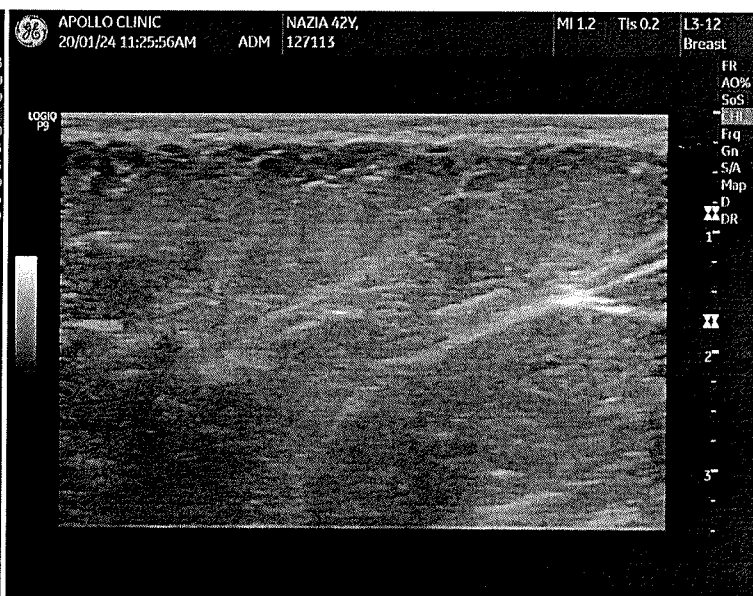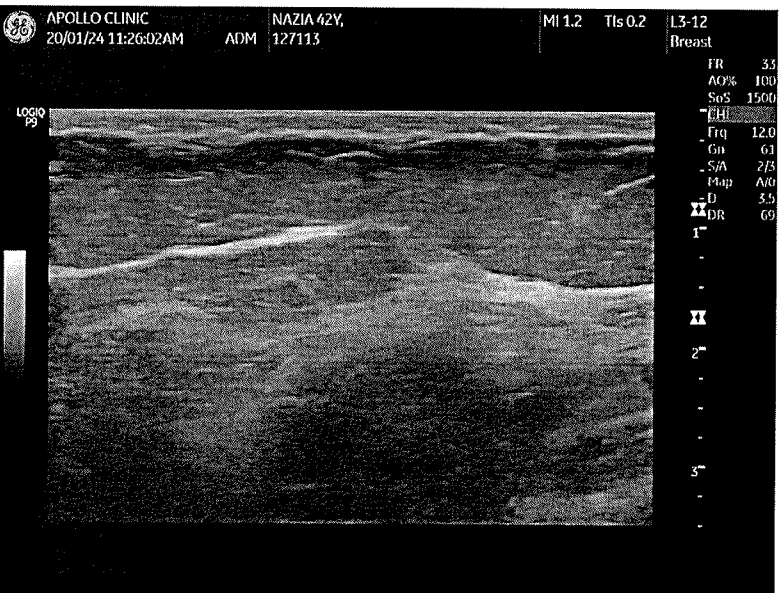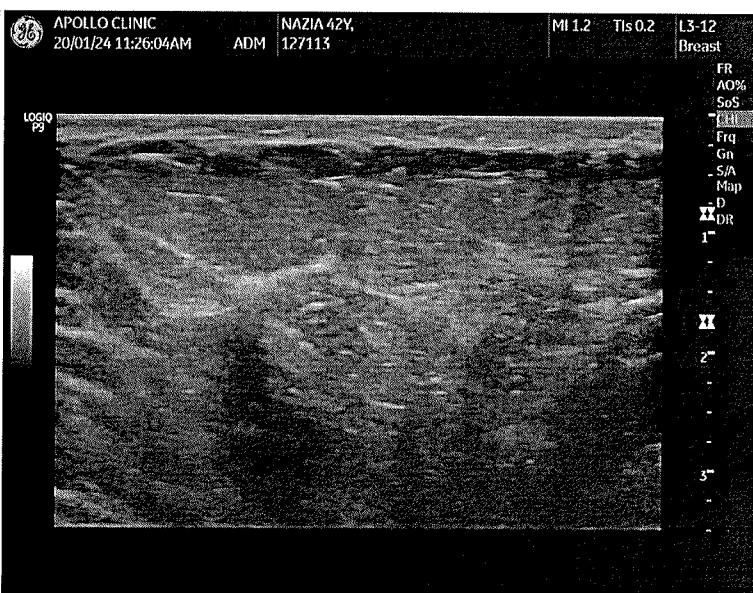

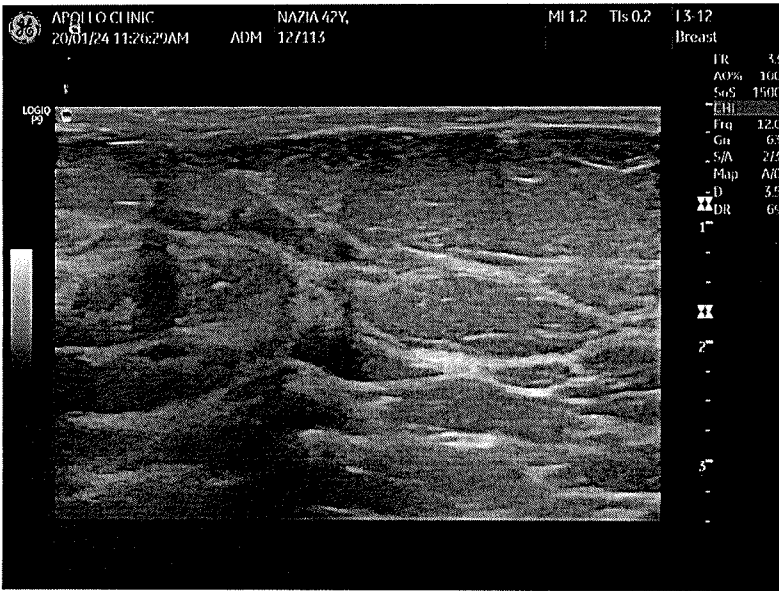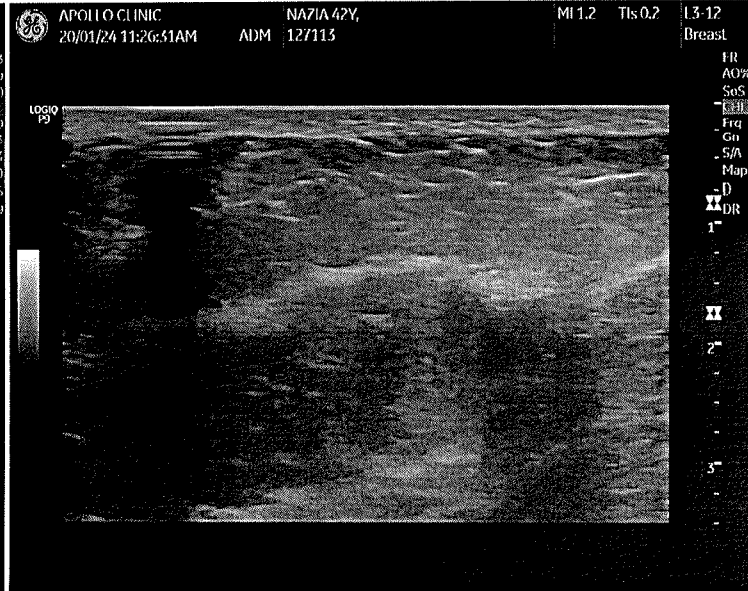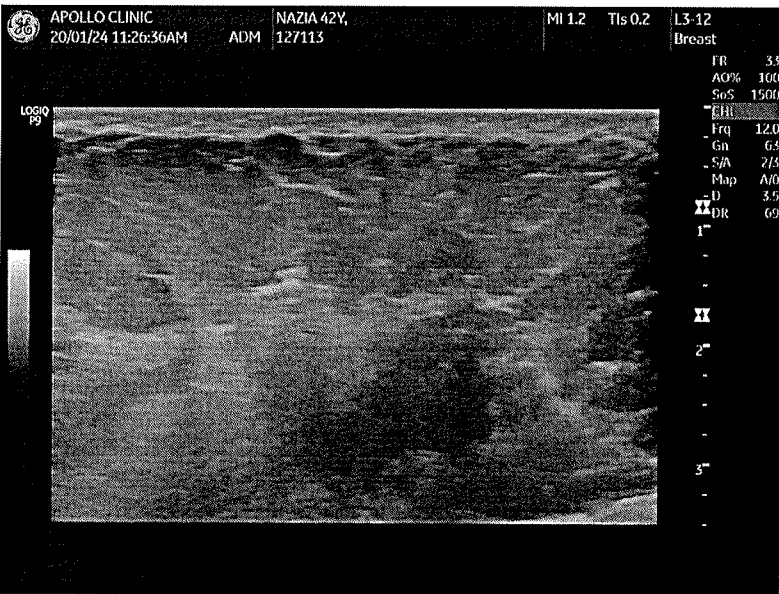

2-D ECHO-CARDIOGRAPHY DOPPLER & COLOUR DOPPLER REPORT

NAME : MRS NAZIA SULTANA

DATE :20/01/2024

AGE/SEX:42Y/ F

REF:ARCOFEMI MEDIWHEEL

UHID:127113

*** MEASUREMENTS & FLOW VELOCITIES AS DEPICTED IN IMAGES OVERLEAF.

1. NORMAL VALVES.
2. NORMAL FLOW ACROSS ALL VALVES.
3. NO MR/ AR/ TR.
4. NORMAL GREAT VESSELS.
5. NORMAL SYSTEMIC VEINS & AT LEAST 3 PULMONARY VEINS SEEN DRAINING INTO LA.
6. NORMAL SIZED CHAMBERS.
7. NO REGIONAL WALL MOTION ABNORMALITIES.
8. INTACT SEPTAE (IVS & IAS).
9. GOOD LV & RV SYSTOLIC FUNCTION.LVEF 58%
10. PERICARDIUM : NORMAL
11. NO OBVIOUS VEGETATION / CLOTS.



DR DAYANAND YALIGAR

Cardiologist

To correlate with clinical findings & other relevant investigations .

Apollo Health and Lifestyle Limited

(CIN - U85110TG2000PLC115819)

Regd. Office: 1-10-60/62, Ashoka Raghupathi Chambers, 5th Floor, Begumpet, Hyderabad, Telangana - 500 016.

Ph No: 040-4904 7777, Fax No: 4904 7744 | Email ID: enquiry@apollohl.com | www.apollohl.com

APOLLO CLINICS NETWORK KARNATAKA

Bangalore (Basavanagudi | Bellandur | Electronic City | Fraser Town | HSR Layout | Indira Nagar | JP Nagar | Kundalahalli | Koramangala | Sarjapur Road) **Mysore** (VV Mohalla)

Online appointments: www.apolloclinic.com

TO BOOK AN APPOINTMENT

 **1860 500 7788**

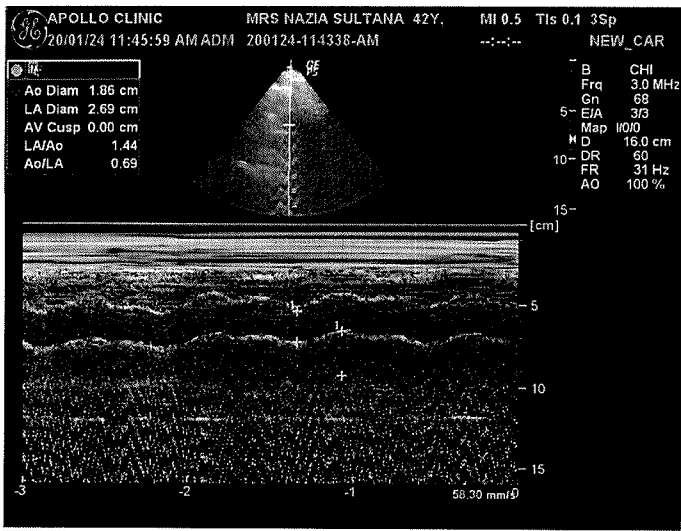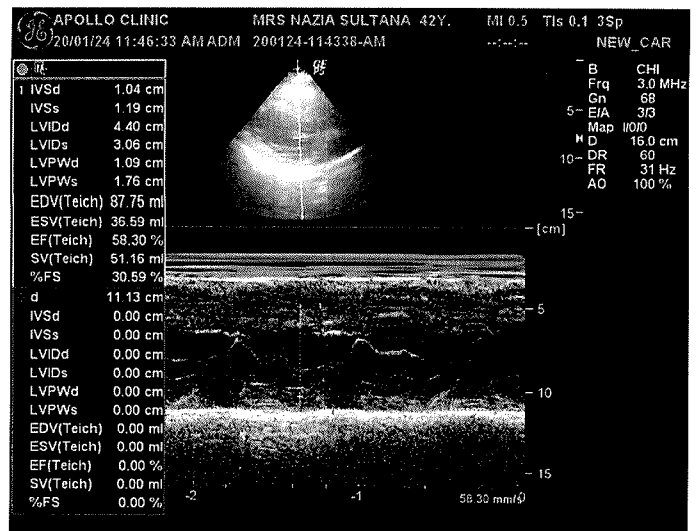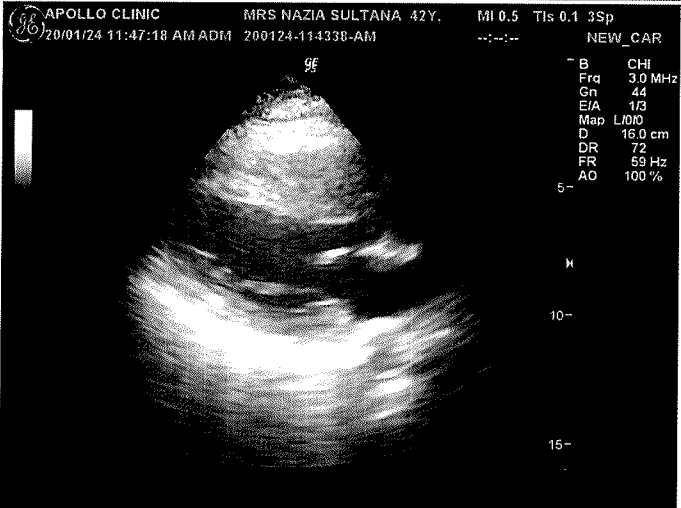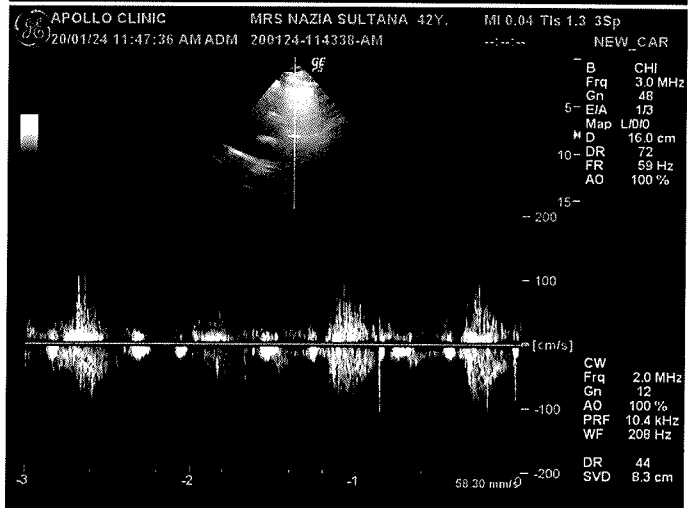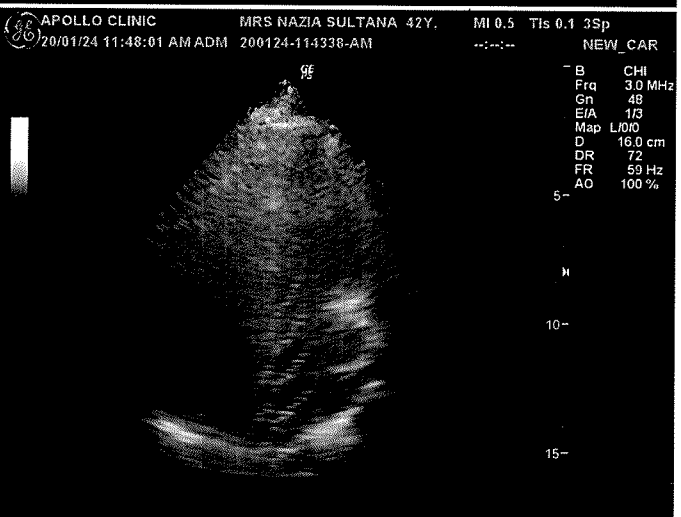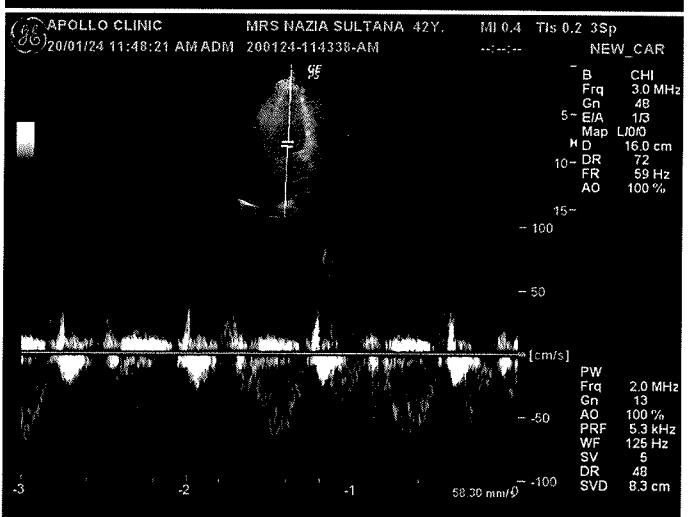

NAME:	MRS. NAZIA SULTANA
AGE / SEX:	42 YRS/ FEMALE
DATE:	20/01/2024
REFERRED BY:	ARCOFEMI HEALTHCARE

ABDOMINAL ULTRASONOGRAPHY REPORT

LIVER: Appear normal in size and echogenicity. No focal lesion seen. The intra hepatic biliary and portal venous radicals are normal. Portal vein and CBD is normal.

GALL BLADDER: moderately distended and appears normal. No abnormal wall thickening / pericholecystic fluid seen.

Pancreas: normal to the extend visualized.

SPLEEN: Normal in size and echo texture. No focal lesion noted

KIDNEYS: Both kidneys are normal in position, size and echo texture. Normal cortico-medullary differentiation is maintained. No calculus/ hydronephrosis on both sides.

PELVIC ORGANS:

Urinary bladder well distended and appears normal in size, contour and wall thickness.

Uterus appear normal in size and echo texture . Myometrial echoes appear normal.
ET measures ~ 7.5 mm.

Bilateral ovaries are normal in size, shape and echo texture.

No free fluid in the abdomen and pelvis.

IMPRESSION:

- ***No definitive sonological abnormality detected in present scan .***

*To correlate clinically & with other investigations.
Not for medico-legal purpose*


FOR DR. VIGNESH K

CONSULTANT RADIOLOGIST

Apollo Health and Lifestyle Limited

(CIN - U85110TG2000PLC115819)

Regd. Office: 1-10-60/62, Ashoka Raghupathi Chambers, 5th Floor, Begumpet, Hyderabad, Telangana - 500 016.

Ph No: 040-4904 7777, Fax No: 4904 7744 | Email ID: enquiry@apollohl.com | www.apollohl.com

APOLLO CLINICS NETWORK KARNATAKA

Bangalore (Basavanagudi | Bellandur | Electronic City | Fraser Town | HSR Layout | Indira Nagar | JP Nagar | Kundalahalli | Koramangala | Sarjapur Road) **Mysore** (VV Mohalla)

Online appointments: www.apolloclinic.com

TO BOOK AN APPOINTMENT

 **1860 500 7788**

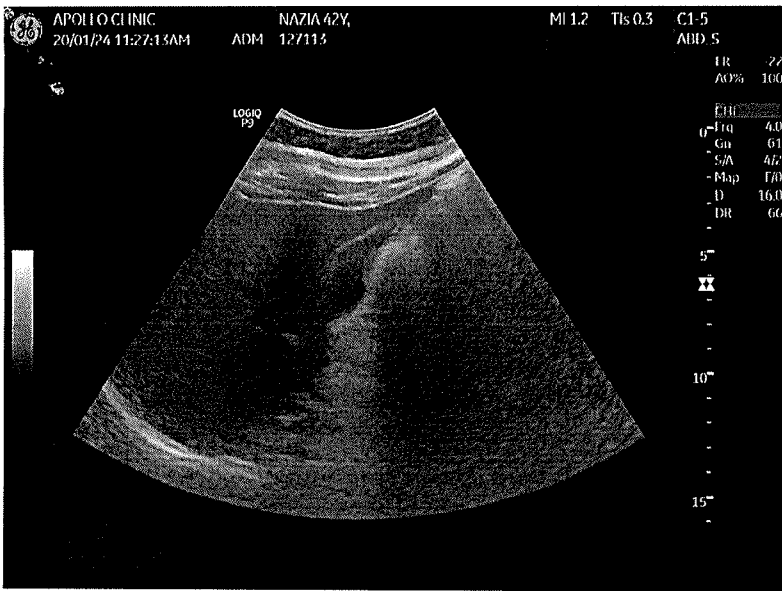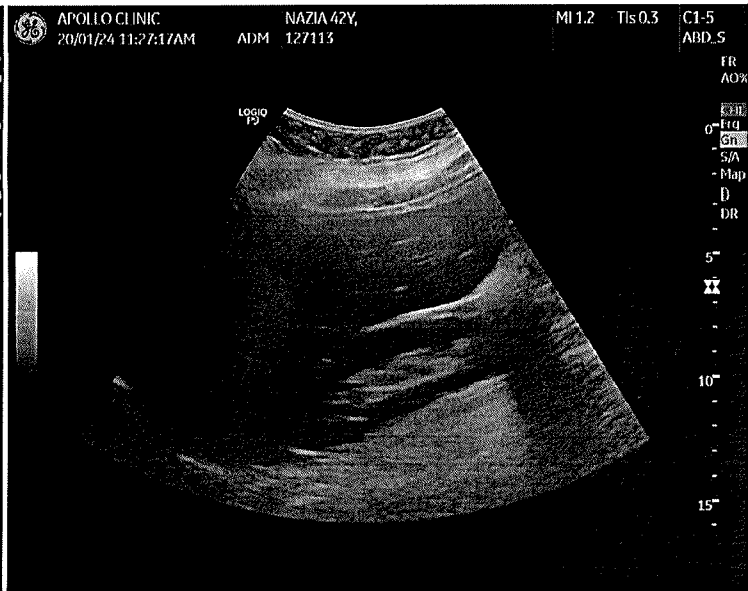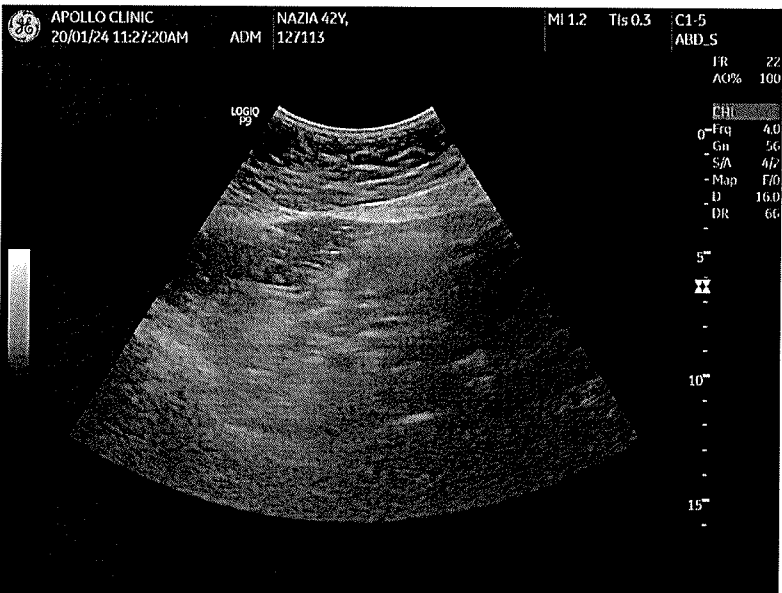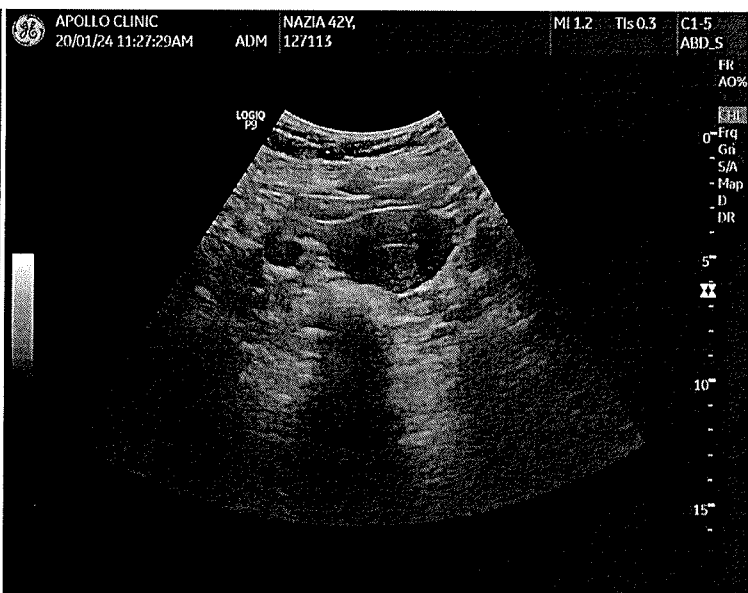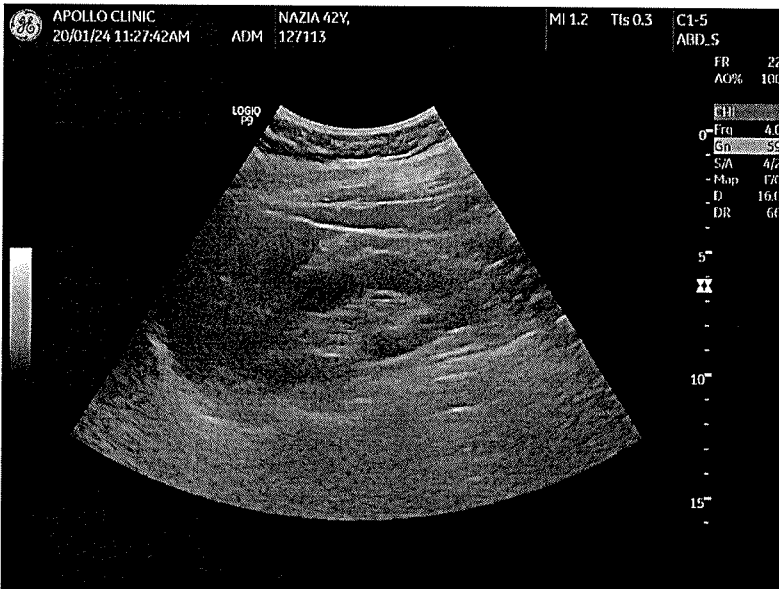

Personal Details
UHID: 00XHE1PU6S20MWW
PatientID: 127113
Name: MRS NAZIA SUL TANVA
Age: 42
Gender: Female
Mobile: 9513803922

**Pre-Existing Medical-
Conditions**

Symptoms

Vitals

Measurements
HR: 68 BPM
PR: 130 ms
PD: 109 ms
QRS: 69 ms
QRS Axis: 15 deg
QT/QTc: 377/401 ms

Report ID: AHLLP_00XHE1PU6S20MWW_V6S20MXXR

Interpretation

Normal sinus rhythm
Normal axis
T wave inversion in anterolateral leads
Possible anterolateral ischemia
Low voltage ECG
To correlate clinically

This trace is generated by KardiaScreen, Cloud-Connected, Portable, Digital, 6-12 Lead Scalable ECG Platform from MEDTRIX

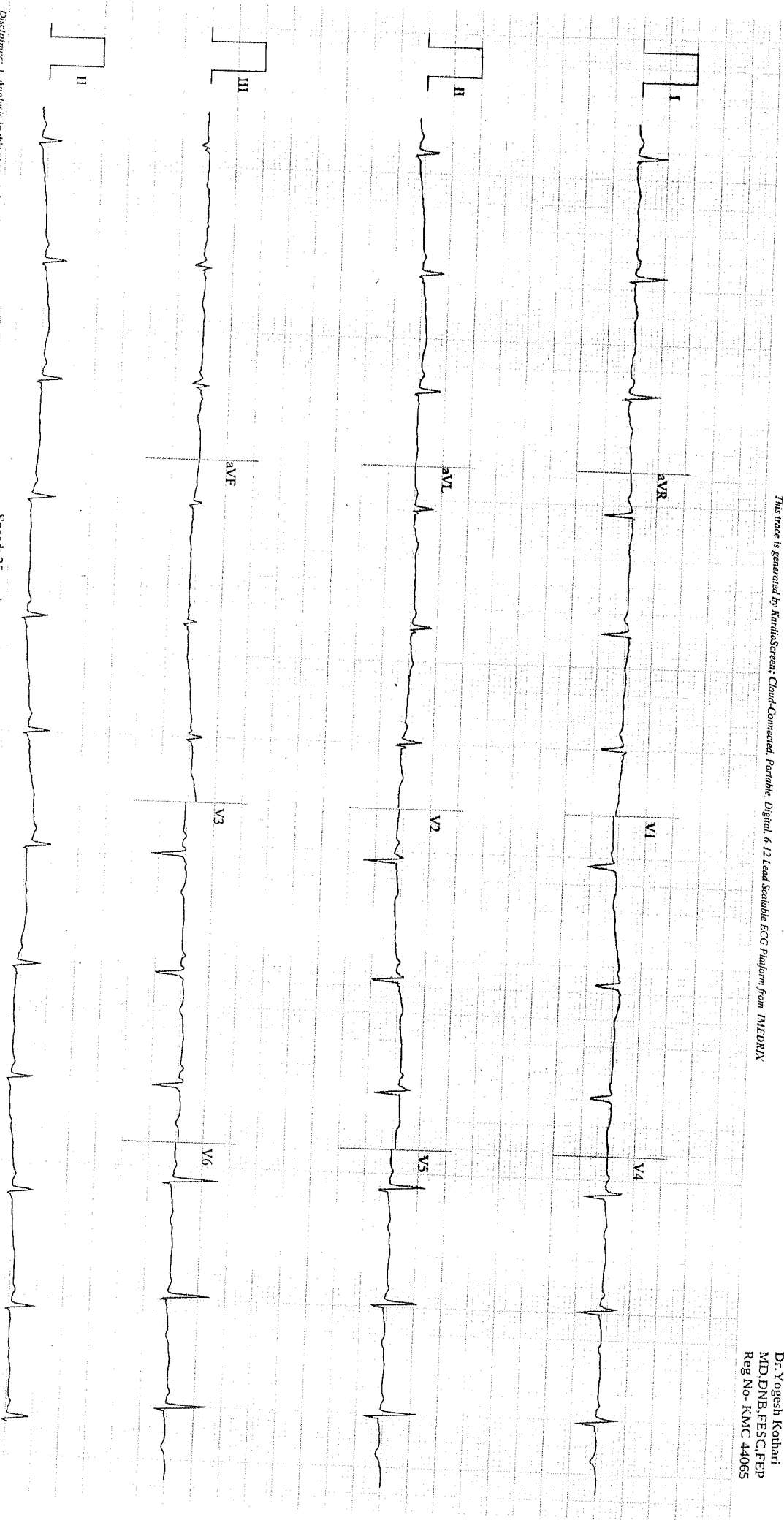

Disclaimer: 1. Analysis in this report is based on ECG alone and should be used as an adjunct to clinical history, symptoms and results of other non-invasive tests and must be interpreted by a qualified physician.
2. Normal ECG does not rule out heart disease. Abnormal ECG does not always mean severe heart disease. Comments & report is based on available data, clinical correlation is important.

Speed: 25 mm/sec F: 0.05 - 40 Hz Limb: 10 mm/mV Chest: 10 mm/mV

**Apollo Medical
Centre**
APOLLO COLLEGE OF MEDICAL SCIENCES
Authorized by
Yogesh
Dr. Yogesh Kohari
MD, DNB, FESC, FEP
Reg No- KMC 44065

Patient Name	: Mrs. Nazia Sultana	Age	: 42 Y F
UHID	: CELE.0000127113	OP Visit No	: CELEOPV332715
Reported on	: 20-01-2024 18:06	Printed on	: 20-01-2024 18:07
Adm/Consult Doctor	:	Ref Doctor	: SELF

DEPARTMENT OF RADIOLOGY

X-RAY CHEST PA


Both lung fields and hila are normal .
No obvious active pleuro-parenchymal lesion seen .
Both costophrenic and cardiophrenic angles are clear .
Both diaphragms are normal in position and contour .
Thoracic wall and soft tissues appear normal.

CONCLUSION :

No obvious abnormality seen

Printed on:20-01-2024 18:06

---End of the Report---


For **Dr. VIGNESH K**
MBBS, MD Radio-Diagnosis
Radiology

Apollo Health and Lifestyle Limited

(CIN - U85110TG2000PLC115819)

Regd. Office: 1-10-60/62, Ashoka Raghupathi Chambers, 5th Floor, Begumpet, Hyderabad, Telangana - 500 016.

Ph No: 040-4904 7777, Fax No: 4904 7744 | Email ID: enquiry@apollohl.com | www.apollohl.com

APOLLO CLINICS NETWORK KARNATAKA

Bangalore (Basavanagudi | Bellandur | Electronic City | Fraser Town | HSR Layout | Indira Nagar | JP Nagar | Kundalahalli | Koramangala | Sarjapur Road) **Mysore** (VV Mohalla)

Online appointments: www.apolloclinic.com

TO BOOK AN APPOINTMENT

 **1860 500 7788**

Government of India

नाज़िया सुल्ताना
Nazia Sultana
जन्म तिथि / DOB: 15/09/1981
महिला / FEMALE

8647 0143 4933

मेरा आधार, मेरी पहचान

Issue Date: 29/09/2013

आधार



 **011-41195959**

Dear MR. AHMED SYED ALTAF,

We have received your booking request for the following health checkup, please upload HRM Letter as soon as possible.

Upload HRM Letter

,

Booking Date : 15-01-2024

User Package Name : Mediwheel Full Body Health Checkup Female Above 40

Hospital Package Name : Mediwheel Full Body Annual Plus Check Advanced - Female

Health Check Code : PKG10000376

Name of Diagnostic/Hospital : Apollo Clinic - Electronic City

Address of Diagnostic/Hospital- : Apollo Clinic, 323/100, Opp.Ajmera infinity Apartment, Neeladri Nagar, Electronic city Phase -1, Electronic city - 560100

Appointment Date : 20-01-2024

Preferred Time : 8:00am

Member Information		
Booked Member Name	Age	Gender
Nazia Sultana	42 year	Female

We will get back to you with confirmation update shortly. Please find the package details as attached for your reference.

- Tests included in this Package** :
- Bmi Check
 - Pap Smear
 - Mammography
 - Ent Consultation
 - Dietician Consultation
 - Gynae Consultation
 - Thyroid Profile
 - ESR
 - Blood Glucose (Fasting)
 - General Physician Consultation
 - TMT OR 2D ECHO
 - Blood Group
 - Blood Glucose (Post Prandial)
 - Chest X-ray
 - ECG
 - USG Whole Abdomen
 - Eye Check-up consultation
 - Urine Sugar Fasting
 - Urine Sugar PP
 - Dental Consultation
 - Urine analysis
 - CBC
 - HbA1c
 - Lipid Profile



To,

The Coordinator,
Mediwheel (Arcofemi Healthcare Limited)
Helpline number: 011- 41195959

Dear Sir / Madam,

Sub: Annual Health Checkup for the employees of Bank of Baroda

This is to inform you that the following spouse of our employee wishes to avail the facility of Cashless Annual Health Checkup provided by you in terms of our agreement.

PARTICULARS OF HEALTH CHECK UP BENEFICIARY	
NAME	NAZIA SULTANA
DATE OF BIRTH	15-09-1981
PROPOSED DATE OF HEALTH CHECKUP FOR EMPLOYEE SPOUSE	16-01-2024
BOOKING REFERENCE NO.	23M106819100083722S
SPOUSE DETAILS	
EMPLOYEE NAME	MR. AHMED SYED ALTAF
EMPLOYEE EC NO.	106819
EMPLOYEE DESIGNATION	SINGLE WINDOW OPERATOR A
EMPLOYEE PLACE OF WORK	BANGALORE, KORAMANGALA
EMPLOYEE BIRTHDATE	16-08-1976

This letter of approval / recommendation is valid if submitted along with copy of the Bank of Baroda employee id card. This approval is valid from **11-01-2024** till **31-03-2024**. The list of medical tests to be conducted is provided in the annexure to this letter. Please note that the said health checkup is a **cashless facility** as per our tie up arrangement. We request you to attend to the health checkup requirement of our employee's spouse and accord your top priority and best resources in this regard. The EC Number and the booking reference number as given in the above table shall be mentioned in the invoice, invariably.

We solicit your co-operation in this regard.

Yours faithfully,

Sd/-

Chief General Manager
HRM Department
Bank of Baroda

(Note: This is a computer generated letter. No Signature required. For any clarification, please contact Mediwheel (Arcofemi Healthcare Limited))

