



भारत सरकार

Government of India



प्रदीप कुमार

Pradeep Kumar

जन्म तिथि / DOB : 15/08/1989

पुरुष / Male



3181 6017 2360

आधार - आम आदमी का अधिकार

9852 692509

Pradeep Kumar





Age / Gender: 32/Male
Patient ID: IDCD0303572122
Patient Name: Mr.PRADEEP KUMAR

Date and Time: 18th Oct 21 1:33 PM



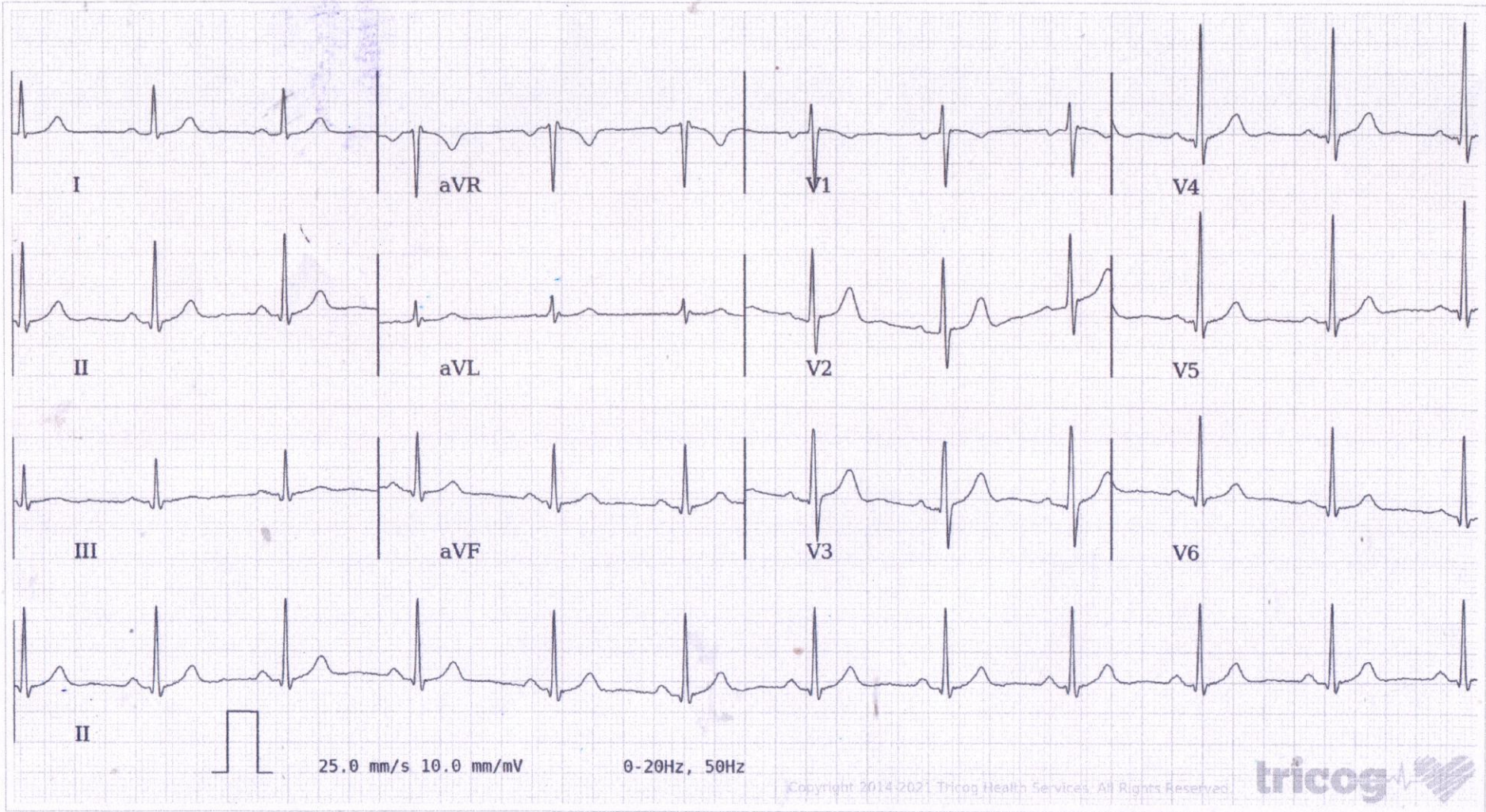

AR: 70 bpm VR: 70 bpm QRSD: 90 ms QT: 372 ms QTc: 401 ms PRI: 160 ms P-R-T: 56° 58° 48°

ECG Within Normal Limits: Sinus Rhythm, Normal Axis. Please correlate clinically.

AUTHORIZED BY

Dr. Charit
MD, DM: Cardiology

REPORTED BY

Dr Deepak

Disclaimer: Analysis in this report is based on ECG alone and should only be used as an adjunct to clinical history, symptoms and results of other invasive and non-invasive tests and must be interpreted by a qualified physician.

63382

94933