

(1)

प्रपत्र-6

[नियम 16(1) देखिये]

चालन अनुज्ञप्ति का प्रारूप

अनुज्ञप्तिधारक का नाम.....Deepak

.....Harsaran Lal

पुत्र / पत्नी / पुत्री.....Harsaran Lal

फोटोग्राफ के
नाम लिखा जाए
प्राधिकारी की
उसके हस्ताक्षर
भाग फोटोग्राफ
एक
ए





Age / Gender: 39/Male
Patient ID: IDCD0191582122
Patient Name: Mr.DEEPAK KUMAR GUPTA

Date and Time: 24th Jul 21 11:13 AM

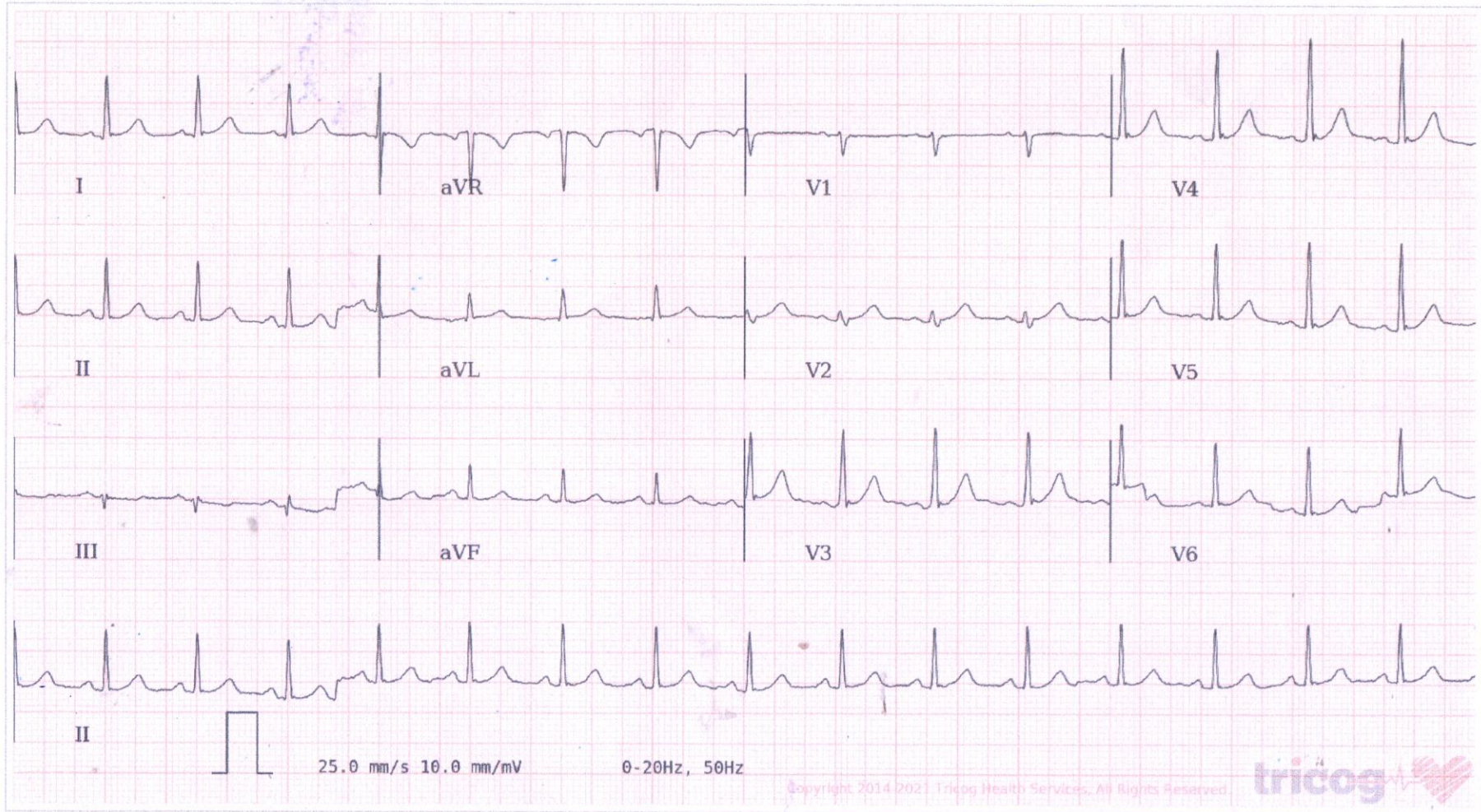

AR: 99 bpm VR: 99 bpm QRSD: 72 ms QT: 334 ms QTc: 428 ms PRI: 130 ms P-R-T: 67° 30° 21°

ECG Within Normal Limits: Sinus Rhythm, Normal Axis. Please correlate clinically.

AUTHORIZED BY

Dr. Charit
MD, DM: Cardiology

REPORTED BY

Dr Arunkumar Kakhandaki

Disclaimer: Analysis in this report is based on ECG alone and should only be used as an adjunct to clinical history, symptoms and results of other invasive and non-invasive tests and must be interpreted by a qualified physician.

63382