## SUBURBAN DIAGNOSTICS - G B ROAD, THANE WEST



Patient Name: LAXMI KAMBLE Patient ID: 2207819341 Date and Time: 19th Mar 22 9:31 AM

 $I = \begin{bmatrix} 1 & 1 & 1 \\ 0$ 

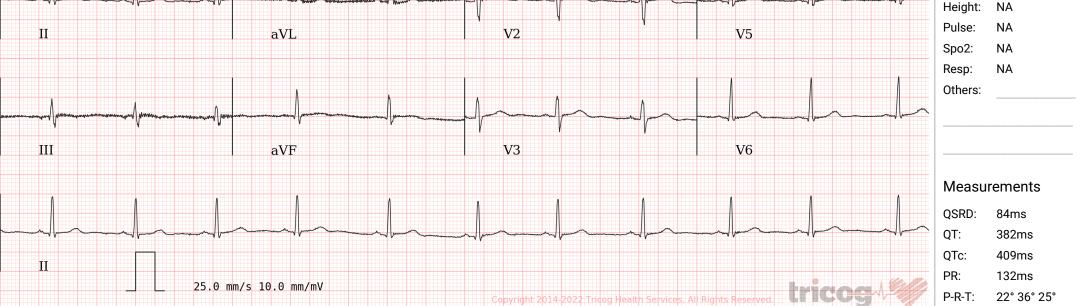

ECG Within Normal Limits: Sinus Rhythm, Normal Axis.Please correlate clinically.

REPORTED BY

35

Gender Female

Patient Vitals

Heart Rate 69bpm

NA

NA

Age

BP:

Weight:

2

years months days

2



DR SHAILAJA PILLAI MBBS, MD Physican MD Physican 49972

Disclaimer: 1) Analysis in this report is based on ECG alone and should be used as an adjunct to clinical history, symptoms, and results of other invasive and non-invasive tests and must be interpreted by a qualified physician. 2) Patient vitals are as entered by the clinician and not derived from the ECG.