

LETTER OF APPROVAL / RECOMMENDATION

To,

The Coordinator,
Mediwheel (Arcofemi Healthcare Limited)
Helpline number: 011- 41195959

Dear Sir / Madam,

Sub: Annual Health Checkup for the employees of Bank of Baroda

This is to inform you that the following employee wishes to avail the facility of Cashless Annual Health Checkup provided by you in terms of our agreement.

PARTICULARS	EMPLOYEE DETAILS
NAME	MR. PATEL ASHOK NARAN
EC NO.	52909
DESIGNATION	SINGLE WINDOW OPERATOR A
PLACE OF WORK	AHMEDABAD, THALTEJ
BIRTHDATE	01-01-1964
PROPOSED DATE OF HEALTH CHECKUP	10-03-2022
BOOKING REFERENCE NO.	21M52909100013898E

This letter of approval / recommendation is valid if submitted along with copy of the Bank of Baroda employee id card. This approval is valid from 07-03-2022 till 31-03-2022. The list of medical tests to be conducted is provided in the annexure to this letter. Please note that the said health checkup is a cashless facility as per our tie up arrangement. We request you to attend to the health checkup requirement of our employee and accord your top priority and best resources in this regard. The EC Number and the booking reference number as given in the above table shall be mentioned in the invoice, invariably.

We solicit your co-operation in this regard.

Yours faithfully,

Sd/-

Chief General Manager
HRM Department
Bank of Baroda

(Note: This is a computer generated letter. No Signature required. For any clarification, please contact Mediwheel (Arcofemi Healthcare Limited))



भारत सरकार

Unique Identification Authority of India
Government of India

नोंधणीनी ओळप / Enrollment No.: 2189/25766/11593

To
अशोकभाई नारणभाई पटेल
Ashokbhai Naranbhai Patel
block B 504 moti palace plus
Timbavadi
Timbavadi
Junagadh City Junagadh
Gujarat 362015
9428440512

04/12/2013
73314125



MD733141257FH



तमारे आधार नंबर / Your Aadhaar No. :

3104 7877 8495

मारे आधार, मारी ओळप



भारत सरकार

Government of India



अशोकभाई नारणभाई पटेल
Ashokbhai Naranbhai Patel
जंम तारीख / DOB : 01/01/1964
पुरुष / Male



3104 7877 8495

मारे आधार, मारी ओळप

Ashokbhai
Age: 58 years

No- 9428440592

Dr. Jinen M. Shah
DNB (Medicine) ECCS (USA)
Reg. No. G-20693



Patient's name	: ASHOKBHAI NARANBHAI PATEL	Age/Sex	: 58 Years/Male
Referred by	: Self	Reg. No	: 7757
Date	: 14/03/2022	Mobile	: 9428440592
Patient's Id	: AP604	Ref ID.	:

Fitness Certificate

GENERAL EXAMINATION

Height (cms) : 164

Weight (kgs) : 57.5

Blood Pressure : 124/84mmHg

Pulse :72 /Min

No Clubbing/Cynosis/Pallor/Pedel Oedem

Systemic Examination:

Cardio vascular System - S1,S2 Normal, No Murmur

Respiratory system - AEBE

Central Nervous System - No FND

Abdomen - Soft, Non Tender, No Organomegaly

This is an electronically authenticated report.
Note:(LL-Very Low, L-Low, HH-Very High)

Approved On : 14/03/2022 3:28:00 PM
Generated On : 14/03/2022 15:59




Dr Jinen M Shah
DNB (Medicine)FCCS (USA)

Patient's name : ASHOKBHAI NARANBHAI PATEL Age/Sex : 58 Years/Male
 Referred by : Self Reg. No : 7757
 Date : 14-03-2022 Mobile : 9428440592
 Patient's Id : AP604 Ref ID. :

HEMOGRAM REPORT

Performed on 5-Part Fully Auto Hematology Analyzer SIEMENS ADVIA 2120i)

Test	Result	Unit	Biological Reference Interval
Sample Type:	EDTA		
Haemoglobin:	14.0	gm/dL	13.5 - 18.0
Total WBC Count:	6290	/microlitre	4000 - 10500
Platelets Count:	264000	/microlitre	1,50,000 - 4,50,000
Differential Count:			
Neutrophils:	74	%	40-80
Lymphocytes:	17	%	20-40
Eosinophils:	04	%	Upto 6
Monocytes:	05	%	2-10
Basophils:	00	%	<1-2
RBC indices:			
RBC Count:	4.85	*10 ⁶ /microL	4.5 - 5.5
HCT:	43.0	%	40 - 50
MCV:	88.6	fL	83-101
MCH:	28.9	pg	27-32
MCHC:	32.7	%	31.5-34.5
RDW:	13.0	%	11.6 - 14.0
Erythrocytes Sedimentation Rate(ESR): (By AUTO ESR-10, USA)			
ESR 1st Hr:	02	mm	2 - 15 mm in 1Hr.
Thick Smear Preparation:			
Haemoparasite:	Malarial parasites are not seen.		
Peripheral Smear Examination:			
RBCs:	Normocytic & Normochromic.		
Platelet:	Platelet adequate & normal on smear.		

End of Report

Dr. KEYUR Patel
M.B.DCP

This is an electronically authenticated report.
 Note:((LL-Very Low, L-Low, HH-Very High)

Approved On : 14-03-2022 14:46:00
 Generated On : 15-03-2022 12:27



Patient's name : ASHOKBHAI NARANBHAI PATEL
Referred by : Self
Date : 14-03-2022
Patient's Id : AP604

Age/Sex : 58 Years/Male
Reg. No : 7757
Mobile : 9428440592
Ref ID. :

GLYCOSYLATED HAEMOGLOBIN (HbA1C) ESTIMATION

Test	Result	Unit	Biological Reference Interval
Sample Type: EDTA			
Glycosylated Haemoglobin (HbA1C)	6.10	%	Pre-Diabetic (Adult): 5.7 - 6.4 Diabetic (Adult): >6.5 Therapeutic goal for glycemic control: <7.0
Mean Blood Glucose Level (An average of 2 -3 Months)	128.37		

Method : HPLC on D-10, Bio-Rad,USA

INTERPRETATION:

- * Blood sample can be drawn at any time. Fasting is not required.
- * Reflects average blood sugar levels for the 2 to 3 months period before the test.
- * Provides information for evaluating diabetic treatment modalities and tracks control of blood glucose of particular value in diabetic children, diabetics in whom the renal threshold for glucose is abnormal, unstable insulin dependent diabetics where blood sugars vary markedly from day to day.
- * High value in poorly controlled DM and moves towards normal in patients with optimal control.

----- End of Report -----


Dr. KEYUR Patel
M.B.DCP

This is an electronically authenticated report.
Note:((LL-Very Low, L-Low, HH-Very High)

Approved On : 14-03-2022 14:46:00
Generated On : 15-03-2022 12:27



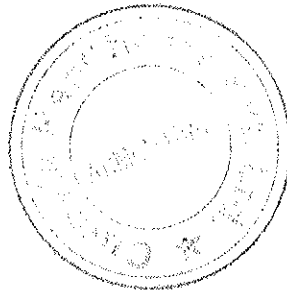

Patient's name : ASHOKBHAI NARANBHAI PATEL Age/Sex : 58 Years/Male
Referred by : Self Reg. No : 7757
Date : 14-03-2022 Mobile : 9428440592
Patient's Id : AP604 Ref ID. :

BLOOD GROUP

Sample Type: EDTA
ABO Group : "AB"
Rh Type : Positive

BLOOD GLUCOSE LEVEL

Test	Result	Unit	Biological Reference Interval
Sample Type:	Flouride		
Fasting Blood Glucose (Hexokinase) Collection Time:	91.1	mg/dl	70-110
Collection Time: Post Prandial Blood Glucose (2 Hrs) (Hexokinase)	90.9	mg/dl	80-140

Tests Performed on Fully Auto DRY Chemistry Analyzer VITROS-250

----- End of Report -----


Dr. KEYUR Patel
M.B.DCP

This is an electronically authenticated report.
Note:((LL-Very Low, L-Low, HH-Very High)

Approved On : 14-03-2022 14:46:00
Generated On : 15-03-2022 12:27

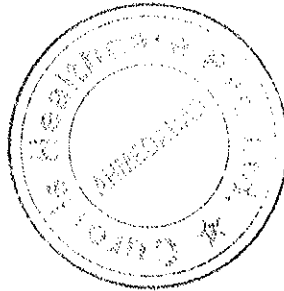

Patient's name : ASHOKBHAI NARANBHAI PATEL Age/Sex : 58 Years/Male
 Referred by : Self Reg. No : 7757
 Date : 14-03-2022 Mobile : 9428440592
 Patient's Id : AP604 Ref ID. :

LIPID PROFILE

(Performed on Semi Auto Chemistry Analyzer BeneSphera)

Test	Result	Unit	Biological Reference Interval
Sample Type: Fasting Serum			
S.Cholesterol (Oxidase Peroxidase)	159	mg/dL	< 200 Desirable 200-239 Boderline High > 240 High
S.HDLC (Direct) (Phosphotungsstic Acid)	55.5	mg/dL	< 40 Low > 60 High
S.Triglyceride (GPO-POD)	74.8	mg/dL	< 150 mg/dl Normal 150-199 Boderline High 200-499 High > 500 Very High
S.VLDL (Calculated)	14.96	mg/dL	10-40 Normal
S.LDLC (Calculated)	88.54	mg/dL	< 100 Optimal 100-129 Near to above optimal 130-159 Boderline high 160-189 High >190 Very High
S.Cholesterol / HDLC Ratio (Calculated)	2.86		< 4 Normal 4-6 Borderline 6-8 Risklevel > 8 High Risk
S.LDLC / HDLC Ratio (Calculated)	1.6		< 3 Normal 3-4 Borderline 4-6 Risk Level > 6 High Risk
Cholesterol / HDLC Ratio (Calculated)	2.86		< 3.5 Normal
Triglyceride / HDLC Ratio (Calculated)	1.35		< 2 Normal > 4 Risk Level > 6 High Risk
Non HDLC (Calculated)	103.5		< 130 Normal 130 - 159 Near Normal 160 - 189 Borderline 190 - 219 Risklevel > 220 High Risk



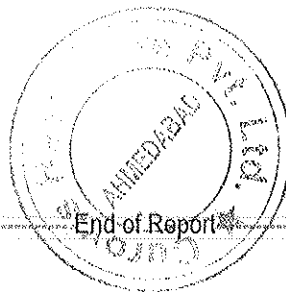

(Signature)

Dr. KEYUR Patel
M.B.DCP

This is an electronically authenticated report.
 Note:((LL-Very Low, L-Low, HH-Very High)

Approved On : 14-03-2022 14:46:00
 Generated On : 15-03-2022 12:27

Patient's name : **ASHOKBHAI NARANBHAI PATEL** Age/Sex : 58 Years/Male
 Referred by : **Self** Reg. No : 7757
 Date : 14-03-2022 Mobile : 9428440592
 Patient's Id : AP604 Ref ID. :

LIVER FUNCTION TEST

(Performed on Fully Auto DRY Chemistry Analyzer VITROS-250)

Test	Result	Unit	Biological Reference Interval
Sample Type: Serum			
S.Bilirubin			
Total Bilirubin	0.76	mg/dl	0 - 1.2
(Azobilirubin)			
Conjugated Bilirubin	0.22	mg/dl	0 - 0.4
(Dual Wavelength spectrophotometric)			
Unconjugated Bilirubin	0.54	mg/dl	0.0 - 1.1
(Dual Wavelength spectrophotometric)			
S.G.P.T. (ALT)	14.4	IU/L	0 - 49
(Kinetic with Pyridoxal 5-Phosphate)			
S.G.O.T. (AST)	22.3	IU/L	Up to 46
(Kinetic with Pyridoxal 5-Phosphate)			
S.ALP (Alkaline Phosphatase)	123.0	U/L	80 - 306
(4-Nitrophenyl phosphate)			
S.Protein			
Total Protein	6.44	gm/dl	6.3 - 8.2
(Biuret)			
Albumin	5.06	gm/dl	3.5 - 5.2
(BCG)			
Globulin	1.38	gm/dl	1.9 - 3.5
(Calculated)			
Albumin Globulin Ratio	3.67		
S.GammaGT	15.5	IU/L	15-73
(L-Gamma Glutamyl-4-Nitroanilide)			

SERUM LDH LEVEL

Test	Result	Unit	Biological Reference Interval
Sample Type: Serum			
LDH Activity (Lactate Dehydrogenase):	198.4	U/L	120 - 246
Pyruvate to lactate Kinetic Method			

#Tests Performed on Fully Auto **DRY Chemistry Analyzer VITROS-250**



Dr. KEYUR Patel
M.B.DCP

End of Report



This is an electronically authenticated report.
 Note:((LL-Very Low, L-Low, HH-Very High)

Approved On : 14-03-2022 14:46:00
 Generated On : 15-03-2022 12:27

Patient's name : ASHOKBHAI NARANBHAI PATEL Age/Sex : 58 Years/Male
Referred by : Self Reg. No : 7757
Date : 14-03-2022 Mobile : 9428440592
Patient's Id : AP604 Ref ID. :

RENAL FUNCTION TEST

(Performed on Fully Auto DRY Chemistry Analyzer VITROS-250)

Test	Result	Unit	Biological Reference Interval
Sample Type: Serum			
S.Urea (Urease with indicator dye)	39.3	mg/dl	Male: 19.6-43.6 Female: 15.2-37.0
S.Creatinine (Enzymatic)	1.00	mg/dL	0.55 - 1.30
S.Uric Acid (Uricase)	5.00	mg/dL	Male: 3.5-8.5 Female: 2.5-6.2

----- End of Report -----


Dr. KEYUR Patel
M.B.DCP

This is an electronically authenticated report.
Note:((LL-Very Low, L-Low, HH-Very High)

Approved On : 14-03-2022 14:46:00
Generated On : 15-03-2022 12:27



Patient's name : ASHOKBHAI NARANBHAI PATEL Age/Sex : 58 Years/Male
 Referred by : Self Reg. No : 7757
 Date : 14-03-2022 Mobile : 9428440592
 Patient's Id : AP604 Ref ID. :

THYROID FUNCTION TEST
(by CLIA on SIEMENS ADVIA Centaur XP)

Test	Result	Unit	Biological Reference Interval
Sample Type: Serum			
S.T3 (Total Triiodothyronine by CLIA)	1.34	ng/mL	1 - 23 Months: 1.17 - 2.39 2 - 12 Years: 1.05 - 2.07 13 - 20 Years: 0.86 - 1.92 Adult: 0.6 - 1.81
S.T4 (Total Thyroxine by CLIA)	6.70	mcg/dL	3.2 - 12.6
S.TSH (Thyroid Stimulating Hormone by CLIA)	7.291	microU/mL	0-12 Yrs: 0.77 - 5.64 12-19 Yrs: 0.75-3.69 19-100 Yrs: 0.35 -5.50

Prostate Specific Antigen
(Carried out on miniVIDAS, Biomerieux)

Test	Result	Unit	Reference Interval
S.PSA : (Prostate Specific Antigen)	0.460	ng/ml	M : Healthy Male upto 4.00

End of Report

Dr. KEYUR Patel
M.B.DCP

This is an electronically authenticated report.
Note:((LL-Very Low, L-Low, HH-Very High)

Approved On : 14-03-2022 14:46:00
Generated On : 15-03-2022 12:27



Patient's name : ASHOKBHAI NARANBHAI PATEL
Referred by : Self
Date : 14-03-2022
Patient's Id : AP604

Age/Sex : 58 Years/Male
Reg. No : 7757
Mobile : 9428440592
Ref ID. :

URINE ROUTINE ANALYSIS

Sample Type: Fresh Urine

Physical Examination

(Naked Eye Observation)

	Result	Biological Ref. Value
Amount	20 ml	>10 ml
Colour	Pale Yellow	Pale Yellow
Appearance	Clear	Clear

Chemical Examination

pH (Dip stick)	6.	4.5-8.0
Specific Gravity (Bromothymol Blue)	1.015	1.002-1.030
Albumin (Tetrabromophenol)	Absent	Absent
Glucose (Specific Glucose Oxidase/Peroxidase)	Absent	Absent
Bilirubin (Azo-coupling reaction)	Absent	Absent
Acetone (Sodium Nitroprusside Reaction)	Absent	Absent
Urobilinogen (Modified Ehrlich Reaction)	Absent	Absent
Nitrites (Diazotization Reaction)	Absent	Absent

Microscopic Examination

(After centrifugation at 1500 RPM for 10min./hpf)

Pus Cells(WBCs)	1 - 2	Absent
Red Blood Cells(RBCs)	Absent	Absent
Epithelial cells	1 - 2	
T. Vaginals	Absent	Absent
Spermatozoa	Absent	Absent
Casts	Absent	Absent
Crystals	Absent	Absent
Amorphous Material	Absent	Absent

End of Report

Dr. KEYUR Patel
M.B.DCP

This is an electronically authenticated report.
Note:((LL-Very Low, L-Low, HH-Very High))

Approved On : 14-03-2022 14:46:00
Generated On : 15-03-2022 12:27



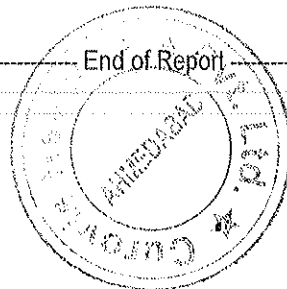

Patient's name : ASHOKBHAI NARANBHAI PATEL
Referred by : Self
Date : 14/03/2022
Patient's Id : AP604

Age/Sex : 58 Years/Male
Reg. No : 7757
Mobile : 9428440592
Ref ID. :

Electrocardiogram

Findings

Normal Sinus Rhythm.

Within Normal Limit.

----- End of Report -----

This is an electronically authenticated report.
Note:((LL-Very Low, L-Low, HH-Very High)

Approved On : 14/03/2022 3:28:00 PM
Generated On : 14/03/2022 15:31

Dr Jinen M Shah
DNB (Medicine)FCCS (USA)

Rshokhhat
Patel
4
58 years
164 cm / 57 kg
Male

HR 72/min
RR 836 ms
P 96 ms
PR 156 ms
QR5 78 ms
QT 350 ms
QTc 385 ms
(Bazett)
10 mm/mV

Axix: 90°
P 80°
T 65°
P (II) 0.21 mV
S (V1) -0.56 mV
R (V5) 1.25 mV
Sokol. 1.91 mV



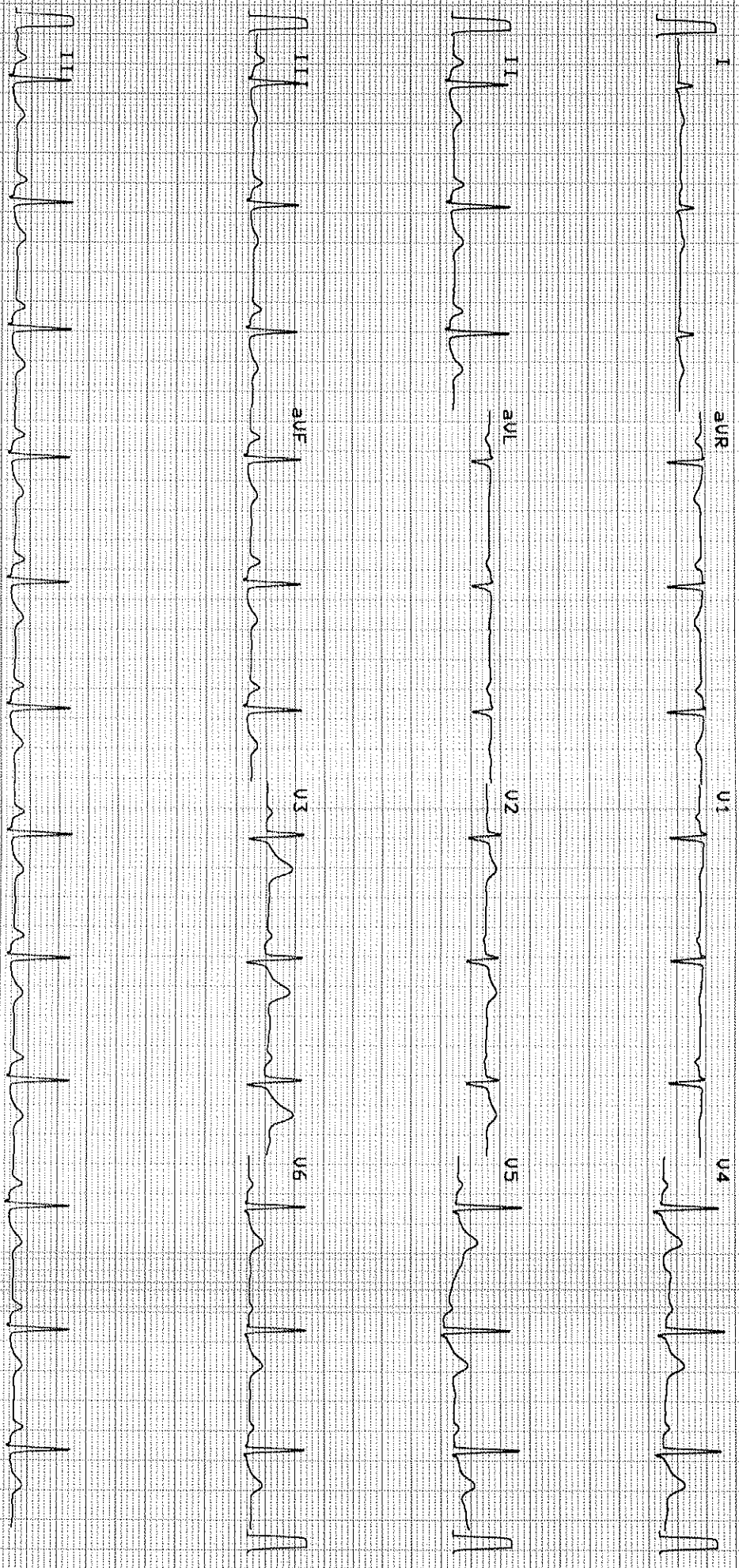

10 mm/mV
25 mm/s

SCM1150 0.05-25 Hz F50 GCF GR5 14.0K 2000 09:20:05

CURIOUS HEALTHCARE

Handwritten signature

QT-1070100 1 24 P

Patient's name	: ASHOKBHAI NARANBHAI PATEL	Age/Sex	: 58 Years/Male
Referred by	: Self	Reg. No	: 7757
Date	: 14/03/2022	Mobile	: 9428440592
Patient's Id	: AP604	Ref ID.	:

2D Echo Colour Doppler

OBSERVATION:

2 D Echo and color flow studies were done in long and short axis, apical and Sub costal views.

1. Normal LV size. No RWMA at rest.
2. Normal RV and RA. Mild Concentric LVH.
3. All Four valves are structurally normal.
4. Good LV systolic function. LVEF = 60%.
5. Reduced LV Compliance.
6. Trivial TR. Mild MR. No AR.
7. Mild PAH. RVSP = 40 mmHG.
8. Intact IAS and IVS.
9. No Clot, No Vegetation.
10. No pericardial effusion.

CONCLUSION

1. Normal LV size with Good LV systolic function.
2. Mild Concentric LVH . Reduced LV Compliance
3. Trivial TR with Mild PAH. Mild MR. No AR
4. No RWMA at rest.

This echo doesn't rule out any kind of congenital cardiac anomalies.

End of Report



Dr Jinen M Shah
DNB (Medicine) FCCS (USA)

This is an electronically authenticated report.
Note: (LL-Very Low, L-Low, HH-Very High)

Approved On : 14/03/2022 3:56:00 PM
Generated On : 14/03/2022 15:59

Patient's name : ASHOKBHAI NARANBHAI PATEL	Age/Sex : 58 Years/Male
Referred by : Self	Reg. No : 7757
Date : 14/03/2022	Mobile : 9428440592
Patient's Id : AP604	Ref ID. :

X RAY CHEST PA

Both lung fields appear clear.

No evidence of any active infiltrations or consolidation.

Cardiac size appears within normal limits.

Both costo-phrenic angles appear free of fluid.

Both domes of diaphragm appear normal.

COMMENT: No significant abnormality is detected.

----- End of Report -----

This is an electronically authenticated report.
Note: (LL-Very Low, L-Low, HH-Very High)

Approved On : 14/03/2022 1:01:00 PM
Generated On : 14/03/2022 13:01

Atul Patel

Dr. Atul Patel

MD Radio-Dignosis



Patient's name : ASHOKBHAI NARANBHAI PATEL Age/Sex : 58 Years/Male
Referred by : Self Reg. No : 7757
Date : 14/03/2022 Mobile : 9428440592
Patient's Id : AP604 Ref ID. :

USG ABDOMEN

Liver appears normal in size, show homogenous parenchymal echo. No evidence of focal solid or cystic lesion seen. No evidence of dilatation of intra-hepatic biliary or portal radicals. PV is normal in caliber.
Gall bladder is normally distended. No evidence of calculus or mass seen. Gall bladder wall thickness appears normal.
Pancreas Visualized portion appears normal in size and echopattern. No evidence of focal lesions.
Spleen appears normal in size & normal in echopattern. No evidence of focal lesions.
Both kidneys are normal in size, shape and position. C.M. differentiation on both sides is maintained. No evidence of hydronephrosis, calculus or solid mass on either side.

Urinary bladder contour is normal, No evidence of calculus or mass.

Prostate is normal in size and show homogenous echo, outline is smooth.

No evidence of para-aortic lymph adenopathy.
No evidence of dilated small bowel loops.
No evidence of free fluid in peritoneal cavity.

COMMENTS :
NO SIGNIFICANT ABNORMALITY DETECTED.

----- End of Report -----

Atul Patel
Dr. Atul Patel
MD Radio-Dignosis

This is an electronically authenticated report.
Note:(LL-Very Low, L-Low, HH-Very High)

Approved On : 14/03/2022 1:36:00 PM
Generated On : 14/03/2022 13:36



Patient's name : ASHOKBHAI NARANBHAI PATEL
Referred by : Self
Date : 14/03/2022
Patient's Id : AP604

Age/Sex : 58 Years/Male
Reg. No : 7757
Mobile : 9428440592
Ref ID. :

Eye Check - Up

RIGHT EYE

SP: -9.00
CY: +0.00
AX: 00

LEFT EYE

SP: -8.25
CY: -1.00
AX: 36

	Without Glasses	With Glasses
Right Eye	6/60	6/18
Left Eye	6/60	6/18

Near Vision: Right Eye -N/6, Left Eye - N/6

Fundus Examination: Within Normal Limits.

Colour Vision: Normal

Comments: Normal

Dr.Kejal Patel
MB,DO(Ophth)

Approved On : 14/03/2022 2:44:00 PM
Generated On : 14/03/2022 15:31

CLIENT NAME- ASHOK PATEL.

AGE:- 58Y/ M

Date:-14/03/2022.

AUDIOGRAM



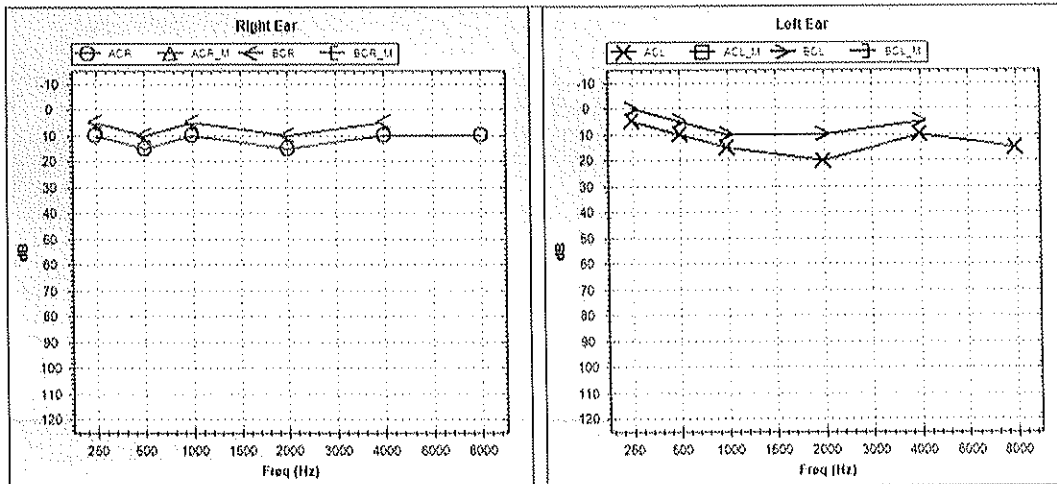

EAR	MODE		Air Conduction		Bone Conduction		Colour Code	Threshold In dB	RIGHT	LEFT
	Masked	UnMasked	Masked	UnMasked	Masked	UnMasked				
LEFT	<input type="checkbox"/>	<input checked="" type="checkbox"/>	<input type="checkbox"/>	<input checked="" type="checkbox"/>	Blue		AIR CONDUCTION	11.5	11.5	
RIGHT	<input checked="" type="checkbox"/>	<input type="checkbox"/>	<input type="checkbox"/>	<input checked="" type="checkbox"/>	Red		BONE CONDUCTION			
NO RESPONSE : Add ↓ below the respective symbols								SPEECH		

Comments:-

Bilateral Hearing Sensitivity Within Normal Limits.

