SUBURBAN DIAGNOSTICS - BORIVALI WEST



Patient Name: BHARDWAJ KESHAV Patient ID: 2122801028 Date and Time: 16th Aug 21 10:23 AM

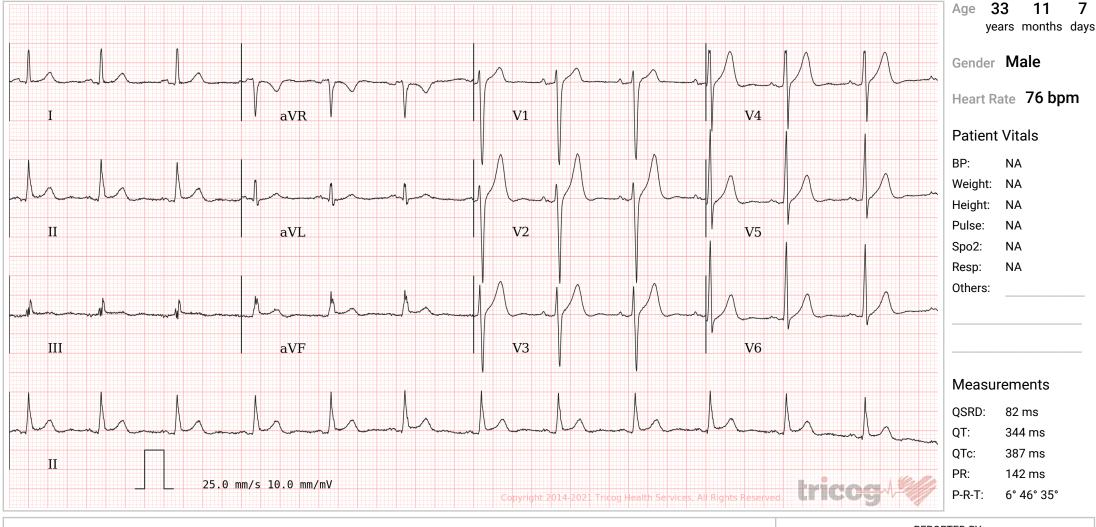

ECG Within Normal Limits: Sinus Rhythm, Normal Axis.Please correlate clinically.

REPORTED BY

hr.

Dr Nitin Sonavane M.B.B.S.AFLH, D.DIAB,D.CARD Consultant Cardiologist 87714

Disclaimer: 1) Analysis in this report is based on ECG alone and should be used as an adjunct to clinical history, symptoms, and results of other invasive and non-invasive tests and must be interpreted by a qualified physician. 2) Patient vitals are as entered by the clinician and not derived from the ECG.