

YOUR CLINICAL TEST RESULTS

Mrs. RUKMANI RAMAKRISHNAN

FEMALE / 32 Yrs / AHS.0000254804 / AHS42267

MEDIWHEEL FULL BODY HC FEMALE BELOW 40

Date : 11/11/2022

ERYTHROCYTE SEDIMENTATION RATE (ESR)

Test Name	Result	Unit	Level	Range
ERYTHROCYTE SEDIMENTATION RATE (ESR) [Capillary photometry]	26 *	mm/1st hr	●	0-20

URINE ROUTINE (CUE)

Test Name	Result	Unit	Level	Range
Color : (Physical examination)	PALE YELLOW			
Volume : (Physical examination)	30	ml		
Appearance (Physical examination)	CLEAR			
pH (Double indicator- Automated)	6.5		●	5.5-7.0
Specific Gravity (Pka change- Automated)	1.005		●	1.005-1.025
Protein : (Protein error of indicator- Automated)	NEGATIVE			
Glucose: (GOD-POD - Automated)	NEGATIVE			
Ketone (Rothera - Automated)	NEGATIVE			
Bile Pigments: (Diazotization-Automated)	NEGATIVE			
Urobilinogen (Ehrlich reaction- Automated)	NORMAL			
Blood : (Peroxidase-Automated)	NEGATIVE			
Nitrate: (Greiss reaction- Automated)	NEGATIVE			
Leucocyte Esterases (Hydrolysis - Automated)	TRACE			
RBC (Microscopy)	Nil	Cells/hpf		
Pus Cells (Microscopy)	4-6 /h.p.f	/HPF		0-5

● Within Normal Range ● Borderline High/Low ● Outside Range

YOUR CLINICAL TEST RESULTS

Mrs. RUKMANI RAMAKRISHNAN

FEMALE / 32 Yrs / AHS.0000254804 / AHSHC42267

MEDIWHEEL FULL BODY HC FEMALE BELOW 40

Date : 11/11/2022

Epithelial Cells (Microscopy)	4-6 /h.p.f
Casts: (Microscopy)	NIL
Crystals: (Microscopy)	NIL

CBC

Test Name	Result	Unit	Level	Range
Hemoglobin (Photometry)	12.5	g/dL	●	11.5-15.5
RBC COUNT (Electrical impedance)	4.28	x(10) ¹² /l	●	3.7-4.8
Packed cell volume (Calculated)	38	%	●	34-46
WBC Count (Impedance)	5.6	x(10) ⁹ /l	●	4-11
Neutrophils (Flowcytometry/ Microscopy)	52	%	●	40-80
Lymphocytes (Flowcytometry/ Microscopy)	36	%	●	20-40
Monocytes (Flowcytometry/ Microscopy)	06	%	●	2-10
Eosinophils (Flowcytometry/ Microscopy)	06	%	●	1-6
Basophils (Flowcytometry/ Microscopy)	00	%	●	0-2
Platelet Count (Electrical impedance)	325	x(10) ⁹ /l	●	150-450

BLOOD GROUPING AND TYPING (ABO and Rh)

Test Name	Result	Unit	Level	Range
BLOOD GROUP	O			
Rh (D) Type:	POSITIVE			

● Within Normal Range ● Boderline High/Low ● Outside Range

YOUR CLINICAL TEST RESULTS

Mrs. RUKMANI RAMAKRISHNAN

FEMALE / 32 Yrs / AHS.0000254804 / AHSHC42267

MEDIWHEEL FULL BODY HC FEMALE BELOW 40

Date : 11/11/2022

Method: COLUMN AGGLUTINATION

LIVER FUNCTION TEST (PACKAGE)

Test Name	Result	Unit	Level	Range
ALT(SGPT) - SERUM	9	U/L	●	5-35

Test Name	Result	Unit	Level	Range
ALBUMIN - SERUM	4.3	g/dL	●	3.5-5.2
GLOBULIN - SERUM - CALCULATED	2.5	g/dL	●	2.0-4.0
ALBUMIN:GLOBULIN (RATIO) - CALCULATED	1.7		●	0.8-2.0

Test Name	Result	Unit	Level	Range
ALKALINE PHOSPHATASE - SERUM	56.3	U/L	●	30.0-120.0

Test Name	Result	Unit	Level	Range
AST (SGOT) - SERUM	17	U/L	●	5-35

Test Name	Result	Unit	Level	Range
BILIRUBIN, TOTAL - SERUM	0.5	mg/dL	●	0.3-1.20

NEPHROLOGY RENAL PROFILE (FASTING)

● Within Normal Range ● Boderline High/Low ● Outside Range

YOUR CLINICAL TEST RESULTS

Mrs. RUKMANI RAMAKRISHNAN

FEMALE / 32 Yrs / AHS.0000254804 / AHS42267

MEDIWHEEL FULL BODY HC FEMALE BELOW 40

Date : 11/11/2022

Test Name	Result	Unit	Level	Range
CHLORIDE - SERUM	109	mmol/L	●	101-109.0

LIPID PROFILE TEST (PACKAGE)

Test Name	Result	Unit	Level	Range
Total Cholesterol	132	mg/dL	●	0-200

NEPHROLOGY RENAL PROFILE (FASTING)

Test Name	Result	Unit	Level	Range
CREATININE - SERUM	0.62	mg/dL	●	0.51-0.95

LIVER FUNCTION TEST (PACKAGE)

Test Name	Result	Unit	Level	Range
GGTP: GAMMA GLUTAMYL TRANSPEPTIDASE - SERUM	16	U/L	●	10-38

NEPHROLOGY RENAL PROFILE (FASTING)

Test Name	Result	Unit	Level	Range
Glucose - Plasma (Fasting)	89	mg/dL	●	74-100

GLUCOSE - SERUM / PLASMA (POST PRANDIAL)

Test Name	Result	Unit	Level	Range
Glucose - Plasma (POST PRANDIAL)	104	mg/dL	●	80-140

● Within Normal Range ● Borderline High/Low ● Outside Range

YOUR CLINICAL TEST RESULTS

Mrs. RUKMANI RAMAKRISHNAN

FEMALE / 32 Yrs / AHS.0000254804 / AHSHC42267

MEDIWHEEL FULL BODY HC FEMALE BELOW 40

Date : 11/11/2022

GLYCOSYLATED HEMOGLOBIN (HBA1C) - WHOLE BLOOD

Test Name	Result	Unit	Level	Range
Glycosylated Hemoglobin (HbA1c)	5.3	%	●	4.0-6.0

LIPID PROFILE TEST (PACKAGE)

Test Name	Result	Unit	Level	Range
HDL CHOLESTEROL - SERUM	43	mg/dL	●	"Low : <40High: >59"

Test Name	Result	Unit	Level	Range
LDL Cholesterol (Direct LDL)	100	mg/dL	●	0-100

NEPHROLOGY RENAL PROFILE (FASTING)

Test Name	Result	Unit	Level	Range
POTASSIUM - SERUM	5.0	mmol/L	●	3.5-5.1

LIVER FUNCTION TEST (PACKAGE)

Test Name	Result	Unit	Level	Range
PROTEIN TOTAL - SERUM	6.8	g/dL	●	6.3-8.1

NEPHROLOGY RENAL PROFILE (FASTING)

Test Name	Result	Unit	Level	Range	
			● Within Normal Range	● Boderline High/Low	● Outside Range

YOUR CLINICAL TEST RESULTS

Mrs. RUKMANI RAMAKRISHNAN

FEMALE / 32 Yrs / AHS.0000254804 / AHSHC42267

MEDIWHEEL FULL BODY HC FEMALE BELOW 40

Date : 11/11/2022

SODIUM - SERUM	141	mmol/L	●	136-146
----------------	-----	--------	---	---------

THYROID PROFILE - I(T3,T4 AND TSH)

Test Name	Result	Unit	Level	Range
TOTAL T3: TRI IODOTHYRONINE - SERUM	117	ng/dL	●	87-178

Test Name	Result	Unit	Level	Range
TOTAL T4: THYROXINE - SERUM	11.58	µg/dL	●	4.87-11.72

LIPID PROFILE TEST (PACKAGE)

Test Name	Result	Unit	Level	Range
Triglycerides - Serum	90	mg/dL	●	0-150
TOTAL CHOLESTEROL/HDL CHOLESTEROL RATIO(Calculated)	3.1		●	0.0-100

THYROID PROFILE - I(T3,T4 AND TSH)

Test Name	Result	Unit	Level	Range
THYROID STIMULATING HORMONE [TSH]	3.04	µIU/mL	●	0.35-4.94

NEPHROLOGY RENAL PROFILE (FASTING)

Test Name	Result	Unit	Level	Range
UREA - SERUM / PLASMA	15.4	mg/dL	●	8.00-19.00

● Within Normal Range ● Borderline High/Low ● Outside Range

YOUR CLINICAL TEST RESULTS

Mrs. RUKMANI RAMAKRISHNAN

FEMALE / 32 Yrs / AHS.0000254804 / AHS HC42267

MEDIWHEEL FULL BODY HC FEMALE BELOW 40

Date : 11/11/2022

Test Name	Result	Unit	Level	Range
URIC ACID - SERUM	5.3	mg/dL	●	2.60-6.00

LIPID PROFILE TEST (PACKAGE)

Test Name	Result	Unit	Level	Range
VLDL CHOLESTEROL - SERUM:	18	mg/dl	●	10-35

LIVER FUNCTION TEST (PACKAGE)

Test Name	Result	Unit	Level	Range
BILIRUBIN CONJUGATED (DIRECT) - SERUM	0.1	mg/dL	●	0.0-0.4
BILIRUBIN INDIRECT - SERUM - CALCULATED	0.4	mg/dL	●	0.1-1.0

NEPHROLOGY RENAL PROFILE (FASTING)

Test Name	Result	Unit	Level	Range
BICARBONATE (HCO ₃) - SERUM	26		●	21-31

● Within Normal Range ● Boderline High/Low ● Outside Range

YOUR CLINICAL TEST RESULTS

Mrs. RUKMANI RAMAKRISHNAN

FEMALE / 32 Yrs / AHS.0000254804 / AHSHC42267

MEDIWHEEL FULL BODY HC FEMALE BELOW 40

Date : 11/11/2022

INVESTIGATIONS NOT DONE / NOT YET REPORTED / NOT PART OF PACKAGE(LAB,RADIOLOGY & CARDIOLOGY)

Haematology

STOOL ROUTINE

Biochemistry

URINE GLUCOSE(FASTING)

Histopathology

PAP SMEAR (CONVENTIONAL METHOD)

Biochemistry

URINE GLUCOSE(POST PRANDIAL)

GLUCOSE - SERUM / PLASMA (FASTING)

Ultrasound Radiology

ULTRASOUND - WHOLE ABDOMEN

CARDIOLOGY

ECG

X Ray

X-RAY CHEST PA

● Within Normal Range ● Boderline High/Low ● Outside Range

DEPARTMENT OF RADIOLOGY

Patient's Details	: Mrs. RUKMANI RAMAKRISHNAN	F 32 Years
UHID	: AHS.0000254804	Ward/Bed No. : AHC /
I.P.No./Bill No.	: AHSHC42267	Scanned on : 11-Nov-2022 09:2
Accession Number	: 10391.122120877	Reported On : 11-Nov-2022 9:56
Referring Doctor	:	

X-RAY CHEST – PA VIEW

X-ray No: 480

Clinical Information: Health checkup.

FINDINGS:

Lung fields are clear.

Cardia appear normal.

Costophrenic angles appear normal on both sides.

Domes of the diaphragm appear normal.

Both hila are unremarkable.

IMPRESSION:

- No significant abnormality noted on the chest radiograph.

Dr. Mohammed Hashim Rashid
Radiologist
Dept. of Radiology & Imaging

N.B. : This is only a professional opinion and not the final diagnosis. Radiological investigations are subject to variations due to technical limitations. Hence, correlation with clinical findings and other investigations should be carried out to know true nature of illness.

DEPARTMENT OF RADIOLOGY

Patient's Details : Mrs. RUKMANI RAMAKRISHNAN	F 32 Years
UHID : AHS.0000254804	Ward/Bed No. : AHC /
I.P.No./Bill No. : AHSHC42267	Scanned on : 11-Nov-2022 09:0
Accession Number : 10391.222098325	Reported On : 11-Nov-2022 9:37
Referring Doctor : Dr. MHC	

ULTRASOUND ABDOMEN AND PELVIS

Clinical Information: Health checkup

FINDINGS:

Liver appears normal in size, shape and echopattern measuring~ 14.1 cm. No focal parenchymal lesions identified. No evidence of intra/extrahepatic biliary tree dilatation noted. Portal vein appears to be of normal size.

Gall bladder is partially distended. CBD is normal.

Spleen appears normal in size, shape and echopattern measuring~ 9.4 cm. No focal parenchymal lesions identified.

Visualized portion of pancreas appears normal in size, shape and echopattern. No definite calcification or ductal dilatation noted.

Both kidneys appear normal in size, shape and echopattern. Corticomedullary differentiation appears maintained. No evidence of calculi or hydronephrosis seen on either side.

Right kidney measures ~ 9.9 x 1.6 cm.

Left kidney measures ~ 10.2 x 1.6 cm.

Urinary bladder distended and appears normal. No evidence of abnormal wall thickening.

Uterus anteverted and appears normal in size measuring ~ 8.3 x 4.1 x 5.6 cm. Myometrial echoes appear normal with no focal lesions identified. The endometrial thickness measures ~ 5.7 mm.

Both ovaries appear normal in size and echopattern.


Right ovary: ~ 2.5 x 1.6 cm.

Left ovary: ~ 2.7 x 1.4 cm.

No evidence of ascites.

IMPRESSION:

- No significant abnormality detected.


Dr. Mohammed Hashim Rashid
Radiologist
Dept. of Radiology & Imaging

--END OF THE REPORT--

N.B. : This is only a professional opinion and not the final diagnosis. Radiological investigations are subject to variations due to technical limitations. Hence, correlation with clinical findings and other investigations should be carried out to know true nature of illness.

DEPT. OF APOLLO HEALTH CHECK



GYNAECOLOGY CONSULT

Name: <i>Mrs. Rukmini Ramakrishnan</i>	UHID:	Date: <i>11/11/22</i>
Age: <i>32 yrs</i>	Consultant Gynaecologist: <i>Dr. Mohini Prasad</i>	

DRUG ALLERGIES: *Not known*

Complaints (related to Gynaec) - NIL SPECIFIC / YES

Known to have Diabetes / Hypertension / IHD / Asthma / Thyroid / Others *Hypothyroid*

Past Medical / Surgical History: *2 LSCS*

Family History: *Father - HTN, DM*

OTHER SYSTEMS:

GYNAEC HISTORY:

- Marital Status - *S/M/Others*
- Children - *2*
- Deliveries - *Both LSCS*
- L.C.B. - *3 yrs*
- Abortion - *Nil*
- Periods - *Irregular, Avg. flow*
- L.M.P. - *3/10/22*
- Menopause - *Nil*
- Contraception - *Nil*

Present Medication:

- T. Thyronorm 25 mcg OD.

GYNAEC EXAMINATION:

- P/A - *transverse suprapubic scar (+), Soft*
- PV - *not done (Pt. refused)*
- S/E
- P/R

GENERAL EXAMINATION:

- Weight: *66.9* Kgs, Height: _____ cm
- General Condition:
- Blood Pressure: *131/83 mm Hg*
- Thyroid:
- Others: *Soft*

BREASTS: *Soft*

PAP SMEAR: Taken / Not Taken (Reason) *(Pt. refused)*

OPINION & ADVICE:

- Review with reports

Signature with Date & Time
Dr. Kushpa; 11/11/22

REVIEW DETAILS: (with date)
With Patient / With reports only

Cardiology

Patient Details : Mrs. RUKMANI RAMAKRISHNAN | Female | 32Yr 7Mth 22Days

UHID : AHS.0000254804

Patient Location: AHC

Patient Identifier: AHSHC42267



DRN : 5622138621

Completed on : 11-NOV-2022 10:48

Ref Doctor : Dr. MHC

ECHO/TMT - OPTIONAL

MEASUREMENTS (M- MODE)

AO :2.7 cms	LVID(d):4.02 cms
LA :3.5 cms	LVID(s):2.81 cms
RVID :1.6 cms	IVS (d):0.91 cms
ESV : 28 ml	IVS (s):1.01 cms
EDV : 78 ml	PW (d):0.92 cms
EF : 60 %	PW (s):1.05 cms

VALVES

Mitral Valve : Normal
 Aortic valve : Normal
 Tricuspid Valve : Normal.
 Pulmonary Valve : Normal.

CHAMBERS

Left Atrium : Normal .
 Right Atrium : Normal.
 Left Ventricle : Normal
 Right Ventricle : Normal.

IVS : Intact.

IAS : Intact.

Aorta : Normal.

Pulmonary Artery : Normal.

DOPPLER DATA

Mitral Valve : E -0.78 m/sec A -0.56 m/sec

Mrs. RUKMANI RAMAKRISHNAN

AHS.0000254804

AHSHC42267

ECHO/TMT - OPTIONAL

Aortic valve : 1.40 m/sec

Tricuspid Valve : Trivial TR Jet Gradient 20 mmHg, Pasp 30 mmHg

Pulmonary Valve : 1.02 m/sec

PULMONAR VEINS : Normal

SYSTEMIC VEINS : Normal

IVC : Normal

WALL MOTION ABNORMALITIES : Absent

PERICARDIUM : Normal

VEGETATION/THROMBUS : Normal

OTHER FINDINGS : Nil

FINAL IMPRESSION

NORMAL CHAMBERS AND VALVES

NO REGIONAL WALL MOTION ABNORMALITY OF LV AT REST

NORMAL LV / RV FUNCTION

NO LV DIASTOLIC DYSFUNCTION

NO LV CLOT / VEGETATION / PE / COA / PAH

--- END OF THE REPORT ---



Dr. Prasanna Katti MBBS, MD, DM

Consultant - Cardiology

GE MAC1200 ST , , APOLLO HOSPITAL SHESHADRIPURAM

HR 80 bpm

TEST: M:
 Measurement Results:
 QRS : 102 ms
 QT/QTcB : 368 / 427 ms
 PR : 154 ms
 P : 126 ms
 RR/PP : 742 / 755 ms
 P/QRS/T : 70/ 25/ 50 degrees
 QTd/QTcBD : 68 / 79 ms
 Sokolow : 1.5 mV
 NK : 11



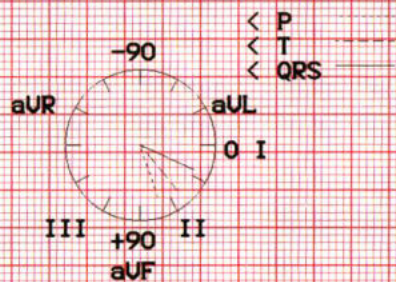

AGE: Interpretation:

Mrs. Rulamani Ramakrishnan
AHS. 254804

Unconfirmed report.

