## SUBURBAN DIAGNOSTICS - KANDIVALI EAST



Patient Name: TANYA PARMAR

Date and Time: 13th Aug 21 9:41 AM

Patient ID: 2122529808

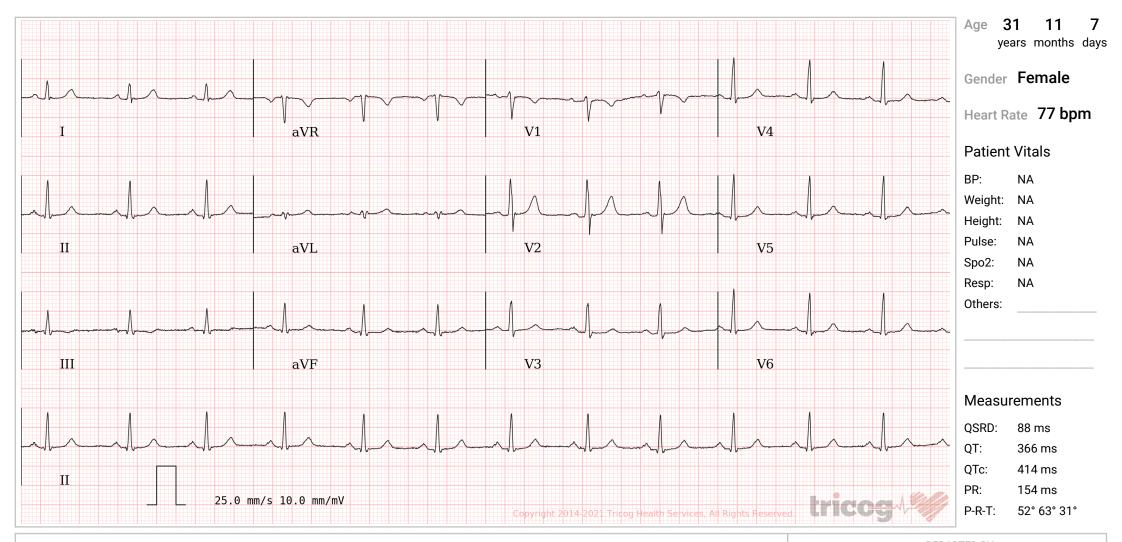

ECG Within Normal Limits: Sinus Rhythm, Normal Axis.Please correlate clinically.



DR AKHIL PARULEKAR MBBS.MD. MEDICINE, DNB Cardiology Cardiologist 2012082483

Disclaimer: 1) Analysis in this report is based on ECG alone and should be used as an adjunct to clinical history, symptoms, and results of other invasive and non-invasive tests and must be interpreted by a qualified physician. 2) Patient vitals are as entered by the clinician and not derived from the ECG.