



# Bharti Hospital

Ph. : 0565 - 2422090

SONKH ROAD, KRISHNA NAGAR, MATHURA

NAME : MR. PRABAL SINGH

AGE: 34 Yrs.

SEX : M

REF. BY : BOB

DATE: 27/06/2021

LAB NO: 1013

Test Name	Value	Unit	Normal Value
-----------	-------	------	--------------

## HAEMATOLOGY

### COMPLETE HAEMOGRAM

HAEMOGLOBIN (HB)	15.5	gm%	13.0 - 17.0
TLC	9,100	cmm	4000 - 10000
<u>DIFFERENTIAL LEUCOCYTE COUNT</u>			
NEUTROPHILS	60	%	40 - 80
LYMPHOCYTES	36	%	20 - 40
MONOCYTES	02	%	02 - 10
EOSINOPHILS	02	%	01 - 06
BASOPHILS	00	%	01 - 02
ESR(WESTERGREN)	02	mm	0 - 10
RCB (RED BLOOD CORP COUNT)	5.02	Millions/cmm	4.5 - 5.5
PCV/HCT(HAEMATOCRIT)	45.4	%	40 - 50
MCV(MEAN CORP VOLUME)	90.4	fl.	76 - 96
MCH(MEAN CORP Hb)	30.9	pg.	27 - 32
MCHC(MEAN CORP Hb CONC)	34.1	gm%	32 - 36
R D W	13.4	%	12.2 - 14.6
PLATELET COUNT	2,50,000	lakh	1.5 - 4.0

## BIOCHEMISTRY

BLOOD GLUCOSE (FASTING)	86.8	mg %	70.0 - 110.0
BLOOD GLUCOSE (PP)	109.4	mg %	90.0 - 140.0

\*\*\*\*END OF REPORT\*\*\*\*

DR. PRADEEP PARASHAR

M.D. (PATH)

Consultant Pathologist

**NOT VALID FOR MEDICO LEGAL PURPOSE**

All test have technical limitations collaborative clinico-athological interpretation is mandatory.  
in case of disparity may be repeated immediately.

Consultation Time - Morning 9 A.M. to 9 P.M.



# Bharti Hospital

Ph. : 0565 - 2422090

SONKH ROAD, KRISHNA NAGAR, MATHURA

NAME : MR. PRABAL SINGH

AGE: 34 Yrs.

SEX : M

REF. BY : BOB

DATE: 27/06/2021

LAB NO: 1013

Test Name	Value	Unit	Normal Value
-----------	-------	------	--------------

## HAEMATOLOGY

### GLYCOSYLATED HAEMOGLOBIN (HbA1c)

HbA1c	5.2	%	
-------	-----	---	--

#### EXPECTED VALUES:

HEALTHY PATIENT = 4.8 – 6.0 % HbA1c

GOOD CONTROL = 6.0 – 7.0 % HbA1c

FAIR CONTROL = 7.0 – 8.0 % HbA1c

POOR CONTROL => 8.0 % HbA1c

## LIPID PROFILE

SERUM CHOLESTEROL	162.4	mg%	140.0 - 250.0
SERUM TRIGLYCERIDES	121.6	mg%	25.0 - 200.0
HDL CHOLESTEROL (DIRECT)	43.0	mg%	
LDL CHOLESTEROL (DIRECT)	97.2	mg%	50 – 190
VLDL CHOLESTEROL	28.4	mg%	5.0 – 40.0
TOTAL/HDL CHOLESTEROL RATIO	3.77		0.0 – 4.9
LDL/HDL CHOLESTEROL RATIO	2.26		0.0 – 3.5

\*\*\*\*END OF REPORT\*\*\*\*

DR. PRADEEP PARASHAR

M.D. (PATH)

Consultant Pathologist

**NOT VALID FOR MEDICO LEGAL PURPOSE**

All test have technical limitations collaborative clinico-athological interpretation is mandatory.  
in case of disparity may be repeated immediately.

Consultation Time - Morning 9 A.M. to 9 P.M.



# Bharti Hospital

Ph. : 0565 - 2422090

SONKH ROAD, KRISHNA NAGAR, MATHURA

NAME : MR. PRABAL SINGH

AGE: 34 Yrs.

SEX : M

REF. BY : BOB

DATE: 27/06/2021

LAB NO: 1013

Test Name	Value	Unit	Normal Value
<b>RENAL PROFILE</b>			
SERUM CREATININE	0.6	mg%	0.5 - 1.4
S. URIC ACID	5.0	mg%	2.0 - 7.2
BUN	14.2	mg%	6 - 21
BLOOD UREA	22.4	mg%	15.0 - 45.0
S. CALCIUM	8.7	mg%	8.5 - 11.0
S. SODIUM	139.7	mEq/L	135.0 - 155.0
S. POTASSIUM	4.1	mEq/L	3.5 - 5.5
<b>LIVER PROFILE</b>			
SERUM BILIRUBIN (TOTAL)	0.7	mg%	0.2 - 1.0
CONJUGATED (Direct)	0.2	mg%	0.0 - 0.2
UNCONJUGATED (Indirect)	0.5	mg%	0.1 - 1.0
SGOT /AST	45.4	mg%	4.0 - 35.0
SGPT /ALT	52.3	mg%	4.0 - 40.0
Gamma GT	36.4	mg%	4.0 - 40.0
TOTAL PROTEIN	7.2	mg%	6.0 - 8.5
ALBUMIN	4.2	mg%	3.5 - 5.0
GLOBULIN	3.0	mg%	1.8 - 3.5
A/G RATIO	1.40	mg%	1.0 - 2.3
ALKALINE PHOSPHATE	95.2	mg%	37 - 126

\*\*\*\*END OF REPORT\*\*\*\*

DR. PRADEEP PARASHAR  
M.D. (PATH)  
Consultant Pathologist

**NOT VALID FOR MEDICO LEGAL PURPOSE**

All test have technical limitations collaborative clinico-athological interpretation is mandatory.  
in case of disparity may be repeated immediately.

Consultation Time - Morning 9 A.M. to 9 P.M.



# Bharti Hospital

Ph. : 0565 - 2422090

SONKH ROAD, KRISHNA NAGAR, MATHURA

NAME : MR. PRABAL SINGH

AGE: 34 Yrs.

SEX : M

REF. BY : BOB

DATE: 27/06/2021

LAB NO: 1013

Test Name	Value	Unit	Normal Value
-----------	-------	------	--------------

## IMMUNOLOGY – SEROLOGY

BLOOD GROUP

(Recheck after 6months in NB)

A B O - "B"  
R h (Anti-D) - POSITIVE


## ENDOCRINOLOGY

### THYROID PROFILE

#### T3+T4+TSH

THYROID THYRONINE ( T3)	98.14	ng/dl	60.0 – 181.0
THYROXINE (T4)	5.36	ng/dl	3.20 – 12.6
THYROID STIMULATING HORMONE (TSH)	5.15	ng/dl	0.25 – 5.5

\*\*\*\*END OF REPORT\*\*\*\*

  
**DR. PRADEEP PARASHAR**  
M.D. (PATH)  
Consultant Pathologist

**NOT VALID FOR MEDICO LEGAL PURPOSE**

All test have technical limitations collaborative clinico-athological interpretation is mandatory.  
in case of disparity may be repeated immediately.

Consultation Time - Morning 9 A.M. to 9 P.M.



# Bharti Hospital

Ph. : 0565 - 2422090

SONKH ROAD, KRISHNA NAGAR, MATHURA

NAME : MR. PRABAL SINGH

AGE: 34 Yrs.

SEX : M

REF. BY : BOB

DATE: 27/06/2021

LAB NO: 1013

Test Name	Value	Unit	Normal Value
<b><u>URINE EXAMINATION REPORT</u></b>			
<b>MACROSCOPIC</b>			
COLOUR	YELLOW		
TRANSPARENCY	CLEAR		
SPECIFIC GRAVITY	1.022		1.003 -1.030
PH	ACIDIC		
<b>BIOCHEMICAL</b>			
ALBUMIN	NIL		
SUGAR	NIL		
<b>MICROSCOPIC (ON DEPOSIT)</b>			
PUS CELLS	1-2	/HPF	
EPITHELIAL CELLS	1-2	/HPF	
RBC'S	NIL	/HPF	
CASTS	ABSENT		
CRYSTALS	ABSENT		
BACTERIA	ABSENT		

\*\*\*\*END OF REPORT\*\*\*\*

*DR. PRADEEP PARASHAR*  
M.D. (PATH)  
Consultant Pathologist

**NOT VALID FOR MEDICO LEGAL PURPOSE**

All test have technical limitations collaborative clinico-athological interpretation is mandatory.  
in case of disparity may be repeated immediately.  
Consultation Time - Morning 9 A.M. to 9 P.M.

R



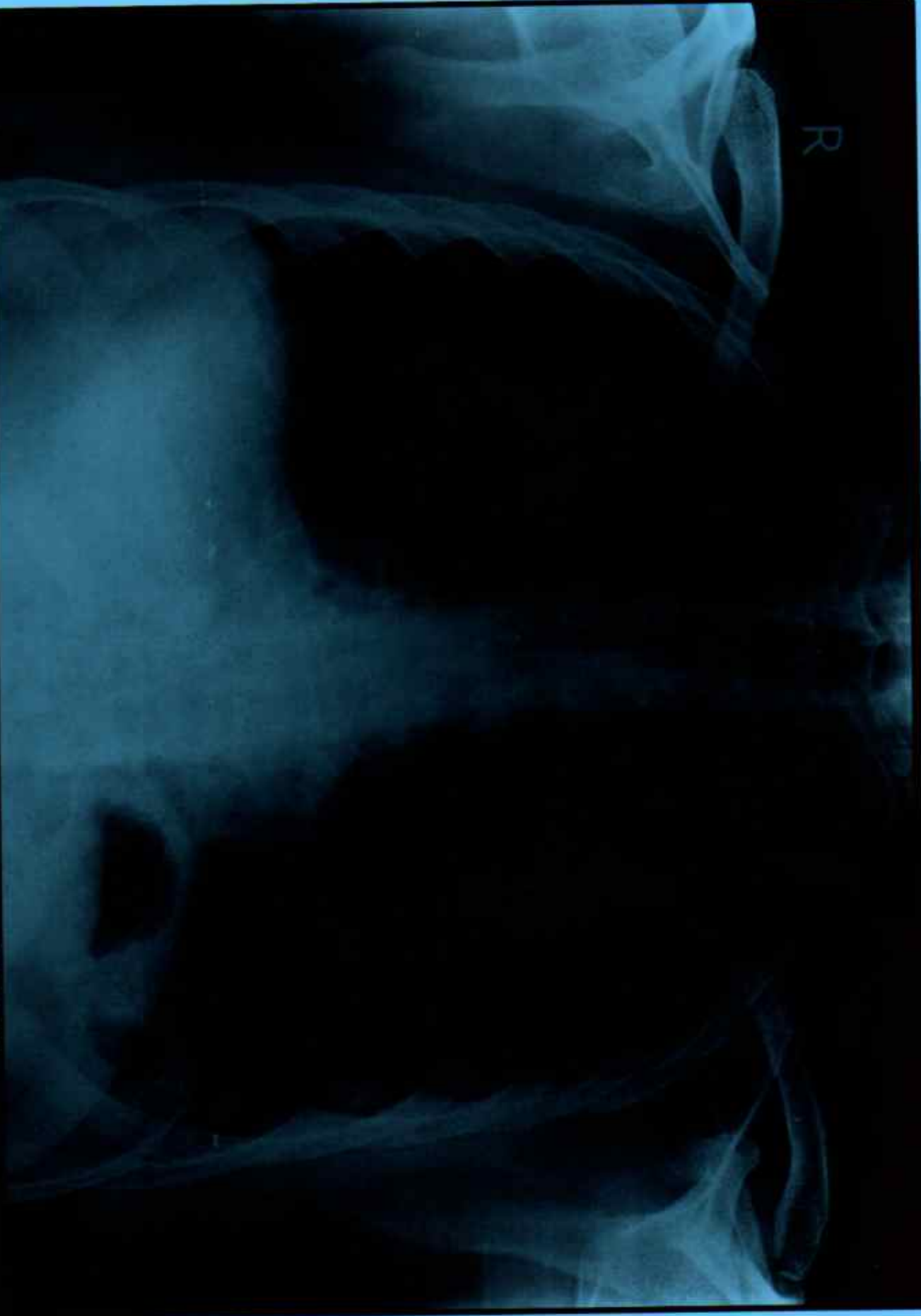

MR. PRABAL SINGH 34Y Male  
Chest PA  
BHARTI HOSPITAL SONKH ROAD, KRISHNA NAGAR, MATHURA

4  
BOB  
27/06/2021



# Bharti Hospital

AN ISO 9001-2008 (QMS) Certified Hospital

<b>Patient Name:</b>	<b>MR.PRABAL SINGH</b>	<b>Patient ID:</b>	<b>0000</b> Date.....
<b>Age:</b>	<b>Years</b>	<b>Sex:</b>	<b>M</b>
<b>Referring Physician:</b>	<b>BOB</b>	<b>Study Date:</b>	<b>27-June-2021</b>

## DIGITAL RADIOGRAPH CHEST PA VIEW

Fibrotic strands are seen in bilateral mid zones.

Both domes of diaphragm and CP angles are normal.

Both hila are normal.

No evidence of mediastinal shift is seen.

Cardiac size is normal.

All bony cage are normal.

**AD:-** Kindly Review with clinical findings.

**DR. BHAVESH PATEL**

**MBBS. DNB (Radiology)**

PLEASE CALL ON: 0522- 4233465, 7499161306, 7084352784 For more details about patient. (Only Doctors)

The science of radiology is based upon interpretation of shadows of normal and abnormal tissue. This is neither complete nor accurate; hence, findings should always be interpreted in to the light of clinico-pathological correlation. This is a professional opinion, not a diagnosis. Not meant for medico legal purposes.

**Facilities**

ICU, Facility for Medical & Cardiac Emergency, ECG, Nebulizer, Centralized Oxygen, Monitor BIPAP, Defibrillator, Echo Cardiography, TMT, X-ray, PFT, Computerised Pathology

यहाँ धुन-लिंग परीक्षण नहीं किया जाता है। यह एक दृष्टिकोण अपराध है।

This Report is Only A Professional Opinion & Should Be Clinically Co-related

NOT VALID FOR MEDICO-LEGAL PURPOSE

सभी प्रकार के हेल्थ चेकअप पैकेज उपलब्ध