

HR : 104 bpm
 P-R : 574 ms
 P-R : 161 ms
 QRS : 88 ms
 QT/QTc : 284/374 ms
 P/QRS/T : 40/70/43 ms
 RV5/SVI : 1.320/0.540 mV
 RV5/SVI : 1.860 mV

ID : 0161
 Name: Tegas Patel
 Sex: Male
 Age: 31

Unconfirmed Report Verified by:

Dr. K. R. Vardya
 MD PGDD
 Associate Consultant-Cardiology
 Reg.No.G-50510



25/09/2021



SHREEji Multispeciality Hospital

Inspiring better health...

SHREEji OCCUPATIONAL CENTRE SHREEji PATHOLOGY LABORATORY

112F, Tower-A, Senate Square, Opp. Gangotri Apartment, Vuda Char rasta, Golri, Vadodara-390021.
M. : 9157022510, Email : shreejihospital19@yahoo.com, smh31082015@gmail.com

NAME <u>Tejas Kumar Patel.</u>	DATE <u>25/09/2021.</u>
	SR. NO. SEX. <u>Male</u> AGE <u>31</u> HEIGHT <u>174 cm</u> WEIGHT <u>95 kg</u>

HISTORY

Present History : NO
 Past Illness History : NO Diabetes/Hypertension/Tuberculosis/Asthma/Epilepsy NO
 Past Occupational History : NO
 Family History : NO
 Personal History : NO
 Addiction : NO Tobacco/Gutkha/Smoking/Alcohol NO

GENERAL EXAMINATION

T.P.R. : 60/98/27 B.P. : 130/82 mm Hg :
 Pallor/Icterus/Cyanosis/Varicosity/Lymph Nodes/Thyroid/Oedema/NVE/Other : None.

SYSTEMIC EXAMINATION

R.S. : None
 C.V.S. : None
 C.N.S. : None
 A.S. : None
 Musculo-skelet System : None.

E.N.T. Ex. <u>None</u> Dental Ex. <u>None</u> Skin Ex. <u>None</u> Psychic Ex. <u>None</u>	ACUITY OF VISION		RT EYE	LT EYE
	Without Glass	DISTANT	6/ <u>7</u>	6/ <u>-</u>
		Near	6/ <u>-</u>	6/ <u>-</u>
	With Glass	DISTANT	6/ <u>6</u>	6/ <u>6</u>
Near		6/ <u>6</u>	6/ <u>6</u>	
COLOUR BLINDNESS		<u>None</u> .		

REMARK None
 ADVICE Nil

The Worker is FIT/UNFIT for the assigned job.



Dr. Krish P. Vaidya
 MD, PGDCC
 Associate Consultant - Cardiology
 Reg No G-50510
 DR. KRISH VAIDYA

MD G-50510, CIH



भारत सरकार
GOVERNMENT OF INDIA



तेजकुमार दिपकभाई पटेल
Tejaskumar Dipakbhai Patel
जन्म तारीख / DOB : 11/04/1990
पुरुष / MALE



2950 3809 5113

आधार - सामान्य माध्यमो अधिकार



बैंक ऑफ बड़ोदा
Bank of Baroda

नाम
Name

तेजस कुमार दीपकभाई पटेल
TEJASKUMAR DIPAKBHAI PATEL

कर्मचारी बूट नं.
E.C. No.

178469



जारीकर्ता प्राधिकारी
Issuing Authority

धारक के हस्ताक्षर
Signature Holder's

Handwritten signature



PARAMOUNT DIAGNOSTIC & RESEARCH CENTRE

(A Unit of Paramount Charity Trust)

Radiology ■ Pathology ■ Histopathology ■ Molecular Biology



TEST REPORT

Reg. No : 2109101044	Reg. Date : 25-Sep-2021
Name : TEJAS KUMAR PATEL	Collected On : 25-Sep-2021 14:01
Age/Sex : 31 Years / Male	Approved On : 25-Sep-2021 16:15
Ref. By :	Printed On : 25-Sep-2021 16:25
Client : ICure Heart & Diet Clinic	Sample Type : Urine

Parameter	Method Name	Result	Unit	Biological Reference Interval
-----------	-------------	--------	------	-------------------------------

URINE ROUTINE EXAMINATION

Physical Examination

Sample		Fasting	
Colour		Pale Yellow	
Appearance		Clear	
pH	Dipstick	5.0	4.6 - 8.0
Sp. Gravity	Dipstick	1.010	1.005 - 1.030

Chemical Examination

Protein Urine	Dipstick	Nil	Nil
Urine Glucose	Dipstick	Nil	Nil
Ketone Bodies	Dipstick	Nil	Nil
Bilirubin	Dipstick	Nil	Nil
Urobilinogen	Dipstick	Nil	Trace
Blood	Dipstick	Nil	Nil
Nitrite	Dipstick	Nil	Nil
Leucocytes	Dipstick	Nil	Nil

Microscopic Examination

Pus Cells		1-2	/hpf	0-5
Red Cells		Nil	/hpf	0-2
Epithelial Cells		Nil	/hpf	0-2
Crystals		Absent		Absent
Casts		Absent		Absent
Bacteria		Absent		Absent

----- End Of Report -----

Note: (LL= Very low, L-Low, H-High, HH-Very High,# =Outsource) This is an electronically authenticated report.

Page 12 of 12
Test done from collected sample

Reviewed By : JIGNA



Approved by: DR HIRAL PATEL
M.D.Pathology



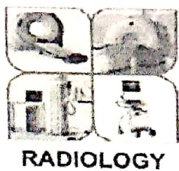

RADIOLOGY



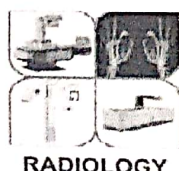

RADIOLOGY



PATHOLOGY/MICROBIOLOGY



HISTO/IHC/FLOW CYTO



MOLECULAR/CYTOGENETICS

24 hours 64 Slice Cardiac CT Scan / MRI / Pathology facility with extra emergency charge for emergency patients. AMBULANCE SERVICE AVAILABLE

Paramount Complex, Gotri Road, Race Course, Vadodra. Ph.: 2395772, 2397438, 6646333, 6545666
City Branch : Opp. Brahman Sabha Hall, Pratap Road, Dandiabazar, Vadodra. Ph.: 0265-2423233, 6450102, 6647222

Scanned with CamScanner

PARAMOUNT DIAGNOSTIC & RESEARCH CENTRE

(A Unit of Paramount Charity Trust)

Radiology ■ Pathology ■ Histopathology ■ Molecular Biology



TEST REPORT

Reg. No : 2109101044
 Name : TEJAS KUMAR PATEL
 Age/Sex : 31 Years / Male
 Ref. By :
 Client : ICure Heart & Diet Clinic

Reg. Date : 25-Sep-2021
 Collected On : 25-Sep-2021 14:01
 Approved On : 25-Sep-2021 15:16
 Printed On : 25-Sep-2021 16:25
 Sample Type : Serum

Parameter	Method Name	Result	Unit	Biological Reference Interval
-----------	-------------	--------	------	-------------------------------

THYROID FUNCTION TEST

T3 (Triiodothyronine)	Enhanced Chemiluminescence	1.63	ng/mL	0.970 - 1.69
T4 (Thyroxine)	Enhanced Chemiluminescence	8.89	µg/dL	5.53-11.0
TSH	Chemiluminescence	1.89	µIU/ml	0.465 - 4.68

----- End Of Report -----

Note: (LL= Very low, L-Low, H-High, HH-Very High,# =Outsource)

This is an electronically authenticated report.



Page 11 of 12
 Test done from collected sample

Reviewed By : JIGNA

Approved by: DR HIRAL PATEL
 M.D.Pathology



RADIOLOGY



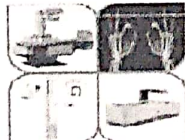

RADIOLOGY



PATHOLOGY/MICROBIOLOGY



HISTO/HC/FLOW CYTO



MOLECULAR/CYTOGENETICS

24 hours 64 Slice Cardiac CT Scan / MRI / Pathology facility with extra emergency charge for emergency patients. AMBULANCE SERVICE AVAILABLE

Paramount Complex, Gotri Road, Race Course, Vadodara. Ph.: 2395772, 2397430, 6646333, 6545666
 City Branch : Opp. Brahman Sabha Hall, Pratao Road, Dandiabazar, Vadodara. Ph.: 0265-2423233, 6450102, 6647222

Scanned with CamScanner

PARAMOUNT DIAGNOSTIC & RESEARCH CENTRE

(A Unit of Paramount Charity Trust)

Radiology ■ Pathology ■ Histopathology ■ Molecular Biology



TEST REPORT

Reg. No : 2109101044
Name : TEJAS KUMAR PATEL
Age/Sex : 31 Years / Male
Ref. By :
Client : ICure Heart & Diet Clinic

Reg. Date : 25-Sep-2021
Collected On : 25-Sep-2021 14:01
Approved On : 25-Sep-2021 15:15
Printed On : 25-Sep-2021 16:25
Sample Type : Serum

Test	Method name	Result	Unit	Biological Reference Interval
GGT	Szasz method	31	U/L	12 - 58
Uric Acid	Uicase, Colorimetric	6.53	mg/dL	3.6 - 7.2

----- End Of Report -----

Note: (LL= Very low, L-Low, H-High, HH-Very High, #=Outsource)

This is an electronically authenticated report.

Page 10 of 12
Part 10 of 12 from collected sample

Reviewed By : RATIKA



Approved by: DR HIRAL PATEL
M.D.Pathology



RADIOLOGY



RADIOLOGY



PATHOLOGY/MICROBIOLOGY



HISTO/IHC/FLOW CYTO



MOLECULAR/CYTOGENETICS

hours 64 Slice Cardiac CT Scan / MRI / Pathology facility with extra emergency charge for emergency patients. AMBULANCE SERVICE AVAILABLE
Paramount Complex, Cotri Road, Race Course, Vadodara. Ph.: 2395772, 2397438, 6646333, 6545666
City Branch : Opp. Brahman Sabha Hall, Pratap Road, Dandiabazar, Vadodara.

Scanned with CamScanner

PARAMOUNT DIAGNOSTIC & RESEARCH CENTRE

(A Unit of Paramount Charity Trust)

Radiology ■ Pathology ■ Histopathology ■ Molecular Biology



TEST REPORT

Reg. No : 2109101044

Name : TEJAS KUMAR PATEL

Age/Sex : 31 Years / Male

Ref. By :

Client : ICure Heart & Diet Clinic

Reg. Date : 25-Sep-2021

Collected On : 25-Sep-2021 14:01

Approved On : 25-Sep-2021 15:42

Printed On : 25-Sep-2021 16:25

Sample Type : EDTA

Parameter	Method Name	Result	Unit	Biological Reference Interval
-----------	-------------	--------	------	-------------------------------

HEMOGLOBIN A1 C ESTIMATION

SPECIMEN: BLOOD EDTA

Hb A1C

Capillary Electrophoresis
Technique

5.6

% of Total Hb

For Screening:
Diabetes:>6.5%
Pre-
Diabetes:5.7%-6.4%
Non-Diabetes:<5.7%

For Diabetic Patient:
Poor Control:>7.0%
Good Control:6.0-7.0%

Mean Blood Glucose

Calculated

122.06

mg/dL

----- End Of Report -----



Note: (LL= Very low, L-Low, H-High, HH-Very High,# =Outsource)

This is an electronically authenticated report.



RADIOLOGY



RADIOLOGY



PATHOLOGY/MICROBIOLOGY



HISTO/IHC/FLOW CYTO



DR HIRA KATE
M.D.Pathology
MOLECULAR/CYTOGENETICS

PARAMOUNT DIAGNOSTIC & RESEARCH CENTRE

(A Unit of Paramount Charity Trust)

Radiology ■ Pathology ■ Histopathology ■ Molecular Biology



TEST REPORT

Reg. No : 2109101044	Reg. Date : 25-Sep-2021
Name : TEJAS KUMAR PATEL	Collected On : 25-Sep-2021 14:01
Age/Sex : 31 Years / Male	Approved On : 25-Sep-2021 15:16
Ref. By :	Printed On : 25-Sep-2021 16:25
Client : ICure Heart & Diet Clinic	Sample Type : Serum

Parameter	Method Name	Result	Unit	Biological Reference Interval
-----------	-------------	--------	------	-------------------------------

CLINICAL BIOCHEMISTRY

Creatinine	Enzymatic & IFCC- IDMS Reference Standardized	0.82	mg/dL	0.6 - 1.3
EGFR	Calculated	116	ml/min/1.73 m ²	> 60

----- End Of Report -----

Note: (LL= Very low, L-Low, H-High, HH-Very High,# =Outsource)

This is an electronically authenticated report.

Page 8 of 12

Test done from collected sample

Reviewed By: SANDHYA



Handwritten signature

Approved by: DR HIRAL PATEL
M.D.Pathology



RADIOLOGY



RADIOLOGY



PATHOLOGY/MICROBIOLOGY



HISTO/IHC/FLOW CYTO



MOLECULAR/CYTOGENETICS

ours 64 Slice Cardiac CT Scan / MRI / Pathology facility with extra emergency charge for emergency patients. AMBULANCE SERVICE AVAILABLE
Paramount Complex, Gotri Road, Race Course, Vadodara. Ph.: 2395772, 2397438, 6646333, 6545666
City Branch : Opp. Brahman Sabha Hall, Pratap Road, Dandibazar, Vadodara.

Scanned with CamScanner

PARAMOUNT DIAGNOSTIC & RESEARCH CENTRE

(A Unit of Paramount Charity Trust)

Radiology ■ Pathology ■ Histopathology ■ Molecular Biology



TEST REPORT

Reg. No : 2109101044	Reg. Date : 25-Sep-2021
Name : TEJAS KUMAR PATEL	Collected On : 25-Sep-2021 14:01
Age/Sex : 31 Years / Male	Approved On : 25-Sep-2021 15:16
Ref. By :	Printed On : 25-Sep-2021 16:25
Client : ICure Heart & Diet Clinic	Sample Type : Serum

Parameter	Method Name	Result	Unit	Biological Reference Interval
CLINICAL BIOCHEMISTRY				
UREA	Urease end point reaction	L 14.26	mg/dL	19.0 - 43.0
BUN	Calculated	L 6.66	mg/dL	7 - 18
----- End Of Report -----				

Note: (LL= Very low, L-Low, H-High, HH-Very High, # =Outsource)

This is an electronically authenticated report.

Page 7 of 12

Test done from collected sample

Reviewed By: SANDHYA



Approved by: DR HIRAL PATEL
M.D.Pathology



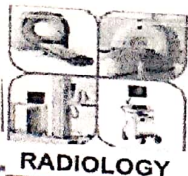

RADIOLOGY



RADIOLOGY



PATHOLOGY/MICROBIOLOGY



HISTO/HC/FLOW CYTO



MOLECULAR/CYTOGENETICS

64 Slice Cardiac CT Scan / MRI / Pathology facility with extra emergency charge for emergency patients. AMBULANCE SERVICE AVAILABLE
Paramount Complex, Gotri Road, Race Course, Vadodara. Ph: 2305773, 2307100
City Branch : Opp. Brahma Sabha Hall

Scanned with CamScanner

PARAMOUNT DIAGNOSTIC & RESEARCH CENTRE

(A Unit of Paramount Charity Trust)

Radiology ■ Pathology ■ Histopathology ■ Molecular Biology



TEST REPORT

Reg. No : 2109101044
 Name : TEJAS KUMAR PATEL
 Age/Sex : 31 Years / Male
 Ref. By :
 Client : ICure Heart & Diet Clinic

Reg. Date : 25-Sep-2021
 Collected On : 25-Sep-2021 14:01
 Approved On : 25-Sep-2021 15:15
 Printed On : 25-Sep-2021 16:25
 Sample Type : Serum

Parameter	Method Name	Result	Unit	Biological Reference Interval
LIVER FUNCTION TEST				
Total Bilirubin	Spectrophotometric	0.70	mg/dL	0.1 - 1.2
Conjugated Bilirubin	Spectrophotometric	0.05	mg/dL	0.0 - 0.3
Unconjugated Bilirubin	Spectrophotometric	0.65	mg/dL	0.0 - 1.1
SGOT	UV with P5P	20	U/L	15 - 46
SGPT	UV with P5P-IFCC	18	U/L	< 50
Alkaline Phosphatase	PNPP-AMP Buffer-IFCC	92	U/L	30 - 116
Total Protein	Biurate, endpoint	7.63	g/dL	6.4 - 8.2
S.Albumin	Bromocresol Green	4.49	g/dL	3.5 - 5.0
Globulin	Calculated	3.14		2.3 - 3.5
AVG Ratio	Calculated	1.43		0.8 - 2.0

----- End Of Report -----

Note: (LL= Very low, L-Low, H-High, HH-Very High,#=Outsource)

This is an electronically authenticated report.

Page 6 of 12
 Test done from collected sample

Reviewed By : RATIKA

Approved by: DR HIRAL PATEL
 M.D.Pathology



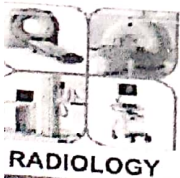

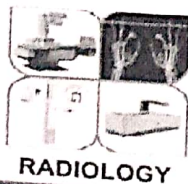

RADIOLOGY

RADIOLOGY

PATHOLOGY/MICROBIOLOGY

HISTO/IHC/FLOW CYTO

MOLECULAR/CYTOGENETICS

Paramount Complex, Gotri Road, Race Course, Vadodara. Ph.: 2395772, 2397438, 6646333, 6545666
 City Branch : Opp. Brahman Sabha Hall, Pratab Road, Dandiabazar, Vadodara. Ph.: 656 656666

Scanned with CamScanner

PARAMOUNT DIAGNOSTIC & RESEARCH CENTRE

(A Unit of Paramount Charity Trust)

Radiology ■ Pathology ■ Histopathology ■ Molecular Biology



TEST REPORT

Reg. No : 2109101044
 Name : TEJAS KUMAR PATEL
 Age/Sex : 31 Years / Male
 Ref. By :
 Client : ICure Heart & Diet Clinic

Reg. Date : 25-Sep-2021
 Collected On : 25-Sep-2021 14:01
 Approved On : 25-Sep-2021 15:15
 Printed On : 25-Sep-2021 16:25
 Sample Type : Serum

Parameter	Method Name	Result	Unit	Biological Reference Interval
LIPID PROFILE				
Triglyceride	Enzymatic Reaction With Glycerol Kinase	H 177.4	mg/dL	Normal : < 150.0 Borderline : 150-199 High : 200-499 Very High : > 500.0
Cholesterol	Cholesterol Oxidase	H 234	mg/dL	Desirable : < 200.0 Borderline High : 200-239 High : > 240.0
HDL Cholesterol	Direct Measure PTA/MgCl ₂	43.9	mg/dL	Major risk factor for heart disease < 40 Normal 40-59 considered protective against heart disease >= 60
LDL CHOLESTEROL	Calculated	H 154.62	mg/dL	Optimal : < 100.0 Near / above optimal : 100-129 Borderline High : 130-159 High : 160-189 Very High : >190.0
VLDL	Calculated	H 35.48	mg/dL	15 - 35
Cholesterol /HDL Ratio	Calculated	H 5.33		0 - 5.0
LDL / HDL RATIO	Calculated	H 3.52		0 - 3.5

----- End Of Report -----



Note: (LL= Very low, L-Low, H-High, HH-Very High,# =Outsource)

This is an electronically authenticated report.



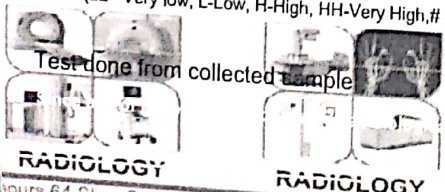

Reviewed By : SANDHYA
 Approved by: DR HIRAJ PATEL
 M.D.Pathology
 MOLECULAR/CYTOGENETICS

hours 64 Slice Cardiac CT Scan / MRI / Pathology facility with extra emergency charge for emergency patients. AMBULANCE SERVICE AVAILABLE
 Paramount Complex, Gotri Road, Race Course, Vadodara. Ph.: 2395772, 2397430, 6646333, 6545666
 City Branch : Opp. Brahman Sabha Hall, Pratap Road, Dandiabazar, Vadodara. Ph. 0266 242000

PARAMOUNT DIAGNOSTIC & RESEARCH CENTRE

(A Unit of Paramount Charity Trust)

Radiology ■ Pathology ■ Histopathology ■ Molecular Biology



TEST REPORT

Reg. No : 2109101044
 Name : TEJAS KUMAR PATEL
 Age/Sex : 31 Years / Male
 Ref. By :
 Client : ICure Heart & Diet Clinic

Reg. Date : 25-Sep-2021
 Collected On : 25-Sep-2021 14:01
 Approved On : 25-Sep-2021 16:10
 Printed On : 25-Sep-2021 16:25

Parameter	Method Name	Result	Unit	Reference Interval
Fasting Blood Sugar (FBS)	Glucose Oxidase-Peroxidase	87.5	mg/dL	74 - 106
Urine Glucose -F	Dipstick	Nil		NIL
Urine Acetone -F	Dipstick	Nil		NIL
Post Prandial Blood Sugar (PPBS)	Glucose Oxidase-Peroxidase	98.1	mg/dL	Normal: < 140 Prediabetes: 140-199 Diabetes: >= 200
Urine Glucose- PP	Dipstick	S.N.R		NIL
Urine Acetone- PP	Dipstick	S.N.R		NIL

Criteria for the diagnosis of diabetes as per American diabetes association .

- HbA1c >= 6.5 *
 - Or
 - Fasting plasma glucose >=126 gm/dL. Fasting is defined as no caloric intake at least for 8 hrs.
 - Or
 - Two hour plasma glucose >= 200mg/dL during an oral glucose tolerance test by using a glucose load containing equivalent of 75 gm (anhydrous) glucose dissolved in water.
 - Or
 - In a patient with classic symptoms of hyperglycemia or hyperglycemic crisis, a random plasma glucose >= 200 mg/dL.
- *In the absence of unequivocal hyperglycemia, criteria 1-3 should be confirmed by repeat testing.
 American diabetes association. Standards of medical care in diabetes 2011. Diabetes care 2011;34;S11.

----- End Of Report -----



*Note: (LL= Very low, L-Low, H-High, HH-Very High)

This is an electronically authenticated report.

Page 4 of 12
 Test done from collected sample

Reviewed By : RATIKA

Approved by: DR HIRAL PATEL
 M.D.Pathology



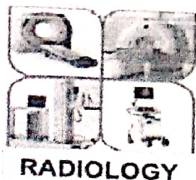

RADIOLOGY



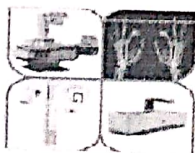

RADIOLOGY



PATHOLOGY/MICROBIOLOGY



HISTO/IHC/FLOW CYTO



MOLECULAR/CYTOGENETICS

ours 64 Slice Cardiac CT Scan / MRI / Pathology facility with extra emergency charge for emergency patients. AMBULANCE SERVICE AVAILABLE

Paramount Complex, Cotri Road, Race Course, Vadodara. Ph.: 2395772, 2397438, 6646333, 6545666
 City Branch : Opp. Brahman Sabha Hall, Pratan Road, Vadodara.

Scanned with CamScanner

PARAMOUNT DIAGNOSTIC & RESEARCH CENTRE

(A Unit of Paramount Charity Trust)

Radiology ■ Pathology ■ Histopathology ■ Molecular Biology



TEST REPORT

Reg. No	: 2109101044	Reg. Date	: 25-Sep-2021
Name	: TEJAS KUMAR PATEL	Collected On	: 25-Sep-2021 14:01
Age/Sex	: 31 Years / Male	Approved On	: 25-Sep-2021 15:48
Ref. By	:	Printed On	: 25-Sep-2021 16:25
Client	: ICure Heart & Diet Clinic	Sample Type	: EDTA

Test	Method name	Result	Unit	Biological Reference Interval
------	-------------	--------	------	-------------------------------

Erythrocyte Sedimentation Rate

ESR (After 1 hour)	Modified Westergren Method	14	mm/hr	0 - 14
--------------------	----------------------------	----	-------	--------

----- End Of Report -----

Note: (LL= Very low, L-Low, H-High, HH-Very High,#=Outsource)

This is an electronically authenticated report.

Page 3 of 17
Part 3 of 17 from collected sample

Reviewed By: JIGNA



Approved by: DR HIRAL PATEL
M.D.Pathology



RADIOLOGY



RADIOLOGY



PATHOLOGY/MICROBIOLOGY



HISTO/IHC/FLOW CYTO



MOLECULAR/CYTOGENETICS

24 hours 64 Slice Cardiac CT Scan / MRI / Pathology facility with extra emergency charge for emergency patients. AMBULANCE SERVICE AVAILABLE

Paramount Complex, Gotri Road, Race Course, Vadodara. Ph.: 2395772, 2397438, 6646333, 6545666

City Branch : Opp. Brahman Sabha Hall. Pratap Road. Dandiabazar. Vadodara. Ph.: 0265-2423233. 6450102. 6647222

Scanned with CamScanner

PARAMOUNT DIAGNOSTIC & RESEARCH CENTRE

(A Unit of Paramount Charity Trust)

Radiology ■ Pathology ■ Histopathology ■ Molecular Biology



TEST REPORT

Reg. No : 2109101044

Name : TEJAS KUMAR PATEL

Age/Sex : 31 Years / Male

Ref. By :

Client : ICure Heart & Diet Clinic

Reg. Date : 25-Sep-2021

Collected On : 25-Sep-2021 14:01

Approved On : 25-Sep-2021 15:22

Printed On : 25-Sep-2021 16:25

Sample Type : Serum

Parameter	Method Name	Result
-----------	-------------	--------

BLOOD GROUP & RH

Specimen: EDTA and Serum; Method: Haemagglutination

ABO

Gel Card

'O'

Rh (D)

Positive

----- End Of Report -----

Note: (LL= Very low, L-Low, H-High, HH-Very High,# =Outsource)

This is an electronically authenticated report.

Page 2 of 12

Test done from collected sample

Reviewed By : JIGNA

Hiral

Approved by: DR HIRAL PATEL
M.D.Pathology



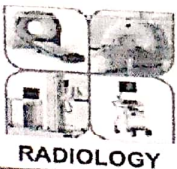

RADIOLOGY



RADIOLOGY



PATHOLOGY/MICROBIOLOGY



HISTO/IHC/FLOW CYTO



MOLECULAR/CYTOGENETICS

24 hours 64 Slice Cardiac CT Scan / MRI / Pathology facility with extra emergency charge for emergency patients. AMBULANCE SERVICE AVAILABLE
Paramount Complex, Gotri Road, Race Course, Vadodara. Ph.: 2395772, 2397438, 6646333, 6545666
City Branch : Opp. Brahman Sabha Hall, Pratao Road, Dandiabazar, Vadodara. Ph.: 0265-2423233, 6450102, 6647222

Scanned with CamScanner

PARAMOUNT DIAGNOSTIC & RESEARCH CENTRE

(A Unit of Paramount Charity Trust)

Radiology ■ Pathology ■ Histopathology ■ Molecular Biology



TEST REPORT

Reg. No : 2109101044
 Name : TEJAS KUMAR PATEL
 Age/Sex : 31 Years / Male
 Ref. By :
 Client : ICure Heart & Diet Clinic

Reg. Date : 25-Sep-2021
 Collected On : 25-Sep-2021 14:01
 Approved On : 25-Sep-2021 14:31
 Printed On : 25-Sep-2021 16:25
 Sample Type : EDTA

Parameter	Method Name	Result	Unit	Biological Reference Interval
-----------	-------------	--------	------	-------------------------------

COMPLETE BLOOD COUNT (CBC)

Hb Indices

Hemoglobin	Photometric measurement	L 12.7	g/dL	13.0 - 17.0
RBC Count	Electrical Impedance	H 6.22	million/cmm	4.5 - 5.5
Hematocrit	Calculated	40.2	%	40 - 54
MCV	Derived from RBC Histogram	L 64.7	fL	83 - 101
MCH	Calculated	L 20.4	Pg	27 - 32
MCHC	Calculated	31.6	g/dL	31.5 - 34.5
RDW - SD	Derived from RBC Histogram	35.9	fL	35.1 - 48.9
WBC Count	Electrical Impedance	7400	/cmm	4000 - 10000

Platelets

Platelet Count	Electrical Impedance	234000	/cmm	150000 - 410000
----------------	----------------------	--------	------	-----------------

W.B.C. Differential Count

Neutrophils (%)	Microscopy	42.8	%	38 - 70
Lymphocytes (%)	Microscopy	H 46.5	%	20 - 45
Eosinophils (%)	Microscopy	L 0.9	%	1 - 6
Monocytes (%)	Microscopy	9.2	%	0 - 11
Basophils (%)	Microscopy	0.6	%	0 - 1
Neutrophils (Abs)	Calculated	3200	/cmm	1800 - 7000
Lymphocytes (Abs)	Calculated	3400	/cmm	1000 - 4800
Eosinophils (Abs)	Calculated	100	/cmm	upto 450
Monocytes (Abs)	Calculated	700	/cmm	upto 800
Basophils (Abs)	Calculated	0	/cmm	upto 100

----- End Of Report -----

Page 1 of 12

Note: (LL= Very low, L-Low, H-High, HH-Very High,# =Outsource)

This is an electronically authenticated report.



Test done from collected sample



RADIOLOGY

Reviewed By: JIGNA

PATHOLOGY/MICROBIOLOGY



HISTO/IHC/FLOW CYTO



DR HIRA PATEL
 M.D. Pathology
 MOLECULAR/CYTOGENETICS

24 hours 64 Slice Cardiac CT Scan / MRI / Pathology facility with extra emergency charge for emergency patients. AMBULANCE SERVICE AVAILABLE
 Paramount Complex, Gotri Road, Race Course, Vadodra. Ph.: 2395772, 2397438, 6646333, 6545666
 City Branch : Opp. Brahman Sabha Hall, Pratap Road, Dandiabazar, Vadodra. Ph.: 0265-2423233, 6450102, 6647222

Scanned with CamScanner


Heart & General Clinic

iCure Heart & Diet Clinic, 402, Epsilon tower, opp Pasha bhai park, Race course, Vadodara

NAME : TEJASHKUMAR PATEL	AGE: 31 Y/M	DATE : 25/09/2021
--------------------------	-------------	-------------------

ULTRASOUND WHOLE ABDOMEN

(Screening Only)

Liver is normal in size and shows normal parenchymal reflectivity. No focal lesion is seen. Hepatic veins appear normal. There is no evidence of any dilated intra hepatic biliary radicals.

Portal Vein appears normal in diameter. **Common Bile Duct** is of normal diameter.

Gallbladder is distended with normal wall thickness. There is no evidence of gallstones. No evidence of peri-cholecystic fluid or probe tenderness.

Pancreas is normal in size and shows homogenous reflectivity. There is no evidence of any calcification or ductal dilatation.

Spleen is normal size and shows a homogenous echotexture. There is no evidence of any focal lesion.

Both Kidneys are normal in position and size. They show normal cortical reflectivity and cortico-medullary distinction. Right kidney measures 104x47mm. Left kidney measures 106x62mm. There is no evidence of renal calculi, hydronephrosis or mass seen.

Bladder is well distended and shows normal wall thickness. No evidence of intra-luminal mass or calculi.

Prostate gland is normal in size. It has smooth outlines and normal reflectivity.

There is no evidence of ascites.

No evidence of any gross bowel mass seen.

No evidence of any aorto-caval or mesenteric root lymphadenopathy.

Appendix cannot be imaged. No mass or collection in right iliac fossa.

CONCLUSION: No sonographic abnormality is seen.



DR. MEHUL PRAJAPATI
CONSULTANT RADIOLOGIST




Heart & General Clinic

iCure Heart & Diet Clinic, 402, Epsilon tower, opp Pasha bhai park, Race course, Vadodara

NAME : TEJASHKUMAR PATEL	AGE : 31 Y/M	DATE : 25/09/2021
--------------------------	--------------	-------------------

X RAY CHEST (PA)

OBSERVATIONS:

- Both the lung fields and apices appear clear.
- Both the hilar shadow appears normal.
- Cardiac silhouette appears normal.
- Both the costophrenic sinuses are clear.
- Mediastinal and tracheal shadows are normal.
- Both the domes of diaphragm are normal.
- Visualized rib cage and clavicle are normal.

COMMENTS:

- **No significant abnormality is seen.**



DR. MEHUL PRAJAPATI
CONSULTANT RADIOLOGIST





iCure Heart Care

402, Epsilon Tower, Race Course Road, Vadodara

Linked Medians
Pre Ex

Y 672
31 Yrs/ M
Date: 25/09/2021 Time: 01:00 PM

TEJASH PATEL
Kg / Ht cms
Ref. No.:

Speed: --- kmh Hr: 104
Grate: --- % Mets: 1
Protocol: M. Bruce BP: 120/80 mmHg Curr Time: 00:08

Target Hr: 5.5 % of 189
Ex Time: --- min:sec
Filter: 0.1 - 100 Hz

Gain: 10 mm/mV
Sweep: 25 mm/s
Median Sweep: 25 mm/s

Post J: 60 mS





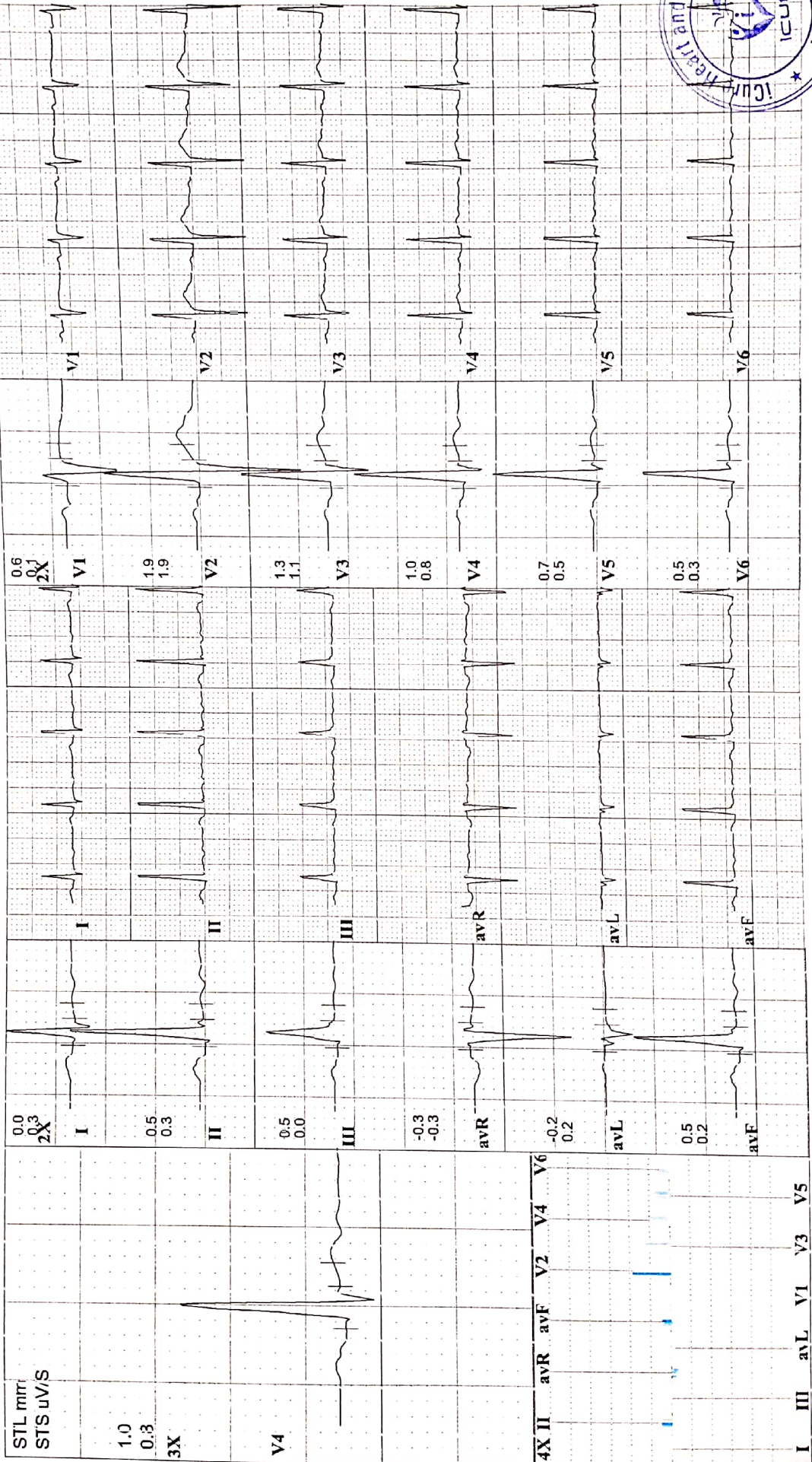

iCure Heart Care

402, Epsilon Tower, Face Course Road, Vadodara

Linked Medians
S1

Y 672
31 Yrs/M Kg / Ht cms Ref.No.:
Date: 25/09/2021 Time: 01:00 PM

Speed: --- kmh Hr: 124
Grate: --- % Mets: 1
Protocol: M. Bruce BP: 120/80 mmHg Cur Time: 03:13

Filter: 0.1 - 100 Hz
BLC: On
Notch: On

Gain: 10 mm/mV
Sweep: 25 mm/s
Median Sweep: 25 mm/s

Post J: 69 ms





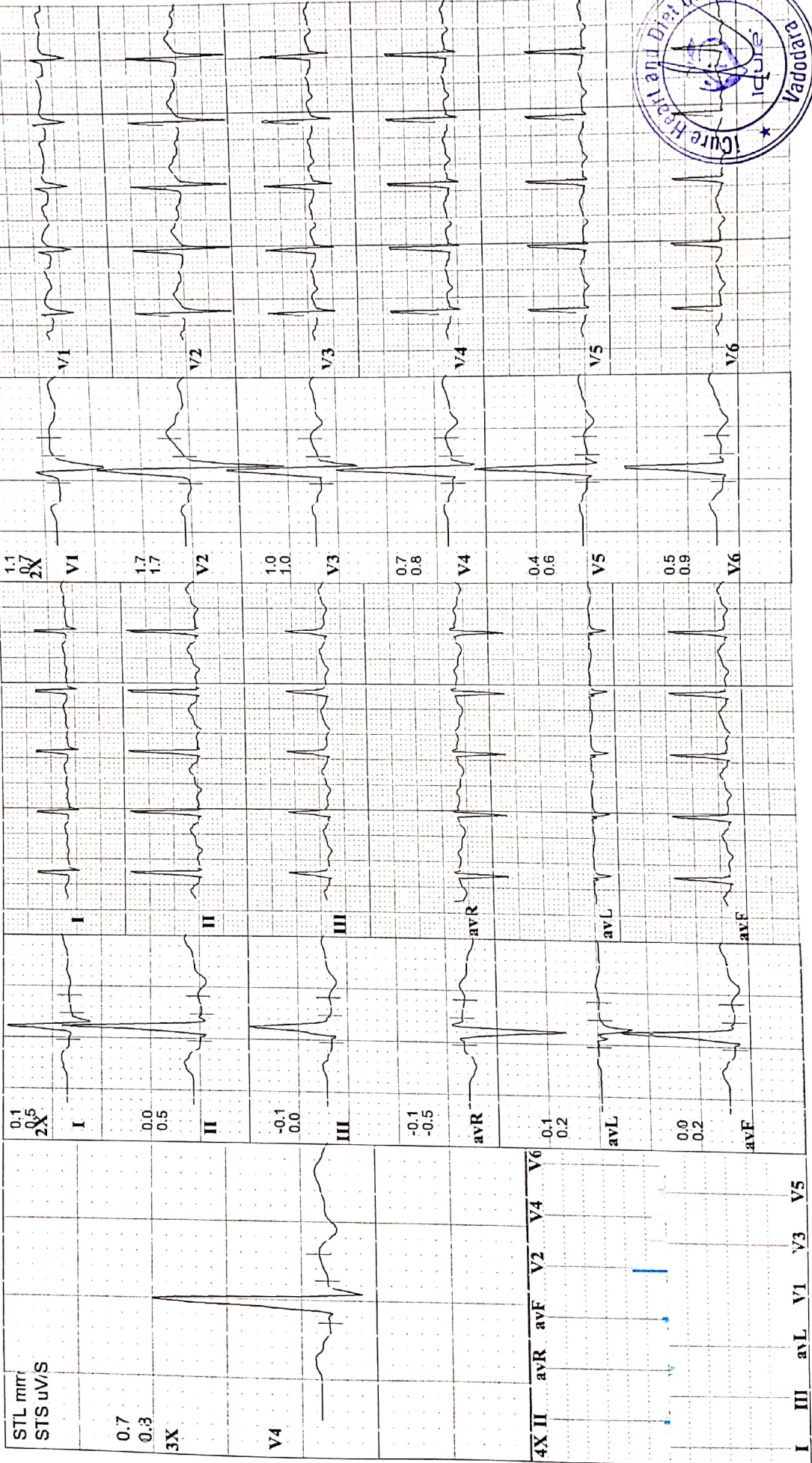

iCure Heart Care

402, Epsilon Tower, Race Course Road, Vadodara

TEJASH PATEL

31 Yrs/M Kg / Ht- cms Ref.No.:

Date: 25/09/2021 Time: 01:00 PM

Post J: 64 mS

Speed: 2.7 kmh Hr: 134

Grade: 5 % Mets: 4.2

Protocol: M. Bruce BP: 130/90 mmHg Curr Time: 06:13

Target Hr: 70 % of 189 Filter: 0.1 - 100 Hz Gain: 10 mm/mV

Ex Time: 06:00 BiC: On Sineep: 25 mm/S

NotchOn Median Sweep: 2.5 mm/S

Linked Medias

S2





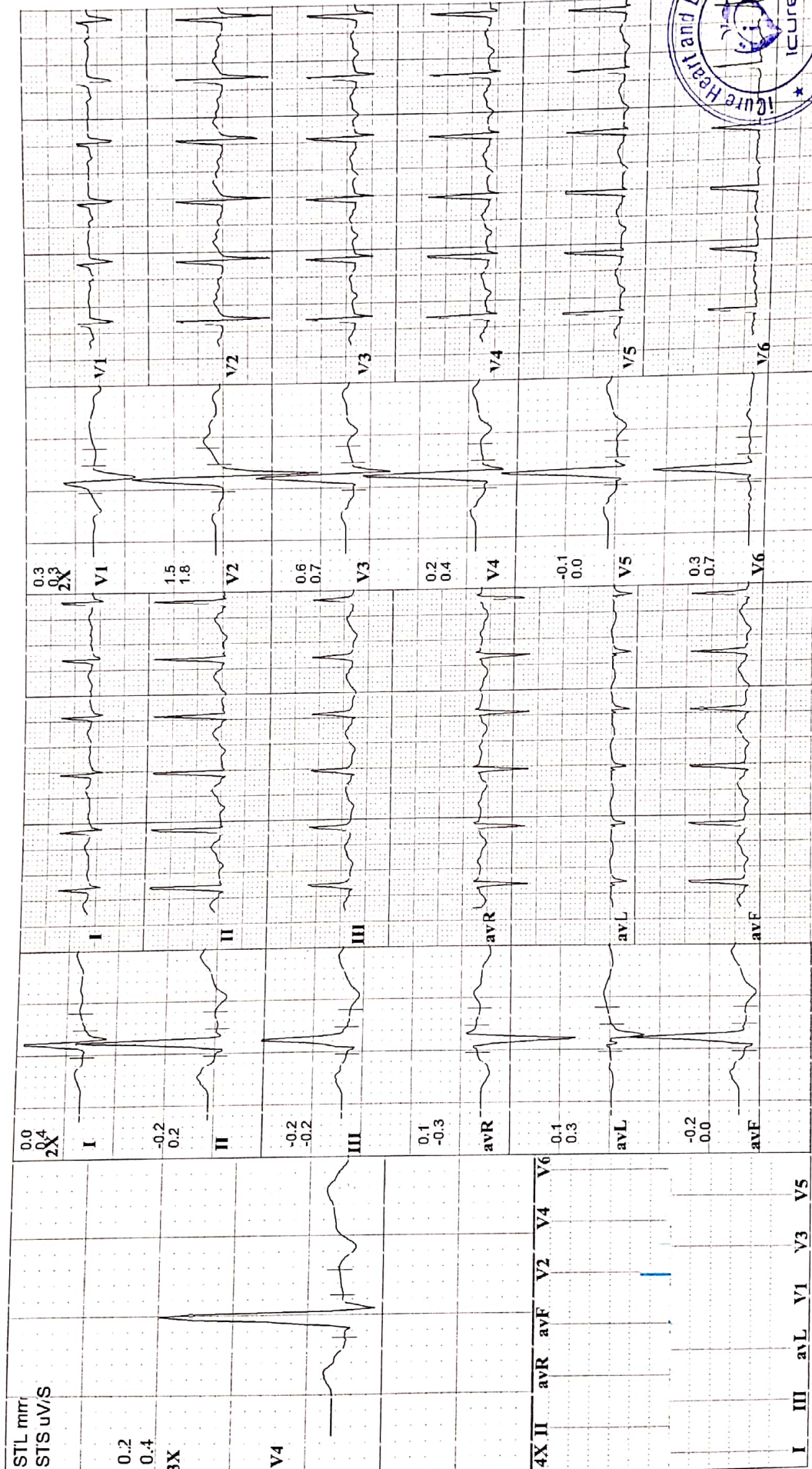

iCure Heart Care

402, Epsilon Tower, Race Course Road, Vadodara

Y 672
 31 Yrs/M
 Kg / Ht- cms
 Date: 25/09/2021 Time: 01:00 PM
 Post J: 62 mS

TEJASH PATEL

Ref. No.:

Speed: 2.7 kmh Hr: 143

Grate: 10 % Mets: 4.8

Protocol: M. Bruce BP: 130/90 mmHg Curr Time: 09:13

Target Hr: 75 % of 189

Filter: 0.1 - 100 Hz

Gain: 10 mm/mV

Linked Medians

S3

10 mm/mV

25 mm/S

Median Sweep: 15 mm/S





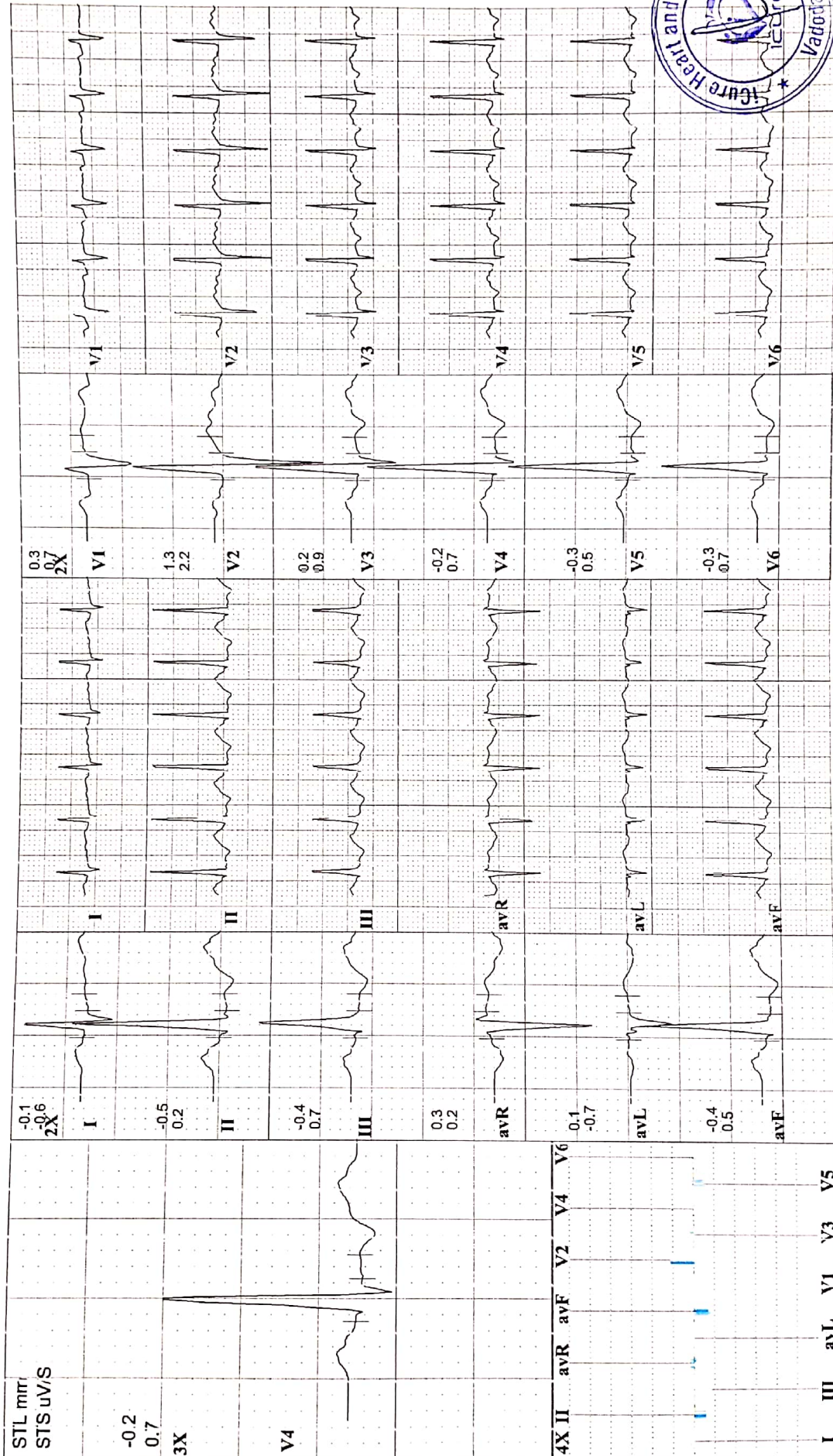

iCure Heart Care

402, Epsilon Tower, Race Course Road, Vadodara

Y 672
31 Yrs/M
Date: 25/09/2021 Time: 01:00 PM
Post J: 60 mS

TEJASH PATEL
Kg / Ht - cms
Ref.No.:

Speed: 4 kmh Hr: 154
Grade: 12% Mets: 6.9
Protocol: M. Bruce BP: 140/90 mmHg Curr Time: 12:13

Linked Medias
S4

10 mm/mV
25 mm/S
Median Sweep: 25 mm/S

Filter: 0.1 - 100 Hz Gain:
Sweep:
EILC: On NotchOn





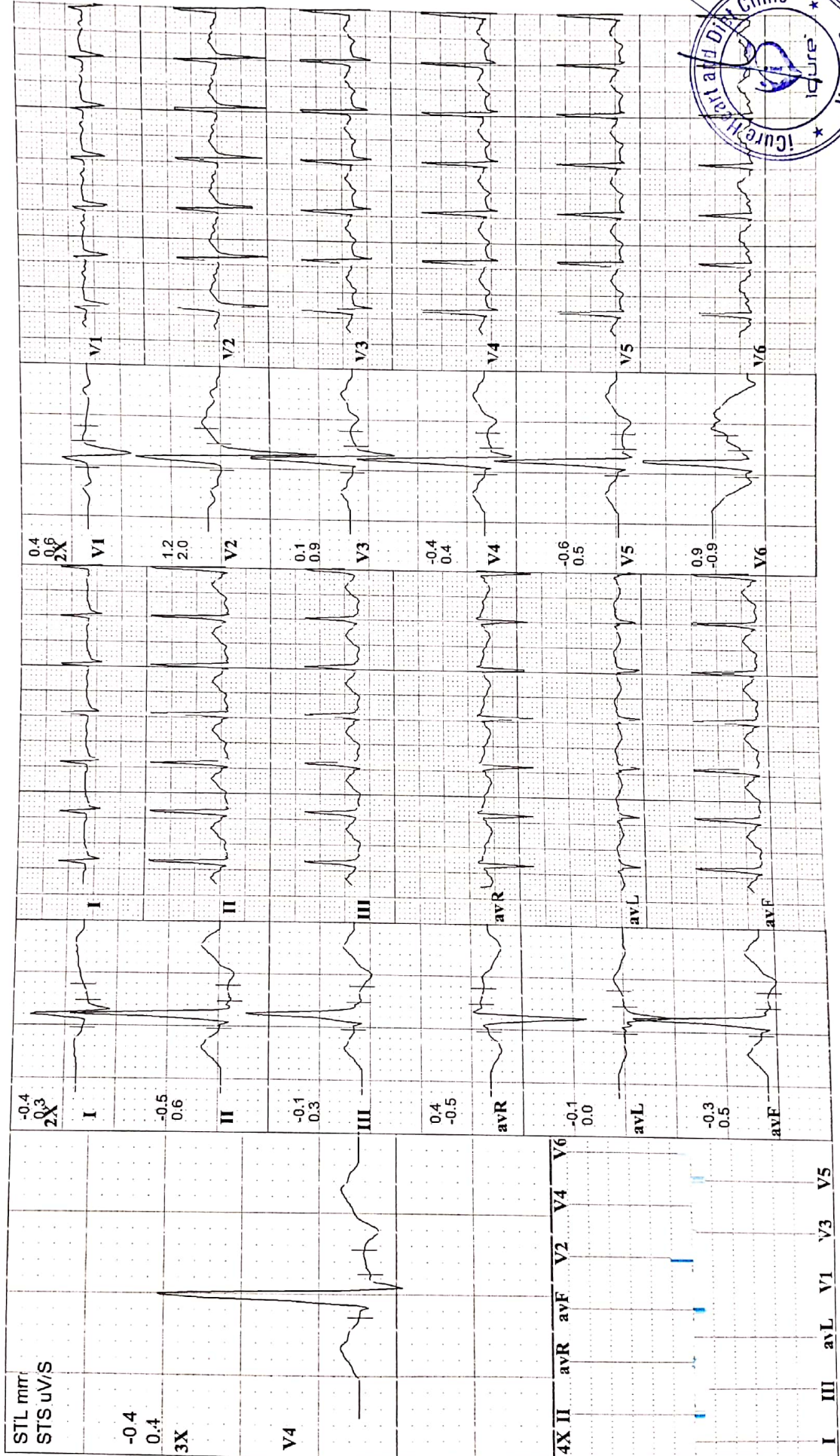

iCure Heart Care

402, Epsilon Tower, Face Course Road, Vadodara

Y 672 TEJASH PATEL

31 Yrs/ M Kg / Ht- cms Ref.No.:
Date: 25/09/2021 Time: 04:00 PM

Post J: 60 mS

Speed: 5.4 kmh Hr: 167
Grade: 14% Mets: 9.5
Protocol: M. Bruce BP: 150/90 mmHg Curr Time: 14:20

Filter: 0.1 - 100 Hz Gain:
Sweep: 25 mm/S
Madian Sweep: 25 mm/S

10 mm/mV
25 mm/S
Madian Sweep: 25 mm/S

Linked Medians
Peak Ex





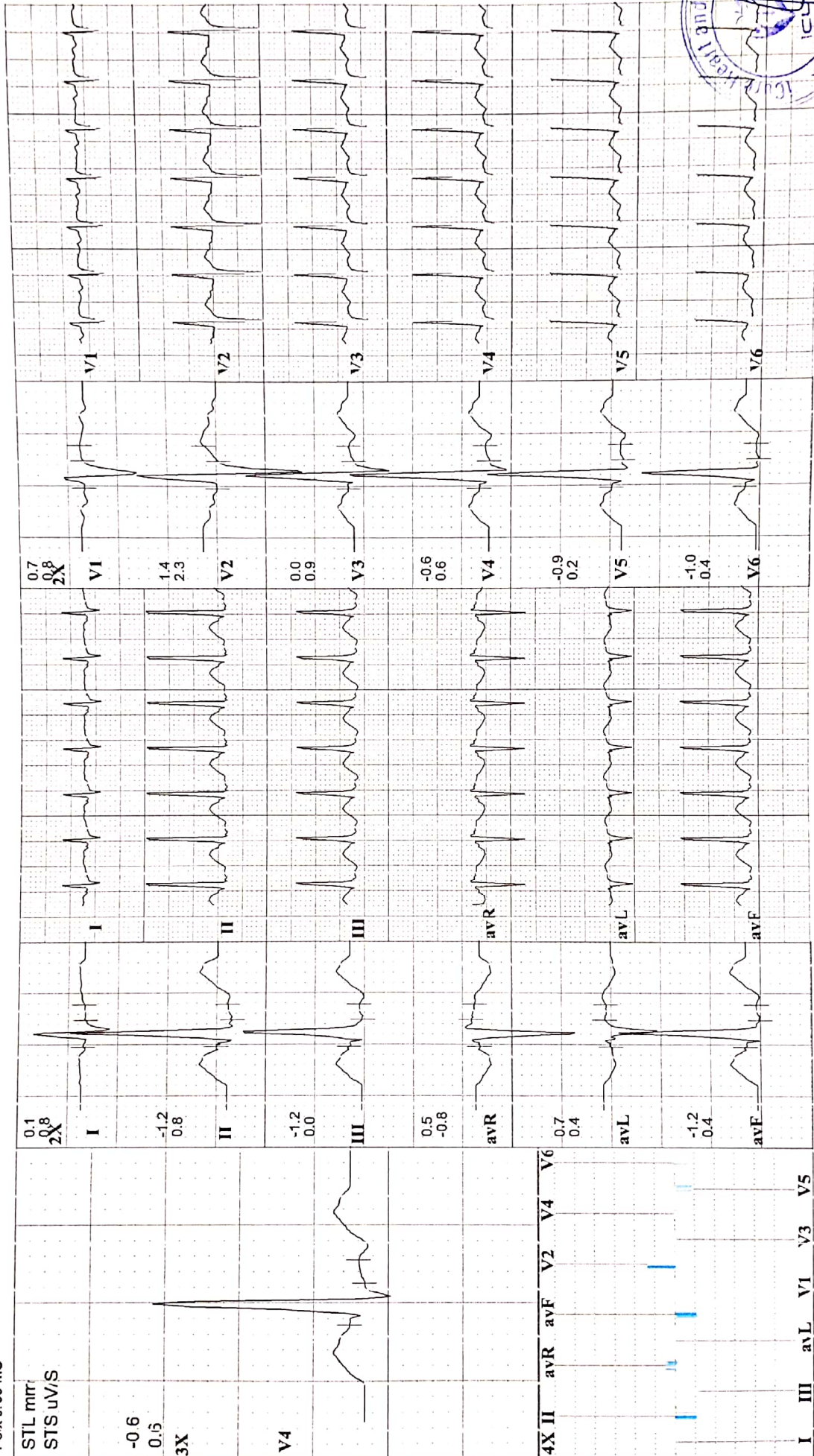

iCure Heart Care

402, Epsilon Tower, Race Course Road, Vadodara

TEJASH PATEL

Y: 672
31 Yrs/M Kg / Ht: cms Ref. No.:

Date: 25/09/2021 Time: 01:00 PM

Post J: 60 mS

Linked Medians
Pre Ex
Standing

Speed: --- km/h Hr: 107 Target Hr: 56 % of 189 Filter: 0.1 - 100 Hz Gain: 10 mm/mV
Grade: --- % Meis: 1 Ex Time: --- min:sec ELC: On Sweep: 25 mm/s
Protocol: M. Bruce Bp: 120/80 mmHg Curr Time: 0:08 Notch On Median Sweep: 2.5 mm/s





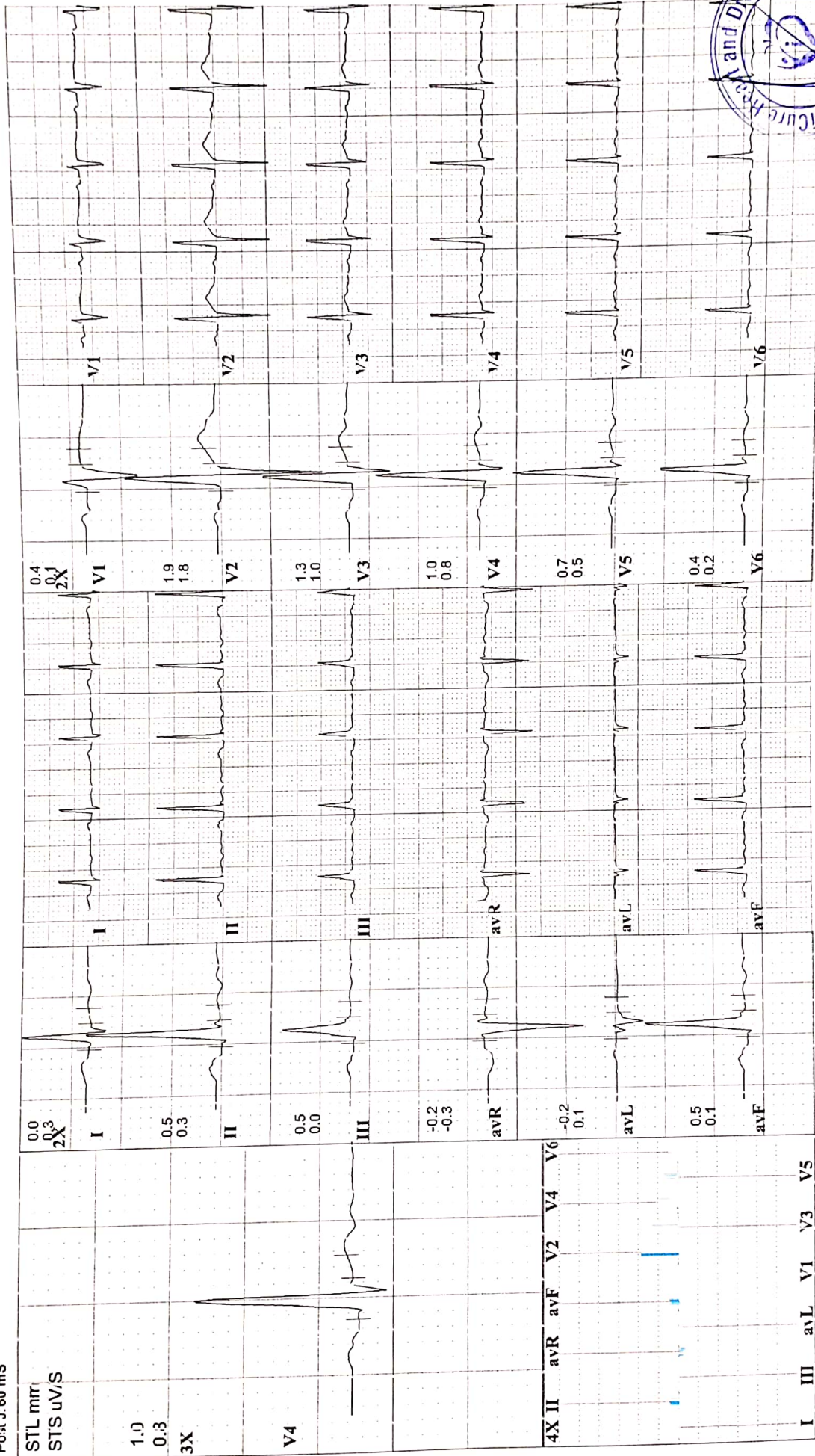

iCure Heart Care

<02, Epsilon Tower, Race Course Road, Vadodara

Y 672 TEJASH PATEL
31 Yrs/ M Kg / Ht cms Ref.No.:
Date: 25/09/2021 Time: 01:00 PM

Speed: --- km/h Hr: 110 Target Hr: 58 % of 189 Filter: 0.1 - 100 Hz Gain: 10 mm/mV
Grade: --- % Met/s: 1 Ex Time: --- min:sec EILC: On Sweep: 25 mm/s
Protocol: M. Bruce BP: 120/80 mmHg Curr Time: 00:12 Notch On Median Sweep: 2.5 mm/s

Linked Medians
Pre Ex
Hyp Vent

Post J: 69 mS





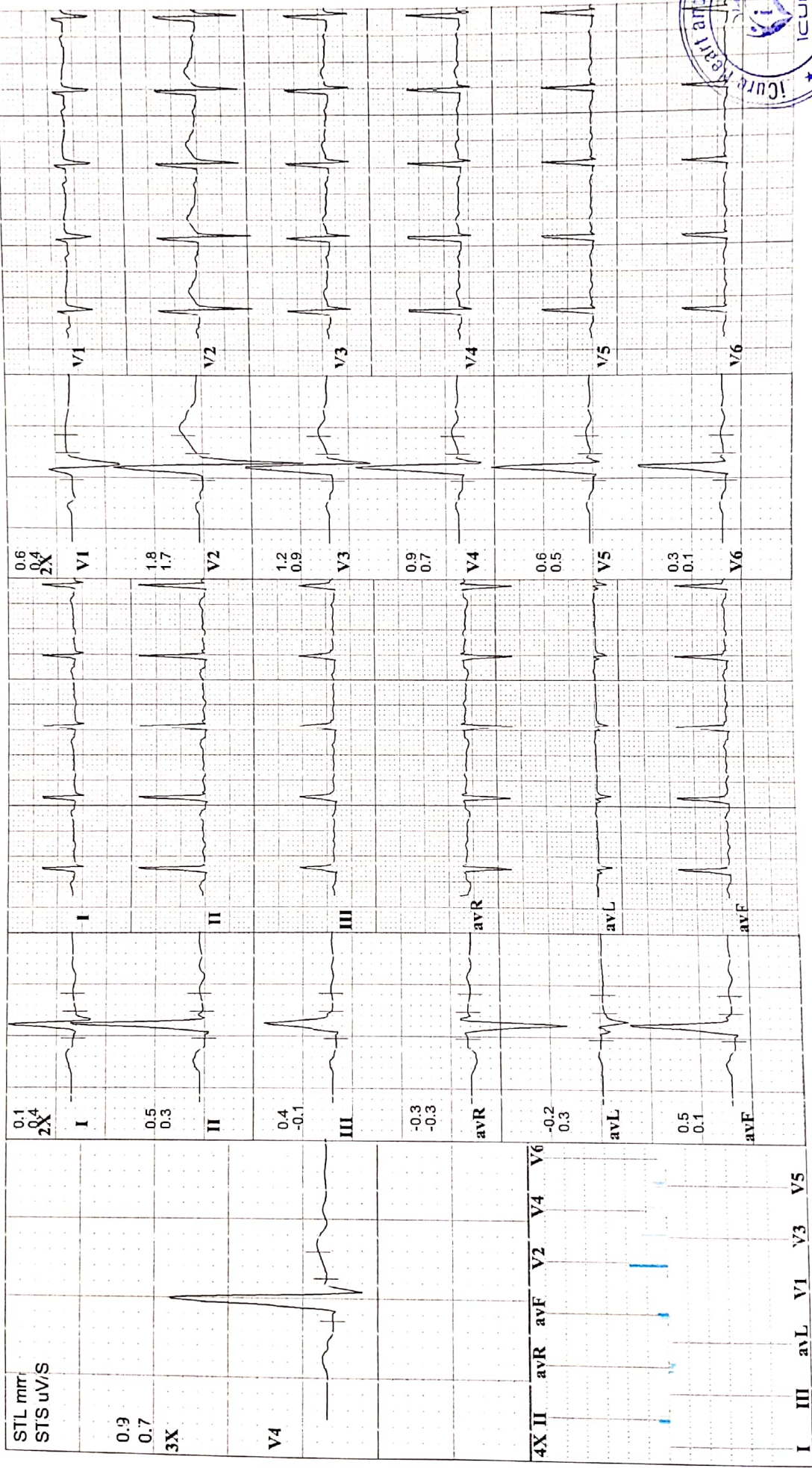

iCure Heart Care

402, Epsilon Tower, Race Course Road, Vadodara

Y 672
 31 Yrs/ M
 Date: 25/09/2021 Time: 01:00 PM
 Post J: 70 mS

TEJASH PATEL
 Kg / Ht cms
 Ref. No.:

Speed: --- km/h Hr: 111
 Grade: --- % Mets: 1
 Protocol: M. Bruce BP: 120/80 mmHg Curr Time: 00:13

Target Hr: 8 % of 189
 Ex Time: --- min:sec
 Filter: 0.1 - 100 Hz
 ELC: 0.1
 Notch: 0.1

10 mm/mV
 25 mm/s
 Median Sweep: 25 mm/s

Linked Medians
 Pre Ex
 Supine

