


 भारतीय विशिष्ट पहचान प्राधिकरण
 Unique Identification Authority of India
 

पता: दयाल प्रिन्स, 536/2/224, रूपपुर, दीप चंद्र
 सोनी के पास, खदरा-2, निराला नगर, लखनऊ,
 उत्तर प्रदेश, 226020
 Address: C/O: Prince, 536/2/224, Rooppur,
 Near Deep Chandra Soni, Khadra-2, Nirala
 Nagar, Lucknow, Uttar Pradesh, 226020

Print Date: 08/04/2021



3774 2145 0744

 1947
  help@uidai.gov.in
 www.uidai.gov.in

भारत सरकार, श्री पहचान
 3774 2145 0744




राणा
 जन्म तिथि / DOB : 25/09/1994
 लिंग / GENDER : FEMALE

Issue Date: 28/12/2011

भारत सरकार
 Government of India



Age / Gender: 27/Female
Patient ID: CALI0041742122
Patient Name: Mrs. RATNA

Date and Time: 21st Jul 21 1:29 PM



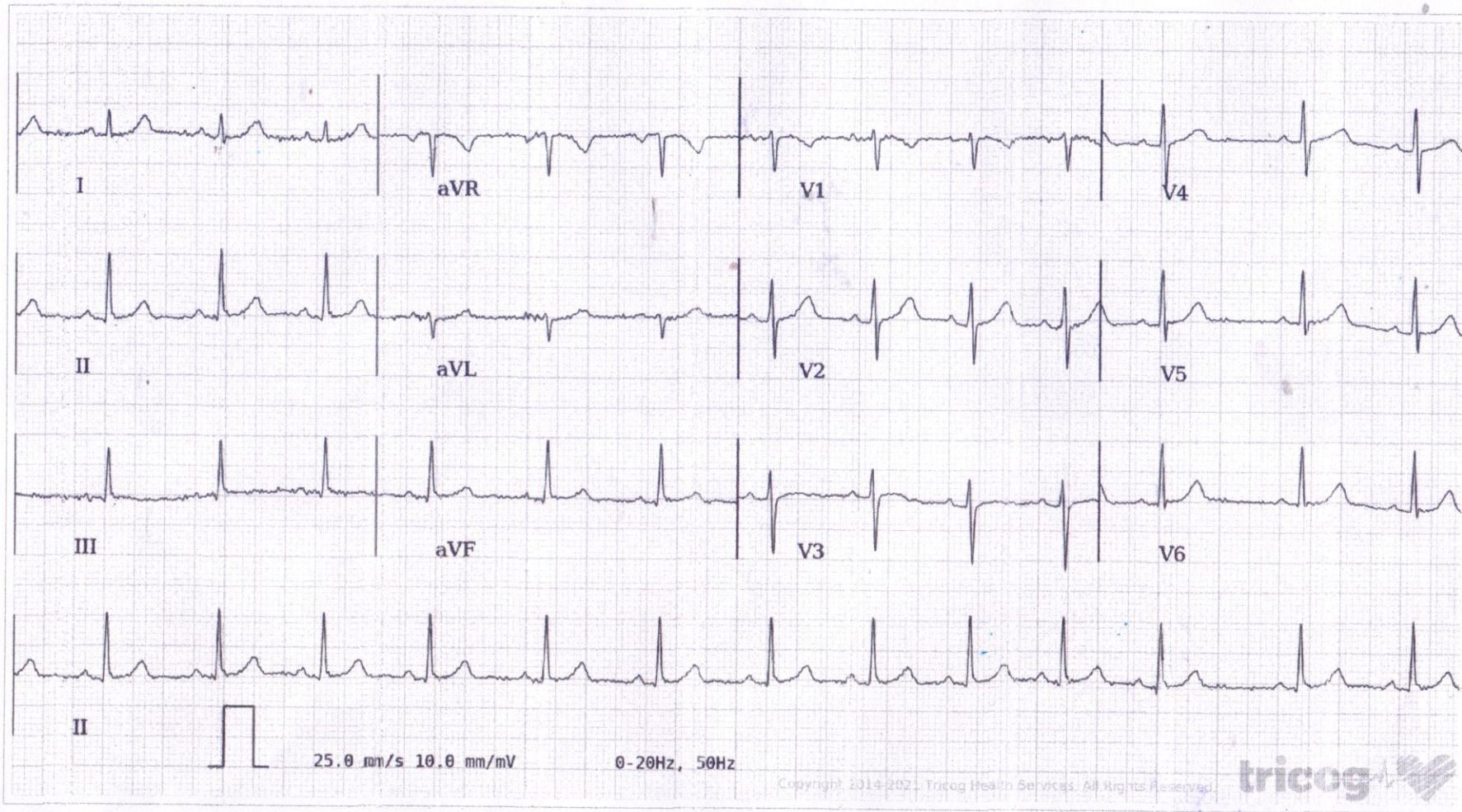

AR: 83 bpm VR: 83 bpm QRSD: 66 ms QT: 356 ms QTc: 418 ms PRI: 146 ms P-R-T: 29° 73° 31°

ECG Within Normal Limits: Sinus Rhythm, Normal Axis, with Marked Sinus Arrhythmia. Please correlate clinically.

AUTHORIZED BY

Dr. Charit
MD, DM: Cardiology

REPORTED BY

Dr Prathima S.K

Disclaimer: Analysis in this report is based on ECG alone and should only be used as an adjunct to clinical history, symptoms and results of other invasive and non-invasive tests and must be interpreted by a qualified physician.

63382