

<b>Name</b> : Mr. SYED ALTAF AHMED  <b>Address</b> : ECITY  <b>Plan</b> : ARCOFEMI MEDIWHEEL MALE AHC CREDIT PAN INDIA OP AGREEMENT	<b>Age:</b> 47 Y  <b>Sex:</b> M	<b>UHID:</b> CELE.0000127138  <small>*CELE.0000127138*</small> <b>OP Number:</b> CELEOPV332779 <b>Bill No</b> :CELE-OCR-54272 <b>Date</b> : 20.01.2024 10:33
--	---------------------------------------	---

Sno	Service Type/ServiceName	Department
1	ARCOFEMI - MEDIWHEEL - FULL BODY ANNUAL PLUS ABOVE 50Y MALE - 2D ECHO - PAN INDIA - FY2324	
<del>1</del>	<del>GAMMA GLUTAMYL TRANSFERASE (GGT)</del>	
<del>2</del>	<del>PROSTATIC SPECIFIC ANTIGEN (PSA TOTAL)</del>	
<del>3</del>	<del>2 D ECHO</del>	
<del>4</del>	<del>LIVER FUNCTION TEST (LFT)</del>	
<del>5</del>	<del>GLUCOSE, FASTING</del>	
<del>6</del>	<del>HEMOGRAM + PERIPHERAL SMEAR</del>	
<del>7</del>	<del>DIET CONSULTATION</del>	
<del>8</del>	<del>COMPLETE URINE EXAMINATION</del>	
<del>9</del>	<del>URINE GLUCOSE(POST PRANDIAL)</del>	
<del>10</del>	<del>PERIPHERAL SMEAR</del>	
<del>11</del>	<del>ECG</del>	
<del>12</del>	<del>RENAL PROFILE/RENAL FUNCTION TEST (RFT/KFT)</del>	
<del>13</del>	<del>DENTAL CONSULTATION</del> 15/20	
<del>14</del>	<del>GLUCOSE, POST PRANDIAL (PP), 2 HOURS (POST MEAL)</del>	
<del>15</del>	<del>URINE GLUCOSE(FASTING)</del>	
<del>16</del>	<del>HbA1c, GLYCATED HEMOGLOBIN</del>	
<del>17</del>	<del>X-RAY CHEST PA</del>	
<del>18</del>	<del>ENT CONSULTATION</del>	
<del>19</del>	<del>FITNESS BY GENERAL PHYSICIAN</del>	
<del>20</del>	<del>BLOOD GROUP ABO AND RH FACTOR</del>	
<del>21</del>	<del>LIPID PROFILE</del>	
<del>22</del>	<del>BODY MASS INDEX (BMI)</del>	
<del>23</del>	<del>OPHTHAL BY GENERAL PHYSICIAN</del>	
<del>24</del>	<del>ULTRASOUND - WHOLE ABDOMEN</del> 8	
<del>25</del>	<del>THYROID PROFILE (TOTAL T3, TOTAL T4, TSH)</del>	

Audio - 3

Physio - 14

NAME: M. Syed Altaf Ahmed AGE/SEX: 47y/M UHID: CELE-000012718

CHIEF COMPLAINTS:

PAST/FAMILY HISTORY:-

- Left Inguinal hernia surgery in 2020

ALLERGIES:-

GENERAL EXAMINATION:-

PULSE: 95	BP: 139/91	TEMP:	RR:
HT: 165	WT: 87.9	WAIST: 118 cm	BMI: 32.2

Hip - 117 cm

SYSTEMIC EXAMINATION:-

VISION SCREENING

Vision	Rt	Li	With Corrections
DISTANT	CF DT 2mtr	9/20	6/9
NEAR	N6	N6	-
COLOUR	N	N	normal

Chest: B/L NVBS

CVS: S<sub>1</sub>S<sub>2</sub> (+), no murmurs.

P/A: NAD

RE: - Plaw — CF 2MT

LE: - 1.25 -1.50 90 6/9.

IMPRESSION:-

FINAL RECOMMENDATIONS:-

<b>NAME:</b>	MR. SYED ALTAF AHMED
<b>AGE / SEX:</b>	47 YRS/ MALE
<b>DATE:</b>	20/01/2024
<b>REFERRED BY:</b>	ARCOFEMI

**ABDOMINAL ULTRASONOGRAPHY REPORT**

**LIVER:** appear normal in size and moderately Increased echogenicity. No focal lesion seen. The intra hepatic biliary and portal venous radicals are normal. Portal vein and CBD is normal

**GALL BLADDER:** moderately distended and appears normal. No abnormal wall thickening / pericholecystic fluid seen.

**PANCREAS:** Normal to the extent visualized.

**SPLEEN:** normal in size and echo texture. No focal lesion noted.

**KIDNEYS:** Both kidneys are normal in size and echo texture. Normal cortico-medullary differentiation is maintained. No calculus / hydronephrosis on both sides.

**PELVIC ORGANS:**

Urinary bladder is moderately distended and appears normal.

Prostate appear normal in size and echogenicity.

No free fluid in the abdomen and pelvis.

**Small umbilical hernia with omentum as its content, defect measuring 15 mm.**

**IMPRESSION:**

- **GRADE II FATTY LIVER.**
- **Small umbilical hernia with omentum as its content.**

*To correlate clinically & with other investigations.  
Not for medico-legal purpose*



**DR. VIGNESH K**

**CONSULTANT RADIOLOGIST**

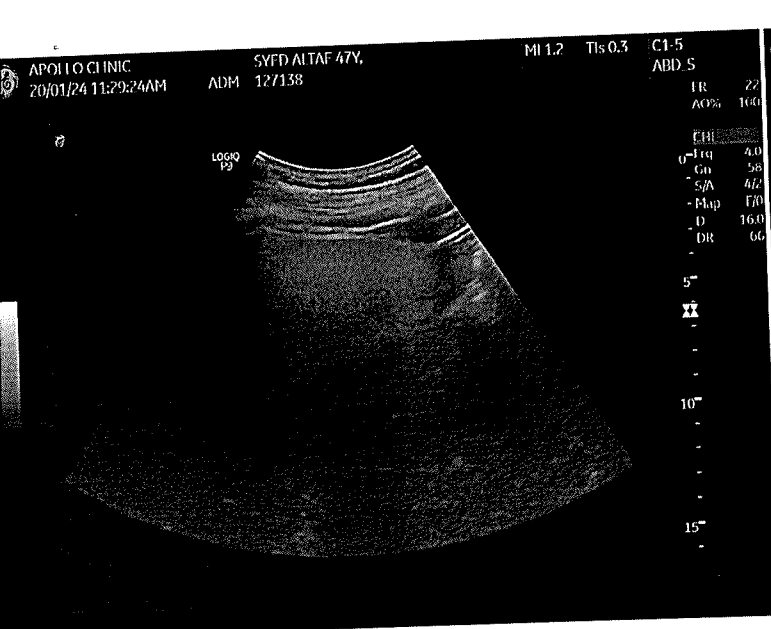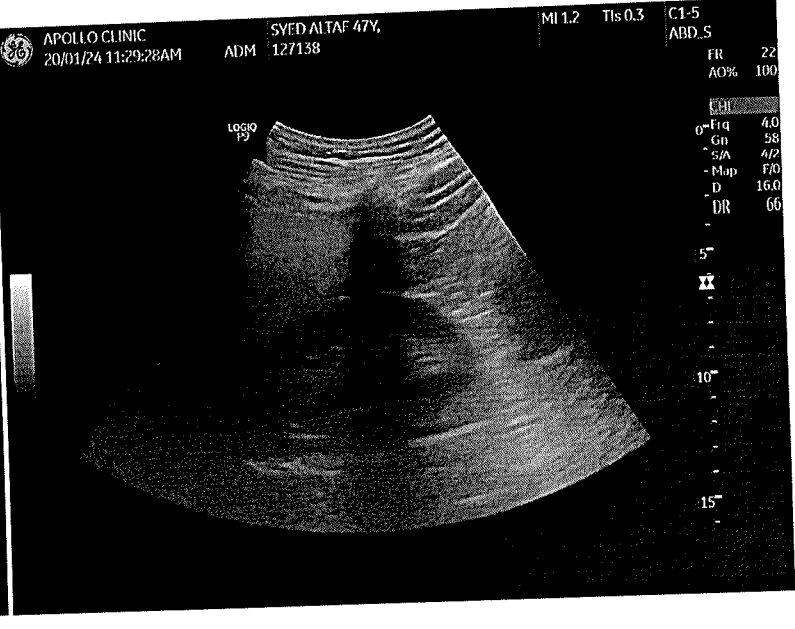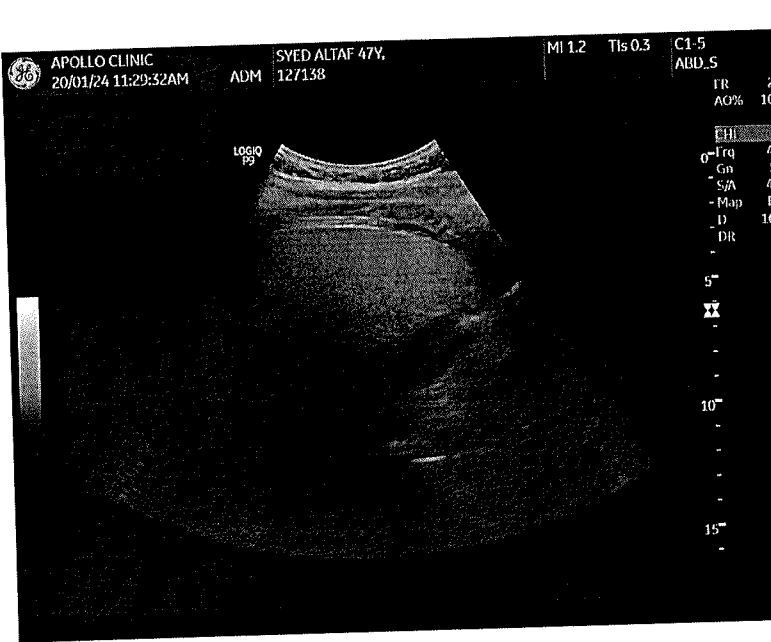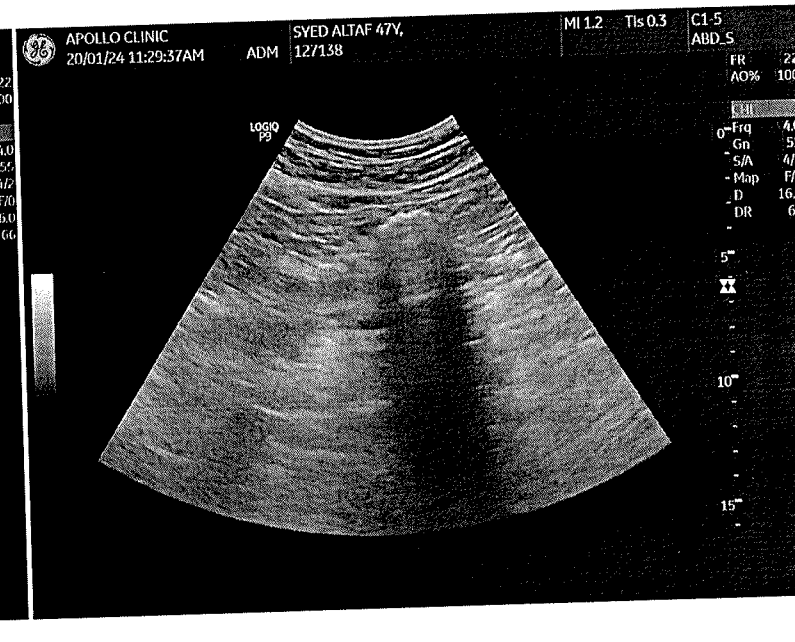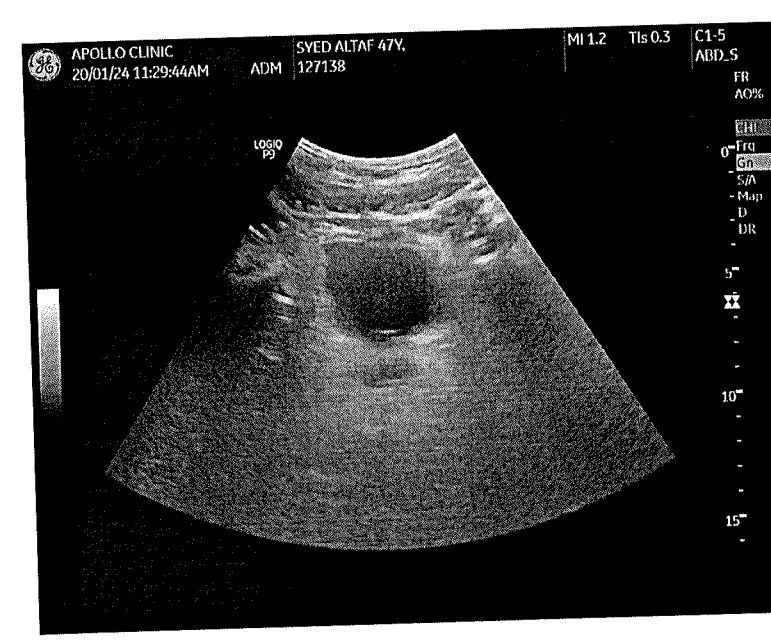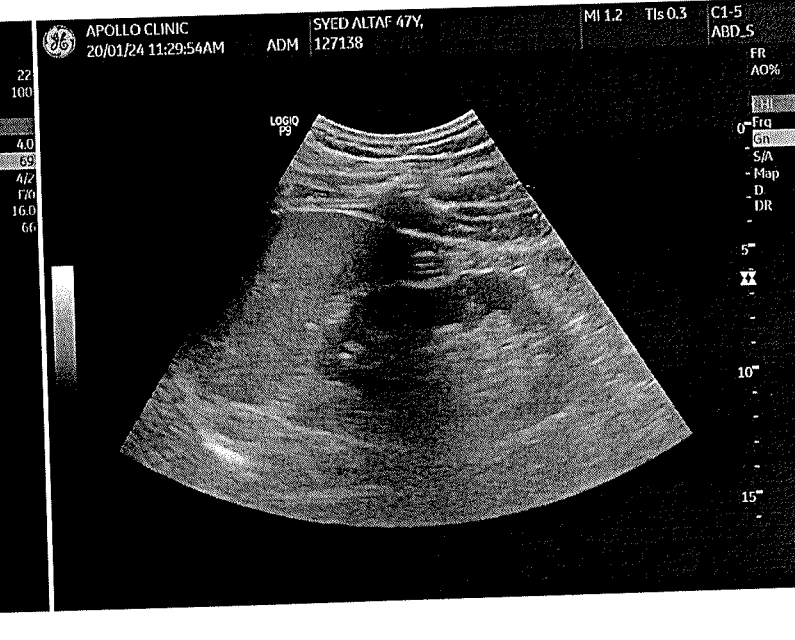

APOLLO CLINIC  
20/01/24 11:30:15AM

SVED ALTAF 47Y,  
ADM 127138

MI 1.2 TIs 0.6 1.3-12  
ABD. S

FR 34  
AO% 100

LOGIO P9

4" II  
6"  
8"

1 L 1.50 cm

APOLLO CLINIC  
20/01/24 11:30:24AM

SVED ALTAF 47Y,  
ADM 127138

MI 1.2 TIs 0.6 1.3-12  
ABD. S

FR 34  
AO% 100

LOGIO P9

4" II  
6"  
8"

1 L 1.39 cm

## 2-D ECHO-CARDIOGRAPHY DOPPLER & COLOUR DOPPLER REPORT

NAME : MR SYED ALTAF AHMED

DATE :20/01/2024

AGE/SEX:47Y/ M

REF:ARCOFEMI MEDIWHEEL

UHID:127138

\*\*\* MEASUREMENTS & FLOW VELOCITIES AS DEPICTED IN IMAGES OVERLEAF.

1. NORMAL VALVES.
2. NORMAL FLOW ACROSS ALL VALVES.
3. NO MR/ AR/ TR.
4. NORMAL GREAT VESSELS.
5. NORMAL SYSTEMIC VEINS & AT LEAST 3 PULMONARY VEINS SEEN DRAINING INTO LA.
6. NORMAL SIZED CHAMBERS.
7. NO REGIONAL WALL MOTION ABNORMALITIES.
8. INTACT SEPTAE ( IVS & IAS ).
9. GOOD LV & RV SYSTOLIC FUNCTION.LVEF 60%
10. PERICARDIUM : NORMAL
11. NO OBVIOUS VEGETATION / CLOTS.



**DR DAYANAND YALIGAR**

**Cardiologist**

*To correlate with clinical findings & other relevant investigations .*

**Apollo Health and Lifestyle Limited**

(CIN - U85110TG2000PLC115819)

Regd. Office: 1-10-60/62, Ashoka Raghupathi Chambers, 5th Floor, Begumpet, Hyderabad, Telangana - 500 016.  
Ph No: 040-4904 7777, Fax No: 4904 7744 | Email ID: enquiry@apollohl.com | www.apollohl.com

**APOLLO CLINICS NETWORK KARNATAKA**

**Bangalore** (Basavanagudi | Bellandur | Electronic City | Fraser Town | HSR Layout | Indira Nagar | JP Nagar | Kundalahalli | Koramangala | Sarjapur Road) **Mysore** (VV Mohalla)

Online appointments: www.apolloclinic.com

TO BOOK AN APPOINTMENT

 **1860 500 7788**

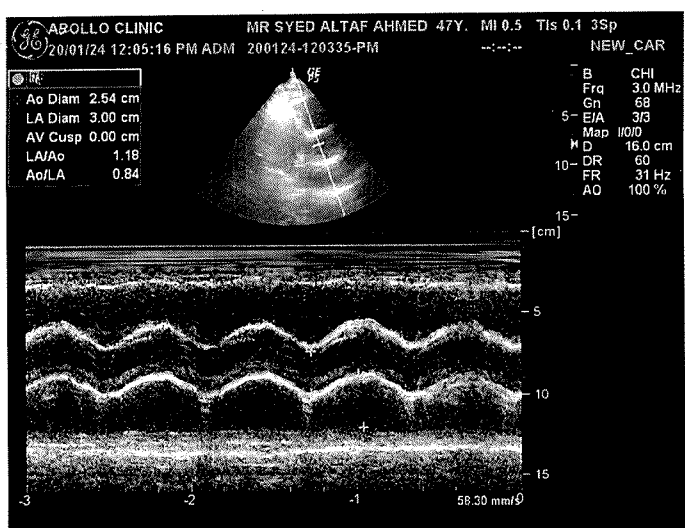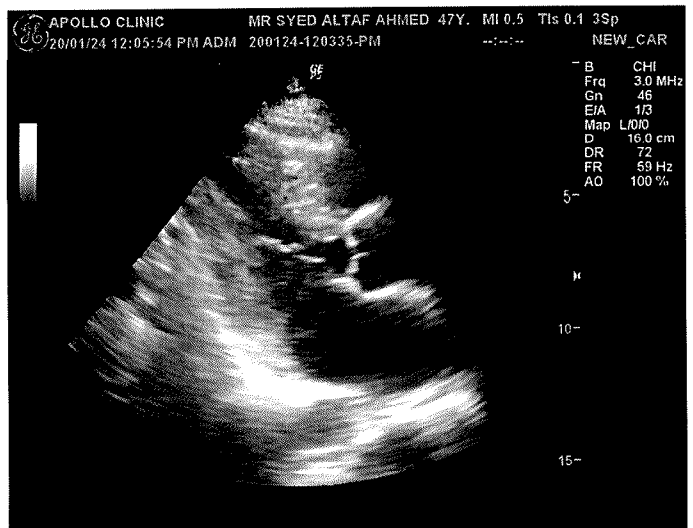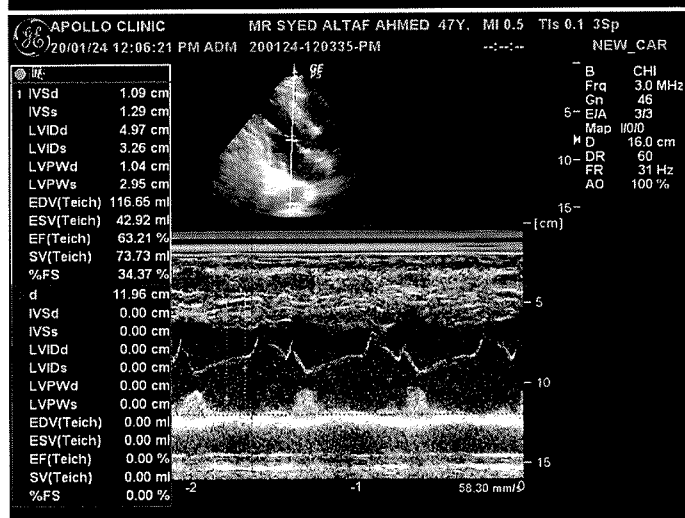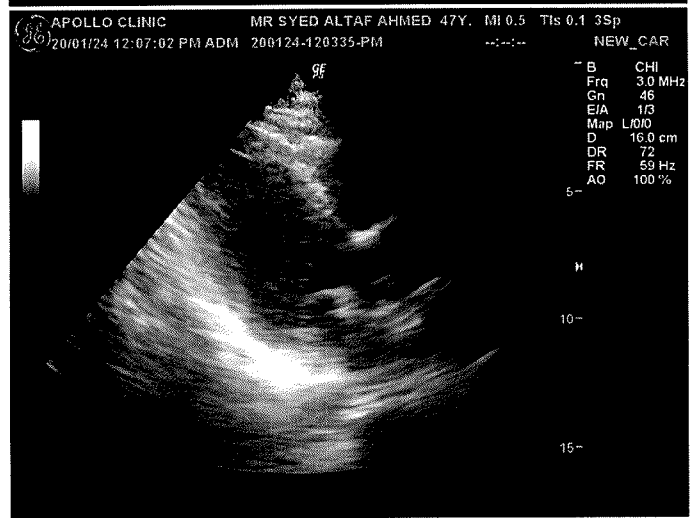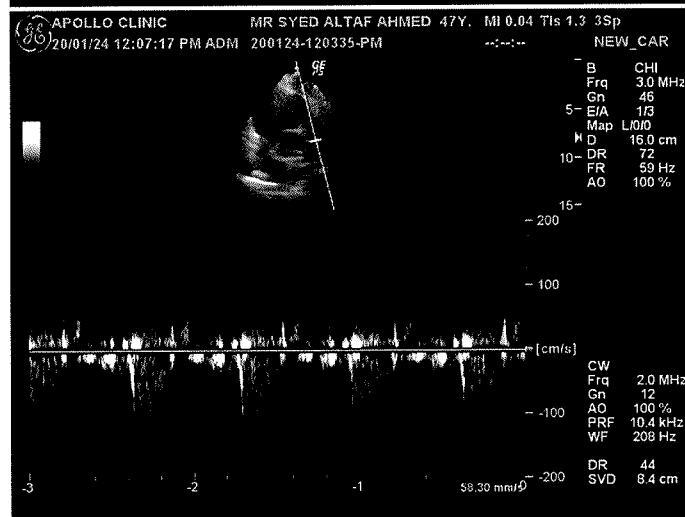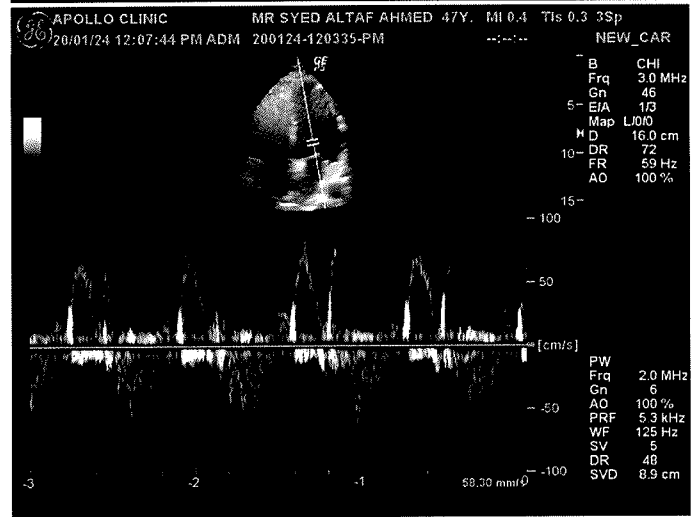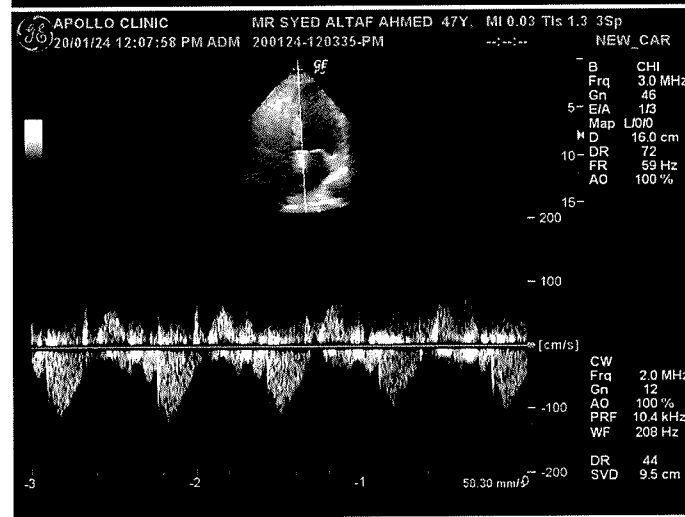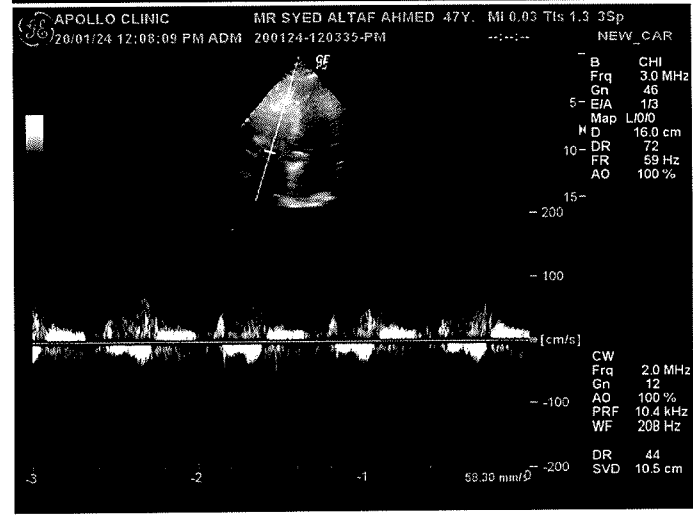

Date: IST: 2024-01-20 08:28:27

Report ID: AHLLP\_00XHEI1PU6S20NIJ\_V6S20NIJ

**Personal Details**  
UHID: 00XHEI1PU6S20NIJ  
PatientID: 12345  
Name: MR AHMED SYED ALTAF  
Age: 47  
Gender: Male  
Mobile: 9632734327

**Pre-Existing Medical-  
Conditions**

**Vitals**

**Measurements**  
HR : 83 BPM  
PR : 179 ms  
PD : 121 ms  
QRS : 92 ms  
QRS Axis : 18 deg  
QT/QTc : 356/395 ms

**Interpretation**  
Normal sinus rhythm  
Normal axis  
Qs complex in septal leads  
Possible old septal infarction  
To correlate clinically

This trace is generated by Kardiascreen, Cloud-Connected, Portable, Digital, 6-12 Lead Scalable ECG platform from MEDRIX

**Apollo Medical  
Centre**  
LAXMI NAGAR D-06

Authorized by  
  
Dr. Yogesh Kohari  
MD, DNB, FESC, FEP  
Reg No- KMC 44065

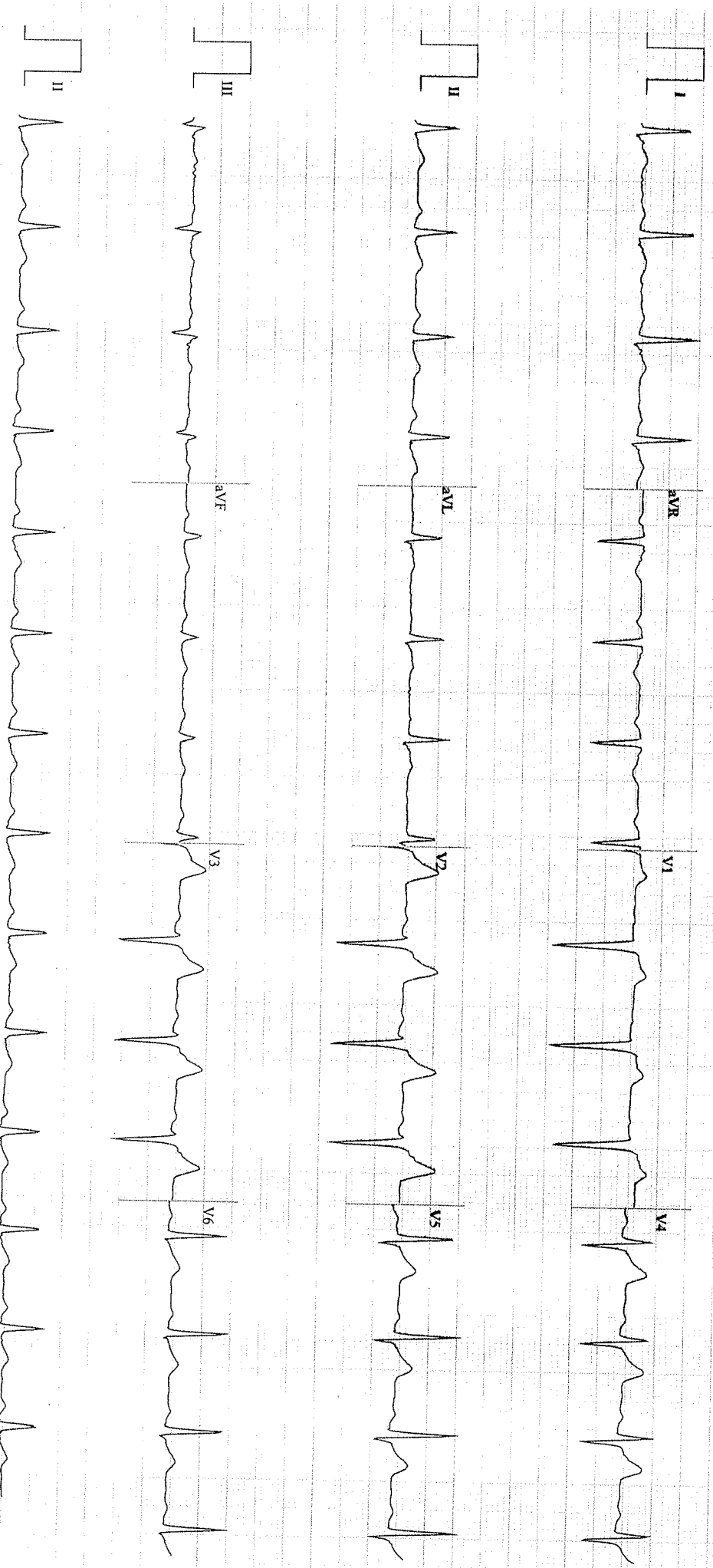

Speed: 25 mm/sec F: 0.05 - 40 Hz Limb: 10 mm/mV Chest: 10 mm/mV

Disclaimer: 1. Analysis in this report is based on ECG alone and should be used as an adjunct to clinical history. 2. Normal ECG does not rule out heart disease. Abnormal ECG does not always mean severe heart disease. Comments & report is based on available data. Clinical correlation is important.



Patient Name : Mr. SYED ALTAF AHMED  
UHID : CELE.0000127138  
Reported on : 20-01-2024 18:18  
Adm/Consult Doctor :

Age : 47 Y M  
OP Visit No : CELEOPV332779  
Printed on : 20-01-2024 18:18  
Ref Doctor : SELF

**DEPARTMENT OF RADIOLOGY**

**X-RAY CHEST PA**


Both lung fields and hila are normal .  
No obvious active pleuro-parenchymal lesion seen .  
Both costophrenic and cardiophrenic angles are clear .  
Both diaphragms are normal in position and contour .  
Thoracic wall and soft tissues appear normal.

**CONCLUSION :**

No obvious abnormality seen

Printed on:20-01-2024 18:18

---End of the Report---

  
For **Dr. VIGNESH K**  
MBBS, MD Radio-Diagnosis  
Radiology

**Apollo Health and Lifestyle Limited**

(CIN - U85110TG2000PLC115819)  
Regd. Office: 1-10-60/62, Ashoka Raghupathi Chambers, 5th Floor, Begumpet, Hyderabad, Telangana - 500 016.

Ph No: 040-4904 7777, Fax No: 4904 7744 | Email ID: enquiry@apollohl.com | www.apollohl.com

**APOLLO CLINICS NETWORK KARNATAKA**

**Bangalore** (Basavanagudi | Bellandur | Electronic City | Fraser Town | HSR Layout | Indira Nagar | JP Nagar | Kundalahalli | Koramangala | Sarjapur Road) **Mysore** (VV Mohalla)

Online appointments: www.apolloclinic.com

TO BOOK AN APPOINTMENT

 **1860 500 7788**

Mr. Ahmed Syed Atoof  
47y / m.

20/1/24

Dr. YASHASWI, MBBS, DLO  
FELLOW IN RHINOLOGY  
ALLERGY SPECIALIST  
REG. No: 71913  
MOB.: 9448089291 / 9945199933

Height :	Weight :	BMI :	Waist Circum :
Temp :	Pulse :	Resp :	B.P :

General Examination / Allergies  
History

~~ASV~~  
PTA.

Clinical Diagnosis & Management Plan

Came for regular ENT  
check - up  
O/E (R) (L)  
EAC (N) (N)  
TM (MS patch) (MS patch)  
Rinne +ve  
Webers (N) / ↓  
ABC (N) / ↓  
Nose - DNS  
Throat - NAD  
c - spec (R) side

Follow up date:

Doctor Signature

9632734327

Government of India

अधार

Issue Date: 29/09/2013



स्येद अल्ताफ अहमद  
Syed Altaf Ahmed  
जन्म दिनांक / DOB: 16/08/1976  
पुरुष / MALE

8150 4464 5840

मेरा आधार, मेरी पहचान

011-41195959

Dear MR. AHMED SYED ALTAF,

We have received your booking request for the following health checkup, please upload HRM Letter as soon as possible.

Upload HRM Letter

**Booking Date** : 15-01-2024  
**User Package Name** : Mediwheel Full Body Health Checkup Male Above 40  
**Hospital Package Name** : Mediwheel Full Body Annual Plus Above 50 Male  
**Health Check Code** : PKG10000367  
**Name of Diagnostic/Hospital** : Apollo Clinic - Electronic City  
**Address of Diagnostic/Hospital** : Apollo Clinic, 323/100, Opp.Ajmera infinity Apartment, Neeladri Nagar, Electronic city Phase -1, Electronic city - 560100  
**Appointment Date** : 20-01-2024  
**Preferred Time** : 8:00am

**Member Information**

Booked Member Name	Age	Gender
MR. AHMED SYED ALTAF	47 year	Male

We will get back to you with confirmation update shortly. Please find the package details as attached for your reference.

**Tests included in this Package** :

- Bmi Check 12
- Ent Consultation (6) 9:30 to 11
- Dietician Consultation
- Thyroid Profile
- ESR
- Blood Glucose (Fasting)
- General Physician Consultation (25) Dr. Soumya
- TMT OR 2D ECHO (11)
- Blood Group
- Blood Glucose (Post Prandial)
- Chest X-ray
- ECG
- USG Whole Abdomen 8
- Eye Check-up consultation 5
- Urine Sugar Fasting
- Urine Sugar PP
- Dental Consultation 15/20
- Urine analysis
- CBC
- HbA1c
- Lipid Profile

Physo - 14 Audio - 3



LETTER OF APPROVAL / RECOMMENDATION

To,

The Coordinator,  
Mediwheel (Arcofemi Healthcare Limited)  
Helpline number: 011- 41195959

Dear Sir / Madam,

**Sub: Annual Health Checkup for the employees of Bank of Baroda**

This is to inform you that the following employee wishes to avail the facility of Cashless Annual Health Checkup provided by you in terms of our agreement.

PARTICULARS	EMPLOYEE DETAILS
NAME	MR. AHMED SYED ALTAF
EC NO.	106819
DESIGNATION	SINGLE WINDOW OPERATOR A
PLACE OF WORK	BANGALORE, KORAMANGALA
BIRTHDATE	16-08-1976
PROPOSED DATE OF HEALTH CHECKUP	16-01-2024
BOOKING REFERENCE NO.	23M106819100083720E

This letter of approval / recommendation is valid if submitted along with copy of the Bank of Baroda employee id card. This approval is valid from **11-01-2024** till **31-03-2024** The list of medical tests to be conducted is provided in the annexure to this letter. Please note that the said health checkup is a **cashless facility** as per our tie up arrangement. We request you to attend to the health checkup requirement of our employee and accord your top priority and best resources in this regard. The EC Number and the booking reference number as given in the above table shall be mentioned in the invoice, invariably.

We solicit your co-operation in this regard.

Yours faithfully,

Sd/-

**Chief General Manager**  
**HRM Department**  
**Bank of Baroda**

(Note: This is a computer generated letter. No Signature required. For any clarification, please contact Mediwheel (Arcofemi Healthcare Limited))