

35 Years

Rate 61

PR 156

QRSD 98

QT 396

QTc 399

--AXIS--

P 32

QRS 35

T 43

12 Lead: Standard Placement





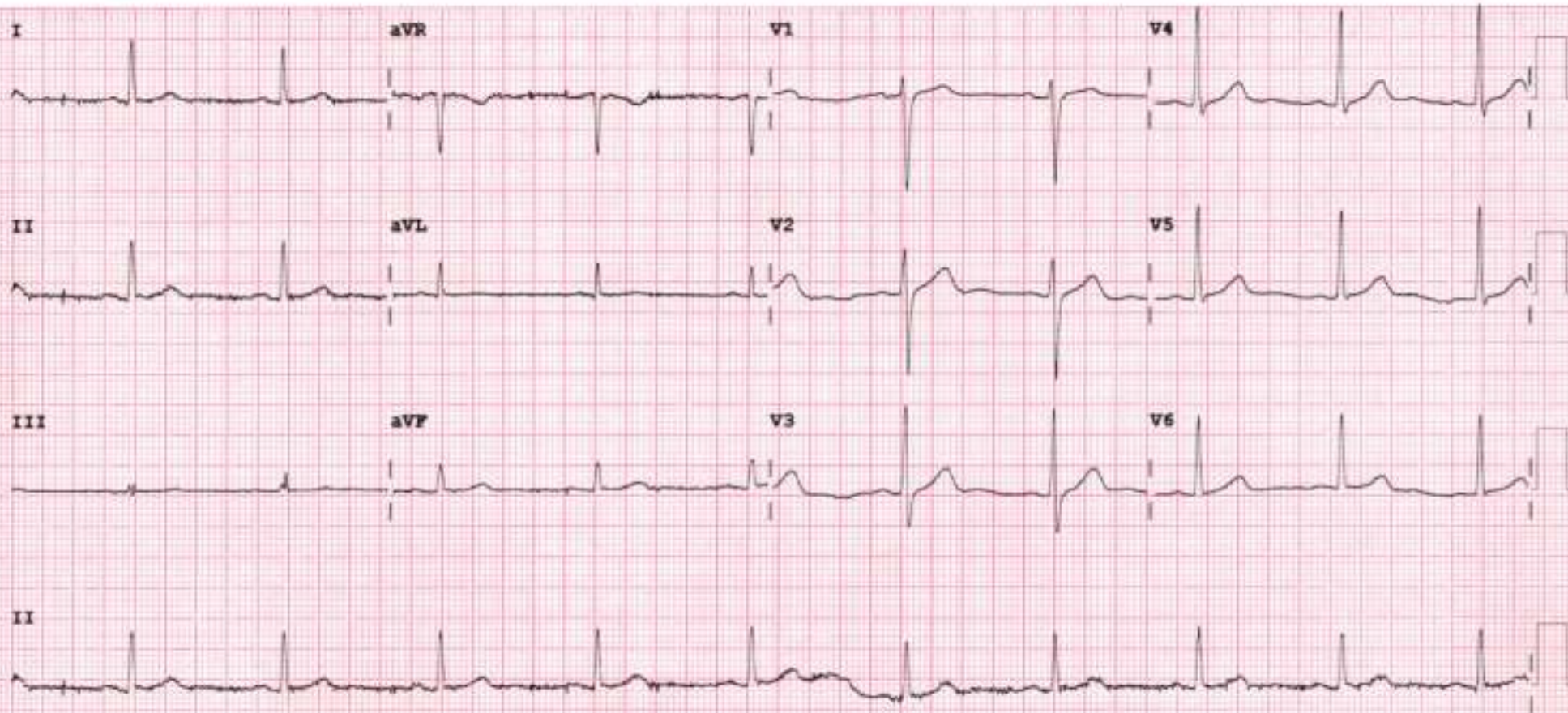

2D-ECHOCARDIOGRAPHY AND COLOR DOPPLER REPORT

NAME: OMPRAKASH VAISHNAV

AGE/SEX: 35 YRS/MALE

DATE: 23/02/2024

REF BY: DIRECT

OBSERVATION:

- NORMAL LV SIZE AND NORMAL LV SYSTOLIC FUNCTION. LVEF = 60% (VISUAL).
- NO RWMA AT REST.
- GRADE I LV DIASTOLIC DYSFUNCTION.
- TRIVIAL MR. NO MS.
- NO AR. NO AS.
- TRIVIAL TR. NO PAH.
- NORMAL SIZED LA, RA & RV WITH NORMAL RV SYSTOLIC FUNCTION.
- NORMAL SIZED MPA, RPA & LPA.
- INTACT IAS & IVS.
- NO E/O INTRACARDIAC CLOT/VEGETATION/PE.
- NORMAL IVC.
- NORMAL PERICARDIUM.

LA: 33MM

AO: 28MM

IVS: 12/14MM

LVPW: 11/13MM

LVID: 45/28MM

CONCLUSION:

- NORMAL LV/RV SIZE AND SYSTOLIC FUNCTION.
- NO RWMA AT REST.
- LVEF = 60% (VISUAL).

DR. NIRAV BHALANI
[CARDIOLOGIST]

DR. ARVIND SHARMA
[CARDIOLOGIST]



PATIENT NAME: OMPRAKASH VAISHNAV

AGE/SEX: 35 YRS/M

DATE: Friday, 23 February 2024

CHEST X-RAY (PA)

Both lung fields appear normal.

Both hila appear normal

Bilateral costo-phrenic angles appear grossly clear

Mediastinum and cardiac shadow appear normal

Bony thorax appears unremarkable

No evidence of free gas under domes of diaphragm

IMPRESSION:

- NO SIGNIFICANT ABNORMALITY NOTED IN LUNG FIELDS
- NORMAL CARDIAC SHADOW

DR SHARAD RUNGTA (MD & DNB)
CONSULTANT RADIOLOGIST

Not all pathologies can be detected on ultrasound in each scan. Further radiographic evaluation is suggested if required.





PATIENT NAME: OMPRAKASH VAISHNAV

AGE/SEX: 35 YRS/M

DATE: Friday, 23 February 2024

ULTRASOUND OF ABDOMEN & PELVIS

LIVER appears normal in size and shows mildly raised parenchymal echogenicity. No evidence of focal lesion. No evidence of dilated IHBR or portal vein. CBD appears normal.

GALL BLADDER is distended. No e/o wall thickening, pericholecystic edema or calculus within.

VISUALIZED PART OF PANCREAS appears normal. MPD is WNL.

SPLEEN appears normal in size and shows normal parenchymal echogenicity. No evidence of focal lesion.

BOTH KIDNEYS appear normal in size and position.

Show normal cortical echogenicity. Corticomedullary differentiation is maintained.

No calculus or hydronephrosis on either side.

URINARY BLADDER is full. Mucosal surface appears smooth with no e/o obvious wall thickening or calculus within.

PROSTATE appears normal in size. No evidence of focal lesion noted.

BOWEL LOOPS appear normal and show normal peristalsis

No evidence of LYMPHADENOPATHY noted.

No evidence of ASCITES or PLEURAL EFFUSION noted.

IMPRESSION:

- Grade I Fatty Liver.

DR SHARAD RUNGTA (MD & DNB)
CONSULTANT RADIOLOGIST

Not all pathologies can be detected on ultrasound in each scan. Further radiographic evaluation is suggested if required.





Patient Name :	Omprakash . Vaishnav	Sample No. :	20240213452
Patient ID :	20240208269	Visit No. :	OPD20240226474
Age / Sex :	35y/Male	Call Date :	23/02/2024 09:27
Consultant :	DR SAURABH JAIN	S. Coll. Date :	23/02/2024 10:09
Ward :	-	Report Date :	23/02/2024 17:50

CBC, ESR

Investigation	Result	Normal Value
Hemoglobin :	14.9 gm/dl	13.5 to 18.0 gm/dl
P.C.V. :	45.5 %	42.0 to 52.0 %
M.C.V. :	89.7 fL	78 to 100 fL
M.C.H. :	29.4 pg	27 to 31 pg
M.C.H.C. :	32.7 g/dl	32 to 36 g/dl
RDW :	11.5 %	11.5 to 14.0 %
RBC Count :	5.07 X 10 ⁶ /cumm	4.7 to 6.0 X 10 ⁶ /cumm
Polymorphs :	52 %	38 to 70 %
Lymphocytes :	45 %	15 to 48 %
Eosinophils :	1 %	0 to 6 %
Monocytes :	2 % [L]	3 to 11 %
Total :	100	< 100 > 100
WBC Count :	5800 /cmm	4000 to 10000 /cmm
Platelets Count :	246000 /cmm	1,50,000 to 4,50,000 /cmm
ESR - After One Hour :	17 mm/hr [H]	1 to 13 mm/hr

Dr.Mehul Desai
M.B.D.C.P
Reg.No.G-9521



Patient Name : Omprakash , Vaishnav	Sample No. : 20240213452
Patient ID : 20240208289	
Age / Sex : 35y/Male	Visit No. : OPD20240226474
Consultant : DR SAURABH JAIN	Call. Date : 23/02/2024 09:27
Ward :	S. Coll. Date : 23/02/2024 10:09
	Report Date : 23/02/2024 17:50

Blood Group

Investigation	Result	Normal Value
BLOOD GROUP :		
ABO	B	
Rh	Positive	

FBS & PPBS

Investigation	Result	Normal Value
Blood Sugar (FBS) :	77 mg/dl	74 - 100 mg/dl
Urine Sugar (FUS) :	Nil	
Blood Sugar (PP2BS) :	102 mg/dl	70 to 120 mg/dl
Urine Sugar (PP2US) :	Nil	

HBA1C

Investigation	Result	Normal Value
Glycosylated Hb :	5.5 %	Near Normal Glycemia : 6 to 7 Excellent Control : 7 to 8 Good Control : 8 to 9 Fair Control : 9 to 10 Poor Control : > 10
Average Plasma Glucose of Last 3 Months :	111.15	

Dr.Mehul Desai
M.B.D.C.P
Reg.No.G-9521



Patient Name :	Omprakash . Vaishnav	Sample No. :	20240213452 
Patient ID :	20240208289	Visit No. :	OPD20240226474
Age / Sex :	35y/Male	Call. Date :	23/02/2024 09:27
Consultant :	DR SAURABH JAIN	S. Col. Date :	23/02/2024 10:09
Ward :	-	Report Date :	23/02/2024 17:50

Lipid Profile

Investigation	Result	Normal Value
Sample :	Fasting	
Sample Type :	Normal	
Cholesterol (Chol) :	157 mg/dl	Low risk : < 200 Moderate risk : 200 - 239 High risk : > or = 240
Triglyceride :	75 mg/dl	Normal : < 200.0 High : 200 - 499 Very High : > or = 500
HDL Cholesterol :	46 mg/dl	Low risk : >or = 60 mg/dL High risk : Up to 35 mg/dL
LDL :	96 mg/dl [L]	131.0 to 159.0(N) < 130.0(L) > 159.0(H)
VLDL :	15 mg/dl	Up to 0 to 34 mg/dl
LDL/HDL Ratio :	2.09	Low risk : 0.5 to 3.0 Moderate risk : 3.0 to 6.0 Elevted level high > 6.0
Total Chol / HDL Ratio :	3.41	Low Risk : 3.3 to 4.4 Average Risk : 4.4 to 7.1 Moderate Risk : 7.1 to 11.0 High Risk : > 11.0
Total Lipids :	578 mg/dl	400 to 700 mg/dl

Note :- Lipemic samples give high triglyceride value and falsely low LDL value.



Dr.Mehul Desai
M.B.D.C.P
Reg.No.G-9521



Patient Name :	Omprakash . Vaishnav	Sample No. :	20240213452
Patient ID :	20240208289	Visit No. :	OPD20240226474
Age / Sex :	35y/Male	Call. Date :	23/02/2024 09:27
Consultant :	DR SAURABH JAIN	S. Coll. Date :	23/02/2024 10:09
Ward :	-	Report Date :	23/02/2024 17:50

LFT (Liver Function Test)

Investigation	Result	Normal Value
Total Bilirubin :	0.7 mg/dl	0.2 to 1.0 mg/dl
Direct Bilirubin :	0.3 mg/dl	0.0 to 0.2 mg/dl
Indirect Bilirubin :	0.4 mg/dl	0.0 to 0.8 mg/dl
AST (SGOT) :	58 U/L [H]	5 to 34 U/L
ALT (SGPT) :	38 U/L	0 to 55 U/L
Total Protein (TP) :	6.9 g/dL	6.4 to 8.3, g/dl
Albumin (ALB) :	4 g/dl	3.5 to 5.2 g/dl
Globulin :	2.9 g/dl	2.3 to 3.5 g/dl
A/G Ratio :	1.38	
Alkaline Phosphatase (ALP) :	123 U/L	40 to 150 U/L
GAMMA GT. :	26 U/L	7 to 35 U/L

Dr. Mehul Desai
M.B.D.C.P
Reg.No.G-9521



Patient Name : Omprakash . Vaishnav

Sample No. : 20240213452



Patient ID : 20240208289

Visit No. : OPD20240226474

Age / Sex : 35y/Male

Call. Date : 23/02/2024 09:27

Consultant : DR SAURABH JAIN

S. Coll. Date : 23/02/2024 10:09

Ward :


Report Date : 23/02/2024 17:50

RENAL FUNCTION TEST

Investigation	Result	Normal Value
Creatinine :	0.8 mg/dl	0.6 - 1.4 mg/dl
Urea :	28 mg/ dl	13 - 45 mg/dl
Uric Acid :	4.4 mg/dl	3.5 - 7.2 mg/dl
Calcium :	8.2 mg/dl	8.5 - 10.5
Phosphorus :	4.9 mg/dl	1.5 - 6.8

Dr.Mehul Desai
M.B.D.C.P
Reg.No.G-9521



Patient Name : Omprakash . Vaishnav	Sample No. : 20240213452
Patient ID : 20240208289	
Age / Sex : 35y/Male	Visit No. : OPD20240226474
Consultant : DR SAURASH JAIN	Call. Date : 23/02/2024 09:27
Ward : -	S. Coll. Date : 23/02/2024 10:09
	Report Date : 23/02/2024 17:50

Urine R/M

Investigation	Result	Normal Value
Quantity - :	20 ml	
Colour - :	Pale Yellow	
Reaction (pH) :	5.0	4.6-8.0
Turbidity :	Clear	
Deposit :	Absent	Absent
Sp.Gravity :	1.020	1.005-1.010
Protein :	Absent	Absent
Glucose :	Absent	Absent
Bile Salts :	Absent	Absent
Bile pigments :	Absent	Absent
Ketones :	Absent	Absent
Urobilinogen :	Absent	
Blood :	Absent	Absent
Pus Cells :	Absent /hpf	0-5/hpf
Red Blood Cells :	Absent /hpf	Absent
Epithelial Cells :	0-1 /hpf	

Dr.Mehul Desai
M.B.D.C.P
Reg.No.G-9521



Unipath Specialty Laboratory (Baroda) LLP - Platinum Complex, Opp. HDFC Bank, Nr. Radha Krishna char road, Akota, Vadodra - 390020
 Unipath Specialty Laboratory (Baroda) LLP - Platinum Complex, Opp. HDFC Bank, Nr. Radha Krishna char road, Akota, Vadodra - 390020
 Mobile: 7228800500 / 8155028222 | Email: info.baroda@unipathllp.in
 Home Visit / OPD Reception : 9998724579



TEST REPORT

Reg. No. : 40201012324 Reg. Date : 23-Feb-2024 12:03 Collected On : 23-Feb-2024 12:03
 Name : Mr. OMPRAKASH VAISHNAV Approved On : 23-Feb-2024 13:29
 Age : 35 Years Gender : Male Ref. No. : Dispatch At :
 Ref. By : Tele No. :
 Location : SAVITA SUPERSPECIALTY HOSPITAL @ WAGHODIYA ROAD

Test Name	Results	Units	Bio. Ref. Interval
THYROID FUNCTION TEST			
T3 (triiodothyronine) <small>Method: CLIA</small>	1.62	ng/mL	0.6 - 1.81
T4 (Thyroxine) <small>Method: CLIA</small>	12.00	µg/dL	4.5 - 12.6
TSH (ultra sensitive) <small>Method: CLIA</small>	1.270	µIU/mL	0.55 - 4.78
Sample Type: Serum			

Comments:
 Thyroid stimulating hormone (TSH) is synthesized and secreted by the anterior pituitary in response to a negative feedback mechanism involving concentrations of FT3 (free T3) and FT4 (free T4). Additionally, the hypothalamic tripeptide, thyrotropin-releasing hormone (TRH), directly stimulates TSH production. TSH stimulates thyroid cell production and hypertrophy, also stimulate the thyroid gland to synthesize and secrete T3 and T4. Quantification of TSH is significant to differentiate primary (thyroid) from secondary (pituitary) and tertiary (hypothalamus) hypothyroidism. In primary hypothyroidism, TSH levels are significantly elevated, while in secondary and tertiary hypothyroidism, TSH levels are low.

- TSH levels During Pregnancy :**
- First Trimester : 0.1 to 2.5 µIU/mL.
 - Second Trimester : 0.2 to 3.0 µIU/mL.
 - Third Trimester : 0.3 to 3.0 µIU/mL.

Reference : Carl A. Burtis, Edward R. Ashwood, David E. Bruns, Tietz Textbook of Clinical Chemistry and Molecular Diagnostics, 5th Edition, Philadelphia: WB Saunders, 2012:2170

End Of Report

This is an electronically authenticated report.

Test done from collected sample.

Printed On: 23-Feb-2024 13:31

We are open 24 x 7 & 365 days

Dr. Vishal Jhaveri
 M.B.B.S, D.C.P.
 Reg. G-13041
 LLP Identification Number: AAN-8932
 Page 1 of 1



Examination by Ophthalmologist

Name: OMPRAKASH VAISHNAV

Reg. No: 20240208289

Age/ Sex: 35/MALE

DOE: 23/02/2024

Medical History:

Examination of Eye:	Right	LEFT
External Examination:	<u>WNL</u>	<u>WNL</u>
Anti seg Examination:	<u>WNL</u>	<u>WNL</u>
Schiot Tonometry IOP:	<u>WNL</u>	<u>WNL</u>

Fundus:

Without Glass Distant Vision:	<u>6/118</u>	<u>6/118</u>
Near Vision:	<u>Ng</u>	<u>Ng</u>
With Glass Distant Vision:	<u>6/6</u>	<u>6/6</u>
Near Vision:	<u>Ng</u>	<u>Ng</u>

Colour Vision (With Ishihara Chart): Defective

Impression:

(BE) Color Blindness.

Advice:

Signature





Examination by Physician

Name: OMPRAKASH VAISHNAV

Reg. No: 20240208289

Age/ Sex: 35/MALE

DOE: 23/02/2024

Physical Examination

Height: 169 cm Weight: 90.1kg BMI: 31.51
Temperature: _____ Pulse: 87 BP: 158/102

Chief Complaints:

SPO2 - 98%
Headache
Newly detected HTN.

Past History:

NAD

Examination:

General Examination:

NAD

Systemic Examination:

NAD.

Investigation:

RBS _____

ECG _____

Others _____

Advice: T. calpol (rbo) 1 tab sos.

T. Pan-D 1-0-0

Signature: _____



T. Telsys - Am (40/5) 1-0-0 x 1 month.
- BP monitoring, / SRD



भारत सरकार
Government of India



UIDAI ID: 1804020213



ओम्प्रकाश वैशंभ
Omprakash Vaishnav
जन्म तिथि/DOB: 23/08/1988
पैर/ GENDER: MALE

4862 0261 6964
VID : 9183 3847 4541 5051



भारतीय विशिष्ट पहचान प्राधिकार
Unique Identification Authority of India



पता :

S/O चम्पेदास वैशंभ, 83 वैशंभ शिवान, पीपल चौक, मदनवाडी, कृष्ण मंडी, जोधपुर - 342007

Address :

S/O Champadas Vaishnav - 83 Vaishnav Shivan,
Pipli Chowk, Maderna Colony, Krishi Mandi,
Jodhpur, Rajasthan - 342007.



4862 0261 6964
VID : 9137 5237 8876 0371