



భారత ప్రభుత్వం

Government of India



గోపనబోయిన మాదురి

Gopanaboyina Madhuri

పుట్టిన సం. NoB:1988

స్త్రీ Female

2302 4284 9128



నా ఆధార్, నా గుర్తింపు



భారత విశిష్ట గుర్తింపు ప్రాధికార సంస్థ

Unique Identification Authority of India

చిరునామా:

D/O: గోపనబోయిన

నరసయ్య, 17-1-90(1).

సింహాద్రి నగర్ కందుకూరు.

కందుకూర్, కందుకూర్,

ప్రకాశం

ఆంధ్ర ప్రదేశ్, 523105

Address:

D/O: Gopanaboyina Narasaiyah,

17-1-90(1), SIMHADRI NAGAR
KANDUKURU, Kandukur,

Kandukur, Prakasam

Andhra Pradesh, 523105



1947



help @ uidai.gov.in

WWW

www.uidai.gov.in

ID : 2403090003
Name :
Sex :
Divisions:

HR 102bpm
P Dur/PR int 86/120ms
QRS Dur 94 ms
QT/QTc int 328/429 ms
P/QRS/T axis 59/76/-8°

Data Time: 2024-03-09 11:40
Age :
BP :
Bed No. :
RV5/SV1 amp 1.002/0.433mV
RV5+SV1 amp 1.435mV
RV6/SV2 amp 1.018/0.753mV

Patient ID:
Height : cm
Weight : kg
Hospital No. :
Minnesota Code
8-7-3
5-2-2 (V3)
5-5-0 (I, V6)
9-4-1 (V3)

Hospital:
Diagnosis Info
812: Sinus Tachycardia
Normal ECG



Diagnosis for reference, ask your doctor to confirm
AUTO PRINT 6X2+1R-102bpm 11220
10 mm/mV 0.50Hz-25Hz AC 60Hz 25 mm/sec

SIDHARTHAN MD
Consultant Cardiologist
Reg. No. 62979
Confirmed By:



MURUGAN HOSPITALS
HEALING HANDS

9/03/24

This is to inform that
Mrs. Gopasobino. Madurai 35/F has
been planning for pregnancy. Hence
patient dont want to take x-Ray
chest. Kindly do the needful



264/125, Kilpauk Garden Road, Kilpauk, Chennai - 600 010.

☎ : +91 44 4644 8989 / 75500 53335 email : muruganhosp@gmail.com

Website : www.muruganhospitals.in



MURUGAN HOSPITALS

HEALING HANDS



ECHO CARDIOGRAM REPORT

NAME : MRS. GOPANABOINA-MADHURI PATIENT ID : MH20240054894
 AGE/SEX : 35- Years / FEMALE IP / OP NO : OP21076075
 CONSULTANT : DR.ARUN PRAKASH DATE : 09/03/2024

2D PLAX (mm)

RV - 24 mm
 AO - 24 mm
 LA - 23 mm

M-Mode (mm)

IVS - 06 mm
 PW - 08 mm
 LVD - 45 mm
 LVS - 23 mm
 EF - 65 %
 FS - 33 %

COLOR DOPPLER

Normal

DOPPLER (m/sec)

MITRAL E - 0.7 m/s
 MITRAL A - 0.3 m/s
 PULMONARY - 0.7 m/s
 AORTIC - 1.1 m/s
 TRICUSPID - 0.6 m/s

IMPRESSION:

No Regional wall motion abnormality
 Normal biventricular function
 No pulmonary hypertension
 No pericardial effusion
 No obvious clot/ Vegetation.

CONSULTANT CARDIOLOGIST



Healing Hearts and Lives

264/125, Kilpauk Garden Road, Kilpauk, Chennai - 600 010.
 Phone : +91 44 4644 8989 / 75500 53335 | Email : muruganhosp@gmail.com
 Website : www.muruganhospitals.in

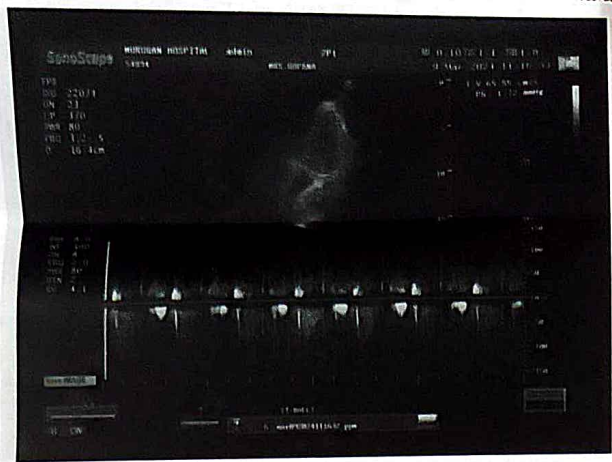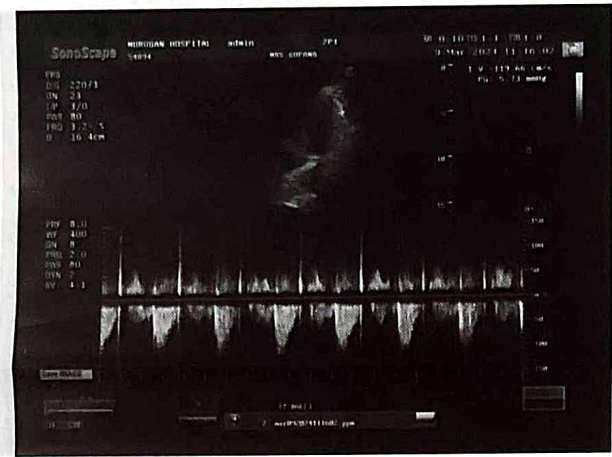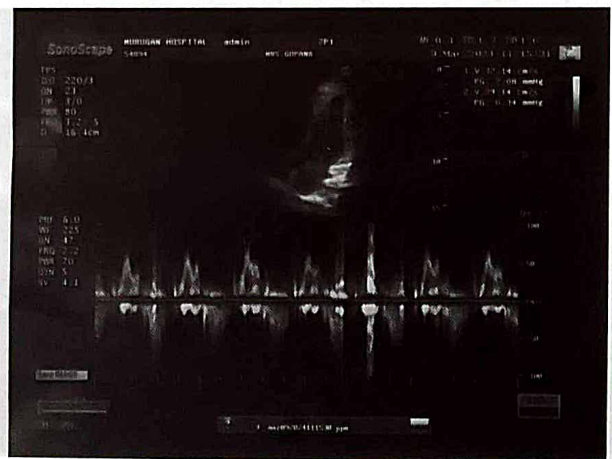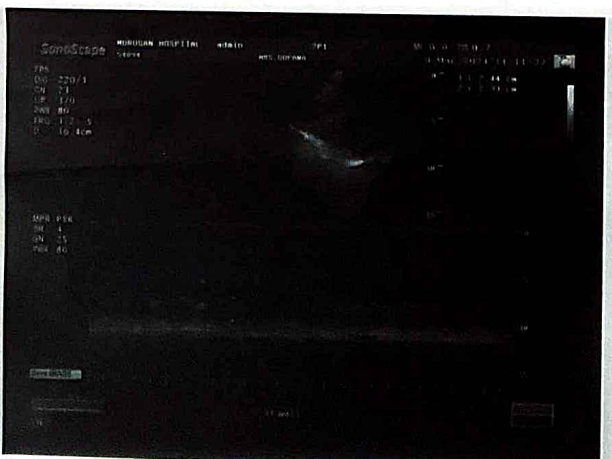



MURUGAN HOSPITALS

HEALING HANDS



SCAN REPORT

NAME	:MRS.GOPANABOINA-MADHURI	PATIENT ID	:MH20240054894
AGE/SEX	:35- Years /FEMALE	IP / OP NO	:OP21076075
CONSULTANT	:DR.ARUN PRAKASH	DATE	:09/03/2024

ULTRA SOUND SCAN OF ABDOMEN

LIVER: Mildly increase in size, measures 16 cm and increase in echotexture. No focal lesions are seen. No dilatation of intra-hepatic biliary radicals present. Hepatic veins and IVC appear normal. Portal vein is normal in caliber. Common bile duct is normal in caliber.

GALL BLADDER: Normal in size and wall thickness. No evidence of any calculus or mass present. No evidence of pericholecystic collections.

PANCREAS: Normal in size and echotexture. No focal lesions are seen. No evidence of calculi or calcifications. No evidence of pancreatic duct dilation.

PARA AORTIC AREAS: Aorta and IVC appear normal. No evidence of para aortic lymphadenopathy.

SPLEEN: Normal in size and measures-11.2 cm. Normal in echotexture. No evidence of focal lesions.

RIGHT KIDNEY: Measures 9.4 X 4.2 cm and is normal in size and echotexture. Cortico medullary differentiation is well maintained. There is no hydronephrosis or mass.

LEFT KIDNEY: Measures 10.5 x 4.5 cm and is normal in size and echotexture. Cortico medullary differentiation is well maintained. There is no calculus or hydronephrosis or mass.

Healing Hearts and Lives

264/125, Kilpauk Garden Road, Kilpauk, Chennai - 600 010. Phone : +91 44 4644 8989 / 75500 53335
Email : muruganhosp@gmail.com | Website : www.muruganhospitals.in

URINARY BLADDER: Normal in size, contour and wall thickness. There is no evidence of calculus or mass. No vesical diverticulum present.

UTERUS & OVARIES : could not be assessed.

IMPRESSION:

Mild hepatomegaly with fatty infiltration.

No other significant abnormality.


CONSULTANT RADIOLOGIST,

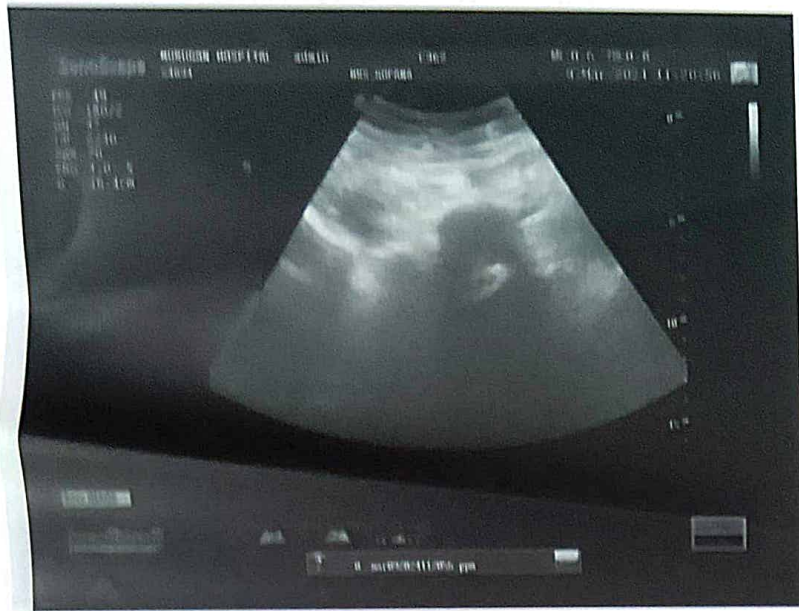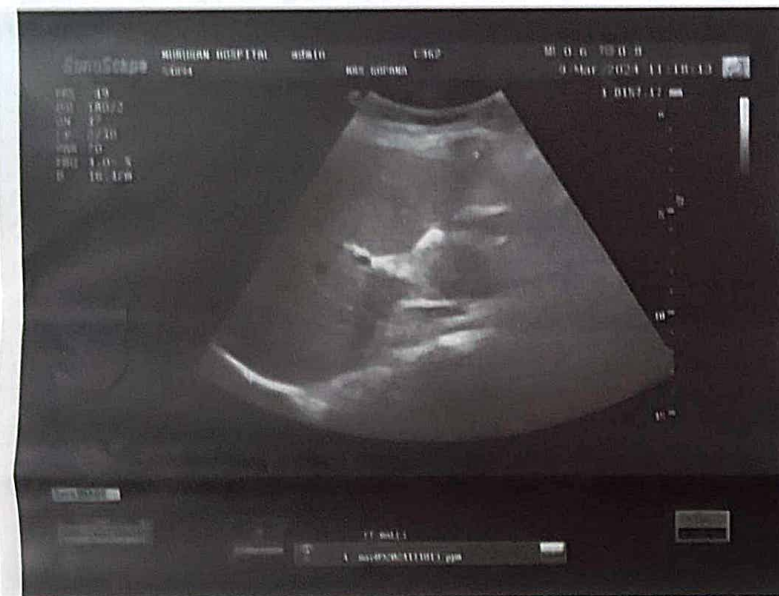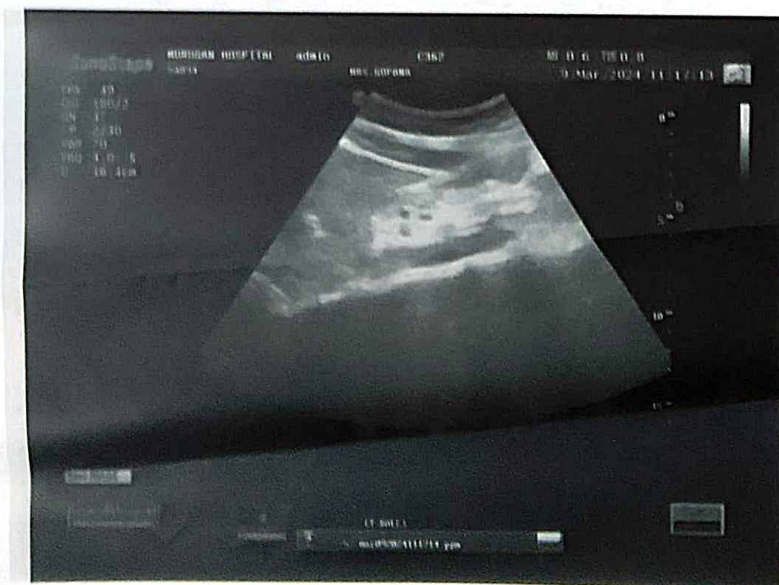



MURUGAN HOSPITALS

HEALING HANDS



LAB REPORT

Patient Name : Mrs. GOPANABOINA-MADHURI
Age / Gender : 35-Years / Female
UHID ID : MH20240054894
Doctor Name : Dr. ARUN PRAKASH

OP Report No. : INVA2113441
Bill No. : INV2309078
Sample Date : 09/03/2024 - 11:16 AM
Report Date : 09/03/2024 - 02:20 PM

Test Name	Result	Units	Reference Interval
-----------	--------	-------	--------------------

HAEMATOLOGY

COMPLETE BLOOD CELL COUNT(CBC)

HAEMOGLOBIN	<u>9.3</u>	gms/dl	male :13.0 - 17.0 female :12.0 - 15.0
PACKED CELL VOLUME	<u>31.3</u>	%	male : 40 - 50 female : 36 - 46
RBC COUNT	4.71	millions cells/cu.mm	female: 3.8 - 4.8 male : 4.5 - 5.5
TOTAL WBC	10,490	Cells/Cumm	4,000 - 11,000
Differential Count			
NEUTROPHILS	<u>67.5</u>	%	40 - 65
LYMPHOCYTES	<u>23.5</u>	%	30-50
EOSINOPHILS	4.6	%	01-06
MONOCYTES	4.4	%	1-10
BASOPHILS	0.0	%	0-2
ESR 60 MTS	<u>28</u>	mm	5 - 20
PLATELET COUNT	3.12	Lakhs/cumm	1.5 - 4.5
MCV	<u>66.5</u>	fL	76 - 96
MCH	<u>19.7</u>	pg	27 - 32
MCHC	<u>29.6</u>	gms/dl	30 - 36
BLOOD GROUPING & RH TYPING	" O " POSITIVE		

Page 1 of 4

Healing Hearts and Lives

264/125, Kilpauk Garden Road, Kilpauk, Chennai - 600 010.
Phone : +91 44 4644 8989 / 75500 53335 | Email : muruganhosp@gmail.com
Website : www.muruganhospitals.in



MURUGAN HOSPITALS

HEALING HANDS



LAB REPORT

Patient Name : Mrs. GOPANABOINA-MADHURI
Age / Gender : 35-Years / Female
UHID ID : MH20240054894
Doctor Name : Dr. ARUN PRAKASH

OP Report No. : INVA2113441
Bill No. : INV2309078
Sample Date : 09/03/2024 - 11:16 AM
Report Date : 09/03/2024 - 02:20 PM

Test Name	Result	Units	Reference Interval
BIO CHEMISTRY			
BLOOD SUGAR FASTING	97	mgs/dl	70-110
BLOOD SUGAR POST PRANDIAL	123	mgs/dl	80- 160
SERUM CREATININE	0.7	mg/dl	0.6-1.4
SERUM URIC ACID	4.7	mg/dl	male 3.1-7.0 , female 2.5-5.6
LIPID PROFILE			
TOTALCHOLESTEROL	137	mg/dl	< 200
TRIGLYCERIDE	89	mg/dl	< 150
HDL	41	mg/dl	35 - 80
VLDL :	18	mg/dl	2 to 30
LDL	78	mg/dl	<130
CHOLESTEROL/ HDL RATIO	3.3	mg/dl	

Healing Hearts and Lives

264/125, Kilpauk Garden Road, Kilpauk, Chennai - 600 010.
Phone : +91 44 4644 8989 / 75500 53335 | Email : muruganhosp@gmail.com
Website : www.muruganhospitals.in



MURUGAN HOSPITALS

HEALING HANDS



LAB REPORT

Patient Name : Mrs. GOPANABOINA-MADHURI
Age / Gender : 35-Years / Female
UHID ID : MH20240054894
Doctor Name : Dr. ARUN PRAKASH

OP Report No. : INVA2113441
Bill No. : INV2309078
Sample Date : 09/03/2024 - 11:16 AM
Report Date : 09/03/2024 - 02:20 PM

Test Name	Result	Units	Reference Interval
-----------	--------	-------	--------------------

LIVER FUNCTION TEST

BILLIRUBIN(TOTAL)	0.6	mg/dl	0.0 -1.0
BILLIRUBIN(DIRECT)	0.2	mg/dl	0.1- 0.30
BILLIRUBIN(INDIRECT)	0.4	mg/dl	0.2-0.8
SGOT	22	IU/L	0-38
SGPT	31	IU/L	0.0-40
ALKALINE PHOSPHATASE	87	IU/L	40-140
			4-6Years 93-309
			13-15Years 74-390
TOTAL PROTEIN	7.5	gm/dl	6.6-8.7
ALBUMIN	4.1	gm/dl	3.5 - 5.5
GLOBULIN	3.4	gm/dl	2.0-3.5
AG RATIO	1.2		
GAMMA G T	19.6	U/L	< 55 U/ L
BLOOD UREA NITROGEN	11.2	mg/dl	7-21
HBA1C	5.5	%	normal: <6.0 good control: 6.1-7.0 fair control: 7.1- 8.0 poor control:8.1 -10.0 unsatisfactory: >10.0



MURUGAN HOSPITALS

HEALING HANDS



LAB REPORT

Patient Name : Mrs. GOPANABOINA-MADHURI
 Age / Gender : 35-Years / Female
 UHID ID : MH20240054894
 Doctor Name : Dr. ARUN PRAKASH

OP Report No. : INVA2113441
 Bill No. : INV2309078
 Sample Date : 09/03/2024 - 11:16 AM
 Report Date : 09/03/2024 - 02:20 PM

Test Name	Result	Units	Reference Interval
-----------	--------	-------	--------------------

CLINICAL PATHOLOGY

URINE ROUTINE

COLOUR	Pale Yellow		
APPEARANCE	Clear		
REACTION	Acidic		
SUGAR	Nil		
ALBUMIN	Nil		
DEPOSITES			
PUS CELLS	2 - 3	/ HPF	
EPI CELLS	4 - 6	/ HPF	
RBC COUNT	Nil	/ HPF	
CAST	Nil		
CRYSTALS	Nil		
OTHERS	Nil		

NITHYALAB
 Verified by

*** End of Report ***



Healing Hearts and Lives

264/125, Kilpauk Garden Road, Kilpauk, Chennai - 600 010.
 Phone : +91 44 4644 8989 / 75500 53335 | Email : muruganhosp@gmail.com
 Website : www.muruganhospitals.in



MURUGAN HOSPITALS

HEALING HANDS



LAB REPORT

Patient Name : Mrs. GOPANABOINA-MADHURI
Age / Gender : 35-Years / Female
UHID ID : MH20240054894
Doctor Name : Dr. ARUN PRAKASH

OP Report No. : INVA2113441
Bill No. : INV2309078
Sample Date : 09/03/2024 - 11:16 AM
Report Date : 09/03/2024 - 05:57 PM

Test Name	Result	Units	Reference Interval
-----------	--------	-------	--------------------

CLINICAL PATHOLOGY

URINE SUGAR (PP) Nil

ENDOCRINOLOGY

T3	1.444	ng/ml	0.52-1.85
T4	12.545	ug/dl	5.0 -13.0 ug/dl
TSH	0.644	uIU/ml	0.39 - 6.16 uiu/ml

SHENBAGAVALLI

Verified by

*** End of Report ***

Authorized Signature



Healing Hearts and Lives