

<b>Patient Name: MRS. SMITHA G</b>	<b>Age: 44 Y</b>	<b>Sex: Female</b>
<b>Ref. Consultant :</b>	<b>AC No: 4177XC003100</b>	<b>Date:29.03.2024</b>
<b>Clinical details: Health check up</b>		

### USG ABDOMEN AND PELVIS

Liver measures 12.4 cm, normal in size and echotexture. No focal lesions seen. PV and CBD are normal in course and calibre. No dilatation of intrahepatic biliary radicals seen. Subphrenic spaces are normal.

Gall bladder is distended and appears normal.

Spleen measures 8 cm, normal in size and echotexture. No focal or diffuse lesions seen.

Pancreas (head & body) is normal in size and echotexture. No focal lesions seen. No duct dilatation or calcification seen.

Right kidney measures 8.9 x 4.1 cm. Normal in size and cortical echogenicity. Cortico medullary differentiation is maintained. No calculus or mass seen. No dilatation of pelvicalyceal system.

Left kidney measures 8.3 x 4.9 cm. Normal in size and cortical echogenicity. Cortico medullary differentiation is maintained. No calculus or mass seen. No dilatation of pelvicalyceal system.

Urinary bladder is distended. Wall appears normal. No calculus or mass seen.

Uterus is anteverted and measures 3.6 x 4.2 x 7.2 cm, normal in size and echotexture. No focal myometrial lesions. Endometrial thickness 9 mm.

Right ovary measures 1.5 x 1 cm. Left ovary measures 1.6 x 1 cm. Both ovaries are normal in size and echotexture.

No adnexal mass seen. No free fluid noted in POD.

No ascites. Upper para aortic area normal. No significant bowel wall thickening noted.

### IMPRESSION

➤ **No significant abnormalities detected in the present study.**

**DR. BHARATH CHANDRAN G.**  
**MBBS, MD-REG NO: 53107(TCMC)**  
**CONSULTANT RADIOLOGIST**

*Thanks for your referral. Ultrasound reports need not be fully accurate. It has to be correlated clinically and with relevant investigations.*

**Dr. BHARATH CHANDRAN G.**  
**MBBS, MD**  
**CONSULTANT RADIOLOGIST**  
**Reg. No. : 53107 (TCMC)**



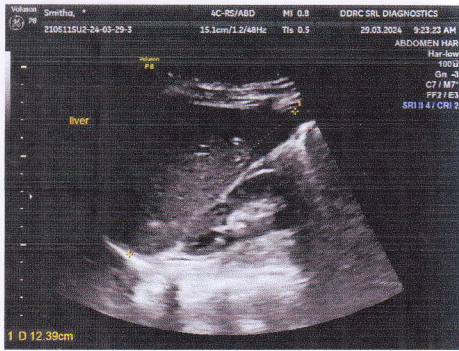

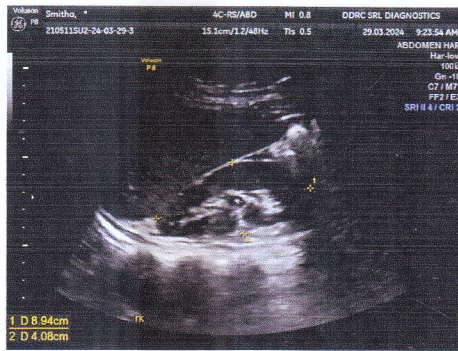

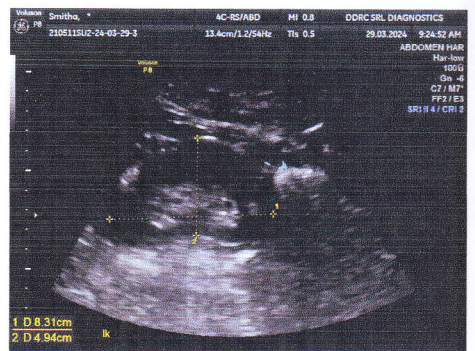

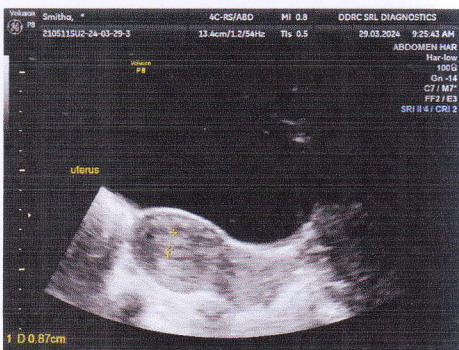

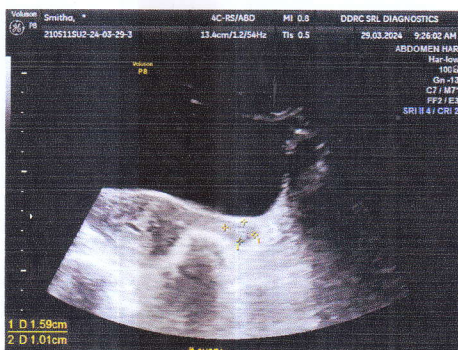

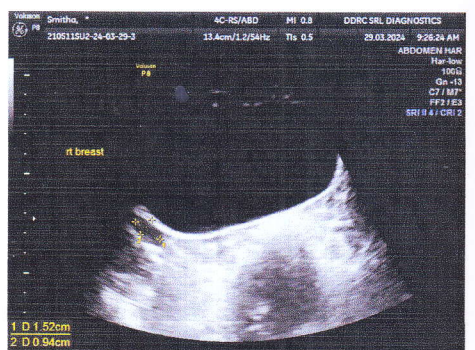

<b>Patient Name: MRS. SMITHA G</b>	<b>Age: 44 Y</b>	<b>Sex: Female</b>
<b>Ref. Consultant:</b>	<b>No: 4177XC003100</b>	<b>Date:29.03.2024</b>
<b>Clinical details: Health check up</b>		

**USG RIGHT BREAST****Fibroglandular tissue normal in echotexture.**

No evidence of any solid/cystic lesions.

Subareolar region appears normal.

No evidence of duct dilatation seen.

**No axillary lymphadenopathy.****USG LEFT BREAST****Fibroglandular tissue normal in echotexture.**

No evidence of any solid/cystic lesions.

Subareolar region appears normal.

No evidence of duct dilatation seen.

**No axillary lymphadenopathy.****IMPRESSION****➤ No significant abnormalities noted in the present study**

DR. BHARATH CHANDRAN G.  
 MBBS, MD-REG NO: 53107 (FCMC)  
 CONSULTANT RADIOLOGIST

*Thanks for your referral. Ultrasound reports need not be fully accurate. It has to be correlated clinically and with relevant investigations.*

DR. BHARATH CHANDRAN G.  
 MBBS, MD  
 Reg. No.: 53107  
 CONSULTANT RADIOLOGIST  
 FCMC

