

Patient Name	: Mr. NIZAR U	Age/Gender	: 42 Y/M
UHID/MR No.	: CMYS.0000059970	OP Visit No	: CMYSOPV123217
Sample Collected on	:	Reported on	: 09-03-2024 15:45
LRN#	: RAD2260710	Specimen	:
Ref Doctor	: SELF		
Emp/Auth/TPA ID	: 622772587815		

DEPARTMENT OF RADIOLOGY

X-RAY CHEST PA

Both lung fields and hila are normal.

No obvious active pleuro-parenchymal lesion seen .

Both costophrenic and cardiophrenic angles are clear .

Both diaphragms are normal in position and contour.

Thoracic wall and soft tissues appear normal.

IMPRESSION :NORMAL STUDY .

Pradul :

Dr. PRADEEP KUMAR C N MBBS DNB(RADIOLOGY) Radiology



Patient Name	: Mr. NIZAR U	Age/Gender	: 42 Y/M
UHID/MR No.	: CMYS.0000059970	OP Visit No	: CMYSOPV123217
Sample Collected on	:	Reported on	: 09-03-2024 10:50
LRN#	: RAD2260710	Specimen	:
Ref Doctor	: SELF		
Emp/Auth/TPA ID	: 622772587815		

DEPARTMENT OF RADIOLOGY

ULTRASOUND - WHOLE ABDOMEN

LIVER: It is normal in size and echotexture. No focal lesions seen. IHBR are not dilated. CBD and Portal vein are normal.

GALL BLADDER: It is well distended and shows multiple calculi of 4-6 mm.

SPLEEN: It is normal in size, outline and echopattern. No e/o focal lesions.

PANCREAS: It is normal in size, outline and echopattern.

<u>RIGHT KIDNEY:</u> It Measures100x47 mm with parenchymal thickness of 14 mm. It is normal in size, outline and echotexture. No e/o calculus or hydronephrosis seen.

LEFT KIDNEY: It measures 104x52 mm with parenchymal thickness of 16 mm. It is normal in size, outline and echotexture. No e/o calculus or hydronephrosis seen.

URINARY BLADDER: It is well distended. The UB wall is normal. No e/o calculi.

<u>COSTATE</u>: It measures 31x32x30mm with a volume of 13 cc. It is normal in size, tline and echotexture. The vascularity of prostate is normal.

RIF: No evidence of focal collection or mass lesion seen. Appendix is not visualized.

OTHERS: No e/o free fluid in the abdomen. No e/o lymphadenopathy. No e/o gut wall thickening. No mass lesion seen in the abdomen.

IMPRESSION: CHOLELITHIASIS.

. Pradeep Kumar C N, DNB Consultant Radiologist.

Praduj -

Dr. PRADEEP KUMAR C N MBBS DNB(RADIOLOGY) Radiology

	8191	12	Apollo Clinic Expertse Closer to you
Vanne	: Mr. NIZAR U	Age: 42 Y Sex: M	UHID:CMYS.0000059970
Addro Pian	TSS : MYSORE : ARCOFEMI MEDIWHEEL MALE AHC CREDIT PAN INDIA OP AGREEMENT		OP Number:CMYSOPV123217 Bill No :CMYS-OCR-22591 Date : 09.03.2024 07:51
Spo	Serive Type ServiceName		Department
1	Serive Type ServiceName ARCOFEMI - MEDIWHEEL - FULL BODY ANNUAL PLUS	ABOVE 50Y M	IALE - 2D ECHO - PAN INDIA - F1 2324
	GOMMA GLUTAMY'L TRANFERASE (GGT)		
	2 MUSTATIC SPECIFIC ANTIGEN (PSA TOTAL)		
1	\rightarrow P P		
	HEWER FUNCTION TEST (LFT)		
1	SPEET COSE, FASTING		
	SHEWOGRAM - PERIPHERAL SMEAR		
	STELCONSULTATION -> P		
1	COMPLETE URINE EXAMINATION		16.9
	RINE GLUCOSE(POST PRANDIAL)		
	10 PERIPHERAL SMEAR		
	11 CG		
-	LARENAL PROFILE RENAL FUNCTION TEST (RFT/KFT)		Bp- 607
1	13 DENTAL CONSULTATION		54=100
	LA OLUCOSE, POST PRANDIAL (PP), 2 HOURS (POST MEA	4L)	
	LECRINE GLUCOSE(FASTING)		
	LETISAL, GLYCATED HEMOGLOBIN		
	LAT-RAY CHEST PA		
	JACKT CONSULTATION - P		
	JUSTINESS BY GENERAL PHYSICIAN -7P		
in the	20 RECOD GROUP ABO AND RH FACTOR		
	HEIPID PROFILE		
ST.	22 BODY MASS INDEX (BMI)		
	2 YOP THAL BY GENERAL PHYSICIAN		
	ULTRASOUND - WHOLE ABDOMEN		
1	THYROID PROFILE (TOTAL T3, TOTAL T4, TSH)		





CERTIFICATE OF MEDICAL FITNESS

This is to certify that I have conducted the clinical examination

of Mr	Nizar. U	on_09(83/24

After reviewing the medical history and on clinical examination it has been found that he/she is

Medically Fit
Fit with restrictions/recommendations
Though following restrictions have been revealed, in my opinion, these are not impediments to the job.
1. Arict glycemie Control
2
3
However the employee should follow the advice/medication that has been communicated to him/her.
Review after
Currently Unfit.
Review afterrecommended
Unfit
Dr. MBM
Medical Officer The Apollo Clinic, Mysore.
This certificate is not meant for medico-lApple Clinic

23, 1st Floor, Kalidasa Road, Mysore - 02 Ph: 0821-4006040/41

Apollo Health and Lifestyle Limited

Online appointments: www.apolloclinic.com

(CIN - U85110TG2000PLC115819) Regd. Office: 1-10-60/62, Ashoka Raghupathi Chambers, 5th Floor, Begumpet, Hyderabad, Telangana - 500 016. Ph No: 040-4904 7777, Fax No: 4904 7744 | Email ID: enquiry@apollohl.com | www.apollohl.com

APOLLO CLINICS NETWORK KARNATAKA Bangalore (Basavanagudi | Bellandur | Electronic City | Fraser Town | HSR Layout | Indira Nagar | JP Nagar | Kundalahalli | Koramangala | Sarjapur Road) Mysore (VV Mohalla)

TO BOOK AN APPOINTMENT

Date MR NO	: 09-03-2024 : CMYS.0000059970	Department Doctor	: GENERAL : DS Umosk 43
Name	: Mr. NIZAR U	riegiotidation	67000
Age/ Gender	· 42 Y / Male	Qualification	

Consultation Timing: 07:50

Height: 162	Weight: 69	BMI :	Waist Circum :
Temp :	Pulse :	Resp:	B.P: (00(70

Clinical Diagnosis & Management Plan

General Examination / **Allergies History**

Ciz RS BA

Adr T- OXRH-MES-SXR 20 1000 ton

Storet grycenic control Regular Greenus

Follow up date :

Apollo Chinic

23, 1st Floor, Kalldasa Road, Myoura - 02 Ph:0821-4006040/41

Date MR NO	: 09-03-2024 : CMYS.0000059970	Department Doctor	: GENERAL (opthal)
Name	: Mr. NIZAR U	Registration No	2
Age/ Gender	: 42 Y / Male	Qualification	

Consultation Timing: 07:50

Height: 162	Weight: 69	BMI :	Waist Circum :
emp :	Pulse :	Resp :	B.P: 100 3
ieneral Examination , Illergies History			
	Vision	Rt	24
US US WHEN	Vision Four Dear Colos	46	6/6
m J	Dear	N-6	N-S
	6000	(1)	\sim
	Regular	- Esecun / Strict	Dietus glycenic Costo - S x 1000 For
	T- Op	RAF MET-	-is xn 1000

Follow up date :

-anns

Doctor Signature

Apollo Climic # 23, 1st Floor, Kalidasa Road, Misora - 02 Ph: 0821-4000040 11

Date	: 09-03-2	2024	Department	:	GENERAL
MR NO	: CMYS	0000059970	Doctor	:	
					Dy pravem Kumerk
Name	: Mr. NIZ	ZAR U	Registration No	:	,
			Qualification	:	ms (Em)
Age/ Gender	: 42 Y	/ Male			

Consultation Timing: 07:50

Temp: Pu	Clinical Diagnosis & M	Resp : anagement Plan	B.P:	(00 (7r
			uly hec	acha ria
	caure	for rel	ula hec	acho Mar
	Ear Bro	ateral	5m - D	
	Note n	raral M	lina O.	DUILTO
	and cani	hy a c	roplane -	Ô
	Nece. O	7		
	Ad Real	mil		
				fe
	Follow up date :			tor Signature
			# 23	lo Clinic , 1st Floor, coad, Mysore - 21-4006040/41

Date : 09-03-2024 MR NO : CMYS.0000	059970	Department Doctor	: GENERAL DRefifis : Madhura. B.P
Name : Mr. NIZAR Age/ Gender : 42 Y / Ma		Registration No Qualification	Phone Alutrition & Dietchio
Consultation Timing: 07:50 Height : 67 Temp :	Weight: 69 Pulse:	Resp :	Waist Circum : B.P : (00 (30)
General Examination / Allergies History FBS - 164 PPBS - 221 HSALC - 7-3 Triggly cericles - 206 HDL - 38 NON HDL - 144 LDL - 102.98 VL DL - 41.19 Choll HDL - 5.53	Lets - Chole (-> Acluficed complex co sugars. -> Fruite (i Huarsis. low fat arboky chrat	klelo - T2DM deabetic det with is and avoid enyple popayor. Muskneelon, oray of FBS 90 Selow cronglo fasher (ile Potato, sweet si.

Follow up date :

Doctor Signature - B.J. Apollo Clinic 9 (3 2024) # 23, 1st Floor, Kalidasa Road, Mysore - 02 Ph: 0821-4006040/41





Patient Name UHID	: Mr. NIZAR U : CMYS,0000059970	Age OP Visit No	: 42 Y M : CMYSOPV123217
Reported on	: 09-03-2024 15:45	Printed on	: 09-03-2024 15:45
Adm/Consult Doctor	:	Ref Doctor	: SELF

DEPARTMENT OF RADIOLOGY

X-RAY CHEST PA

Both lung fields and hila are normal.

No obvious active pleuro-parenchymal lesion seen .

Both costophrenic and cardiophrenic angles are clear.

Both diaphragms are normal in position and contour.

Thoracic wall and soft tissues appear normal.

IMPRESSION :NORMAL STUDY.

Printed on:09-03-2024 15:45

---End of the Report---

· fraduj -

Dr. PRADEEP KUMAR C N MBBS DNB(RADIOLOGY) Radiology

Apollo Health and Lifestyle Limited (Circ. UB51107G2000FLC115819) Kegd Office 1: 10-60 62, Ashoka Raghupathi Chambers, 5th Floor, Begumpet, Hyderabad, Telangana - 500 016 Pri No. (40: 4904-7777, Fax No. 4904-7744 [Email ID: enquiry#apollohl.com]: www.apollohl.com

APOLLO CLINICS NETWORK KARNATAKA

Bangalore (Biasavariaijudi | Bellandur | Bectronic City | Fraser Town | HSR Layout | Indira Nagar | JP Nagar | Kundulahalli | Korarrisispala | Sasjapur Riiadi Mysore (VV Mohalla)

Online appointments, www.apolloclinic.com

TO BOOK AN APPOINTMENT

Page 1 of 1





Patient Name: Mr. Nizar U	Date:09.03.2024	Doctor: Dr. Self	
Age / Sex: 42yrs /Male	UHID No: 59970	OP:	
ULTRASONO	GRAPHY – ABDOMEN	N & PELVIS	

LIVER: It is normal in size and echotexture. No focal lesions seen. IHBR are not dilated. CBD and Portal vein are normal.

GALL BLADDER: It is well distended and shows multiple calculi of 4-6 mm.

SPLEEN: It is normal in size, outline and echopattern. No e/o focal lesions.

PANCREAS: It is normal in size, outline and echopattern.

<u>RIGHT KIDNEY:</u> It Measures100x47 mm with parenchymal thickness of 14 mm. It is normal in size, outline and echotexture. No e/o calculus or hydronephrosis seen.

LEFT KIDNEY: It measures 104x52 mm with parenchymal thickness of 16 mm. It is normal in size, outline and echotexture. No e/o calculus or hydronephrosis seen.

URINARY BLADDER: It is well distended. The UB wall is normal. No e/o calculi.

PROSTATE: It measures 31x32x30mm with a volume of 13 cc. It is normal in size. outline and echotexture. The vascularity of prostate is normal.

RIF: No evidence of focal collection or mass lesion seen. Appendix is not visualized.

OTHERS: No e/o free fluid in the abdomen. No e/o lymphadenopathy. No e/o gut wall thickening. No mass lesion seen in the abdomen.

IMPRESSION: CHOLELITHIASIS

Dr. Pradeep Kumar C N, DNB Consultant Radiologist.

Apollo Health and Lifestyle Limited

ICIN - UKS110102000PLC1158191 Kegd Office: 1:10:60:62, Ashoka Raghupathi Chambers, Sth Floor, Begumper, Hyderabad, Telanguna - 500:016 Pr. No. (142:4-Ki4:2777:Fax.No. 4404:7744 (Email ID:engury#apollohi.com), www.apollohi.com

APOILD CLINICS NETWORK KARNATAKA

Bangalore (taxavanagudi) bellandur | Electronic City | Fraser Town | HSR Layout | Indira Nagar | JP Nagar | Kundalahalli | Kinamarijala (Sarjapul Kuad) Mysore (VV Mohalla)

Online appointments, www.appillaclinic.com







Patient's Name : Mr. Nizar U	Age & Sex; 47Yrs /Male		
Date : 09.03.2024	UHID No:059970		

2D ECHOCARDIOGRAPHY STUDY

Impression:

- Normal chambers and valves
- No regional wall motion abnormality
- Normal left ventricular systolic function. EF 61 % 7
- No clots. No pericardial effusion \geq

Findings

Left Ventricle:	No RWMA
Right Ventricle	Normal
Left Atrium	Normal
Right Atrium	Normal
Aorta	Normal
Pulmonary Artery	Normal
IAS	Intact
IVS	Intact
Valves	Normal
Pericardium	Normal
Doppler	Normal
1- which derive - to	

Apollo Health and Lifestyle Limited

THE LIESTICTGPOCHECIISBIN

kegis Office 1, 10 60 62, Ashoka Raghupathi Champers Sth Floor Begumpet, Hyderabad Telangana - 500 016 Ht. No. (6.) 4 4.4 7777 Tax ND 49(47744 [Email ID enquiry#apollohi.com | www.apollohi.com

APOLLO CLINICS NETWORK KARNATAKA

Bongolore Statsavariaguah | Bellandur | Electronic City | Fraser Town | HSR Layout | Indira Nagar | JP Nagar | Kundalahalli | Konamorojava i Sarjagust Koadi Mysore (VV Mohalla)

Online appointments www.appolicition.com



Apollo

Apollo Clinic

Patient's Name : Mr. Nizar U

Date : 09.03.2024

Age & Sex: 47Vrs /Male

Measurements

AO LA	: 2.6 : 2.4		cm cm		
RV	:	2.6	cm		
LVIDd		4.89	cm		
LVIDs		3.27	cm		
IVSd		0.92	cm		
IVSs	:	1.17	cm		
PWd		1.15	cm		
PWs		1.27	cm		
EF		61.0	%		
FS		33.0	%		

D	oppler										
	MV		TV			AV		PV			
E :	0.83	m/s	Е	m/s	V max	1.05	m/s	V max	0.91	m/s	
	0.48	m/s	A	m/s							

Dr. GURU PRASAD. B. V, MBBS, PGDCC CONSULTANT - NON-INVASIVE CARDIOLOGY

> DR. GURU PRASAD, B. V MBES, MOREL (CARDIC LEMM, ENFORCER, PSCC, CERDM Consultant, Non-Investing Cardiology CMC, NO. 5959813

Apolio nealth and Lifestyle Limited

லிருட்டத்தப் பிலியமையில், 23567ன் சம்பில் செய்தாட்ட பிடங்கள் கடிதியத்துக்கு கிறுக்குகளுகள், 555 Faces Begumper, Hyderabed Telangana - 500 016 -சிர் கேடியில் கிலன் 7777 சித்த தன் சில்கிர் 2564 (இருதிர்தே அறுதியத்தில் தனர்) அனை வல்பியில் கண

APOLIDI CLINESS AN TINDER AANMATAAA

Songaniro, ducaniraguia (Antanini Enstations Entry) France Speet (Mith Lorini (Mithe Iniger (A hager (Kundulahale) Ateoreticiscus - majorise France Myselle (Mithelia)

Commer as is considered to an or as additional starts



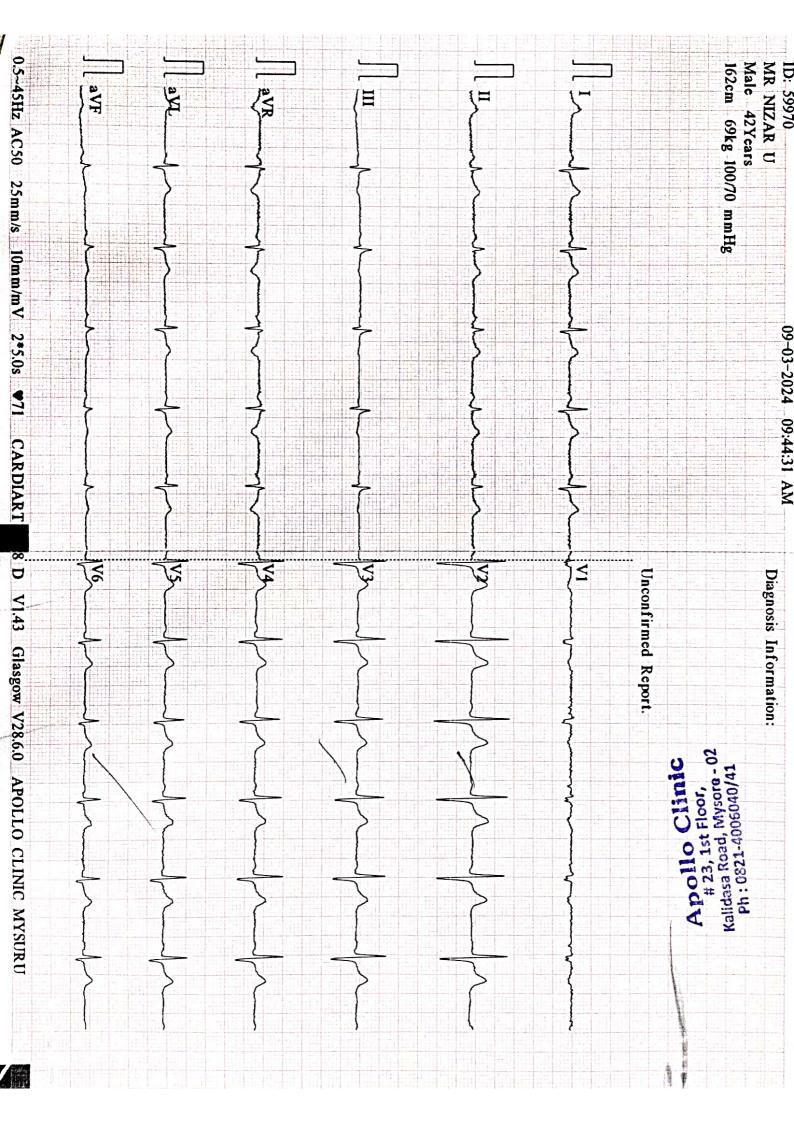

Name: Mr. NIZAR U Age/Gender: 42.Y/M MYSORE Address: Location: MYSORE, KARNATAKA Doctor: Department: GENERAL Rate Plan: MYSORE_06042023 ARCOFEMI HEALTHCARE LIMITED Sponsor: Consulting Doctor: Dr. SABAH JAVED

MR No: Visit ID: Visit Date: Discharge Date: Referred By: CMYS.0000059970 CMYSOPV123217 09-03-2024 07:50

SELF

HT-CHIEF COMPLAINTS AND PRESENT KNOWN ILLNESS

Chief Complaints

COMPLAINTS:::: For Corporate Health Checkup,

SYSTEMIC REVIEW

**Weight

--->: Stable,

Number of kgs: 69,

-=: 162,

HT-HISTORY

Past Medical History

PAST MEDICAL HISTORY: Nil Significant,

**Cancer: NILL,

PHYSICAL EXAMINATION

SYSTEMIC EXAMINATION

IMPRESSION

IMPRESSION

Finding Category : within normal limits,

ECG

: normal,

RECOMMENDATION

DISCLAIMER

Disclaimer: The health checkup examinations and routine investigations have certain limitations and may not be able to detect all the diseases. Any new or persisting symptoms should be brought to the attention of the consulting physician. Additional tests, consultations and follow up may be required in some cases.,

Doctor's Signature