

# DR. NETRAVALKAR'S ASHWINI PATHOLOGY LABORATORY

(For all Investigation in Histopathology, Cytopathology, Haematology, Clinical Pathology, Microbiology & Hormonal Chemistry)

Consultant Pathologist : **Dr. Prasad Netravalkar** MBBS, MD. (Path) BOM.

**(HOME COLLECTION FACILITY AVAILABLE)**

**Panaji** : 1st, Floor, Rizvi Sadan, Above Saroj Emporium, Near Inox Theatre, Opp. Municipal Market, Panaji.

**Ph.:** 2229142, 8407912840, 8390242524

**E-mail:** ashwinilabpanaji@gmail.com, drprasadnetravalkar@gmail.com

**Mapusa** : F8, Ramchandra Chambers, 1st Floor, Mapusa - Bardez, Goa. **Ph.:** 2252320, 2250709

**Sanquelim** : 1st floor, Shanta Commercial Complex, Sanquelim - Goa. **Ph.:** 2364524, 9119574524

Pt.No. : 44 230324

Pt.Name : Mr. Bharat Chutia

Age : 36 Yrs. Sex : M

Ref. By : -

Date : 23-03-2024

Normal Range

## COMPLETE HEMOGRAM

|                    |        |                  |                            |
|--------------------|--------|------------------|----------------------------|
| Haemoglobin        | : 12.5 | g/dl             | 13.5 - 18 g/dl             |
| W.B.C Count        | : 6200 | cells/ cu-mm     | 4000 - 11000 cells/ cu-mm  |
| R.B.C Count        | : 4.56 | millions / cu-mm | 4.5 - 6.5 millions / cu-mm |
| MCV                | : 76.4 | fl               | 80 - 96 fl                 |
| MCH                | : 27.5 | Pg               | 27 - 33 Pg                 |
| MCHC               | : 36.0 | %                | 32 - 37 %                  |
| PCV                | : 34.8 | %                | 40 - 54 %                  |
| Platelet Count     | : 1.47 | lakhs /cu mm     | 1.5 - 4.5 lakhs /cu mm     |
| E.S.R (Westergren) | : 21   | mm/hr            | 0 - 20 mm/hr               |


## DIFFERENTIAL COUNT

|                |       |   |           |
|----------------|-------|---|-----------|
| Stab Cells     | : 03  | % | 1-5 %     |
| Neutrophils    | : 56  | % | 40 - 60 % |
| Lymphocytes    | : 32  | % | 20 - 45 % |
| Eosinophils    | : 04  | % | 1 - 6 %   |
| Monocytes      | : 05  | % | 0 - 10 %  |
| Basophils      | : 00  | % | 0 - 1 %   |
| Abnormal Cells | : Nil |   |           |

## SMEAR EXAMINATION

|                    |  |
|--------------------|--|
| RBC Morphology     | : Normocytic , Normochromic                |
| W.B.C Morphology   | : Within Normal Limits                     |
| Platelets on Smear | : Platelets are mildly decreased in number |
| Parasites          | : Absent                                   |

Blood Group : 'O' Rh Positive

  
  
**Dr. Prasad Netravalkar**  
 MBBS, MD (Bom)

# DR. NETRAVALKAR'S ASHWINI PATHOLOGY LABORATORY

(Investigation in Histopathology, Cytopathology, Haematology, Clinical Pathology, Microbiology & Hormonal Chemistry)

Consultant Pathologist **Dr. Prasad Netravalkar** MBBS MD (Path) BOM

(HOME COLLECTION FACILITY AVAILABLE)

Address : 1st. Floor, Rizvi Sadan, Above Saroj Emporium, Near Inox Theatre, Opp. Municipal Market, Panaji.  
Ph.: 2229142, 8407912840, 8390242524

E-mail: ashwinilabpanaji@gmail.com, drprasadnetravalkar@gmail.com

Mapusa : FK, Ramchandra Chambers, 1st Floor, Mapusa Clinic Road, Mapusa - Bardez, Goa. Ph.: 2252320, 2250709

Sanquelim : 1st floor, Shanta Commercial Complex, Sanquelim - Goa Ph.: 2364524, 9119574524

Pt No : 44 230324

Pt Name : Mr. Bharat Chutia

Ref By : -

Age : 36 Yrs. Sex : M

Date : 23-03-2024

|                     |               | Normal Range    |
|---------------------|---------------|-----------------|
| Fasting Blood Sugar | : 108.0 mg/dl | 70 - 110 mg/dl  |
| 2 Hrs. Blood Sugar  | : 122.0 mg/dl | 110 - 140 mg/dl |

## GLYCOSYLATED HAEMOGLOBIN IN BLOOD ( HPLC METHOD )

HbA1C : 4.60 %

Mean Blood Glucose : 84 mg %

INTERPRETATION:

HbA1c %

NORMAL

Below 6.5 %

GOOD DIABETIC CONTROL

6.5 % - 7.5 %

FAIR CONTROL

7.5 % - 8.0 %

UNSATISFACTORY CONTROL

8.0 % - 10.0 %

POOR CONTROL

Above 10.0 %

Pathologist  
Dr. Prasad Netravalkar  
MBBS, MD (Bom)  
1294

entre

Consultant Pathologist

# DR. NETRAVALKAR'S ASHWINI PATHOLOGY LABORATORY

Investigator in: Histopathology, Cytopathology, Haematology, Clinical Pathology, Microbiology & Biomedical Chemistry  
Consultant Pathologist: **Dr. Prasad Netravalkar** MBBS, MD, DNB  
(HOME COLLECTION FACILITY AVAILABLE)

1st Floor, Rivvi Sadan, Above Sarnaj Emporium, Near Inox Theatre, Opp. Municipal Market, Panaji.  
Ph: 2220142, 9807012000, 9700242524

Email: ashwinilabpanaji@gmail.com, drprasadnetravalkar@gmail.com

1st Ramchandra Chambers, 1st Floor, Mapusa Clinic Road, Mapusa, Bardez, Goa Ph.: 2252120, 2250700

1st Floor, Shanta Commercial Complex, Sanguelim, Goa Ph.: 2164524, 9119574524

Pt No: 44 230324

Pt Name: Mr. Bharat Chutia

Ref By:

Age: 36 Yrs. Sex: M

Date: 23-03-2024

Normal Range

## LIPID PROFILE

|                   |               |                 |
|-------------------|---------------|-----------------|
| Total Cholesterol | : 159.0 mg/dl | 130 - 220 mg/dl |
| S. Triglycerides  | : 109.0 mg/dl | 35 - 170 mg/dl  |
| HDL Cholesterol   | : 36.0 mg/dl  | > 35 mg/dl      |
| LDL Cholesterol   | : 101 mg/dl   | < 130 mg/dl     |
| VLDL Cholesterol  | : 22 mg/dl    | Upto 35 mg/dl   |
| TC/HDL Ratio      | : 4.4         | < 4.5           |
| LDL/HDL Ratio     | : 2.8         | 2.5 - 3.5       |

Dr. Prasad Netravalkar  
MBBS, MD, DNB  
Consultant Pathologist

# DR. NETRAVALKAR'S ASHWINI PATHOLOGY LABORATORY

(Investigation in Histopathology, Cytopathology, Haematology, Clinical Pathology, Microbiology & Hormonal Chemistry)

Consultant Pathologist : **Dr. Prasad Netravalkar** MBBS, MD. (Path) BOM.

(HOME COLLECTION FACILITY AVAILABLE)

**Panaji** : 1st, Floor, Rizvi Sadan, Above Saroj Emporium, Near Inox Theatre, Opp. Municipal Market, Panaji.

Ph.: 2229142, 8407912840, 8390242524

E-mail: ashwinilabpanaji@gmail.com, drprasadnetravalkar@gmail.com

**Mapusa** : F8, Ramchandra Chambers, 1st Floor, Mapusa Clinic Road, Mapusa - Bardez, Goa. Ph.: 2252320, 2250709

**Sanquelim** : 1st floor, Shanta Commercial Complex, Sanquelim - Goa. Ph.: 2364524, 9119574524

Pt.No. : 44 230324

Pt.Name : Mr. Bharat Chutia

Age : 36 Yrs. Sex : M

Date : 23-03-2024

Ref. By : -

Normal Range

## LIVER FUNCTION TEST

|                         |           |       |                 |
|-------------------------|-----------|-------|-----------------|
| S. Bilirubin (Total)    | : 0.64    | mg/dl | 0 - 1 mg/dl     |
| S. Bilirubin (Direct)   | : 0.20    | mg/dl | 0 - 0.25 mg/dl  |
| S. Bilirubin (Indirect) | : 0.44    | mg/dl | 0 - 0.75 mg/dl  |
| S.G.O.T                 | : 22.0    | U/L   | 0 - 42 U/L      |
| S.G.P.T                 | : 36.0    | U/L   | 0 - 42 U/L      |
| S. Alkaline Phosphatase | : 99.0    | IU/L  | 15 - 112 IU/L   |
| GGTP                    | : 23.0    | U/L   | 11-43 U/L       |
| Total Proteins          | : 6.87    | g/dl  | 6.0 - 10.0 g/dl |
| S. Albumin              | : 4.2     | gm%   | 3.2 - 5.5 gm%   |
| S. Globulin             | : 2.7     | g/dl  | 2.3 - 3.5 g/dl  |
| A/G Ratio               | : 1.6 : 1 |       |                 |

  
**Pathologist**  
Dr. Prasad Netravalkar  
MBBS, MD (Pa)  
GMC Reg. No. 1294  
Pathology Lab

**Dr. Prasad Netravalkar**  
MBBS, MD (Bom)  
GMC Reg. No. 1294



**DR. NETRAVALKAR'S  
ASHWINI PATHOLOGY LABORATORY**

(Investigation in Histopathology, Cytopathology, Haematology, Clinical Pathology, Microbiology & Hormonal Chemistry)  
Consultant Pathologist : **Dr. Prasad Netravalkar** MBBS, MD. (Path) BOM.

**(HOME COLLECTION FACILITY AVAILABLE)**

**1st Floor, Rizvi Sadan, Above Saroj Emporium, Near Inox Theatre, Opp. Municipal Market, Panaji.**  
**Ph.: 2229142, 8407912840, 8390242524**  
**E-mail: ashwinilabpanaji@gmail.com, drprasadnetravalkar@gmail.com**  
**Mapusa : F8, Ramchandra Chambers, 1st Floor, Mapusa Clinic Road, Mapusa - Bardez, Goa. Ph.: 2252320, 2250709**  
**Sanquelim : 1st floor, Shanta Commercial Complex, Sanquelim - Goa. Ph.: 2364524, 9119574524**

Pt.No. : 44 230324

Pt.Name : Mr. Bharat Chutia

Ref. By : -

Age : 36 Yrs. Sex : M

Date : 23-03-2024

**KIDNEY FUNCTION TESTS**

Normal Range

|               |               |                 |
|---------------|---------------|-----------------|
| Blood Urea    | : 28.0 mg/dl  | 15 - 40 mg/dl   |
| S. Creatinine | : 1.11 mg/dl  | 0.7 - 1.4 mg/dl |
| S. Uric Acid. | : 7.20 mg/dl  | 2.5-7.5 mg/dl   |
| S. Sodium     | : 138.3 mEq/L | 135 - 155 mEq/L |
| S. Potassium  | : 3.86 mEq/L  | 3.5 - 5.5 mEq/L |
| S. Chlorides  | : 100.2 mEq/L | 99 - 108 mEq/L  |

  


**Dr. Prasad Netravalkar**  
MBBS, MD (Bom)  
GMC Reg. No. 1294

*We Care*

*All Diagnostic facilities under one roof in Panaji centre - Lab. ultrasound, X ray, ECG, TMT, ECHO*

# DR. NETRAVALKAR'S ASHWINI PATHOLOGY LABORATORY

Investigation in Histopathology, Cytopathology, Haematology, Clinical Pathology, Microbiology & Hormonal Chemistry)

Consultant Pathologist : **Dr. Prasad Netravalkar** MBBS, MD. (Path) BOM.

**(HOME COLLECTION FACILITY AVAILABLE)**

**Panaji** : 1st, Floor, Rizvi Sadan, Above Saroj Emporium, Near Inox Theatre, Opp. Municipal Market, Panaji.  
**Ph.:** 2229142, 8407912840, 8390242524  
**E-mail:** ashwinilabpanaji@gmail.com, drprasadnetravalkar@gmail.com  
**Mapusa** : F8, Ramchandra Chambers, 1st Floor, Mapusa Clinic Road, Mapusa - Bardez, Goa. **Ph.:** 2252320, 2250709  
**Sanquelim** : 1st floor, Shanta Commercial Complex, Sanquelim - Goa. **Ph.:** 2364524, 9119574524

Pt.No. : 44 230324  
Pt.Name : Mr. Bharat Chutia  
Ref. By : -  
Age : 36 Yrs. Sex : M  
Date : 23-03-2024

## EXAMINATION OF URINE

### PHYSICAL EXAMINATION

Quantity : 20 ml  
Colour : Pale Yellow  
Appearance : Slightly Hazy  
pH : 6.5  
Specific Gravity : 1.010

### CHEMICAL EXAMINATION

Proteins : Absent  
Glucose : Absent  
Ketone Bodies : Absent  
Bile Salts : Absent  
Bile Pigments : Absent  
Occult Blood : Negative  
Urobilinogen : Normal

### MICROSCOPIC EXAMINATION [As per hpf]

Epithelial Cells : 2 - 3 /hpf  
Pus Cells : 1 - 2 /hpf  
Red Blood Cells : Absent  
Casts : Absent  
Crystals : Absent



**Dr. Prasad Netravalkar**  
MBBS, MD (Bom)  
GMC Reg. No. 1294

*We Care*

*All Diagnostic facilities under one roof in Panaji centre - Lab, ultrasound, X ray, ECG, TMT, ECHO*

# DR. NETRAVALKAR'S ASHWINI PATHOLOGY LABORATORY

Investigation in Histopathology, Cytopathology, Haematology, Clinical Pathology, Microbiology & Hormonal Chemistry  
 Consultant Pathologist **Dr. Prasad Netravalkar** MBBS, MD (Path) BOM  
 (HOME COLLECTION FACILITY AVAILABLE)

1st Floor, Rizvi Sadan, Above Saroj Emporium, Near Inox Theatre, Opp. Municipal Market, Panaji.  
 Ph.: 2220142, 8407912840, 8390242524  
 E-mail: ashwinilabpanaji@gmail.com, drprasadnetravalkar@gmail.com  
 1st Floor, Ramchandra Chambers, 1st Floor, Mapusa Clinic Road, Mapusa - Bardez, Goa. Ph.: 2252320, 2250700  
 Sanquelim : 1st floor, Shanta Commercial Complex, Sanquelim - Goa Ph.: 2364524, 9119574524

Patient Name : MR BHARAT CHUTIA  
 Age Gender : 36 / Male  
 Patient ID : 21493  
 Source : DIRECT

Referral : SELF  
 Reporting Time : Mar 23, 2024, 01:11 p.m.  
 Sample ID :  240830018

| Test Description                            | Value(s) | Reference Range | Unit   |
|---|----------|-----------------|--------|
| <b>Thyroid Profile</b>                      |          |                 |        |
| T3 (Total)<br>Method: Serum: ECL            | 1.78     | 1.30 - 3.10     | nmol/l |
| T4 (Total)*<br>Method: Serum: ECL           | 94.84    | 66.0 - 181.0    | nmol/l |
| TSH (Ultrasensitive)*<br>Method: Serum: ECL | 2.42     | 0.270 - 4.20    | uIU/ml |

\*\*END OF REPORT\*\*

*Dr. Prasad Netravalkar*  
 Pathologist

Dr. Prasad Netravalkar  
 MBBS, MD (BOM)  
 GMC Reg. No. 1294

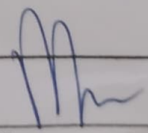
# CERTIFICATE OF MEDICAL FITNESS

This is to certify that I have conducted the clinical examination

of Bhanat Chutia on 23/3/24

After reviewing the medical history and on clinical examination it has been found that he/she is

|  |  |
|--|--|
| <ul style="list-style-type: none"><li>• Medically Fit</li></ul>  | Time <input checked="" type="checkbox"/> |
| <ul style="list-style-type: none"><li>• Fit with restrictions/recommendations</li></ul> <p>Though following restrictions have been revealed, in my opinion, these are not impediments to the job.</p> <p>1.....</p> <p>2.....</p> <p>3.....</p> <p>However the employee should follow the advice/medication that has been communicated to him/her.</p> <p>Review after _____</p> |  |
| <ul style="list-style-type: none"><li>• Currently Unfit.</li></ul> <p>Review after _____ recommended</p>   |  |
| <ul style="list-style-type: none"><li>• Unfit</li></ul>  |  |

Dr.   
Medical Officer  
The Apollo Clinic, (Location)


*This certificate is not meant for medico-legal purposes*

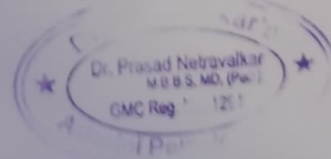



MER-MEDICAL EXAMINATION REPORT

|   |                             |                   |
|---|-----------------------------|-------------------|
| Date of Examination                           | 23 <sup>rd</sup> March 2024 |                   |
| NAME  | Bharat Chutia               |                   |
| AGE   | 36                          | Gender: Male      |
| HEIGHT(cm)                                    | 163                         | WEIGHT (kg): 74kg |
| B.P.  | 132/86 mmHg                 |                   |
| EKG   | Normal                      |                   |
| X Ray   | Normal                      |                   |
| Vision Checkup                                | Color Vision: Normal        |                   |
|   | Far Vision Ratio: 6/6       |                   |
|   | Near Vision Ratio: 6/6      |                   |
| Present Ailments                              | - NO -                      |                   |
| Details of Past ailments (If Any)             | - NO                        |                   |
| Comments / Advice : She /He is Physically Fit | He is Physically Fit        |                   |



Signature with Stamp of Medical E

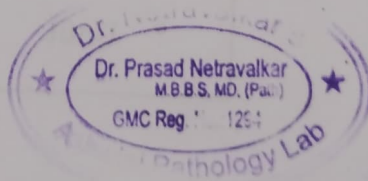

# GOVERNMENT OF ASSAM

## INDIAN UNION DRIVING LICENSE

DL NO AS-02013000000000000000

NAME SRI BHARAT CHUTIA

SEX: MARRIED

Address

AMOURI GADH PO - MORANHAT  
DIST - Sivasagar ASSAM 785670



*[Signature]*

*[Signature]*

*[Signature]*

DTO

(P.D.A.)

Dischargee, Assam

IAA - AS 00000



FORMAT

DOB 31/10/1987

Issue On

Exp. On

11-06-2013

10-06-2023

10-06-2023

Valid till (Non Transport)

10-06-2023

Valid till (Transport)

10-06-2023

Class of Vehicle

LMV-NT, M.CYL.





 GPS Map Camera



Panaji, Goa, India  
105, 1st floor, Rizvi Sadan, next to vaidya Hospital, opp. Municipal Market, Near Municipal Market, Panaji, Goa 403001, India  
Lat 15.498457°  
Long 73.822404°  
23/03/24 09:14 AM GMT +05:30

Google

# Dr. Netravalkar's Imaging Centre

Dr. Ashadevi Netravalkar

MBBS, MD, AFIP

Consultant Radiologist & Sonologist

201, 202, 203, Rizvi Sadan, 2nd Floor, Near Municipal Market, Next to Vaidya Hospital, Panaji - Goa  
Tel: 0832 2238122 | Email: drashanetravalkar@gmail.com

NAME: MR. BHARAT CHUTIA  
AGE: 36/YRS  
REF BY: DR. SELF

DATE: 23/03/2024

SEX: M

## X-RAY CHEST--- PA VIEW

lung fields are clear.

Both costophrenic angles are clear.

Cardiac size is normal.

Both domes of diaphragm are normal.

Rib cage is normal.

**IMPRESSION :** Normal study.

With regards,

DR. ASHADEVI NETRAVALKAR, MD  
RADIOLOGIST



ID: 4321 24-03-2024 00:24:14

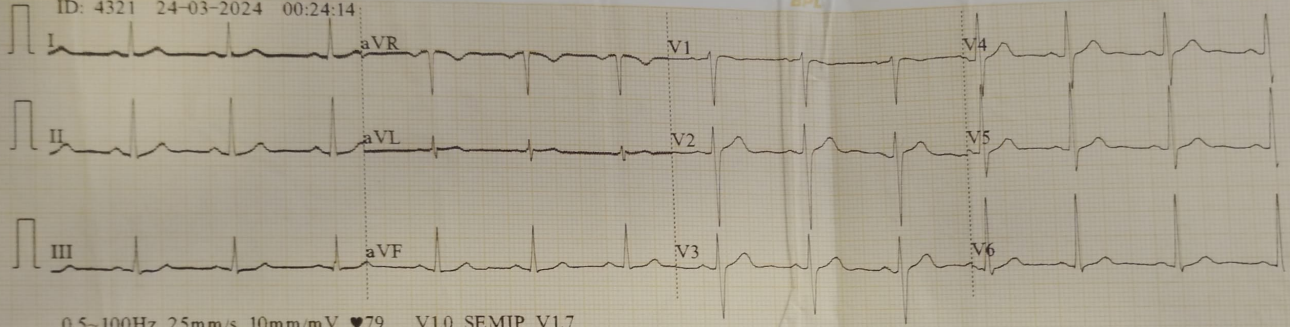

0.5-100Hz 25mm/s 10mm/mV ♥79 V1.0 SEMIP V1.7

CARDIANT

ID: 4321

Male / mmHg  
 36 Years  
 cm kg

HR : 77 bpm  
 P : 113 ms  
 PR : 153 ms  
 QRS : 81 ms  
 QT/QTc : 342/389 ms  
 P/QRST : 56/53/49 °  
 RV5/SV1 : 1.380/0.984 mV

*elg n wamil*  
*[Signature]*  
 23/34

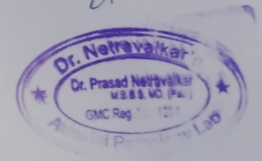

DR.