

DR. NETRAVALKAR'S ASHWINI PATHOLOGY LABORATORY

(For all Investigation in Histopathology, Cytopathology, Haematology, Clinical Pathology, Microbiology & Hormonal Chemistry)

Consultant Pathologist **Dr. Prasad Netravalkar** MBBS, MD (Path) BOM

(HOME COLLECTION FACILITY AVAILABLE)

Panaji : 1st, Floor, Rizvi Sadan, Above Saroj Emporium, Near Inox Theatre, Opp. Municipal Market, Panaji.
Ph.: 2229142, 8407912840, 8390242524

E-mail: ashwinilabpanaji@gmail.com, drprasadnetravalkar@gmail.com

Mapusa : F8, Ramchandra Chambers, 1st Floor, Mapusa Clinic Road, Mapusa - Bardez, Goa Ph.: 2252320, 2250709

Sanquelim : 1st floor, Shanta Commercial Complex, Sanquelim - Goa Ph.: 2364524, 9119574524

Pt.No. : 64 230324

Pt.Name : Mr. Selwyn Clement Braganza

Age : 57 Yrs. Sex : M

Ref. By : -

Date : 23-03-2024

Normal Range

COMPLETE HEMOGRAM

Haemoglobin	: 15.0	g/dl	13.5 - 18 g/dl
W.B.C Count	: 6000	cells/ cu-mm	4000 - 11000 cells/ cu-mm
R.B.C Count	: 4.71	millions / cu-mm	4.5 - 6.5 millions / cu-mm
MCV	: 84.9	fl	80 - 96 fl
MCH	: 32.0	Pg	27 - 33 Pg
MCHC	: 37.6	%	32 - 37 %
PCV	: 40.0	%	40 - 54 %
Platelet Count	: 2.50	lakhs /cu mm	1.5 - 4.5 lakhs /cu mm
E.S.R (Westergren)	: 06	mm/hr	0 - 20 mm/hr

DIFFERENTIAL COUNT

Stab Cells	: 03	%	1-5 %
Neutrophils	: 63	%	40 - 60 %
Lymphocytes	: 24	%	20 - 45 %
Eosinophils	: 03	%	1 - 6 %
Monocytes	: 07	%	0 - 10 %
Basophils	: 00	%	0 - 1 %
Abnormal Cells	: Nil		

SMEAR EXAMINATION

RBC Morphology	: Normocytic , Normochromic
W.B.C Morphology	: Within Normal Limits
Platelets on Smear	: Adequate
Parasites	: Absent
Blood Group	: 'O' Rh Positive

Pathologist



Dr. Prasad Netravalkar
MBBS, MD (Bom)
GMC Reg. No. 1294

We Care

All Diagnostic facilities under one roof in Panaji centre - Lab, ultrasound, X ray, ECG, TMT, ECHO

DR. NETRAVALKAR'S ASHWINI PATHOLOGY LABORATORY

(For all Investigation in Histopathology, Cytopathology, Haematology, Clinical Pathology, Microbiology & Hormonal Chemistry)
Consultant Pathologist : **Dr. Prasad Netravalkar** MBBS, MD. (Path) BOM.

(HOME COLLECTION FACILITY AVAILABLE)

Panaji : 1st, Floor, Rizvi Sadan, Above Saroj Emporium, Near Inox Theatre, Opp. Municipal Market, Panaji.
Ph.: 2229142, 8407912840, 8390242524

E-mail: ashwinilabpanaji@gmail.com, drprasadnetravalkar@gmail.com

Mapusa : F8, Ramchandra Chambers, 1st Floor, Mapusa Clinic Road, Mapusa - Bardez, Goa. Ph.: 2252320, 2250709
Sanquelim : 1st floor, Shanta Commercial Complex, Sanquelim - Goa. Ph.: 2364524, 9119574524

Pt.No. : 64 230324

Pt.Name : Mr. Selwyn Clement Braganza

Ref. By : -

Age : 57 Yrs. Sex : M

Date : 23-03-2024

Fasting Blood Sugar

: 99.0 mg/dl

Normal Range

70 - 110 mg/dl

GLYCOSYLATED HAEMOGLOBIN IN BLOOD (HPLC METHOD)

HbA1C

: 5.90 %

Mean Blood Glucose

: 122 mg %

INTERPRETATION:

HbA1c %

NORMAL

Below 6.5 %

GOOD DIABETIC CONTROL

6.5 % - 7.5 %

FAIR CONTROL

7.5 % - 8.0 %

UNSATISFACTORY CONTROL

8.0 % - 10.0 %

POOR CONTROL

Above 10.0 %


Pathologist



Dr. Prasad Netravalkar
MBBS, MD (Bom)
GMC Reg. No. 1294

We Care

All Diagnostic facilities under one roof in Panaji centre - Lab. ultrasound, X ray, ECG, TMT, ECHO

DR. NETRAVALKAR'S ASHWINI PATHOLOGY LABORATORY

(For all investigation in Histopathology, Cytopathology, Haematology, Clinical Pathology, Microbiology & Hormonal Chemistry)
Consultant Pathologist **Dr. Prasad Netravalkar** MBBS, MD (Path) BOM

(HOME COLLECTION FACILITY AVAILABLE)

Panaji : 1st, Floor, Rizvi Sadan, Above Saroj Emporium, Near Inox Theatre, Opp. Municipal Market, Panaji.
Ph.: 2229142, 8407912840, 8390242524

E-mail: ashwinilabpanaji@gmail.com, drprasadnetravalkar@gmail.com

Mapusa : F8, Ramchandra Chambers, 1st Floor, Mapusa Clinic Road, Mapusa - Bardez, Goa. Ph.: 2252320, 2250709

Sanquelim : 1st floor, Shanta Commercial Complex, Sanquelim - Goa. Ph.: 2364524, 9119574524

Pt.No. : 64 230324

Pt.Name : Mr. Selwyn Clement Braganza

Ref. By : -

Age : 57 Yrs. Sex : M

Date : 23-03-2024

Normal Range

LIPID PROFILE

Total Cholesterol	: 141.0 mg/dl	130 - 220 mg/dl
S. Triglycerides	: 91.0 mg/dl	35 - 170 mg/dl
HDL Cholesterol	: 47.0 mg/dl	> 35 mg/dl
LDL Cholesterol	: 76 mg/dl	< 130 mg/dl
VLDL Cholesterol	: 18 mg/dl	Upto 35 mg/dl
TC/HDL Ratio	: 3	< 4.5
LDLC/HDL Ratio	: 1.6	2.5 - 3.5


Pathologist



Dr. Prasad Netravalkar
MBBS, MD (Bom)
GMC Reg. No. 1294

We Care

All Diagnostic facilities under one roof in Panaji centre - Lab. ultrasound, X ray, ECG, TMT, ECHO

DR. NETRAVALKAR'S ASHWINI PATHOLOGY LABORATORY

(For all Investigation in Histopathology, Cytopathology, Haematology, Clinical Pathology, Microbiology & Hormonal Chemistry)
Consultant Pathologist **Dr. Prasad Netravalkar** MBBS, MD (Path) RCAM

(HOME COLLECTION FACILITY AVAILABLE)

Panaji : 1st. Floor, Rizvi Sadan, Above Saroj Emporium, Near Inox Theatre, Opp. Municipal Market, Panaji
Ph.: 2229142, 8407912840, 8390242524

E-mail: ashwinilabpanaji@gmail.com, drprasadnetravalkar@gmail.com

Mapusa : F8, Ramchandra Chambers, 1st Floor, Mapusa Clinic Road, Mapusa - Bardez, Goa Ph.: 2252120, 2250709

Sanquelim : 1st floor, Shanta Commercial Complex, Sanquelim - Goa Ph.: 2364524, 9119574524

Pt.No. : 64 230324

Pt.Name : Mr. Selwyn Clement Braganza

Age : 57 Yrs. Sex : M

Ref. By : -

Date : 23-03-2024

Normal Range

LIVER FUNCTION TEST

S. Bilirubin (Total)	: 0.57	mg/dl	0 - 1 mg/dl
S. Bilirubin (Direct)	: 0.28	mg/dl	0 - 0.25 mg/dl
S. Bilirubin (Indirect)	: 0.29	mg/dl	0 - 0.75 mg/dl
S.G.O.T	: 28.0	U/L	0 - 42 U/L
S.G.P.T	: 32.0	U/L	0 - 42 U/L
S. Alkaline Phosphatase	: 68.0	IU/L	15 - 112 IU/L
GGTP	: 22.0	U/L	11-43 U/L
Total Proteins	: 6.84	g/dl	6.0 - 10.0 g/dl
S. Albumin	: 4.15	gm%	3.2 - 5.5 gm%
S. Globulin	: 2.7	g/dl	2.3 - 3.5 g/dl
A/G Ratio	: 1.5 : 1		



23/3/24
Pathologist

Dr. Prasad Netravalkar
MBBS, MD (Bom)
GMC Reg. No. 1294

We Care

All Diagnostic facilities under one roof in Panaji centre - Lab. ultrasound, X ray, ECG, TMT, ECHO

DR. NETRAVALKAR'S ASHWINI PATHOLOGY LABORATORY

(For all Investigation in Histopathology, Cytopathology, Haematology, Clinical Pathology, Microbiology & Hormonal Chemistry)

Consultant Pathologist : **Dr. Prasad Netravalkar** MBBS, MD (Path) BOM

(HOME COLLECTION FACILITY AVAILABLE)

Panaji : 1st, Floor, Rizvi Sadan, Above Saroj Emporium, Near Inox Theatre, Opp. Municipal Market, Panaji.
Ph.: 2229142, 8407912840, 8390242524

E-mail: ashwinilabpanaji@gmail.com, drprasadnetravalkar@gmail.com

Mapusa : F8, Ramchandra Chambers, 1st Floor, Mapusa Clinic Road, Mapusa - Bardez, Goa. Ph.: 2252320, 2250709

Sanquelim : 1st floor, Shanta Commercial Complex, Sanquelim - Goa. Ph.: 2364524, 9119574524

Pt.No. : 64 230324

Pt.Name : Mr. Selwyn Clement Braganza

Age : 57 Yrs. Sex : M

Ref. By : -

Date : 23-03-2024

Normal Range

KIDNEY FUNCTION TESTS

Blood Urea	: 23.0 mg/dl	15 - 40 mg/dl
S. Creatinine	: 0.88 mg/dl	0.7 - 1.4 mg/dl
S. Uric Acid.	: 4.90 mg/dl	2.5-7.5 mg/dl
S. Sodium	: 144.8 mEq/L	135 - 155 mEq/L
S. Potassium	: 4.96 mEq/L	3.5 - 5.5 mEq/L
S. Chlorides	: 101.4 mEq/L	99 - 108 mEq/L



Pathologist

Dr. Prasad Netravalkar
MBBS, MD (Bom)
GMC Reg. No. 1294

We Care

All Diagnostic facilities under one roof in Panaji centre - Lab. ultrasound, X ray, ECG, TMT, ECHO

DR. NETRAVALKAR'S ASHWINI PATHOLOGY LABORATORY

Special Investigation in Histopathology, Cytopathology, Haematology, Clinical Pathology, Microbiology & Hormonal Chemistry
Consultant Pathologist **Dr. Prasad Netravalkar** MBBS, MD (Path) BOM

(HOME COLLECTION FACILITY AVAILABLE)

Panaji : 1st. Floor, Rizvi Sadan, Above Saroj Emporium, Near Inox Theatre, Opp. Municipal Market, Panaji.
Ph.: 2229142, 8407912840, 8390242524

E-mail: ashwinilabpanaji@gmail.com, drprasadnetravalkar@gmail.com

Mapusa : F8, Ramchandra Chambers, 1st Floor, Mapusa Clinic Road, Mapusa - Bardez, Goa. Ph.: 2252320, 2250709

Sanquelim : 1st floor, Shanta Commercial Complex, Sanquelim - Goa. Ph.: 2364524, 9119574524

Pt.No. : 64 230324

Pt.Name : Mr. Selwyn Clement Braganza

Age : 57 Yrs. Sex : M

Ref. By : -

Date : 23-03-2024

EXAMINATION OF URINE

PHYSICAL EXAMINATION

Quantity : 20 ml
Colour : Pale Yellow
Appearance : Clear
pH : 6.5
Specific Gravity : 1.010

CHEMICAL EXAMINATION

Proteins : Absent
Glucose : Absent
Ketone Bodies : Absent
Bile Salts : Absent
Bile Pigments : Absent
Occult Blood : Negative
Urobilinogen : Normal

MICROSCOPIC EXAMINATION [As per hpf]

Epithelial Cells : 1 - 2 /hpf
Pus Cells : 2 - 3 /hpf
Red Blood Cells : Absent
Casts : Absent
Crystals : Absent



[Signature]
Pathologist

Dr. Prasad Netravalkar
MBBS, MD (Bom)
GMC Reg. No. 1294

We Care

All Diagnostic facilities under one roof in Panaji centre - Lab. ultrasound. X ray. ECG. TMT. ECHO

DR. NETRAVALKAR'S ASHWINI PATHOLOGY LABORATORY

(For all Investigation in Histopathology, Cytopathology, Haematology, Clinical Pathology, Microbiology & Hormonal Chemistry)

Consultant Pathologist : **Dr. Prasad Netravalkar** MBBS, MD (Path) BOM

(HOME COLLECTION FACILITY AVAILABLE)

Panaji : 1st, Floor, Rizvi Sadan, Above Saroj Emporium, Near Inox Theatre, Opp. Municipal Market, Panaji.
Ph.: 2229142, 8407912840, 8390242524

E-mail: ashwinilabpanaji@gmail.com, drprasadnetravalkar@gmail.com

Mapusa : F8, Ramchandra Chambers, 1st Floor, Mapusa Clinic Road, Mapusa - Bardez, Goa. Ph.: 2252320, 2250709

Sanquelim : 1st floor, Shanta Commercial Complex, Sanquelim - Goa. Ph.: 2364524, 9119574524

Patient Name : MR. SELWYN C;EMENT BRAGANZA

Referral : SELF

Age / Gender : 57 / Male

Reporting Time : Mar 23, 2024, 01:13 p.m.

Patient ID : 31490

Sample ID :



Source : DIRECT

Test Description	Value(s)	Reference Range	Unit
Thyroid Profile			
T3 (Total) Method : Serum ECL	1.54	1.30 - 3.10	nmol/l
T4 (Total)* Method : Serum ECL	63.44	66.0 - 181.0	nmol/l
TSH(Ultrasensitive)* Method : Srum ECL	2.69	0.270 - 4.20	uIU/ml

END OF REPORT



Pathologist

Dr. Prasad Netravalkar
MBBS, MD (Bom)
GMC Reg. No. 1294

We Care

Page 1 of 1

All Diagnostic facilities under one roof in Panaji centre - Lab. ultrasound, X ray, ECG, TMT, ECHO

ASHWINI PATHOLOGY LABORATORY

Investigation in Histopathology, Cytopathology, Haematology, Clinical Pathology, Microbiology & Hormonal Chemistry)
Consultant Pathologist : **Dr. Prasad Netravalkar** MBBS, MD (Path) BOM

(HOME COLLECTION FACILITY AVAILABLE)

Panaji : 1st, Floor, Rizvi Sadan, Above Saroj Emporium, Near Inox Theatre, Opp. Municipal Market, Panaji.
Ph.: 2229142, 8407912840, 8390242524
E-mail: ashwinilabpanaji@gmail.com, drprasadnetravalkar@gmail.com

Mapusa : F8, Ramchandra Chambers, 1st Floor, Mapusa Clinic Road, Mapusa - Bardez, Goa. Ph.: 2252320, 2250709
Sanquelim : 1st floor, Shanta Commercial Complex, Sanquelim - Goa. Ph.: 2364524, 9119574524

Patient Name : MR. SELWYN C;EMENT BRAGANZA

Age / Gender : 57 / Male

Patient ID : 31490

Source : DIRECT

Referral : SELF

Reporting Time : Mar 23, 2024, 01:13 p.m.

Sample ID :



Test Description	Value(s)	Reference Range	Unit
------------------	----------	-----------------	------

PSA (Prostate Specific Antigen)-Total

PSA- Prostate Specific Antigen*	0.372	0 - 4	ng/mL
---------------------------------	-------	-------	-------

INTERPRETATION :

Prostate-specific antigen (PSA) is a glycoprotein that is produced by the prostate gland, the lining of the urethra, and the bulbourethral gland. PSA exists in serum mainly in two forms, complexed to alpha-1-anti-chymotrypsin (PSA-ACT complex) and unbound (free PSA). Increases in prostatic glandular size and tissue damage caused by benign prostatic hypertrophy, prostatitis, or prostate cancer may increase circulating PSA levels. Transient increase in PSA can also be seen following per rectal digital or sonological examinations.

Note: Patients on Biotin supplement may have interference in some immunoassays. With individuals taking high dose Biotin (more than 5 mg per day) supplements, at least 8-hour wait time before blood draw is recommended.

END OF REPORT

Pathologist



Dr. Prasad Netravalkar
MBBS, MD (Bom)
GMC Reg. No. 1294

We Care

CERTIFICATE OF MEDICAL FITNESS

This is to certify that I have conducted the clinical examination

of Selwyn Clement Braganza 23/3/24

After reviewing the medical history and on clinical examination it has been found that he/she is

<ul style="list-style-type: none">• Medically Fit	Ti
<ul style="list-style-type: none">• Fit with restrictions/recommendations <p>Though following restrictions have been revealed, in my opinion, these are not impediments to the job.</p> <p>1.....</p> <p>2.....</p> <p>3.....</p> <p>However the employee should follow the advice/medication that has been communicated to him/her.</p> <p>Review after _____</p>	
<ul style="list-style-type: none">• Currently Unfit <p>Review after _____ recommended</p>	
<ul style="list-style-type: none">• Unfit	

Dr. 
Medical Officer
The Apollo Clinic, (Location)

This certificate is not meant for medical-legal purposes



MER-MEDICAL EXAMINATION REPORT

Date of Examination	23 rd March 2024
NAME	Selwyn Clement Pragg
AGE	57
HEIGHT(cm)	172
B.P.	120/80 mmHg
ECG	Normal
X Ray	Normal
Vision Checkup	Color Vision: Normal Far Vision Ratio: 6/6 Near Vision Ratio: 6/6
Present Ailments	-NO-
Details of Past ailments (If Any)	-NO-
Comments / Advice : She /He is Physically Fit	He is Physically Fit



[Handwritten Signature]

Signature with Stamp of Medical E



भारत वैचणुक आयोग
ELECTION COMMISSION OF INDIA
मतदार फोटो वळख पत्र - Elector Photo Identify Card

CPQ0281048



नाव: सेल्वीन क्लेमेंट ब्रागांझा
Name: Selwyn Clement Braganza
बापाचे नांव: एल्वीन क्लेमेंट ब्रागांझा
Father's Name: Alhwyn Clement Braganza
लिंग / Gender: पुरुष / Male
जन्म तारीख / पिराय: 18-10-1968
Date of Birth / Age: 18-10-1968






 GPS Map Camera

Panaji, Goa, India
B 165, New Municipal Market, Panaji, Goa 403001, India
Lat 15.498478°
Long 73.822402°
23/03/24 08:48 AM GMT +05:30



Google

Dr. Netravalkar's Imaging Centre

Dr. Ashadevi Netravalkar
MBBS . MD. AFIH
Consultant Radiologist & Sonologist

201.202.203, Rizvi Sadan, 2nd Floor, Near Municipal Market, Next to Vaidya Hospital, Panaji - Goa.
Tel.: 0832 2238122 | Email : drashanetravalkar@gmail.com

NAME: MR.SELWYN BRAGANZA
AGE: 57/YRS
REF BY: DR.SELF

DATE: 23/03/2024
SEX: M

X-RAY CHEST--- PA VIEW

lung fields are clear.

Both costophrenic angles are clear.


Cardiac size is normal.

Both domes of diaphragm are normal.

Rib cage is normal.

IMPRESSION : Normal study.

With regards,



DR.ASHADEVI NETRAVALKAR, MD
RADIOLOGIST

DR.ASHADEVI NETRAVALKAR
MBBS, MD, AFIH
Consultant Radiologist

2nd Floor, Rizvi Sadan, Panaji
Tel: 0832 2238122 | Email: drashanetravalkar@gmail.com

201,202,203, Rizvi Sadan, 2nd Floor, Near Municipal Market, Next to Vaidya Hospital, Panaji - Goa
Tel.: 0832 2238122 | Email : drashanetravalkar@gmail.com

NAME: MR.SELWYN BRAGANZA
AGE: 57/YRS
REF BY: DR.SELF

DATE: 23/03/2024
SEX: M

ULTRASONOGRAPHY OF ABDOMEN AND PELVIS

LIVER – It shows mild increased echotexture but normal size. No mass or focal lesions is seen.

Biliary and portal radicals appear normal. Length of right lobe of liver is 12.1cm.PV-9mm.

PANCREAS— It shows normal echotexture and size. No focal lesions are seen.

GALL BLADDER---It is moderately distended.No calculus is seen.GB wall thickness is 4mm.
Pericholecystic space appears normal.CBD is 3mm.

SPLEEN----- It shows normal echotexture and size. Length of spleen is 8.8cm.

BOTH KIDNEYS Both kidneys show normal echotexture and size. Corticomedullary junction appears normal.Perirenal space is normal. No hydronephrosis or calculus is seen .

Right kidney--measures 9.9cm x 4.6cms .

Left kidney—measures 10.8cms x 5.9cms.

Urinary Bladder is well distended . No calculus or mass is seen .Wall thickness is 3mm .Both VUJs are normal.

FV-286ml.PVR is 27ml.

Prostate measures 4.2cms x 4.2cmx 3.2cms .Weight is 31gms.

No calcification or mass is seen.

No free fluid is seen in pelvis.Plenty of bowel gases are seen.

Impression : MILD FATTY LIVER .
PROSTAOMEGALY. PVR is 27ml.

With regards,



DR .ASHADEVI NETRAVALKAR,MD
RADIOLOGIST

DR. ASHADEVI NETRAVALKAR

MBBS., MD, AFIH

Consultant Radiologist & Sonologist

201,202,203, Rizvi Sadan, Panaji - Goa

Tel.: 0832 2238122 | Email : drashanetravalkar@gmail.com

Dr. Netravalkar's Imaging Centre

Dr. Ashadevi Netravalkar

MBBS., MD, AFIH

Consultant Radiologist & Sonologist

Name : SELWYN BRANGANZA
Age : 57 M/F M Date : 23.03.24
Investigation : ECCG
Ref. by Dr. : _____

201,202,203, Rizvi Sadan, 2nd Floor, Near Municipal Market,
Next to Vaidya Hospital, Panaji - Goa.

Tel.: 0832 2238122 | Email : drashanetravalkar@gmail.com

Timing : 8.00 am to 1.00 pm | 4.00 pm to 7.00 pm

ID: 4313 23-03-2024 23:50:33

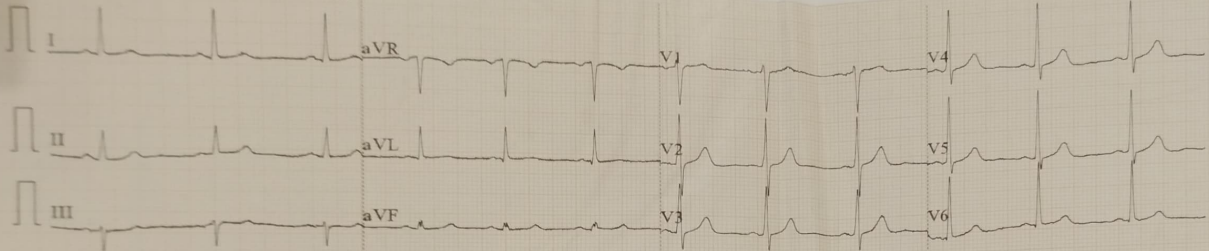

0.5-100Hz 25mm/s 10mm/mV ♥73 V1.0 SEMIP V1.7

ID: 4313

Male / mmHg
 57Years /
 cm kg

HR : 74 bpm
 P : 103 ms
 PR : 135 ms
 QRS : 76 ms
 QT/QTc : 359/400 ms
 P/QRS/T : 41/18/50 °
 RV5/SV1 : 1.501/0.967 mV

Ellie noni

23/3/24

DR. SIGN.