

1100 Sinus rhythm  
 9110 \*\* normal ECG \*\*

35 years

Unconfirmed Report  
 Reviewed by:

10 mm/mV

10 mm/mV 25 mm/s Filter: H50 D 35 Hz

Birth date: / mmHg

cm kg

edication:  
 symptoms:  
 history:  
 ent. rate

R int bpm  
 RS dur ms  
 P/QTc(E) int ms  
 V/QRS/T axis ms  
 V5/SV1 amp .  
 V5+SV1 amp mV  
 2.30 mV





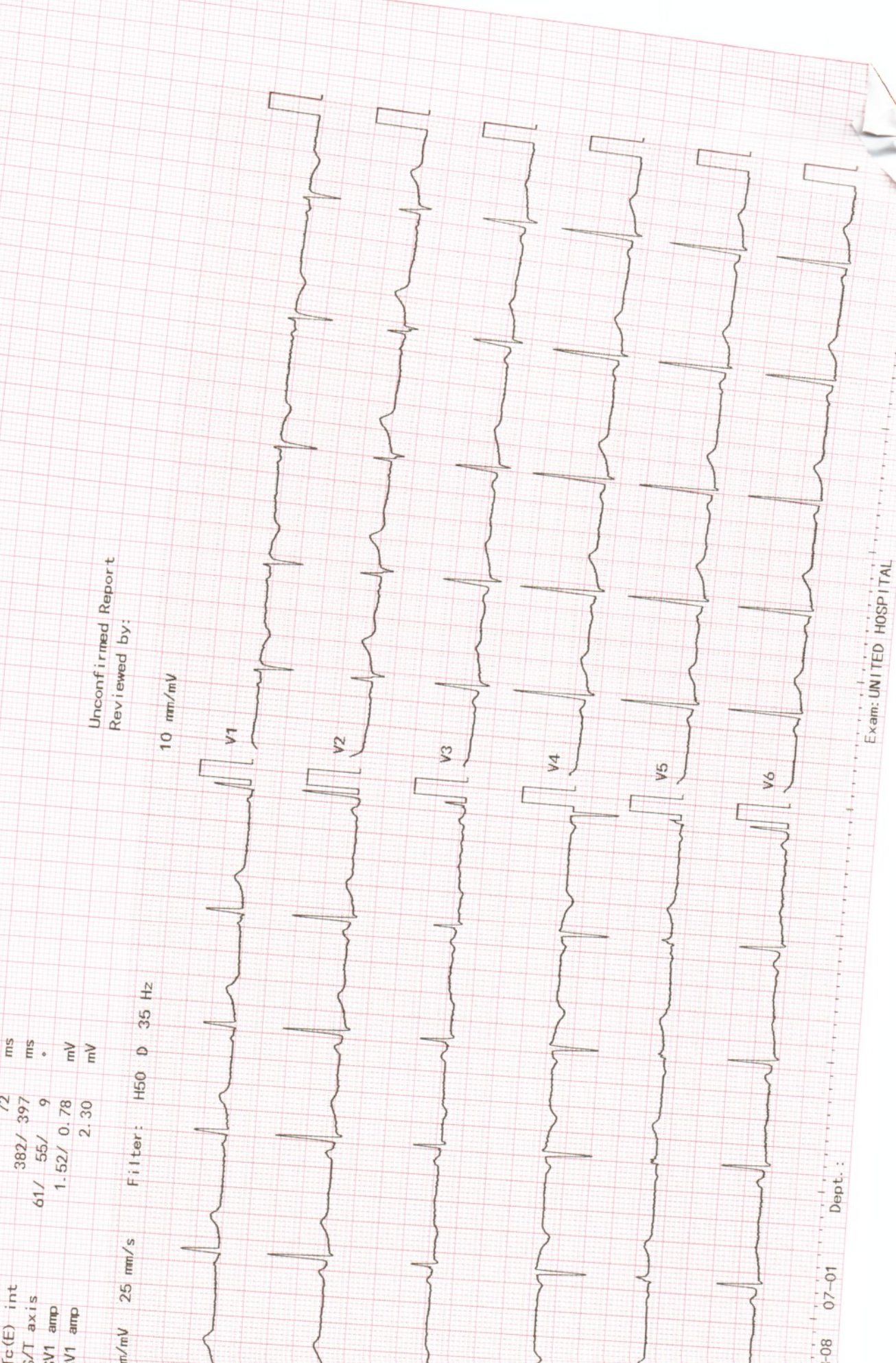

### Out Patient Record

**NABH**  
Patient Name No.1 : Mrs.LAXMI AHIRWAR  
Age / Sex : 35 Years / Female  
Spouse / Father Name : BRIJENDRA KUMAR AHIRWAR  
Address : JAYANAGAR, , Bengaluru Urban,  
Karnataka, INDIA,

UHD : UHJA24006033  
OP NO/Reg Dt : 28-09-2024 09:34 AM  
Department :  
Referred By :  
Consultant : Dr.Ashmitha Padma MBBS, MD  
(GENERAL MEDICINE), PGDCC,FEM  
KMC No. : 02M1087

#### Complaints / Findings / Observations :

HT - 150cm.  
WT - 58.6 kg.  
SpO<sub>2</sub> - 99%  
PR - 82 b/min  
BP - 100/80 mmHg

#### Investigations:

#### Treatment / Care of Plan / Provisional Diagnosis :

#### Follow Up Advice :

Signature of the Doctor



NABH



No.1



## DEPARTMENT OF RADIO DIAGNOSIS

|      |               |             |              |
|------|---------------|-------------|--------------|
| Name | Laxmi Ahirwar | Date        | 28/09/24     |
| Age  | 35 years      | Hospital ID | UHJA24006033 |
| Sex  | Female        | Ref.        | Health check |

ULTRASOUND ABDOMEN AND PELVISFINDINGS:

**Liver** is normal in size and *shows mildly increased echopattern*. No intra or extra hepatic biliary duct dilatation. No focal lesions. **Portal vein** is normal in size, course and caliber. **CBD** is not dilated.

**Gall bladder** is normal without evidence of calculi, wall thickening or pericholecystic fluid.

**Pancreas** - Visualized part of the pancreatic head and body appears normal in size, contour and echogenicity. Rest of the pancreas is obscured by bowel gas.

**Spleen** is normal in size, shape, contour and echopattern. No evidence of mass or focal lesions.

**Right Kidney** is normal in size (10.3 x 3.9 cms), position, shape and echopattern. Corticomedullary differentiation is maintained. No evidence of calculi or hydronephrosis.

**Left Kidney** is normal in size (9.7 x 4.3 cms), position, shape and echopattern. Corticomedullary differentiation is maintained. No evidence of calculi or hydronephrosis.

**Retroperitoneum**- Visualized aorta appeared normal. No obvious enlarged para-aortic nodes.

**Urinary Bladder** is distended, normal in contour and wall thickness. No evidence of calculi.

**Uterus** is anteverted and normal in size, measures 8.3 x 4.8 x 4.7 cms. Myometrial and endometrial echoes are normal. Endometrium measures 14 mm.

**Right ovary** is normal in size and echopattern, measures 3.1 cc.

**Left ovary** is normal in size and echopattern, measures 6.1 cc.

**Both adnexa:** Normal. No mass is seen.

There is no ascites or pleural effusion. Appendix could not be localized. No RIF probe tenderness.

IMPRESSION:

- Mild fatty infiltration of liver (Grade I).
- No other definite sonological abnormality detected.

Dr. Elluru Santosh Kumar  
Consultant Radiologist



NABH

No.1

|                |                         |              |              |
|----------------|-------------------------|--------------|--------------|
| Patient name : | Mrs. LAXMI AHIRWAR      | Date :       | 28/09/2024   |
| Age :          | 35 years GENDER: FEMALE | Patient ID : | 24006033     |
| Ref by :       | CMO                     | OP/IP :      | HEALTH CHECK |

**2D- ECHOCARDIOGRAPHY**  
**M - MODE AND DOPPLER MEASUREMENTS**

| (c.m)              | (c.m)                 | (cm/sec)                     |            |             |
|--------------------|-----------------------|------------------------------|------------|-------------|
| AO : 2.6 (2.5-3.7) | LVIDD : 4.5 (3.5-5.5) | MV EV : 0.9                  | AV : 0.6   | MR : NORMAL |
| LA : 3.0 (1.9-4.0) | LVIDS : 2.7 (2.4-4.2) | AV : 1.0                     |            | AR : NORMAL |
| RA : 2.3 (<4.4)    | IVSD : 0.9 (0.6-1.1)  | PV : 0.8                     |            | PR : NORMAL |
| RV : 2.2 (<3.5)    | IVSS : 1.0 (0.9-1.2)  | TV EV : -----                | AV : ----- | TR : NORMAL |
| TAPSE: 2.0 (>1.6)  | LVPWD : 1.1 (0.6-1.1) | Diastolic Function : NO LVDD |            |             |
|                    | LVPWS : 1.2 (0.9-1.2) |                              |            |             |
|                    | EF : 60%              |                              |            |             |

**DESCRIPTIVE FINDINGS**

|                       |              |
|-----------------------|--------------|
| Left Ventricle        | : NORMAL     |
| Right Ventricle       | : NORMAL     |
| Left Atrium           | : NORMAL     |
| Right Atrium          | : NORMAL     |
| Wall motion analysis: | NO RWMA      |
| Mitral Valve          | : NORMAL     |
| Aortic Valve          | : NORMAL     |
| Tricuspid Valve       | : NORMAL     |
| Pulmonary Valve       | : NORMAL     |
| IAS                   | : INTACT     |
| IVS                   | : INTACT     |
| Pericardium           | : NORMAL     |
| Other Findings        | : IVC NORMAL |

**IMPRESSION :**

NORMAL CHAMBER DIMENSIONS  
 NORMAL LV SYSTOLIC FUNCTION EF : 60%  
 NORMAL LV DIASTOLIC FUNCTION  
 NO PULMONARY ARTERY HYPERTENSION  
 NO REGIONAL WALL MOTION ABNORMALITIES  
 NO CLOTS/ PERICARDIAL EFFUSION /VEGETATION

  
**DR. RAHUL PATIL**  
 CONSULTANT CARDIOLOGIST



NABH



No.1

**DEPARTMENT OF RADIODIAGNOSIS**

|             |               |                    |              |
|-------------|---------------|--------------------|--------------|
| <b>Name</b> | Laxmi Ahirwar | <b>Date</b>        | 28/09/24     |
| <b>Age</b>  | 35 years      | <b>Hospital ID</b> | UHJA24006033 |
| <b>Sex</b>  | Female        | <b>Ref.</b>        | Health check |

**RADIOGRAPH OF THE CHEST (PA – VIEW)**

**FINDINGS:**

- Bilateral lung fields are normal.
- Bilateral costo-phrenic angles are normal.
- Cardia and mediastinal contours are normal.
- The bony thorax is grossly normal.

**IMPRESSION:**

- No radiographic abnormality.

**Dr. Elluru Santosh Kumar**  
Consultant Radiologist