

IKSHA ROKAD

24-Feb-24 1:03:10 PM  
wockhardt hospitals

88 . Age not entered, assumed to be 50 years old for purpose of ECG interpretation  
130 . Sinus rhythm.....normal P axis, V-rate 50- 99  
72 . Abnormal R-wave progression, early transition.....QRS area>0 in V2

4

51  
62  
47  
- OTHERWISE NORMAL ECG -





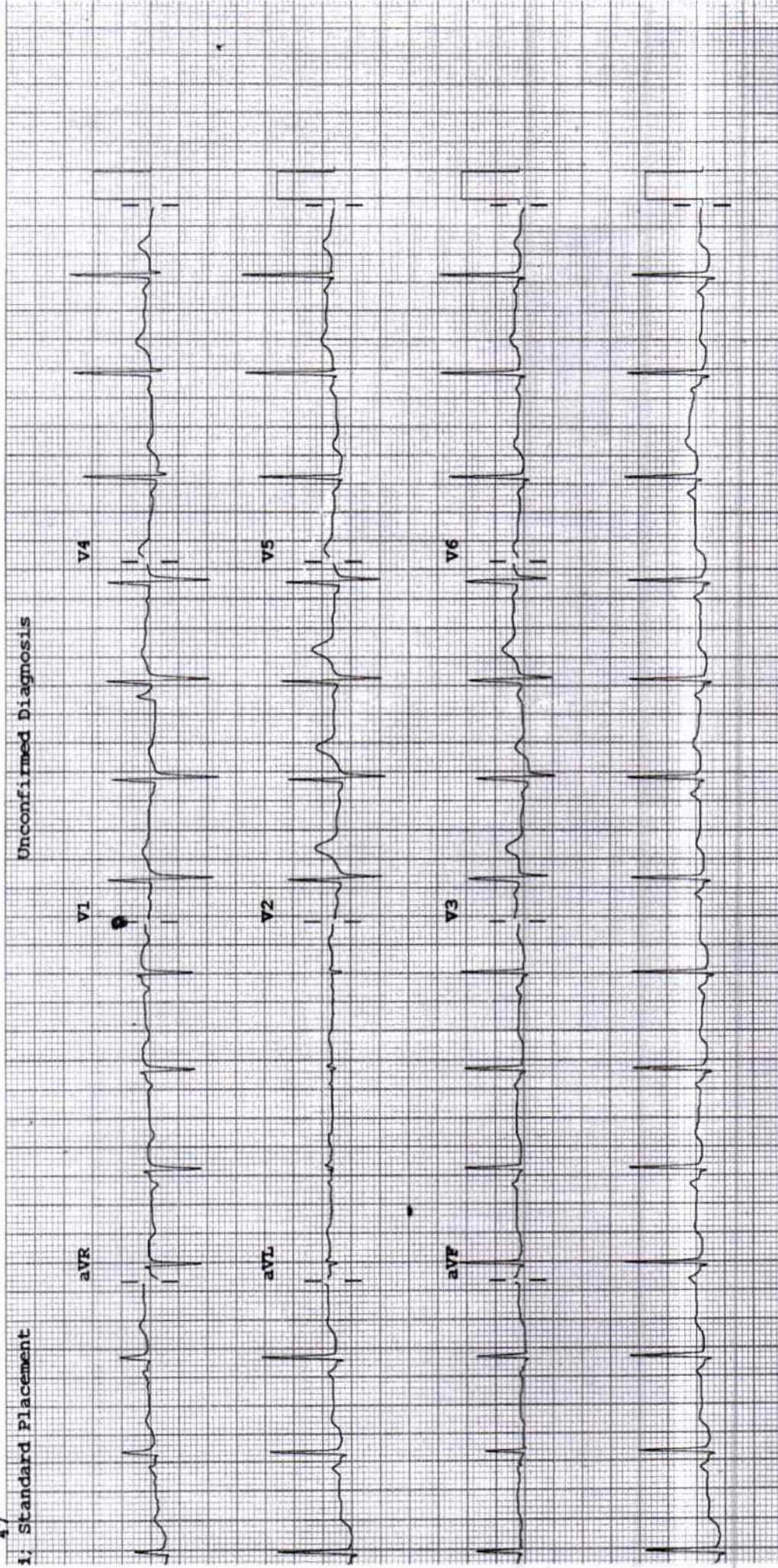

**DEPARTMENT OF LABORATORY MEDICINE**

**BIOCHEMISTRY**

**Final Report**

<b>Patient Name</b> : MRS. DIKSHA ROKADE	<b>Order Date</b> : 24/02/2024 11:30 AM
<b>Age / Sex</b> : 30 Years / Female	<b>Sample Collection</b> : 24/02/2024 11:57 AM
<b>UHID</b> : WHN2.0000352176	<b>Receiving Date Time</b> : 24/02/2024 12:03 PM
<b>Approval Date Time</b> : 24/02/2024 01:03 PM	<b>Report Date</b> : 24/02/2024 01:00 PM
<b>Primary Consultant</b> : DR. WOCKHARDT DOCTOR	<b>Specimen</b> : Serum
<b>Order No.</b> : 50236	
<b>Bill No.</b> : OCR3/24/0006404	

<u>PARAMETER</u>	<u>METHOD</u>	<u>RESULT</u>	<u>UNIT</u>	<u>B.R.I</u>
Serum Urea	Urease-GLDH	12.8	mg/dL	1-50
Blood Urea Nitrogen	Calculated	5.98	mg/dL	6-20
<b>Creatinine- Serum</b>				
Creatinine	Enzymatic colorimetric	0.47	mg/dL	0.51-0.95
<b>Plasma Glucose</b>				
Plasma Glucose - Fasting.	Enzymatic Hexokinase	86.37	mg/dL	74-109
Urine Sugar Fasting	Double Sequential Enzyme Reaction - GOD/ POD	Absent		
<b>Uric Acid- Serum</b>				
Uric Acid	Enzymatic colorimetric	4	mg/dL	2.4-5.7
<b>Lipid Profile</b>				
Cholesterol	Colorimetric - Cholesterol Oxidase	169.06	mg/dL	0-200
Triglycerides	Enzymatic colorimetric	120.9	mg/dL	0-150
HDL Cholesterol - Direct	Direct Homogenous Enzymatic Colorimetric	43.8		1. No Risk: >65 2. Moderate Risk: 45-65 3. High Risk: <45
LDL-Cholesterol -Direct	Direct Homogenous Enzymatic Colorimetric	101.08	mg/dL	0-100
VLDL Cholesterol	Calculated	24.18	mg/dL	10-35
Chol/HDL Ratio		3.85		1.Low Risk: 3.3-4.4 2.Average Risk: 4.4-7.1 3.Moderate Risk: 7.1-11.0 4.High Risk: >11.0
<b>Liver Function Test (L.F.T.)</b>				
Alkaline Phosphatase	Colorimetric IFCC	86.7	U/L	35-104
S.G.O.T (AST)	IFCC Without Pyridoxal 5 Phosphate	18.6	U/L	0-32
S.G.P.T (ALT)	IFCC Without Pyridoxal 5 Phosphate	23	U/L	0-35
Total Protein (Serum)	Colorimetric - Biuret Method	7.86	g/dL	6.4-8.3
Albumin, BCG	Colorimetric - Bromo-Cresol Green	4.61	g/dL	3.5-5.2
Globulin	Calculated	3.25	g/dL	1.9-3.5
Albumin/Globulin Ratio	Calculated	1.41		0.9-2
Serum Total Bilirubin	Colorimetric Diazo	0.24	mg/dL	0-1.2
Serum Direct Bilirubin	Colorimetric Diazo	0.12	mg/dL	0-0.4
Serum Indirect Bilirubin	Calculated	0.12	mg/dL	0-1

--- END OF REPORT ---

PRADIP TAMBE  
Verified By

  
**Dr. LAXMI LOKESH**  
 Consultant Pathologist

**DEPARTMENT OF LABORATORY MEDICINE**

**HEMATOLOGY**

**Final Report**

<b>Patient Name</b> : MRS. DIKSHA ROKADE	<b>Order Date</b> : 24/02/2024 11:30 AM
<b>Age / Sex</b> : 30 Years / Female	<b>Sample Collection</b> : 24/02/2024 11:57 AM
<b>UHID</b> : WHN2.0000352176	<b>Receiving Date Time</b> : 24/02/2024 12:03 PM
<b>Approval Date Time</b> : 24/02/2024 12:54 PM	<b>Report Date</b> : 24/02/2024 12:50 PM
<b>Primary Consultant</b> : DR. WOCKHARDT DOCTOR	<b>Specimen</b> : EDTA Blood
<b>Order No.</b> : 50236	
<b>Bill No.</b> : OCR3/24/0006404	

<u>PARAMETER</u>	<u>METHOD</u>	<u>RESULT</u>	<u>UNIT</u>	<u>B.R.I</u>
<b>Complete Blood Count (With ESR)- EDTA Blood</b>				
Haemoglobin	SLS Method	13.2	g%	11-15
Haematocrit	RBC Pulse Height Detection	42.1	%	40 - 50
MCV	Calculated	101.4	fl	83-101
MCH	Calculated	31.8	pg	27-32
MCHC	Calculated	31.4	g/dl	32-35
RBC Count	DC Detection	4.15	Million/ul	3.8-4.8
RDW-CV	Calculated	13.1	%	12-14
WBC Total Count ( TLC )	Electrical Impedance	7000	Cells/cumm	4000 - 10000
Neutrophils	Hydrodynamic Focussing And Microscopy	50	%	40-80
Lymphocytes	Hydrodynamic Focussing And Microscopy	45	%	28-48
Monocytes	Hydrodynamic Focussing And Microscopy	05	%	2-10
Eosinophils	Hydrodynamic Focussing And Microscopy	0	%	0-6
Basophils	Hydrodynamic Focussing And Microscopy	0	%	0-2
Platelet Count	Hydrodynamic Focussing DC	251	Thou/Cumm	150-450
PDW	Calculated	12.4	fL	9.0-17
MPV	Calculated	10.9	fl	9.4-12.3
P-LCR	Calculated	30.3	%	13.0-43.0
PCT	Calculated	0.27	%	0.17-0.35
Blood ESR	Westergren Method	22	mm/hr	0-20

--- END OF REPORT ---

JWALA GAJBHIYE  
Verified By

  
**Dr. LAXMI LOKESH**  
 Consultant Pathologist  
 MDPATH

Partial Reproduction of Report not permitted This Report Relates to Sample received by Laboratory  
 \* B.R.I : BIOLOGICAL REFERENCE INTERVAL      \*\* Test not in Scope of Accreditation

**DEPARTMENT OF LABORATORY MEDICINE**

**BIOCHEMISTRY**

**Final Report**

<b>Patient Name</b> : MRS. DIKSHA ROKADE	<b>Order Date</b> : 24/02/2024 11:30 AM
<b>Age / Sex</b> : 30 Years / Female	<b>Sample Collection</b> : 24/02/2024 11:57 AM
<b>UHID</b> : WHN2.0000352176	<b>Receiving Date Time</b> : 24/02/2024 12:03 PM
<b>Approval Date Time</b> : 24/02/2024 12:54 PM	<b>Report Date</b> : 24/02/2024 12:52 PM
<b>Primary Consultant</b> : DR. WOCKHARDT DOCTOR	<b>Specimen</b> : EDTA Blood
<b>Order No.</b> : 50236	
<b>Bill No.</b> : OCR3/24/0006404	

<u>PARAMETER</u>	<u>METHOD</u>	<u>RESULT</u>	<u>UNIT</u>	<u>B.R.I</u>
<b>Glycosylated Haemoglobin- EDTA Blood</b>				
Glycosylated Haemoglobin	HPLC	5.1	%	Action required: 7.0-8.0% Good control: 6.5-7.0% Normal control: 4.8-6.4% Poor control: >8.0%
Estimated Mean glucose	Calculated	104.26	mg/dL	

--- END OF REPORT ---

**JWALA GAJBHIYE**  
Verified By

  
**Dr. LAXMI LOKESH**  
 Consultant Pathologist  
 MDPATH

Partial Reproduction of Report not permitted This Report Relates to Sample received by Laboratory  
 \* B.R.I : BIOLOGICAL REFERENCE INTERVAL      \*\* Test not in Scope of Accreditation

**DEPARTMENT OF LABORATORY MEDICINE**

**BIOCHEMISTRY**

**Final Report**

<b>Patient Name</b> : MRS. DIKSHA ROKADE	<b>Order Date</b> : 24/02/2024 11:30 AM
<b>Age / Sex</b> : 30 Years / Female	<b>Sample Collection</b> : 24/02/2024 02:20 PM
<b>UHID</b> : WHN2.0000352176	<b>Receiving Date Time</b> : 24/02/2024 02:20 PM
<b>Approval Date Time</b> : 24/02/2024 03:17 PM	<b>Report Date</b> : 24/02/2024 03:16 PM
<b>Primary Consultant</b> : DR. WOCKHARDT DOCTOR	<b>Specimen</b> : Plasma
<b>Order No.</b> : 50236	
<b>Bill No.</b> : OCR3/24/0006404	

<u>PARAMETER</u>	<u>METHOD</u>	<u>RESULT</u>	<u>UNIT</u>	<u>B.R.I</u>
Plasma Glucose Post Prandial	Enzymatic Hexokinase	128.32	mg/dl	70-140
Urine Sugar Post Prandial	Double Sequential Enzyme Reaction - GOD/ POD	NA		

--- END OF REPORT ---

**VAISHALI CHALSE**  
Verified By



**Dr. ALKA THOOL**  
Consultant Pathologist  
M.B.B.S, MD PATH

Partial Reproduction of Report not permitted This Report Relates to Sample received by Laboratory  
\* B.R.I : BIOLOGICAL REFERENCE INTERVAL      \*\* Test not in Scope of Accreditation

**DEPARTMENT OF LABORATORY MEDICINE**

**IMMUNOLOGY**

**Final Report**

<b>Patient Name</b>	: MRS. DIKSHA ROKADE	<b>Order Date</b>	: 24/02/2024 11:30 AM
<b>Age / Sex</b>	: 30 Years / Female	<b>Sample Collection</b>	: 24/02/2024 11:57 AM
<b>UHID</b>	: WHN2.0000352176	<b>Receiving Date Time</b>	: 24/02/2024 12:03 PM
<b>Approval Date Time</b>	: 24/02/2024 01:03 PM	<b>Report Date</b>	: 24/02/2024 01:01 PM
<b>Primary Consultant</b>	: DR. WOCKHARDT DOCTOR	<b>Specimen</b>	: Serum
<b>Order No.</b>	: 50236		
<b>Bill No.</b>	: OCR3/24/0006404		

<u>PARAMETER</u>	<u>METHOD</u>	<u>RESULT</u>	<u>UNIT</u>	<u>B.R.I</u>
TOTAL T3	ECLIA	144.6	ng/dl	80-200
TOTAL T4	ECLIA	9.17	ug/dl	4.5-11.7
TSH	ECLIA	2.91	μU/mL	0.27-4.2

--- END OF REPORT ---

**PRADIP TAMBE**  
Verified By

  
**Dr. LAXMI LOKESH**  
 Consultant Pathologist  
 MDPATH

Partial Reproduction of Report not permitted. This Report Relates to Sample received by Laboratory  
 \* B.R.I : BIOLOGICAL REFERENCE INTERVAL      \*\* Test not in Scope of Accreditation

**DEPARTMENT OF LABORATORY MEDICINE**

**CLINICAL PATHOLOGY**

**Final Report**

<b>Patient Name</b> : MRS. DIKSHA ROKADE	<b>Order Date</b> : 24/02/2024 11:30 AM
<b>Age / Sex</b> : 30 Years / Female	<b>Sample Collection</b> : 24/02/2024 11:57 AM
<b>UHID</b> : WHN2.0000352176	<b>Receiving Date Time</b> : 24/02/2024 12:03 PM
<b>Approval Date Time</b> : 24/02/2024 12:31 PM	<b>Report Date</b> : 24/02/2024 12:30 PM
<b>Primary Consultant</b> : DR. WOCKHARDT DOCTOR	<b>Specimen</b> : Urine
<b>Order No.</b> : 50236	
<b>Bill No.</b> : OCR3/24/0006404	

<u>PARAMETER</u>	<u>METHOD</u>	<u>RESULT</u>	<u>UNIT</u>	<u>B.R.I</u>
<b>Urine Routine</b>				
Physical Examination				
Colour		Pale Yellow		
Appearance		Clear		
Urinalyser (Roche UriSys 1100)				
Specific Gravity		1.015		1.003 - 1.035
Reaction ( pH )		6		
Leukocytes, microscopy		NIL	/hpf	
Erythrocytes, microscopy		neg	/hpf	
Nitrite, urinalyser		neg		
Protein, urinalyser		neg		
Glucose, urinalyser		neg		
Ketone, urinalyser		neg		
Urobilinogen urinalyser		neg		
Billirubin uirnalyser		neg		

--- END OF REPORT ---

**PRADIP TAMBE**  
Verified By

  
**Dr. LAXMI LOKESH**  
 Consultant Pathologist  
 MDPATH

Partial Reproduction of Report not permitted. This Report Relates to Sample received by Laboratory  
 \* B.R.I : BIOLOGICAL REFERENCE INTERVAL      \*\* Test not in Scope of Accreditation



**DEPARTMENT OF RADIODIAGNOSTICS**

**Patient Name** : MRS. DIKSHA ROKADE

**Age/Sex** : 30 Yrs / Female

**Order Date** : 24/02/2024 11:30 AM

**UHID** : WHN2.0000352176

**Referred by** :

**Reporting Date** : 24/02/2024 01:57 PM

**Order No.** : 19365

**Bill No.** : OCR3/24/0006404

**CHEST X-RAY PA VIEW :**

Both lung fields are clear.

The costophrenic angles and domes of diaphragm appear normal.

No hilar or mediastinal lesion seen.

Cardiac silhouette is within normal limits.

Visualised bony thorax and soft tissues appear normal.

**Impression:**

Normal Chest X-Ray.



**DR. VISHAL GAJBHIYE**  
M.B.B.S., M.D.  
CONSULTANT - RADIOLOGIST

## DEPARTMENT OF RADIO DIAGNOSTICS

Patient Name : MRS. DIKSHA ROKADE  
Age/Sex : 30 Yrs / Female  
UHID : WHN2.0000352176  
Reporting Date : 24/02/2024 03:08 PM  
Bill No. : OCR3/24/0006404

Order Date : 24/02/2024 11:30 AM  
Referred by :  
Order No. : 19365

## USG ABDOMEN WITH PELVIS :

Real time sonography of the abdomen and pelvis was performed using the 3.5 MHz transducer.

The liver is normal in size and echotexture. No focal parenchymal lesion noted.

Intrahepatic biliary tree and venous radicles are normal.

The portal vein and CBD appear normal in course and calibre.

The gall bladder is normal in size with a normal wall thickness and there are no calculi noted within.

The pancreas is normal in size and echotexture. No evidence of focal lesion or calcification or duct dilatation seen.

The spleen is normal in size and echotexture.

Both kidneys are normal in size, position and echogenicity.

Cortical thickness and corticomedullary differentiation are normal.

No hydronephrosis or calculi noted.

The urinary bladder is normal in contour, capacity and wall thickness.

No vesical calculi noted.

The uterus is normal in size and anteverted in position.

Myometrial echotexture is homogenous. No focal lesions seen.

Endometrial echocomplex is central in position and 5 mm in thickness.

Both ovaries are normal in size and echogenicity.

No adnexal mass lesion seen.

There is no evidence of free fluid in pouch of Douglas.

There is no evidence of ascites.

Impression :

No significant abnormality noted on this study.

*Preeti*

DR. PREETI CHOUDHARY JAIN  
M.B.B.S., D.M.R.E.  
RADIOLOGIST