




BERLIN DIAGNOSTICS & DAY CARE



Name : ARCHANA SHARAN
 Age/Gender : 52 Years/Female
 UHID : QL249245590
 Refer By :
 Wing : BERLIN GENERAL HOSPITAL RANCHI
 Client Name : BDDC - CGHS

Reg.No. : 
 240127QLBG016
 Reg.Date : 27-Jan-24 03:44 PM
 Received On : 27-Jan-24 03:44 PM
 Reported On : 28-Jan-24 03:34 PM

Test Particular	Result	Unit	Biological Reference Interval
Fasting Plasma Glucose Method: (By GOD-POD Method)	83	mg/dl	(65 - 110)
LIPID PROFILE :-			
Serum Triglyceride Method: (By Enzymatic,end point)	141	mg/dl	(< 150)
Serum Cholesterol Method: (By Oxidase, Esterase, Peroxidase)	257	mg/dl	(125 - 200)
Serum HDLc (Direct) Method: (By PTA/MgC12, Reflectance photometry)	65	mg/dl	(30 - 65)
Serum LDLc (Direct) Method: (By Direct Homogeneous, Spectrophotometry)	164	mg/dl	(85 - 150)
VLDL	28	mg/dl	(5 - 40)
LDL & HDL Ratio Method: (By Calculated)	2.52		(1.5 - 3.5)
Total Cholestrol & HDL Ratio Method: (By Calculated)	3.95		Low Risk(0 - 3) High Risk(5 - 10)
LFT :-			
Serum Bilirubin (Total) Method: (By Diphylline, Diazonium Salt)	0.5	mg/dl	(0.2 - 1.3)
Serum Bilirubin (Direct) Method: (By Diphylline, Diazonium Salt)	0.1	mg/dl	(0.1 - 0.4)
Serum Bilirubin (Indirect)	0.40000	mg/dl	(0.2-1.1)
S G O T (AST) Method: By IFCC	29.3	u/l	(14 - 36)
S G P T (ALT) Method: By IFCC	42.5	u/l	(9 - 52)
Serum Alkaline Phosphate (ALP) Method: By IFCC	207.0	u/l	Adult (38 - 126)
Serum Protein Method: By Biuret Method	7.4	gm/dl	Adult(6.2 - 8.2) Children(5.6 - 8.4)
Serum Albumin Method: By BCG, Dye Binding Method	4.0	gm/dl	Newborn Children(2.4 - 4.8) Adult(3.5 - 5.0)
Serum Globulin	3.40		Adult(2.3 - 3.6)
Serum Albumin / Globulin (A / G) Method: By BCG	1.18	gm/dl	(1 - 2.3)



Print On : 29/01/24 10:53:28
 Print By : QLSR-BERLIN
 Print From : BERLIN RANCHI (BERLIN Ranchi)
 Supplied Sample


 Dr. Suchismita Panda
 MD (Biochemistry)


P.T.O.



BERLIN DIAGNOSTICS & DAY CARE



Name : ARCHANA SHARAN
 Age/Gender : 52 Years/Female
 UHID : QL249245590
 Refer By :
 Wing : BERLIN GENERAL HOSPITAL RANCHI
 Client Name : BDDC - CGHS

Reg.No. : 
 240127QLBG016
 Reg.Date : 27-Jan-24 03:44 PM
 Received On : 27-Jan-24 03:44 PM
 Reported On : 28-Jan-24 03:34 PM

Test Particular	Result	Unit	Biological Reference Interval
HBA1C (Nephelometry)			
HBA1C Method: HPLC	5.7	%	Non diabetic level(< 6.0) Goal(< 7.0) Action Suggested(> 8.0)
Average Blood Glucose (eAg)	117.60	mg/dl	
KFT			
Serum Urea Method: GLDH,Kinetic Assay	30.3	mg/dl	Adult (17 - 43) New Born (8.4 - 25.8) Infant (10.8 - 38.4)
Serum Creatinine Method: Modified Jaffe, Kinetic	0.8	mg/dl	Female : (0.55 - 1.02) Neonate : (0.26 - 1.01) Infant { 2months - less than 3 yrs } : (0.15 - 0.37) Children { 3 yrs - less than 15 yrs } : (0.24 - 0.73)
Serum Sodium (Na+) Method: By Indirect ISE	138.5	mmol/L	(136 - 145)
Serum Potassium (K+) Method: By Indirect ISE	4.4	mmol/L	(3.5 - 5.1)
Serum Calcium	8.6	mg/dl	(8.4 - 10.2)
Serum Uric Acid Method: By uricase-Colorimetric	3.5	mg/dl	(3.5 - 8.5)
Serum Urea Nitrogen Method: BIOCHEMISTRY	14.1	mg/dl	(5 - 20)

Scan To Verify



Print On : 29/01/24 10:53:28
 Print By : QLSR-BERLIN
 Print From: BERLIN RANCHI [BERLIN Ranchi]
 Supplied Sample

P.T.O.


Dr. Suchismita Panda
 MD (Biochemistry)



BERLIN DIAGNOSTICS & DAY CARE




Name : ARCHANA SHARAN
 Age/Gender : 52 Years/Female
 UHID : QL249245590
 Refer By :
 Wing : BERLIN GENERAL HOSPITAL RANCHI
 Client Name : BDDC - CGHS

Reg.No. : 
 240127QLBG016
 Reg.Date : 27-Jan-24 03:44 PM
 Received On : 27-Jan-24 03:44 PM
 Reported On : 29-Jan-24 10:45 AM

Test Particular	Result	Unit	Biological Reference Interval
E.S. R. 1st. Hr. E.S. R. Method: WESTERGREN'S METHOD	20	mm	(< 20)
CBC :- Haemoglobin Method: (By Sahli's Method)	8.2	gm%	Adult Men (13 - 18) Adult Women (11.5 - 16.5) Children (11 - 13) Children (1-6) : (12 - 14) Children (6-12) : (12 - 14)
P. C. V.	24.4	%	(35 - 45)
Total Platelet Count	2.0	Lacs Per cmm	(1.5 - 4)
Total R. B. C. Count	2.8	mill./uL	Women (4.2 - 5.4) Male (4.7 - 6.1) Children (4.6 - 4.8)
Total W. B. C. Count Method: Flow Cytometry	7,800	Per cmm	Adult :-Adult :- (4,000 - 11,000) New Born (10,000 - 26,000) (1-4) Years : (6,000 - 18,000) (5-7) Years : (5,000 - 15,000) (8-12) Years : (4,500 - 12,500)
M. C. V.	87.0	fl	(76 - 96)
MCH	29.3	pg	(22 - 32)
MCHC	33.7	g/dl	(30 - 35)
Neutrophils	70	%	(40 - 70)
Eosinophils	05	%	(0.5 - 7)
Basophils	00	%	(0 - 1)
Lymphocytes	24	%	(15 - 40)
Monocytes	01	%	(0 - 6)



Print On : 29/01/24 10:53:28
 Print By : QLSR-BERLIN
 Print From: BERLIN RANCHI (BERLIN Ranchi)
 Supplied Sample


 Dr. Sampashree Nayak
 M.D. (Path)


P.T.O.



BERLIN DIAGNOSTICS & DAY CARE



Name : ARCHANA SHARAN
 Age/Gender : 52 Years/Female
 UHID : QL249245590
 Refer By :
 Wing : BERLIN GENERAL HOSPITAL RANCHI
 Client Name : BDDC - CGHS

Reg.No. : 
 240127QLBG016
 Reg.Date : 27-Jan-24 03:44 PM
 Received On : 27-Jan-24 03:44 PM
 Reported On : 28-Jan-24 12:43 PM

Test Particular	Result	Unit	Biological Reference Interval
Blood Grouping			
Grouping	(A)		
Rh Typing (D)	Positive		
Thyroid Profile			
Thyroid Function Test [By CLIA] :-			
Tri-iodo Thyronine (T3)	1.68	ng/ml	(0.8 - 2.0) 11-15 Years (0.83 - 2.13) 1-10 Years (0.94 - 2.69) 1-12 Months (1.05 - 2.45) 1-7 Days (0.36 - 3.16) 1-4 Weeks (1.05 - 3.45)
Thyroxine (T4)	8.57	µg/dl	(5.1 - 14.1) 1-12 Months (5.9 - 16) 1-7 Days (11 - 22) 1-4 Weeks (8.2 - 17) 1-10 Years (6.4 - 15) 11-15 Years (5.5 - 12)
Thyroid Stimulating Hormone (T S H)	3.14	µIU/ml	(0.27 - 5.01) 1-4 Weeks (1 - 39) 1-7 Days (1 - 20) 1-12 Months (0.5 - 6.5) 1-10 Years (0.6 - 8)

Mild to moderate degree of elevation normal T3&T4 levels indicates impaired thyroid hormone reserves and indicates subclinical hypothyroidism.

Mild to moderate decrease with normal T3 & T4 indicates subclinical hyperthyroidism.

TSH measurement is used for screening & diagnosis of Euthyroidism, hypothyroidism & hyperthyroidism.

Suppressed TSH (< 0.01 µ IU/ml) suggests diagnosis of hyperthyroidism.

Elevated concentration of TSH (>7 µ IU/ml) suggest diagnosis of hypothyroidism.

Please correlate clinically.

Gamma-Glutamyl Transferase **195.0** u/l Female(5 - 32)



Print On : 28/01/24 10:53:28
 Print By : QLSR-BERLIN
 Print From: BERLIN RANCHI [BERLIN Ranchi]
 Supplied Sample

P.T.O.


Dr. Suchismita Panda
 MD (Biochemistry)



BERLIN DIAGNOSTICS & DAY CARE



Name : ARCHANA SHARAN
 Age/Gender : 52 Years/Female
 UHID : QL249245590
 Refer By :
 Wing : BERLIN GENERAL HOSPITAL RANCHI
 Client Name : BDDC - CGHS

Reg.No. : 
 240127QLBG016
 Reg.Date : 27-Jan-24 03:44 PM
 Received On : 27-Jan-24 03:44 PM
 Reported On : 29-Jan-24 10:46 AM

URINE RM

Particular	Findings	Unit	Biological Reference Interval
PHYSICAL			
Colour	Straw		
Transparency	Clear		
Deposit	Nil		
Sp Gravity	1030		
Reaction	Acidic		
CHEMICAL			
Sugar	Nil	gm%	
Protein	xx		
pH	xx		
Ketone	xx		
Blood	xx		
Albumin	Nil		
Phosphate	Nil		
MICROSCOPIC			
RBC	Nil	/HPF	
Pus Cells	1-2	/HPF	
Epith Cells	1-3	/HPF.	
Bacteria	Nil		
Casts	Nil	/HPF	
Crystals	Nil	/HPF	
Yeast	Nil		
Spermatozoa	Nil	/HPF	

Scan To Verify



Print On : 29/01/24 10:53:28
 Print By : QLSR-BERLIN
 Print From: BERLIN RANCHI [BERLIN Ranchi]
 Supplied Sample

Richa Verma

Dr. Richa Verma
 MBBS, MD (Pathology)

End Of Report

PA VIEW

R



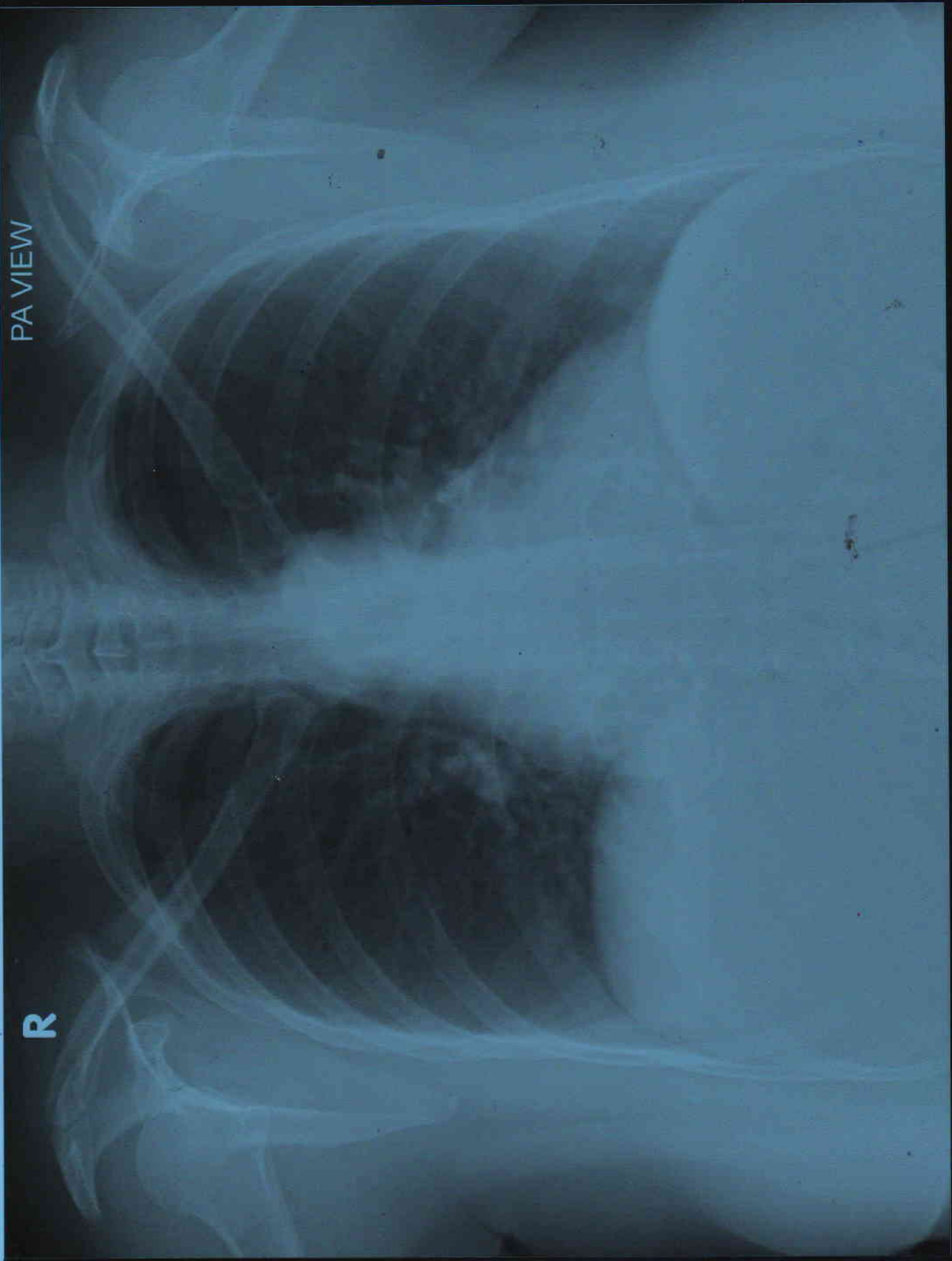

ARCHANA SHARAN AGE 52Y/F MEDIWHEEL BER/202420102 CHEST PA VIEW 27/01/2024
BERLIN DIAGNOSTICS & DAY CARE, BARIATU ROAD, RANCHI.



BERLIN DIAGNOSTICS & DAY CARE



Patient ID	BER/202420102	Age/Sex	52YRS./F
Patient Name	MRS. ARCHANA SHARAN	Date	27 - Jan - 2024
Referred By	MEDIWHEEL	Reported Date	27 - Jan - 2024

X - RAY CHEST PA VIEW

Both lung fields under vision appear normal.
No e/o any consolidation, collapse or mass lesion seen.

Cardiac size appears normal.

Both costophrenic angles are clear.
Hilar regions are normal.

Both domes appear normal in position.
Bony thorax under vision appears normal.

REMARK- Normal radiograph.

Dr. Anjali Tanna
MD Radiology REG-34614

This Report is done and digitally signed via Tele Radiology Done at Radiscan Diagnostic Ahmedabad. For any clinical discrepancy, please discuss with the Radiologist. This report is not valid for any medico-legal purposes





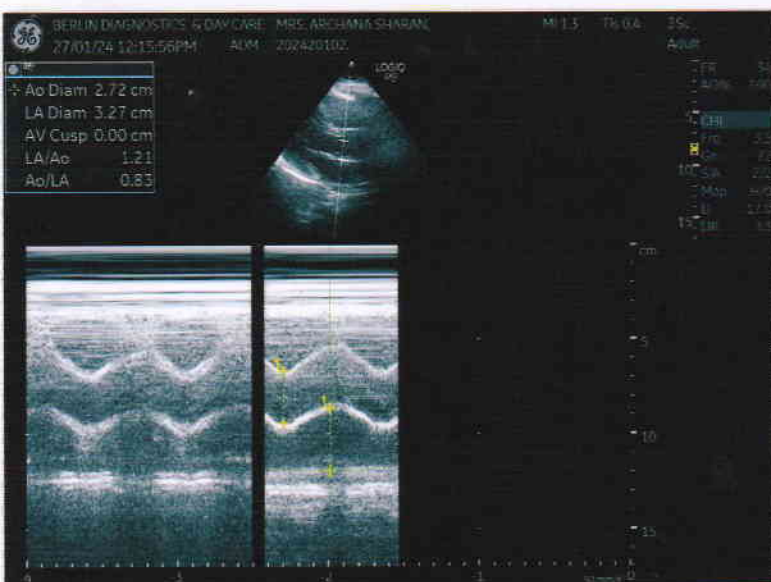

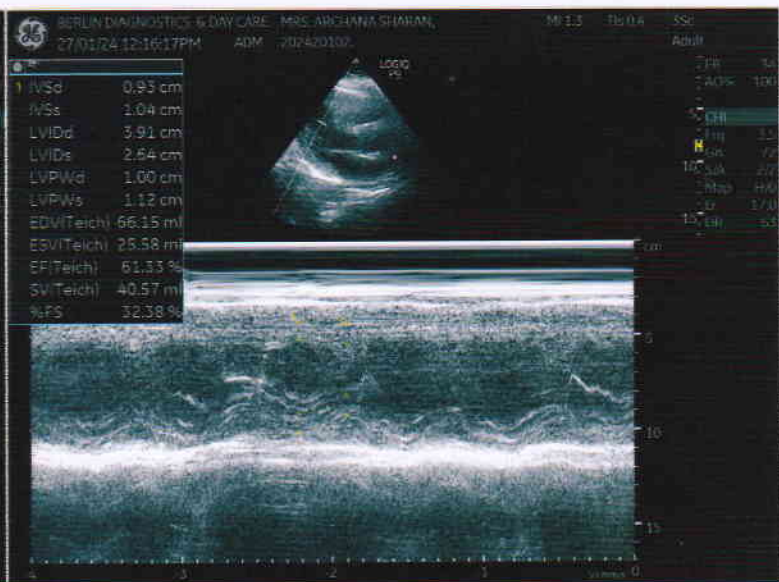

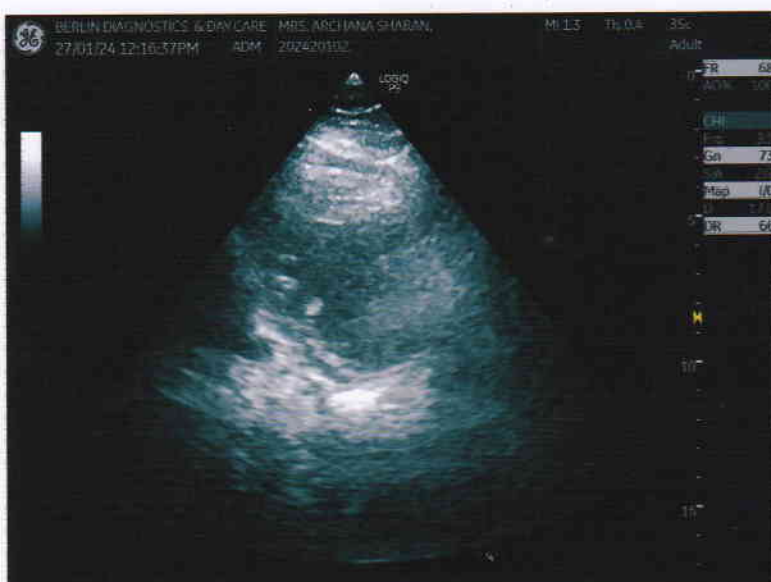

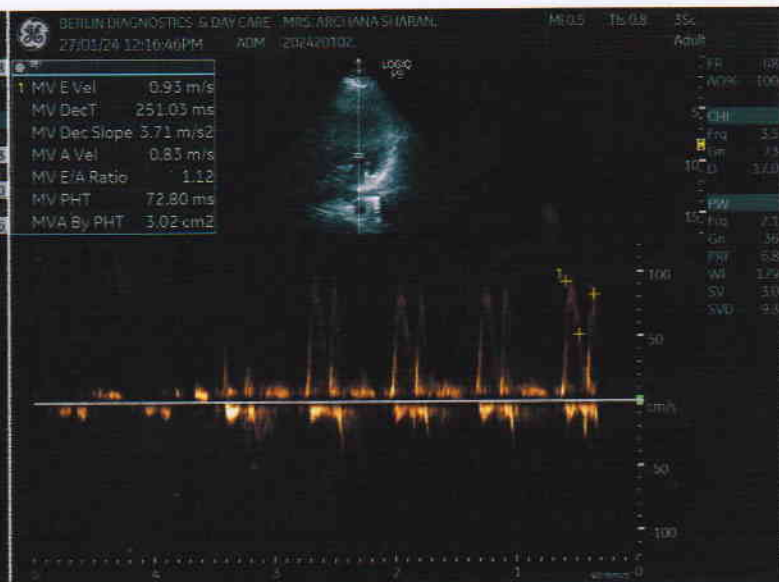

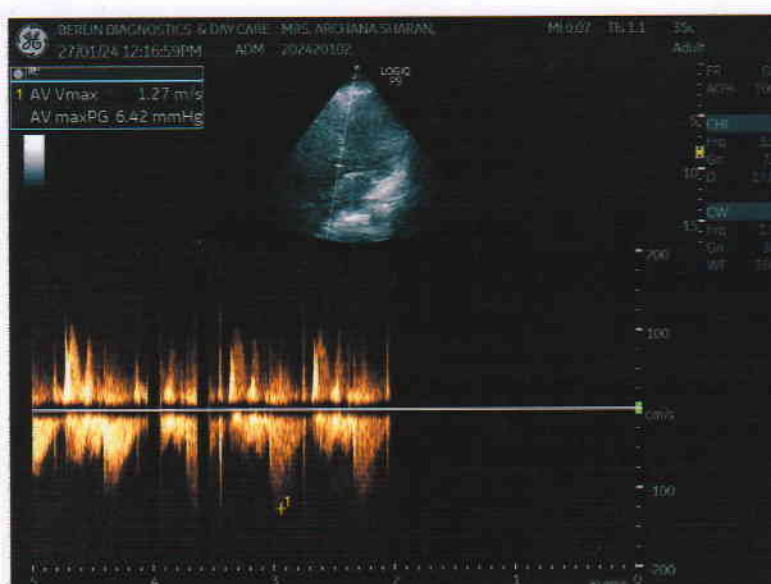

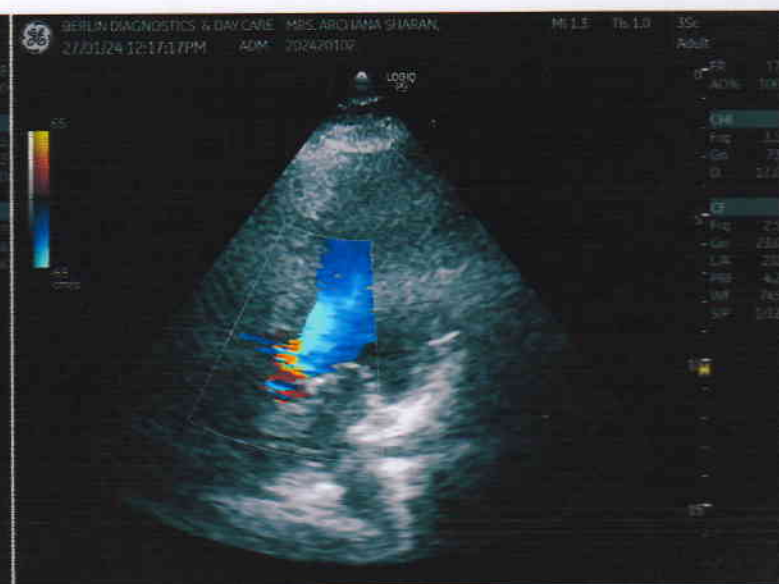

BERLIN DIAGNOSTICS & DAY CARE



Name **MRS. ARCHANA SHARAN**

Age **52**

Date **27/01/2024**

Patient Id **202420102.**

Sex **Female**

Ref. Physician

Measurements

2D & M-Mode Measurements

IVSd	0.93 cm
LVIDd	3.91 cm
LVPWd	1.00 cm
IVSs	1.04 cm
LVIDs	2.64 cm
LVPWs	1.12 cm
EDV(Teich)	66.15 ml
ESV(Teich)	25.58 ml
EF(Teich)	61.33 %
%FS	32.38 %
SV(Teich)	40.57 ml
Ao Diam	2.72 cm
LA Diam	3.27 cm
LA/Ao	1.21
Ao/LA	0.83

PW-Measurements


MV E Vel	0.93 m/s
MV DecT	251.03 ms
MV Dec Slope	3.71 m/s ²
MV A Vel	0.83 m/s
MV E/A Ratio	1.12
MV PHT	72.80 ms
MVA By PHT	3.02 cm ²
AV Vmax	1.27 m/s
AV maxPG	6.42 mmHg

Comments:

NORMAL LA , LV , RA AND RV SIZE, 2DEF= 60%, NO RWMA, ALL VALVES AND PERICARDIUM NORMAL.

Impression:

NORMAL LV SYSTOLIC AND RV FUNCTION IN NSR, NO PAH.


DR. AMAR KUMAR
DIP CARD (P.G.D.C.C)
CLINICAL CARDIOLOGIST





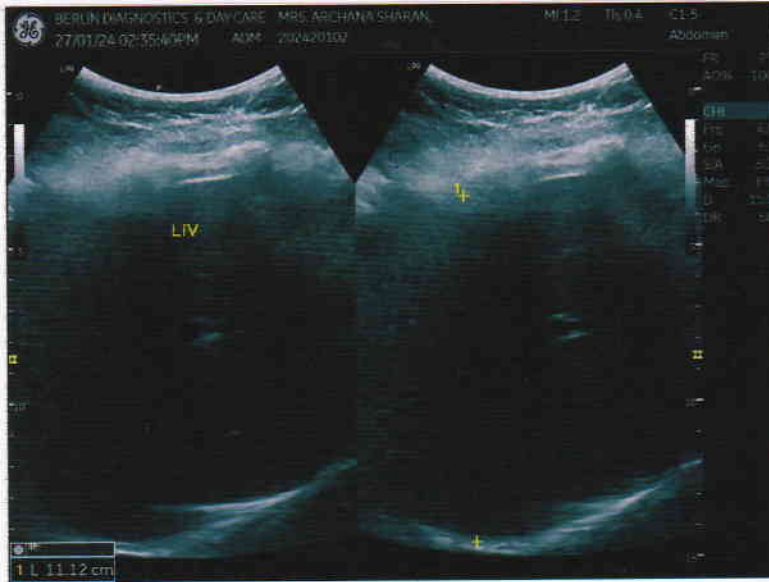

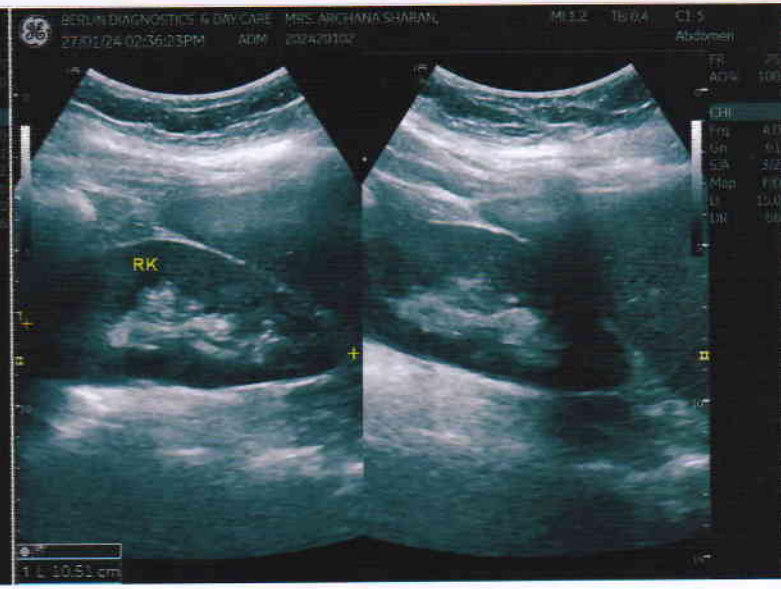

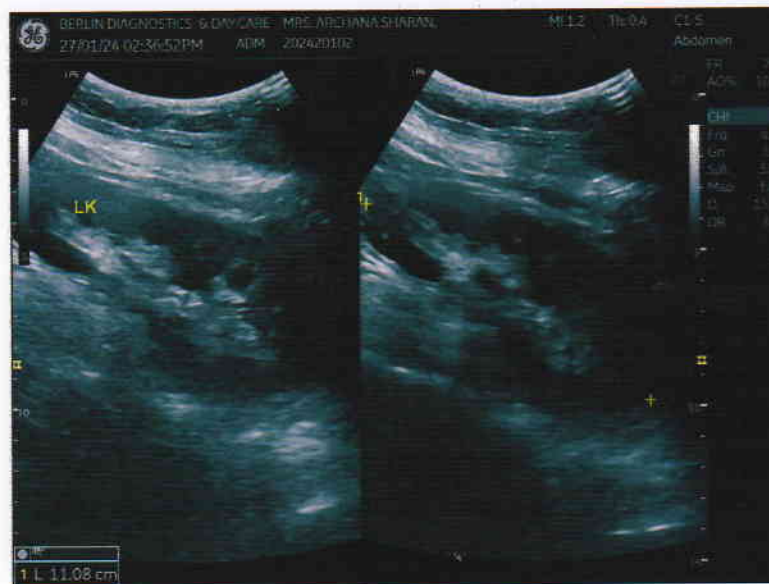

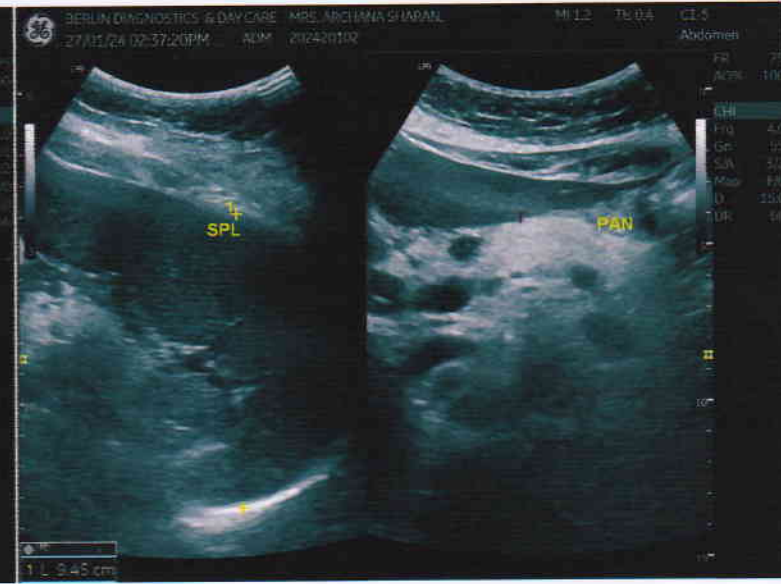

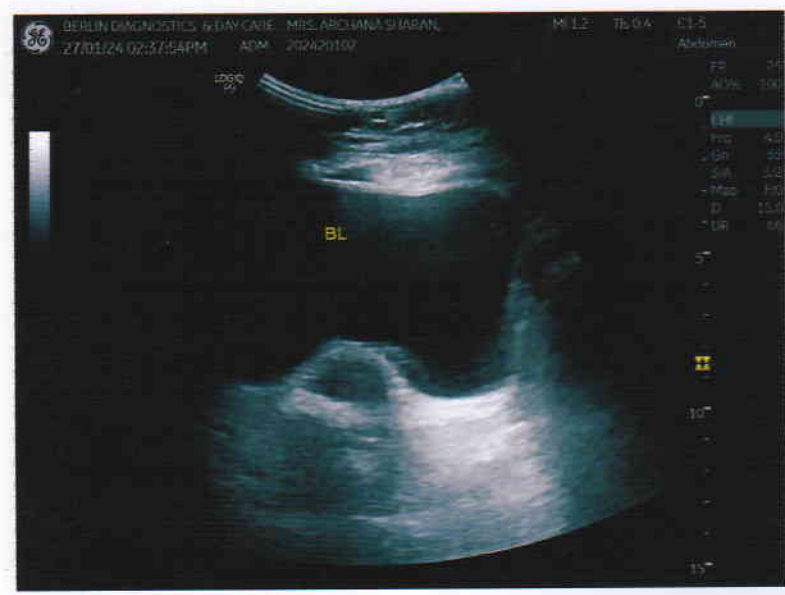

Patient Name	MRS. ARCHANA SHARAN	Requested By	MEDIWHEEL
MRN	BER/2024/OPD20102	Procedure Date	27.01.2024
Age/Sex	52Y/FEMALE	Hospital	BERLIN DIAGNOSTICS & DAY CARE

USG WHOLE ABDOMEN

Liver : The liver is normal in size (**11.1 cm**) and outline. It shows a uniform echopattern. No obvious focal or diffuse pathology is seen. The intra and extra hepatic biliary passage are not dilated. The portal vein is normal in caliber at the porta hepatis.

Gall bladder : Gall bladder operated. History of cholecystectomy.

CBD : The CBD is of normal caliber.

Pancreas : The pancreas is normal in size and echogenicity with distinct outline. No obvious focal lesion is seen.

Right kidney measures **11.0 cm**
Left kidney measures **10.2 cm**

The renal cortical thickness and corticomedullary differentiation were adequate on both sides. No evidence of renal calculus or hydronephrosis seen on either side.

Spleen : The spleen is normal in size (**9.4 cm**) and echogenicity.

Urinary Bladder : The urinary bladder is normal in size. Its walls show a smooth outline. There is no evidence of any intraluminal or perivesical abnormality.


Uterus : The uterus is Atrophic.

Bilateral adnexa are clear.

No significant probe tenderness in RIF.
No evidence of pleural effusion on either side.
No evidence of ascites or lymphadenopathy seen.

IMPRESSION: Normal Study

Please correlate clinically.


Dr. Poonam Choudhary
Sonologist.

We regret typographical errors if any. Please contact us for correction.
Reshma





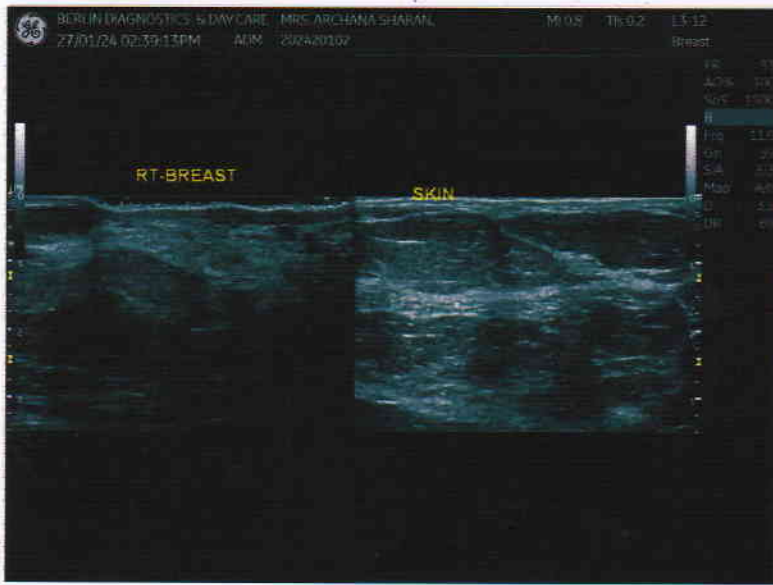

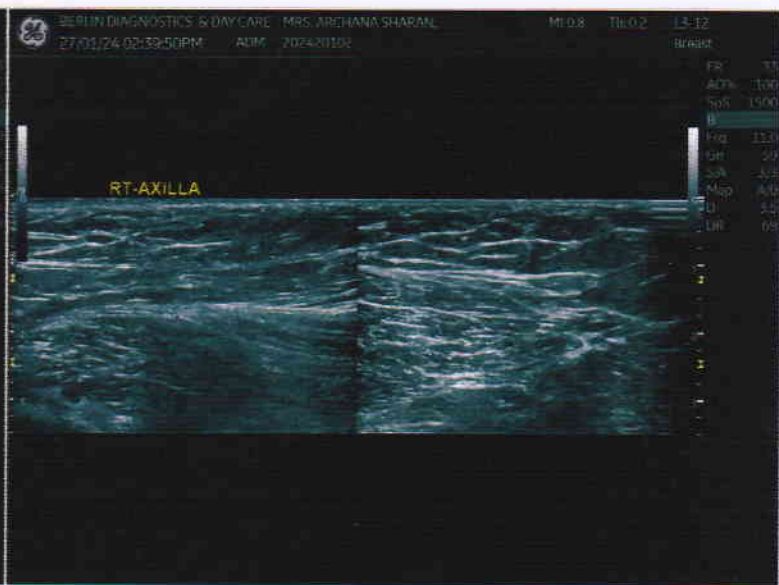

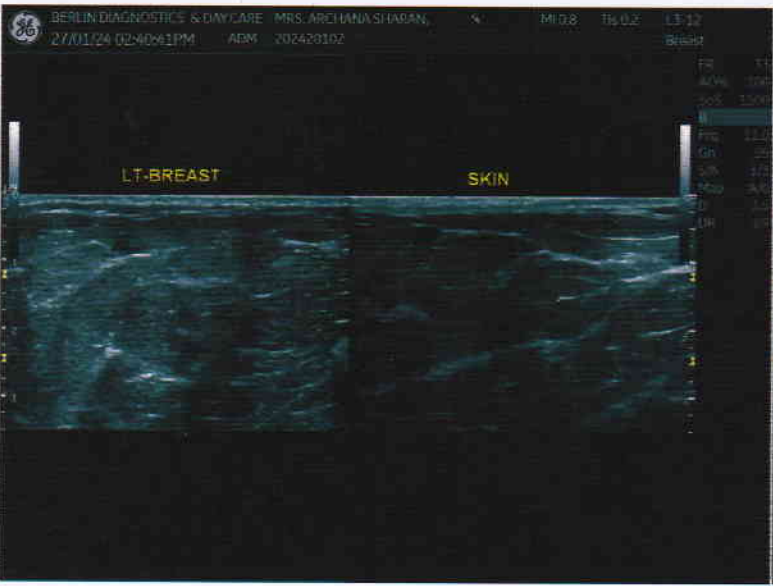

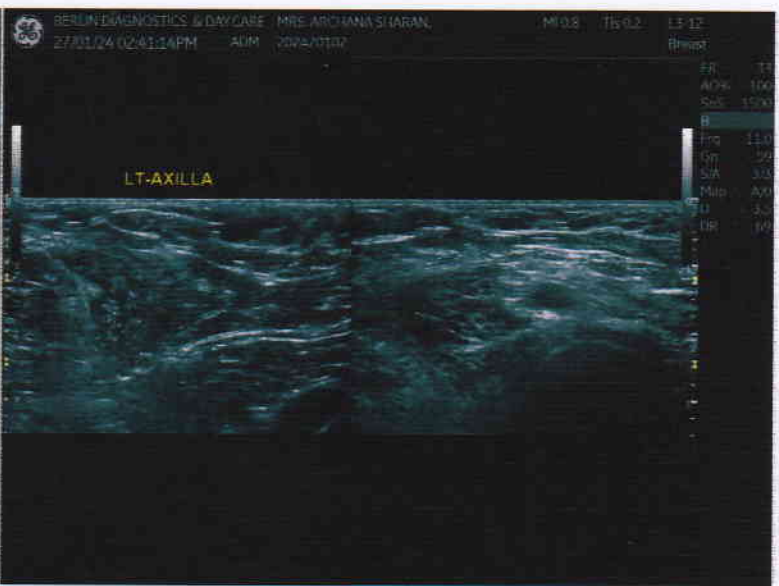

Patient Name	MRS. ARCHANA SHARAN	Requested By	MEDIWHEEL
MRN	BER/2024/OPD20102	Procedure Date	27.01.2024
Age/Sex	52Y/FEMALE	Hospital	BERLIN DIAGNOSTICS & DAY CARE

ULTRA SOUND OF BOTH BREAST (SONO MAMOGRAPHY)

FINDINGS :

Both breasts are normal in echotexture and morphology with normal fibroglandular tissue seen in bilateral breast. Normal doppler vascularity seen.

No obvious mass lesion is seen in bilateral breast.

No obvious collection noted in bilateral breast.

No evidence of calcification or micro-calcification noted on both side.

Both axilla appear unremarkable.


No significant enlarged lymph nodes seen.

Nipple areolar complex is unremarkable.

Skin and subcutaneous fat unremarkable.

IMPRESSION : No abnormality detected on both breast.

Please correlate clinically.


Dr. Poonam Choudhary
Sonologist.

We regret typographical errors if any. Please contact us for correction.
Reshma

500+ Eye specialists out of which 250+ are alumni of premier institutes like All India Institute of Medical Sciences (New Delhi), Sankara Nethralaya, LV Prasad & Aravind Eye Institute

asc ASG EYE HOSPITALS meet the experts

MP
Date (OP NO): 27-01-2024 (ORNC100)
Name: Mrs ARCHANA SHARAN
Age (Gender): 52Y 00M 00D (Female)
Consultant: Dr. PALLAVI PRIYA
MRD No.: MRD: RNC13039
Add: Ranchi, Jharkhand, India MCB: 8789860311



CONSULTATION FEE APPLICABLE ON NEXT VISIT

Age Sex M F

IOP Right Eye 21
Left Eye 21

6/9 - 6/6
Right Eye N2
VISION 20/20
Left Eye N2
6/6P - 6/6
CV - (2)

Diagnosis Myopia
Presbyopia

adv

- ① glasses
- ② Cellusoftne 8.00 x 3M
- Flu 6ml/so

Dr. PALLAVI PRIYA
Phaco Fellow
Bangalore
INDIA

Seal and Signature of the treating Doctor

NOT VALID FOR MEDICO-LEGAL PURPOSE

REGISTER NOW
1800 1200 111



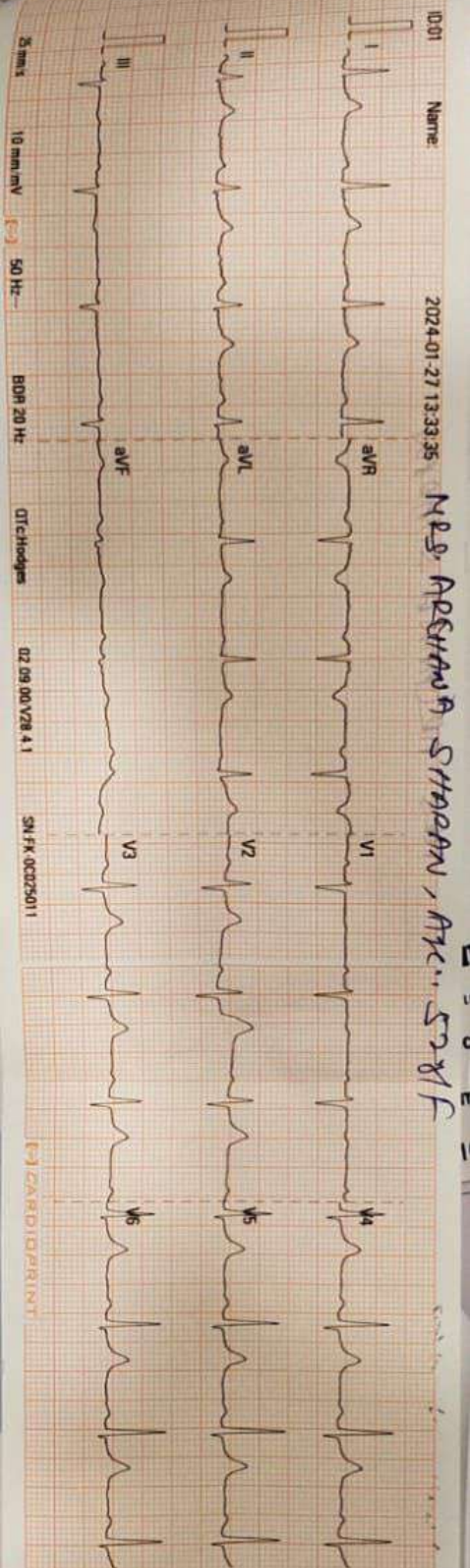

ID:01 Name: Mrs. ARSHANA SHARMA, Age: 52 Y/F
 2024-01-27 13:33:35

ID:01
 Name:
 2024-01-27 13:33:35
 Vent. Rate (bpm) 81
 PR Interval (ms) 160
 QRS Duration (ms) 70
 QT/QTc Interval (ms) 352/389
 P/QRS/T Axes (deg) 52/-1/26

Sinus rhythm with aberrantly conducted supraventricular complexes
 — Interpretation made without knowing patient's gender/age —
 Borderline ECG Unconfirmed Diagnosis

Dr. Krishna Murari Pras.
 MBBS, FRAC, Cardiology



25 mm x 10 mm/mV 50 Hz BDR 20 Hz DT Channels QZ 09 00 V28 4 1 SN FK 0C025011