

MER- MEDICAL EXAMINATION REPORT

Date of Examination	22.04.24.		
NAME	Saranan.		
AGE	44	Gender	M.
HEIGHT(cm)	167	WEIGHT (kg)	71
B.P.	110/70		
ECG	Report attached		
X Ray			
Vision Checkup	Color Vision :	Report attached	
	Far Vision Ratio :		
	Near Vision Ratio :		
Present Ailments	-		
Details of Past ailments (If Any)	-		
Comments / Advice : She /He is Physically Fit	FIT		

THE MEDIHUB
 D. No: 2, 1st Cross,
 SRP Ponnusamy Nagar,
 Behind Vvani Vidhyalaya School,
 Saibaba Colony, Coimbatore - 641 011

Dr. RAMESH RAO PRABHOO
 MBBS.,FRSH (London),CCGDM,ACMDC,
 PG (Diab), Johns Hopkins
 University School of Medicine, Medical Examiner
 Cardio-Diabetologist & Obesity Consultant
 Regd.No: 72228

CERTIFICATE OF MEDICAL FITNESS

This is to certify that I have conducted the clinical examination
of Saravanan on 22.04.21,

After reviewing the medical history and on clinical examination it has been found
that he/she is

	Tick
<ul style="list-style-type: none"> • Medically Fit 	✓
<ul style="list-style-type: none"> • Fit with restrictions/recommendations <p>Though following restrictions have been revealed, in my opinion, these are not impediments to the job.</p> <p>1.....</p> <p>2.....</p> <p>3.....</p> <p>However the employee should follow the advice/medication that has been communicated to him/her.</p> <p>Review after _____</p>	
<ul style="list-style-type: none"> • Currently Unfit. Review after _____ recommended 	
<ul style="list-style-type: none"> • Unfit 	

THE MEDIHUB
D. No: 2, 1st Cross,
SRP Ponnusamy Nagar,
Behind Vvvani Vidhyalaya School,
Saibaba Colony, Coimbatore - 641 011

Dr. RAMESH RAJA PRABHOO
MBBS., FRSH (London), CCGDM, ACMDC.,
DIP (Diab), Diab. Haptus
University of Colorado - USA
Cardio-Diabetology & Obesity (Consultant)
The MediHub Clinic (Coimbatore)
Regd.No: 72228

This certificate is not meant for medico-legal purposes

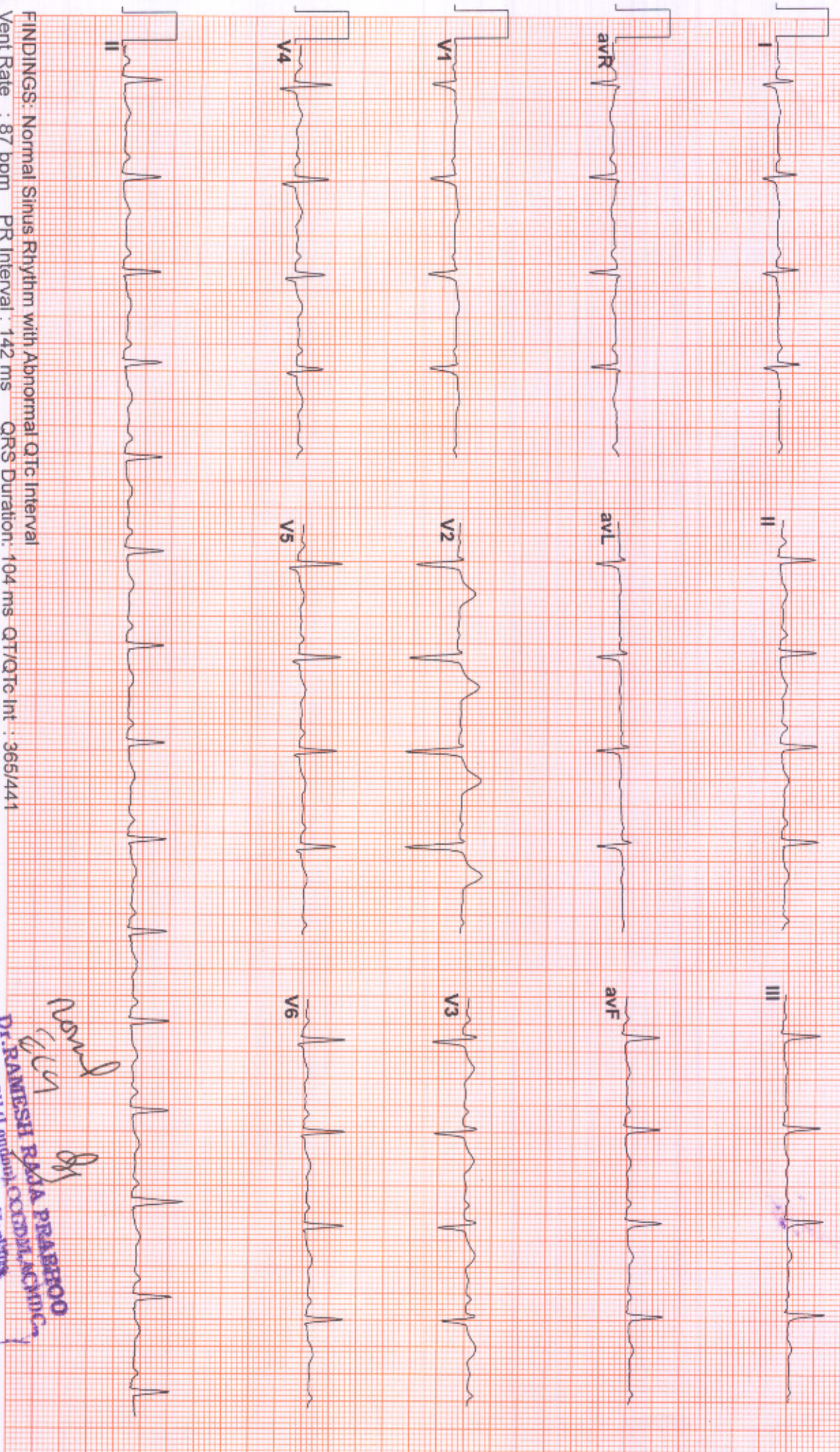

FINDINGS: Normal Sinus Rhythm with Abnormal QTc Interval
Vent Rate : 87 bpm PR Interval : 142 ms QRS Duration: 104 ms QT/QTc Int : 365/441
P-QRS-T axis: 43• 85• 56• (Deg)
Comments:

Advice: R-E-S-U-S



Normal
OK
Dr. RAMESH RADA PRABHU
Dr. RAMESH RADA PRABHU
FRSH (London), Johns Hopkins
PG (Card), School of Metabolic & Obesity Consultancy
Dr. Ramesh Rada Prabhu
150 York Road, London, E16 6AB
Tel: 020 7222 7228



THE MEDIHUB

CORPORATE WELLNESS CLINIC



ISO 9001:2015 CERTIFIED COMPANY

OCCUPATIONAL HEALTH | INSURANCE HEALTH | CORPORATE HEALTH
ALLIED PUBLIC HEALTH | INDUSTRIAL SAFETY & HEALTH

Name **MR. SARAVANAN**

Date **22.04.2024**

AGE/SEX **44 / M**

CHEST X- RAY (PA VIEW)

- Both the lung fields are clear.
- Hilar shadows are normal.
- CP recesses are free bilaterally.
- Cardiac size and contour within normal limits.
- Diaphragmatic domes are regular bilaterally.

Impression: Normal X-Ray Chest.


Dr. RAMESH RAJA PRABHU
MBBS, FRSH (London), CCGDM, ACMDC.,
PG (Diab), Johns Hopkins
University School of Medicine - USA
Cardio-Diabetologist & Obesity Consultant
Regd.No: 72228

+91 915 916 0777
+91 9047 715 715

 themedihubcorp@gmail.com
corporatedotsfoundation@gmail.com

 No. 2, 1st Cross, SRP Ponnusamy Nagar
Behind V.V. Vani Vidhyalaya School, Saibaba Colony,
Coimbatore - 641 011, Tamil Nadu, India.

GIRD (2)

Optometry OP - Case Record

Name : Mr. Saravanan . Age/Gender : 44 / m

Date : 22/4/24

Reg.No.: 1688553

Occupation : 4178

Complaints of

PG months/years old

Regular Check-up / Broken / Missed Spectacle

Fall of Foreign body Redness / Watering / Irritation

Pain LE RE Duration

Defective Vision DV NV Duration

Headache Duration

Systemic Diseases :

Present Spectacle Power

Diabetes	Hypertension	Cardiac Disease
Others		

(Feb)
- Present

Relevant Lab Report :

Automated Refractometry

Parameters	OD	OS
Unaided Vision	6/6	6/9
Pin Hole Vision		
Vision With PG		
NCT	17	17

Rx - 0.50
- 0.50 - 1.00 x 180

+ +

Subjective Refraction :

	Sph	Cyl	Axis	V/A	Sph	Cyl	Axis	V/A
DV		-1.00		6/6	-0.25	-0.50	180	6/6
NV ADD			add	+1.25	0.00	-		

Need Dilation / Cycloplegic Refraction

Tropicamide Plus / Cyclopentolate

	Sph	Cyl	Axis	V/A	Sph	Cyl	Axis	V/A
DV								

Lens Prescription

CV Rx Normal Need PMT

R. Chel
Optometrist Signature



Patient Name:	Mr. SARAVANAN R.E	Registered on:	22/04/2024 12:17 PM
Age / Sex:	44 YRS / M	Collected on:	22/04/2024
Referred By:	Dr. RAMESH PRABHOO (MBBS, FRSH)	Received on:	22/04/2024
LAB.REGN NO: / UHID:	1144 /	Reported on:	22/04/2024 01:29 PM



HAEMATOLOGY
CBC WITH ESR

TEST	VALUE	UNIT	REFERENCE
Hemoglobin	15.9	g/dl	13 - 17
Total Leukocyte Count	7,300	cumm	4,000 - 11,000
Differential Leucocyte Count			
Neutrophils	63	%	45 - 70
Lymphocyte	32	%	22 - 45
Eosinophils	5	%	0 - 8
Monocytes	0	%	0 - 6
Basophils	0	%	< 2
Platelet Count	1.51	lakhs/cumm	1.5 - 4
Total RBC Count	5.30	million/cumm	3.5 - 5.5
Hematocrit Value, Hct	48.3	%	40 - 50
Mean Corpuscular Volume, MCV	91.1	fL	83 - 101
Mean Cell Haemoglobin, MCH	30.0	Pg	27 - 32
Mean Cell Haemoglobin CON, MCHC	32.9	%	30 - 34.5
Mean Platelet Volume, MPV	9.9	fL	6.5 - 12
Erythrocyte Sedimentation Rate (Wintrobe)	10	mm for 1st hour	0 - 15

VERIFIED BY LAB TECHNICIAN



Dr. SRIDEVI
MD PATHOLOGY
REGD No : 96985
THE MEDIHUB



THE MEDIHUB
CORPORATE WELLNESS CLINIC



ISO 9001:2015 CERTIFIED COMPANY

OCCUPATIONAL HEALTH | INSURANCE HEALTH | CORPORATE HEALTH
ALLIED PUBLIC HEALTH | INDUSTRIAL SAFETY & HEALTH

Patient Name:	Mr. SARAVANAN R.E	Registered on:	22/04/2024 12:17 PM
Age / Sex:	44 YRS / M	Collected on:	22/04/2024
Referred By:	Dr. RAMESH PRABHOO (MBBS, FRSH)	Received on:	22/04/2024
LAB.REGN NO: / UHID:	1144 /	Reported on:	22/04/2024 01:29 PM



1144

TEST	VALUE	UNIT	REFERENCE
Blood Group & Rh.			
ABO	O		
Rh (ANTI -D)	POSITIVE		

VERIFIED BY LAB IMAGE



Page 2 of 5

Dr. SRDEVI
MD PATHOLOGY
REGD No : 96985
THE MEDIHUB

+91 915 916 0777
+91 9047 715 715

themedihubcorp@gmail.com
corporatedotsfoundation@gmail.com

No. 2, 1st Cross, SRP Ponnusamy Nagar
Behind V.V. Vani Vidhyalaya School, Saibaba Colony,
Coimbatore - 641 011. Tamil Nadu, India.



Patient Name:	Mr. SARAVANAN R.E	Registered on:	22/04/2024 12:17 PM
Age / Sex:	44 YRS / M	Collected on:	22/04/2024
Referred By:	Dr. RAMESH PRABHOO (MBBS, FRSH)	Received on:	22/04/2024
LAB.REGN NO: / UHID:	1144 /	Reported on:	22/04/2024 01:29 PM



BIOCHEMISTRY

LIPID PROFILE (T.CHOL)

TEST	VALUE	UNIT	REFERENCE
Total Cholesterol	163.6	mg/dl	50 - 200

LIVER FUNCTION TEST(ALL BILLU, PT,OT,GGT)

TEST	VALUE	UNIT	REFERENCE
Serum Bilirubin (Total)	0.8	mg/dl	0.2 - 1.2
Serum Bilirubin (Direct)	0.6	mg/dl	0 - 0.6
Serum Bilirubin (Indirect)	0.2	mg/dl	0 - 0.8
SGPT (ALT)	30.9	U/l	0 - 40
SGOT (AST)	15.9	U/l	0 - 40
Gamma Glutamyl Transferase, GGT	25.8	IU/L	9 - 52

RENAL FUNCTION TEST (CRE)

TEST	VALUE	UNIT	REFERENCE
Serum Creatinine	1.39	mg/dl	0.5 - 1.4

TEST	VALUE	UNIT	REFERENCE
Fasting Blood Sugar	82.5	mg/dl	70 - 110
PP 2HRS BLOOD SUGAR	147.5	mg/dl	100 - 160
BUN / Creatinine Ratio		mg/dL	7 - 20

VERIFIED BY LAB THORANE



Dr. SRIDEVI
MD PATHOLOGY
REGD No : 96985
THE MEDIHUB



Patient Name:	Mr. SARAVANAN R.E	Registered on:	22/04/2024 12:17 PM
Age / Sex:	44 YRS / M	Collected on:	22/04/2024
Referred By:	Dr. RAMESH PRABHOO (MBBS, FRSH)	Received on:	22/04/2024
LAB.REGN NO: / UHID:	1144 /	Reported on:	22/04/2024 01:29 PM



1144

ROUTINE URINE ANALYSIS
ROUTINE URINE ANALYSIS

TEST	VALUE	UNIT	REFERENCE
Urine Routine Examination			
Physical Examination			
Quantity	30	ml	
Colour	Pale Yellow		Pale Yellow
Transparency	Clear		Clear
Specific Gravity	1.020		1.005 - 1.03
pH	6.0		5 - 7
Leukocytes	Absent		Absent
Blood	Absent		Absent
Chemical Examination			
Protein / Albumin	Absent		Absent
Sugar / Glucose	Absent		Absent
Ketone Bodies	Absent		Absent
Bilirubin	Absent		Absent
Nitrite	Absent		Absent
Microscopic Examination			
R.B.C.	Absent	/HPF	Absent
Pus Cells	0-3	/HPF	Absent
Epithelial Cells	Few	/HPF	Absent
Casts	Absent		Absent

VERIFIED BY LAB INCHARGE



Dr. SRIDEVI
MD PATHOLOGY
REGD No : 96985
THE MEDIHUB



Patient Name:	Mr. SARAVANAN R.E	Registered on:	22/04/2024 12:17 PM
Age / Sex:	44 YRS / M	Collected on:	22/04/2024
Referred By:	Dr. RAMESH PRABHOO (MBBS, FRSH)	Received on:	22/04/2024
LAB.REGN NO: / UHID:	1144 /	Reported on:	22/04/2024 01:29 PM



Crystals	Absent	
Bacteria	Absent	Absent
Others	Absent	

~~~ End of report ~~~

VERIFIED BY LAB INCHARGE



**Dr. SRIDEVI**  
MD PATHOLOGY  
REGD No : 96985  
THE MEDIHUB