



आधार  
Aadhaar

ಭಾರತ ಸರ್ಕಾರ  
Unique Identification Authority of India  
Government of India

ಭಾರತ ಸರ್ಕಾರ  
Unique Identification Authority of India  
Government of India

ನೋಂದಾವಣೆ ಕ್ರಮ ಸಂಖ್ಯೆ / Enrollment No 2017/00283/00221

To,  
ಬಾಬು ಎಂ  
Babu M  
S/O Muthu M  
#60  
3rd Cross  
Ashok Puram, Mahalakshmi Layout, Yashwanthpura  
Bangalore North  
Yeswanthpura Bangalore  
Karnataka 560022  
9902115818

Ref: 516 / 21F / 601859 / 603088 / P



UE602894400IN



ನಿಮ್ಮ ಆಧಾರ್ ಸಂಖ್ಯೆ / Your Aadhaar No. :

**2709 6617 3169**

ಆಧಾರ್ - ಶ್ರೀಸಾಮಾನ್ಯನ ಅಧಿಕಾರ



ಭಾರತ ಸರ್ಕಾರ  
GOVERNMENT OF INDIA



ಬಾಬು ಎಂ  
Babu M  
ಪುನರೇ ವರ್ಷ / Year of Birth : 1967  
ವ್ಯಕ್ತಿಯು / Male



**2709 6617 3169**

ಆಧಾರ್ - ಶ್ರೀಸಾಮಾನ್ಯನ ಅಧಿಕಾರ



# Bangalore Diagnostics & Multi-Speciality Centre



NABL Accreditation Certificate Number : MC - 5539

# 198, 12th Main, 3rd Block, (Above Namma MTR, Next to SBI), Rajajinagar, Bangalore- 560 010.

Ph. : 080-23505407, 9448079978 e-mail : bangalore.d.s@gmail.com

Name : **Mr. BABU (C-10200)** REG/LAB NO. : 24020126 / 2952  
AGE/SEX : 56 Yrs / Male DATE OF COLLECTION : 10-02-2024 at 12:55 PM  
REFERRED BY : **Dr. BANK OF BARODA** DATE OF DISPATCH : 10-02-2024 at 01:42 PM



TEST PARAMETER	RESULT	REFERENCE RANGE	SPECIMEN
BLOOD GROUP	"B"		
RH TYPE	POSITIVE		

**Dr. MAHADEVA K C**  
M.D.(Path) . KMC reg. no.17647  
Pathologist



# Bangalore Diagnostics & Multi-Speciality Centre



NABL Accreditation Certificate Number : MC - 5539

# 198, 12th Main, 3rd Block, (Above Namma MTR, Next to SBI), Rajajinagar, Bangalore- 560 010.

Ph : 080-23505407, 9448079978 e-mail : bangalore.d.s@gmail.com

Name : **Mr. BABU (C-10200)**

REG.LAB.NO. : 24020126 / 2952

AGE/SEX : 56 Yrs / Male

DATE OF COLLECTION : 10-02-2024 at 12:55 PM

REFERRED BY : **Dr. BANK OF BARODA**

DATE OF DISPATCH : 10-02-2024 at 01:42 PM



TEST PARAMETER	RESULT	REFERENCE RANGE	SPECIMEN
<b>COMPLETE BLOOD COUNT (CBC with ESR)</b>			
HAEMOGLOBIN <i>Cyanmethemoglobin</i>	16.6 gm/dl	13.4 - 17.6 gm/dl	K3 EDTA Whole Blood
TOTAL W.B.C <i>Impedance</i>	6500 cells/cumm	4000 - 11000 cells/cumm	K3 EDTA Whole Blood
<b>DIFFERENTIAL COUNT</b>			
NEUTROPHILS <i>Impedance Followed by Microscopy</i>	55.3 %	40 - 70 %	K3 EDTA Whole Blood
LYMPHOCYTES <i>Impedance Followed by Microscopy</i>	37.8 %	20 - 45 %	K3 EDTA Whole Blood
EOSINOPHILS <i>Impedance Followed by Microscopy</i>	1.5 %	2 - 8 %	K3 EDTA Whole Blood
MONOCYTES <i>Impedance Followed by Microscopy</i>	4.9 %	1 - 6 %	K3 EDTA Whole Blood
BASOPHIL <i>Impedance Followed by Microscopy</i>	0.5 %	0 - 1 %	K3 EDTA Whole Blood
PLATELET COUNT <i>IMPEDANCE</i>	1.88 Lakhs/cumm	1.5 - 4.5 Lakhs/cumm	K3 EDTA Whole Blood
R.B.C <i>IMPEDANCE</i>	5.67 mill/cumm	4.5 - 6.5 mill/cumm	K3 EDTA Whole Blood
P.C.V	50.0 %	40 - 54 %	K3 EDTA Whole Blood
M.C.V <i>Impedance Specific Lyse Action(Calculated Parameter)</i>	88 fl	77 - 93 fl	K3 EDTA Whole Blood
M.C.H <i>Impedance Specific Lyse Action(Calculated Parameter)</i>	29.3 pg	26 - 34 pg	K3 EDTA Whole Blood
M.C.H.C <i>Impedance Specific Lyse Action(Calculated Parameter)</i>	33.3 %	31 - 35 %	K3 EDTA Whole Blood
ESR	04 mm/hr	0 - 15 mm/hr	K3 EDTA Whole Blood

**Dr. MAHADEVA K C**  
M.D.(Path) . KMC reg. no.17647  
Pathologist



# Bangalore Diagnostics & Multi-Speciality Centre



NABL Accreditation Certificate Number : MC - 5539

# 198, 12th Main, 3rd Block, (Above Namma MTR, Next to SBI), Rajajinagar, Bangalore- 560 010.

Ph. : 080-23505407, 9448079978 e-mail : bangalore.d.s@gmail.com

Name : **Mr. BABU (G-10200)**

REG LAB NO. : 24020126 / 2952

AGE/SEX : 56 Yrs / Male

DATE OF COLLECTION : 10-02-2024 at 12:55 PM

REFERRED BY : **Dr. BANK OF BARODA**

DATE OF DISPATCH : 10-02-2024 at 01:42 PM



## TEST PARAMETER RESULT REFERENCE RANGE SPECIMEN

FASTING BLOOD SUGAR  
GOOD FOD

202 mg/dl

70 - 99 mg/dl

SERUM

Special condition:

NORMAL PERSON FOR NON  
DIABETIC :- 70-99 mg/dl  
ADA RECOMMENDATION  
FOR DIABETIC PERSON :- 80-  
130 mg/dl

### POST PRANDIAL BLOOD SUGAR (PPBS)

POST PRANDIAL BLOOD SUGAR  
GOOD FOD

268 mg/dl

70 - 140 mg/dl

FLUORIDE

Special condition:

NORMAL PERSON WITHOUT  
DIABETIC :- <140 mg/dl  
ADA RECOMMENDATION  
FOR DIABETIC :- <180 mg/dl  
PRE DIABETIC PERSON :-  
140-199 mg/dl

HbA1c (GLYCOSYLATED Hb)

8.9 %

4 - 6 %

MEAN BLOOD GLUCOSE

216.0 mg/dl

Degree of Control	HbA1c	MBG
Normal	< 5.7 %	140 or Below mg/dl
PRE DIABETIC	5.7-6.4 %	124-156 mg/dl
DIABETIC	>6.5%	158-188 mg/dl
Poor Control	> 8.0 %	>188 mg/dl

### BUN

BLOOD UREA NITROGEN

11.6 mg/dl

7 - 18 mg/dl

SERUM

**Dr. MAHADEVA K C**

M.D.(Path) . KMC reg. no.17647  
Pathologist



# Bangalore Diagnostics & Multi-Speciality Centre



NABL Accreditation Certificate Number : MC - 5539

# 198, 12th Main, 3rd Block, (Above Namma MTR, Next to SBI), Rajajinagar, Bangalore- 560 010.

Ph : 080-23505407, 9448079978 e-mail : bangalore.d.s@gmail.com

Name : **Mr. BABU (G-10200)**

REG/LAB NO. : 24020126 / 2952

AGE/SEX : 56 Yrs / Male

DATE OF COLLECTION : 10-02-2024 at 12:55 PM

REFERRED BY : **Dr. BANK OF BARODA**

DATE OF DISPATCH : 10-02-2024 at 01:42 PM



TEST PARAMETER	RESULT	REFERENCE RANGE	SPECIMEN
<b><u>LIPID PROFILE TEST (LPT)</u></b>			
TOTAL CHOLESTROL <small>CHOLESTEROL OXIDASE/PEROXIDASE METHOD</small>	150.1 mg/dl	DESIRABLE : $\leq$ 200 mg/dL BORDERLINE HIGH RISK : 200 - 240 mg/dL HIGH RISK : $>$ 240 mg/dL	SERUM
SERUM TRIGLYCERIDES <small>GLYCEROL PHOSPHATEOXIDASE/PEROXIDASE METHOD</small>	135.9 mg/dl	Desirable : $<$ 200 mg/dL Borderline high risk : 200 - 400 mg/dL Elevated : $>$ 400 mg/dL	SERUM
HDL CHOLESTEROL - DIRECT	44.7 mg/dl	35 - 55 mg/dl	SERUM
LDL CHOLESTEROL - DIRECT <small>CALCULATION</small>	78.2 mg/dl	up to 150 mg/dl	SERUM
VLDL CHOLESTEROL <small>CALCULATION</small>	27.2 mg/dl	0 - 60 mg/dl	SERUM
TC/HDL <small>CALCULATION</small>	3.4		SERUM
<b><u>LIVER FUNCTION TEST (LFT)</u></b>			
TOTAL BILIRUBIN <small>DIAZOTIZED SULFANILIC METHOD</small>	1.18 mg/dl	0 - 1 mg/dl	SERUM
DIRECT BILIRUBIN <small>DIAZOTIZED SULFANILIC METHOD</small>	0.19 mg/dl	0 - 0.25 mg/dl	SERUM
INDIRECT BILIRUBIN <small>CALCULATION</small>	0.99 mg/dl	0 - 0.75 mg/dl	SERUM
TOTAL PROTEIN <small>BILURET METHOD</small>	6.6 g/dl	6 - 8.5 g/dl	SERUM
SERUM ALBUMIN <small>BROMOCRESOL GREEN</small>	4.6 g/dl	3.5 - 5.2 g/dl	SERUM
SERUM GLOBULIN <small>CALCULATION</small>	2 g/dL	2.3 - 3.5 g/dL	SERUM
A/G RATIO <small>Calculated</small>	2.3	1 - 1.5	SERUM
ASPARATE AMINOTRANSFERASE (SGOT/AST) <small>IFCC</small>	12.0 U/L	up to 40 U/L	SERUM
ALANINE AMINOTRANSFERASE (SGPT/ALT) <small>IFCC</small>	28.9 U/L	up to 40 U/L	SERUM
ALKALINE PHOSPHATASE <small>IFCC</small>	80.5 IU/L	40 - 129 IU/L	SERUM
GGT	27.9 U/L	11 - 43 U/L	SERUM
<b><u>SERUM CREATININE</u></b>			
SERUM CREATININE <small>JAFFE'S METHOD</small>	0.90 mg/dL	0.7 - 1.4 mg/dL	SERUM

**Dr. MAHADEVA K C**  
M.D.(Path) - KMC reg. no.17647  
Pathologist



# Bangalore Diagnostics & Multi-Speciality Centre



NABL Accreditation Certificate Number : MC - 5539

# 198, 12th Main, 3rd Block, (Above Namma MTR, Next to SBI), Rajajinagar, Bangalore- 560 010.

Ph. : 080-23505407, 9448079978 e-mail : bangalore.d.s@gmail.com

Name : **Mr. BABU (C-10200)**

REG/LAB NO. : 24020126 / 2952

AGE/SEX : 56 Yrs / Male

DATE OF COLLECTION : 10-02-2024 at 12:55 PM

REFERRED BY : **Dr. BANK OF BARODA**

DATE OF DISPATCH : 10-02-2024 at 01:42 PM



TEST PARAMETER	RESULT	REFERENCE RANGE	SPECIMEN
<b>SERUM ELECTROLYTES</b>			
S.SODIUM <small>DIRECT ISE METHOD</small>	137.9 mmol/L	135 - 155 mmol/L	
S.POTASSIUM(K <sup>+</sup> ) <small>DIRECT ISE METHOD</small>	4.34 mmol/L	3.5 - 5.5 mmol/L	
S. CHLORIDE <small>DIRECT ISE METHOD</small>	98.0 mmol/L	98 - 108 mmol/L	
<b>SERUM URIC ACID</b>			
SERUM URIC ACID <small>URICASE/PEROXIDASE METHOD.</small>	4.07 mg/dL	3.5 - 7.2 mg/dL	SERUM
<b>COMPLETE URINE ANALYSIS</b>			
<b>PHYSICAL CHARACTERS</b>			
COLOUR	YELLOW		
CLARITY/TURBIDITY	CLEAR		
SPECIFIC GRAVITY	1.019		
<b>CHEMICAL CONSTITUENTS</b>			
PROTEIN	NIL		
GLUCOSE	NIL		
BILE SALTS	ABSENT		
BILE PIGMENTS	ABSENT		
<b>MICROSCOPY</b>			
PUS CELLS	OCC		
EPITHELIAL CELLS	1 - 2 /hpf		
RBCs	ABSENT /hpf		
CASTS	NIL		
CRYSTALS	NIL		
FASTING URINE SUGAR	NIL		
POST PRANDIAL URINE SUGAR (PPUS)	TRACE		

**Dr. MAHADEVA K C**

M.D.(Path) . KMC reg. no.17647  
Pathologist



# Bangalore Diagnostics & Multi-Speciality Centre



NABL Accreditation Certificate Number : MC - 5539

# 198, 12th Main, 3rd Block, (Above Namma MTR, Next to SBI), Rajajinagar, Bangalore- 560 010.

Ph. : 080-23505407, 9448079978 e-mail : bangalore.d.s@gmail.com

**NAME** : BABU M (56Y/M)  
**REF. BY** : BDL  
**TEST ASKED** : PSA, T3-T4-U5TSH

**SAMPLE COLLECTED AT :**  
(5600101744), BANGLORE DIAGNOSTIC AND  
MULTISPECIALITY CENTRE, 198 3RD BLOCK 12TH  
MAIN RAJAJINAGAR BANGLORE, 560010

TEST NAME	TECHNOLOGY	VALUE	UNITS
PROSTATE SPECIFIC ANTIGEN (PSA)	C.L.I.A	1.12	ng/mL

Normal : < 4.00 ng/ml  
Border line : 4.01 to 10.00 ng/ml

**Clinical Significance:**

Elevated levels of PSA are associated with prostate cancer, but may also be seen with prostatitis (Inflammation of the prostate) and benign prostatic hyperplasia (BPH). PSA test done along with free PSA provides additional information. Studies have suggested that the percentage of free PSA in total PSA is lower in patients with prostate cancer than those with benign prostate hyperplasia.

**Specification:**

Precision: Intra assay (%CV): 4.38%, Inter assay (%CV): 4.67%; Sensitivity: 0.01 ng/ml

**Kit validation references:**

Wang MC, Valenzuela LA, Murphy GP, and Chu TM. Purification of a human prostate-specific antigen. Invest. Urol. 1979; 17: 159

**Please correlate with clinical conditions.**

**Method:-** TWO SITE SANDWICH IMMUNOASSAY

~~~ End of report ~~~

|                                  |                     |                           |                            |
|----------------------------------|---------------------|---------------------------|----------------------------|
| <b>Sample Collected on (SCT)</b> | : 10 Jan 2024 10:00 |                           |                            |
| <b>Sample Received on (SRT)</b>  | : 10 Jan 2024 12:55 |                           |                            |
| <b>Report Released on (RRT)</b>  | : 10 Jan 2024 15:04 |                           |                            |
| <b>Sample Type</b>               | : SERUM             |                           |                            |
| <b>Labcode</b>                   | : 1002089636/BAN03  | Dr Syeda Sumaiya MD(Path) | Dr. Ashwin Mathew MD(Path) |
| <b>Barcode</b>                   | : CB800142          |                           |                            |



# Bangalore Diagnostics & Multi-Speciality Centre

NABL Accreditation Certificate Number : MC - 5539

# 198, 12th Main, 3rd Block, (Above Namma MTR, Next to SBI), Rajajinagar, Bangalore- 560 010.

Ph. : 080-23505407, 9448079978 e-mail : bangalore.d.s@gmail.com



**NAME** : BABU M (56Y/M)  
**REF. BY** : BDL  
**TEST ASKED** : PSA, T3-T4-USTSH

**SAMPLE COLLECTED AT :**  
(5600101744), BANGLORE DIAGNOSTIC AND  
MULTISPECIALITY CENTRE, 198 3RD BLOCK  
12TH MAIN RAJAJINAGAR BANGLORE, 560010

| TEST NAME                   | TECHNOLOGY | VALUE | UNITS  | Bio. Ref. Interval. |
|-----------------------------|------------|-------|--------|---------------------|
| TOTAL TRIIODOTHYRONINE (T3) | E.C.L.I.A  | 145   | ng/dL  | 80-200              |
| TOTAL THYROXINE (T4)        | E.C.L.I.A  | 8.68  | µg/dL  | 4.8-12.7            |
| TSH - ULTRASENSITIVE        | E.C.L.I.A  | 2.67  | µIU/mL | 0.54-5.30           |

**The Biological Reference Ranges is specific to the age group. Kindly correlate clinically.**

**Method :**

T3,T4 - Fully Automated Electrochemiluminescence Competitive Immunoassay  
USTSH - Fully Automated Electrochemiluminescence Sandwich Immunoassay

Pregnancy reference ranges for TSH/USTSH :

Trimester || T3 (ng/dl) || T4 (µg/dl) || TSH/USTSH (µIU/ml)

1st || 83.9-196.6 || 4.4-11.5 || 0.1-2.5

2nd || 86.1-217.4 || 4.9-12.2 || 0.2-3.0

3rd || 79.9-186 || 5.1-13.2 || 0.3-3.5

References :

1. Carol Devilla, C I Parhon. First Trimester Pregnancy ranges for Serum TSH and Thyroid Tumor reclassified as Benign. Acta Endocrinol. 2016; 12(2) : 242 - 243
2. Kulhari K, Negi R, Kalra DK et al. Establishing Trimester specific Reference ranges for thyroid hormones in Indian women with normal pregnancy : New light through old window. Indian Journal of Contemporary medical research. 2019; 6(4)

**Disclaimer :** Results should always be interpreted using the reference range provided by the laboratory that performed the test. Different laboratories do tests using different technologies, methods and using different reagents which may cause difference. In reference ranges and hence it is recommended to interpret result with assay specific reference ranges provided in the reports. To diagnose and monitor therapy doses, it is recommended to get tested every time at the same Laboratory.

--- End of report ---

**Sample Collected on (SCT)** : 10 Feb 2024 10:00

**Sample Received on (SRT)** : 10 Feb 2024 12:55

**Report Released on (RRT)** : 10 Feb 2024 15:04

**Sample Type** : SERUM

**Labcode** : 1002089636/BAN03

**Barcode** : CB800142

Dr Syeda Sumaiya MD(Path)

Dr. Ashwin Mathew MD(Path)

Page : 2 of 2



10mm/mV 0.15-35Hz

02-10-2024 11:26:03

BPL



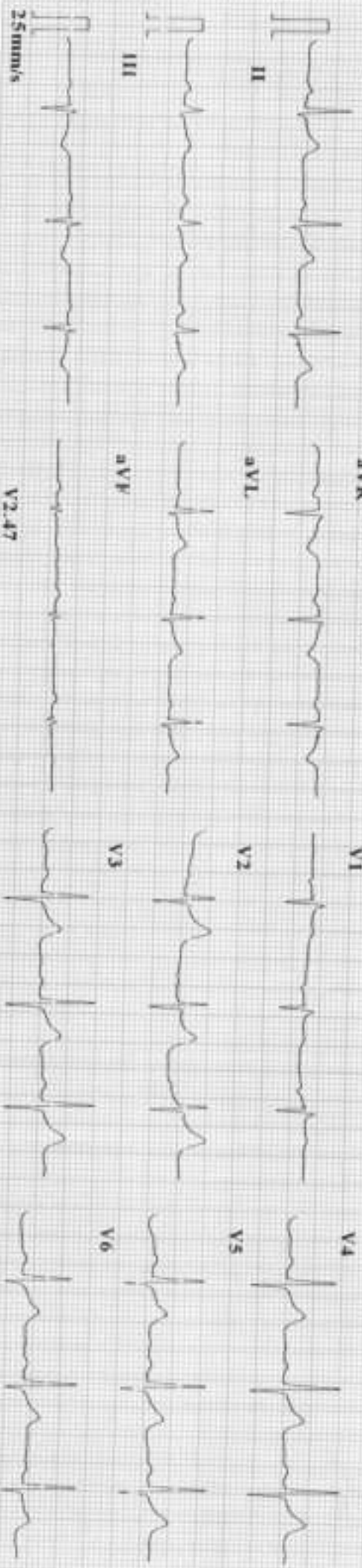

CARDIAC

ID : 240210-1126  
 Name : Babu, N.  
 Age : 56 yr  
 Sex : Male  
 BP :  
 Height : cm  
 Weight : kg  
 HR : 81 bpm  
 P Dur : 105 ms  
 PR Int : 166 ms  
 QRS Dur : 80 ms  
 QT/QTc Int : 344/399 ms  
 P/QRS/T axis : 51/3/8 °  
 RV5/SV1 amp : 0.987/0.464 mV  
 RV6/SV1 amp : 1.451 mV  
 RV6/SV2 amp : 0.912/0.511 mV

Minnesota Code: 9-4-1(V3)

Dr. ASHOK  
MD (Internal Medicine)  
Reg. No.: 13444

Diagnosis Information:  
800: Sinus Rhythm  
\*\*\*\*Normal ECG\*\*\*\*

Report Confirmed by:





SUMMARY REPORT

|                                |                |
|--------------------------------|----------------|
| NAME ::                        | Mr. Babu M     |
| EMPLOYEE ID::                  |                |
| REF.BY::                       | Bank of Baroda |
| AGE::                          | 56 Yrs         |
| GENDER::                       | Male           |
| DATE::                         | 10/02/2024     |
| HEIGHT (in cms)::              | 162            |
| WEIGHT (in kgs)::              | 78             |
| BMI::                          | 29.7           |
| WAIST CIRCUMFERENCE (in cms):: | 91             |
| HIP CIRCUMFERENCE (in cms)::   | 97             |
| WAIST TO HIP RATIO::           | 0.93:1.0       |
| BLOOD PRESSURE (mm hg)::       | 124/80         |

client is healthy & physically fit

Vision Test:

Distant vision

R 6/36  
L 6/36

with glass  
color vision

B/E 6/6  
→ B/E normal  
N/36

Near vision

← N/36

with glass

B/E N/6

Healthy  
Dr. MAHADEVA. K.C.  
M.D., (Path)  
KMC. No.: 17647



# Bangalore Diagnostics & Multi-Speciality Centre

NABL Accreditation Certificate Number : MC - 5539

# 198, 12th Main, 3rd Block, (Above Namma MTR, Next to SBI), Rajajinagar, Bangalore- 560 010.

Ph. : 080-23505407, 9448079978 e-mail : bangalore.d.s@gmail.com



## Abdomino Pelvic Ultrasonography Scan Report

|        |             |                               |
|--------|-------------|-------------------------------|
| Name   | Mr. Babu .M | Date: 10-02-2024              |
| Age    | 56 Years    |                               |
| Gender | Male        | Referred By<br>Bank of Baroda |

**Liver** is normal in size, shape and increased echotexture.No focal alteration is evident.Intrahepatic biliary radicles, Common bile duct, Main Portal Vein and Hepatic Venous channels appeared normal.

**Gall bladder** is well distended. Normal in wall thickness, intraluminal contents appeared clear.No evidence of pericholecystic fluid collections.

**Pancreas** Head, Neck, Body and Tail is normal in size, contour and echotexture.Pancreatic duct appears normal.

**Spleen** appears normal in size, shape and echotexture.No evidence of Space Occupying Lesion.

|              | Bipolar Length | Cortical Thickness |
|--------------|----------------|--------------------|
| Right Kidney | 10.6 cm        | 1.9 cm             |
| Left Kidney  | 10.5 cm        | 2.0 cm             |

Both kidneys appear normal in size, shape and echotexture.Cortex, Medulla & Collecting system appears normal.Cortico-Medullary differentiation is preserved.No Calculus ; No Hydronephrosis.

**Ureters** appear normal, no dilatation seen on both sides.

**Urinary bladder** normal in distension and contour.  
Contents appeared clear.Wall thickness and mucosa appears normal.  
Both Vesico-Ureteric Junctions appeared normal ,**Post void = Nil.**

**Prostate** Measures 3.4 x 3.7 x 3.6 cmin size, Normal shape and echotexture.

Visualized abdominal Aorta appears normal .Rest of the retroperitoneum is obscured by overlying bowel gas.Both Iliac fossa no obvious free fluid collection or bowel mass is evident. No evidence of thickened bowel loops.

### IMPRESSION:

- > **Fatty Liver Grade I.**
- > **Otherwise Normal Sonologic Study .**





# Bangalore Diagnostics & Multi-Speciality Centre

NABL Accreditation Certificate Number : MC - 5539

# 198, 12th Main, 3rd Block, (Above Namma MTR, Next to SBI), Rajajinagar, Bangalore- 560 010.

Ph. : 080-23505407, 9448079978 e-mail : bangalore.d.s@gmail.com



## Echocardiography Report

|              |                |        |                |
|--------------|----------------|--------|----------------|
| Patient Name | Mr. Babu M     | Age    | 56 Years       |
|              |                | Gender | Male           |
| Referred By. | Bank of Baroda | Date   | 11 / 02 / 2024 |

### M-Mode Study:

LA : 35 mm

AO : 26 mm

RVID : 22 mm

LVIDD : 45 mm

LVIDS : 30 mm

IVSD : 12 mm

LVPWD: 12 mm

FS : 34%

EF : 63%

LV Mass: 205 gm

### Doppler Study:

MV : E.0.82 A 0.96 m/sec

AV : 1.29 m/sec

TV : 0.41 m/sec

PV : 0.62 m/sec

MR : Trivial

AR : Nil

TR : Trivial

PR : Nil

### Impression :

- Mild Concentric LVH.
- Normal Chamber Dimensions
- No RWMA
- Normal LV Systolic Function; LVEF 63%
- LV Diastolic Dysfunction Grade I.
- Normal Valves.
- Trivial MR and TR, PASP 24 mmHg; Normal PAH.
- No Thrombus / PE.



Dr. Consultant Cardiologist



# Bangalore Diagnostics & Multi-Speciality Centre

NABL Accreditation Certificate Number : MC - 5539

# 198, 12th Main, 3rd Block, (Above Namma MTR, Next to SBI), Rajajinagar, Bangalore- 560 010.

Ph. : 080-23505407, 9448079978 e-mail : bangalore.d.s@gmail.com



## Echocardiography Report

|              |                  |        |                |
|--------------|------------------|--------|----------------|
| Patient Name | Mrs.Bharati Babu | Age    | 45 Years       |
|              |                  | Gender | Female         |
| Referred By. | Bank of Baroda   | Date   | 10 / 02 / 2024 |

### M-Mode Study:

LA : 33 mm

AO : 24 mm

RVID : 20 mm

LVIDD : 39 mm

LVIDS : 27 mm

IVSD : 10 mm

LVPWD: 11 mm

FS : 32%

EF : 61%

LV Mass: 157 gm

### Doppler Study:

MV : E.1.09 A 0.67 m/sec

AV : 1.28 m/sec

TV : 0.41 m/sec

PV : 0.72 m/sec

MR : Trivial

AR : Nil

TR : Trivial

PR : Nil

### Impression :

- Normal Chamber Dimensions
- No RWMA
- Normal LV Systolic Function; LVEF 61%
- Normal Valves.
- Trivial MR and TR, PASP 21 mmHg; Normal PAH.
- No Thrombus / PE.



Dr.  
Consultant Cardiologist



# Bangalore Diagnostics & Multi-Speciality Centre

NABL Accreditation Certificate Number : MC - 5539

# 198, 12th Main, 3rd Block, (Above Namma MTR, Next to SBI), Rajajinagar, Bangalore- 560 010.

Ph. : 080-23505407, 9448079978 e-mail : bangalore.d.s@gmail.com



## Abdomino Pelvic Ultrasonography Scan Report

|        |                    |                  |
|--------|--------------------|------------------|
| Name   | Mrs. Bharathi Babu | Date: 10-02-2024 |
| AGE    | 45 years           |                  |
| Gender | Female             | Ref by           |

**Liver** is normal in size, shape and increased echotexture.No focal alteration in echotexture is evident.Intrahepatic biliary radicles,Common bile duct, Main Portal Vein and Hepatic Venous channels appeared normal.

**Gall bladder** is well distended. Normal in wall thickness, intraluminal contents appeared clear. No evidence of pericholecystic fluid collections.

**Pancreas** Head, Neck, Body and Tail is normal in size, contour and echotexture.Pancreatic duct appears normal.

**Spleen** appears normal in size, shape and echotexture.No evidence of Space Occupying Lesion.

|              | BIPOLAR LENGTH | CORTICAL THICKNESS |
|--------------|----------------|--------------------|
| RIGHT KIDNEY | 9.7 cm         | 1.5 cm             |
| LEFT KIDNEY  | 9.9 cm         | 1.8 cm             |

Both kidneys appear normal in size, shape and echotexture.Cortex, Medulla & Collecting system appears normal.Cortico-Medullary differentiation is preserved.There is no evidence of Calculi / hydronephrosis. Ureters appear normal, no dilatation seen on both sides.

**Urinary bladder** normal in distension and contour.Contents appeared clear. Wall thickness and mucosa appears normal.Both Vesico-Ureteric Junctions appeared normal. Post void = Nil.

**Uterus** Anteverted and measures 7.8 x 3.3 x 3.9 cm.Normal in size, shape and echotexture Endometrial and Myometrial echotexture appear normal Endometrial thickness measures 3 mm. No free fluid seen in POD.

Both ovaries are not visualized in adenexa. Both adenexa appear normal. Visualized abdominal Aorta appears normal .Rest of the retroperitoneum is obscured by overlying bowel gas.Both Iliac fossa no free fluid collection is evident.

### IMPRESSION:

- > Fatty Liver Grade I.
- > Otherwise Normal Study.

Dr.Mohan Kumar

Radiologist





# Bangalore Diagnostics & Multi-Speciality Centre

NABL Accreditation Certificate Number : MC - 5539

# 198, 12th Main, 3rd Block, (Above Namma MTR, Next to SBI), Rajajinagar, Bangalore- 560 010.

Ph. : 080-23505407, 9448079978 e-mail : bangalore.d.s@gmail.com



|                     |                  |                   |                   |
|---------------------|------------------|-------------------|-------------------|
| <i>Patient Name</i> | <i>MR.BABU M</i> | <i>Patient Id</i> |                   |
| <i>Age/DOB</i>      | <i>56YEARS</i>   | <i>Gender</i>     | <i>M</i>          |
| <i>Ref.Doctor</i>   | <i>BOB</i>       | <i>Date</i>       | <i>10/02/2024</i> |

## X-RAY CHEST PA VIEW

### OBSERVATION:

*Both hila are normal.*

*Cardiophrenic and costophrenic angles are normal.*

*The trachea is central.*

*The mediastinal and cardiac silhouette are normal.*

*Cardiothoracic ratio is normal.*

*Bones of the thoracic cage are normal.*

*Soft tissues of the chest wall are normal.*

### IMPRESSION:

### NORMAL STUDY

*Dr. Vijay Kumar*  
MBBS, MDRD  
Consultant Radiologist



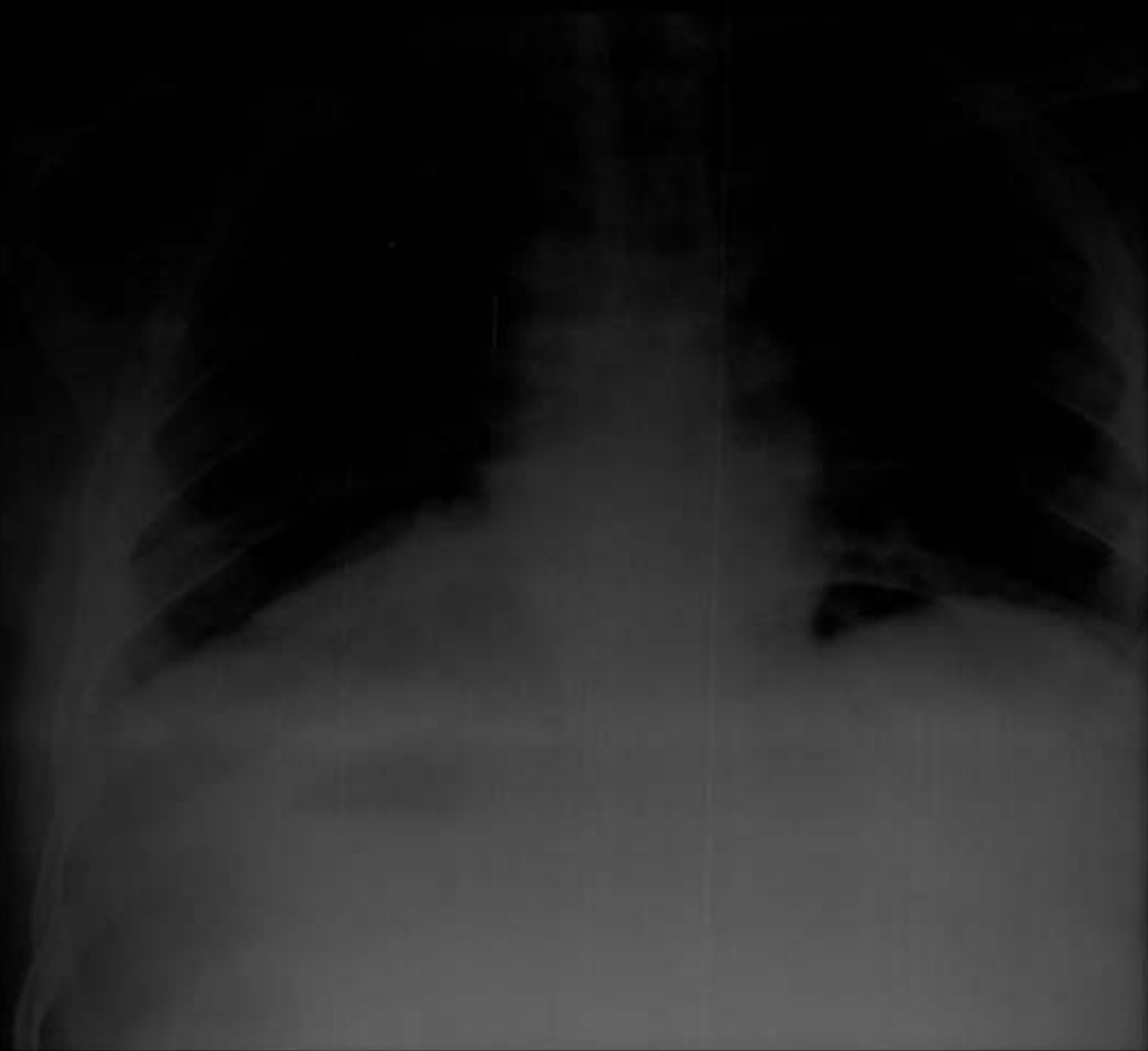

HOWELL PHOTOGRAPHY CO. NEW YORK, N.Y.  
MILK BARN ONLY. IN. 10/15/53