

If the examinee is suffering from an acute life threatening situation, you may be obliged to disclose the result of the medical examination to the examinee.

1. Name of the examinee	:	Mr./Mrs./Ms. <i>Siyad Ebrahim</i>
2. Mark of Identification	:	(Mole/Scar/any other (specify location)):
3. Age/Date of Birth	:	<i>18/01/1993</i> Gender: <i>M</i> F/M
4. Photo ID Checked	:	(Passport/Election Card/PAN Card/Driving Licence/Company ID)

PHYSICAL DETAILS:

a. Height <i>182</i> (cms)	b. Weight <i>91</i> (Kgs)	c. Girth of Abdomen <i>90</i> (cms)
d. Pulse Rate <i>91</i> (/Min)	e. Blood Pressure: <i>120/80</i>	Systolic <i>120</i> Diastolic <i>80</i>
	1 st Reading	<i>120</i> <i>80</i>
	2 nd Reading	<i>120</i> <i>80</i>

FAMILY HISTORY:

Relation	Age if Living	Health Status	If deceased, age at the time and cause
Father	<i>70</i>	<i>OK</i>	
Mother	<i>67</i>	<i>OK</i>	
Brother(s)			
Sister(s)	<i>36</i>	<i>OK</i>	

HABITS & ADDICTIONS: Does the examinee consume any of the following?

Tobacco in any form	Sedative	Alcohol
<i>No</i>	<i>No</i>	<i>No</i>

PERSONAL HISTORY

- a. Are you presently in good health and entirely free from any mental or Physical impairment or deformity. If No, please attach details. **Y/N**
- b. Have you undergone/been advised any surgical procedure? - *Tonsillectomy* **Y/N**
- c. During the last 5 years have you been medically examined, received any advice or treatment or admitted to any hospital? **Y/N**
- d. Have you lost or gained weight in past 12 months? *Almost 5 kg gained* **Y/N**

Have you ever suffered from any of the following?

- Psychological Disorders or any kind of disorders of the Nervous System? **Y/N** ✓
- Any disorders of Respiratory system? **Y/N** ✓
- Any Cardiac or Circulatory Disorders? **Y/N** ✓
- Enlarged glands or any form of Cancer/Tumour? **Y/N** ✓
- Any Musculoskeletal disorder? **Y/N** ✓
- Any disorder of Gastrointestinal System? **Y/N** ✓
- Unexplained recurrent or persistent fever, and/or weight loss **Y/N** ✓
- Have you been tested for HIV/HBsAg / HCV before? If yes attach reports **Y/N** ✓
- Are you presently taking medication of any kind? **Y/N** ✓

• Any disorders of Urinary System?

Y/N ✓

• Any disorder of the Eyes, Ears, Nose, Throat or Mouth & Skin

Y/N

FOR FEMALE CANDIDATES ONLY

a. Is there any history of diseases of breast/genital organs?

Y/N

d. Do you have any history of miscarriage/abortion or MTP

Y/N

b. Is there any history of abnormal PAP Smear/Mammogram/USG of Pelvis or any other tests? (If yes attach reports)

Y/N

e. For Parous Women, were there any complication during pregnancy such as gestational diabetes, hypertension etc

Y/N

c. Do you suspect any disease of Uterus, Cervix or Ovaries?

Y/N

f. Are you now pregnant? If yes, how many months?

Y/N

CONFIDENTIAL COMMENTS FROM MEDICAL EXAMINER

➤ Was the examinee co-operative?

Y/N

➤ Is there anything about the examinee's health, lifestyle that might affect him/her in the near future with regard to his/her job?

Y/N

➤ Are there any points on which you suggest further information be obtained?

Y/N

➤ Based on your clinical impression, please provide your suggestions and recommendations below;

for II Fatty liver - routine follow up & lifestyle modifications advised

➤ Do you think he/she is MEDICALLY FIT or UNFIT for employment.

FIT

MEDICAL EXAMINER'S DECLARATION

I hereby confirm that I have examined the above individual after verification of his/her identity and the findings stated above are true and correct to the best of my knowledge.

Name & Signature of the Medical Examiner

Dr Austin Varghees

Seal of Medical Examiner

**Dr. Austin Varghees
MBBS
TCMC Reg. No:77017**



Name & Seal of DDRC SRL Branch



Date & Time

DDRC agilus Pathlabs Limited.

Corp. Office : Express House, Second Floor, Opp. Pothys Silks, Banerjee Road, Kaloor -682017

Contact :- 93334 93334, Web :- www.ddrcagilus.com Email :- info.ddrc@agilus.in

Name: SIYAD EBRAHIM
 Age/Sex: 31 yrs/M
 Accession No: 4036XA004850

Report Date: 27.01.2024
 Ref.by: Mediwheel

USG ABDOMEN & PELVIS

OBSERVATIONS:

- Liver:** Enlarged in size (16.5 cm). Shows increased parenchymal echotexture. No focal parenchymal lesion noted. The biliary radicals appear normal. Portal vein is normal.
- Gall bladder:** Distended. No calculus seen. No e/o of any wall thickening / edema. No e/o any pericholecystic collection.
- CBD:** Not dilated.
- Spleen:** Normal in size and echotexture. No focal lesion.
- Pancreas:** Head and body appear normal. Tail obscured by bowel gas. No focal lesion. No calcification or duct dilatation noted.
- Kidneys:** Right kidney measures 11.5 x 4.9 cm.
 Normal in position & size. Cortical echogenicity is normal. There is good cortico-medullary differentiation. No calculus or mass lesion seen. No hydronephrosis.
 Left kidney measures 10.9 x 5.5 cm.
 Normal in position & size. Cortical echogenicity is normal. There is good cortico-medullary differentiation. No calculus or mass lesion seen. No hydronephrosis.
- Ureters:** Not dilated.
- Urinary Bladder:** Partially distended.
- Prostate:** Normal in size, volume 18 cc. Shows homogenous parenchymal echotexture. No evidence of any mass lesion.
- Others:** No free fluid in the peritoneal cavity.

IMPRESSION:

- **Hepatomegaly with grade II fatty infiltration.**



Dr. JACOB PAUL, MBBS, DMRD (DNB)
 Radiologist

Note: This is radiological opinion and not the final diagnosis. Ultrasound is limited by patient adiposity, bowel gas and correlate clinically and investigate further as needed.

Name
Birth Date
Gender

1
SIYAD
Other

Exam

Accession #
Exam Date
Description
Sonographer

270120

[2D] G41/108dB/FA10/P90/FS1 1

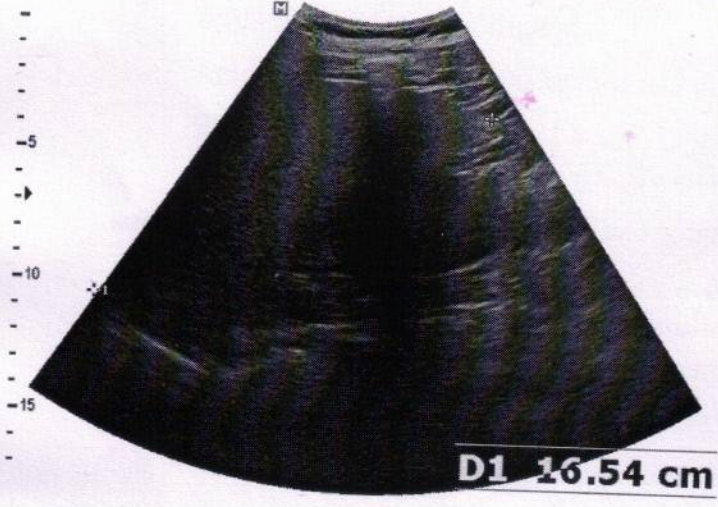

[2D] G30/108dB/FA10/P90/FS1 1

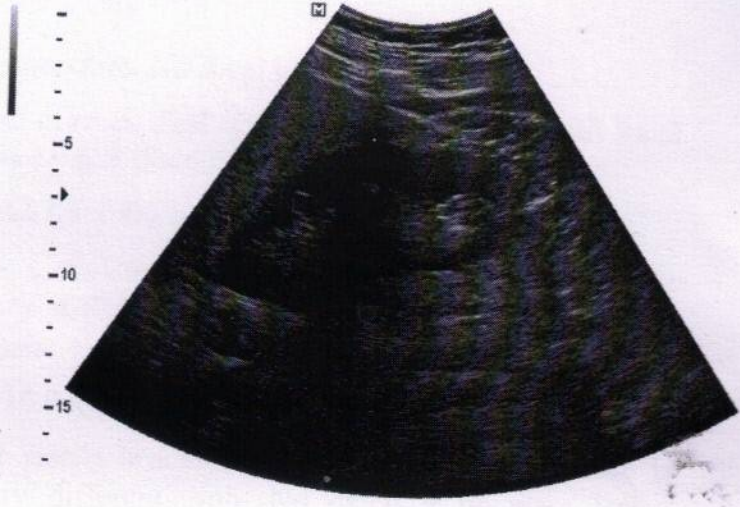

[2D] G30/108dB/FA10/P90/FS1 1

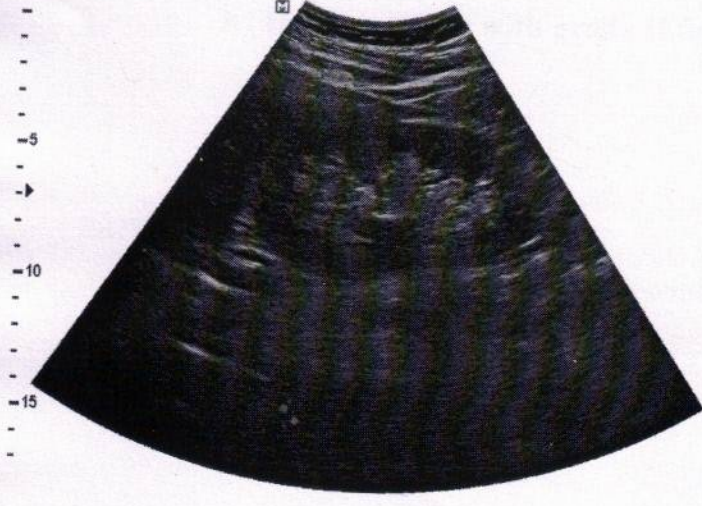

[2D] G40/108dB/FA10/P90/FS1 1

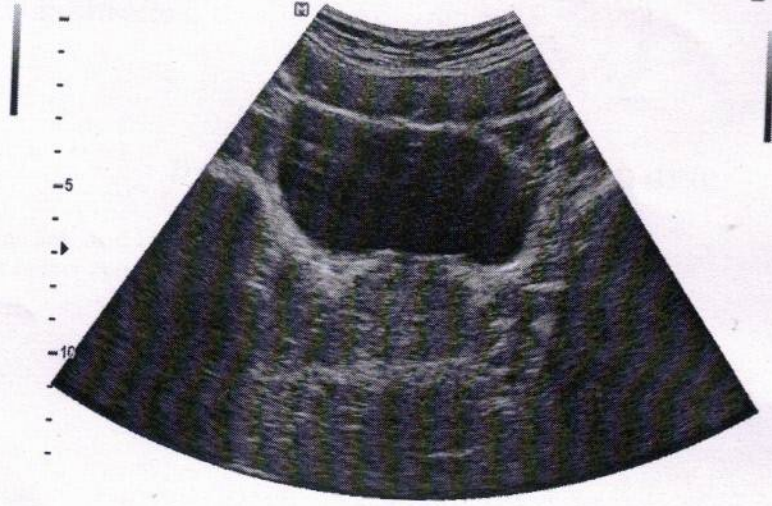

OPHTHALMOLOGY REPORT

ACCESSION NO: 4036XA0048050

This is to certify that I have examined

MR /MS SIYAD EBRAHIM.....Aged.....31/M.....and

His / her visual standard is as follows.

Acuity of Vision

For Far R6/6.....
 L6/6.....

For Near RN6.....
 LN6.....

Colour Vision ...NORMAL.....

DATE 27/01/2024



Anetha

OPTOMETRIST

R

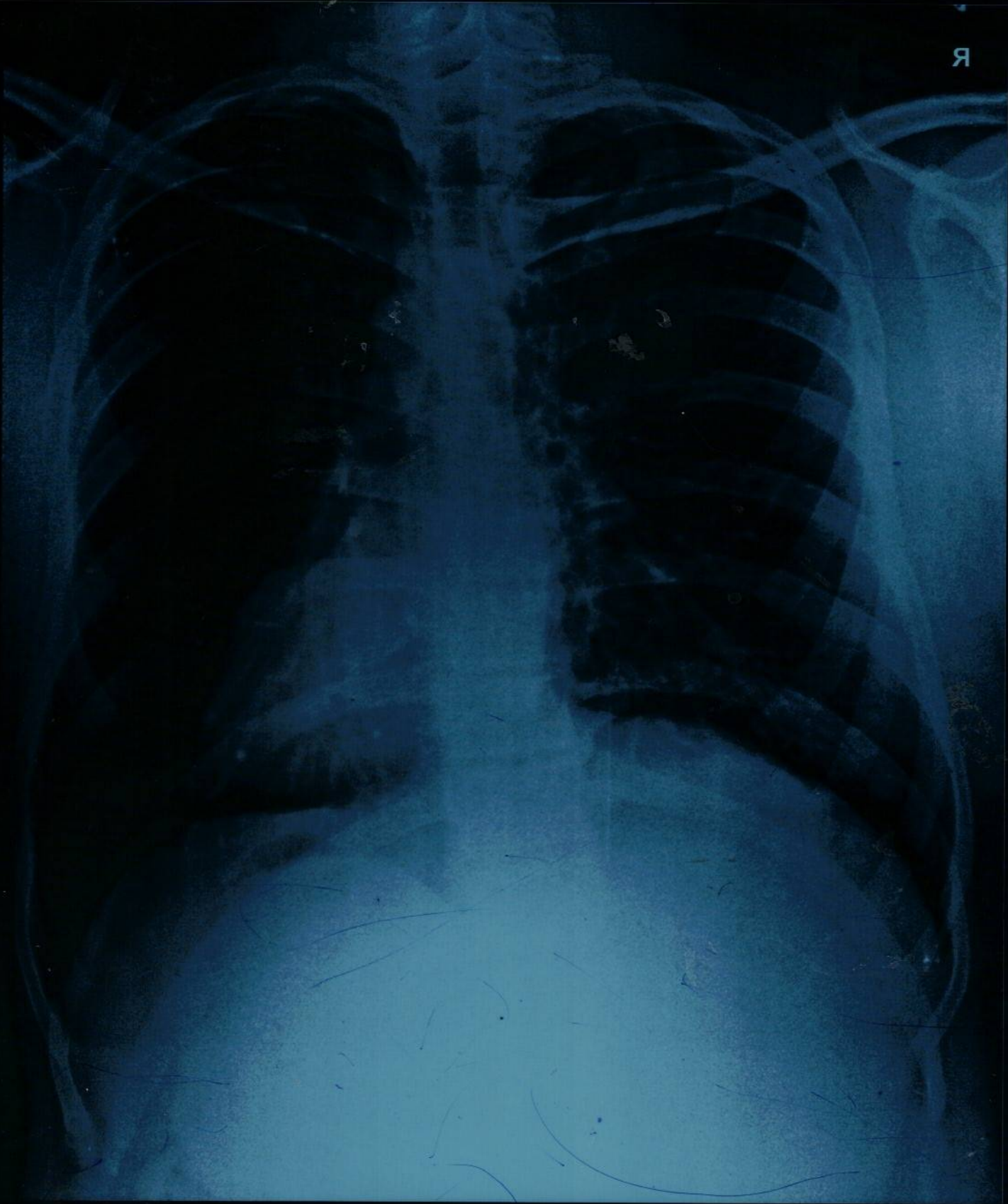

DR. C. AGILAS DIAGNOSTICS, GANDHI NAGAR, KOTTAYAM
SIYAD EBRAHIM 31Y 6015 M 25-01-2024 10:39 AM

X - RAY CHEST - PA

ACCESSION NO : 4036XA003123

NAME : SIYAD EBRAHIM

AGE : 31

SEX : MALE

DATE : 27/01/2024

COMPANY : MEDIWHEEL

EXPOSURE : GOOD

POSITIONING : CENTRAL

SOFT TISSUES : NORMAL

LUNG FIELDS : NORMAL

HEART SHADOW : NORMAL

CARDIOPHRENIC ANGLE : NO OBLITERATIONS

COSTOPHRENIC ANGLE : NO OBLITERATIONS

HILUM : NORMAL

OTHERS : NIL

OPINION : NORMAL CHEST X-RAY



Dr. Austin Varghees
Dr. Austin Varghees
MBBS
TCMC Reg. No:77017

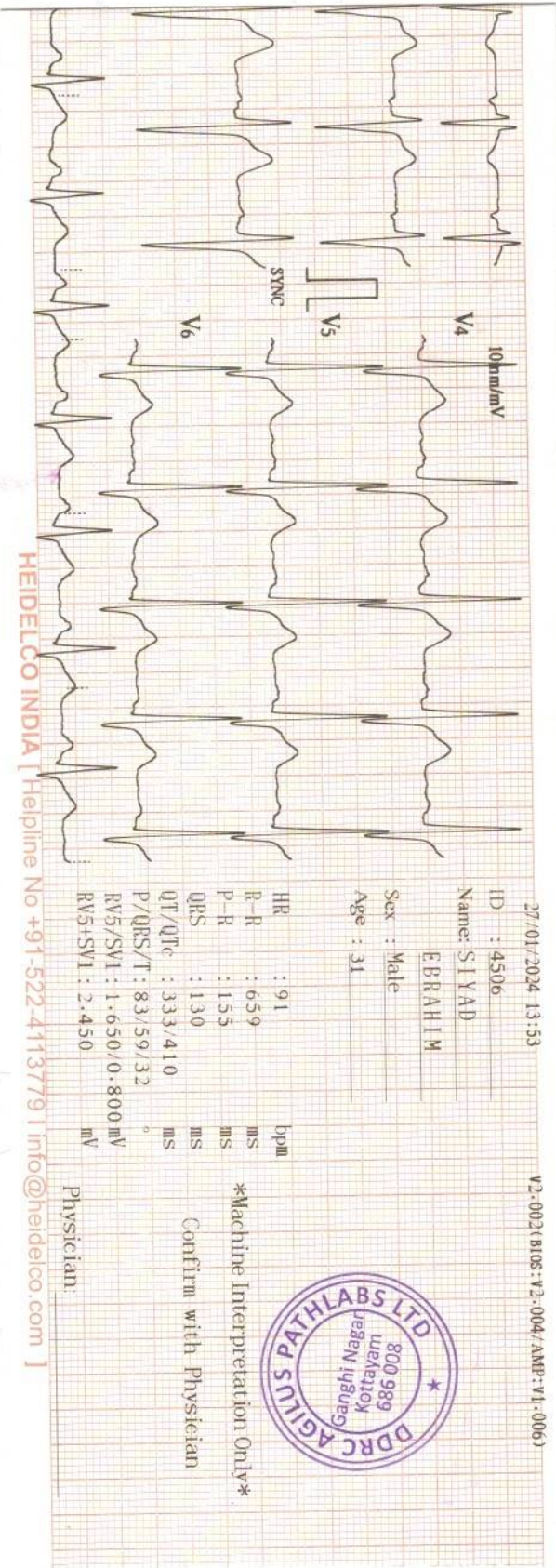

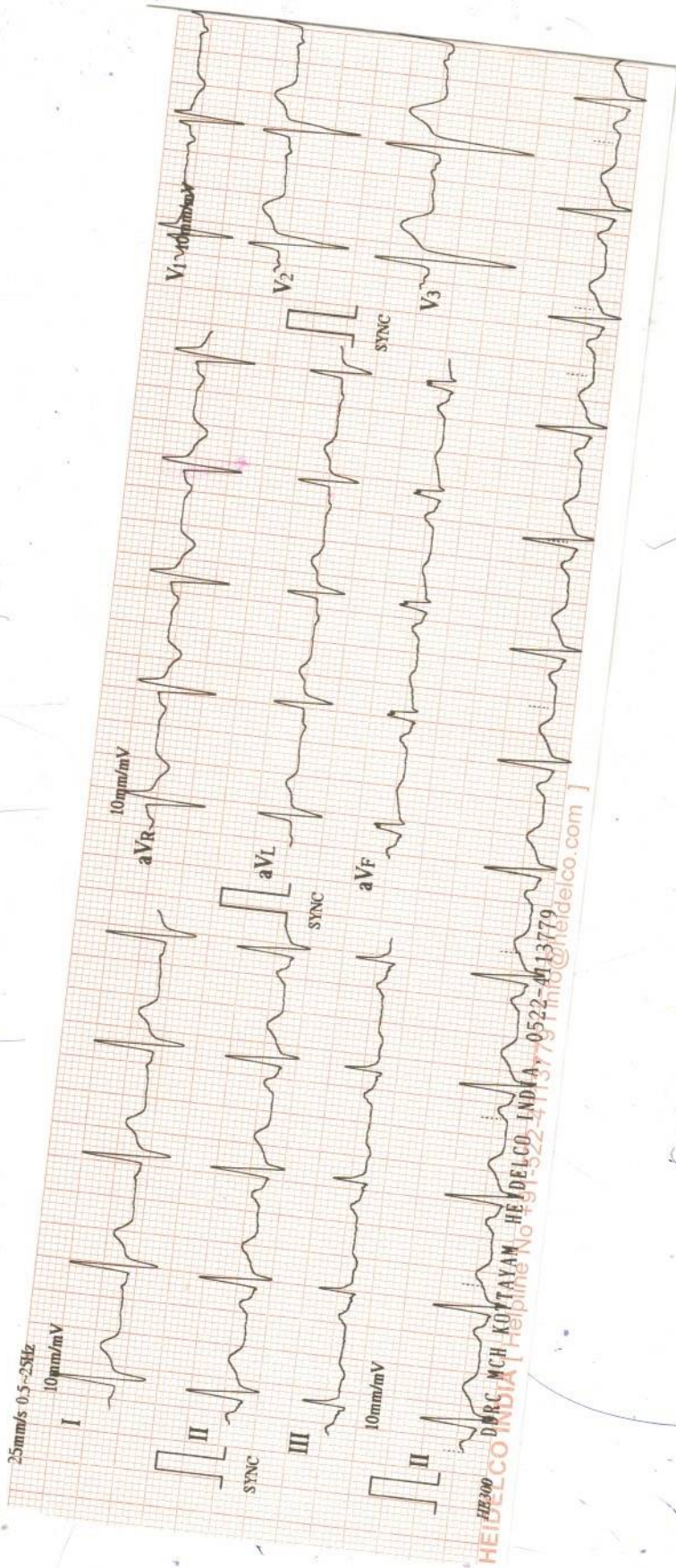

ECG REPORT

ACCESSION NO : 4036XA004850
NAME : SIYAD EBRAHIM
AGE : 31
SEX : MALE
DATE : 27/01/2024
COMPANY : MEDIWHEEL

RATE : 91BPM
RHYTHM : NORMAL SINUS RHYTHM
P. WAVE : NORMAL
P-R INTERVAL : 155 MS
Q,R,S,T. WAVES : NORMAL
AXIS : NORMAL
ARRHYTHMIAS : NIL
QT INTERVAL : 333 MS
OTHERS : NIL
OPINION : NORMAL ECG



Austin Varghees
Dr. Austin Varghees
MBBS
TCMC Reg. No: 77017

from
Sujad Ebrahim & Ansabha Noushad

To

DDRC agilus

Dear team,

Sub:- Confirmation on Reluctance of Stool test Req:

With reference to the captioned matter, myself Sujad Ebrahim and my wife Ansabha Noushad is not interested to undergo stool examination. This is for your kind information.

Sujad Ebrahim S. S.

~~Ansabha Noushad~~ Ansabha

