

భారత ప్రభుత్వం
Government of India

మండ్రేకారి మోహన్
Mandrekaari Mohan
 పుట్టిన తేదీ/DOB: 07/05/1990
 పురుషుడు/ MALE

Download Date: 14/09/2020

Issue Date: 08/03/2016

4307 5199 0878
VID : 9148 6672 2771 5757

నా ఆధార, నా గుర్తింపు

apkhaj

Bank of Baroda

नाम एम. मोहन
Name M.MOHAN
EC No. 174021

जारीकर्ता प्राधिकारी
Issuing Authority

होल्डर का हस्ताक्षर
Signature of Holder

Alka Patnaik

apkhaj

PHYSICAL EXAMINATION REPORT

Patient Name	Mr Mandrekaam Mohan	Sex/Age	M/34
Date	19/02/24	CID	240500.1258

History and Complaints

No clc.

EXAMINATION FINDINGS:

Height (cms):	180	Temp (0c):	Normal
Weight (kg):	83	Skin:	Normal
Blood Pressure	110/60	Nails:	Normal
Pulse	62b	Lymph Node:	NP
BMI	25.6		

Systems :

Cardiovascular:	S, S2 Loud, no murmur
Respiratory:	ABRS
Genitourinary:	Normal
GI System:	Normal
CNS:	Normal

Impression: Overweight 'Fatty Liver

Advice:

CHIEF COMPLAINTS:		
1)	Hypertension:	NO
2)	IHD	NO
3)	Arrhythmia	NO
4)	Diabetes Mellitus	NO
5)	Tuberculosis	NO
6)	Asthama	NO
7)	Pulmonary Disease	NO
8)	Thyroid/ Endocrine disorders	NO
9)	Nervous disorders	NO
10)	GI system	NO
11)	Genital urinary disorder	NO
12)	Rheumatic joint diseases or symptoms	NO
13)	Blood disease or disorder	NO
14)	Cancer/lump growth/cyst	NO
15)	Congenital disease	NO
16)	Surgeries	NO
17)	Musculoskeletal System	NO

PERSONAL HISTORY:		
1)	Alcohol	Occasionally
2)	Smoking	NO
3)	Diet	NO
4)	Medication	NO

SUBURBAN DIAGNOSTIC (I) PVT LTD.
FLAT NO.101 ANAND SAGAR CHS
ABOVE RAJKAMAL SHOP
SECTOR - 17, VASHI,
NAVI MUMBAI - 400703


Dr. Alka Patnaik
M.B.B.S. C.G.O., Nagpur Reg. No.73367
Dip. Psysextherapy-U.K. Reg. No.OF395
PGDHM

Date:- 19/02/24

CID: 2405001258

Name:- Mr. Mandrekant Maham Sex / Age: m / 39

EYE CHECK UP

Chief complaints: *no*

Systemic Diseases: *nil*

Past history: *nil*

Unaided Vision: *no*

Aided Vision: *yes*

Refraction: *with glau.*

(Right Eye)

(Left Eye)

	Sph	Cyl	Axis	Vn	Sph	Cyl	Axis	Vn
Distance	<i>0</i>	<i>0</i>	<i>0</i>	<i>6/6</i>	<i>0</i>	<i>0</i>	<i>0</i>	<i>6/6</i>
Near	<i>0</i>	<i>0</i>	<i>0</i>	<i>no</i>	<i>0</i>	<i>0</i>	<i>0</i>	<i>no</i>

Colour Vision: *✓* Normal / Abnormal

Remark:

[Signature]
Dr. Ansa Patnaik
M.B.B.S. C.C.O., Nagpur Reg. No.73367
Dip. Psysextherapy-U.K. Reg. No.OF395
PGDHM

SUBURBAN DIAGNOSTIC (I) PVT LTD.
FLAT NO.101 ANAND SAGAR CHS
ABOVE RAJKAMAL SHOP
SECTOR - 17, VASHI,
NAVI MUMBAI - 400703

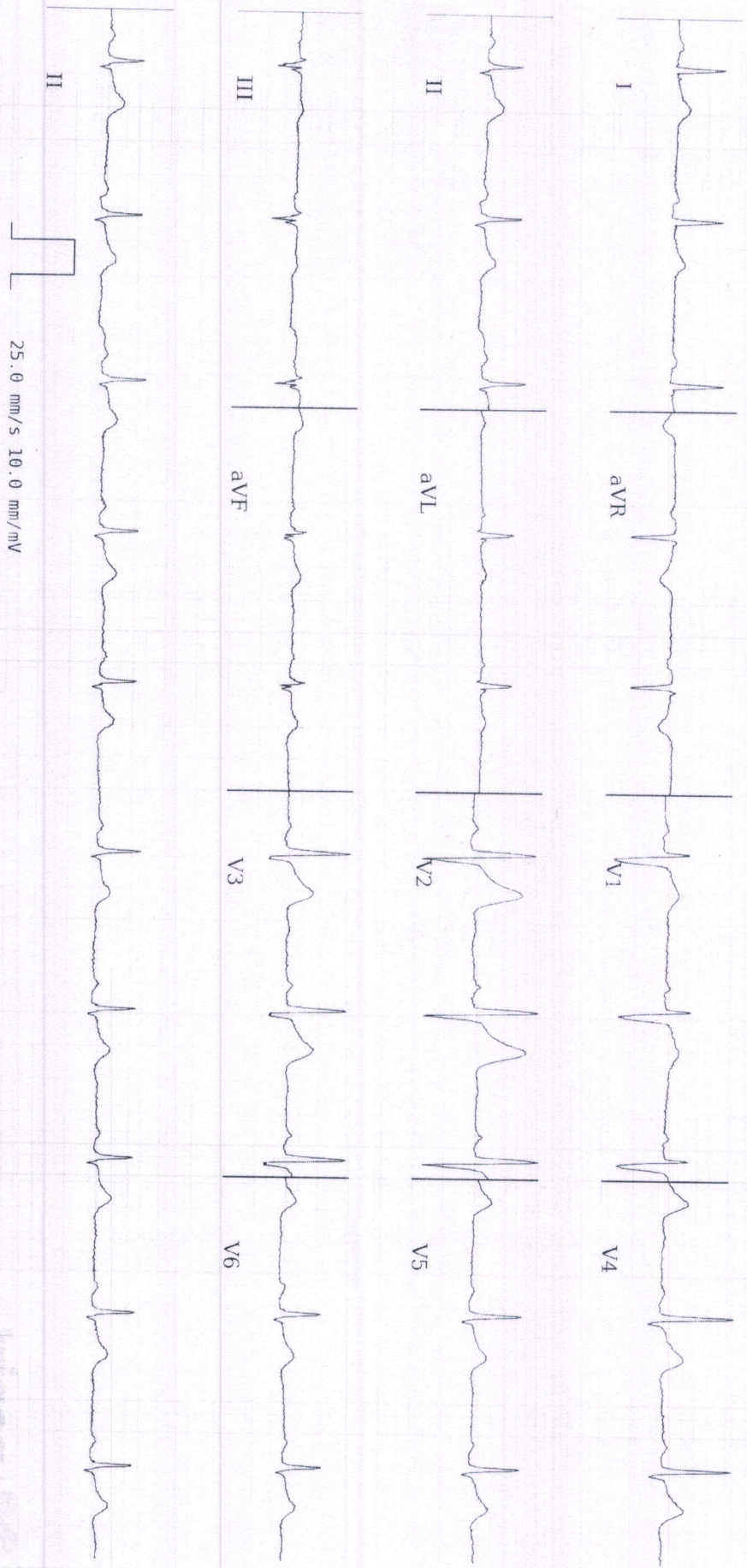

Age **34** NA NA
years months days

Gender **Male**

Heart Rate **62bpm**

Patient Vitals

BP: **110/60 mmHg**
Weight: **83 kg**
Height: **180 cm**
Pulse: **NA**
Spo2: **NA**
Resp: **NA**
Others:

Measurements

QRSD: **98ms**
QT: **386ms**
QTcB: **391ms**
PR: **172ms**
P-R-T: **27° 10° 40°**

ECG Within Normal Limits: Sinus Rhythm. Please correlate clinically.

REPORTED BY

Dr Anubha Dasgupta

Dr Anubha Dasgupta
MBBS DNB
Reg. 2005/02/0920

Declaration: The Analysis in this report is based on ECG strips and should be used as an adjunct to clinical history, symptoms, and results of other invasive and non-invasive tests and must be interpreted by a qualified physician. All Patient Vitals are obtained by the clinician and not derived from the ECG.