



KKADA

Arrow CE

ID: 9192

Diagnosis

Male  
42 Years  
cm

/  
mmHg  
kg

*Arum*

HR  
P  
PR  
QRS  
QT/QTc  
P/QRS/T  
RV5/SV1

87 bpm  
114 ms  
168 ms  
98 ms  
351/423 ms  
41/33/28  
1.327/0.835 mV

Report



ID: 9192 10-02-2024 12:54:02 PM

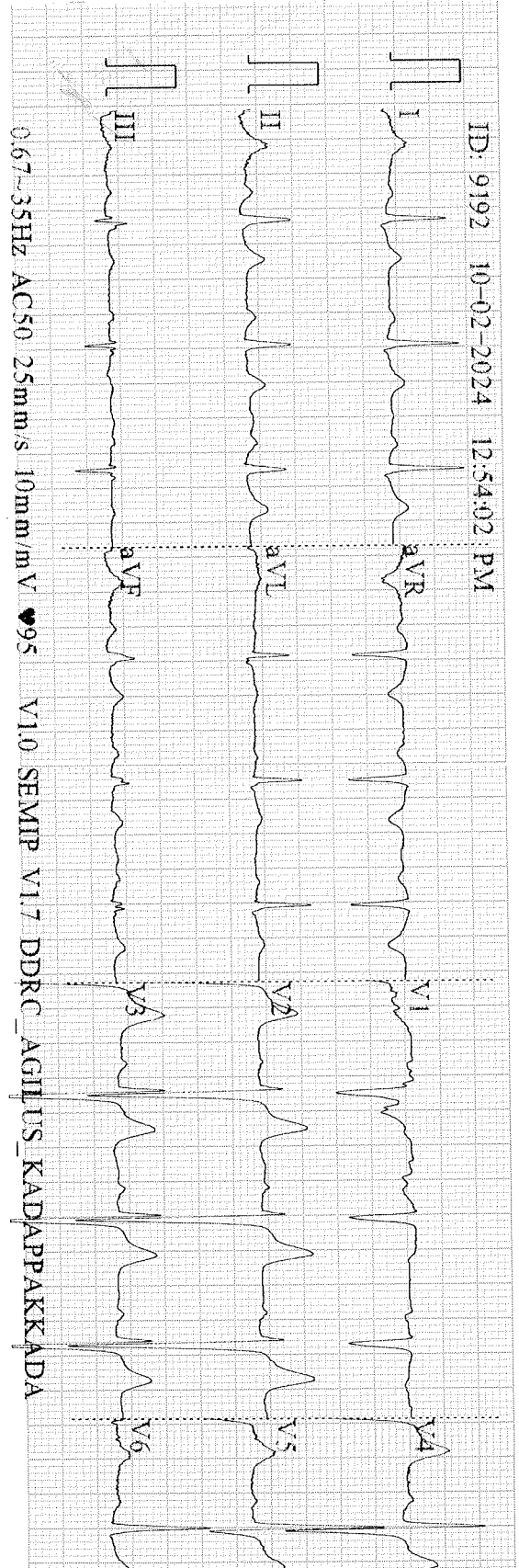

0.67-35Hz AC50 25mm/s 10mm/mV 95 V1.0 SEMIP V1.7 DDRC\_AGILUS\_KADAPPAKADA

**PATIENT NAME : ARUMUGAM S**

**REF. DOCTOR : SELF**

<b>CODE/NAME &amp; ADDRESS :</b> CA00010147 - MEDIWHEEL ARCOFEMI HEALTHCARE LIMITED F701A, LADO SARAI, NEW DELHI,SOUTH DELHI, DELHI, SOUTH DELHI 110030 8800465156	<b>ACCESSION NO :</b> <b>4071XB002399</b>	<b>AGE/SEX :</b> 42 Years Male
	<b>PATIENT ID :</b> ARUMM2805814071	<b>DRAWN :</b>
	<b>CLIENT PATIENT ID:</b> 304000	<b>RECEIVED :</b> 10/02/2024 09:18:11
	<b>ABHA NO :</b>	<b>REPORTED :</b> 10/02/2024 16:20:57

Test Report Status	<u>Preliminary</u>	Results	Biological Reference Interval	Units
--------------------	--------------------	---------	-------------------------------	-------

**MEDIWHEEL HEALTH CHECKUP ABOVE 40(M)TMT**

**TREADMILL TEST**

TREADMILL TEST REPORTED

**DENTAL CHECK UP**

DENTAL CHECK UP REPORTED

**OPHTHAL**

OPHTHAL REPORTED

**PHYSICAL EXAMINATION**

PHYSICAL EXAMINATION REPORTED

**SUMI M**  
**LAB TECHNOLOGIST**



View Details



View Report

**PERFORMED AT :**

DDRC AGILUS PATHLABS LIMITED  
 Phoenix Tower, Near Central Park Hotel,  
 Prathibha Junction, Kadappakada,  
 KOLLAM, 691008  
 KERALA, INDIA  
 Tel : 93334 93334  
 Email : customercare.ddrc@agilus.in



**Patient Ref. No. 666000007810959**

<b>PATIENT NAME : ARUMUGAM S</b>		<b>REF. DOCTOR : SELF</b>		
<b>CODE/NAME &amp; ADDRESS</b> : CA00010147 - MEDIWHEEL ARCOFEMI HEALTHCARE LIMITED F701A, LADO SARAI, NEW DELHI,SOUTH DELHI, DELHI, SOUTH DELHI 110030 8800465156	<b>ACCESSION NO</b> : <b>4071XB002399</b>	<b>AGE/SEX</b> : 42 Years	Male	
	<b>PATIENT ID</b> : ARUMM2805814071	<b>DRAWN</b> :		
	<b>CLIENT PATIENT ID</b> : 304000	<b>RECEIVED</b> : 10/02/2024 09:18:11		
	<b>ABHA NO</b> :	<b>REPORTED</b> : 10/02/2024 16:20:57		

Test Report Status	Preliminary	Results	Units
--------------------	-------------	---------	-------

**MEDIWHEEL HEALTH CHECKUP ABOVE 40(M)TMT**

**ECG WITH REPORT**

**REPORT**

REPORTED

**USG ABDOMEN AND PELVIS**

**REPORT**

Reported

**CHEST X-RAY WITH REPORT**

**REPORT**

REPORTED

**HAEMATOLOGY**

**MEDIWHEEL HEALTH CHECKUP ABOVE 40(M)TMT**

**GLYCOSYLATED HEMOGLOBIN(HBA1C), EDTA WHOLE BLOOD**

HBA1C	5.2	Normal	: 4.0 -	%
		5.6%.		
		Non-diabetic level	: < 5.7%.	
		Diabetic	: >6.5%	
		Glycemic control goal		
		More stringent goal : < 6.5 %.		
		General goal : < 7%.		
		Less stringent goal : < 8%.		
		Glycemic targets in CKD :-		
		If eGFR > 60 : < 7%.		
		If eGFR < 60 : 7 - 8.5%.		
MEAN PLASMA GLUCOSE	102.5	< 116.0		mg/dL

**DR.KARTHIKA RAMANATHAN, M.D**  
Pathology  
(Reg No - TCMC 53950)  
CONSULTANT PATHOLOGIST

**FOUSIYA A**  
LAB TECHNOLOGIST

**DR.AKHILA SEKHAR, M.D**  
Pathology  
(Reg No - TCMC 55174)  
CONSULTANT PATHOLOGIST



View Details



View Report

**PERFORMED AT :**

DDRC AGILUS PATHLABS LIMITED  
Phoenix Tower, Near Central Park Hotel,  
Prathibha Junction, Kadappakada,  
KOLLAM, 691008  
KERALA, INDIA  
Tel : 93334 93334  
Email : customercare.ddrc@agilus.in



PATIENT NAME : ARUMUGAM S

REF. DOCTOR : SELF

CODE/NAME & ADDRESS : CA00010147 -  
MEDIWHEEL ARCOFEMI HEALTHCARE LIMITED  
F701A, LADO SARAI, NEW DELHI,SOUTH DELHI,  
DELHI,  
SOUTH DELHI 110030  
8800465156

ACCESSION NO : **4071XB002399**  
PATIENT ID : ARUMM2805814071  
CLIENT PATIENT ID: 304000  
ABHA NO :

AGE/SEX : 42 Years Male  
DRAWN :  
RECEIVED : 10/02/2024 09:18:11  
REPORTED : 10/02/2024 16:20:57

Test Report Status	Preliminary	Results	Units
--------------------	-------------	---------	-------

**BLOOD COUNTS,EDTA WHOLE BLOOD**

HEMOGLOBIN	16.5	13.0 - 17.0	g/dL
RED BLOOD CELL COUNT	<b>5.73 High</b>	4.5 - 5.5	mil/ $\mu$ L
WHITE BLOOD CELL COUNT	6.95	4.0 - 10.0	thou/ $\mu$ L
PLATELET COUNT	252	150 - 410	thou/ $\mu$ L

**RBC AND PLATELET INDICES**

HEMATOCRIT	48.3	40 - 50	%
MEAN CORPUSCULAR VOL	84.2	83 - 101	fL
MEAN CORPUSCULAR HGB.	28.9	27.0 - 32.0	pg
MEAN CORPUSCULAR HEMOGLOBIN CONCENTRATION	34.3	31.5 - 34.5	g/dL
RED CELL DISTRIBUTION WIDTH	13.6	11.6 - 14.0	%
MENTZER INDEX	14.7		
MEAN PLATELET VOLUME	9.2	6.8 - 10.9	fL

**WBC DIFFERENTIAL COUNT**


SEGMENTED NEUTROPHILS	67	40 - 80	%
LYMPHOCYTES	25	20 - 40	%
MONOCYTES	03	2 - 10	%
EOSINOPHILS	05	1 - 6	%
BASOPHILS	00	< 1 - 2	%
ABSOLUTE NEUTROPHIL COUNT	4.66	2.0 - 7.0	thou/ $\mu$ L
ABSOLUTE LYMPHOCYTE COUNT	1.74	1.0 - 3.0	thou/ $\mu$ L
ABSOLUTE MONOCYTE COUNT	0.21	0.2 - 1.0	thou/ $\mu$ L
ABSOLUTE EOSINOPHIL COUNT	0.35	0.02 - 0.50	thou/ $\mu$ L
ABSOLUTE BASOPHIL COUNT	00		thou/ $\mu$ L
NEUTROPHIL LYMPHOCYTE RATIO (NLR)	2.7		



**DR.KARTHIKA RAMANATHAN, M.D**  
Pathology  
(Reg No - TCMC 53950)  
CONSULTANT PATHOLOGIST



**FOUSIYA A**  
LAB TECHNOLOGIST



**DR.AKHILA SEKHAR, M.D**  
Pathology  
(Reg No - TCMC 55174)  
CONSULTANT PATHOLOGIST



View Details



View Report

Page 3 Of 9

**PERFORMED AT :**

DDRC AGILUS PATHLABS LIMITED  
Phoenix Tower, Near Central Park Hotel,  
Prathibha Junction, Kadappakada,  
KOLLAM, 691008  
KERALA, INDIA  
Tel : 93334 93334  
Email : customercare.ddrc@agilus.in



Patient Ref. No. 66600007810959

PATIENT NAME : ARUMUGAM S

REF. DOCTOR : SELF

CODE/NAME &amp; ADDRESS : CA00010147 -

MEDIWHEEL ARCOFEMI HEALTHCARE LIMITED  
F701A, LADO SARAI, NEW DELHI,SOUTH DELHI,  
DELHI,  
SOUTH DELHI 110030  
8800465156

ACCESSION NO : 4071XB002399

PATIENT ID : ARUMM2805814071

CLIENT PATIENT ID: 304000

ABHA NO :

AGE/SEX :42 Years Male

DRAWN :

RECEIVED : 10/02/2024 09:18:11

REPORTED : 10/02/2024 16:20:57

Test Report Status	Preliminary	Results	Units
--------------------	-------------	---------	-------

**ERYTHROCYTE SEDIMENTATION RATE (ESR),EDTA BLOOD**

SEDIMENTATION RATE (ESR)	03	0 - 14	mm at 1 hr
--------------------------	----	--------	------------

**SUGAR URINE - POST PRANDIAL**

SUGAR URINE - POST PRANDIAL	NOT DETECTED	NOT DETECTED
-----------------------------	--------------	--------------

**SUGAR URINE - FASTING**

SUGAR URINE - FASTING	NOT DETECTED	NOT DETECTED
-----------------------	--------------	--------------

**IMMUNOHAEMATOLOGY****MEDIWHEEL HEALTH CHECKUP ABOVE 40(M)TMT****ABO GROUP & RH TYPE, EDTA WHOLE BLOOD**


ABO GROUP	TYPE B
RH TYPE	POSITIVE

&lt;b&gt;Interpretation(s)&lt;/b&gt;

ABO GROUP & RH TYPE, EDTA WHOLE BLOOD-Blood group is identified by antigens and antibodies present in the blood. Antigens are protein molecules found on the surface of red blood cells. Antibodies are found in plasma. To determine blood group, red cells are mixed with different antibody solutions to give A,B,O or AB.

Disclaimer: "Please note, as the results of previous ABO and Rh group (Blood Group) for pregnant women are not available, please check with the patient records for availability of the same."


The test is performed by both forward as well as reverse grouping methods.

**BIO CHEMISTRY**


**DR.AKHILA SEKHAR, M.D**  
Pathology  
(Reg No - TCMC 55174)  
CONSULTANT PATHOLOGIST



**JIBI J**  
LAB TECHNOLOGIST



**DEVAYANI SATHEESAN**  
LAB TECHNOLOGIST

Page 4 Of 9



View Details



View Report

**PERFORMED AT :**

DDRC AGILUS PATHLABS LIMITED  
Phoenix Tower, Near Central Park Hotel,  
Prathibha Junction, Kadappakada,  
KOLLAM, 691008  
KERALA, INDIA  
Tel : 93334 93334  
Email : customercare.ddrc@agilus.in



Patient Ref. No. 666000007810959

PATIENT NAME : ARUMUGAM S

REF. DOCTOR : SELF

CODE/NAME &amp; ADDRESS : CA00010147 -

MEDIWHEEL ARCOFEMI HEALTHCARE LIMITED  
F701A, LADO SARAI, NEW DELHI,SOUTH DELHI,  
DELHI,  
SOUTH DELHI 110030  
8800465156

ACCESSION NO : **4071XB002399**

PATIENT ID : ARUMM2805814071

CLIENT PATIENT ID: 304000

ABHA NO :

AGE/SEX : 42 Years Male

DRAWN :

RECEIVED : 10/02/2024 09:18:11

REPORTED : 10/02/2024 16:20:57

Test Report Status	Preliminary	Results	Units
--------------------	-------------	---------	-------

**MEDIWHEEL HEALTH CHECKUP ABOVE 40(M)TMT****BLOOD UREA NITROGEN (BUN), SERUM**

BLOOD UREA NITROGEN	9	Adult(<60 yrs) : 6 to 20	mg/dL
---------------------	---	--------------------------	-------

**BUN/CREAT RATIO**

BUN/CREAT RATIO	9.47		
-----------------	------	--	--

**CREATININE, SERUM**

CREATININE	0.85	18 - 60 yrs : 0.9 - 1.3	mg/dL
------------	------	-------------------------	-------

**GLUCOSE, POST-PRANDIAL, PLASMA**


GLUCOSE, POST-PRANDIAL, PLASMA	135	Diabetes Mellitus : > or = 200. Impaired Glucose tolerance/ Prediabetes : 140 - 199. Hypoglycemia : < 55.	mg/dL
--------------------------------	-----	--	-------

**GLUCOSE FASTING,FLUORIDE PLASMA**


FBS (FASTING BLOOD SUGAR)	108	Diabetes Mellitus : > or = 126. Impaired fasting Glucose/ Prediabetes : 101 - 125. Hypoglycemia : < 55.	mg/dL
---------------------------	-----	--	-------

**LIVER FUNCTION TEST WITH GGT**

BILIRUBIN, TOTAL	0.55	General Range : < 1.1	mg/dL
BILIRUBIN, DIRECT	0.21	General Range : < 0.3	mg/dL
BILIRUBIN, INDIRECT	0.34	0.00 - 0.60	mg/dL



DEVAYANI SATHEESAN  
LAB TECHNOLOGIST



DR.AKHILA SEKHAR, M.D  
Pathology  
(Reg No - TCMC 55174)  
CONSULTANT PATHOLOGIST

Page 5 Of 9



View Details



View Report

**PERFORMED AT :**

DDRC AGILUS PATHLABS LIMITED  
Phoenix Tower, Near Central Park Hotel,  
Prathibha Junction, Kadappakada,  
KOLLAM, 691008  
KERALA, INDIA  
Tel : 93334 93334  
Email : customercare.ddrc@agilus.in



Patient Ref. No. 66600007810959

PATIENT NAME : ARUMUGAM S

REF. DOCTOR : SELF

CODE/NAME &amp; ADDRESS : CA00010147 -

MEDIWHEEL ARCOFEMI HEALTHCARE LIMITED  
F701A, LADO SARAI, NEW DELHI, SOUTH DELHI,  
DELHI,  
SOUTH DELHI 110030  
8800465156

ACCESSION NO : 4071XB002399

PATIENT ID : ARUMM2805814071

CLIENT PATIENT ID: 304000

ABHA NO :

AGE/SEX : 42 Years Male

DRAWN :

RECEIVED : 10/02/2024 09:18:11

REPORTED : 10/02/2024 16:20:57

Test Report Status	Preliminary	Results	Units
TOTAL PROTEIN		7.7	Ambulatory : 6.4 - 8.3 Recumbant : 6 - 7.8 g/dL
ALBUMIN		4.7	20-60yrs : 3.5 - 5.2 g/dL
GLOBULIN		3.0	General Range : 2 - 3.5 Premature Neonates : 0.29 - 1.04 g/dL
ALBUMIN/GLOBULIN RATIO		1.6	1.0 - 2.0 RATIO
ASPARTATE AMINOTRANSFERASE (AST/SGOT)		21	Adults : < 40 U/L
ALANINE AMINOTRANSFERASE (ALT/SGPT)		29	Adults : < 45 U/L
ALKALINE PHOSPHATASE		85	Adult(<60yrs) : 40 -130 U/L
GAMMA GLUTAMYL TRANSFERASE (GGT)		29	Adult (Male) : < 60 U/L

**TOTAL PROTEIN, SERUM**


TOTAL PROTEIN	7.7	Ambulatory : 6.4 - 8.3 Recumbant : 6 - 7.8	g/dL
---------------	-----	---	------

**URIC ACID, SERUM**


URIC ACID	6.1	Adults : 3.4-7	mg/dL
-----------	-----	----------------	-------

**BIOCHEMISTRY - LIPID****MEDIWHEEL HEALTH CHECKUP ABOVE 40(M)TMT****LIPID PROFILE, SERUM**

CHOLESTEROL	181	Desirable : < 200 Borderline : 200-239 High : >or= 240	mg/dL
TRIGLYCERIDES	122	Normal : < 150 High : 150-199 Hypertriglyceridemia : 200-499 Very High : > 499	mg/dL



DEVAYANI SATHEESAN  
LAB TECHNOLOGIST



DR.AKHILA SEKHAR, M.D  
Pathology  
(Reg No - TCMC 55174)  
CONSULTANT PATHOLOGIST



View Details



View Report

Page 6 Of 9

**PERFORMED AT :**

DDRC AGILUS PATHLABS LIMITED  
Phoenix Tower, Near Central Park Hotel,  
Prathibha Junction, Kadappakada,  
KOLLAM, 691008  
KERALA, INDIA  
Tel : 93334 93334  
Email : customercare.ddrc@agilus.in



Patient Ref. No. 66600007810959



**PATIENT NAME : ARUMUGAM S**

**REF. DOCTOR : SELF**

**CODE/NAME & ADDRESS :** CA00010147 -  
 MEDIWHEEL ARCOFEMI HEALTHCARE LIMITED  
 F701A, LADO SARAI, NEW DELHI,SOUTH DELHI,  
 DELHI,  
 SOUTH DELHI 110030  
 8800465156

**ACCESSION NO :** **4071XB002399**  
**PATIENT ID :** ARUMM2805814071  
**CLIENT PATIENT ID:** 304000  
**ABHA NO :**

**AGE/SEX :** 42 Years Male  
**DRAWN :**  
**RECEIVED :** 10/02/2024 09:18:11  
**REPORTED :** 10/02/2024 16:20:57

Test Report Status	Preliminary	Results	Units
HDL CHOLESTEROL		42	mg/dL
LDL CHOLESTEROL, DIRECT		134	mg/dL
		General range : 40-60	
		Optimum : < 100	
		Above Optimum : 100-129	
		Borderline High : 130-159	
		High : 160-189	
		Very High : >or= 190	
NON HDL CHOLESTEROL		<b>139 High</b>	mg/dL
		Desirable: Less than 130	
		Above Desirable: 130 - 159	
		Borderline High: 160 - 189	
		High: 190 - 219	
		Very high: > or = 220	
VERY LOW DENSITY LIPOPROTEIN		24.4	mg/dL
		Desirable value : 10 - 35	
CHOL/HDL RATIO		4.3	
		3.3-4.4 Low Risk	
		4.5-7.0 Average Risk	
		7.1-11.0 Moderate Risk	
		> 11.0 High Risk	
LDL/HDL RATIO		<b>3.2 High</b>	
		0.5 - 3.0 Desirable/Low Risk	
		3.1 - 6.0 Borderline/Moderate Risk	
		>6.0 High Risk	

**SPECIALISED CHEMISTRY - HORMONE**

**MEDIWHEEL HEALTH CHECKUP ABOVE 40(M)TMT**

**THYROID PANEL, SERUM**

T3	117.60	Adult : 80-200	ng/dL
T4	10.05	Adults : 4.5-12.1	µg/dl
TSH 3RD GENERATION	1.330	21-50 yrs : 0.4 - 4.2	µIU/mL

**DR. AMJAD A, M.D Pathology**  
 (Reg No - TCMC 38949)  
 CONSULTANT PATHOLOGIST

**RAJI R**  
 LAB TECHNOLOGIST



View Details



View Report

**PERFORMED AT :**

DDRC AGILUS PATHLABS LIMITED  
 Phoenix Tower, Near Central Park Hotel,  
 Prathibha Junction, Kadappakada,  
 KOLLAM, 691008  
 KERALA, INDIA  
 Tel : 93334 93334  
 Email : customercare.ddrc@agilus.in



**Patient Ref. No. 66600007810959**

PATIENT NAME : ARUMUGAM S

REF. DOCTOR : SELF

CODE/NAME &amp; ADDRESS : CA00010147 -

MEDIWHEEL ARCOFEMI HEALTHCARE LIMITED  
F701A, LADO SARAI, NEW DELHI, SOUTH DELHI,  
DELHI,  
SOUTH DELHI 110030  
8800465156

ACCESSION NO : 4071XB002399

PATIENT ID : ARUMM2805814071

CLIENT PATIENT ID: 304000

ABHA NO :

AGE/SEX : 42 Years Male

DRAWN :

RECEIVED : 10/02/2024 09:18:11

REPORTED : 10/02/2024 16:20:57

Test Report Status	Preliminary	Results	Units
--------------------	-------------	---------	-------

## SPECIALISED CHEMISTRY - TUMOR MARKER

## MEDIWHEEL HEALTH CHECKUP ABOVE 40(M)TMT

## PROSTATE SPECIFIC ANTIGEN, SERUM

PROSTATE SPECIFIC ANTIGEN	0.642	Age Specific :- <49yrs : <2.5 50-59yrs : <3.5 60-69yrs : <4.5 >70yrs : <6.5	ng/mL
---------------------------	-------	---	-------

## CLINICAL PATH - URINALYSIS

## MEDIWHEEL HEALTH CHECKUP ABOVE 40(M)TMT

## PHYSICAL EXAMINATION, URINE

COLOR	PALE YELLOW
APPEARANCE	CLEAR

## CHEMICAL EXAMINATION, URINE

PH	6.0	4.8 - 7.4
SPECIFIC GRAVITY	1.015	1.015 - 1.030
PROTEIN	NOT DETECTED	NOT DETECTED
GLUCOSE	NOT DETECTED	NOT DETECTED
KETONES	NOT DETECTED	NOT DETECTED
BLOOD	NOT DETECTED	NOT DETECTED
BILIRUBIN	NOT DETECTED	NOT DETECTED
UROBILINOGEN	NORMAL	NORMAL
NITRITE	NOT DETECTED	NOT DETECTED

## MICROSCOPIC EXAMINATION, URINE

FOUSIYA A  
LAB TECHNOLOGIST

RAJI R  
LAB TECHNOLOGIST

DR. AMJAD A, M.D Pathology  
(Reg No - TCMC 38949)  
CONSULTANT PATHOLOGIST

View Details



View Report

## PERFORMED AT :

DDRC AGILUS PATHLABS LIMITED  
Phoenix Tower, Near Central Park Hotel,  
Prathibha Junction, Kadappakada,  
KOLLAM, 691008  
KERALA, INDIA  
Tel : 93334 93334  
Email : customercare.ddrc@agilus.in

Patient Ref. No. 66600007810959

**PATIENT NAME : ARUMUGAM S**

**REF. DOCTOR : SELF**

**CODE/NAME & ADDRESS :** CA00010147 -  
 MEDIWHEEL ARCOFEMI HEALTHCARE LIMITED  
 F701A, LADO SARAI, NEW DELHI,SOUTH DELHI,  
 DELHI,  
 SOUTH DELHI 110030  
 8800465156

**ACCESSION NO :** **4071XB002399**  
**PATIENT ID :** ARUMM2805814071  
**CLIENT PATIENT ID:** 304000  
**ABHA NO :**

**AGE/SEX :** 42 Years Male  
**DRAWN :**  
**RECEIVED :** 10/02/2024 09:18:11  
**REPORTED :** 10/02/2024 16:20:57

Test Report Status	Preliminary	Results	Units
RED BLOOD CELLS		NOT DETECTED	/HPF
WBC		2-3	/HPF
EPITHELIAL CELLS		1-2	/HPF
CASTS		NIL	
CRYSTALS		NIL	
BACTERIA		NOT DETECTED	
YEAST		NOT DETECTED	

**CLINICAL PATH - STOOL ANALYSIS**

<b>MEDIWHEEL HEALTH CHECKUP ABOVE 40(M)TMT</b>	RESULT PENDING
<b>PHYSICAL EXAMINATION,STOOL</b>	RESULT PENDING
<b>CHEMICAL EXAMINATION,STOOL</b>	RESULT PENDING
<b>MICROSCOPIC EXAMINATION,STOOL</b>	RESULT PENDING



View Details



View Report

**PERFORMED AT :**

DDRC AGILUS PATHLABS LIMITED  
 Phoenix Tower, Near Central Park Hotel,  
 Prathibha Junction, Kadappakada,  
 KOLLAM, 691008  
 KERALA, INDIA  
 Tel : 93334 93334  
 Email : customercare.ddrc@agilus.in



**Patient Ref. No. 666000007810959**

ru0 DDRC AGILUS DIAGNOSTIC (P) LTD, KADAPPAKKADA, KOLLAM  
CHEST-PA ARUMUGAM S 42Y  
4071/2399  
10-Feb-24  
Acq Tm: 01:31 PM

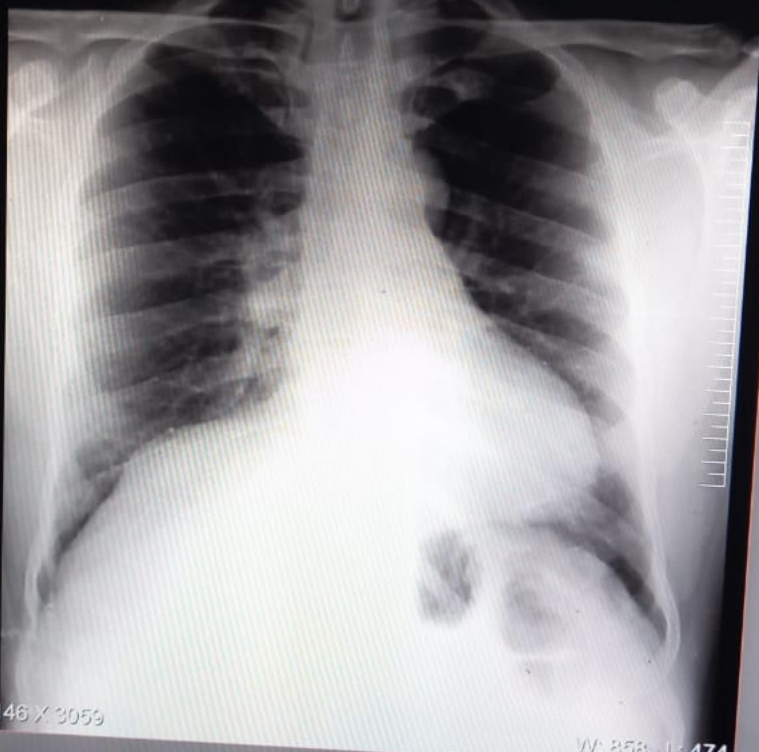

If the examinee is suffering from an acute life threatening situation, you may be obliged to disclose the result of the medical examination to the examinee.

1. Name of the examinee	: Mr/Mrs/Ms. <i>Aruniyam . S</i>
2. Mark of Identification	: (Mole/Scar/any other (specify location)):
3. Age/Date of Birth	: <i>42</i> Gender: <i>F/M</i>
4. Photo ID Checked	: (Passport/Election Card/PAN Card/Driving Licence/Company ID)

### PHYSICAL DETAILS:

a. Height <i>163</i> (cms)	b. Weight <i>65</i> (Kgs)	c. Girth of Abdomen <i>92</i> (cms)
d. Pulse Rate <i>68</i> (/Min)	e. Blood Pressure: <i>125/80 mmHg</i> Systolic Diastolic	
	1 <sup>st</sup> Reading <i>125</i>	<i>80</i>
	2 <sup>nd</sup> Reading	

### FAMILY HISTORY:

Relation	Age if Living	Health Status	If deceased, age at the time and cause
Father	<i>65</i>	<i>Deceased</i>	<i>Attach</i>
Mother	<i>65</i>	<i>Healthy</i>	
Brother(s)			
Sister(s)	<i>29</i>	<i>Healthy</i>	

### HABITS & ADDICTIONS: Does the examinee consume any of the following?

Tobacco in any form	Sedative	Alcohol
<i>No</i>	<i>No</i>	<i>No</i>

### PERSONAL HISTORY

- |   |   |
|---|---|
| a. Are you presently in good health and entirely free from any mental or Physical impairment or deformity. If No, please attach details. <i>Y/N</i> | c. During the last 5 years have you been medically examined, received any advice or treatment or admitted to any hospital? <i>Y/N</i> |
| b. Have you undergone/been advised any surgical procedure? <i>Y/N</i>   | d. Have you lost or gained weight in past 12 months? <i>Y/N</i>   |

### Have you ever suffered from any of the following?

- |  |   |
|--|---|
| • Psychological Disorders or any kind of disorders of the Nervous System? <i>Y/N</i> | • Any disorder of Gastrointestinal System? <i>Y/N</i>                               |
| • Any disorders of Respiratory system? <i>Y/N</i>                                    | • Unexplained recurrent or persistent fever, and/or weight loss <i>Y/N</i>          |
| • Any Cardiac or Circulatory Disorders? <i>Y/N</i>                                   | • Have you been tested for HIV/HBsAg / HCV before? If yes attach reports <i>Y/N</i> |
| • Enlarged glands or any form of Cancer/Tumour? <i>Y/N</i>                           | • Are you presently taking medication of any kind? <i>Y/N</i>                       |
| • Any Musculoskeletal disorder? <i>Y/N</i>   |   |

**DDRC Agilus Pathlabs Limited**

Corp. Office : Express House, Second Floor, Opp. Pothys Silks, Banerjee Road, Kaloor -682017

Contact :- 93334 93334, Web :- www.ddrcagilus.com Email :- info.ddrc@agilus.in

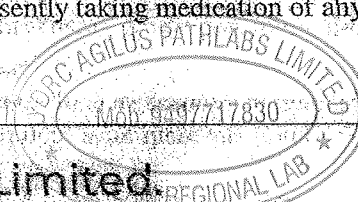

**RADIOLOGY DIVISION**

Name : Mr. Arumugam. S	Age : 42 yrs	Sex: M	Date : 10.02.2024
Ref. from. Mediwheel Arcofemi			

**USG OF ABDOMEN**

( Technical consideration : Poor sonological window)

LIVER: Is normal in size ( 12.5 cms). Normal in echotexture. No focal lesions are seen. No dilatation of intra-hepatic biliary radicles present. Portal vein is normal. Common bile duct is normal.

GALL BLADDER: Is distended. Normal in wall thickness. No calculus or mass.

PANCREAS: Visualized head and body appears normal. Rest obscured by bowel gas

SPLEEN: Is normal in size ( 11.5 cms) and echotexture.

RIGHT KIDNEY: Measures 9.8 x 3.9 cms. Normal in size and echotexture. Cortico medullary differentiation is well maintained. No calculus, hydronephrosis or mass.

LEFT KIDNEY: Measures 10.0 x 4.2 cms. Normal in size and echotexture. Cortico medullary differentiation is well maintained. No calculus, hydronephrosis or mass.

URINARY BLADDER: Is partially distended. Normal in wall thickness. No evidence of calculus or mass. No vesical diverticulum present.

PROSTATE: Is normal in size ( Volume - 17.4 cc). Parenchymal echoes normal.


No ascites present. No retroperitoneal lymphadenopathy present.

Both iliac fossae appear normal and there is no obvious evidence of bowel mass or bowel wall thickening present.

**IMPRESSION:**

❖ ***No significant abnormality detected at present***

- Suggested follow up & clinical correlation.
- Images overleaf.



**DR. AISALUTH THULASEEDHARAN**  
**MBBS, DMRD**

(Note: Diagnosis should not be made solely on one investigation. Advised further / repeat investigation and clinical correlation in suspected cases and in case of unexpected results, ultrasound is not 100% accurate and this report is not valid for medico legal purpose )



\* Any disorders of Urinary System?

Y/N

\* Any disorder of the Eyes, Ears, Nose, Throat or Mouth & Skin

Y/N

**FOR FEMALE CANDIDATES ONLY**

a. Is there any history of diseases of breast/genital organs?

Y/N

d. Do you have any history of miscarriage/abortion or MTP

Y/N

b. Is there any history of abnormal PAP Smear/Mammogram/USG of Pelvis or any other tests? (If yes attach reports)

Y/N

e. For Parous Women, were there any complication during pregnancy such as gestational diabetes, hypertension etc

Y/N

c. Do you suspect any disease of Uterus, Cervix or Ovaries?

Y/N

f. Are you now pregnant? If yes, how many months?

Y/N

**CONFIDENTIAL COMMENTS FROM MEDICAL EXAMINER**

➤ Was the examinee co-operative?

Y/N

➤ Is there anything about the examinee's health, lifestyle that might affect him/her in the near future with regard to his/her job?

Y/N

➤ Are there any points on which you suggest further information be obtained?

Y/N

➤ Based on your clinical impression, please provide your suggestions and recommendations below:

➤ Do you think he/she is **MEDICALLY FIT** or **UNFIT** for employment.

*Handwritten mark*

**MEDICAL EXAMINER'S DECLARATION**

I hereby confirm that I have examined the above individual after verification of his/her identity and the findings stated above are true and correct to the best of my knowledge.

Name & Signature of the Medical Examiner :

*Dr. Akhila Sekhar*

Seal of Medical Examiner :

Dr. Akhila Sekhar MBBS.MD  
Consultant Pathologist  
Reg.No. 55174

Name & Seal of DDRC SRL Branch :

Date & Time :

13/10/2024

7:25 PM



**DDRC agilus Pathlabs Limited.**

Corp. Office : Express House, Second Floor, Opp. Pothys Silks, Banerjee Road, Kaloore -682017

Contact :- 93834 93334, Web :- www.ddrcagilus.com Email :- info.ddrc@agilus.in



# DAS DENTAL CLINIC & ORTHODONTIC CENTRE

(A MULTI SPECIALITY CENTRE)

Dr. S. PRADEEP KUMAR B.D.S., F.A.G.E.  
DENTAL SPECIALIST  
Phone : (C) 2749667  
(Mobile) 94470 71356  
E-mail : kumarsp600@gmail.com

CLINIC : DAS AVENUE, NEAR CRAVEN H.S.  
Q.S. ROAD, KOLLAM - 691 001  
RES : 'ROHINI', 176-LAXMANA NAGAR  
ASRAMOM, KOLLAM

DENTAL CARE & CURE SINCE 1995

Dr. ALINA B.D.S.  
DENTAL SURGEON

Consultants

Dr. G. HARIKRISHNAN M.D.S.  
(PERIODONTIST)

Dr. V. PRASANTH M.D.S.  
(IMPLANTOLOGIST)

ARUMUGAM.S

Aj: 42

10/2/2024

Consultation done

Pat advised

1. Scaling

2. Extracts of P4 & P5

7/6

3. Filling of 7/6 & 8



  
Dr. S. PRADEEP KUMAR  
Director  
Reg. No. 1713  
DAS DENTAL SPECIALITY

Working Hrs : 9.30 am. - 1.00 pm, 3.30 pm - 6.00 pm. SUNDAY HOLIDAY

Medical Record No. : 03-137614 Patient Name : MR. ARUMUGAM S Age : 42 Years Sex : Male  
 Report Date : 2024-02-10 Optometrist : Mubeena S Start Time : 2024-02-10 13:41  
 PG : Dr. Start Time : Consultant : Dr.ANJU SURESH Start Time : 2024-02-10 14:17

Main Complaints

Eye Symptom Description	Duration	Unit	Onset	Progression	Remarks	Associated Symptoms
OU. NIL.						

Past Ocular History

Eye Disease	Duration	Unit	Past Surgery	Surgery Date	Previous Medication	Past Investigation	Other Trtmt
OU. NIL.							

Past Medical History

Description	Duration	Unit	Past Surgery	Surgery Date	Previous Medication	Past Investigation	Prev Hospitalization
Thyroid Distunction.	1.5	Year(s)			ON Rx.		

History entered by Optometrist was reviewed and Authorized by Dr.ANJU SURESH

Visual Acuity/Refraction

PGP		NIL							
VISUAL ACUITY									
Without Glass				With Glass		Contact Lens		With PH	
OD	6/12 (0.30)	--	st	--	--	--	--	--	--
OS	6/18 (0.50)	--	st	--	--	--	--	--	--
TYPE OF CHART				NEAR VISION CHART				N Chart	
ACCEPTANCE									
OD	-0.75	-1.50	30	6/6 (0.00)	OD	+1.25	N6	-2 st	PMT required
OS	-2.25	-1.50	10	6/9 (0.20)	OS	+1.25	N6	st	PMT required
GLASS PRESCRIPTION									
Distance Vision				Add		Acceptance		Preference	
Eye	DSph	DCyl	Axis	BCVA	Eye	DSph	BCVA	cm	Preference
OD	-0.75	-1.50	30	6/6 (0.00)	OD	+1.25	N6	-2 st	
OS	-2.25	-1.50	10	6/9 (0.20)	OS	+1.25	N6	st	

Lash and Conjunctiva

	OD	OS
Lids	Normal	Normal
Conjunctiva	Normal	Normal

Cornea/ Anterior Chamber

	OD	OS
Cornea	Normal	Normal
AC	Normal	Normal
Sciera	Normal	Normal

Iris/ Lens

	OD	OS
Iris	Normal	Normal
Lens	Normal	Normal

Diagnostic/Therapeutic Procedures

PROCEDURE NAME	EYE PARAM SUMMARY
COLOUR VISION	OU EYE OS

Dr. ANJU SURESH MS, DO, FAEH  
 Reg. No: 24666  
 Consultant- Orbit & Oculoplasty  
 Chaitanya Eye Hospital & Research Institute  
 Pratibha Junction, Kadappakada, Kollam-691008

**Comments** 4/21 Patient can read plate no 1,2,3,16. 4/21 Patient can read plate no 1,2,3,7.

Diagnosis

EYE	DESCRIPTION	Diagnosis
	GENERAL EXAMINATION - V70.9a	

Referrals

Date of Referral  
Remarks

**Cross Consultation**

10/02/2024  
? HYPOPLASTIC OD WITH PERIPAPILLARY ATROPHY

Follow Up

**FOLLOW-UP**

Action Plan	Review After	Day(s)	Instructions
	3		RETINOSCOPY + RC OPINION PMT AFTER 3 DAYS

**Examined by Consultant : Dr.ANJU SURESH Time : 10-02-2024 14:21:13**

Medical Record No. : 03-137614 Patient Name : MR. ARUMUGAM S Age : 42 Years Sex : Male  
 Report Date : 2024-02-10 Optometrist : Aziya S Start Time : 2024-02-10 15:48  
 PG : Dr. Start Time : Consultant : Dr.Sameer I Start Time : 2024-02-10 15:54

Visual Acuity/Refraction

Prescription Date	Eye	Spherical	Cylindrical	Axis	Add	Prism	Base Direction	Lens type	Glass status	REMARKS
--/--	OD	--	--	--	--	--	--	--	--	--
--/--	OS	--	--	--	--	--	--	--	--	--

**VISUAL ACUITY**

Eye	Without Glass			With Glass			Contact Lens			With PH
	DSph	DCyl	Axis	Reflex	Quality of	Type	DSph	DCyl	Axis	
OD	--	--	--	--	Clear	T+	-2.00	-2.50	180	
OS	--	--	--	--	Clear	T+	-3.00	-2.00	180	

Fundus Drawing

**Dr. ANJU SURESH MS, DO, FAEH**  
 Reg. No: 24666  
 Consultant- Orbit & Oculoplasty  
 Chaitanya Eye Hospital & Research Institute  
 Praibha Junction, Kadappakkada, Kollam-691008



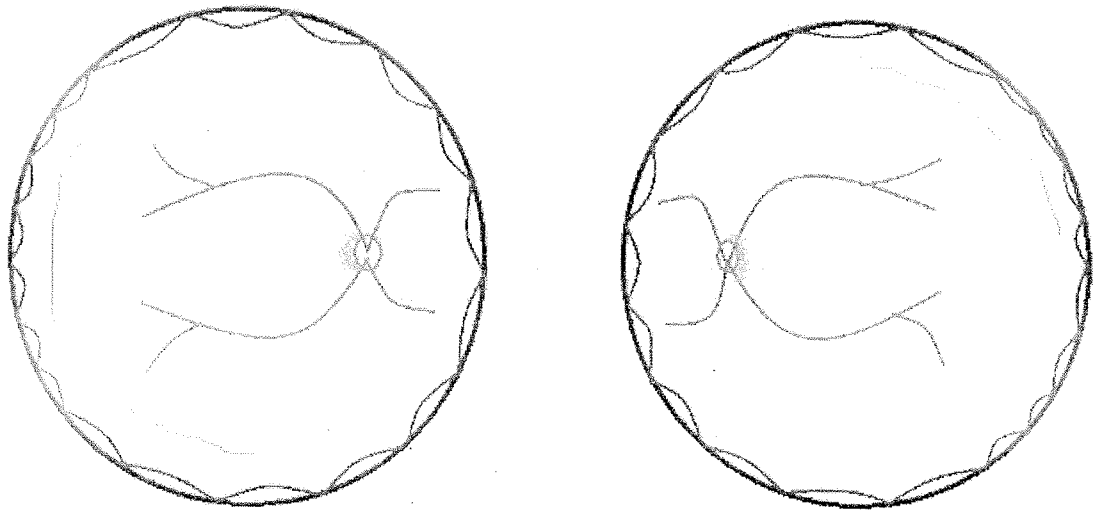

OU TILTED DISC  
PPA  
WWOP

Diagnosis

EYE	DESCRIPTION	Diagnosis
	GENERAL EXAMINATION - V70.9a	

FollowUp

**FOLLOW-UP**

ReviewAfter1	Year(s)	Instructions

Examined by Consultant : Dr.Sameer I Time : 10-02-2024 16:01:09

Medical Record No. : 03-137614 Patient Name : MR. ARUMUGAM S Age : 42 Years Sex : Male  
 Report Date : 2024-02-13 Optometrist : Megha Mohan Start Time : 2024-02-13 16:10  
 PG : Dr. Start Time : Consultant : Dr.ANJU SURESH Start Time : 2024-02-13 16:29

Purpose of Visit: Review--for PMT

Auto Refraction

**Auto Refraction**

EYE	SPHERE	CYLINDER	AXIS
OD	-1.25	-1.75	26
OS	-2.75	-2.00	9
Remarks			

**Dr. ANJU SURESH MS, DO, FAEH**  
 Reg. No: 24666  
 Consultant- Orbit & Oculoplasty  
 Chaitanya Eye Hospital & Research Institute  
 Pratibha Junction, Kadappakkada, Kollam-691008

Visual Acuity/Refraction

Prescription Date	Eye	Spherical	Cylindrical	Axis	Add	Prism	Base Direction	Lens type	Glass status	REMARKS
	OD									

--/--

OS

**VISUAL ACUITY**

Without Glass  
 OD 6/12 (0.30) P  
 OS 6/18 (0.50)  
 TYPE OF CHART

With Glass

Contact Lens

With PH

OD -1.00 -1.50 30 6/6 (0.00)  
 OS -2.25 -1.50 10 6/6 (0.00) P

NEAR VISION CHART

ACCEPTANCE

OD +1.25 N6 -2St Prefers new glass  
 OS +1.25 N6 -- Prefers new glass

GLASS PRESCRIPTION

Distance Vision  
 Eye DSph DCyl Axis BCVA  
 OD -1.00 1.50 30 6/6 (0.00)  
 OS -2.25 -1.50 10 6/6 (0.00) P

Add BCVA cm Acceptance Preference  
 Eye DSph BCVA cm  
 OD +1.25 N6 -2St  
 OS +1.25 N6

REMARKS: varying response+

Lash and Conjunctiva

**OD**  
 Lids Normal  
 Conjunctiva Normal

**OS**  
 Normal  
 Normal

Cornea/ Anterior Chamber

Cornea Normal  
 AC Normal  
 Sclera Normal

Normal  
 Normal  
 Normal

Iris/ Lens

Iris Normal  
 Lens Normal

Normal  
 Normal

Fundus

**OD**  
 Disc Normal

**OS**  
 Normal

GlassPrescriptionReport


FollowUp

**FOLLOW-UP**

ReviewAfter1 Year(s) Instructions

External File Uploaded - GLASSGLASSPRESCRIPTION REPORT - file

Examined by Consultant : Dr.ANJU SURESH Time : 13-02-2024 16:30:17



Dr. ANJU SURESH MS, DO, FAEH  
 Reg. No: 24666  
 Consultant- Orbit & Oculoplasty  
 Chaithanya Eye Hospital & Research Institute  
 Pentibha Junction, Kadappakkada, Kollam-691008

NAME : ARUMUGAM S	AGE/ SEX : 42 /M	10.02.2024
-------------------	------------------	------------

**ELECTRO CARDIOGRAM REPORT**

ELECTRO CARDIOGRAM

: NSR - 82/minute. No evidence of ischaemia or chamber hypertrophy.

**Impression**

: ECG with in normal limits.

NSR 82 & V1V3. ECG in inferior lead

Lvh

Dr. Akhila Sekhar MBBS, MD  
Consultant Pathologist  
Reg. No. 55174



**DR AKHILA SEKHAR**

**MBBS, MD**

**CONSULTANT PATHOLOGIST**



NAME	AGE/ SEX	DATE
ARUMUGHAM S	42/ M	10.02..2024

## X-RAY- CHEST WITH REPORT

CHEST X RAY : NORMAL

Impression : Within radiological limits

(R) hidal prominence  
CE +

Dr. Akhila Sekhar MBBS, MD  
Consultant Pathologist  
Reg.No. 55174



**DR AKHILA SEKHAR**

**MBBS, MD**

**CONSULTANT PATHOLOGIST**



From,

Arumugham

Mediwhel

To,

DDRC

Kollam

Sir,

I Arumugham give my consent for not

collecting stool sample.

Yours faithfully,



13/2/24



# DDRC AGILUS

## Patient Details

Date: 10-Feb-24

Time: 12:52:41 PM

Name: ARUMUGAM S ID: XB002399

Age: 42 y

Sex: M

Height: -- cms

Weight: -- Kgs

## Interpretation

The patient exercised according to the Bruce protocol for 9 m 46 s achieving a work level of Max METS : 13.50. Resting heart rate initially 78 bpm, rose to a max heart rate of 145 ( 81% of Pr.MHR ) bpm. Resting blood Pressure 120 / 80 mmHg, rose to a maximum blood pressure of 150 / 80 mmHg. No Angina, No ARRHYTHMIA

-- No significant ST changes  
-- Test negative for inducible ischemia

*[Signature]*  
DR. THOMAS  
RADIOLOGIST  
CARDIOLOGIST  
SRS 86614



Ref. Doctor: ARCOFMI

Doctor: SSN

( Summary Report edited by user )

(c) Schiller Healthcare India Pvt. Ltd. V 4.7