

Name : Mr. NAGESH RAO Address : ecity Plan : ARCOFEMI MEDIWHEEL MALE AHC CREDIT PAN INDIA OP AGREEMENT	Age : 43 Y Sex : M	UHID :CELE.0000129884  <small>* CELE . 0 0 0 0 1 2 9 8 8 4 *</small> OP Number :CELEOPV342138 Bill No :CELE-OCR-55543 Date : 08.03.2024 09:09
---	---	--

Sno	Service Type/ServiceName	Department
1	ARCOFEMI - MEDIWHEEL - FULL BODY ANNUAL PLUS ABOVE 50Y MALE - 2D ECHO - PAN INDIA - FY2324	
1	GAMMA GLUTAMYL TRANSFERASE (GGT)	
2	PROSTATIC SPECIFIC ANTIGEN (PSA TOTAL)	
3	2 D ECHO	
4	LIVER FUNCTION TEST (LFT)	
5	GLUCOSE, FASTING - 12	
6	HEMOGRAM + PERIPHERAL SMEAR	
7	DIET CONSULTATION	
8	COMPLETE URINE EXAMINATION	
9	URINE GLUCOSE(POST PRANDIAL)	
10	PERIPHERAL SMEAR	
11	EKG - 13	
12	RENAL PROFILE/RENAL FUNCTION TEST (RFT/KFT)	
13	DENTAL CONSULTATION - 15	
14	GLUCOSE, POST PRANDIAL (PP), 2 HOURS (POST MEAL)	
15	URINE GLUCOSE(FASTING)	
16	HbA1c GLYCATED HEMOGLOBIN	
17	X-RAY CHEST PA - 08 09.	
18	ENT CONSULTATION - 06	
19	FITNESS BY GENERAL PHYSICIAN - 25	
20	BLOOD GROUP ABO AND RH FACTOR	
21	LIPID PROFILE	
22	BODY MASS INDEX (BMI)	
23	OPHTHAL BY GENERAL PHYSICIAN - 25	
24	ULTRASOUND - WHOLE ABDOMEN - 08	
25	THYROID PROFILE (TOTAL T3, TOTAL T4, TSH)	

✓ Physio - 14, Audio - 03

MEDICAL FITNESS CERTIFICATE

NAME: M. Nagesh Rao AGE/SEX: 43 yrs UHD: DATE: 08/03/24

CHIEF COMPLAINTS:

PAST/FAMILY HISTORY:-

ALLERGIES:-

GENERAL EXAMINATION:-

PULSE: 67b/min BP: 145/106mmHg TEMP: 98.6°F RR: 22/min
HT: 168cm WT: 66kg WAIST: BMI: 23.3

SYSTEMIC EXAMINATION: -

VISION SCREENING

<u>Vision</u>	<u>Rt</u>	<u>Lt</u>	<u>With Corrections</u>
<u>DISTANT</u>			
<u>NEAR</u>			
<u>COLOUR</u>			

2nd time.

Chest:
CVS:
P/A:
NAD

BP = 170/105
PPI - 65

IMPRESSION:-

Dr. DAYANANDA B. YALIGAP
MBBS Dip Card, MPI So. DIAB, CDDM, PGDCO
Cardiologist, Diabetologist & Physician

FINAL RECOMMENDATIONS:-

- ~~T. Tetrisartan 40mg @ 6pm (Blumant)~~
- Monitor BP daily (A-R)

GENERAL PHYSICIAN

Cardiology opinion recommended for TBP.

T CRESAR. AM 001 (60)

SUNDAY 2024



Personal Details
UHID: 00XHE1PU6TE0R1F
PatientID: 129884
Name: Mr Nagesh Rao
Age: 43
Gender: Male
Mobile: 9980302375

Virals

Measurements
HR: 64 BPM
PR: 196 ms
PD: 117 ms
QRSD: 78 ms
QRS Axis: 31 deg
QT/QTc: 393/393 ms

Interpretation(Unconfirmed)
Normal Sinus Rhythm
Normal Axis
Inverted T waves in aVL

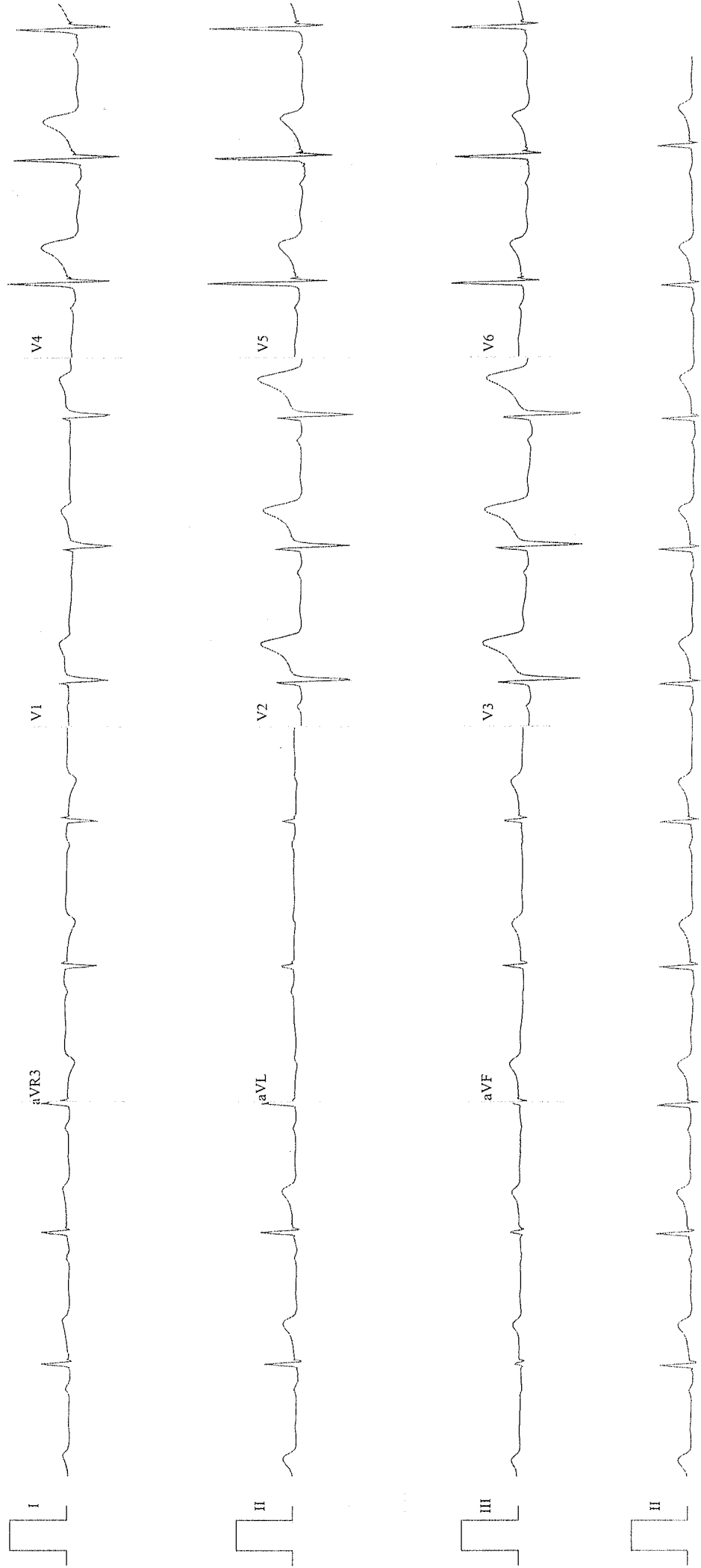

Speed: 25 mm/sec F: 0.05 - 40 Hz Limb: 10 mm/mV Chest: 10 mm/mV

Patient Name	: Mr. NAGESH RAO	Age	: 43 Y M
UHID	: CELE.0000129884	OP Visit No	: CELEOPV342138
Reported on	: 08-03-2024 14:29	Printed on	: 08-03-2024 14:30
Adm/Consult Doctor	:	Ref Doctor	: SELF

DEPARTMENT OF RADIOLOGY

X-RAY CHEST PA

Both lung fields and hila are normal .

No obvious active pleuro-parenchymal lesion seen .

Both costophrenic and cardiophrenic angles are clear .

Both diaphragms are normal in position and contour .

Thoracic wall and soft tissues appear normal.

CONCLUSION :

No obvious abnormality seen

Printed on:08-03-2024 14:29

---End of the Report---

For 
Dr. VIGNESH K
MBBS, MD Radio-Diagnosis
Radiology

Apollo Health and Lifestyle Limited

(CIN - U85110TG2000PLC115819)

Regd. Office: 1-10-60/62, Ashoka Raghupathi Chambers, 5th Floor, Begumpet, Hyderabad, Telangana - 500 016.

Ph No: 040-4904 7777, Fax No: 4904 7744 | Email ID: enquiry@apollohl.com | www.apollohl.com

APOLLO CLINICS NETWORK KARNATAKA

Bangalore (Basavanagudi | Bellandur | Electronic City | Fraser Town | HSR Layout | Indira Nagar | JP Nagar | Kundalahalli | Koramangala | Sarjapur Road) **Mysore** (VV Mohalla)

Online appointments: www.apolloclinic.com

TO BOOK AN APPOINTMENT

 **1860 500 7788**

NAME:	Mr. NAGESH RAO
AGE / SEX:	43 YRS/ MALE
DATE:	08/03/2024
REFERRED BY:	ARCOFEMI

ABDOMINAL ULTRASONOGRAPHY REPORT

LIVER: appear normal in size and increased echogenicity. No focal lesion seen. The intra hepatic biliary and portal venous radicals are normal. Portal vein and CBD is normal

GALL BLADDER: moderately distended and appears normal. No abnormal wall thickening / pericholecystic fluid seen.

PANCREAS: Normal to the extent visualized.

SPLEEN: normal in size and echo texture. No focal lesion noted.

KIDNEYS: Both kidneys are normal in size and echo texture. Normal cortico-medullary differentiation is maintained. No calculus / hydronephrosis on both sides.

PELVIC ORGANS:

Urinary bladder is moderately distended and appears normal.

Prostate appear normal in size and echogenicity.

No free fluid in the abdomen and pelvis.

IMPRESSION:

- ***Grade I fatty liver.***

*To correlate clinically & with other investigations.
Not for medico-legal purpose*



DR. VIGNESH K

CONSULTANT RADIOLOGIST

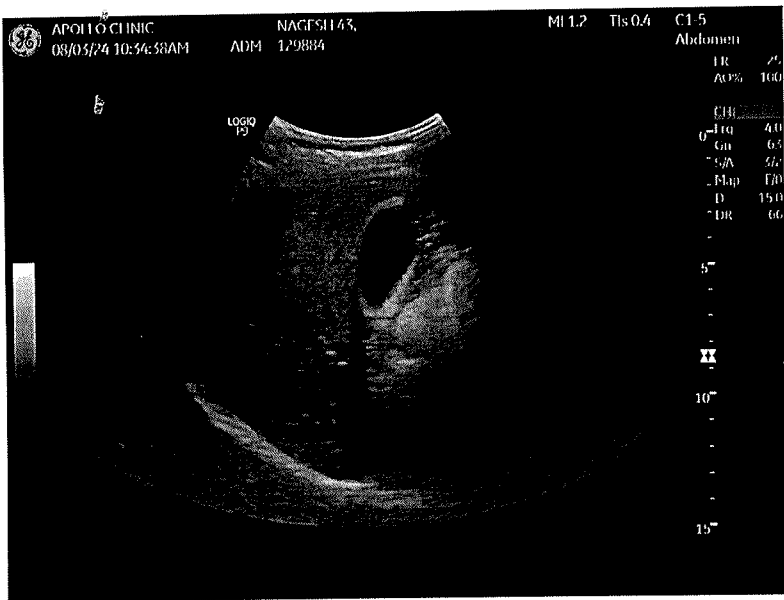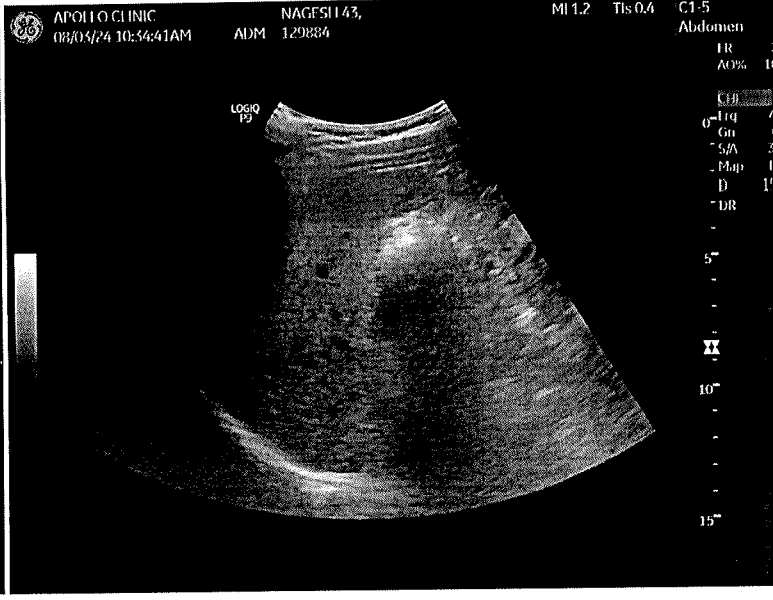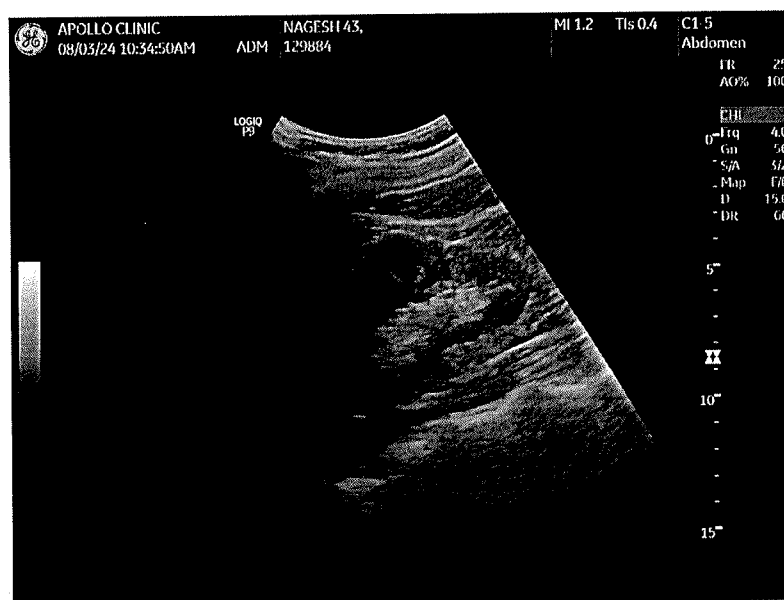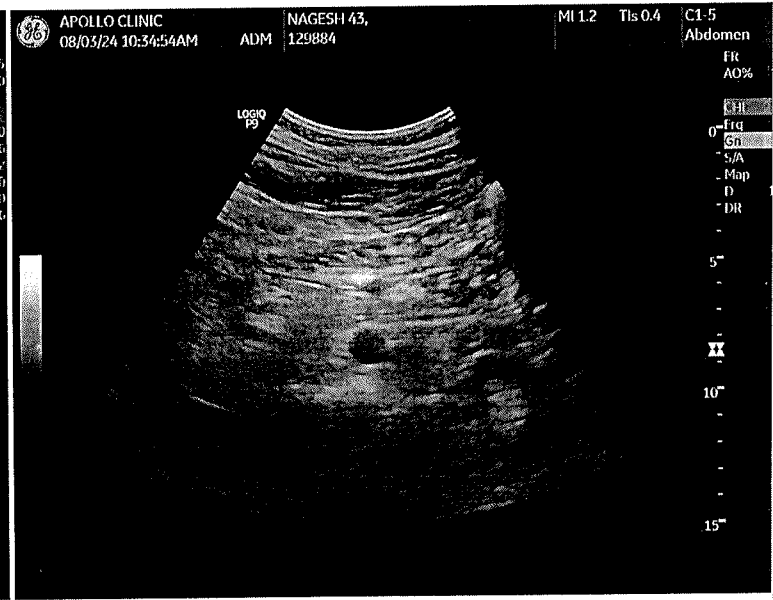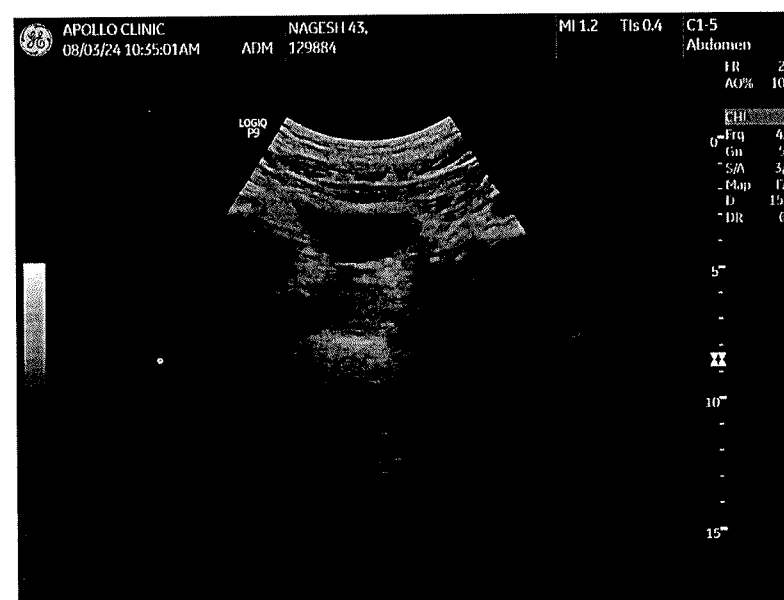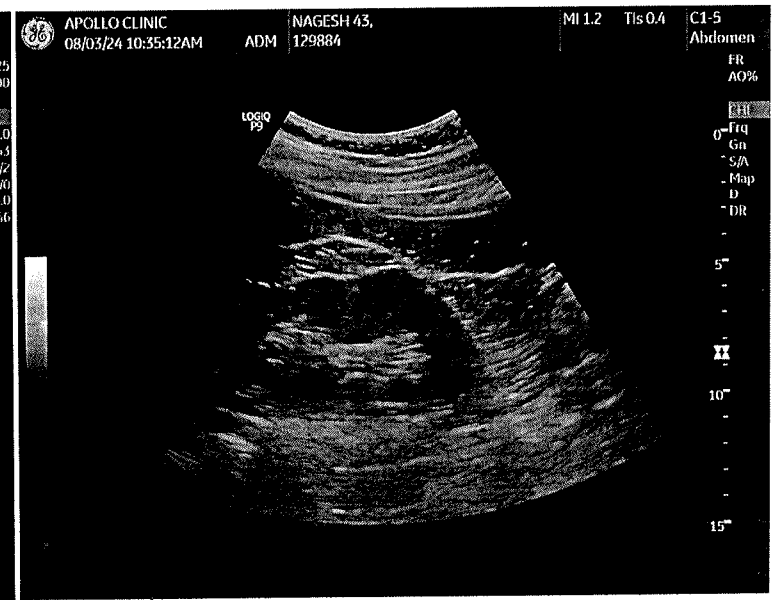

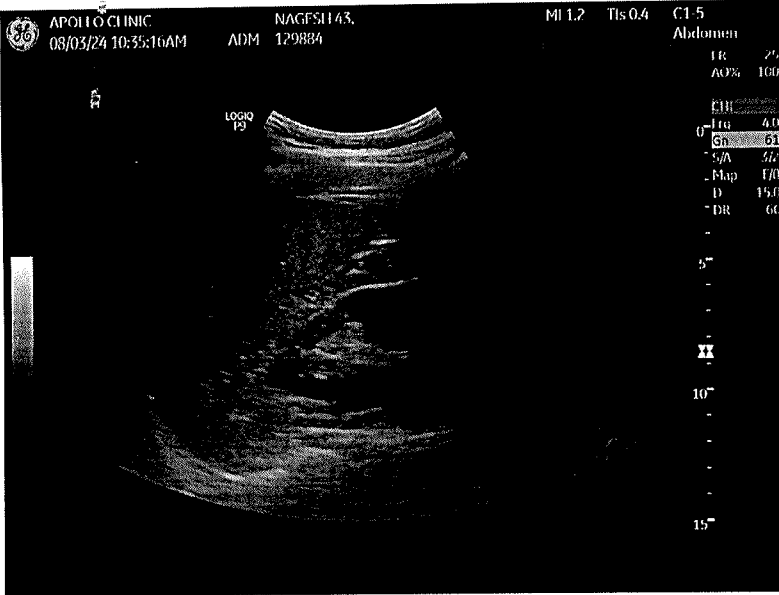

2-D ECHO-CARDIOGRAPHY DOPPLER & COLOUR DOPPLER REPORT

NAME : MR NAGESH RAO

DATE:08/03/2024

AGE/SEX: 43 Y/ M

REF : ARCOFEMI- MEDIWHEEL

UHID: 129884/03/38

*** MEASUREMENTS & FLOW VELOCITIES AS DEPICTED IN IMAGES OVERLEAF.

1. NORMAL VALVES.
2. NORMAL FLOW ACROSS ALL VALVES.
3. NO MR/ AR/ TR.
4. NORMAL GREAT VESSELS.
5. NORMAL SYSTEMIC VEINS & AT LEAST 3 PULMONARY VEINS SEEN DRAINING INTO LA.
6. NORMAL SIZED CHAMBERS.
7. NO REGIONAL WALL MOTION ABNORMALITIES.
8. INTACT SEPTAE (IVS & IAS).
9. GOOD LV & RV SYSTOLIC FUNCTION.
10. PERICARDIUM : NORMAL
11. NO OBVIOUS VEGETATION / CLOTS.



DR (CAPT.)S.V KRISHNA RAO

MD (PGI), DNB (Card)

Senior Consultant – Cardiologist

Reg No : ANP 19780000746KTK

To correlate with clinical findings & other relevant investigations .

Apollo Health and Lifestyle Limited

(CIN - U85110TG2000PLC115819)

Regd. Office: 1-10-60/62, Ashoka Raghupathi Chambers, 5th Floor, Begumpet, Hyderabad, Telangana - 500 016.

Ph No: 040-4904 7777, Fax No: 4904 7744 | Email ID: enquiry@apollohl.com | www.apollohl.com

APOLLO CLINICS NETWORK KARNATAKA

Bangalore (Basavanagudi | Bellandur | Electronic City | Fraser Town | HSR Layout | Indira Nagar | JP Nagar | Kundalahalli | Koramangala | Sarjapur Road) **Mysore** (VV Mohalla)

Online appointments: www.apolloclinic.com

TO BOOK AN APPOINTMENT

 **1860 500 7788**

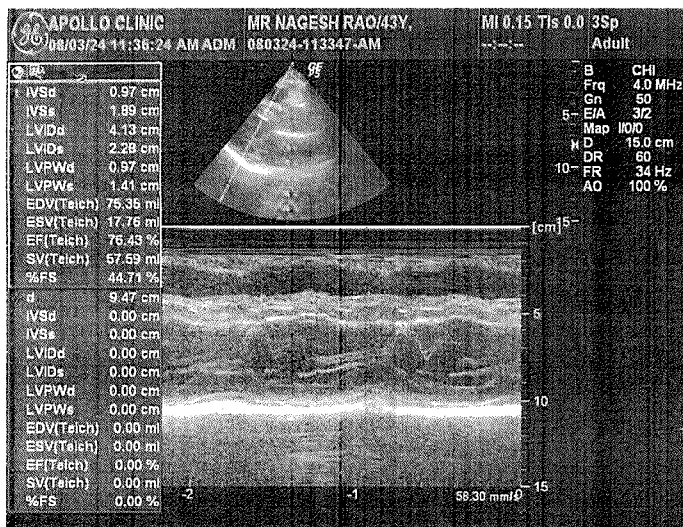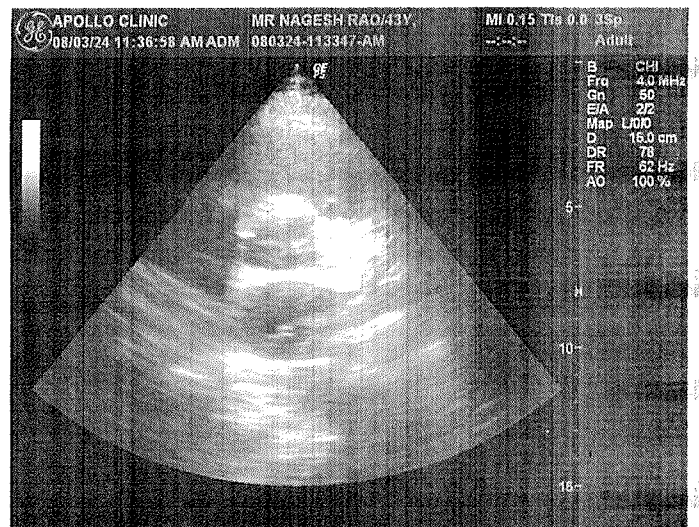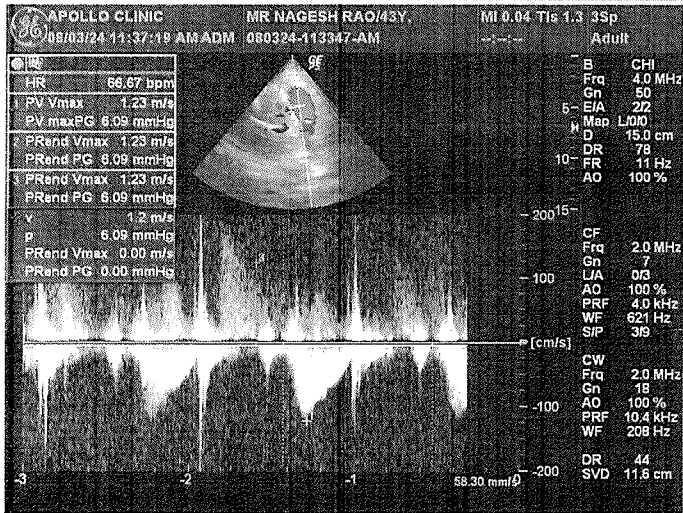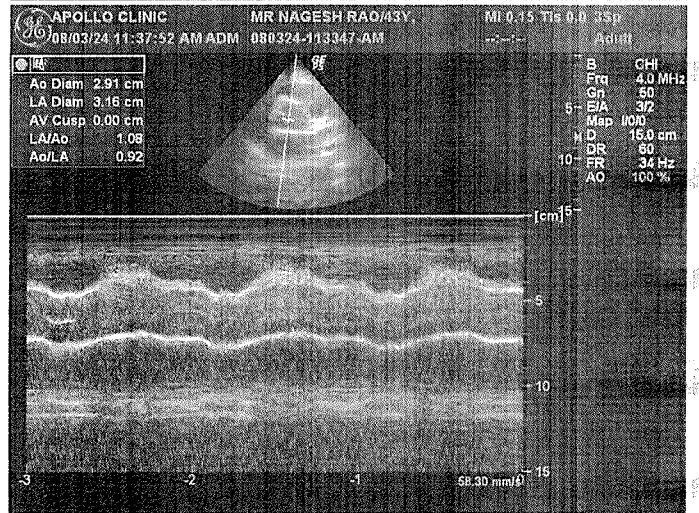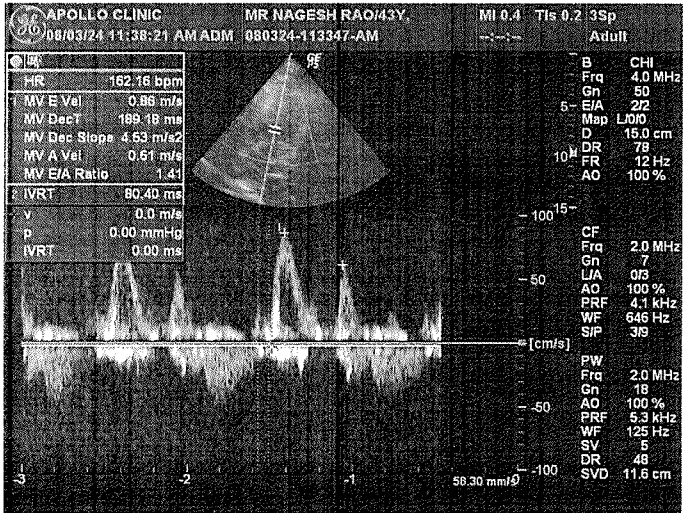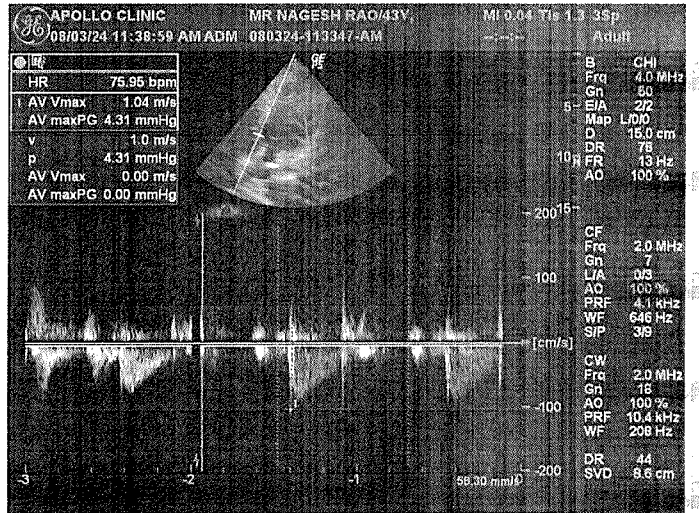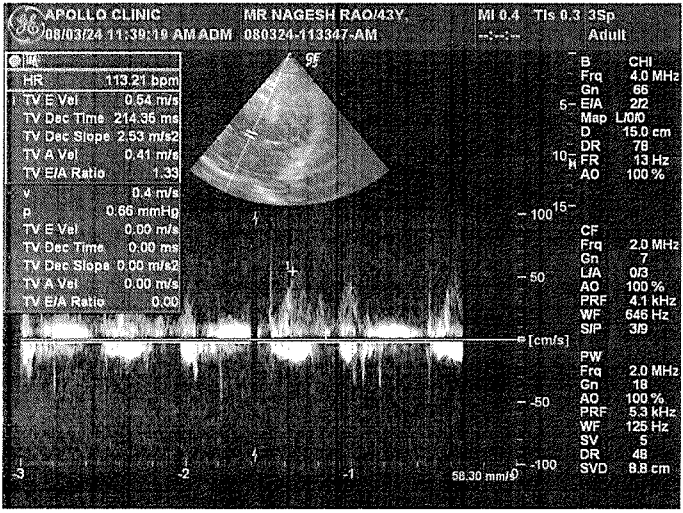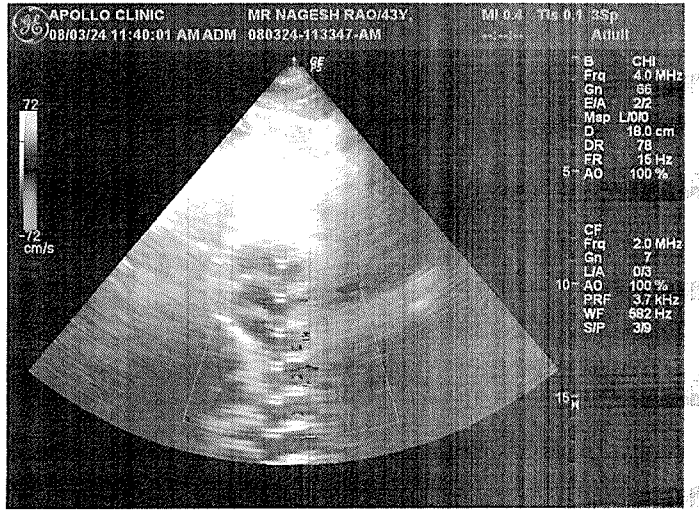



Apollo Clinic

Consent Form

Patient Name: Nagesh rao Age: 63 yrs

UHID Number: 129884 Company Name: Arcofami

I ~~Mr/Mrs/Ms~~ Nagesh rao Employee of Arcofami

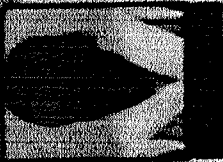


(Company) want to inform you that I am not getting the Diet & Dental & ENTJ opthal
consultation
test done which is a part of routine health check package.

Reason if any: Due to doctor not available

And I claim the above statement in my full consciousness.

Patient signature: Nagesh Rao Date: 8/3/2024


 Mr. [Redacted]
 Mr. [Redacted]
 DOB: 04/08/1980
 SEX: MALE
 7463 6897 9176
 7463 6897 9176
 7463 6897 9176


Signature of Holder

Signature of Authority

Bank of Maharashtra
 Branch: [Redacted]
 Account No: 173370
 B.G. No: [Redacted]



To,

The Coordinator,
Mediwheel (Arcofemi Healthcare Limited)
Helpline number: 011- 41195959

Dear Sir / Madam,

Sub: Annual Health Checkup for the employees of Bank of Baroda

This is to inform you that the following spouse of our employee wishes to avail the facility of Cashless Annual Health Checkup provided by you in terms of our agreement.

PARTICULARS OF HEALTH CHECK UP BENEFICIARY	
NAME	NAGESH RAO NAGESH RAO
DATE OF BIRTH	04-06-1980
PROPOSED DATE OF HEALTH CHECKUP FOR EMPLOYEE SPOUSE	08-03-2024
BOOKING REFERENCE NO.	23M173370100096280S
SPOUSE DETAILS	
EMPLOYEE NAME	MS. BAI MEERA
EMPLOYEE EC NO.	173370
EMPLOYEE DESIGNATION	SWACHHTA SAHAYAK EVAM SAHAYAK
EMPLOYEE PLACE OF WORK	BANGALORE,ELECTRONIC CITY GENN
EMPLOYEE BIRTHDATE	04-07-1983

This letter of approval / recommendation is valid if submitted along with copy of the Bank of Baroda employee id card. This approval is valid from **04-03-2024** till **31-03-2024**.The list of medical tests to be conducted is provided in the annexure to this letter. Please note that the said health checkup is a **cashless facility** as per our tie up arrangement. We request you to attend to the health checkup requirement of our employee's spouse and accord your top priority and best resources in this regard. The EC Number and the booking reference number as given in the above table shall be mentioned in the invoice, invariably.

We solicit your co-operation in this regard.

Yours faithfully,

Sd/-

Chief General Manager
HRM Department
Bank of Baroda

(Note: This is a computer generated letter. No Signature required. For any clarification, please contact Mediwheel (Arcofemi Healthcare Limited))



SUGGESTIVE LIST OF MEDICAL TESTS

FOR MALE	FOR FEMALE
CBC	CBC
ESR	ESR
Blood Group & RH Factor	Blood Group & RH Factor
Blood and Urine Sugar Fasting	Blood and Urine Sugar Fasting
Blood and Urine Sugar PP	Blood and Urine Sugar PP
Stool Routine	Stool Routine
Lipid Profile	Lipid Profile
Total Cholesterol	Total Cholesterol
HDL	HDL
LDL	LDL
VLDL	VLDL
Triglycerides	Triglycerides
HDL / LDL ratio	HDL / LDL ratio
Liver Profile	Liver Profile
AST	AST
ALT	ALT
GGT	GGT
Bilirubin (total, direct, indirect)	Bilirubin (total, direct, indirect)
ALP	ALP
Proteins (T, Albumin, Globulin)	Proteins (T, Albumin, Globulin)
Kidney Profile	Kidney Profile
Serum creatinine	Serum creatinine
Blood Urea Nitrogen	Blood Urea Nitrogen
Uric Acid	Uric Acid
HBA1C	HBA1C
Routine urine analysis	Routine urine analysis
USG Whole Abdomen	USG Whole Abdomen
General Tests	General Tests
X Ray Chest	X Ray Chest
ECG	ECG
2D/3D ECHO / TMT	2D/3D ECHO / TMT
Stress Test	Thyroid Profile (T3, T4, TSH)
PSA Male (above 40 years)	Mammography (above 40 years) and Pap Smear (above 30 years).
Thyroid Profile (T3, T4, TSH)	Dental Check-up consultation
Dental Check-up consultation	Physician Consultation
Physician Consultation	Eye Check-up consultation
Eye Check-up consultation	Skin/ENT consultation
Skin/ENT consultation	Gynaec Consultation