

Dr. Nikhat Siddiqui
M.B.B.S., M.S. (Obst. & Gynae.)
Consultant Gynaecologist & Obstetrician
Mob. : 9839601544

Mrs Shanti'

10/2/24

31yrs.

LMP - 28 Jan

Pap smear
taken
Eto Cx

P/S
Cx (N)

R.

Clunda zole Vg
suppositor
x3do

Tb DVN Plus
sos.



Mrs. Anita / Jyoti

Yes

- 1st. 600/1000x180 6/6*
- 2nd. 600/1000x180 6/6*

(Dislaint)

No

- Me*
- Me*

Colour Vision

Yes

Rx

no actual intervention

डॉ. सुनिया दमले
एमबीबीएस, डीएनओबीओ
यूपीओ राजस्थान नं० 4484

85 bpm
-- / -- mmHg

QRS : 82 ms
 QT / QTcBaz : 360 / 428 ms
 PR : 128 ms
 P : 40 ms
 RR / PP : 704 / 705 ms
 P / QRS / T : 73 / 28 / 5 degrees

Technician:
 Ordering Ph:
 Referring Ph:
 Attending Ph:

mbs Sumsa
 M1' 158cm
 m. 85kg

Order Number:
 Indication:
 Medication 1:
 Medication 2:
 Medication 3:



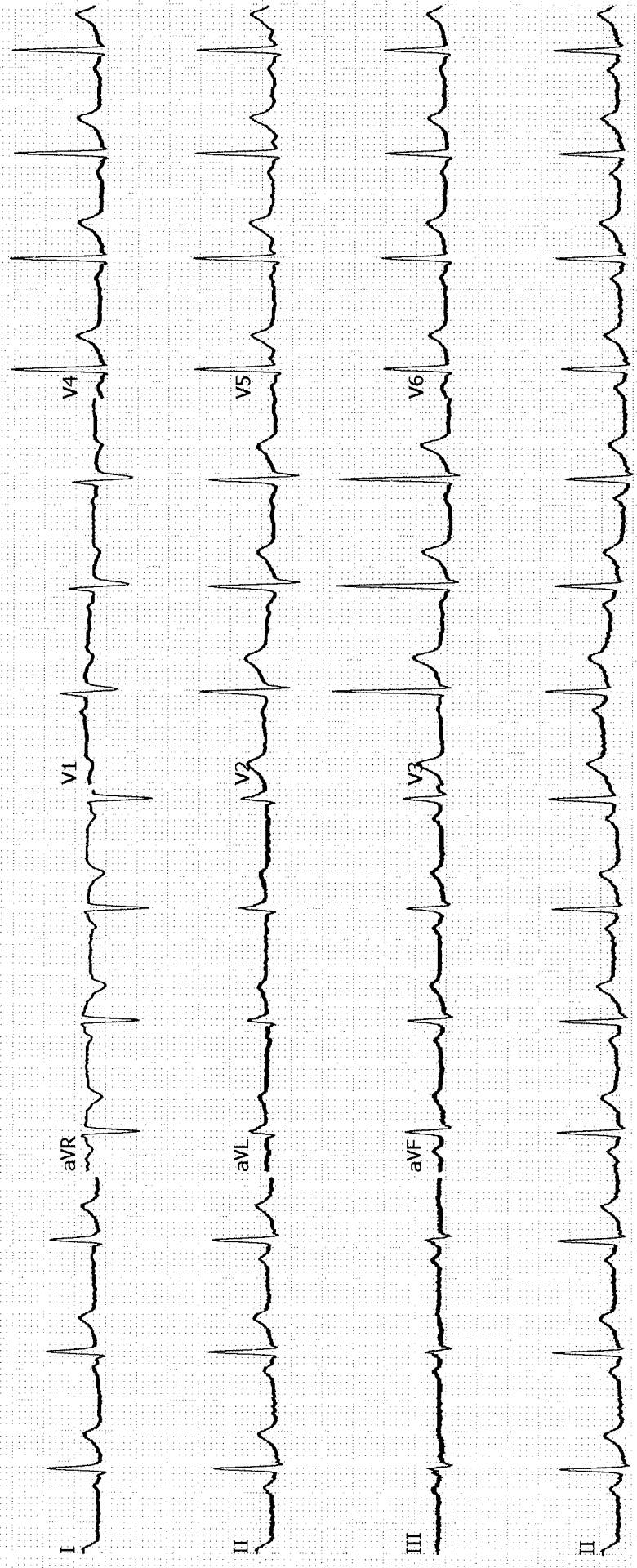

Patient Name : Mrs. SMRITI PRAKASH

Age : 31 Y F

UHID : SKAN.00001329.11

OP Visit No : SKANOPV161746

Reported on : 10-02-2024 11:47

Printed on : 10-02-2024 11:47

Adm/Consult Doctor :

Ref Doctor : SELF

DEPARTMENT OF RADIOLOGY

X-RAY CHEST PA

Both lung fields and hila are normal .

No obvious active pleuro-parenchymal lesion seen .

Both costophrenic and cardiophrenic angles are clear .

Both diaphragms are normal in position and contour .

Thoracic wall and soft tissues appear normal.

CONCLUSION :

No obvious abnormality seen

ULTRASOUND - WHOLE ABDOMEN

Liver- normal in size shape & echogenicity . No focal lesions. Intra hepatic biliary radicles not dilated. Portal vein is normal in course and caliber.

Gall Bladder- Normal in distension and wall thickness.No sizeable calculus or mass lesion.

CBD normal in course, caliber & clear in visualized region.

Pancreas - Normal in size, shape and echogenicity. No sizeable mass lesion.Main Pancreatic duct not dilated.

Spleen -normal in size, shape and echogenicity. No focal lesion. Splenic vein at hilum is normal caliber.

Retroperitoneum –obscured by bowel gas..

Bilateral Kidney -Normal in size, shape, position and echogenicity. Corticomedullary differentiation preserved.

Pelviccalyceal system not dilated.No calculus or mass lesion. Bilateral ureter not dilated.

Urinary Bladder – is empty. Pelvic organs could not be commented.

No evidence of ascites.

Patient Name : Mrs. SMRITI PRAKASH

Age : 31 Y F

UHID : SKAN.0000132911

OP Visit No : SKANOPV161746

Reported on : 10-02-2024 11:47

Printed on : 10-02-2024 11:47

Adm/Consult Doctor :

Ref Doctor : SELF

IMPRESSION:

No significant abnormality seen on this study.

Suggest – clinical correlation.

(The sonography findings should always be considered in correlation with the clinical and other investigation finding where applicable.) It is only a professional opinion, Not valid for medico legal purpose.

Printed on:10-02-2024 11:47

---End of the Report---



Dr. DUSHYANT KUMAR VARSHNEY
MD, DNB
Radiology

Patient Name :- MS SMRITI PRAKASH	Date :- 10 February 2024
Referred By :- MHC	Age/Sex: 31Y/FEMALE
IPD/OPD:- OPD	

HEART STATION ECHO REPORT

PROCEDURES:	M-MODE/2D/DOPPLER/COLOR/CONTRAST	B.S.A. M ²
MEASUREMENTS:		NORMAL
Aortic root diameter	2.4	2.0-3.7 cm < 2.2 cm
Aortic valve opening	1.8	1.5-2.6 cm
Right ventricular dimension	2.5	0.7-2.6 cm < 1.4 cm / M ²
Right atrial dimension	3.3	0.3-2.9 cm
Left atrial dimension	2.8	1.9-4.0 cm < 2.2 cm / M ²
Left ventricular ED dimension	4.0	3.7-5.6 cm < 3.2 cm / M ²
Left ventricular ES dimension	2.6	2.2-4.0 cm
Interventricular septal thickness	ED 1.0 ES 1.8	0.6-1.2 cm
Left vent PW thickness	ED 1.0 ES 1.3	0.5-1.0 cm

INDICES OF LEFT VENTRICLE FUNCTION

LV Ejection Fraction 60% 60-62%

DOPPLER

MV	90	Cm/sec	MR	Nil
AoV	111	Cm/sec	AR	Nil
TV	85	Cm/sec	TR	Nil
PV	72	Cm/sec	PR	Nil

FINAL DIAGNOSIS:

- Normal cardiac chamber dimensions.
 - No regional wall motion abnormality.
 - LVEF 60%
 - Normal valves and flows.
 - No evidence of pericardial effusion.
 - No evidence of RHD/ASD/VSD/PDA.
 - No LA/LV, Clot/Vegetation/mass
- (Kindly correlate clinically and further investigation)



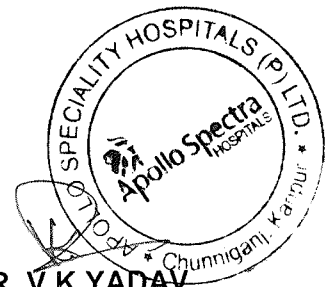

DR. V K YADAV
MD, DM (Cardiology)
Consultant Cardiologist

Please correlate clinically

Kindly Note

✦ *Please intimate us for any typing mistakes and send the report for correction within 7 days*

The science of Radiological diagnosis is based on the interpretation of various shadows produced by both the normal and abnormal tissues and are not always conclusive. Further biochemical and radiological investigations & clinical correlation is required to enable the clinician to reach the final diagnosis

DEPARTMENT OF LABORATORY SERVICES

Patient Name : Mrs. SMRITI PRAKASH
UHID/MR No. : SKAN.0000132911
Sample Collected on : 10-02-2024 11:05
LRN# : LAB13338467
Ref Doctor : SELF
Package Name : ARCOFEMI - MEDIWHEEL - FULL BODY
 HEALTH ANNUAL PLUS CHECK - FEMALE - 2D
 ECHO - PAN INDIA - FY2324
Emp/Auth/TPA ID : 352806
Sponsor Name : ARCOFEMI HEALTHCARE LIMITED
Age / Gender : 31Y/Female
OP Visit No : SKANOPV161746
Reported on : 10-02-2024 14:23
Specimen : Blood(EDTA)
Adm/Consult Doctor :

DEPARTMENT OF LABORATORY MEDICINE

<u>TEST NAME</u>	<u>RESULT</u>	<u>BIOLOGICAL REFERENCE INTERVALS</u>	<u>UNITS</u>
HEMOGRAM + PERIPHERAL SMEAR			
Hemoglobin Method: Cyanide Photometric	10.3*	11.5 - 15	g/dL
RBC Count Method: Electrical Impedance	3.85	3.8 - 4.8	millions/cu mm
Haematocrit Method: Calculated	31.1*	36 - 46	%
MCV Method: Calculated	80.8*	83 - 101	fl
MCH Method: Calculated	26.8*	27 - 32	pg
MCHC Method: Calculated	33.1	31.5 - 34.5	g/dl
RDW	15.3*	11.6 - 14	%
Platelet Count Method: Electrical Impedance	1.50	1.5 - 4.1	lakhs/cumm
TLC Count Method: Electrical Impedance	9100	4000 - 11000	cells/cumm



Results are to be correlated clinically

NOTE : All pathological test have technical limitations which may at times cause interpretative errors. Clinical correlation and pathological co-relation is necessary. In case of any discrepancy, results may be reviewed and repeat investigation is advised. Typographical errors should be reported immediately for correction. The report is not valid for medico legal purpose.

Excel Hospitals (P) Ltd.

Dr. SATINDER SINGH
 Apollo Spectra Hospitals
 Chunniganj, Kanpur - 208001
 Ph. 0512-2555991, 2555992
 Email : excelhospitals@gmail.com
 Emergency No. 9935577550

DEPARTMENT OF LABORATORY SERVICES

Patient Name : Mrs. SMRITI PRAKASH	Age / Gender : 31Y/Female
UHID/MR No. : SKAN.0000132911	OP Visit No : SKANOPV161746
Sample Collected on : 10-02-2024 11:05	Reported on : 10-02-2024 14:23
LRN# : LAB13338467	Specimen : Blood(EDTA)
Ref Doctor : SELF	
Package Name : ARCOFEMI - MEDIWHEEL - FULL BODY HEALTH ANNUAL PLUS CHECK - FEMALE - 2D ECHO - PAN INDIA - FY2324	
Emp/Auth/TPA ID : 352806	Adm/Consult Doctor :
Sponsor Name : ARCOFEMI HEALTHCARE LIMITED	

Differential Leucocyte Count(Fluorescence Flow Cytometry / VCS Technology)

Neutrophils	70	40 - 80	%
Lymphocytes	25	20 - 40	%
Monocytes	02	2 - 10	%
Eosinophils	03	1-6	%
Basophils	00	0-2	%
Erythrocyte Sedimentation Rate (ESR) Method: Westergrens Method.	18	0 - 20	mm/hr

<u>TEST NAME</u>	<u>RESULT</u>	<u>BIOLOGICAL REFERENCE INTERVALS</u>	<u>UNITS</u>
------------------	---------------	---------------------------------------	--------------

BLOOD GROUP ABO AND RH FACTOR

ABO Method: Microplate Hemagglutination	O
Rh (D) Type: Method: Microplate Hemagglutination	POSITIVE

End of the report



Results are to be correlated clinically

NOTE : All pathological test have technical limitations when Technician/Technologist interpretative errors. Clinical/Pathological co-relation is necessary. In case of any discrepancy, results may be reviewed and repeat investigation is advised. Typographical errors should be reported immediately for correction. The report is not valid for medico legal purpose.

Excel Hospitals (P) Ltd.

Dr. SATINDER SINGH
SUSH, Chunniganj, Kanpur - 208001
MD Ph. 0512-2555991, 2555992
Email : excelhospitals@gmail.com
Pathology emergency No. 9935577550

DEPARTMENT OF LABORATORY SERVICES

Patient Name : Mrs. SMRITI PRAKASH
UHID/MR No. : SKAN.0000132911
Sample Collected on : 10-02-2024 11:05
LRN# : LAB13338467
Ref Doctor : SELF
Emp/Auth/TPA ID : 352806
Sponsor Name : ARCOFEMI HEALTHCARE LIMITED

Age / Gender : 31Y/Female
OP Visit No : SKANOPV161746
Reported on : 10-02-2024 14:26
Specimen : Blood(EDTA)
Adm/Consult Doctor :

DEPARTMENT OF LABORATORY MEDICINE

PERIPHERAL SMEAR

Methodology : Microscopic
RBC : Normocytic Normochromic Normocytic Hypochromic.
WBC : within normal limits. DLC is as mentioned.
Platelets : Adequate in Number
Parasites : No Haemoparasites seen
IMPRESSION : Normocytic normochromic Normocytic Hypochromic Anemia.
Note/Comment : Please Correlate clinically

End of the report



Results are to be correlated clinically

Lab Technician / Technologist

NOTE: All pathological test have technical limitations which may at times cause interpretative errors. Collaborative clinical pathological co-relation is necessary. In case of any discrepancy, results may be reviewed and repeat investigation is advised. Typographical errors should be reported immediately for correction. The report is not valid for medico legal purpose.


Dr. SATINDER SINGH
Excel Hospitals (P) Ltd.
MD

141881 Chunniganj, Kanpur - 208001
Ph. 0512-2555991, 2555992
Email : excelhospitals@gmail.com
❖ Emergency No. 9935577550

DEPARTMENT OF LABORATORY SERVICES

Patient Name : Mrs. SMRITI PRAKASH	Age / Gender : 31Y/Female
UHID/MR No. : SKAN.0000132911	OP Visit No : SKANOPV161746
Sample Collected on : 10-02-2024 15:07	Reported on : 10-02-2024 16:32
LRN# : LAB13338467	Specimen : Plasma(PP)
Ref Doctor : SELF	
Package Name : ARCOFEMI - MEDIWHEEL - FULL BODY HEALTH ANNUAL PLUS CHECK - FEMALE - 2D ECHO - PAN INDIA - FY2324	
Emp/Auth/TPA ID : 352806	Adm/Consult Doctor :
Sponsor Name : ARCOFEMI HEALTHCARE LIMITED	

DEPARTMENT OF LABORATORY MEDICINE

<u>TEST NAME</u>	<u>RESULT</u>	<u>BIOLOGICAL REFERENCE INTERVALS</u>	<u>UNITS</u>
GLUCOSE, POST PRANDIAL (PP), 2 HOURS (POST MEAL)			
GLUCOSE - SERUM / PLASMA (POST PRANDIAL) Method: Glucose Oxidase-Peroxidase	102	70 - 140	mg/dl
GLUCOSE, FASTING			
FASTING SUGAR Method: GOD-PAP	84	70 - 110	mg/dl
GAMMA GLUTAMYL TRANSFERASE (GGT)			
GAMMA GT Method: Kinetic Photometric	19	< 38	U/L
RENAL PROFILE/RENAL FUNCTION TEST (RFT/KFT)			
CREATININE - SERUM / PLASMA Method: Jaffe's Kinetic	0.8	0.55 - 1.02	mg/dl
URIC ACID - SERUM Method: Modified Uricase	5.4	2.6 - 6.0	mg/dl
UREA - SERUM/PLASMA Method: Urease with indicator dye	25	Female: 15 - 36	mg/dl
CALCIUM Method: O-Cresolphthalein complexone	8.66	8.5 - 10.1	mg/dl



Results are to be correlated clinically

NOTE : All pathological test have technical limitations which may lead to interpretative errors. In case of any discrepancy, results may be reviewed and repeat investigation is advised. Typographical errors should be reported immediately for correction. The report is not valid for medico legal purpose.

Excel Hospitals (P) Ltd.

Dr. SATINDER SINGH
 14/138, Chunniganj, Kanpur - 208001
SONI Ph. 0512-2555991, 2555992
MD Email : excelhospitals@gmail.com
 Pathology * Emergency No. 9935577550

DEPARTMENT OF LABORATORY SERVICES

Patient Name : Mrs. SMRITI PRAKASH
UHID/MR No. : SKAN.0000132911
Sample Collected on : 10-02-2024 15:07
LRN# : LAB13338467
Ref Doctor : SELF
Package Name : ARCOFEMI - MEDIWHEEL - FULL BODY
 HEALTH ANNUAL PLUS CHECK - FEMALE - 2D
 ECHO - PAN INDIA - FY2324
Emp/Auth/TPA ID : 352806
Sponsor Name : ARCOFEMI HEALTHCARE LIMITED
Age / Gender : 31Y/Female
OP Visit No : SKANOPV161746
Reported on : 10-02-2024 16:32
Specimen : Plasma(PP)
Adm/Consult Doctor :

BUN Method: Urease with indicator dye	11.66	7-17	mg/dl
PHOSPOHORUS Method: Phosphomolybdate -UV	7.39*	2.5 - 4.5	mg/dl
ELECTROLYTES (Na) Method: ISE-Direct	141	135 - 145	meq/L
ELECTROLYTES (K) Method: ISE-Direct	4.6	3.5 - 5.1	meq/L
LIVER FUNCTION TEST (LFT)			
BILIRUBIN TOTAL Method: Azobilirubin/dyphylline	1.12	0.2 - 1.3	mg/dL
BILIRUBIN (DIRECT) Method: Dual Wavelength Spectrophotometric	0.25	Adults: 0.0 - 0.3 Neonates: 0.0 - 0.6	mg/dL
BILIRUBIN UNCONJUGATED(INDIRECT) Method: Dual Wavelength Spectrophotometric	0.87	0.0 - 1.1	mg/dL
ALBUMIN Method: Bromocresol Green dye binding	4.4	3.0 - 5.0	g/dL
PROTEIN TOTAL Method: Biuret Reaction	7.3	6.0 - 8.2	g/dL
AST (SGOT) Method: Kinetic (Leuco dye) with P 5 P	18	14 - 36	U/L
GLOBULINN Method: Calculation	2.9	2.8 - 4.5	



Results are to be correlated clinically

NOTE : All pathological test have technical limitations when technician/technologist interpretative errors. Clinical/Pathological co-relation is necessary. In case of any discrepancy, results may be reviewed and repeat investigation is advised. Typographical errors should be reported immediately for correction. The report is not valid for medico legal purpose.

Excel Hospitals (P) Ltd.

Dr. SATINDER SINGH
 14/138, Chunniganj, Kanpur - 208001
 SONI Ph. 0512-2555991, 2555992
 Mail : excelhospitals@gmail.com
 Pathology Emergency No. 9935577550

DEPARTMENT OF LABORATORY SERVICES

Patient Name : Mrs. SMRITI PRAKASH	Age / Gender : 31Y/Female
UHID/MR No. : SKAN.0000132911	OP Visit No : SKANOPV161746
Sample Collected on : 10-02-2024 15:07	Reported on : 10-02-2024 16:32
LRN# : LAB13338467	Specimen : Plasma(PP)
Ref Doctor : SELF	
Package Name : ARCOFEMI - MEDIWHEEL - FULL BODY HEALTH ANNUAL PLUS CHECK - FEMALE - 2D ECHO - PAN INDIA - FY2324	
Emp/Auth/TPA ID : 352806	Adm/Consult Doctor :
Sponsor Name : ARCOFEMI HEALTHCARE LIMITED	

ALT(SGPT)	22	9 - 52		U/L
LIPID PROFILE				
CHOLESTEROL	166	<200 - Desirable 200-239 - Borderline High >=240 - High		mg/dL
Method: CHOD-End Point POD (Enzymatic)				
HDL	49	<40 - Low >=60 - High		mg/dL
Method: Direct Measure PEG				
LDL	90.2	< 100 - Optimal 100-129 - Near Optimal & Above Optimal		
Method: Calculation Friedewald's Formula				
TRIGLYCERIDES	134	Normal : <150 Border High : 150 - 199 High : 200 - 499 Very High : >= 500		mg/dl
Method: Enzymatic GPO/POD/End Point				
		Note: Overnight fasting of 10-12hrs is recommended to avoid fluctuations in Lipid Profile.		
VLDL	26.8	10-40		mg/dL
Method: Calculated				

End of the report



Results are to be correlated clinically

NOTE : All pathological test have technical limitations which may at times cause interpretative errors. Clinical correlation and pathological co-relation is necessary. In case of any discrepancy, results may be reviewed and repeat investigation is advised. Typographical errors should be reported immediately for correction. The report is not valid for medico legal purpose.

Excel Hospitals (P) Ltd.

Dr. SATINDER SINGH
 14/138, Chunniganj, Kamapur - 208001
SONI Ph. 0512-2555991, 2555992
 Email : excelhospitals@gmail.com
 Pathology * Emergency No. 9935577550

DEPARTMENT OF LABORATORY SERVICES

Patient Name :	Mrs. SMRITI PRAKASH	Age / Gender :	31Y/Female
UHID/MR No. :	SKAN.0000132911	OP Visit No :	SKANOPV161746
Sample Collected on :	10-02-2024 11:05	Reported on :	10-02-2024 16:34
LRN# :	LAB13338467	Specimen :	Blood(bio/EDTA)
Ref Doctor :	SELF		
Package Name :	ARCOFEMI - MEDIWHEEL - FULL BODY HEALTH ANNUAL PLUS CHECK - FEMALE - 2D ECHO - PAN INDIA - FY2324		
Emp/Auth/TPA ID :	352806	Adm/Consult Doctor :	
Sponsor Name :	ARCOFEMI HEALTHCARE LIMITED		

DEPARTMENT OF LABORATORY MEDICINE

<u>TEST NAME</u>	<u>RESULT</u>	<u>BIOLOGICAL REFERENCE INTERVALS</u>	<u>UNITS</u>
HbA1c, GLYCATED HEMOGLOBIN			
HbA1c, GLYCATED HEMOGLOBIN Method:HPLC	4.9	<=5.6:Non-Diabetic 5.7-6.4: Prediabetes (Increased Risk for Diabetes) >=6.5: Diabetes Mellitus Note: In absence of unequivocal Hyperglycemia and the presence of discordant fasting, post prandial or Random Glucose values, result should be confirmed by repeat test(ADA Guidelines 2015)	%
eAG (estimated Average Glucose) Method: Calculated	93.93		mg/dL

End of the report



Results are to be correlated clinically

NOTE : All pathological test have technical limitations which may at times be interpretative errors. Clinical and pathological co-relation is necessary. In case of any discrepancy, results may be reviewed and repeat investigation is advised. Typographical errors should be reported immediately for correction. The report is not valid for medico legal purpose.

Excel Hospitals (P) Ltd.
 Dr. SATINDER SINGH
 140381 Chunniganj, Kanpur - 208001
 Ph. 0512-2555991, 2555992
 Email : excelhospitals@gmail.com
 Pathology Emergency No. 9935577550

DEPARTMENT OF LABORATORY SERVICES

Patient Name : Mrs. SMRITI PRAKASH	Age / Gender : 31Y/Female
UHID/MR No. : SKAN.0000132911	OP Visit No : SKANOPV161746
Sample Collected on : 10-02-2024 11:05	Reported on : 10-02-2024 16:37
LRN# : LAB13338467	Specimen : Urine
Ref Doctor : SELF	
Package Name : ARCOFEMI - MEDIWHEEL - FULL BODY HEALTH ANNUAL PLUS CHECK - FEMALE - 2D ECHO - PAN INDIA - FY2324	
Emp/Auth/TPA ID : 352806	Adm/Consult Doctor :
Sponsor Name : ARCOFEMI HEALTHCARE LIMITED	

DEPARTMENT OF LABORATORY MEDICINE

<u>TEST NAME</u>	<u>RESULT</u>	<u>BIOLOGICAL REFERENCE INTERVALS</u>	<u>UNITS</u>
COMPLETE URINE EXAMINATION			
Color:	Straw	Pale Yellow	
Specific Gravity Method: Indicator Method	1.020	1.005 - 1.035	
Transparency:	Clear	Clear	
Protein : Method: Indicator Method	Nil	Nil	
Glucose: Method: Glucose Oxidase	Absent	Nil	
pH Method: Indicator Method	6.0 (Acidic)	4.6 - 8	
DEPOSITS:	Absent		
WBC/Pus Cells	Nil	0-5	/hpf
Tc/Sqc(Transitional/Squamous epithelial cells)	4-6	2-3	/hpf

Results are to be correlated clinically

NOTE : All pathological test have technical limitations which may lead to interpretative errors. A clinical pathological co-relation is necessary. In case of any discrepancy, results may be reviewed and repeat investigation is advised. Typographical errors should be reported immediately for correction. The report is not valid for medico legal purpose.



Excel Hospitals (P) Ltd.
Dr. SATINDER SINGH

SONB, Chunniganj, Kanpur - 208001
MD Ph. 0512-2555991, 2555992
Email : excelhospitals@gmail.com
Pathology Emergency No. 9935577550

DEPARTMENT OF LABORATORY SERVICES

Patient Name : Mrs. SMRITI PRAKASH	Age / Gender : 31Y/Female
UHID/MR No. : SKAN.0000132911	OP Visit No : SKANOPV161746
Sample Collected on : 10-02-2024 11:05	Reported on : 10-02-2024 16:37
LRN# : LAB13338467	Specimen : Urine
Ref Doctor : SELF	
Package Name : ARCOFEMI - MEDIWHEEL - FULL BODY HEALTH ANNUAL PLUS CHECK - FEMALE - 2D ECHO - PAN INDIA - FY2324	
Emp/Auth/TPA ID : 352806	Adm/Consult Doctor :
Sponsor Name : ARCOFEMI HEALTHCARE LIMITED	

RBC	Nil	0 - 2	/hpf
Crystals:	Nil		
Casts:	Nil		/hpf

End of the report

Results are to be correlated clinically

NOTE : All pathological test have technical limitations which may at times cause interpretative errors. Local pathological co-relation is necessary. In case of any discrepancy, results may be reviewed and repeat investigation is advised. Typographical errors should be reported immediately for correction. The report is not valid for medico legal purpose.

Excel Hospitals (P) Ltd.
Dr. SATINDER SINGH

SONB, Chunniganj, Kanpur - 208001
MD. Ph. 0512-2555991, 2555992
Email : excelhospitals@gmail.com
Pathology Emergency No. 9935577550



SONI DIAGNOSTICS

118/572, KAUSHALPURI, GUMTI NO. 5, KANPUR - 208012

Ph. : 0512-2219667, 8858154254

e-mail : sonidiagnostics01@gmail.com

Patient Name : MRS. SAMRITI PRAKASH

Age / Gender : 31 years / Female

Patient ID : 44768

Source : Excel Hospital

Referral : SELF

Collection Time : 10/02/2024, 05:16 p.m.

Reporting Time : 10/02/2024, 07:34 p.m.

Sample ID :



240410043

Test Description	Value(s)	Reference Range	Unit(s)
------------------	----------	-----------------	---------

T3, T4, TSH

SAMPLE TYPE : SERUM

T3 Method : CLIA	0.98	0.79 - 1.58	ng/mL
T4 Method : CLIA	7.86	5.2-12.7	µg/dL
TSH Method : CLIA	3.40	0.3-4.5	µIU/mL

Interpretation

TSH	T4	T3	INTERPRETATION
HIGH	NORMAL	NORMAL	MILD (SUBCLINICAL)HYPOTHYROIDISM
HIGH	LOW OR NORMAL	LOW OR NORMAL	HYPOTHYROIDISM
LOW	NORMAL	NORMAL	MILD (SUBCLINICAL)HYPERTHYROIDISM
LOW	HIGH OR NORMAL	HIGH OR NORMAL	HYPERTHYROIDISM
LOW	LOW OR NORMAL	LOW OR NORMAL	NON-THYROIDAL ILLNESS: RARE PITUITARY (SECONDARY)HYPOTHYROIDISM

****END OF REPORT****

All the reports have to be correlated clinically. If the result of the tests are unexpected, the patient is advised to contact the lab immediately for a recheck.



Dr. S.S.Soni
M.D. (PATHOLOGY)



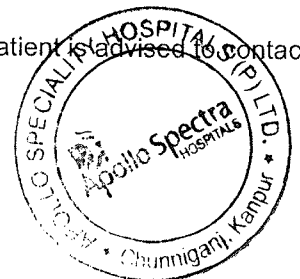

All diagnostic tests have limitations & clinical interpretation should not be solely based on single investigation. Clinical correlation and further relevant investigations advised if warranted. Any discrepancies in test results should be notified within 24 hours. This report is not valid for medicolegal purpose.



SONI DIAGNOSTICS

118/572, KAUSHALPURI, GUMTI NO. 5, KANPUR - 208012

Ph. : 0512-2219667, 8858154254

e-mail : sonidiagnostics01@gmail.com

Patient Name : MRS. SAMRITI PRAKASH

Age / Gender : 31 years / Female

Patient ID : 44836

Source : Excel Hospital

Referral : SELF

Collection Time : 11/02/2024, 03:39 p.m.

Reporting Time : 12/02/2024, 05:03 p.m.

Sample ID :



240420029

PAP Smear Cytology

Reference Number :

SD 46/24

Type of sample

Conventional

Specimen Adequacy

Smear is adequate and satisfactory for evaluation. Transformation zone component is not identified.

Interpretation

Negative for intraepithelial lesion/malignancy (NILM).

****END OF REPORT****

All the reports have to be correlated clinically. If the result of the tests are unexpected, the patient is advised to contact the lab immediately for a recheck.

Dr. S.S.Soni
M.D. (PATHOLOGY)





Smriti Prakash
SP 118410

Submitted for health checkup
Smriti

E.Z.
Mrs. Madhavi Mondal
O+ve Nil
Cut mark on the right side of forehead

