



DEPARTMENT OF LABORATORY

NAVI MUMBAI

Patient Name : Mr. CHANDRA KANTA JANA	Age /Gender : 47 Y(s)/Male
Bill No/ UMR No : NMBC60795/NMU0047177	Referred By : Dr. DMO
Received Dt : 09-Mar-24 08:48 am	Report Date : 09-Mar-24 01:54 pm

FINAL REPORT

<u>Parameter</u>	<u>Specimen</u>	<u>Result Values</u>	<u>Biological Reference</u>	<u>Method</u>
------------------	-----------------	----------------------	-----------------------------	---------------

COMPLETE BLOOD COUNT

RBC

R B C COUNT	Blood	4.57	4.5 - 5.5 $10^6/\mu\text{L}$	
HEMOGLOBIN		14.7	13.0 - 17.0 g/dl	
PCV/HCT		44.1	40 - 50 % 36 - 46 %	
MCV		96	83 - 101 fl 83 - 101 fl	
MCH		32.1	27 - 32 pg	
MCHC		33.3	31.5 - 34.5 g/dL	
RDW(cv)		12.2	11.6 - 14.0 %	

PLATELETS

PLATELET COUNT	Blood	110	150 - 400 $10^3/\mu\text{L}$	
MPV		11.4	7.5 - 11.5 fl	

WBC

TC (TOTAL LEUCOCYTE COUNT)	Blood	6.5	4.0 - 11.0 $10^3/\mu\text{l}$	
----------------------------	-------	-----	-------------------------------	--

DIFFERENTIAL COUNT

NEUTROPHILS	Blood	61	40 - 80 %	
LYMPHOCYTES		28	20 - 40 %	
MONOCYTES		06	02 - 10 %	
EOSINOPHILS		05	00 - 06 %	
BASOPHILS		00	00 - 01 %	

PERIPHERAL SMEAR EXAMINATION

RBC			Predominantly normocytic normochromic.	
WBC			Normal morphology.	
PLATELETS			Mildly reduced in smear. Macroplatelets and giant platelets are also seen.	

ESR	CITRATED BLOOD	06	0 - 10 mm/1st hour	WESTERGREN'S METHOD
------------	----------------	----	--------------------	---------------------

*** End Of Report ***





MEDICOVER
HOSPITALS

DEPARTMENT OF LABORATORY

NAVI MUMBAI

Patient Name : Mr. CHANDRA KANTA JANA

Age / Gender : 47 Y(s)/Male

Bill No/ UMR No : NMBC60795/NMU0047177

Referred By : Dr. DMO

Received Dt : 09-Mar-24 08:48 am

Report Date : 09-Mar-24 12:48 pm

Parameters

Specimen

Result

Biological Reference In Method





DEPARTMENT OF LABORATORY

NAVI MUMBAI

Patient Name : Mr. CHANDRA KANTA JANA	Age / Gender : 47 Y(s)/Male
Bill No/ UMR No : NMBC60795/NMU0047177	Referred By : Dr. DMO
Received Dt : 09-Mar-24 08:49 am	Report Date : 09-Mar-24 12:48 pm

FINAL REPORT

<u>Parameter</u>	<u>Specimen</u>	<u>Result Values</u>	<u>Biological Reference</u>	<u>Method</u>
FBS (FASTING BLOOD GLUCOSE WITH URINE GLUCOSE)				
FASTING BLOOD GLUCOSE		102	Normal Range : 70 - 99 mg/dL	Hexokinase
SERUM ELECTROLYTES				
SERUM SODIUM		141	136 - 145 mmol/L	ISE INDIRECT
SERUM POTASSIUM		4.6	3.5 - 5.1 mmol/L	ISE INDIRECT
SERUM CHLORIDES		104	98 - 107 mmol/L	ISE INDIRECT
BUN / CREATININE RATIO				
BUN (Blood Urea Nitrogen.)		11	7.0 - 21.0 mg/dL	Calculated
SERUM CREATININE		0.92	0.8 - 1.3 mg/dL	
BUN / CREATININE RATIO		11.9	10 - 20	
LFT(LIVER FUNCTION TEST)				
TOTAL BILIRUBIN		0.9	< 1.2 mg/dL	Method : Diazo Method
DIRECT BILIRUBIN		0.2	<= 0.20 mg/dL	Method: Diazo Method
INDIRECT BILIRUBIN		0.7	<= 1.0 mg/dL	
SGPT (ALT)		35	<= 41 U/L	Method : UV without P5P
SGOT (AST)		22	<= 40 U/L	Method : UV without P5P
ALKALINE PHOSPHATASE (ALP)		89	40 - 129 U/L 35 - 105 U/L	Method : PNPP, AMP Buffer - IFCC Ref.
TOTAL PROTEINS		7.2	6.0 - 8.0 g/dL	Method : Biuret method
SERUM ALBUMIN		4.9	3.5 - 5.2 g/dL	Method : Bromcresol Green (BCG)
GLOBULINS		2.3	2.5 - 3.5 g/dL	
A/G RATIO		2.13	1.2 - 2.5	
GAMMA GLUTAMYL TRANSFERASE(GGT)		22	10 - 71 U/L	Method : G-glutamyl-carboxy-nitroanilide - IFCC Ref.
BUN(BLOOD UREA NITROGEN)				
BUN (Blood Urea Nitrogen.)		11	7.0 - 21.0 mg/dL	Calculated
TOTAL PROTEIN				
TOTAL PROTEINS		7.2	6.0 - 8.0 g/dL	Method : Biuret method
LIPID PROFILE				





DEPARTMENT OF LABORATORY

NAVI MUMBAI

Patient Name : Mr. CHANDRA KANTA JANA	Age / Gender : 47 Y(s)/Male
Bill No/ UMR No : NMBC60795/NMU0047177	Referred By : Dr. DMO
Received Dt : 09-Mar-24 08:48 am	Report Date : 09-Mar-24 12:48 pm

<u>Parameters</u>	<u>Specimen</u>	<u>Result</u>	<u>Biological Reference In</u>	<u>Method</u>
TOTAL CHOLESTEROL		178	Desirable : : < 200 mg/dL Borderline High : : 200 - 239 mg/dL High risk : > 240 mg/dL	METHOD : Enzymatic colorimetric
HDL CHOLESTEROL		44	Low : : < 40 mg/dL High : : > 60 mg/dL	Homogeneous enzymatic colorimetric
LDL CHOLESTEROL		114	Optimal : - < 100 mg/dL Near Optimal : 100 - 129 mg/dL Borderline High : 130 - 159 mg/dL High : 160 - 189 mg/dL Very High : - > 190 mg/dL	Direct-Enzymatic colorimetric
VLDL		30		
SERUM TRYGLYCERIDES		152	< 150 mg/dL Borderline High : 150 - 199 mg/dL High : 200 - 499 mg/dL	METHOD: Enzymatic colorimetric
CHO/HDL RATIO		4.05	Normal : - < 3.5 High Risk : - > 5.0	
LDL/HDL RATIO		2.59		
SERUM URIC ACID		6.2	3.4 - 7.0 mg/dL	uricase
PSA (PROSTATE SPECIFIC ANTIGEN).				
PROSTATE SPECIFIC ANTIGEN (PSA)		1.14	0 - 4.0 ng/mL	Method : ECLIA
T3,T4 AND TSH				
T3		113.3	70 - 204 ng/dL	Method : ECLIA
T4		9.23	5.1 - 14.1 ug/dL	Method : ECLIA
TSH (THYROID STIMULATING HORMONE)		2.81	0.270 - 4.20 uIU/mL	Method : ECLIA
HBA1C (GLYCOSYLATED HAEMOGLOBIN)				
HBA1C		5.5	< 5.7 Normal Prediabetic 5.7 - 6.4 & >=6.5 Diabetic %	TINIA
MPG (Mean Plasma Glucose)		111	Excellent Control : 90 - 120 mg/dL Good Control : 121 - 150 mg/dL	
PLBS (POST LUNCH BLOOD SUGAR WITH URINE SUGAR)				
PLBS (POST LUNCH BLOOD GLUCOSE)		144	110 - 180 mg/dL	Hexokinase

*** End Of Report ***





MEDICOVER HOSPITALS

DEPARTMENT OF LABORATORY

NAVI MUMBAI

Patient Name : Mr. CHANDRA KANTA JANA	Age / Gender : 47 Y(s)/Male
Bill No/ UMR No : NMBC60795/NMU0047177	Referred By : Dr. DMO
Received Dt : 09-Mar-24 12:41 pm	Report Date : 11-Mar-24 08:30 am

<u>Parameter</u>	<u>Specimen</u>	<u>Result Values</u>	<u>Biological Reference</u>	<u>Method</u>
------------------	-----------------	----------------------	-----------------------------	---------------

Lab Incharge


Dr. VISHAL MEHROTRA, MD Pathology
Head - Laboratory Services

Verified By : : 022633

Test results related only to the item tested.

No part of the report can be reproduced without written permission of the laboratory.



<i>Patient ID:</i>	<i>NMU0047177</i>	<i>Patient Name:</i>	<i>CHANDRA KANTA JANA</i>
<i>Age:</i>	<i>47 Years</i>	<i>Sex:</i>	<i>M</i>
<i>Accession Number:</i>	<i>NMBC60795</i>	<i>Modality:</i>	<i>DX</i>
<i>Referring Physician:</i>	<i>DR.DMO</i>	<i>Study:</i>	<i>CHEST</i>
<i>Study Date:</i>	<i>09-Mar-2024</i>	<i>Study Time:</i>	<i>09:13:00</i>

X RAY CHEST PA VIEW

Both lungs are clear.

The frontal cardiac dimensions are normal.

The pleural spaces are clear.

Both hilar shadows are normal in position and density.

No diaphragmatic abnormality is seen.

The soft tissues and bony thorax are normal.

Impression:

- **No significant abnormality is seen.**



DR. ANUPKUMAR AGRAWAL
Consultant & HOD Radiology
MBBS, MD

Date: 09-Mar-2024 14:33:14

Patient ID:	NMU0047177	Patient Name:	CHANDRA KANTA JANA
Age:	47 Years	Sex:	M
Accession Number:	NMBC60795	Modality:	US
Referring Physician:	DR.DMO	Study:	USG ABDOMEN WHOLE
Study Date:	09-Mar-2024	Study Time:	09:15:30

USG WHOLE ABDOMEN

LIVER is normal in size, normal in shape with bright echotexture. No evidence of any focal lesion. The portal vein appears normal & shows normal hepatopetal flow. No evidence of intra-hepatic biliary duct dilatation.

Gall Bladder appears partially distended with normal wall thickness. There is no obvious calculus or pericholecystic collection or free fluid noted. CBD appears normal.

Visualised parts of head & body of pancreas appear normal. PD is not dilated.

SPLEEN is normal in size and echotexture. No focal lesion seen. SV is normal.

Both kidneys are normal in size, shape and echotexture with normal parenchymal reflectivity and maintained cortico-medullary differentiation. No hydronephrosis or calculi or mass seen.

Urinary Bladder is adequately distended; no e/o wall thickening or mass or calculi seen. Post-void residue is not significant.

PROSTATE is normal in size, shape & echotexture. It ms 25 gms.

Visualised bowel loops appear normal. There is no free fluid seen.

NB:- This scan does not rule out all pathologies related to bowel and appendix.

IMPRESSION –

- **Grade I fatty liver.**
- **No other significant abnormality detected**

THIS REPORT IS NOT TO BE USED FOR MEDICOLEGAL PURPOSE. THE CONTENTS OF THIS REPORT REQUIRE CLINICAL CORRELATION BEFORE ANY APPLICATION.



Dr. Ashwin Y.
M.D. (Radio-Diagnosis)

Male

47 Years

*Normal
ECG
22*

Rate 67 . Sinus rhythm.....normal P axis, V-rate 50- 99
PR 148 . Consider right atrial enlargement.....P >0.24mV limb lead
QRS 83 . Baseline wander in lead(s) V1,V3
QT 359
QTc 379

--AXIS--
P 67
QRS 14
T 17
- OTHERWISE NORMAL ECG -

Unconfirmed Diagnosis

12 Lead; Standard Placement





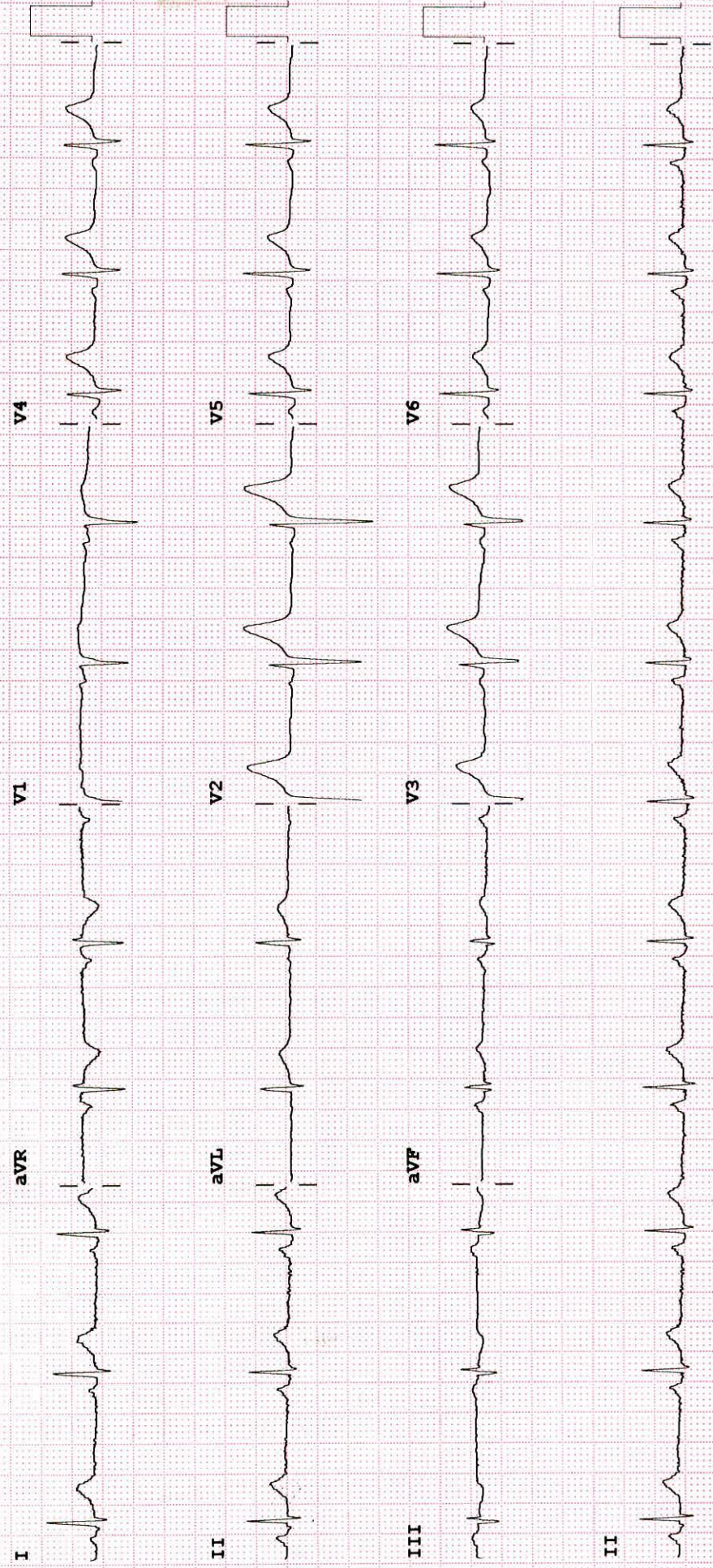

MEDICOVER
HOSPITALS

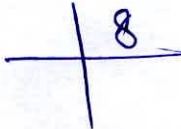
NAVI MUMBAI

Chandra


ofE: Generalised spacing
proclination in upper
anterior.

Stains+++

Calculus+++

Root piece in 

Adv: Complete Oral prophylaxis.

Extra in 

Dr. Sayali Vasant Mandekar
MDS In Conservative Dentistry
And Endodontics
Reg. No. A-32634.





DEPARTMENT OF OPHTHALMOLOGY

MEDICOVER HOSPITALS

DATE: 09/03/24

PATIENT NAME: Somchandra Kant Jena

AGE / SEX: 47 / M NAVI MUMBAI

UMR NO: NSOU0047177

	RE	LE
VA (DISTANCE)	6/6	6/6
VA (NEAR)	Ng 20/4	Ng 20/4
COLOUR VISION	Normal	Normal

		SPHERE	CYLINDER	AXIS	VA	
MRx	O D	plano	_____		6/6	<u>Acen</u> + 1.75 _____ NG
	O S	plano	_____		6/6	+ 1.75 _____ NG

HISTORY :

· NO H/O systemic illness (DM, HTN, Thyroid).

· NO H/O ocular trauma Allegis & sunburns.

OCULAR FINDINGS : H/O using spectacle (for nearsighted).

(BET) - Ant seg WNL

(unilateral) Disc (OU) - 0.3

ADVICE:

Zivifresh e/d tabs x 1 month

AS
(DR. ANUSHREE VANWAR)



MEDICAL HEALTH CHECK- UP ASSESMENT FORM

NAME Mr / Mrs Chandsa Kanta Jana DATE: 09/03/24

AGE: 47 y 8 m

SEX: Male / Female

NMU: NMU00047177

DOCTOR'S NAME:

TEMP :	<u>97.1</u>	° f	BP :	<u>130/80</u>	mmHg
PULSE :	<u>70</u>	b/m	HEIGHT :	<u>165.8</u>	cm
RR :	<u>20</u>	b/m	WEIGHT :	<u>77.9</u>	kg
SPO2 :	<u>98</u>	%	HGT:	<u>—</u>	

REMARK: