

DAKSH HOSPITAL

396 - 397, Gandhi Nagar, Scheme No. 8, ALWAR -301001

Ref. No.

Date.....

MEDICAL EXAMINATION REPORT
Mediwheel (BOB)

Name: Mrs. Anita Patel

Age: 30 yrs Sex: Female Date: 24/02/2024

General Physical ExaminationHeight : 157cm
Pulse : 64 /mt
Respiration : 18 /mtWeight : 56.00 Kg
BP : 100/60 mm/hg
BMI : 22.7 kg/m²Systemic Exam:- HypothyroidismDental Check up :- NORMALEye check-up :- NORMALSkin Check up:- NORMALENT Check up:- NORMALGynae Check up:- Mⁿ 3-4 clms
28-30
LMP/12th H/O PCOD on-P^r Breuze P^r-Mⁿ
LD-9mt P^reps breast lthImpression:- NORMAL
PCODRecommendation:-Dr. Mukesh Kumar Gupta
MD Gen. Medicine
Reg. No 5423/16262डॉ० मुकेश गुप्ता
M.D.F.C.C.S.
फिजिशियन एवं माधुमेह रोग विशेषज्ञ
दक्ष हॉस्पिटल, अलवर
रजि० नं०-5423/16262

Results

Run Date 24/02/2024 09:34:47 AM

Operator DAKSH

Last Name

Sample ID 5

First Name MRS ANITA

Department

Gender Female

Age

Physician DR. MUKESH GUPTA M.D

Patient ID AUTO_PID19677

Type Woman

Date of birth

Sample comments

			Range
RBC	3.81	10 ⁶ /μL	3.80 - 5.50
HGB	10.7	g/dL	11.5 - 15.2
HCT	32.3	%	35.0 - 46.0
MCV	84.8	μm ³	77.0 - 97.0
MCH	28.0	pg	26.0 - 34.0
MCHC	33.0	g/dL	32.0 - 35.0
RDW-CV	15.3	%	11.0 - 17.0
RDW-SD	51.0 h	μm ³	37.0 - 49.0



			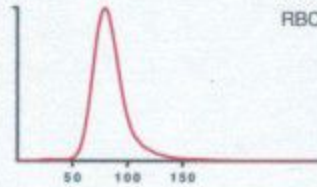 Range
PLT	256	10 ³ /μL	150 - 450
PCT	0.27	%	0.15 - 0.40
MPV	10.5	μm ³	8.0 - 11.0
PDW	17.7	μm ³	11.0 - 22.0
P-LCC	90	10 ³ /μL	44 - 140
P-LCR	35.1	%	18.0 - 50.0



			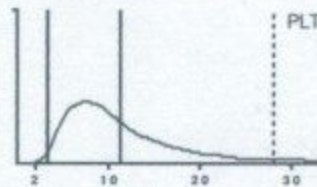 Range
WBC	4.90	10 ³ /μL	3.50 - 10.00
	#	Range	%
NEU	2.38	1.60 - 7.00	48.9
LYM	2.13	1.00 - 3.00	43.6
MON	0.09	0.20 - 0.80	1.8
EOS	0.21	0.00 - 0.50	4.3
BAS	0.07	0.00 - 0.15	1.4 h
LIC	0.02	0.00 - 0.10	0.4



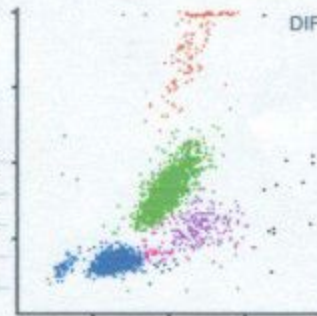

Dr. R.S. Gupta
Dr. R.S. GUPTA
 MD (Pathology) (MAHE)
 RMC No. 7924/19778

Date :-24/02/2024

Name :- MRS. ANITA PATEL

Age & Sex :- 30 Yrs/ Female

Refd. :- Dr Mukesh Gupta M.D.

	TEST NAME	RESULT	REFERENCE RANGE	
	ESR	15	00 -20 mm/hrs	
	Blood Group & Rh Factor	O ⁺ POSITIVE		
	HbA1C	4.1	4 - 5.6%	
	Blood Sugar (R)	93.3	< 150 mg/dl	
	Blood Sugar (PP)	-	< 140 mg/dl	
	Urine Sugar (F)	NIL	-	
	Urine Sugar (PP)	NIL	-	
LIVER	S.Bilirubin Total	0.90	0.30 - 1.20 mg/dl	
	S.Bilirubin Direct	0.20	0.10 - 0.30 mg/dl	
	S.Bilirubin Indirect	0.70	0.30 - 0.90 mg/dl	
	S.G.O.T.	29	> 37 u/l	
	S.G.P.T.	43	> 40 u/l	
	S.Alk. Phosp.	162	80 - 306 u/l	
	G.G.T.	25	5 -40 u/l	
	Total Protein	6.7	6.5 - 8.5 gm/dl	
	Albumin	3.7	3.8 - 5.4 gm/dl	
	Globulin	3.0	2.3 - 3.5 gm/dl	
	A/G Ratio	1.1	-	
AST/ALT Ratio	0.6	-		
KIDNEY	Blood Urea	27.3	15 -45 mg/dl	
	S.Creatinine	0.87	0.60 - 1.30 mg/dl	
	BUN	25	6 -24 mg/dl	
	S.Uric Acid	4.9	M 3.1 - 7.0, F 2.5 - 5.6 mg/dl	
	BUN/Creatinine Ratio	28.7	-	
LIPID PROFILE	Total Cholesterol	145	Up to 200 mg/dl	
	S.HDL	43	30 - 70 mg/dl	
	S.LDL	79	Up to 170 mg/dl	
	S.VLDL	23	5.0 - 40 mg/dl	
	S. Triglycerides	115	Up to 170 mg/dl	
	LDL/HDL Ratio	1.8	-	
	Total Cholesterol/ HDL Ratio	3.3	-	
THYROID	T3	93.7	40 - 181 ng/dl	
	T4	6.7	4.6 - 10.5 µg/dl	
	TSH	1.95	0.30 - 5.0 mlu/l	
	URINE EXAMINATION		<i>Microscopic Examination;</i>	
General/Chemical Examination;			RBC	Absent
	Colour	Pale Yellow	WBC	2 - 3
	Reaction	Acidic	Epithelial Cells	1- 2
	Specific Gravity	QNS	Cast	Absent
	Appearance	Clear	Crystal	Absent
	Albumin	Nil	Spermatozoa	Absent
	Sugar	Nil	Amorphous Sediments	Absent
			Other	Absent
X-RAY CHEST	NORMAL STUDY			
	STOOL EXAMINATION		<i>Microscopic Examination;</i>	
General/ Chemical Examination;			RBC	-
	Colour	-	WBC	-
	Consistency	-	Ova & Parasites	-

Signature
Dr. R.S. GUPTA
 MD (Pathology) (MAHE)
 RMO No. 7924/19778

TECHNOLOGIST

All investigation have their own limitations regarding the sensitivity & specificity of individual assay procedures. Isolated laboratory investigations never confirm the final diagnosis of the disease. They only help in arriving at a diagnosis in conjunction with clinical presentation and other related investigations. Report is not valid for medico-legal purpose subject to ALWAR jurisdiction only.

Date :- 24/02/2024

Name :- Mrs. Anita Patel

Refd. :- Dr Mukesh Gupta MD


Age & Sex :- 30Yrs/ Female

CYTO-PATHOLOGY

PAP SMEAR

1. Specimen type	Received two conventional smears.
2. Specimen adequacy	Smears are satisfactory for evaluation.
3. Microscopic finding	Smears are moderately cellular comprises of predominantly intermediate with mature superficial squamous epithelial cells arranged in clusters & scattered singly.
4. Inflammation	Not seen
5. Bacilli	Not seen
6. Endocervical cells	Not seen
7. Koilocytic changes	Not seen
8. Trichomonas	Not seen
9. Dysplasia	Nil
10. Neoplasia	Nil
11. Endometrial cells	Nil

Impression:- Negative for intraepithelial lesion or malignancy


Dr. R.S. GUPTA
MD (Pathology) (MAHE)
RMC No. 7924/19778

Doctor


TECHNOLOGIST

All investigation have their own limitations regarding the sensitivity & specificity of individual assay procedures, Isolated laboratory investigations never confirm the final diagnosis of the disease. They only help in arriving at a diagnosis in conjunction with clinical presentation and other related investigations. Report is not valid for medico-legal purpose subject to ALWAR jurisdiction only.



दक्ष हॉस्पिटल

396, गाँधी नगर स्कीम नं.8, अलवर (राज०) ☎ 0144-2703340

Sonography / 2D Echo Cardiography / Doppler Report

NAME :- MRS ANITA PATEL/F/30 YRS

24-Feb-24

BOB HEALTH CHECKUP

U.S.G. OF ABDOMEN & PELVIS

LIVER

Liver is normal in size shape with normal echo-texture. Intra hepatic biliary radicals Are not dilated. No evidence of focal or diffuse lesion.

GALL BLADDER

Gall bladder is normal.

PANCREAS

Pancreas is normal in size, shape & echo-texture. No evidence of focal or diffuse lesion. MPD not dilated.

SPLEEN

7.5 cm in size with normal shape & echo- texture. Spleen vein is normal. No evidence of focal or diffuse lesion

KIDNEY

Both kidneys are normal.

URINARY BLADDER

UB is normal.

UTERUS:

Uterus is normal in size (8.2x3.5x5.1cm) with homogenous echo-texture. Endometrial 8 mm in thickness & echo genicity

OVARIES:

Both ovaries appear mild enlarged & have multiple cyst, arrange at periphery.

Advice- follow up/ hormonal study review at higher center for confirmation

Please correlate clinically. USG accuracy is 95 % due to technical limitations as well as inaccuracies inherent in the laboratory and statistical analysis biological process.
This report is not valid for medico-legal cases

DR. MUKESH GUPTA
SONOLOGIST

Dr. Mukesh Kumar Gupta

Physician & Sonologist

RM 5423/16262



"भ्रूण लिंग परीक्षण की शिकायत
104 टोल फ्री सेवा पर भी की
जा सकती है"

भ्रूण लिंग परीक्षण की शिकायत 104 टोल फ्री सेवा पर भी की जा सकती है।



दक्ष हॉस्पिटल

396, गाँधी नगर स्कीम नं.8, अलवर (राज०) ☎ 0144-2703340

Sonography / 2D Echo Cardiography / Doppler Report

2D/ ECHO REPORT

Name: - Mrs Anita Patel

Age: - 30 Yrs

Date: - 24-Feb-24

Reg. No.:- Alw/2009/04

BOB health checkup

PROCEDURES:

M-MODE/2D/DOPPLER/COLOR/CONTRASTB.A.S. M²

MEASUREMENT:			DOPPLER:				
AOD	20	NORMAL (20- 37mm)	MV	0.6	NORMAL (0.8- 1.3)	MR	No
LA	21	(19- 40mm)	AV	1.7	(1.2- 1.8)	AR	No
AVO	16	(12- 25mm)	TV	0.6	(0.3- 0.8)	TR	No
RVDD.	12.9	(03- 09mm)	PV	0.8	(0.7- 1.1)	PR	No
LVDd	25	(37- 56mm)	MITRAL VALVE-				
LVDs	25	(22- 40mm)		AML		Normal	
IVS d	5	(06- 12mm)		PML		Normal	
IVS s	11						
PWd	4.5	(05- 10mm)	AORTIC VALVE			Normal	
LV FUNCTION			TV & PV are normal.				
M- E- S Separation		<0.9cm					
Minor		24.42%					
LV Ejection Fraction	71%	65 +/- 12%					

TRIVAL TR

LV WALL MOTION: NO RWMA

ALL CARDIAC CHAMBERS ARE NORMAL

ALL VALVES ARE NORMAL

NO CLOT, VEGETATION, PERICARDIAL EFFUSION

Adv: - Follow up/ review at higher center for confirmation

Note:- Please Correlate clinically. Due to technical limitations as well as inaccuracies inherent in the laboratory and statistical analysis of biological process. Diagnostic accuracy of ECHO is up to 95% only.
Report is not valid for medico-legal purpose.

DR. MUKESH GUPTA

PHYSICIAN

Dr. Mukesh Kumar Gupta

Physician & Sonologist

RM 5423/16262



"भ्रूण लिंग परीक्षण की शिकायत
104 टोल फ्री सेवा पर भी की
जा सकती है"

भ्रूण लिंग परीक्षण की शिकायत 104 टोल फ्री सेवा पर भी की जा सकती है।

HR : 54 bpm
 P : 95 ms
 PR : 135 ms
 QRS : 79 ms
 QT/QTc : 436/417 ms
 P/QRS/T : 42/71/20 °
 RV5/SV1 : 1.196/0.241 mV

Diagnosis Information:
 Sinus Bradycardia

Report Confirmed by:



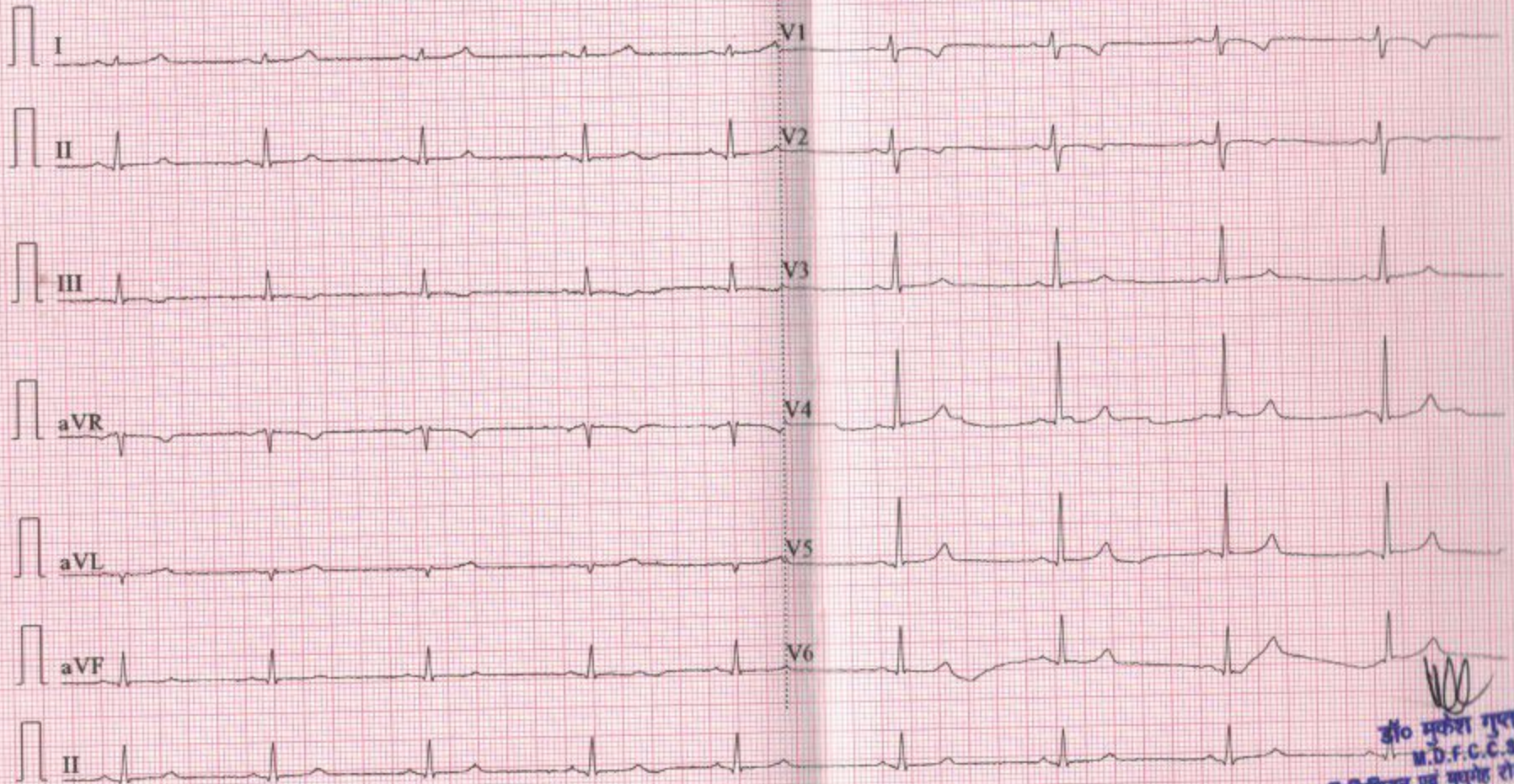

डॉ० मुकेश गुप्ता
 M.D.F.C.C.S.
 किडिशियन एवं मेडिकल रोग विशेषज्ञ
 दख हॉस्पिटल, अल्मोरा
 रजि० नं०-5423/16262

R

