


Name : Mr. RANJAN NIKHIL Address : ecity Plan : ARCOFEMI MEDIWHEEL MALE AHC CREDIT PAN INDIA OP AGREEMENT	Age : 37 Y Sex : M	UHID :CELE.0000130443  <small>*CELE.0000130443*</small> OP Number :CELEOPV344015 Bill No :CELE-OCR-55872 Date : 17.03.2024 09:00
--	---	---

Sno	Service Type/ServiceName	Department
1	ARCOFEMI - MEDIWHEEL - FULL BODY ANNUAL PLUS MALE - 2D ECHO - PAN INDIA - FY2324	
1	GAMMA GLUTAMYL TRANFERASE (GGT)	
2	2D ECHO - 11/10	
3	LIVER FUNCTION TEST (LFT)	
4	GLUCOSE, FASTING - 10	
5	HEMOGRAM + PERIPHERAL SMEAR	
6	DIET CONSULTATION - 1	
7	COMPLETE URINE EXAMINATION	
8	URINE GLUCOSE(POST PRANDIAL)	
9	PERIPHERAL SMEAR	
10	ECG - 13/10	
11	RENAL PROFILE/RENAL FUNCTION TEST (RFT/KFT)	
12	DENTAL CONSULTATION - 15/20	
13	GLUCOSE, POST PRANDIAL (PP), 2 HOURS (POST MEAL)	
14	URINE GLUCOSE(FASTING)	
15	HbA1c, GLYCATED HEMOGLOBIN	
16	X-RAY CHEST PA - 9	
17	ENT CONSULTATION - 6	
18	FITNESS BY GENERAL PHYSICIAN - 1	
19	BLOOD GROUP ABO AND RH FACTOR	
20	LIPID PROFILE	
21	BODY MASS INDEX (BMI)	
22	OPHTHAL BY GENERAL PHYSICIAN	
23	ULTRASOUND - WHOLE ABDOMEN - 8	
24	THYROID PROFILE (TOTAL T3, TOTAL T4, TSH)	

Personal Details
UHID: 00XHEI1PU6TN0QCQ
PatientID: 130443

Pre-Existing Medical- Symptoms
Conditions

Vitals

Measurements

Interpretation

Name: MR RANJAN NIKHIL
Age: 37
Gender: Male
Mobile: 7676336815

HR: 68 BPM
PR: 135 ms
PD: 106 ms
QRSD: 86 ms
QRS Axis: 34 deg
QT/QTc: 346/346 ms

Normal Sinus Rhythm
Normal Axis

Author:

Dr. Yogesh
M.D., DNB, J
Reg No- K



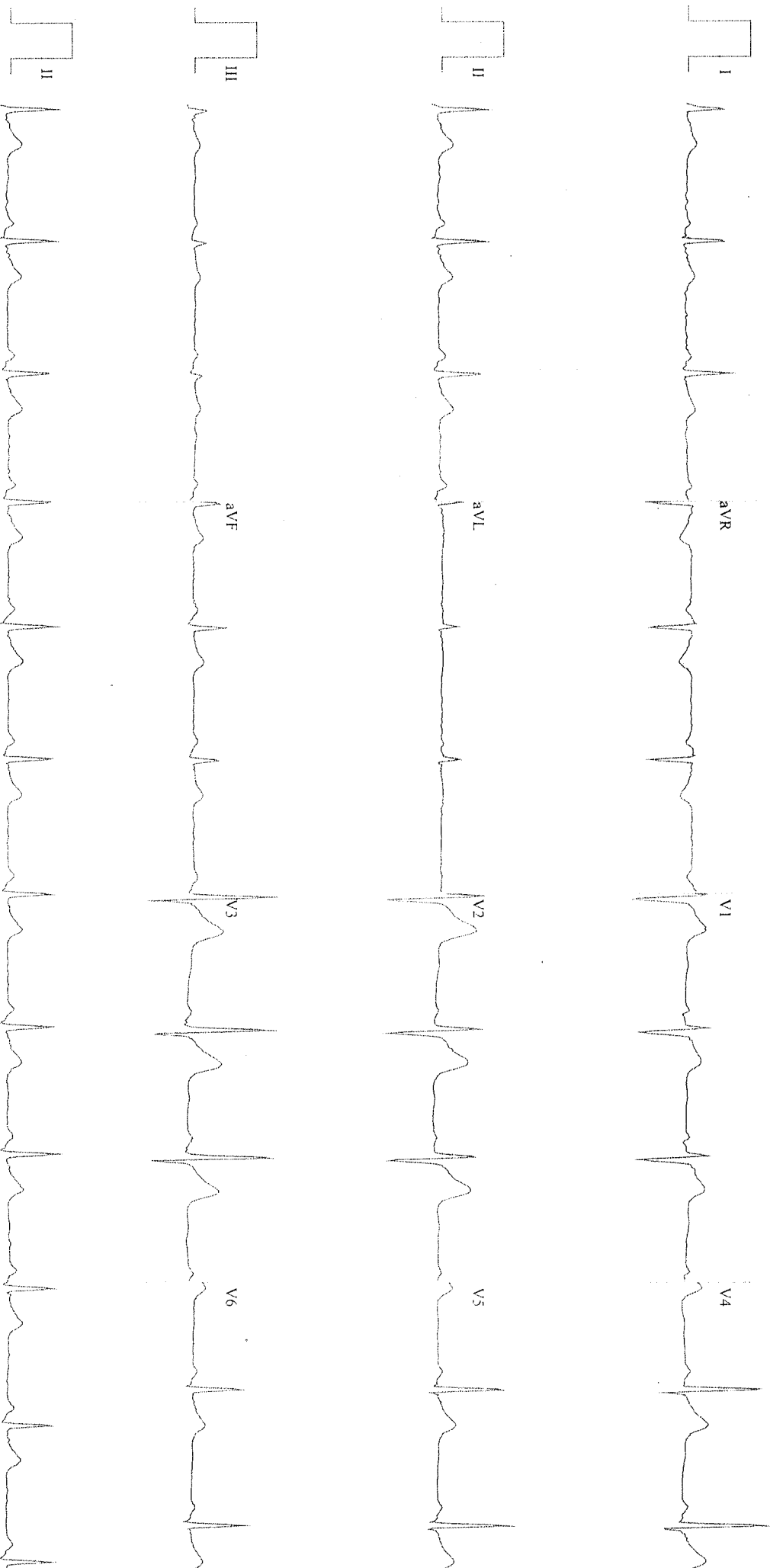

Speed: 25 mm/sec

F: 0.05 - 40 Hz

Limb: 10 mm/mV

Chest: 10 mm/mV

Disclaimer: This report is based on ECG alone and should be read in conjunction with clinical history, symptoms and results of other non-invasive tests and must be interpreted by a qualified physician. Normal ECG does not rule out heart disease. Abnormal ECG does not always mean severe heart disease. Comments & report is based on available data. Faulty connection is operation.

Patient Name	: Mr. RANJAN NIKHIL	Age	: 37 Y M
UHID	: CELE.0000130443	OP Visit No	: CELEOPV344015
Reported on	: 17-03-2024 18:16	Printed on	: 17-03-2024 18:16
Adm/Consult Doctor	:	Ref Doctor	: SELF

DEPARTMENT OF RADIOLOGY

X-RAY CHEST PA

Both lung fields and hila are normal .

No obvious active pleuro-parenchymal lesion seen .

Both costophrenic and cardiophrenic angles are clear .

Both diaphragms are normal in position and contour .

Thoracic wall and soft tissues appear normal.

CONCLUSION :

No obvious abnormality seen

Printed on:17-03-2024 18:16

---End of the Report---



Dr. VIGNESH K
MBBS, MD Radio-Diagnosis
Radiology

2-D ECHO-CARDIOGRAPHY DOPPLER & COLOUR DOPPLER REPORT

NAME : MR RANJAN NIKHIL

DATE : 17/03/2024

AGE/SEX: 37Y/ M

REF ; ARCOFEMI

UHID:130443

*** MEASUREMENTS & FLOW VELOCITIES AS DEPICTED IN IMAGES OVERLEAF.

SUB OPTIMAL ECHO WINDOW

1. NORMAL VALVES.
2. NORMAL FLOW ACROSS ALL VALVES.
3. NO MR/ AR/ TR.
4. NORMAL GREAT VESSELS.
5. NORMAL SYSTEMIC VEINS & AT LEAST 3 PULMONARY VEINS SEEN DRAINING INTO LA.
6. NORMAL SIZED CHAMBERS.
7. NO REGIONAL WALL MOTION ABNORMALITIES.
8. INTACT SEPTAE (IVS & IAS).
9. GOOD LV & RV SYSTOLIC FUNCTION.LVEF 70%
10. PERICARDIUM : NORMAL
11. NO OBVIOUS VEGETATION / CLOTS.



DR. DAYANAND YALIGAR

Cardiologist

To correlate with clinical findings & other relevant investigations .



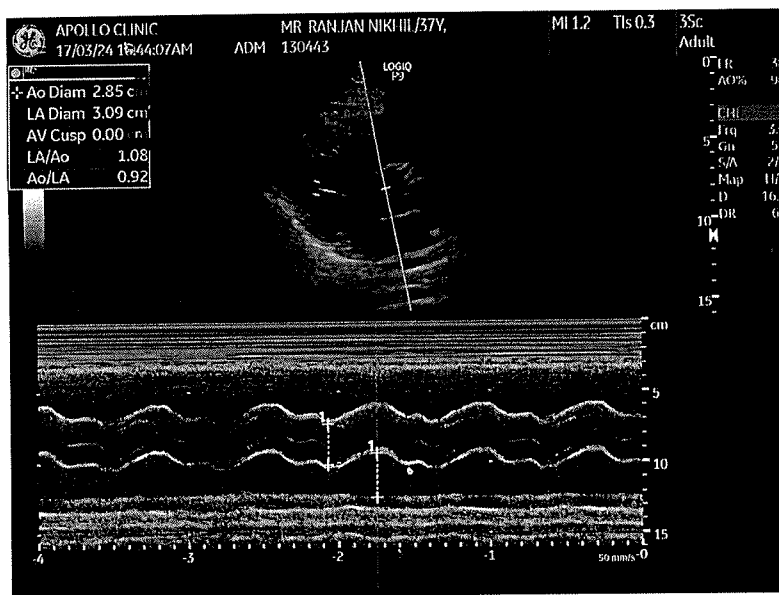

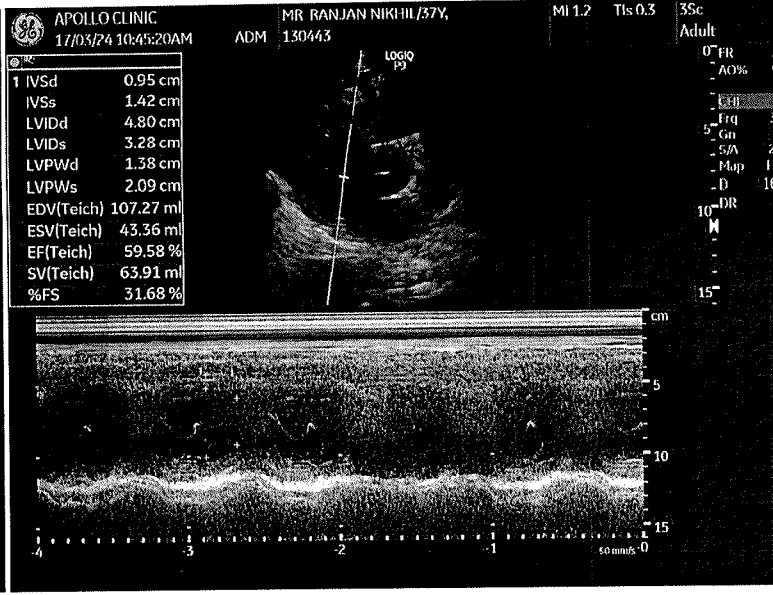

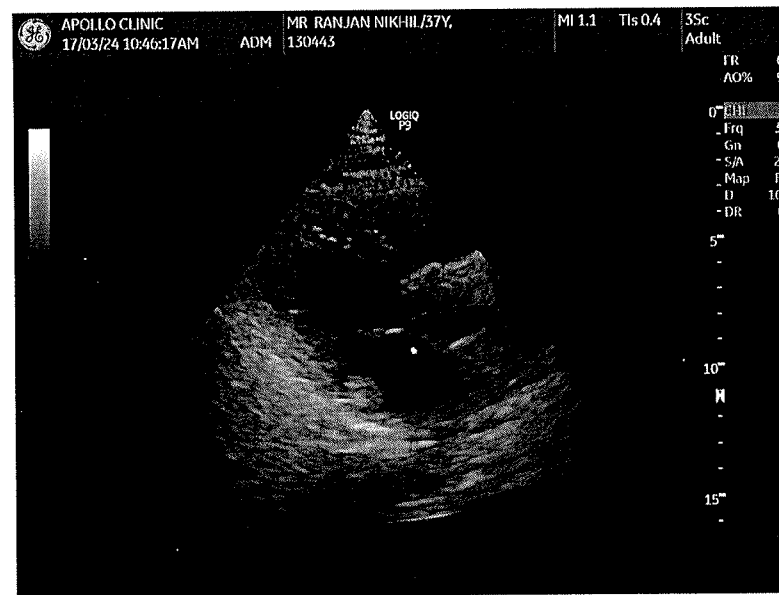

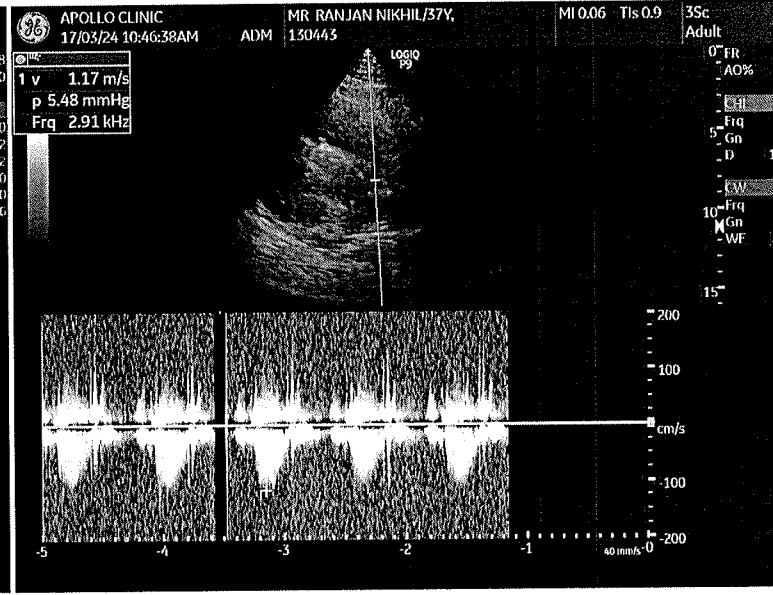

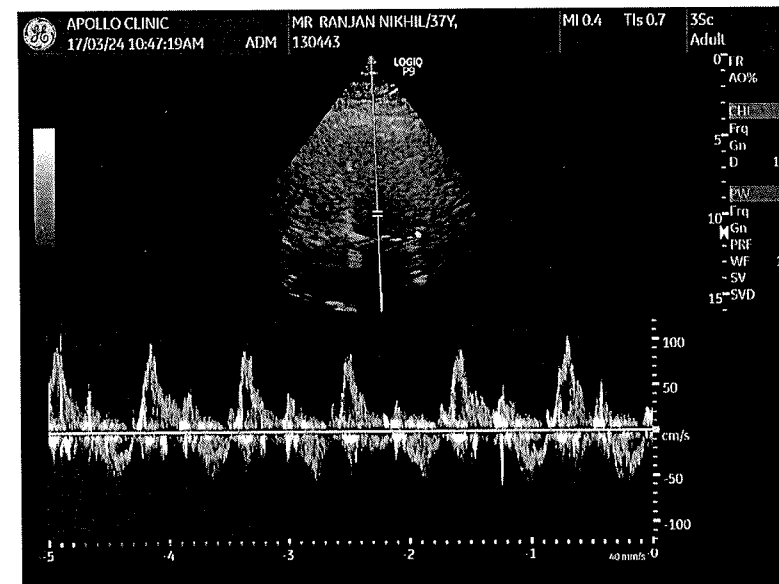

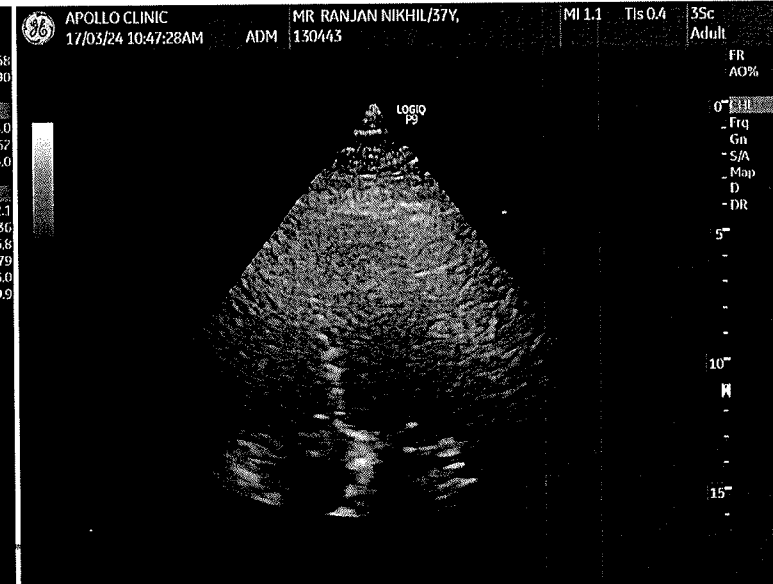

(CIN - U85110TG2000PLC115819)
 Regd. Office: 1-10-60/62, Ashoka Raghupathi Chambers, 5th Floor, Begumpet, Hyderabad, Telangana - 500 016.
 Ph No: 040-4904 7777, Fax No: 4904 7744 | Email ID: enquiry@apollohl.com | www.apollohl.com
 APOLLO CLINICS NETWORK KARNATAKA
Bangalore (Basavanagudi | Bellandur | Electronic City | Fraser Town | HSR Layout | Indira Nagar | JP Nagar | Kundalahalli | Koramangala | Sarjapur Road) **Mysore** (VV Mohalla)
 Online appointments: www.apolloclinic.com

TO BOOK AN APPOINTMENT
1860 500 7788



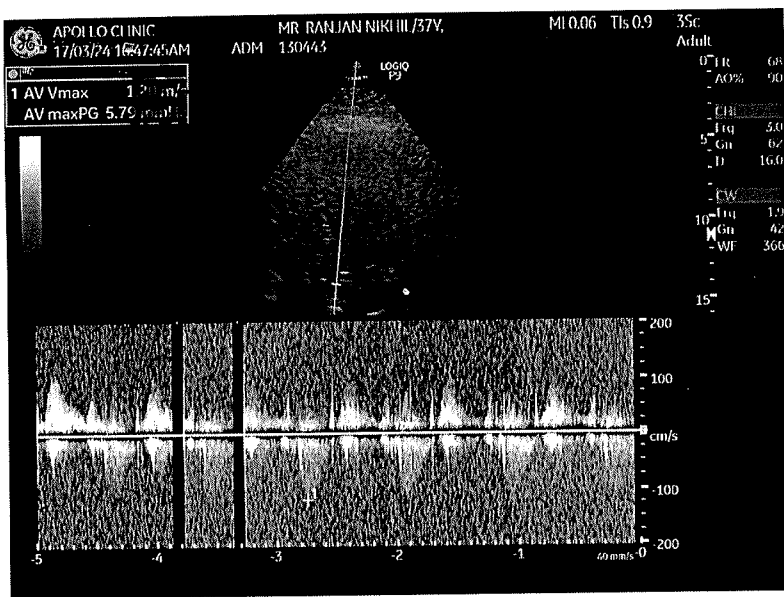

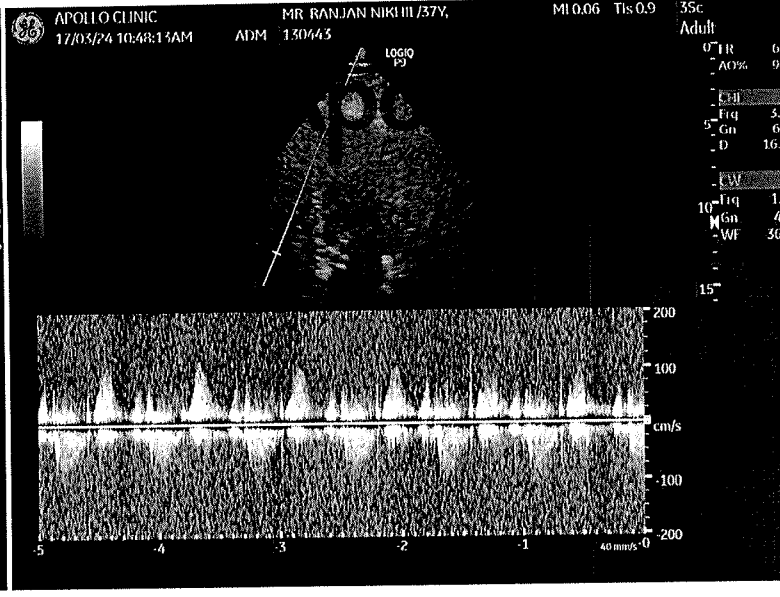

Apollo Health and Lifestyle Limited

(CIN - U85110TG2000PLC115819)

Regd. Office: 1-10-60/62, Ashoka Raghupathi Chambers, 5th Floor, Begumpet, Hyderabad, Telangana - 500 016.

Ph No: 040-4904 7777, Fax No: 4904 7744 | Email ID: enquiry@apollohl.com | www.apollohl.com

APOLLO CLINICS NETWORK KARNATAKA

Bangalore (Basavanagudi | Bellandur | Electronic City | Fraser Town | HSR Layout | Indira Nagar | JP Nagar | Kundalahalli | Koramangala | Sarjapur Road) **Mysore** (VV Mohalla)

Online appointments: www.apolloclinic.com

TO BOOK AN APPOINTMENT

1860 500 7788

Health Check up Booking Confirmed Request(bobE15601),Package Code-PKG10000366, Beneficiary Code-310803

Mediwheel <wellness@mediwheel.in>

Fri 3/15/2024 4:17 PM

To:Nikhil Ranjan <NIKHIL.RANJAN4@bankofbaroda.com>

Cc:customercare@mediwheel.in <customercare@mediwheel.in>



011-41195959

Dear MR. RANJAN NIKHIL,

We are pleased to confirm your health checkup booking request with the following details.

Hospital Package Name : Mediwheel Full Body Annual Plus

Patient Package Name : Mediwheel Full Body Health Checkup Male Below 40

Name of Diagnostic/Hospital : Apollo Clinic - Electronic City

Address of Diagnostic/Hospital- : Apollo Clinic, 323/100, Opp.Ajmera infinity Apartment, Neeladri Nagar, Electronic city Phase -1, Electronic city - 560100

City : Bangalore

State :

Pincode : 560100

Appointment Date : 17-03-2024

Confirmation Status : Booking Confirmed

Preferred Time : 9:00am

Booking Status : Booking Confirmed

Member Information		
Booked Member Name	Age	Gender
MR. RANJAN NIKHIL	37 year	Male

Note - Please note to not pay any amount **at the center.**

Instructions to undergo Health Check:

- Please ensure you are on complete fasting for 10-To-12-Hours prior to check.
- During fasting time do not take any kind of medication, alcohol, cigarettes, tobacco or any other liquids (except Water) in the morning.



LETTER OF APPROVAL / RECOMMENDATION

To,

The Coordinator,
Mediwheel (Arcofemi Healthcare Limited)
Helpline number: 011- 41195959

Dear Sir / Madam,

Sub: Annual Health Checkup for the employees of Bank of Baroda

This is to inform you that the following employee wishes to avail the facility of Cashless Annual Health Checkup provided by you in terms of our agreement.

PARTICULARS	EMPLOYEE DETAILS
NAME	MR. RANJAN NIKHIL
EC NO.	162975
DESIGNATION	CTMU AMLRO
PLACE OF WORK	BENGALURU,ZO BENGALURU
BIRTHDATE	01-08-1986
PROPOSED DATE OF HEALTH CHECKUP	17-03-2024
BOOKING REFERENCE NO.	23M162975100100322E

This letter of approval / recommendation is valid if submitted along with copy of the Bank of Baroda employee id card. This approval is valid from **14-03-2024** till **31-03-2024** The list of medical tests to be conducted is provided in the annexure to this letter. Please note that the said health checkup is a **cashless facility** as per our tie up arrangement. We request you to attend to the health checkup requirement of our employee and accord your top priority and best resources in this regard. The EC Number and the booking reference number as given in the above table shall be mentioned in the invoice, invariably.

We solicit your co-operation in this regard.

Yours faithfully,

Sd/-

Chief General Manager
HRM Department
Bank of Baroda

(Note: This is a computer generated letter. No Signature required. For any clarification, please contact Mediwheel (Arcofemi Healthcare Limited))



बैंक ऑफ बड़ोदा
Bank of Baroda

नाम: NIKHIL RANJAN
Name:

कर्मचारी कूट क्र. 162975
E.C. No.:


प्रारोक्तता प्राधिकारी
Issuing Authority





धारक के हस्ताक्षर
Signature of Holder

Apollo Clinic

Consent Form

Patient Name: Nikhil Ranjan Age: 37

UHID Number: 130443 Company Name: Bank of Baroda

I Mr/Mrs/Ms. Nikhil Ranjan Employee of Bank of Baroda

(Company) want to inform you that I am not getting the Dental consultation, USG, diet
ENT, opthal & CRP consultation
test done which is a part of routine health check package.

Reason if any: I will be visiting on Saturday as doctor
is not available

And I claim the above statement in my full consciousness.

Patient signature:  Date: