

DR. DILIP B GHEEWALA

M.D. (Medicine)

Reg No: G 17770,

Mo: 9825338408

Consultant Physician & Ex. Professor Of Medicine

OPD Days: Monday, Saturday

Shalby MD Physician Clinic

OPR NO:

Patient Name:-

Age / Sex :-

Chief Complaints:-

Drug / Food Allergy:-

Past History :-

Family History:-

Systemic Examination:-

Provisional Diagnosis:-

Prasenjit Dey
38 PM

Nodds

NAD

RS
CS
PA
CNS

NAD

Date: 22/03/24

Weight:- 75.2kg

Height:- 162cm

Nutritional assessment:-

Obese

Well nourished

Mild-moderate nourished

Severely mal-nourished

Pulse:- 76/min

BP:- 120/70mm/Hg

SpO2:- 100%

SHALBY HOSPITAL, SURAT

Near Navyug College, Rander Road, Adajan, Surat. Gujarat, India. | Ph.: 0261-7190000 | Email : info.surat@shalby.org

SHALBY LIMITED

Regd. Office: Opp. Karnavati Club, S. G. Road, Ahmedabad - 380 015, Gujarat, India.

Corp. Office: B-301 & 302, Mondeal Heights, Opp. Karnavati Club, S. G. Road, Ahmedabad - 380 015, Gujarat, India

Tel: 079 40203000 | Fax: 079 40203109 | info.sg@shalby.org | www.shalby.org

CIN: L85110GJ2004PLC044667

Investigation :-

Treatment and further advices:-
(Write in Capital Letters)

Rx

Tab. Rosuvastatin 10mg (30)
OR
Rosuvastatin 10mg

- T. Myosin 4mg/10
- T. TRSON P 10'

Follow Up:

normal health
checkup
બધી દવાઓ ડોક્ટરને બતાવીને લેવી.

Date: - _____

Incase of emergency please report to Emergency Department of Hospital OR Call:- 0261-7190000 / 9512660096

Numeric Rating Scale



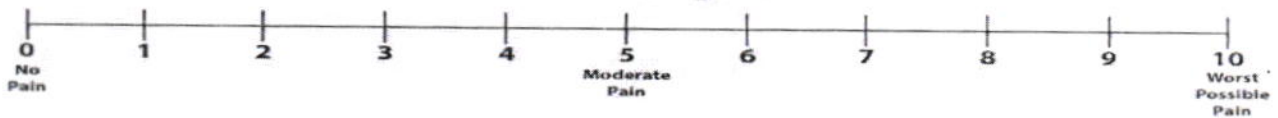

Wong-Baker FACES® Pain Rating Scale



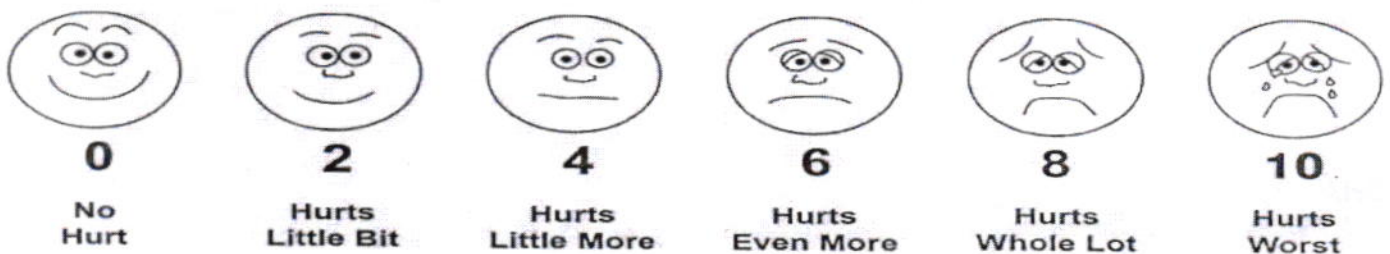

Patient ID:	SUR0000361353	Patient Name:	PROSENJIT DEY
Age:	38 Years	Sex:	M
Accession Number:	2769 MHC	Modality:	DX
Referring Physician:	DR.SHALBY	Study:	CHEST PA
Study Date:	11-Mar-2024		

CHEST X-RAY (PA)

Both lung fields appear normal.

No evidence of consolidation or cavitation is seen.

Both costo-phrenic angles appear clear.

Cardiac size is within normal limits.

Both domes of diaphragm appear normal.

Bony thoracic cage and soft tissue shadow appear normal.

IMPRESSION:

- **No significant abnormality seen.**

Thanks for referral.



DR. ASHUTOSH GANDHI

DMRD (Radiodiagnosis)

G-14916

SHALBY HOSPITAL, SURAT

Near Navyug College, Rander Road, Adajan, Surat. Gujarat, India. | Ph.: 0261-7190000 | Email : info.surat@shalby.org

SHALBY LIMITED

Regd. Office: Opp. Karnavati Club, S. G. Road, Ahmedabad - 380 015, Gujarat, India.
Corp. Office: B-301 & 302, Mondeal Heights, Opp. Karnavati Club, S. G. Road, Ahmedabad - 380 015, Gujarat, India
Tel: 079 40203000 | Fax: 079 40203109 | info.sg@shalby.org | www.shalby.org
CIN: L85110GJ2004PLC044667



Certificate No.: MC-5200

Shalby Hospital (A Unit of Shalby Limited) Near Navyug College, Rander Road, Adajan, Surat, Gujarat, India.
Tel.: 0261 7190000 | Ext.: 851 | Mo.: 9512036046 | Email : pathology.surat@shalby.in | Web : www.shalby.org

PID : SUR0000361353 OP-001

REPORT STATUS : Interim



Patient Name : Mr Prosenjit Dey	/	Registered On : 11-Mar-2024 11:23 AM
Lab ID : 403900839		Collected On : 11-Mar-2024 11:35 AM
Gender/Age : Male / 38 Years	DOB : 24-Sep-1985	Received On : 11-Mar-2024 11:38 AM
Ref. By : Dr. Health Check Up . Shalby		Sample Type : EDTA Whole Blood

Parameter	Result	Unit	Biological Ref. Interval
-----------	--------	------	--------------------------

BLOOD COUNT AND INDICIES

HAEMOGLOBIN	Colorimetric Non Cyanide	14.3	g/dL	13.0 - 17.0
RBC COUNT	Electrical Impedance	5.04	mill/cmm	4.5 - 5.5
HCT	Calculated	43.1	%	40 - 50
MCV	Calculated based on the RBC histogram	85.6	fL	83 - 101
MCH	Calculated	28.4	pg	27 - 32
MCHC	Calculated	33.1	g/dL	31.5 - 34.5
RDW	Calculated	12.7	%	13.3 - 18.3

TOTAL LEUCOCYTE COUNT

Total WBC Count	Electrical Impedance	5860	cells/cmm	4000 - 10000
-----------------	----------------------	------	-----------	--------------

DIFFERENTIAL LEUCOCYTE COUNT (Manual by Microscopy)

NEUTROPHILS	Flow Cytometry	46	%	40 - 80
LYMPHOCYTES	Flow Cytometry	44	%	20 - 40
EOSINOPHILS	Flow Cytometry	5	%	1 - 6
MONOCYTES	Flow Cytometry	5	%	2 - 10
BASOPHIL	Flow Cytometry	0	%	0 - 2

PLATELET INDICES

PLATELET COUNT	Electrical Impedance	147000	/cmm	150000 - 410000
MPV	Calculated based on PLT Histogram	13.0	fL	7.5 - 12.0

PERIPHERAL SMEAR EXAMINATION

RBCs	Normochromic and Normocytic.
WBCs	Total and differential leucocyte counts are within normal limit
PLATELETs	Adequate in number and normal in morphology.
MALARIAL PARASITE	Malarial parasites are not seen on smear examination.

EDTA Whole Blood - Tests done on Automated Five Part Cell Counter. (WBC, RBC, MCV & Platelet count by classical impedance method, Hb by cyanide-free colorimetric method, WBC differential by Chemical dye, Flowcytometry, Semi-conductive Laser scatter Method, independent Basophil channel & other parameters calculated). All Haemograms are reviewed & confirmed microscopically.

Reference Interval: Dacie and Lewis practical haematology 11th edition.

This is an Electronically Authenticated Report.

Generated On : 11-Mar-2024 05:02 PM

Approved On : 11-Mar-2024 12:45 PM

Dr Pankaj Agrawal

M.B., D.C.P
Consulting Pathologist



Certificate No.: MC-5200

Shalby Hospital (A Unit of Shalby Limited) Near Navyug College, Rander Road, Adajan, Surat, Gujarat. India.
Tel.: 0261 7190000 | Ext.: 851 | Mo.: 9512036046 | Email : pathology.surat@shalby.in | Web : www.shalby.org

PID : SUR0000361353 OP-001

REPORT STATUS : Interim



Patient Name : Mr Prosenjit Dey	/	Registered On : 11-Mar-2024 11:23 AM
Lab ID : 403900839		Collected On : 11-Mar-2024 11:35 AM
Gender/Age : Male / 38 Years	DOB : 24-Sep-1985	Received On : 11-Mar-2024 11:38 AM
Ref. By : Dr. Health Check Up . Shalby		Sample Type : EDTA Whole Blood

Parameter	Result	Unit	Biological Ref. Interval
BLOOD GROUP			
(Tube agglutination: Forward & reverse)			
ABO Type	"B"		
RH Type	POSITIVE		

This is an Electronically Authenticated Report.

Generated On : 11-Mar-2024 05:02 PM
Approved On : 11-Mar-2024 02:35 PM

Dr Pankaj Agrawal
 M.B., D.C.P
 Consulting Pathologist



Shalby Hospital (A Unit of Shalby Limited) Near Navyug College, Rander Road, Adajan, Surat, Gujarat. India.
 Tel.: 0261 7190000 | Ext.: 851 | Mo.: 9512036046 | Email : pathology.surat@shalby.in | Web : www.shalby.org

PID : SUR0000361353 OP-001

REPORT STATUS : Interim



Patient Name : **Mr Prosenjit Dey** / Registered On : 11-Mar-2024 11:23 AM
 Lab ID : 403900839 Collected On : 11-Mar-2024 11:35 AM
 Gender/Age : Male / 38 Years DOB : 24-Sep-1985 Received On : 11-Mar-2024 11:37 AM
 Ref. By : Dr. Health Check Up . Shalby Sample Type : Citrated Whole Blood, EDTA Whole Blood

Parameter	Result	Unit	Biological Ref. Interval
ESR 1st hour * <i>Modified Westergren Method</i>	11	mm in 1 hour	0 - 15
HBA1C			
HbA1c - Glycated Haemoglobin * <i>Boronate Affinity Assay</i>	5.4	%	Non-diabetic: <= 5.6 Pre-diabetic: 5.7-6.4 Diabetic: >= 6.5 Therapeutic goals for glycemic control Age > 19 years Goal of therapy: < 7.0 Action suggested: > 8.0 Age < 19 years Goal of therapy: <7.5

Estimated Average Glucose (eAG) (mg/dL) * 108 mg/dL
Calculated

This is an Electronically Authenticated Report.

Dr Pankaj AgrawalM.B., D.C.P
Consulting Pathologist

Generated On : 11-Mar-2024 05:02 PM

Approved On : 11-Mar-2024 01:34 PM


   Shalby Hospital (A Unit of Shalby Limited) Near Navyug College, Rander Road, Adajan, Surat, Gujarat. India.
 Tel.: 0261 7190000 | Ext.: 851 | Mo.: 9512036046 | Email : pathology.surat@shalby.in | Web : www.shalby.org

PID : SUR0000361353 OP-001

REPORT STATUS : Interim



Patient Name : Mr Prosenjit Dey	/	Registered On : 11-Mar-2024 11:23 AM
Lab ID : 403900839		Collected On : 11-Mar-2024 11:35 AM
Gender/Age : Male / 38 Years	DOB : 24-Sep-1985	Received On : 11-Mar-2024 11:39 AM
Ref. By : Dr. Health Check Up . Shalby		Sample Type : Fluoride F, Urine (PP), Fluoride PP, Urine (F),S

Parameter	Result	Unit	Biological Ref. Interval
-----------	--------	------	--------------------------

PLASMA GLUCOSE LEVEL**FASTING PLASMA GLUCOSE**

Plasma Glucose (F)	92	mg/dL	74 - 106
---------------------------	----	-------	----------

GOD/POD (Glucose Oxidase/Peroxidase), Colorimetric

Urine Sugar (F)	ABSENT	mg/dL	Absent
------------------------	--------	-------	--------

Glucose-oxidase/oxidase reaction

POST PRANDIAL PLASMA GLUCOSE

Plasma Glucose (PP)	95	mg/dL	Normal: 100-140 Impaired: 140-199 Diabetic :=>200
----------------------------	----	-------	---

GOD/POD (Glucose Oxidase/Peroxidase), Colorimetric

Urine Sugar (PP)	ABSENT	mg/dL	Absent
-------------------------	--------	-------	--------

Glucose-oxidase/oxidase reaction

Liver Function Test**Liver Function Test**

SGPT (ALTV)	63	U/L	21 - 72
--------------------	----	-----	---------

Multi Point Rate with P-5-P

SGOT (AST)	34	U/L	17 - 59
-------------------	----	-----	---------

Multi Point Rate with P-5-P

Alkaline Phosphatase	73	U/L	20-50 yrs : 53 - 128
-----------------------------	----	-----	----------------------

PNPP, AMP Buffer

			4-19 yr : 54 - 369
--	--	--	--------------------

GGT *	16	U/L	15 - 73
--------------	----	-----	---------

L-gamma-glutamyl-4-nitroanilide/glycylglycine Kinetic

S. PROTEIN	7.4	g/dL	6.3 - 8.2
-------------------	-----	------	-----------

Biuret (Alkaline cupric sulfate), End Point

Albumin	4.5	g/dL	3.5 - 5.0
----------------	-----	------	-----------

Bromocresol Green (BCG), Colorimetric

S. GLOBULIN	2.9	g/dL	2.3 - 3.6
--------------------	-----	------	-----------

Calculated

A/G Ratio	1.6	Ratio	1.0 - 2.3
------------------	-----	-------	-----------

Calculated

This is an Electronically Authenticated Report.

Dr Pankaj AgrawalM.B., D.C.P
Consulting Pathologist

Generated On : 11-Mar-2024 05:02 PM

Approved On : 11-Mar-2024 12:51 PM



Shalby Hospital (A Unit of Shalby Limited) Near Navyug College, Rander Road, Adajan, Surat, Gujarat. India.
 Tel.: 0261 7190000 | Ext.: 851 | Mo.: 9512036046 | Email : pathology.surat@shalby.in | Web : www.shalby.org

PID : SUR0000361353 OP-001

REPORT STATUS : Interim



Patient Name : **Mr Prosenjit Dey** / Registered On : 11-Mar-2024 11:23 AM
 Lab ID : 403900839 Collected On : 11-Mar-2024 11:35 AM
 Gender/Age : Male / 38 Years DOB : 24-Sep-1985 Received On : 11-Mar-2024 11:39 AM
 Ref. By : Dr. Health Check Up . Shalby Sample Type : Fluoride F, Urine (PP),
 Fluoride PP, Urine (F),S

Liver Function Test**Bilirubin Total**

0.6 mg/dL

Azobilirubin/Dyphylline/Diazonium Salt

0-1 day (premature) 1.0 - 8.0
 0-1 day (full term) : 2.0 - 6.0
 1-2 day (premature) : 6.0 - 12.0
 1-2 day (full term) : 6.0 - 10.0
 3-5 day (premature) : 10.0 - 14.0
 3-5 day (full term) : 4.0 - 8.0

Adult : 0.2 - 1.3

Bilirubin Unconjugated

0.4 mg/dL

End-point Colorimetric (Dual wavelength spectrophotometric)

Unconjugated bilirubin
 Adults: 0.0-1.1
 Neonates: 0.6-10.5

Bilirubin Direct

0.2 mg/dL

Calculated

Conjugated bilirubin and
 Delta bilirubin (Bilirubin
 covalently bound to albumin)
 0.0-0.4

This is an Electronically Authenticated Report.

Generated On : 11-Mar-2024 05:02 PM

Approved On : 11-Mar-2024 12:51 PM

Dr Pankaj AgrawalM.B., D.C.P
Consulting Pathologist


   Shalby Hospital (A Unit of Shalby Limited) Near Navyug College, Rander Road, Adajan, Surat, Gujarat, India.
 Tel.: 0261 7190000 | Ext.: 851 | Mo.: 9512036046 | Email : pathology.surat@shalby.in | Web : www.shalby.org

PID : SUR0000361353 OP-001

REPORT STATUS : Interim



Patient Name : Mr Prosenjit Dey	/	Registered On : 11-Mar-2024 11:23 AM
Lab ID : 403900839		Collected On : 11-Mar-2024 11:35 AM
Gender/Age : Male / 38 Years	DOB : 24-Sep-1985	Received On : 11-Mar-2024 11:39 AM
Ref. By : Dr. Health Check Up . Shalby		Sample Type : Serum

Parameter	Result	Unit	Biological Ref. Interval
LIPID PROFILE			
LIPID PROFILE			
Cholesterol	204	mg/dL	Desirable: <200 Borderline High: 200 - 239 High >=240
<i>Cholesterol Esterase, Oxidase, Peroxidase</i>			
SERUM TRIGLYCERIDE	104	mg/dL	Normal : <150 Borderline High : 150-199 High : 200-499 Very High : > 500
<i>Lipase/GK/GPO/POD</i>			
HDL CHOLESTEROL DIRECT *	46	mg/dL	Major risk factor for heart disease : < 40 Negative risk factor for heart disease : >= 60
<i>Phosphotungstic Acid/Mgcl2 - Enzymatic</i>			
Non HDL Cholesterol	158	mg/dL	Optimal : <130 Desirable : 130-159 Borderline high : 159-189 High : 189-220 Very High : >=220
<i>Calculated</i>			
LDL Cholesterol	137	mg/dL	Optimal: <100 Near to above Optimal: 100 - 129 Borderline High: 130 - 159 High: 160 - 189 Very High: > 190
<i>Calculated</i>			
VLDL	21	mg/dL	6 - 38
<i>Calculated</i>			
LDL/dHDL *	3.0		2.5 - 3.5
<i>Calculated</i>			
Chol/dHDL *	4.4	Ratio	3.5 - 5.0
<i>Calculated</i>			

Note: Reference interval as per National Cholesterol Education Programme (NCEP) Adult Treatment Panel III Report. VLDL, CHOL/dHDL RATIO, LDL/dHDL RATIO, LDL Cholesterol, Non HDL Cholesterol are calculated parameters. Estimation of LDL by direct method is recommended when TG > 400 mg/dL.

This is an Electronically Authenticated Report.

Dr Pankaj AgrawalM.B., D.C.P
Consulting Pathologist

Generated On : 11-Mar-2024 05:02 PM

Approved On : 11-Mar-2024 12:51 PM

Shalby Hospital (A Unit of Shalby Limited) Near Navyug College, Rander Road, Adajan, Surat, Gujarat. India.
Tel.: 0261 7190000 | Ext.: 851 | Mo.: 9512036046 | Email : pathology.surat@shalby.in | Web : www.shalby.org

PID : SUR0000361353 OP-001

REPORT STATUS : Interim



Patient Name : Mr Prosenjit Dey	/	Registered On : 11-Mar-2024 11:23 AM
Lab ID : 403900839		Collected On : 11-Mar-2024 11:35 AM
Gender/Age : Male / 38 Years	DOB : 24-Sep-1985	Received On : 11-Mar-2024 11:39 AM
Ref. By : Dr. Health Check Up . Shalby		Sample Type : Serum

Parameter	Result	Unit	Biological Ref. Interval
RENAL FUNCTION TEST			
Urea Nitrogen (BUN)	14	mg/dL	9 - 20
<i>Urease, colorimetric</i>			
UREA	30	mg/dL	19 - 43
<i>Calculated</i>			
Creatinine	1.05	mg/dL	0.66 - 1.25
<i>Enzymatic - Creatinine amidohydrolase</i>			
S. URIC ACID	7.1	mg/dL	3.5 - 8.5
<i>Uricase/Peroxidase, Colorimetric</i>			
Calcium	7.9	mg/dL	8.4 - 10.2
<i>Arsenazo III dye</i>			
Phosphorus *	4.3	mg/dL	2.5 - 4.5
<i>Phosphomolybdate reduction (PMA Phenol)</i>			
Sodium	140	mmol/L	137 - 145
<i>Direct Ion Selective Electrode</i>			
S. POTASSIUM	4.34	mmol/L	3.5 - 5.1
<i>Direct Ion Selective Electrode</i>			
Chloride	100	mmol/L	98 - 107
<i>Direct Ion Selective Electrode</i>			

This is an Electronically Authenticated Report.

Dr Pankaj AgrawalM.B., D.C.P
Consulting Pathologist

Generated On : 11-Mar-2024 05:02 PM

Approved On : 11-Mar-2024 12:51 PM

Shalby Hospital (A Unit of Shalby Limited) Near Navyug College, Rander Road, Adajan, Surat, Gujarat. India.
Tel.: 0261 7190000 | Ext.: 851 | Mo.: 9512036046 | Email : pathology.surat@shalby.in | Web : www.shalby.org

PID : SUR0000361353 OP-001

REPORT STATUS : Interim



Patient Name : Mr Prosenjit Dey	/	Registered On : 11-Mar-2024 11:23 AM
Lab ID : 403900839		Collected On : 11-Mar-2024 11:35 AM
Gender/Age : Male / 38 Years	DOB : 24-Sep-1985	Received On : 11-Mar-2024 11:39 AM
Ref. By : Dr. Health Check Up . Shalby		Sample Type : Serum

Parameter	Result	Unit	Biological Ref. Interval
THYROID PROFILE (TFT)			
Total T3 * <i>Chemiluminescence immunoassay (CLIA)</i>	117	ng/dL	87 - 178
Total T4 * <i>Chemiluminescence immunoassay (CLIA)</i>	9.49	µg/dL	99% Reference Interval (µg/dL) 4.82 - 15.65
TSH * <i>Chemiluminescence immunoassay (CLIA)</i>	2.396	µIU/mL	0.38 - 5.33

This is an Electronically Authenticated Report.

Generated On : 11-Mar-2024 05:02 PM

Approved On : 11-Mar-2024 01:34 PM

Dr Pankaj AgrawalM.B., D.C.P
Consulting Pathologist

Shalby Hospital (A Unit of Shalby Limited) Near Navyug College, Rander Road, Adajan, Surat, Gujarat. India.
Tel.: 0261 7190000 | Ext.: 851 | Mo.: 9512036046 | Email : pathology.surat@shalby.in | Web : www.shalby.org

PID : SUR0000361353 OP-001

REPORT STATUS : Interim



Patient Name : Mr Prosenjit Dey	/	Registered On : 11-Mar-2024 11:23 AM
Lab ID : 403900839		Collected On : 11-Mar-2024 11:35 AM
Gender/Age : Male / 38 Years	DOB : 24-Sep-1985	Received On : 11-Mar-2024 11:38 AM
Ref. By : Dr. Health Check Up . Shalby		Sample Type : Urine

URINE EXAMINATION

Parameter	Result	Unit	Biological Ref. Interval
Physical Examination			
Colour *	Pale Yellow		Pale yellow
Transparency	Clear		Clear
Chemical Examination			
Glucose	<i>Glucose-oxidase/oxidase reaction</i> Negative		Negative
Bilirubin	<i>Azo coupling Reaction with diazonium</i> Negative		Negative
Ketone	<i>Sodium Nitroprusside reation</i> Negative		Negative
Specific Gravity	<i>Refractometric Method - Bromthymol blue</i> 1.025	S.G. value	1.001 - 1.035
Blood	<i>Peroxidase like activity of hemoglobin</i> Negative		Negative
pH	<i>Double Indicator principle</i> 5.0	PH value	4.6 - 8.0
Protein	<i>Protein Error of Indicator Principle</i> Negative		Negative
Urobilinogen *	<i>Modified Ehrlich reaction</i> 0.2	EU/dL	Upto 1.0 mg/dL (EU/dL)
Nitrite *	<i>Diazotization reaction of nitrite with an aromatic amine</i> Negative		Negative
Leucocyte	<i>Leucocyte Esterase Test</i> Negative		Negative
Microscopic Examination			
Pus cells	0-2/hpf	/hpf	0-5/hpf
Red blood cells	Nil	/hpf	NIL/hpf
Epithelial cells	0-2/hpf	/hpf	NA
Crystals	Nil		Nil
Cast *	Nil		Nil
Bacteria	Nil		Nil
Amorphous	Nil		Nil
Yeast	Nil		Nil
Others	Nil		Nil

----- End of Report -----

This is an Electronically Authenticated Report.

Dr Pankaj AgrawalM.B., D.C.P
Consulting Pathologist

Generated On : 11-Mar-2024 05:02 PM

Approved On : 11-Mar-2024 04:37 PM

DR. RUJUTA SHELAT

Consultant Ophthalmologist

Reg. No.:- G-48712

Name :- *PROSEYIT DEY.*

Date:- *11/05/2020.*

Chief Complaints:- *Routine Eye check up*



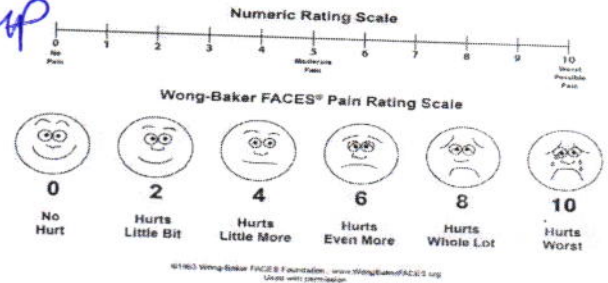

Pain Assessment:-

Past History:-

Family History:-

Allergy:- *No Drug Allergy*

Personal History:- **Habits**:- Alcohol:- Y/N Tobacco: Y/N Smoking: Y/N Regular Exercise: Y/N

General Examination:-

BP:- Pulse:- Temp:-

Systemic Examination:-

HT:- WT:-

Visual Acuity:- *6/6*
6/9

PH Vision:- *6/6*
6/6

NCT *18*
18

SR - 0.25
SR - 0.50 - 0.75 x 85/60

Ant. Segmenet

Both Eye

NNL

SHALBY HOSPITAL, SURAT

Near Navyug College, Rander Road, Adajan, Surat. Gujarat, India. | Ph.: 0261-7190000 | Email : info.surat@shalby.org

SHALBY LIMITED

Regd. Office: Opp. Karnavati Club, S. G. Road, Ahmedabad - 380 015, Gujarat, India.

Corp. Office: B-301 & 302, Mondeal Heights, Opp. Karnavati Club, S. G. Road, Ahmedabad - 380 015, Gujarat, India

Tel: 079 40203000 | Fax: 079 40203109 | info.sg@shalby.org | www.shalby.org

CIN: L85110GJ2004PLC044667

AME
 APR 12 2023 14:11
 ID=10
 R>

SPH	CYL	AX
- 0.75	-1.00	26
- 0.50	-0.25	40
- 0.50	-0.50	44

- 0.50	-0.50	44

 L>

SPH	CYL	AX
- 0.75	-1.00	87
- 0.50	-1.00	95
- 0.75	-0.75	76

- 0.75	-1.00	87

 ID= 63
 irandSeiko.com
 IR-8300K S/N:76BB0963

Anterior Chamber

Rt. EYE

Lt. EYE

Investigation:-

Blood Vessel:-
 Background:-
 Macula:-
 Diagnosis:-

It will complete or

Treatment:-
Refractive Error
Glasses

Nutritional Assessment:-
 Preventive Care & Counsellings:-

Follow Up ON:-
2 months / 800

Signature of the Consultant
[Signature]

Patient's Name: Prasenjit Dey

UHID: 361353

Age: 38 yrs / male

Date: 11 / 03 / 2024

ECHOCARDIOGRAPHY REPORT

Valves:-

Mitral valve :Normal, No MR

Aortic valve :Normal, No AR

Tricuspid valve :Normal, No TR

Pulmonary valve:Normal, No PR

Chambers:-

Left Atrium:Normal

Right Atrium:Normal

Right Ventricle:Normal size cavity, Good RV systolic function With TAPSE:20

Left Ventricle: Normal size cardiac chambers, No Regional wall Motion abnormality.

Normal LV systolic function
with Ejection Fraction 60 %.

Normal Diastolic Flow Pattern.

Septae:-

IVS: Intact. No residual VSD.

IAS :Intact.

Pericardium:Normal.

IVC:13 mm with more than 50% collapsibility.

OTHER FINDINGS :- Bilateral lung angle clear

CONCLUSION:-

- Normal LV Systolic function
- No RWMA
- EF 60 %

DR.SUSHIL YADAV
Consultant Clinical cardiologist

Note : Normal echo study does not rule out underlying Coronary artery disease

SHALBY HOSPITAL, SURAT

Near Navyug College, Rander Road, Adajan, Surat. Gujarat, India. | Ph.: 0261-7190000 | Email : info.surat@shalby.org

SHALBY LIMITED

Regd. Office: Opp. Karnavati Club, S. G. Road, Ahmedabad - 380 015, Gujarat, India.
Corp. Office: B-301 & 302, Mondeal Heights, Opp. Karnavati Club, S. G. Road, Ahmedabad - 380 015, Gujarat, India
Tel: 079 40203000 | Fax: 079 40203109 | info.sg@shalby.org | www.shalby.org
CIN: L85110GJ2004PLC044667



Pre - op

Post - op

Health Check-up

Date : 11/03/24

Patient Reg. No. : _____

Patient Name : Poo sensit key

Age / Sex : 38 / M

Address : Palam Road

Complaints : NAD

Pain : _____

Bleeding gums : _____

Swelling : _____

Sensitivity : _____

Pus Discharge : _____

Medical History : NAD

Hypertension : _____ DM _____ Acidity _____ Pregnancy : _____

Bleeding Disorders : _____ Asthma : _____ Allergy : _____

Past Surgical Intervention : _____

Any Medication : _____

On Examination : NAD

Abscess : _____ Food lodgement : _____

Periodontitis : _____ Gingivitis : _____

Missing Teeth : _____ Mobility : _____

Treatment Advised :

Scaling : Sitzings 1 2 3 Deep Perio Surgery : _____

Restoration : _____ Class V Fillings : _____

RCT : 6 Extraction : _____

Dentures : _____ Partial Denture : _____

Implants : _____ Adv. Crown & Bridge : 16 (To be changed)

Present : _____

Crown / Bridge Replacement :

Advised Crown / Bridge :

Advised X - Ray / O.P.G. :

Some Golden Rules :

1. Brush your teeth twice a day.
2. Floss your teeth daily.
3. Gargle forcefully after each meal.
4. Visit your dentist twice a year.
5. Any dental treatment should be performed in an well maintained.
 - hygienic setup using "autoclaved" instruments & "sterilized pouch" facility.
 - After knee replacement any treatment should be done under "Antibiotic Coverage"

Aditi Jemane

Dr. Darshini V. Shah
(Consultant Dental Surgeon)

ID:

Name:

Sex: M

cm

kg

Birth date:

/

mmHg

years

Medication:

Symptoms:

History:

Heart rate

69

bpm

PR int

182

ms

QRS dur

88

ms

QT/QTc(E) int

366/ 385

ms

P/QRS/T axis

6/ 50/ 38

°

V5/SV1 amp

1.69/ 0.51

mV

V5+SV1 amp

2.20

mV

1100 Sinus rhythm

4038 Nonspecific ST elevation

9130 ** borderline ECG **

Prusinit+ dey

Unconfirmed Report

Reviewed by:

WNL

10 mm/mV 25 mm/s Filter: H50 d 100 Hz

5 mm/mV



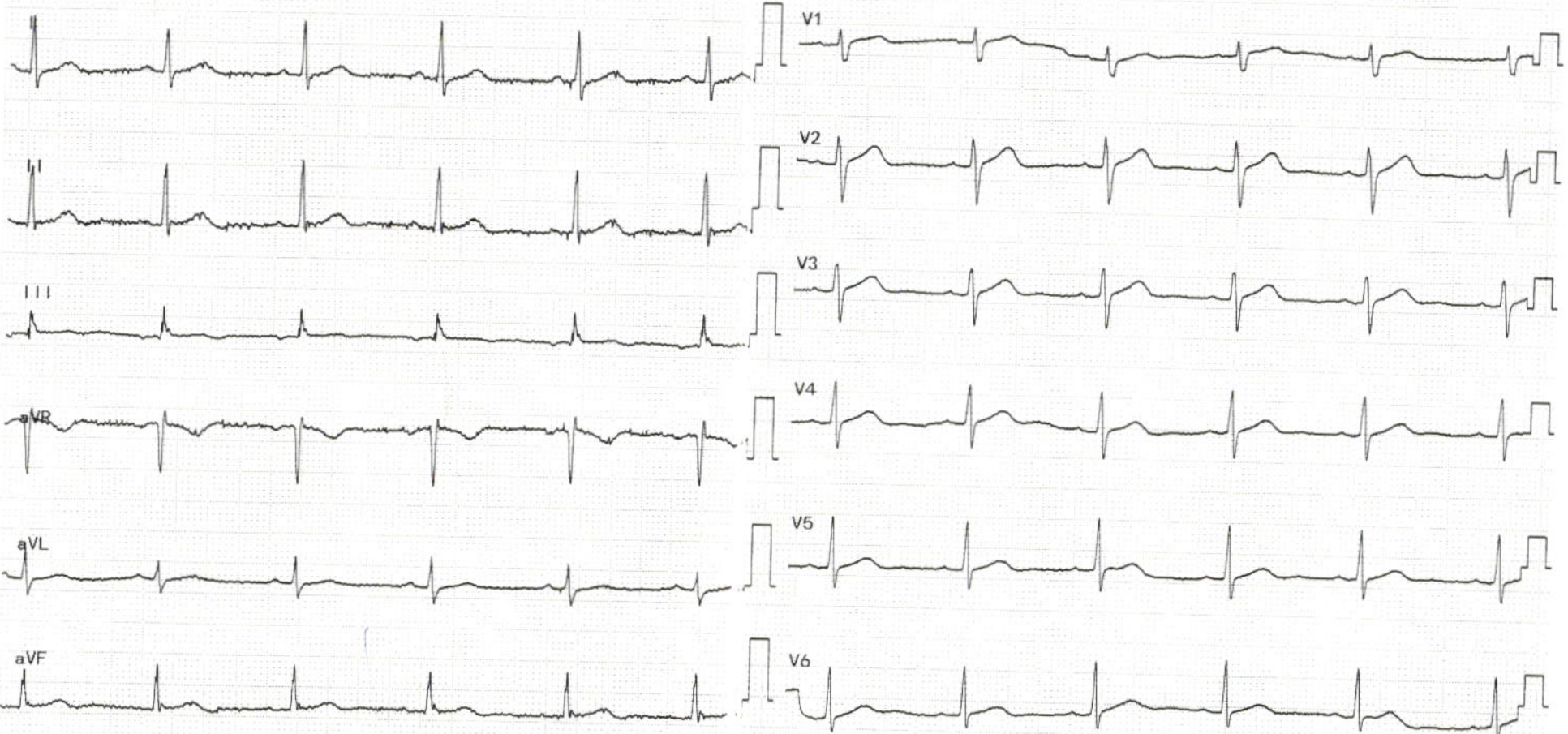

Patient Name: PROSENJIT DEY		UHID: 361353	
Age / Sex: 38 Yrs. / Male		Study:	USG Abdomen + Pelvis
Referred By:	Dr. at shalby Hospital	Date: 11/03/2024	

ULTRASOUND OF ABDOMEN AND PELVIS

Liver is normal in size shows grade I fatty changes. No focal lesion seen. The Hepatic veins appear normal. No evidence of dilated I.H.B.R. **Portal vein** appears normal.

Gall bladder is well distended and appears normal. No evidence of calculi seen. Wall appears normal. No pericholecystic fluid seen. **CBD** appears normal.

Pancreas appears normal in size and echotexture.

Spleen appears normal in size and appearance. No focal lesion seen.

Right kidney It shows normal echotexture and corticomedullary differentiation. There is no evidence of scarring, hydronephrosis or calculi.

Left kidney It shows normal echotexture and corticomedullary differentiation. There is no evidence of scarring, hydronephrosis or calculi.

Urinary bladder well distended and appears normal. No evidence of any intraluminal mass or calculi.

Prostate is normal in size and measures 30 x 36 x 35 mm (Approx. vol- 20 cc). It has smooth outlines and normal reflectivity.

No ascites is seen. No abnormal bowel wall thickening and dilatation seen.

IMPRESSION:

- Grade I fatty liver.
- No other significant abnormality is seen.

Thanks for referral.

**DR. ASHUTOSH GANDHI**DMRD (Radiodiagnosis)
G-14916**SHALBY HOSPITAL, SURAT**

Near Navyug College, Rander Road, Adajan, Surat. Gujarat, India. | Ph.: 0261-7190000 | Email : info.surat@shalby.org

SHALBY LIMITED

Regd. Office: Opp. Karnavati Club, S. G. Road, Ahmedabad - 380 015, Gujarat, India.

Corp. Office: B-301 & 302, Mondeal Heights, Opp. Karnavati Club, S. G. Road, Ahmedabad - 380 015, Gujarat, India

Tel: 079 40203000 | Fax: 079 40203109 | info.sg@shalby.org | www.shalby.org

CIN: L85110GJ2004PLC044667