MEDICOVER HOSPITALS
NAVI MUMBAI

DEPARTMENT OF LABORATORY

Patient Name	: Mr. DHOK SURAJ MOHAN	**Age /Gender**	: 33 Y(s)/Male
Bill No/ UMR No	: NMBC63336/NMU0048893	**Referred By**	: Dr. DMO
Received Dt	: 23-Mar-24 08:42 am	**Report Date**	: 23-Mar-24 06:14 pm

FINAL REPORT

Parameters	Specimen	Result	Biological Reference Intervals	Method
CUE(COMPLETE URINE EXAMINATION)				
PHYSICAL EXAMINATION				
VOLUME	Urine	30 ML		
COLOUR		PALE YELLOW	PALE YELLOW	
APPEARANCE		CLEAR	CLEAR	
DEPOSIT		ABSENT	ABSENT	
CHEMICAL EXAMINATION				
SPECIFIC GRAVITY	Urine	1.020	1.000 - 1.030	Dipstick
PH		5.0	5.0 - 8.0	Dipstick
PROTEIN		NEGATIVE	NEGATIVE	Dipstick/Heat coagulation test
GLUCOSE		ABSENT	ABSENT	Dipstick/Benedict's test
UROBILINOGEN		NORMAL	NORMAL	Dipstick
KETONE		NEGATIVE	NEGATIVE	Dipstick/Rothera's Nitroprusside test.
BLOOD		NEGATIVE	NEGATIVE	Dipstick/Microcsopy
BILIRUBIN		NEGATIVE	NEGATIVE	Dipstick/Fouchet's test
BILE SALT		NEGATIVE	NEGATIVE	Hay's sulpher powder test
BILE PIGMENT		NEGATIVE	NEGATIVE	Fouchet test
NITRITE		NEGATIVE	NEGATIVE	Dipstick
LEUCOCYTE ESTERASE		NEGATIVE	NEGATIVE	
MICROSCOPIC EXAMINATION				
PUS CELLS	Urine	1-2	0 - 5 /hpf	
RBC		NIL	0 - 5 /hpf	
EPITHELIAL CELLS		0-1	0 - 5 /hpf	
CRYSTALS		NIL	NIL	
CASTS		NIL	NIL	
BACTERIA		ABSENT		MICROSCOPIC EXAMINATION
YEAST		ABSENT		MICROSCOPIC EXAMINATION
AMORPHOUS DEPOSITS		ABSENT		MICROSCOPIC EXAMINATION
SPERMATOZOA				MICROSCOPIC EXAMINATION
MUCUS THREAD		ABSENT		MICROSCOPIC EXAMINATION

Sector 10, Opp. Elite Enclave CHS, Kharghar, Navi Mumbai, Panvel - 410210
Ph: 040 6833 4455, info@medicoverhospitals.in
www.medicoverhospitals.in

MEDICOVER HOSPITALS
NAVI MUMBAI

DEPARTMENT OF LABORATORY

Patient Name	: Mr. DHOK SURAJ MOHAN	**Age /Gender**	: 33 Y(s)/Male
Bill No/ UMR No	: NMBC63336/NMU0048893	**Referred By**	: Dr. DMO
Received Dt	: 23-Mar-24 08:42 am	**Report Date**	: 23-Mar-24 06:14 pm

Parameters	Specimen	Result	Biological Reference In	Method
NOTE		Microscopic examination of urine is carried out on centrifuged urinary sediment.		

*** End Of Report ***

Sector 10, Opp. Elite Enclave CHS, Kharghar, Navi Mumbai, Panvel - 410210
Ph: 040 6833 4455, info@medicoverhospitals.in
www.medicoverhospitals.in

MEDICOVER HOSPITALS
NAVI MUMBAI

DEPARTMENT OF LABORATORY

Patient Name	: Mr. DHOK SURAJ MOHAN	**Age /Gender**	: 33 Y(s)/Male
Bill No/ UMR No	: NMBC63336/NMU0048893	**Referred By**	: Dr. DMO
Received Dt	: 23-Mar-24 08:42 am	**Report Date**	: 23-Mar-24 10:50 am

FINAL REPORT

Parameter	Specimen	Result Values	Biological Reference	Method
COMPLETE BLOOD COUNT				
RBC				
R B C COUNT	Blood	4.97	4.5 - 5.5 10^6/µL	
HEMOGLOBIN		15.4	13.0 - 17.0 g/dl	
PCV/HCT		45.2	40 - 50 % 36 - 46 %	
MCV		91	83 - 101 fl 83 - 101 fl	
MCH		31.0	27 - 32 pg	
MCHC		34.2	31.5 - 34.5 g/dL	
RDW(cv)		11.4	11.6 - 14.0 %	
PLATELETS				
PLATELET COUNT	Blood	334	150 - 400 10^3/µL	
MPV		7.9	7.5 - 11.5 fl	
WBC				
TC (TOTAL LEUCOCYTE COUNT)	Blood	5.1	4.0 - 11.0 10^3/µl	
DIFFERENTIAL COUNT				
NEUTROPHILS	Blood	45	40 - 80 %	
LYMPHOCYTES		44	20 - 40 %	
MONOCYTES		09	02 - 10 %	
EOSINOPHILS		02	00 - 06 %	
BASOPHILS		00	00 - 01 %	
ESR	CITRATED BLOOD	07	0 - 10 mm/1st hour	WESTERGREN`S METHOD

*** End Of Report ***

Sector 10, Opp. Elite Enclave CHS, Kharghar, Navi Mumbai, Panvel - 410210
Ph: 040 6833 4455, info@medicoverhospitals.in
www.medicoverhospitals.in

DEPARTMENT OF LABORATORY

Patient Name	: Mr. DHOK SURAJ MOHAN	**Age /Gender**	: 33 Y(s)/Male
Bill No/ UMR No	: NMBC63336/NMU0048893	**Referred By**	: Dr. DMO
Received Dt	: 23-Mar-24 08:42 am	**Report Date**	: 23-Mar-24 11:39 am

FINAL REPORT

Parameters	Specimen	Result	Biological Reference Intervals	Method
HBA1C (GLYCOSYLATED HAEMOGLOBIN)				
HBA1C		5.6	< 5.7 Normal Prediabetic 5.7 - 6.4 & >/=6.5 Diabetic %	TINIA
MPG(Mean Plasma Glucose)		114	Excellent Control : 90 - 120 mg/dL Good Control : 121 - 150 mg/dL	
SERUM CREATININE				
CREATININE		0.90	0.8 - 1.3 mg/dl	Method : jaffe
BUN / CREATININE RATIO				
BUN (Blood Urea Nitrogen.)		13	7.0 - 21.0 mg/dL	Calculated
SERUM CREATININE		0.90	0.8 - 1.3 mg/dL	
BUN / CREATININE RATIO		14.44	10 - 20	
LFT(LIVER FUNCTION TEST)				
TOTAL BILIRUBIN		0.6	< 1.2 mg/dL	Method : Diazo Method
DIRECT BILIRUBIN		0.2	<= 0.20 mg/dL	Method: Diazo Method
INDIRECT BILIRUBIN		0.4	<= 1.0 mg/dL	
SGPT (ALT)		23	<= 41 U/L	Method : UV without P5P
SGOT (AST)		18	<= 40 U/L	Method : UV without P5P
ALKALINE PHOSPHATASE (ALP)		86	40 - 129 U/L 35 - 105 U/L	Method : PNPP, AMP Buffer - IFCC Ref.
TOTAL PROTEINS		7.8	6.0 - 8.0 g/dL	Method : Biuret method
SERUM ALBUMIN		5.0	3.5 - 5.2 g/dL	Method : Bromcresol Green (BCG)
GLOBULINS		2.8	2.5 - 3.5 g/dL	
A/G RATIO		1.79	1.2 - 2.5	
GAMMA GLUTAMYL TRANSFERASE(GGT)		23	10 - 71 U/L	Method : G-glutamyl-carboxy-nitroanilide - IFCC Ref.
BUN(BLOOD UREA NITROGEN)				
BUN (Blood Urea Nitrogen.)		13	7.0 - 21.0 mg/dL	Calculated
TOTAL PROTEIN				
TOTAL PROTEINS		7.8	6.0 - 8.0 g/dL	Method : Biuret method
LIPID PROFILE				

Sector 10, Opp. Elite Enclave CHS, Kharghar, Navi Mumbai, Panvel - 410210
Ph: 040 6833 4455, info@medicoverhospitals.in
www.medicoverhospitals.in

MEDICOVER HOSPITALS
NAVI MUMBAI

DEPARTMENT OF LABORATORY

Patient Name	: Mr. DHOK SURAJ MOHAN	**Age /Gender**	: 33 Y(s)/Male
Bill No/ UMR No	: NMBC63336/NMU0048893	**Referred By**	: Dr. DMO
Received Dt	: 23-Mar-24 08:42 am	**Report Date**	: 23-Mar-24 11:39 am

Parameters	Specimen	Result	Biological Reference In	Method
TOTAL CHOLESTEROL		223	Desirable : : < 200 mg/dL Borderline High : : 200 - 239 mg/dL High risk : > 240 mg/dL	METHOD : Enzymatic colorimetric
HDL CHOLESTEROL		37	Low : : < 40 mg/dL High : : > 60 mg/dL	Homogeneous enzymatic colorimetric
LDL CHOLESTEROL		157	Optimal : - < 100 mg/dL Near Optimal : 100 - 129 mg/dL Borderline High : 130 - 159 mg/dL High : 160 - 189 mg/dL Very High : - > 190 mg/dL	Direct-Enzymatic colorimetric
VLDL		43		
SERUM TRYGLYCERIDES		216	< 150 mg/dL Borderline High : 150 - 199 mg/dL High : 200 - 499 mg/dL	METHOD: Enzymatic colorimetric
CHO/HDL RATIO		6.03	Normal : - < 3.5 High Risk : - > 5.0	
LDL/HDL RATIO		4.24		
SERUM URIC ACID		7.5	3.4 - 7.0 mg/dL	uricase
FBS (FASTING BLOOD GLUCOSE WITH URINE GLUCOSE)				
FASTING BLOOD GLUCOSE		94	Normal Range : 70 - 99 mg/dL	Hexokinase
FASTING URINE SUGAR		NIL		
T3,T4 AND TSH				
T3		138.7	70 - 204 ng/dL	Method : ECLIA
T4		7.43	5.1 - 14.1 ug/dL	Method : ECLIA
TSH(THYROID STIMULATING HORMONE)		2.01	0.270 - 4.20 uIU/mL	Method : ECLIA
PLBS (POST LUNCH BLOOD SUGAR WITH URINE SUGAR)				
PLBS (POST LUNCH BLOOD GLUCOSE)		99	110 - 180 mg/dL	Hexokinase
URINE SUGAR		NIL		Dipstick

*** End Of Report ***

Sector 10, Opp. Elite Enclave CHS, Kharghar, Navi Mumbai, Panvel - 410210
Ph: 040 6833 4455, info@medicoverhospitals.in
www.medicoverhospitals.in

MEDICOVER HOSPITALS
NAVI MUMBAI

DEPARTMENT OF LABORATORY

Patient Name	: Mr. DHOK SURAJ MOHAN	**Age /Gender**	: 33 Y(s)/Male
Bill No/ UMR No	: NMBC63336/NMU0048893	**Referred By**	: Dr. DMO
Received Dt	: 23-Mar-24 11:52 am	**Report Date**	: 23-Mar-24 06:10 pm

Parameter	Specimen	Result Values	Biological Reference	Method

Lab Incharge

Dr. VISHAL MEHROTRA, MD Pathology
Head, Laboratory Services
Consultant Hematopathologist

Verified By : : 022633

Test results related only to the item tested.

Sector 10, Opp. Elite Enclave CHS, Kharghar, Navi Mumbai, Panvel - 410210
Ph: 040 6833 4455, info@medicoverhospitals.in
www.medicoverhospitals.in

MEDICOVER HOSPITALS

MEDICOVER HOSPITALS

MEDICAL HEALTH CHECK- UP ASSESMENT FORM

NAME : Mr / Mrs Dhoot Suresh Mohan DATE: 23/3/24

AGE : 33yrs SEX: Male/ Female

NMU: NMU000488493 DOCTOR'S NAME: Health - Package

TEMP :	97.6 °f	**BP :**	108/70 mmHg
PULSE :	90 b/m	**HEIGHT :**	166 cm
RR :	20 b/m	**WEIGHT :**	67.9 kg
SPO2 :	98 % RA	**HGT:**	–

REMARK:

MEDICOVER
HOSPITALS
NAVI MUMBAI

Suraj.

S/B:- Dr. Mandira Kamble

O/E:- Caries ⊂ 18

Advice:- Restoration ⊂ 18

mskamble

Dr Mandira Sushil Kamble
MDS In Conservative Dentistry And Endodontics
Reg. No. A-43282

8850698203.

HC 48893 SURAJ DHOK 3/23/2024 12:43:27 PM
33 Years Male

Rate	96	. Sinus rhythm	normal P axis, V-rate 50- 99
		. Biatrial enlargement	P>80mS,<-0.15mV V1 &>0.30mV 2 lds
PR	144	. RSR' in V1 or V2, probably normal variant	small R' only
QRSD	87	. ST elev, probable normal early repol pattern	ST elevation, age<55
QT	339		
QTc	429		

--AXIS--
P 74
QRS 4
T 62

- ABNORMAL ECG -

12 Lead; Standard Placement

Unconfirmed Diagnosis

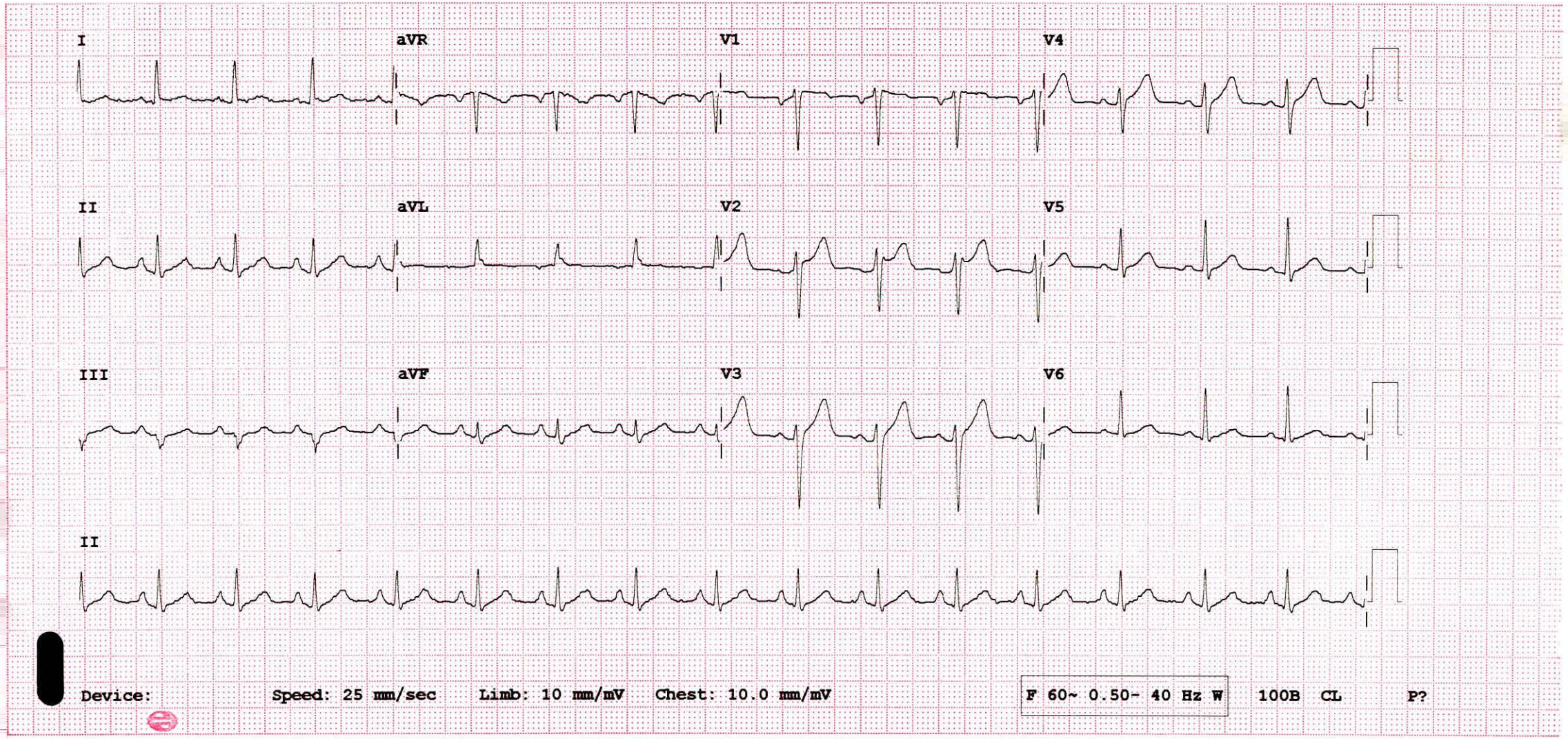

Device: Speed: 25 mm/sec Limb: 10 mm/mV Chest: 10.0 mm/mV F 60~ 0.50~ 40 Hz W 100B CL P?

MEDICOVER HOSPITALS

Patient ID:	*NMU0048893*	*Patient Name:*	*DHOK SURAJ MOHAN*
Age:	*33 Years*	*Sex:*	*M*
Accession Number:	*NMBC63336*	*Modality:*	*DX*
Referring Physician:	*DR.DMO*	*Study:*	*CHEST*
Study Date:	*23-Mar-2024*		

X RAY CHEST PA VIEW

Both lungs are clear.

The frontal cardiac dimensions are normal.

The pleural spaces are clear.

Both hilar shadows are normal in position and density.

No diaphragmatic abnormality is seen.

The soft tissues and bony thorax are normal.

Impression:

No significant abnormality is seen.

DR JAMILA FANI
Consultant Radiologist
MBBS, MD

Date: 25-Mar-2024 17:16:54

MEDICOVER HOSPITALS

Patient ID:	*NMU0048893*	*Patient Name:*	*DHOK SURAJ MOHAN*
Age:	*33 Years*	*Sex:*	*M*
Accession Number:	*NMBC63336*	*Modality:*	*US*
Referring Physician:	*DR.DMO*	*Study:*	*USG ABDOMEN WHOLE*
Study Date:	*23-Mar-2024*		

ULTRASOUND EXAMINATION OF ABDOMEN & PELVIS

The Liver is normal in size and shows a normal parenchymal reflectivity. No focal lesion is seen. The Hepatic veins appear normal. There is no IHBR dilatation. The portal vein appears normal.

The gall bladder is physiologically distended with normal wall thickness. There is no evidence of gallstones. C.B.D. is of normal caliber.

The Pancreas is normal in size and shows homogeneous reflectivity.

The spleen is normal size. It measures 11.6 cm in long axis. No focal lesion is seen.

Both kidneys are normal in position and size. They show normal cortical reflectivity and cortico-medullary distinction.
The Right Kidney measures 9.5 x 4.8 cm.
The Left Kidney measures 10.4 x 5.2 cm.
There is no evidence of renal calculi, hydronephrosis, or mass noted.

There is no evidence of ascites or para aortic lymphadenopathy.

The Urinary bladder is adequately distended and shows normal wall thickness. No evidence of any intraluminal mass or calculi.

The Prostate gland is normal in size.
It has smooth outlines and normal reflectivity.
It measures 3.7 x 2.8 x 2.5 cm corresponding to an estimated weight of 14.4 gms.

A small defect of size 18 x 16 mm is seen at level of umbilicus through which herniation of omentum is noted.

IMPRESSION:

- **Umbilical hernia containing omentum.**
- **No other significant abnormality is seen.**

DR JAMILA FANI
Consultant Radiologist
MBBS, MD

Date: 23-Mar-2024 10:34:29