MEDICOVER HOSPITALS
NAVI MUMBAI

DEPARTMENT OF LABORATORY

Patient Name	: Mr. DHARMVIR	**Age /Gender**	: 40 Y(s)/Male
Bill No/ UMR No	: NMBC63442/NMU0048868	**Referred By**	: Dr. DMO
Received Dt	: 23-Mar-24 10:59 am	**Report Date**	: 23-Mar-24 03:05 pm

FINAL REPORT

Parameter	Specimen	Result Values	Biological Reference	Method
COMPLETE BLOOD COUNT				
RBC				
R B C COUNT	Blood	4.19	4.5 - 5.5 10^6/µL	
HEMOGLOBIN		13.6	13.0 - 17.0 g/dl	
PCV/HCT		40.4	40 - 50 % 36 - 46 %	
MCV		96	83 - 101 fl 83 - 101 fl	
MCH		32.4	27 - 32 pg	
MCHC		33.6	31.5 - 34.5 g/dL	
RDW(cv)		11.4	11.6 - 14.0 %	
PLATELETS				
PLATELET COUNT	Blood	189	150 - 400 10^3/µL	
MPV		11.1	7.5 - 11.5 fl	
WBC				
TC (TOTAL LEUCOCYTE COUNT)	Blood	8.9	4.0 - 11.0 10^3/µl	
DIFFERENTIAL COUNT				
NEUTROPHILS	Blood	54	40 - 80 %	
LYMPHOCYTES		36	20 - 40 %	
MONOCYTES		06	02 - 10 %	
EOSINOPHILS		04	00 - 06 %	
BASOPHILS		00	00 - 01 %	
ESR	CITRATED BLOOD	50	0 - 10 mm/1st hour	WESTERGREN`S METHOD

*** End Of Report ***

Sector 10, Opp. Elite Enclave CHS, Kharghar, Navi Mumbai, Panvel - 410210
Ph: 040 6833 4455, info@medicoverhospitals.in
www.medicoverhospitals.in

DEPARTMENT OF LABORATORY

Patient Name	: Mr. DHARMVIR	**Age /Gender**	: 40 Y(s)/Male
Bill No/ UMR No	: NMBC63442/NMU0048868	**Referred By**	: Dr. DMO
Received Dt	: 23-Mar-24 10:59 am	**Report Date**	: 23-Mar-24 02:00 pm

FINAL REPORT

Parameters	Specimen	Result	Biological Reference Intervals	Method
SERUM ELECTROLYTES				
SERUM SODIUM		140	136 - 145 mmol/L	ISE INDIRECT
SERUM POTASSIUM		4.3	3.5 - 5.1 mmol/L	ISE INDIRECT
SERUM CHLORIDES		105	98 - 107 mmol/L	ISE INDIRECT
FBS (FASTING BLOOD GLUCOSE WITH URINE GLUCOSE)				
FASTING BLOOD GLUCOSE		112	Normal Range : 70 - 99 mg/dL	Hexokinase
FASTING URINE SUGAR		NIL		
HBA1C (GLYCOSYLATED HAEMOGLOBIN)				
HBA1C		7.1	< 5.7 Normal Prediabetic 5.7 - 6.4 & >/=6.5 Diabetic %	TINIA
MPG(Mean Plasma Glucose)		157	Excellent Control : 90 - 120 mg/dL Good Control : 121 - 150 mg/dL	
PLBS (POST LUNCH BLOOD SUGAR WITH URINE SUGAR)				
PLBS (POST LUNCH BLOOD GLUCOSE)		170	110 - 180 mg/dL	Hexokinase
URINE SUGAR		NIL		Dipstick
PSA (PROSTATE SPECIFIC ANTIGEN).				
PROSTATE SPECIFIC ANTIGEN (PSA)		0.582	0 - 4.0 ng/mL	Method : ECLIA
T3,T4 AND TSH				
T3		160.1	70 - 204 ng/dL	Method : ECLIA
T4		9.39	5.1 - 14.1 ug/dL	Method : ECLIA
TSH(THYROID STIMULATING HORMONE)		1.93	0.270 - 4.20 uIU/mL	Method : ECLIA
LFT(LIVER FUNCTION TEST)				
TOTAL BILIRUBIN		0.6	< 1.2 mg/dL	
DIRECT BILIRUBIN		0.2	<= 0.20 mg/dL	
INDIRECT BILIRUBIN		0.4	<= 1.0 mg/dL	
SGPT (ALT)		57	<= 41 U/L	
SGOT (AST)		30	<= 40 U/L	
ALKALINE PHOSPHATASE (ALP)		111	40 - 129 U/L 35 - 105 U/L	
TOTAL PROTEINS		8.5	6.0 - 8.0 g/dL	Method : Biuret method

Sector 10, Opp. Elite Enclave CHS, Kharghar, Navi Mumbai, Panvel - 410210
Ph: 040 6833 4455, info@medicoverhospitals.in
www.medicoverhospitals.in

DEPARTMENT OF LABORATORY

Patient Name	: Mr. DHARMVIR	**Age /Gender**	: 40 Y(s)/Male
Bill No/ UMR No	: NMBC63442/NMU0048868	**Referred By**	: Dr. DMO
Received Dt	: 23-Mar-24 10:59 am	**Report Date**	: 25-Mar-24 10:36 am

Parameters	Specimen	Result	Biological Reference In	Method
SERUM ALBUMIN		5.1	3.5 - 5.2 g/dL	
GLOBULINS		3.4	2.5 - 3.5 g/dL	
A/G RATIO		1.5	1.2 - 2.5	
GAMMA GLUTAMYL TRANSFERASE(GGT)		60	10 - 71 U/L	
TOTAL PROTEIN				
TOTAL PROTEINS		8.5	6.0 - 8.0 g/dL	Method : Biuret method
LIPID PROFILE				
TOTAL CHOLESTEROL		206	Desirable : : < 200 mg/dL Borderline High : : 200 - 239 mg/dL High risk : > 240 mg/dL	METHOD : Enzymatic colorimetric
HDL CHOLESTEROL		46	Low : : < 40 mg/dL High : : > 60 mg/dL	
LDL CHOLESTEROL		143	Optimal : - < 100 mg/dL Near Optimal : 100 - 129 mg/dL Borderline High : 130 - 159 mg/dL High : 160 - 189 mg/dL Very High : - > 190 mg/dL	
VLDL		24		
SERUM TRYGLYCERIDES		119	< 150 mg/dL Borderline High : 150 - 199 mg/dL High : 200 - 499 mg/dL	
CHO/HDL RATIO		4.48	Normal : - < 3.5 High Risk : - > 5.0	
LDL/HDL RATIO		3.11		
BUN / CREATININE RATIO				
BUN (Blood Urea Nitrogen.)		10	7.0 - 21.0 mg/dL	Calculated
SERUM CREATININE		1.01	0.8 - 1.3 mg/dL	
BUN / CREATININE RATIO		9.90	10 - 20	
BUN(BLOOD UREA NITROGEN)				
BUN (Blood Urea Nitrogen.)		10	7.0 - 21.0 mg/dL	Calculated
SERUM URIC ACID		7.0	3.4 - 7.0 mg/dL	uricase

*** End Of Report ***

Sector 10, Opp. Elite Enclave CHS, Kharghar, Navi Mumbai, Panvel - 410210
Ph: 040 6833 4455, info@medicoverhospitals.in
www.medicoverhospitals.in

MEDICOVER HOSPITALS
NAVI MUMBAI

DEPARTMENT OF LABORATORY

Patient Name	: Mr. DHARMVIR	**Age /Gender**	: 40 Y(s)/Male
Bill No/ UMR No	: NMBC63442/NMU0048868	**Referred By**	: Dr. DMO
Received Dt	: 23-Mar-24 10:59 am	**Report Date**	: 25-Mar-24 10:36 am

Parameters	Specimen	Result	Biological Reference In	Method

Lab Incharge

Dr. VISHAL MEHROTRA, MD Pathology
Head- Laboratory Services
Consultant Hematopathologist

Verified By : : 026560

Test results related only to the item tested.

No part of the report can be reproduced without written permission of the laboratory.

Sector 10, Opp. Elite Enclave CHS, Kharghar, Navi Mumbai, Panvel - 410210
Ph: 040 6833 4455, info@medicoverhospitals.in
www.medicoverhospitals.in

MEDICOVER HOSPITALS
NAVI MUMBAI

2D ECHO CARDIOGRAPHY WITH COLOUR DOPPLER

Name	: Mr. Dharmvir	Date:- 23/03/2024
Age / Sex	: 40 Yrs / Male	UMR No. 0048868
Referred By	: Health Checkup	

FINDINGS:

- No left ventricle regional wall motion abnormality.
- Normal left ventricle systolic function. LVEF = 60%.
- No left ventricle diastolic dysfunction. No e/o raised LVEDP.
- Trivial mitral regurgitation.
- No aortic regurgitation. No aortic stenosis.
- Trivial tricuspid regurgitation. No pulmonary hypertension. PASP = 22 mm Hg.
- No left ventricle clot / vegetation.
- Intact IAS and IVS.
- Normal right atrium and right ventricle dimensions.
- Normal left atrium and left ventricle dimensions.
- Normal right ventricle systolic function. No hepatic congestion.

IMP:

- **No RWMA.**
- **Trivial MR and TR. No PH.**
- **Normal LV and RV systolic function.**

DR. KESHAV KALE
DNB (Cardiology), MD (Medicine), MBBS
PhD (Cardiology), MNAMS, LL.B (Law)
FSCAI (USA), AFACC (USA), FESC (EU)
Consultant & Interventional Cardiologist

M-MODE MEASURMENTS:

LA	35	mm
AO root	29	mm
AO CUSP SEP	18	mm
LVID(s)	31	mm
LVID(d)	43	mm
IVS(d)	11	mm
LVPW(d)	10	mm
RVID(d)	29	mm
RA	32	mm
LVEF	60	%

	PEAK	MEAN	Vmax	Gradient of Regurgitation
MITRAL	N			Trivial
AORTIC	7			Nil
TRICUSPID	22			Trivial
PULMONERY	4.4			Nil

hc 48868 dhamvir 1/7/2008 4:13:40 AM
40 Years Male

Rate 84 . Sinus rhythm.....normal P axis, V-rate 50- 99
. Borderline T wave abnormalities.....T/QRS ratio < 1/20 or flat T
PR 156
QRSD 99
QT 351
QTc 415

--AXIS--
P 68
QRS 66
T 16
12 Lead; Standard Placement

- BORDERLINE ECG -

Unconfirmed Diagnosis

wave

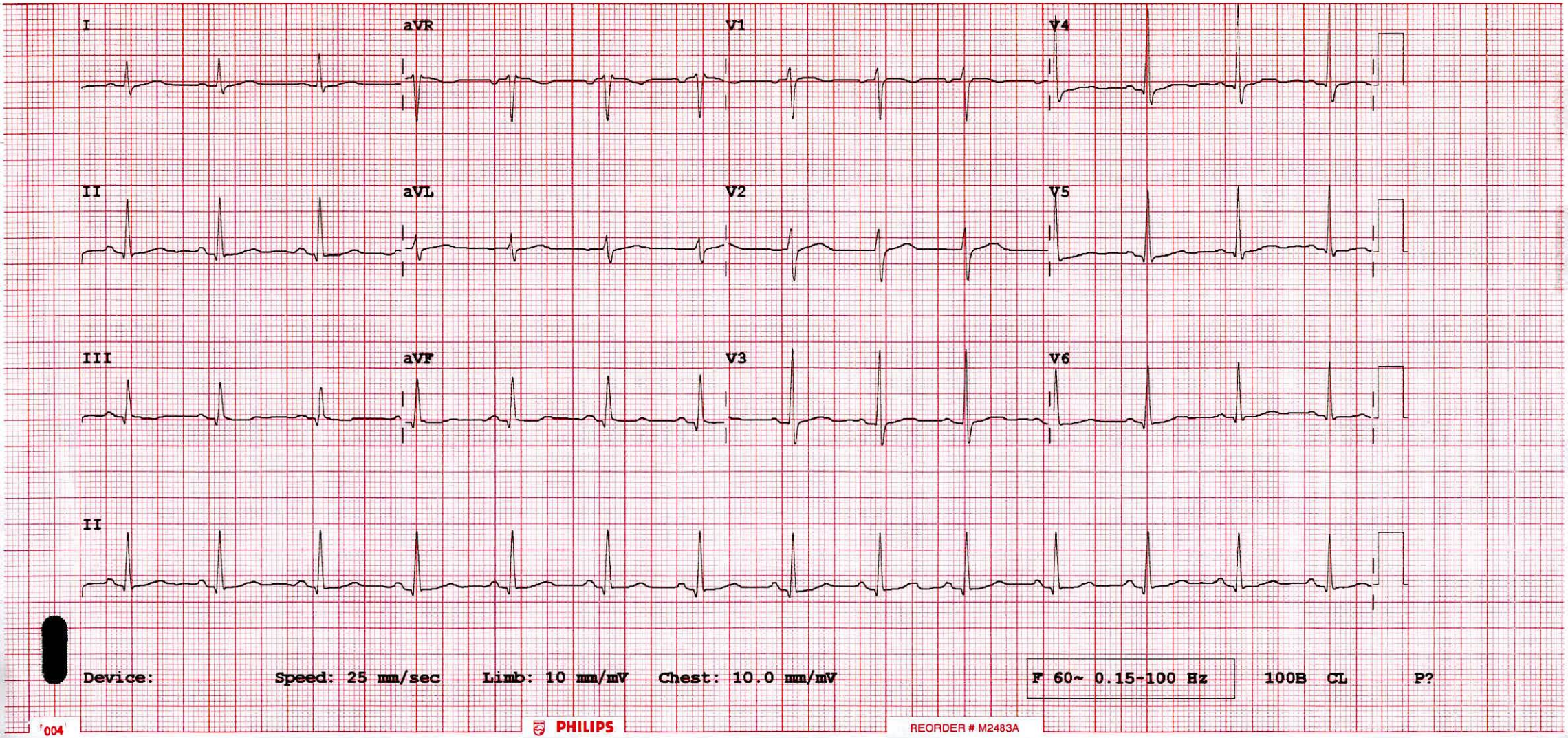

Device: Speed: 25 mm/sec Limb: 10 mm/mV Chest: 10.0 mm/mV F 60~ 0.15-100 Hz 100B CL P?

004 PHILIPS REORDER # M2483A

MEDICOVER
HOSPITALS
NAVI MUMBAI

Dharmvir .

S/B :- Dr. Mandira Kamble

O/E :- stain + calculus +++

Advice :- Oral prophylaxis .

Rx Dental floss.

Dr Mandira Sushil Kamble
MDS In Conservative Dentistry And Endodontics
Reg. No. A-43282

DEPARTMENT OF OPHTHALMOLOGY

MEDICOVER HOSPITALS
NAVI MUMBAI

DATE: 23/03/24

PATIENT NAME: Mrs Dharmvir.

AGE / SEX: 40/m

UMR NO: NAVU0048868.

	RE	LE
VA (DISTANCE)	6/6	6/6
VA(NEAR)	N6	N6
COLOUR VISION	Normal	Normal.

			SPHERE	CYLINDER	AXIS	VA
MRX	O	D	Plano	———		6/6, N6
	O	S	Plano	———		6/6, N6

HISTORY :

- NO H/O systemic illness
  NO H/O spectacle, ocular trauma Allegies.

OCULAR FINDINGS :

- Ant seg: B/L conj, dryness (+).

ADVICE:

(1) Tab Zivi Fresh 1-1-1 x (2) Days CBF
(11). Dilated Fundus examination.

Sector 10, Opp. Elite Enclave CHS, Kharghar, Navi Mumbai, Panvel - 410210
Ph: 040 6833 4455, info@medicoverhospitals.in
www.medicoverhospitals.in

MEDICOVER HOSPITALS

Patient ID:	*NMU0048868*	*Patient Name:*	*DHARMVIR 40 YRS*
Age:		*Sex:*	*M*
Accession Number:		*Modality:*	*US*
Referring Physician:		*Study:*	
Study Date:	*23-Mar-2024*	*Study Time:*	*15:10:45*

USG ABDOMEN & PELVIS

The Liver is enlarged in size (16.9 cm) and shows grade I fatty change. No focal lesion is seen. The Hepatic veins appear normal. There is no IHBR dilatation. The portal vein appears normal.

The gall bladder is physiologically distended with normal wall thickness. There is no evidence of gallstones. C.B.D. is of normal caliber.

The Pancreas is normal in size and echotexture.

The spleen is normal size (9.1 cm). No focal lesion is seen.

The Right Kidney measures 10.5 x 3.3 cm The Left Kidney measures 11.3 x 5.0 cm
Two non obstructing calculi measuring 4 mm and 6 mm are seen in lower pole of left kidney.
Both kidneys are normal in size, shape and echotexture. They show normal cortical echogenicity with maintained cortico-medullary distinction.
There is no evidence of hydronephrosis, or hydroureter.

The Urinary bladder is adequately distended and shows normal wall thickness. No evidence of any intraluminal mass or calculi.

The Prostate gland is normal in size and echotexture.
It measures 3.3 x 3.4 x 3.5 cm corresponding to an estimated weight of 21.9 gms.

Visualised bowel loops are unremarkable.
There is no evidence of significant lymphadenopathy.
No ascitis is seen.

IMPRESSION:

Hepatomegaly with grade I fatty change.
Non obstructing tiny left renal calculi.

DR. ANUPKUMAR AGRAWAL
Consultant & HOD Radiology
MBBS, MD

Date: 26-Mar-2024 17:32:31

MEDICOVER HOSPITALS
NAVI MUMBAI

Patient ID:	*NMU0048868*	*Patient Name:*	*DHARMVIR*
Age:	*40 Years*	*Sex:*	*M*
Accession Number:	*NMBC63442*	*Modality:*	*DX*
Referring Physician:	*DR.DMO*	*Study:*	*CHEST*
Study Date:	*23-Mar-2024*		

X RAY CHEST PA VIEW

Both lungs are clear.

The frontal cardiac dimensions are normal.

The pleural spaces are clear.

Both hilar shadows are normal in position and density.

No diaphragmatic abnormality is seen.

The soft tissues and bony thorax are normal.

Impression:

- **No significant abnormality is seen.**

DR JAMILA FANI
Consultant Radiologist
MBBS, MD
Date: 26-Mar-2024 15:15:18