

■ 3D/4D Sonography ■ Liver Elastography ■ ECHO

Mammography

■ Treadmill Test
■ PFT

Dental & Eye Checkup Full Body Health Checkup

■ ECG

■ Audiometry ■ Nutrition Consultation

□ RADIOLOGY □ HEALTH CHECK UP □ PATHLOGY □ CARDIO DIAGNOSTIC

NAME:	HIRAL SOLANKI	DATE:	23/03/2024
AGE/SEX:	39Y/F	REG.NO:	00
REFERRED I	BY: HEALTH CHECK UP		

USG ABDOMEN

LIVER:

normal in size & shows normal echotexture. No evidence of dilated IHBR.

No evidence of focal or diffuse lesion. CBD & Portal vein appears normal.

GALL-

BLADDER: normal, No evidence of Gall Bladder calculi.

PANCREAS: appears normal in size & echotexture, No evidence of peri-pancreatic fluid

collection.

SPLEEN:

normal in size & shows normal echogenicity.

KIDNEYS:

Right kidney measures 94 x 39 mm. Left kidney measures 95 x 43 mm.

Both kidneys appear normal in size & echotexture.

No evidence of calculus or hydronephrosis on either side.

URINARY

BLADDER: appears normal and shows minimal distension & normal wall thickness. No

evidence of calculus or mass lesion.

UTERUS:

normal in size and echopattern.

No e/o adnexal mass seen on either side.

USG WITH HIGH FREQUENCY SOFT TISSUE PROBE:

Visualized bowel loops appears normal in caliber. No evidence of focal or diffuse wall thickening. No collection in RIF. No evidence of Ascites.

CONCLUSION:

NORMAL USG ABDOMEN.

Dr. VIDHI SHAH

MD. RADIODIAGNOSIS





Dental & Eye Checkup

Full Body Health Checkup ■ Audiometry ■ Nutrition Consultation

□ RADIOLOGY □ HEALTH CHECK UP □ PATHLOGY □ CARDIO DIAGNOSTIC

HIRAL SOLANKI NAME: DATE: 23/03/2024 AGE/SEX: 40Y/F **REG.NO:** 00 REFERRED BY: HEALTH CHECK UP

X-RAY CHEST PA VIEW

- > Both lung fields are clear.
- > No evidence of consolidation or Koch's lesion seen.
- > Heart size is within normal limit.
- Both CP angles are clear.
- > Both dome of diaphragm appear normal.
- > Bony thorax under vision appears normal.

Dr. VIDHI SHAH MD RADIODIAGNOSIS



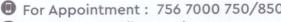

www.conceptdiagnostic.com

■ For Appointment: 756 7000 750/850
• 1st Floor, Sahajand Palace, Near Gopi Restaurant, Anandnagar Cross Road, Prahladnagar, Ahmedabad-15.



