LABORATORY SERVICES



Sir, Imadam,

3 have come for annual medical checkup, completed all test except

Stool test.



भारत सरकार Government of India





Reena Mettammel Date of Birth/DOB: 15/02/1980 Female/ FEMALE

4031 5243 0777

VID: 9124 0142 6944 8313 मेरा आधार, मेरी पहचान

9526H58530

भारतीय विशिष्ट पहचान पाधिकरण ? Unique Identification Authority of India

Address: Mizhi, Thayineri, Payyanur, Kannur, Kerala - 670307

4031 5243 0777

VID: 9124 0142 6944 8313

help@uldai.gov.in | | www.uldai.gov.in





OPTHALMOLOGY REPORT

TO WHOM-SO-EVER IT MAY CONCERN

This is to certify that I have examined **Mrs. REENA METTAMMMEL**, 44 years Female on 06.04.2024 and her visual standards are as follows:

	OD	os
UNCORRECTED DISTANCE VISUAL ACUITY	6/12	6/18
UNCORRECTED NEAR VISUAL ACUITY	N8	N8
PINHOLE VISION	6/6	6/9
BEST CORRECTED VISUAL ACUITY	6/6 , N6	6/9 , N6
COLOUR VISION	NORMAL	NORMAL

NOTE:

- HISTORY OF SPECS USING SINCE 20 YEARS, LAST CHANGED I YEAR BACK.
- NO RELEVANT MEDICAL HISTORY.
- NO HISTORY OF ALLERGY.

SHEHZIYA V P OPTOMETRIST



DATE: 06.04.2024



CODE/NAME & ADDRESS : CA00010147 MEDIWHEEL ARCOFEMI HEALTHCARE LIMITED

F701A, LADO SARAI, NEW DELHI, SOUTH DELHI,

DELHI,

SOUTH DELHI 110030

8800465156

ACCESSION NO : 4053XD000926

PATIENT ID: REENF1502804053

CHIENT BATIENT ID:

AGE/SEX :44 Years Female

DRAWN :

RECEIVED : 06/04/2024 09:23:59

REPORTED :06/04/2024 13:44:22

Test Report Status Final Results Biological Reference Interval Units

MEDIWHEEL HEALTH CHECKUP BELOW 40(F)2DECHO

OPTHAL

OPTHAL COMPLETED

PHYSICAL EXAMINATION

PHYSICAL EXAMINATION COMPLETED



DR.INDUSARATH.S , MBBS, MD, DNB (Reg.No:41964) CONSULTANT PATHOLOGIST



Page 1 Of 9

View Details

View Penort



DDRC AGILUS PATHLABS LIMITED

KANNUR KERALA, INDIA Tel: 93334 93334





CODE/NAME & ADDRESS : CA00010147 -MEDIWHEEL ARCOFEMI HEALTHCARE LIMITED F701A, LADO SARAI, NEW DELHI, SOUTH DELHI,

DELHI,

SOUTH DELHI 110030

8800465156

ACCESSION NO: 4053XD000926

PATIENT ID : REENF1502804053

CHIENT BATIENT ID:

AGE/SEX :44 Years Female

DRAWN

RECEIVED: 06/04/2024 09:23:59

REPORTED :06/04/2024 13:44:22

Test Report Status Results Units **Final**

MEDIWHEEL HEALTH CHECKUP BELOW 40(F)2DECHO

ECG WITH REPORT

REPORT

COMPLETED

USG ABDOMEN AND PELVIS

REPORT

COMPLETED

CHEST X-RAY WITH REPORT

REPORT

COMPLETED

2D - ECHO WITH COLOR DOPPLER

REPORT

COMPLETED

HAEMATOLOGY

MEDIWHEEL HEALTH CHECKUP BELOW 40(F)2DECHO

GLYCOSYLATED HEMOGLOBIN(HBA1C), EDTA WHOLE

BLOOD

5.6 HBA1C

Normal

: 4.0 -

%

5.6%.

Non-diabetic level : < 5.7%.

Diabetic : >6.5%

Glycemic control goal

More stringent goal : < 6.5 %.

SREENA A LAB TECHNOLOGIST DR.INDUSARATH.S, MBBS, MD, DNB (Reg.No:41964)

CONSULTANT PATHOLOGIST

DR.HARI SHANKAR, MBBS MD (Reg No - TCMC:62092) **HEAD - Biochemistry & Immunology**

Page 2 Of 9



DDRC AGILUS PATHLABS LIMITED

KANNUR KERALA, INDIA Tel: 93334 93334







Female

PATIENT NAME : REENA METTAMMEL REF. DOCTOR : DR. MEDIWHEEL ARCOFEMI HEALTHCARE LIMITED

CODE/NAME & ADDRESS: CA00010147 - MEDIWHEEL ARCOFEMI HEALTHCARE LIMITED F701A, LADO SARAI, NEW DELHI, SOUTH DELHI,

DELHI,

SOUTH DELHI 110030

8800465156

ACCESSION NO: 4053XD000926

PATIENT ID : REENF1502804053

AGE/SEX :44 Years

DRAWN :

RECEIVED : 06/04/2024 09:23:59

REPORTED :06/04/2024 13:44:22

Test Report Status Final Results Units

General goal : < 7%. Less stringent goal : < 8%.

Glycemic targets in CKD :- If eGFR > 60 : < 7%. If eGFR < 60 : 7 - 8.5%.

MEAN PLASMA GLUCOSE 114.0 < 116.0 mg/dL

BLOOD COUNTS, EDTA WHOLE BLOOD

HEMOGLOBIN	11.2 Low	12.0 - 15.0	g/dL
RED BLOOD CELL COUNT	4.19	3.8 - 4.8	mil/µL
WHITE BLOOD CELL COUNT	9.49	4.0 - 10.0	thou/µL
PLATELET COUNT	389	150 - 410	thou/µL

RBC AND PLATELET INDICES

HEMATOCRIT	32.4 Low	36 - 46	%
MEAN CORPUSCULAR VOL	77.4 Low	83 - 101	fL
MEAN CORPUSCULAR HGB.	26.6 Low	27.0 - 32.0	pg
MEAN CORPUSCULAR HEMOGLOBIN CONCENTRATION	34.4	31.5 - 34.5	g/dL
RED CELL DISTRIBUTION WIDTH	12.1	11.6 - 14.0	%
MENTZER INDEX	18.5		
MEAN PLATELET VOLUME	8.4	6.8 - 10.9	fL

WBC DIFFERENTIAL COUNT

CECNENTED NEUTRODUTI C	F0	4000	0/
SEGMENTED NEUTROPHILS	58	40 - 80	%
LYMPHOCYTES	37	20 - 40	%
MONOCYTES	2	2 - 10	%
EOSINOPHILS	2	1 - 6	%

Treex

SREENA A LAB TECHNOLOGIST Omlan

DR.INDUSARATH.S, MBBS, MD, DNB (Reg.No:41964) CONSULTANT PATHOLOGIST

DR.HARI SHANKAR, MBBS MD (Reg No - TCMC:62092) HEAD - Biochemistry & Immunology



View Details



Page 3 Of 9

PERFORMED AT :

DDRC AGILUS PATHLABS LIMITED

KANNUR KERALA, INDIA Tel: 93334 93334







CODE/NAME & ADDRESS: CA00010147 - MEDIWHEEL ARCOFEMI HEALTHCARE LIMITED F701A, LADO SARAI, NEW DELHI, SOUTH DELHI,

DELHI,

SOUTH DELHI 110030

8800465156

ACCESSION NO: 4053XD000926

PATIENT ID : REENF1502804053

CHENT BATTENT ID:

AGE/SEX :44 Years Female

DRAWN :

RECEIVED : 06/04/2024 09:23:59 REPORTED : 06/04/2024 13:44:22

Test Report Status <u>Final</u>	Results		Units
BASOPHILS	1	0 - 2	%
ABSOLUTE NEUTROPHIL COUNT	5.50	2.0 - 7.0	thou/µL
ABSOLUTE LYMPHOCYTE COUNT	3.51 High	1 - 3	thou/µL
ABSOLUTE MONOCYTE COUNT	0.19 Low	0.20 - 1.00	thou/µL
ABSOLUTE EOSINOPHIL COUNT	0.19	0.02 - 0.50	thou/µL
NEUTROPHIL LYMPHOCYTE RATIO (NLR)	1.6		
ERYTHROCYTE SEDIMENTATION RATE (ESR), BLOOD SEDIMENTATION RATE (ESR)	EDTA 15	0 - 20	mm at 1 hr
SUGAR URINE - POST PRANDIAL SUGAR URINE - POST PRANDIAL	NOT DETECTED	NOT DETECTED	
SUGAR URINE - FASTING SUGAR URINE - FASTING	NOT DETECTED	NOT DETECTED	

IMMUNOHAEMATOLOGY

MEDIWHEEL HEALTH CHECKUP BELOW 40(F)2DECHO

ABO GROUP & RH TYPE, EDTA WHOLE BLOOD

ABO GROUP TYPE A
RH TYPE POSITIVE

Price

DR.INDUSARATH.S , MBBS, MD, DNB (Reg.No:41964) CONSULTANT PATHOLOGIST Tried

SREENA A LAB TECHNOLOGIST





Page 4 Of 9

View Details

View Renor



DDRC AGILUS PATHLABS LIMITED

KANNUR KERALA, INDIA Tel: 93334 93334







CODE/NAME & ADDRESS : CA00010147 -MEDIWHEEL ARCOFEMI HEALTHCARE LIMITED

F701A, LADO SARAI, NEW DELHI, SOUTH DELHI,

DELHI,

SOUTH DELHI 110030

8800465156

ACCESSION NO: 4053XD000926

: REENF1502804053

AGE/SEX :44 Years

Female

DRAWN

RECEIVED: 06/04/2024 09:23:59

REPORTED :06/04/2024 13:44:22

Test Report Status Results Units **Final**

CHIENT BATIENT ID:

PATIENT ID

h>Interpretation(s)

ABO GROUP & RH TYPE, EDTA WHOLE BLOOD-Blood group is identified by antigens and antibodies present in the blood. Antigens are protein molecules found on the surface of red blood cells. Antibodies are found in plasma. To determine blood group, red cells are mixed with different antibody solutions to give A,B,O or AB.

Disclaimer: "Please note, as the results of previous ABO and Rh group (Blood Group) for pregnant women are not available, please check with the patient records for availability of the same.'

The test is performed by both forward as well as reverse grouping methods.

BIO CHEMISTRY

MEDIWHEEL HEALTH CHECKUP BELOW 40(F)2DECHO

BLOOD UREA NITROGEN (BUN), SERUM

BLOOD UREA NITROGEN

7

Adult(<60 yrs): 6 to 20

mg/dL

BUN/CREAT RATIO

BUN/CREAT RATIO

10

5.00 - 15.00

CREATININE, SERUM

CREATININE

0.70

18 - 60 yrs : 0.6 - 1.1

mg/dL

mg/dL

mg/dL

GLUCOSE, POST-PRANDIAL, PLASMA

GLUCOSE, POST-PRANDIAL, PLASMA

95

Diabetes Mellitus : > or = 200.

Impaired Glucose tolerance/ Prediabetes: 140 - 199. Hypoglycemia: < 55.

GLUCOSE FASTING, FLUORIDE PLASMA

FBS (FASTING BLOOD SUGAR)

91

Diabetes Mellitus : > or = 126.

Impaired fasting Glucose/ Prediabetes: 101 - 125. Hypoglycemia : < 55.

DR.HARI SHANKAR, MBBS MD (Reg No - TCMC:62092) **HEAD - Biochemistry & Immunology**

JINSHA KRISHNAN LAB TECHNOLOGIST

DR.INDUSARATH.S, MBBS, MD, DNB (Reg.No:41964) **CONSULTANT PATHOLOGIST**



Page 5 Of 9

View Report

PERFORMED AT:

DDRC AGILUS PATHLABS LIMITED

KANNUR KERALA, INDIA Tel: 93334 93334







Female

PATIENT NAME: REENA METTAMMEL REF. DOCTOR: DR. MEDIWHEEL ARCOFEMI HEALTHCARE LIMITED

CODE/NAME & ADDRESS : CA00010147 -MEDIWHEEL ARCOFEMI HEALTHCARE LIMITED

F701A, LADO SARAI, NEW DELHI, SOUTH DELHI,

DELHI,

SOUTH DELHI 110030

8800465156

ACCESSION NO: 4053XD000926

PATIENT ID : REENF1502804053

CPIENT BATIENT ID:

AGE/SEX :44 Years

DRAWN

RECEIVED: 06/04/2024 09:23:59

REPORTED :06/04/2024 13:44:22

Test Report Status Results Units **Final**

LIVER FUNCTION TEST WITH GGT

BILIRUBIN, TOTAL	0.20	General Range : < 1.1	mg/dL
BILIRUBIN, DIRECT	0.09	General Range : < 0.3	mg/dL
BILIRUBIN, INDIRECT	0.11	0.00 - 0.90	mg/dL
TOTAL PROTEIN	7.6	Ambulatory : 6.4 - 8.3 Recumbant : 6 - 7.8	g/dL
ALBUMIN	4.5	20-60yrs: 3.5 - 5.2	g/dL
GLOBULIN	3.1	General Range : 2 - 3.5 Premature Neonates : 0.29 - 1.04	g/dL
ALBUMIN/GLOBULIN RATIO	1.5	1.0 - 2.0	RATIO
ASPARTATE AMINOTRANSFERASE (AST/SGOT)	15	Adults: < 33	U/L
ALANINE AMINOTRANSFERASE (ALT/SGPT)	15	Adults: < 34	U/L
ALKALINE PHOSPHATASE	46	Adult(<60yrs): 35 - 105	U/L
GAMMA GLUTAMYL TRANSFERASE (GGT)	13	Adult(female): < 40	U/L

TOTAL PROTEIN, SERUM

TOTAL PROTEIN 7.6 Ambulatory: 6.4 - 8.3 g/dL Recumbant: 6 - 7.8

URIC ACID, SERUM

URIC ACID 3.5 Adults: 2.4-5.7 mg/dL

BIOCHEMISTRY - LIPID

DR.HARI SHANKAR, MBBS MD (Reg No - TCMC:62092) **HEAD - Biochemistry & Immunology**

JINSHA KRISHNAN LAB TECHNOLOGIST

Page 6 Of 9



DDRC AGILUS PATHLABS LIMITED

KANNUR KERALA, INDIA Tel: 93334 93334









CODE/NAME & ADDRESS : CA00010147 -MEDIWHEEL ARCOFEMI HEALTHCARE LIMITED

F701A, LADO SARAI, NEW DELHI, SOUTH DELHI,

DELHI,

SOUTH DELHI 110030

8800465156

ACCESSION NO: 4053XD000926 PATIENT ID

: REENF1502804053

CHIENT BATIENT ID:

AGE/SEX DRAWN

:44 Years Female

RECEIVED: 06/04/2024 09:23:59 REPORTED :06/04/2024 13:44:22

Test Report Status Results Units **Final**

MEDIWHEEL HEALTH CHECKUP BELOW 40(F)2DECHO

LIPID PROFILE, SERUM

CHOLESTEROL 189 Desirable: < 200 mg/dL

> Borderline: 200-239 High : >or= 240

TRIGLYCERIDES 71 Normal : < 150 mg/dL

> High : 150-199

Hypertriglyceridemia: 200-499

Very High: > 499

HDL CHOLESTEROL 61 General range: 40-60 mg/dL

LDL CHOLESTEROL, DIRECT mg/dL 114 Optimum : < 100

Above Optimum: 100-129 Borderline High : 130-159 High

189

Very High : >or=

190

NON HDL CHOLESTEROL Desirable-Less than 130 128 mg/dL

Above Desirable-130-159 Borderline High-160-189

High-190-219

Very High- >or =220

VERY LOW DENSITY LIPOPROTEIN </=30.0mg/dL 14.2

3.1 Low CHOL/HDL RATIO 3.3 - 4.4 Low Risk 4.5 - 7.0 Average Risk 7.1 - 11.0 Moderate Risk

> 11.0 High Risk

LDL/HDL RATIO 1.9 0.5-3 Desirable/Low risk

3.1-6 Borderline/Moderate risk

>6.0 High Risk

SPECIALISED CHEMISTRY - HORMONE

MEDIWHEEL HEALTH CHECKUP BELOW 40(F)2DECHO

THYROID PANEL, SERUM

JINSHA KRISHNAN LAB TECHNOLOGIST

DR.HARI SHANKAR, MBBS MD (Reg No - TCMC:62092) **HEAD - Biochemistry & Immunology**



Page 7 Of 9

PERFORMED AT:

DDRC AGILUS PATHLABS LIMITED

KANNUR KERALA, INDIA Tel: 93334 93334







Female

PATIENT NAME: REENA METTAMMEL REF. DOCTOR: DR. MEDIWHEEL ARCOFEMI HEALTHCARE LIMITED

CODE/NAME & ADDRESS: CA00010147 MEDIWHEEL ARCOFEMI HEALTHCARE LIMITED
F701A, LADO SARAI, NEW DELHI, SOUTH DELHI,

DELHI,

SOUTH DELHI 110030

8800465156

ACCESSION NO : 4053XD000926

PATIENT ID: REENF1502804053

CPIENT BATIENT ID:

AGE/SEX :44 Years

DRAWN :

RECEIVED :06/04/2024 09:23:59 REPORTED :06/04/2024 13:44:22

Test Report Status <u>Final</u>	Results		Units
T3	94.28	Non-Pregnant Women	ng/dL
		80.0 - 200.0 Pregnant Women 1st Trimester:105.0 - 230.0 2nd Trimester:129.0 - 262.0 3rd Trimester:135.0 - 262.0	
T4	8.00	Non-Pregnant Women 5.10 - 14.10 Pregnant Women 1st Trimester: 7.33 - 14.80 2nd Trimester: 7.93 - 16.10 3rd Trimester: 6.95 - 15.70	µg/dl
TSH 3RD GENERATION	1.710	Non-Pregnant: 0.4 - 4.2 Pregnant Trimester-wise: 1st: 0.1 - 2.5 2nd: 0.2 - 3 3rd: 0.3 - 3	μIU/mL

CLINICAL PATH - URINALYSIS

MEDIWHEEL HEALTH CHECKUP BELOW 40(F)2DECHO

PHYSICAL EXAMINATION, URINE

COLOR PALE YELLOW
APPEARANCE SLIGHTLY HAZY

CHEMICAL EXAMINATION, URINE

PH 5 4.8 - 7.4

SPECIFIC GRAVITY 1.015 1.015 - 1.030

PROTEIN NOT DETECTED NOT DETECTED

GLUCOSE NOT DETECTED NOT DETECTED

KETONES NOT DETECTED NOT DETECTED

(Preexp

SREENA A

Thursday

JINSHA KRISHNAN LAB TECHNOLOGIST Omlan

DR.INDUSARATH S
CONSULTANT PATHOLOGIST





Page 8 Of 9

View Details

View Report



LAB TECHNOLOGIST

DDRC AGILUS PATHLABS LIMITED

KANNUR KERALA, INDIA Tel: 93334 93334







CODE/NAME & ADDRESS : CA00010147 -MEDIWHEEL ARCOFEMI HEALTHCARE LIMITED F701A, LADO SARAI, NEW DELHI, SOUTH DELHI,

DELHI,

SOUTH DELHI 110030

8800465156

ACCESSION NO: 4053XD000926

PATIENT ID : REENF1502804053

CHIENT BATTENT ID:

AGE/SEX :44 Years Female

DRAWN

RECEIVED: 06/04/2024 09:23:59

REPORTED :06/04/2024 13:44:22

Test Report Status	Final	Results	Units

BILIRUBIN NOT DETECTED NOT DETECTED **UROBILINOGEN NORMAL NORMAL NITRITE** NOT DETECTED NOT DETECTED

MICROSCOPIC EXAMINATION, URINE

MICROSCOTIC EXAMINATION, ORTHE			
RED BLOOD CELLS	NOT DETECTED	NOT DETECTED	/HPF
WBC	3-5	0-5	/HPF
EPITHELIAL CELLS	8-10	0-5	/HPF
CASTS	NOT DETECTED		
CRYSTALS	NOT DETECTED		
BACTERIA	NOT DETECTED	NOT DETECTED	
YEAST	NOT DETECTED	NOT DETECTED	

End Of Report

Please visit https://ddrcagilus.com for related Test Information for this accession

SREENA A LAB TECHNOLOGIST

DR.INDUSARATH S CONSULTANT PATHOLOGIST





Page 9 Of 9





DDRC AGILUS PATHLABS LIMITED

KANNUR KERALA, INDIA Tel: 93334 93334







Name	Mrs. REENA METTAMMEL	Age/Sex	44Y/Female	
Ref: By:	MEDI WHEEL	Date	06.04.2024	

ULTRASOUND SCAN OF ABDOMEN AND PELVIS

(With relevant image copies)

LIVER: Normal in size and echotexture. No e/o focal parenchymal lesions / IHBD. PV, HV & IVC are within normal limits.

GB: Normally distended, shows normal wall thickness. No e/o calculi/polyps/ pericholecystic collections.

CBD: Normal.

PANCREAS: Head and body visualized and are of normal size and echotexture. No e/o focal/diffuse parenchymal lesions/ductal dilatation/calculi. Tail cannot be visualized due to poor window.

SPLEEN: Normal in size and echotexture. Splenic vein shows normal diameter.

KIDNEY'S: Both kidneys are normal in size and echotexture. No e/o calculi/ hydronephrosis/ focal lesions/ perinephric collections.

RIGHT KIDNEY: Measures 105 x 36 mms LEFT KIDNEY: Measures 111 x 40 mms

UB: Moderately distended, shows normal wall thickness. No e/o calculi/ growth/diverticulae. Both UV junctions are within normal limits.

UTERUS: AV, measures 70 x 49 x 52 mms. Normal in size and echotexture.

An intramural fibroid measuring 24 x 19mm is noted in the anterior uterine wall.

EMT: 5 mm, normal.

OVARIES:

RIGHT OVARY: shows a simple cyst measuring 39 x 33mm.

LEFT OVARY: measures 28 x 16 mms is normal in size and echotexture.

POD: No free fluid.

No e/o intraperitoneal free fluid/ abdominal lymphadenopathy/ mass lesion.

IMPRESSION

- > UTERINE FIBROID.
- > RIGHT OVARIAN SIMPLE CYST.

Dr. P.NIYAZI NASIR MBBS, DMRD

(Because of technical and technological limitation complete diagnosis cannot be assured on imaging sonography. Clinical correlation, consultation if required repeat imaging required in the event of controversies. This document is not for legal purposes).

Dr. P. NIYAZI NASIR. MBBS, DMRD REG. No. 41419 CONSULTANT RADIOLOGIST DDRC Agilus Pathlabs Limited KANNUR



	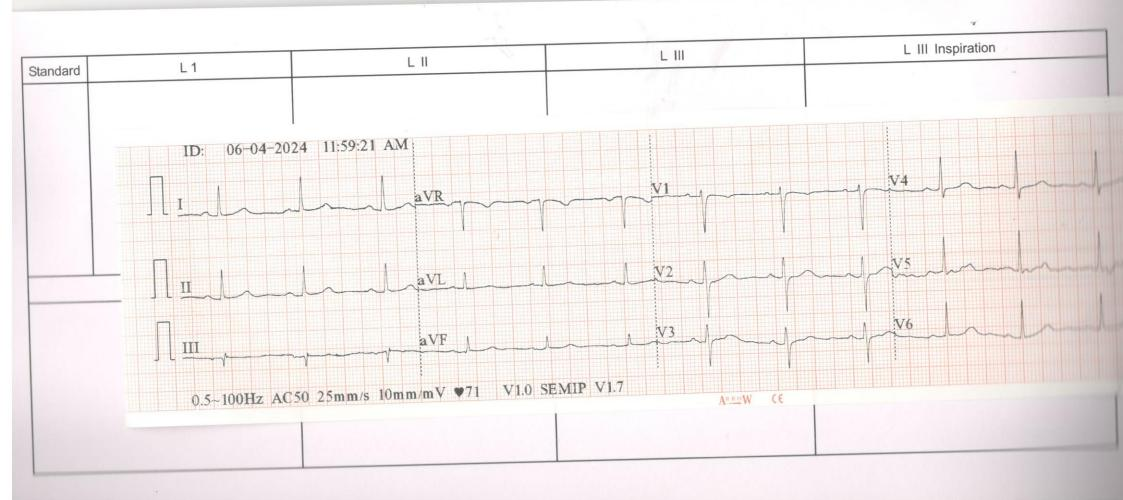 V1	V2	V3	V4
				*
	ID: REENA Female 44Years cm kg Coltain normall			
× 1	cothin normaly	Dr. INDUSARATH. S MBBS, MD, DNB		
and was	HR bpm -	Reg. No: 4/2964 DDRC Agilus Pathlabs Limited, Kannur	Standard	
	P : 105 ms PR : 164 ms QRS : 72 ms QT/QTc : 375/409 ms P/QRS/T : 26/26/35 ° RV5/SV1 : 0.969/1.004 mV	Date:		
		* TANNUR *		



Dr. Fazeela M BDS

Reg No: 18856 Dr. Fathima Naja, B D S

Reg No: 33520

DATE: 6 /4 /24

AGE: 49

NAME: Reena.

SEX : Male Female

C/C: Dental there up.

RELEVANT MEDICAL HISTORY

Systemic Illness:

Drug History Allergy:

Pregnancy/Lactation:

Family History:

Habits (Smoking etc):

Others:

E D C B A A B C D E

18 17 16 15 14 13 12 11 21 22 23 24 25 26 27 28 R

48 47 46 45 44 43 42 41 31 32 33 34 35 36 37 38

E D C B A A B C D E

Ct

DIAGNOSIS & TREATMENT PLAN / EXPLAINED OPTION:

Re-restora M - 18.

Dr. Pageda





YOUR LAB PARTNER SINCE 1983

ECHOCARDIOGRAPHY REPORT

Name:	REENA METTAMMEL	Age:44	Date:	06.04.2024
Ref By:	MEDIWHEEL	Sex:F	SRD No:	XD000926

M MODE

2D ECHO

MV/Area: Normal

AORTA: 28 mm
LA: 38 mm
LVIDD: 46 mm
LVIDS: 29 mm
IVSD: 8.0 mm
IVSS: 11 mm

MV: Normal AV: Normal RWMA: Nil LA: Normal LV: Normal IAS: Intact Situs: Solitus PV: Normal TV: Normal RA: Normal RV: Normal IVS: Normal A-V Relationship: Normal

LVPWD: 11 mm LVPWS: 12 mm LVEF: 66 % FS: 36 %

V-A Relationship: Normal Syst. V. Drainage: Normal Pericardial Effusion: Nil Great Vessel Relationship: Normal Pulmonary V Drainage: Normal

DOPPLER

Pul Velocity: 0.98 m/s

MV Velocity:

E: 0.92 m/s

A: 0.81 m/s

E/A: 1.41

MV Area (PHT):

AV Velocity :1.17 m/s

AO Area:

TV Velocity: 0.6 m/s

RVSP: mmHg

COLOUR

MR: Nil AR: Nil

ASD: VSD:

TR: Nil PR: Nil PDA: CoA:

Wall motion abnormalities : Nil Pericardium: No pericardial effusion

Vegetation/Thrombus: Nil

IMPRESSION:

- NO RWMA.
- NORMAL LV SYSTOLIC FUNCTION.



DDRC agilus Kannur

REENA: 06_04_2024_09_04_16



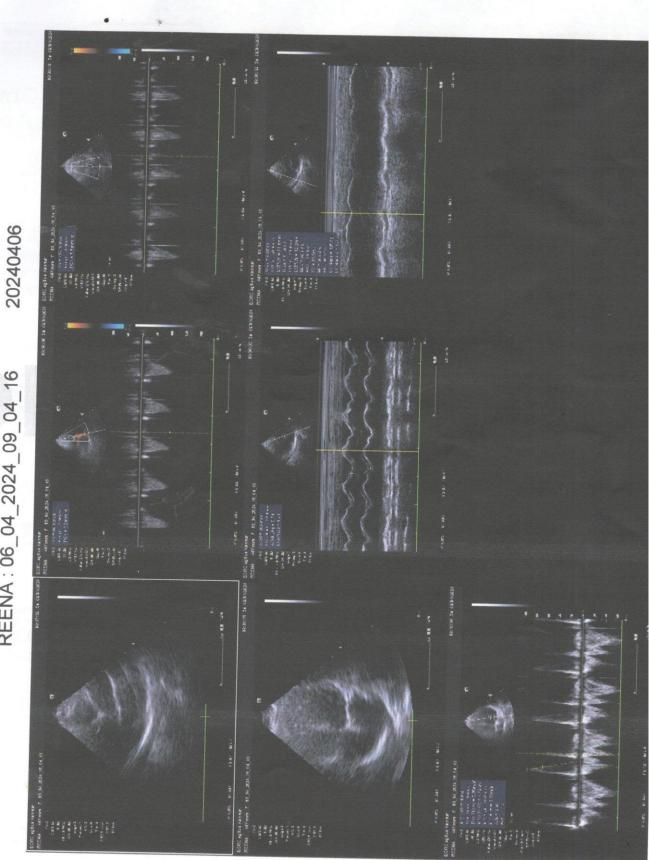

CIN: U85190MH2006PTC161480 (Refer to "CONDITIONS OF REPORTING" overleaf)



YOUR LAB PARTNER SINCE 1983

MEDICAL EXAMINATION REPORT

If the examinee is suffering from an acute life threatening	g situation, you may be obli	ged to disclose the result of the	
medical examination to the examinee.			

 Name of the ex Mark of Identi Age/Date of B Photo ID Chec 	caminee : Mr fication : (M irth : 44 ked : (Pa	Mrs./Ms. ole/Scar/any assport/Elect	Reena y other (specify l 5 - 2 - 1987 tion Card/PAN C	ocation)): —de he ocation)): —de he ocation) Ocender: —de he ocation)	ompany ID) Aa
PHYSICAL DETAI	LS:				
a. Height	(cms) b. Wo	eight5.	9 (Kgs) e:	c. Girth of Abdom Systolic 20 1	en
			1 st Reading	III bi baar a r arasel ar	inn , yestmus and
			2 nd Reading	ng chan ji narezh n	
FAMILY HISTORY	7.			- Mary - Jahrha	
Relation	Age if Living	Health Status		If deceased, age at the time and cause	
Father	72	MT	N		
Mother	65	We	alling	12 12 12 12 12 12 12 12 12 12 12 12 12 1	1 -11 -11 -11 -11 -11 -11 -11 -11 -11 -
Brother(s)	x C	100	a (Man)		

HABITS & ADDICTIONS: Does the examinee consume any of the following?

Tobacco in any form	Sedative	Alcohol
10	1-60	1 1)

PERSONAL HISTORY

Sister(s)

- a. Are you presently in good health and entirely free from any mental or Physical impairment or deformity. If No, please attach details.
- b. Have you undergone/been advised any surgical procedure?
- c. During the last 5 years have you been medically examined, received any advice or treatment or admitted to any hospital?
- d. Have you lost or gained weight in past 12 months?



Have you ever suffered from any of the following?

- Psychological Disorders or any kind of disorders of the Nervous System?
- · Any disorders of Respiratory system?
- Any Cardiac or Circulatory Disorders?
- · Enlarged glands or any form of Cancer/Tumour?
- Any Musculoskeletal disorder?

- Any disorder of Gastrointestinal System?
- nexplained recurrent or persistent fever, and/or weight loss
- Have you been tested for HIV/HBsAg / HCV before? If yes attach reports
- Are you presently taking medication of any kind?





Contact :- 93334 93334, Web :- www.ddrcagilus.com Email :- info.ddrc@agilus



· Any disorders of Urinary System?



Any disorder of the Eyes, Ears, Nose, Throat or Mouth & Skin



FOR FEMALE CANDIDATES ONLY

c. Do you suspect any disease of Uterus,

a. Is there any history of diseases of breast/genital



d. Do you have any history of miscarriage/ abortion or MTP

For Parous Women, were there any complication during pregnancy such as gestational diabetes, hypertension etc

f. Are you now pregnant? If yes, how many months



> Was the examinee co-operative?

Ovaries?

- > Is there anything about the examine's health, lifestyle that might affect him/her in the near future with regard to his/her job?
- > Are there any points on which you suggest further information be obtained?
- Based on your clinical impression, please provide your suggestions and recommendations below;

Do you think he/she is MEDICALLY FIT or UNFIT for employment.

medically of f

MEDICAL EXAMINER'S DECLARATION

I hereby confirm that I have examined the above individual after verification of his/her identity and the findings stated above are true and correct to the best of my knowledge.

Name & Signature of the Medical Examiner

Seal of Medical Examiner

Dr. INDUSARATH, S MBBS, MD, DNB Reg. No: 41964

DDRC Agilus Pathlabs Limited, Kannur

Name & Seal of DDRC SRL Branch

Date & Time



DDRC agilus Pathlabs Limited.

Corp. Office: Express House, Second Floor, Opp. Pothys Silks, Banerjee Road, Kaloor -682017 Contact :- 93334 93334, Web :- www.ddrcagilus.com Email :- info.ddrc@agilus.in





Name	Mrs. REENA METTAMMEL	Age/Sex	44/Female
Ref: By:	MEDIWHEEL	Date	06.04.2024

Thanks for referral

CHEST X-RAY - PA VIEW

Trachea is central. Carina and principal bronchi are normal.

Cardio-thoracic ratio is within normal limits.

Both lungs show normal Broncho-vascular markings. No definite focal opacities noted.

No volume loss in either hemithorax.

No definite mediastinal widening or other abnormalities noted.

CP angles, diaphragm, bony cage and soft tissue shadows - not remarkable.

IMPRESSION:

Normal X-ray chest

DR. P. NIYAZI NASIR, MBBS, DMRD

(Because of technical and technological limitation complete diagnosis cannot be assured on imaging sonography. Clinical correlation, consultation if required repeat imaging required in the event of controversies. This document is not for legal purposes).

Dr. P. NIYAZI NASIR. MBBS, DMRD REG. No. 41419 CONSULTANT RADIOLOGIST DDRC Agilus Pathlabs Limited KANNUR

