HC 49646
38 Years

SASMITA PANDA
Female

4/1/2024 10:39:47 AM

Rate 82 . Sinus rhythm.....normal P axis, V-rate 50- 99

PR 124
QRSD 81
QT 342
QTc 400

--AXIS--
P 45
QRS 62
T 40

- NORMAL ECG -

12 Lead; Standard Placement

Unconfirmed Diagnosis

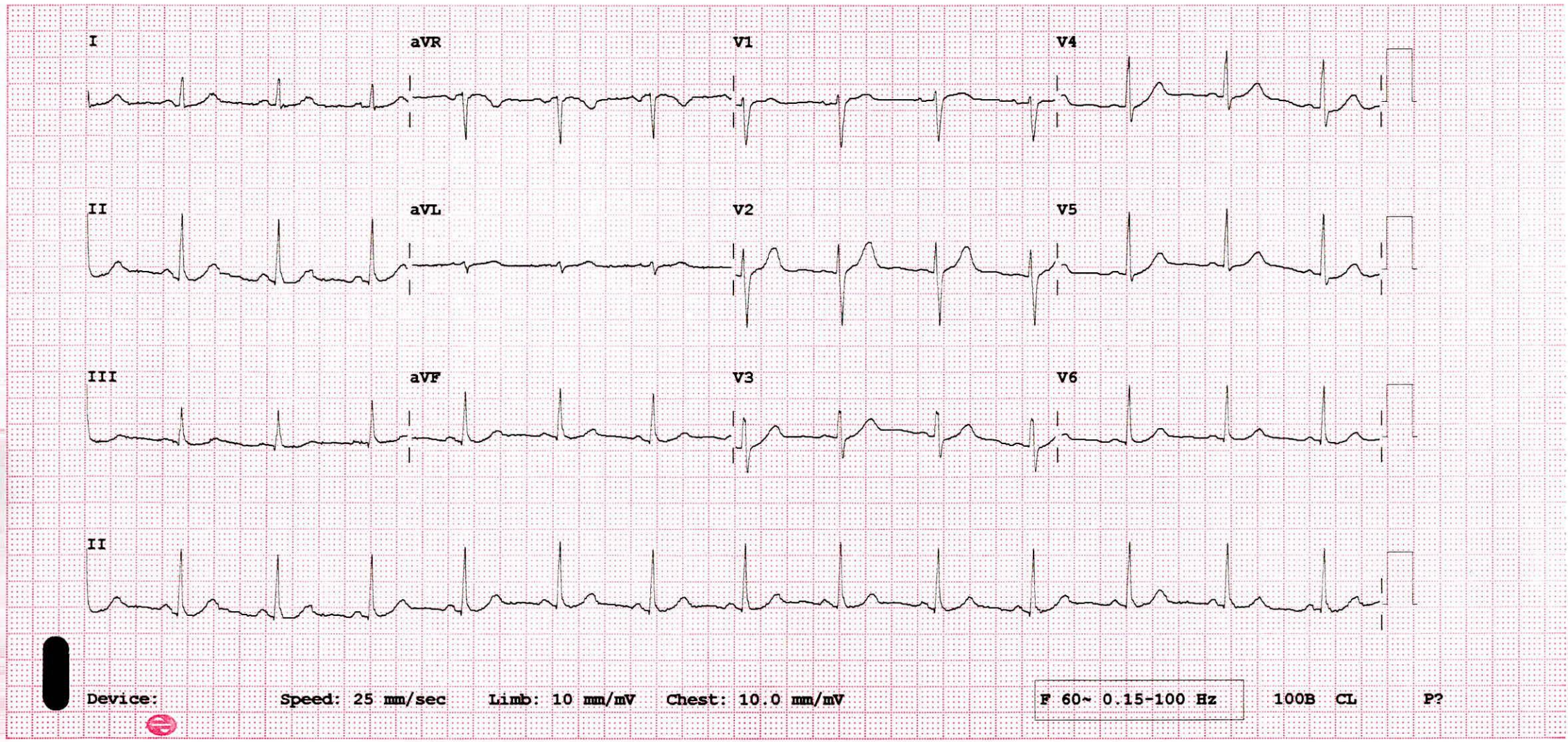

Device: Speed: 25 mm/sec Limb: 10 mm/mV Chest: 10.0 mm/mV F 60~ 0.15-100 Hz 100B CL P?

DEPARTMENT OF OPHTHALMOLOGY

MEDICOVER HOSPITALS
NAVI MUMBAI

DATE: 01/04/24

PATIENT NAME: Mrs Sowmita Perala AGE / SEX: 38/F

UMR NO: NMU000 49646.

	RE	LE
VA (DISTANCE)	6/6	6/6
VA(NEAR)	N6	N6
COLOUR VISION	Normal	Normal

			SPHERE	CYLINDER	AXIS	VA
MRx	O	D	Plano	——	——	6/6, N6
	O	S	Plano	——	——	6/6, N6

HISTORY :

- NO H/O spectacle use. - NO H/O ocular trauma, Allergies.
- NO H/O systemic illness (DM, HTN, thyroid).

OCULAR FINDINGS :

(BE) - Ant seg WNL

(undilated) Disc 0.3
0.3, Tilted } BVS Tortuosity (+)

ADVICE:

Refresh Tears eld qid 1 mg x 1 month
Fundoscopy (BE)

DS
CDR. ANUSHREE VANKAR

MEDICOVER HOSPITALS

MEDICOVER HOSPITALS

MEDICAL HEALTH CHECK- UP ASSESMENT FORM

NAME : Mr / Mrs Sasmita Panda. DATE: 01/04/24.

AGE : 38yrs. SEX: Male/ Female

NMU: NMU000 49646 DOCTOR'S NAME:

Health Package.

TEMP :	97.6. °f	**BP :**	120/77. mmHg
PULSE :	90. b/m	**HEIGHT :**	152. cm
RR :	22. b/m	**WEIGHT :**	64.5. kg
SPO2 :	100. %	**HGT:**	–

REMARK:

MEDICOVER HOSPITALS
NAVI MUMBAI

2D ECHO CARDIOGRAPHY WITH COLOR DOPPLER

Name	: **Mrs. Sasmita Panda**	**Date:-01/04/2024**
Age / Sex	: **38 Yrs / Female**	**UMR No. 0049646**
Referred By	: **Health check up**	

FINDINGS:

- No left ventricle regional wall motion abnormality.
- Normal left ventricle systolic function. LVEF = 60%.
- No left ventricle diastolic dysfunction. No e/o raised LVEDP.
- Trivial mitral regurgitation.
- No aortic regurgitation. No aortic stenosis.
- Trivial tricuspid regurgitation. No pulmonary hypertension. PASP = 28 mm Hg.
- No left ventricle clot / vegetation/pericardial effusion.
- Intact IAS and IVS.
- Normal left atrium and left ventricle dimensions.
- Normal right atrium and right ventricle dimensions.
- Normal right ventricle systolic function. No hepatic congestion.

IMP:

- **No RWMA.**
- **Trivial MR and TR. No PH.**
- **Normal LV and RV systolic function.**

DR. RISHI BHARGAVA
MD DM CARDIOLOGY

M-MODE MEASURMENTS:

LA	34	mm
AO root	29	mm
AO CUSP SEP	18	mm
LVID(s)	33	mm
LVID(d)	41	mm
IVS(d)	11	mm
LVPW(d)	10	mm
RVID(d)	29	mm
RA	31	mm
LVEF	60	%

	PEAK	MEAN	Vmax	Gradient of Regurgitation
MITRAL	N			Trivial
AORTIC	7			Nil
TRICUSPID	28			Trivial
PULMONERY	4.4			Nil

MEDICOVER HOSPITALS
NAVI MUMBAI

DEPARTMENT OF LABORATORY

Patient Name	: Mrs. SASMITA PANDA	**Age /Gender**	: 38 Y(s)/Female
Bill No/ UMR No	: NMBC64496/NMU0049646	**Referred By**	: Dr. DMO
Received Dt	: 01-Apr-24 09:58 am	**Report Date**	: 01-Apr-24 01:32 pm

FINAL REPORT

Parameters	Specimen	Result	Biological Reference Intervals	Method
CUE(COMPLETE URINE EXAMINATION)				
PHYSICAL EXAMINATION				
VOLUME	Urine	25 ML		
COLOUR		PALE YELLOW	PALE YELLOW	
APPEARANCE		SLIGHTLY HAZY	CLEAR	
DEPOSIT		ABSENT	ABSENT	
CHEMICAL EXAMINATION				
SPECIFIC GRAVITY	Urine	1.005	1.000 - 1.030	Dipstick
PH		6.0	5.0 - 8.0	Dipstick
PROTEIN		NEGATIVE	NEGATIVE	Dipstick/Heat coagulation test
GLUCOSE		ABSENT	ABSENT	Dipstick/Benedict's test
UROBILINOGEN		NORMAL	NORMAL	Dipstick
KETONE		NEGATIVE	NEGATIVE	Dipstick/Rothera's Nitroprusside test.
BILIRUBIN		NEGATIVE	NEGATIVE	Dipstick/Fouchet's test
BILE SALT		NEGATIVE	NEGATIVE	Hay's sulpher powder test
BILE PIGMENT		NEGATIVE	NEGATIVE	Fouchet test
NITRITE		NEGATIVE	NEGATIVE	Dipstick
LEUCOCYTE ESTERASE		NEGATIVE	NEGATIVE	
MICROSCOPIC EXAMINATION				
PUS CELLS	Urine	1-2	0 - 5 /hpf	
RBC		NIL	0 - 5 /hpf	
EPITHELIAL CELLS		0-1	0 - 5 /hpf	
CRYSTALS		NIL	NIL	
CASTS		NIL	NIL	
BACTERIA		ABSENT		MICROSCOPIC EXAMINATION
YEAST		ABSENT		MICROSCOPIC EXAMINATION
AMORPHOUS DEPOSITS		ABSENT		MICROSCOPIC EXAMINATION
MUCUS THREAD		ABSENT		MICROSCOPIC EXAMINATION
NOTE		Microscopic examination of urine is carried out on centrifuged urinary sediment.		

*** End Of Report ***

Sector 10, Opp. Elite Enclave CHS, Kharghar, Navi Mumbai, Panvel - 410210
Ph: 040 6833 4455, info@medicoverhospitals.in
www.medicoverhospitals.in

MEDICOVER HOSPITALS
NAVI MUMBAI

DEPARTMENT OF LABORATORY

Patient Name	: Mrs. SASMITA PANDA	**Age /Gender**	: 38 Y(s)/Female
Bill No/ UMR No	: NMBC64496/NMU0049646	**Referred By**	: Dr. DMO
Received Dt	: 01-Apr-24 09:58 am	**Report Date**	: 01-Apr-24 01:32 pm

Parameters	Specimen	Result	Biological Reference In	Method

Sector 10, Opp. Elite Enclave CHS, Kharghar, Navi Mumbai, Panvel - 410210
Ph: 040 6833 4455, info@medicoverhospitals.in
www.medicoverhospitals.in

DEPARTMENT OF LABORATORY

Patient Name	: Mrs. SASMITA PANDA	**Age /Gender**	: 38 Y(s)/Female
Bill No/ UMR No	: NMBC64496/NMU0049646	**Referred By**	: Dr. DMO
Received Dt	: 01-Apr-24 09:58 am	**Report Date**	: 01-Apr-24 01:02 pm

FINAL REPORT

Parameter	Specimen	Result Values	Biological Reference	Method
COMPLETE BLOOD COUNT				
RBC				
R B C COUNT	EDTA Blood	3.93	3.8 - 4.8 10^6/µL	
HEMOGLOBIN		9.1	12.0 - 15.0 g/dl	
PCV/HCT		29.6	40 - 50 %	
MCV		75.4	83 - 101 fl	
MCH		23.2	27 - 32 pg	
MCHC		30.7	31.5 - 34.5 g/dL	
RDW(cv)		18.0	11.6 - 14.0 %	
PLATELETS				
PLATELET COUNT	EDTA Blood	241	150 - 400 10^3/µL	
MPV		13.7	7.5 - 11.5 fl	
WBC				
TC (TOTAL LEUCOCYTE COUNT)	EDTA Blood	4.81	4.0 - 11.0 10^3/µl	
DIFFERENTIAL COUNT				
NEUTROPHILS	EDTA Blood	62	40 - 80 %	
LYMPHOCYTES		33	20 - 40 %	
MONOCYTES		04	02 - 10 %	
EOSINOPHILS		01	00 - 06 %	
BASOPHILS		00	00 - 01 %	
PERIPHERAL SMEAR EXAMINATION		:		
RBC		Mild anisopoikilocytosis. Microcytic hypochromic with ovalocytes, elliptocytes , target cells and some polychromatic macrocytes.		
WBC		Normal morphology.		
PLATELETS		Adequate in smear.		
ADVISED		Serum iron studies.		
ESR	CITRATED BLOOD	66	0 - 20 mm/1st hour	WESTERGREN`S METHOD

*** End Of Report ***

Sector 10, Opp. Elite Enclave CHS, Kharghar, Navi Mumbai, Panvel - 410210
Ph: 040 6833 4455, info@medicoverhospitals.in
www.medicoverhospitals.in

MEDICOVER HOSPITALS
NAVI MUMBAI

DEPARTMENT OF LABORATORY

Patient Name	: Mrs. SASMITA PANDA	**Age /Gender**	: 38 Y(s)/Female
Bill No/ UMR No	: NMBC64496/NMU0049646	**Referred By**	: Dr. DMO
Received Dt	: 01-Apr-24 09:58 am	**Report Date**	: 01-Apr-24 01:17 pm

Parameters	Specimen	Result	Biological Reference In	Method

Sector 10, Opp. Elite Enclave CHS, Kharghar, Navi Mumbai, Panvel - 410210
Ph: 040 6833 4455, info@medicoverhospitals.in
www.medicoverhospitals.in

DEPARTMENT OF LABORATORY

Patient Name	: Mrs. SASMITA PANDA	**Age /Gender**	: 38 Y(s)/Female
Bill No/ UMR No	: NMBC64496/NMU0049646	**Referred By**	: Dr. DMO
Received Dt	: 01-Apr-24 09:58 am	**Report Date**	: 01-Apr-24 11:39 am

FINAL REPORT

Parameters	Specimen	Result	Biological Reference Intervals	Method
SERUM ELECTROLYTES				
SERUM SODIUM		141	136 - 145 mmol/L	ISE INDIRECT
SERUM POTASSIUM		4.5	3.5 - 5.1 mmol/L	ISE INDIRECT
SERUM CHLORIDES		105	98 - 107 mmol/L	ISE INDIRECT
FBS (FASTING BLOOD GLUCOSE WITH URINE GLUCOSE)				
FASTING BLOOD GLUCOSE		102	Normal Range : 70 - 99 mg/dL	Hexokinase
FASTING URINE SUGAR		NIL		
HBA1C (GLYCOSYLATED HAEMOGLOBIN)				
HBA1C		5.8	< 5.7 Normal Prediabetic 5.7 - 6.4 & >/=6.5 Diabetic %	TINIA
MPG(Mean Plasma Glucose)		120	Excellent Control : 90 - 120 mg/dL Good Control : 121 - 150 mg/dL	
T3,T4 AND TSH				
T3		110.5	70 - 204 ng/dL	Method : ECLIA
T4		7.97	5.1 - 14.1 ug/dL	Method : ECLIA
TSH(THYROID STIMULATING HORMONE)		4.61	0.270 - 4.20 uIU/mL	Method : ECLIA
SERUM CREATININE				
CREATININE		0.61	0.6 - 1.2 mg/dl	Method : jaffe
BUN / CREATININE RATIO				
BUN (Blood Urea Nitrogen.)		6	7.0 - 21.0 mg/dL	Calculated
SERUM CREATININE		0.61	0.6 - 1.2 mg/dL	
BUN / CREATININE RATIO		9.8	10 - 20	
LFT(LIVER FUNCTION TEST)				
TOTAL BILIRUBIN		0.4	< 1.2 mg/dL	Method : Diazo Method
DIRECT BILIRUBIN		0.1	<= 0.20 mg/dL	Method: Diazo Method
INDIRECT BILIRUBIN		0.3	<= 1.0 mg/dL	
SGPT (ALT)		11	<= 33 U/L	Method : UV without P5P
SGOT (AST)		22	<= 32 U/L	Method : UV without P5P
ALKALINE PHOSPHATASE (ALP)		56	40 - 129 U/L 35 - 105 U/L	Method : PNPP, AMP Buffer - IFCC Ref.

Sector 10, Opp. Elite Enclave CHS, Kharghar, Navi Mumbai, Panvel - 410210
Ph: 040 6833 4455, info@medicoverhospitals.in
www.medicoverhospitals.in

DEPARTMENT OF LABORATORY

Patient Name	: Mrs. SASMITA PANDA	**Age /Gender**	: 38 Y(s)/Female
Bill No/ UMR No	: NMBC64496/NMU0049646	**Referred By**	: Dr. DMO
Received Dt	: 01-Apr-24 09:58 am	**Report Date**	: 01-Apr-24 12:28 pm

Parameters	Specimen	Result	Biological Reference In	Method
TOTAL PROTEINS		8.2	6.0 - 8.0 g/dL	Method : Biuret method
SERUM ALBUMIN		4.7	3.5 - 5.2 g/dL	Method : Bromcresol Green (BCG)
GLOBULINS		3.5	2.5 - 3.5 g/dL	
A/G RATIO		1.34	1.2 - 2.5	
GAMMA GLUTAMYL TRANSFERASE(GGT)		9	6 - 42 U/L	Method : G-glutamyl-carboxy-nitroanilide - IFCC Ref.
BUN(BLOOD UREA NITROGEN)				
BUN (Blood Urea Nitrogen.)		6	7.0 - 21.0 mg/dL	Calculated
TOTAL PROTEIN				
TOTAL PROTEINS		8.2	6.0 - 8.0 g/dL	Method : Biuret method
LIPID PROFILE				
TOTAL CHOLESTEROL		191	Desirable : : < 200 mg/dL Borderline High : : 200 - 239 mg/dL High risk : > 240 mg/dL	METHOD : Enzymatic colorimetric
HDL CHOLESTEROL		42	Low : : < 40 mg/dL High : : > 60 mg/dL	Homogeneous enzymatic colorimetric
LDL CHOLESTEROL		123	Optimal : - < 100 mg/dL Near Optimal : 100 - 129 mg/dL Borderline High : 130 - 159 mg/dL High : 160 - 189 mg/dL Very High : - > 190 mg/dL	Direct-Enzymatic colorimetric
VLDL		29		
SERUM TRYGLYCERIDES		145	< 150 mg/dL Borderline High : 150 - 199 mg/dL High : 200 - 499 mg/dL	METHOD: Enzymatic colorimetric
CHO/HDL RATIO		4.55	Normal : - < 3.5 High Risk : - > 5.0	
LDL/HDL RATIO		2.93		
SERUM URIC ACID		3.5	2.4 - 5.7 mg/dL	uricase
PLBS (POST LUNCH BLOOD SUGAR WITH URINE SUGAR)				
PLBS (POST LUNCH BLOOD GLUCOSE)		124	110 - 180 mg/dL	Hexokinase
URINE SUGAR		NIL		Dipstick

*** End Of Report ***

Sector 10, Opp. Elite Enclave CHS, Kharghar, Navi Mumbai, Panvel - 410210
Ph: 040 6833 4455, info@medicoverhospitals.in
www.medicoverhospitals.in

MEDICOVER HOSPITALS
NAVI MUMBAI

DEPARTMENT OF LABORATORY

Patient Name	: Mrs. SASMITA PANDA	**Age /Gender**	: 38 Y(s)/Female
Bill No/ UMR No	: NMBC64496/NMU0049646	**Referred By**	: Dr. DMO
Received Dt	: 01-Apr-24 12:30 pm	**Report Date**	: 01-Apr-24 02:09 pm

Parameter	Specimen	Result Values	Biological Reference	Method

Lab Incharge

Dr. VISHAL MEHROTRA, MD Pathology
Head - Laboratory Services
Consultant Hematopathologist

Verified By : : 025493

Test results related only to the item tested.

Sector 10, Opp. Elite Enclave CHS, Kharghar, Navi Mumbai, Panvel - 410210
Ph: 040 6833 4455, info@medicoverhospitals.in
www.medicoverhospitals.in

MEDICOVER HOSPITALS

Patient ID:	NMU0049646	Patient Name:	SASMITA PANDA
Age:	38 Years	Sex:	F
Accession Number:	NMBC64496	Modality:	US
Referring Physician:	DR.DMO	Study:	USG ABDOMEN WHOLE
Study Date:	01-Apr-2024	Study Time:	10:33:06

USG WHOLE ABDOMEN (TAS)

LIVER is normal in size, normal in shape and echotexture. No evidence of any focal lesion. The portal vein appears normal & shows normal hepato-petal flow. No evidence of intra-hepatic biliary duct dilatation.

GALL BLADDER appears partially distended with normal wall thickness. There is no obvious calculus or pericholecystic collection. CBD appears normal.

Visualised parts of head & body of PANCREAS appear normal.

SPLEEN is normal in size and echotexture. No focal lesion seen. Splenic vein is normal.

Both kidneys are normal in size, shape and echotexture with normal parenchymal reflectivity and maintained cortico-medullary differentiation. No hydronephrosis or calculi or mass seen.

URINARY BLADDER is adequately distended; no e/o wall thickening or mass or calculi seen. Post-void residue is not significant.

UTERUS is anteverted and is normal in size, shape and echotexture; No focal lesion seen. ET measures – 11.3 mm.

Both ovaries are normal in size, shape and position.

Visualised bowel loops appear normal. There is no free fluid seen.

NB:- This scan does not rule out all pathologies related to bowel and appendix.

IMPRESSION –

- **No significant abnormality detected.**

Dr. Ashwin Y.
M.D. (Radio-Diagnosis)

MEDICOVER HOSPITALS

Patient ID:	*NMU0049646*	*Patient Name:*	*SASMITA PANDA*
Age:	*38 Years*	*Sex:*	*F*
Accession Number:	*NMBC64496*	*Modality:*	*DX*
Referring Physician:	*DR.DMO*	*Study:*	*CHEST*
Study Date:	*01-Apr-2024*	*Study Time:*	*10:32:52*

X RAY CHEST PA VIEW

Both lungs are clear.

The frontal cardiac dimensions are normal.

The pleural spaces are clear.

Both hilar shadows are normal in position and density.

No diaphragmatic abnormality is seen.

The soft tissues and bony thorax are normal.

Impression:

- **No significant abnormality is seen.**

Dr. Ashwin Y.
M.D. (Radio-Diagnosis)

MEDICOVER
HOSPITALS
NAVI MUMBAI

Sasmita.

S/B :- Dr. Mandira Kamble.

O/E :- Caries ⊼ $\frac{5678}{76|67}$

Stain & Calculus ⊼

Advice :- Oral prophylaxis.

Restoration ⊼ $\frac{5678}{76|67}$

Dr Mandira Sushil Kamble
MDS In Conservative Dentistry And Endodontics
Reg. No. A-43282

MEDICOVER
HOSPITALS
NAVI MUMBAI

2D ECHO CARDIOGRAPHY WITH COLOR DOPPLER

Name	: **Mrs. Sasmita Panda**	**Date:-01/04/2024**
Age / Sex	: **38 Yrs / Female**	**UMR No. 0049646**
Referred By	: **Health check up**	

FINDINGS:

- No left ventricle regional wall motion abnormality.
- Normal left ventricle systolic function. LVEF = 60%.
- No left ventricle diastolic dysfunction. No e/o raised LVEDP.
- Trivial mitral regurgitation.
- No aortic regurgitation. No aortic stenosis.
- Trivial tricuspid regurgitation. No pulmonary hypertension. PASP = 28 mm Hg.
- No left ventricle clot / vegetation/pericardial effusion.
- Intact IAS and IVS.
- Normal left atrium and left ventricle dimensions.
- Normal right atrium and right ventricle dimensions.
- Normal right ventricle systolic function. No hepatic congestion.

IMP:

- **No RWMA.**
- **Trivial MR and TR. No PH.**
- **Normal LV and RV systolic function.**

DR. RISHI BHARGAVA
MD DM CARDIOLOGY

MEDICOVER HOSPITALS
NAVI MUMBAI

M-MODE MEASURMENTS:

LA	34	mm
AO root	29	mm
AO CUSP SEP	18	mm
LVID(s)	33	mm
LVID(d)	41	mm
IVS(d)	11	mm
LVPW(d)	10	mm
RVID(d)	29	mm
RA	31	mm
LVEF	60	%

	PEAK	MEAN	Vmax	Gradient of Regurgitation
MITRAL	N			Trivial
AORTIC	7			Nil
TRICUSPID	28			Trivial
PULMONERY	4.4			Nil