MEDICOVER HOSPITALS
NAVI MUMBAI

DEPARTMENT OF LABORATORY

Patient Name	: Mrs. NAINA VIVEK BAKHAL	**Age /Gender**	: 30 Y(s)/Female
Bill No/ UMR No	: NMBC64107/NMU0049370	**Referred By**	: Dr. DMO
Received Dt	: 29-Mar-24 08:45 am	**Report Date**	: 29-Mar-24 05:59 pm

FINAL REPORT

Parameters	Specimen	Result	Biological Reference Intervals	Method
CUE(COMPLETE URINE EXAMINATION)				
PHYSICAL EXAMINATION				
VOLUME	Urine	30ML		
COLOUR		PALE YELLOW	PALE YELLOW	
APPEARANCE		CLEAR	CLEAR	
DEPOSIT		ABSENT	ABSENT	
CHEMICAL EXAMINATION				
SPECIFIC GRAVITY	Urine	1.010	1.000 - 1.030	Dipstick
PH		5.0	5.0 - 8.0	Dipstick
PROTEIN		NEGATIVE	NEGATIVE	Dipstick/Heat coagulation test
GLUCOSE		ABSENT	ABSENT	Dipstick/Benedict's test
UROBILINOGEN		NORMAL	NORMAL	Dipstick
KETONE		NEGATIVE	NEGATIVE	Dipstick/Rothera's Nitroprusside test.
BILIRUBIN		NEGATIVE	NEGATIVE	Dipstick/Fouchet's test
BILE SALT		NEGATIVE	NEGATIVE	Hay's sulpher powder test
BILE PIGMENT		NEGATIVE	NEGATIVE	Fouchet test
NITRITE		NEGATIVE	NEGATIVE	Dipstick
LEUCOCYTE ESTERASE		NEGATIVE	NEGATIVE	
MICROSCOPIC EXAMINATION				
PUS CELLS	Urine	2-3	0 - 5 /hpf	
RBC		NIL	0 - 5 /hpf	
EPITHELIAL CELLS		OCCASIONAL	0 - 5 /hpf	
CRYSTALS		NIL	NIL	
CASTS		NIL	NIL	
BACTERIA		ABSENT		MICROSCOPIC EXAMINATION
YEAST		ABSENT		MICROSCOPIC EXAMINATION
AMORPHOUS DEPOSITS		ABSENT		MICROSCOPIC EXAMINATION
SPERMATOZOA				MICROSCOPIC EXAMINATION
MUCUS THREAD		ABSENT		MICROSCOPIC EXAMINATION
NOTE		Microscopic examination of urine is carried out on centrifuged urinary sediment.		

Sector 10, Opp. Elite Enclave CHS, Kharghar, Navi Mumbai, Panvel - 410210
Ph: 040 6833 4455, info@medicoverhospitals.in
www.medicoverhospitals.in

MEDICOVER HOSPITALS
NAVI MUMBAI

DEPARTMENT OF LABORATORY

Patient Name	: Mrs. NAINA VIVEK BAKHAL	**Age /Gender**	: 30 Y(s)/Female
Bill No/ UMR No	: NMBC64107/NMU0049370	**Referred By**	: Dr. DMO
Received Dt	: 29-Mar-24 08:45 am	**Report Date**	: 29-Mar-24 05:59 pm

Parameters	Specimen	Result	Biological Reference In	Method

*** End Of Report ***

Sector 10, Opp. Elite Enclave CHS, Kharghar, Navi Mumbai, Panvel - 410210
Ph: 040 6833 4455, info@medicoverhospitals.in
www.medicoverhospitals.in

MEDICOVER HOSPITALS
NAVI MUMBAI

DEPARTMENT OF LABORATORY

Patient Name	: Mrs. NAINA VIVEK BAKHAL	**Age /Gender**	: 30 Y(s)/Female
Bill No/ UMR No	: NMBC64107/NMU0049370	**Referred By**	: Dr. DMO
Received Dt	: 29-Mar-24 08:45 am	**Report Date**	: 29-Mar-24 03:05 pm

FINAL REPORT

Parameter	Specimen	Result Values	Biological Reference	Method
COMPLETE BLOOD COUNT				
RBC				
R B C COUNT	Blood	4.78	3.8 - 4.8 10^6/µL	
HEMOGLOBIN		8.8	12.0 - 15.0 g/dl	
PCV/HCT		29.5	40 - 50 %	
MCV		62	36 - 46 % 83 - 101 fl	
MCH		18.5	83 - 101 fl 27 - 32 pg	
MCHC		29.9	31.5 - 34.5 g/dL	
RDW(cv)		17.3	11.6 - 14.0 %	
PLATELETS				
PLATELET COUNT	Blood	242	150 - 400 10^3/µL	
MPV		10.1	7.5 - 11.5 fl	
WBC				
TC (TOTAL LEUCOCYTE COUNT)	Blood	6.2	4.0 - 11.0 10^3/µl	
DIFFERENTIAL COUNT				
NEUTROPHILS	Blood	47	40 - 80 %	
LYMPHOCYTES		42	20 - 40 %	
MONOCYTES		07	02 - 10 %	
EOSINOPHILS		04	00 - 06 %	
BASOPHILS		00	00 - 01 %	
PERIPHERAL SMEAR EXAMINATION		:		
RBC		Mild anisocytosis moderate poikilocytosis. Microcytic hypochromic with ovalocytes, elliptocytes, tear drop cells and some target cells.		
WBC		Normal morphology.		
PLATELETS		Adequate in smear.		
ADVISED		1. Serum iron studies. 2. Haemoglobin electrophoresis/ HPLC assay.		
ESR	CITRATED BLOOD	25	0 - 20 mm/1st hour	WESTERGREN`S METHOD
BLOOD GROUPING AND RH				
BLOOD GROUP		" O "		TUBE AGGLUTINATION
RH TYPE		POSITIVE		

*** End Of Report ***

Sector 10, Opp. Elite Enclave CHS, Kharghar, Navi Mumbai, Panvel - 410210
Ph: 040 6833 4455, info@medicoverhospitals.in
www.medicoverhospitals.in

MEDICOVER HOSPITALS
NAVI MUMBAI

DEPARTMENT OF LABORATORY

Patient Name	: Mrs. NAINA VIVEK BAKHAL	**Age /Gender**	: 30 Y(s)/Female
Bill No/ UMR No	: NMBC64107/NMU0049370	**Referred By**	: Dr. DMO
Received Dt	: 29-Mar-24 08:45 am	**Report Date**	: 29-Mar-24 05:17 pm

Parameters	Specimen	Result	
TUBE AGGLUTINATI			

Sector 10, Opp. Elite Enclave CHS, Kharghar, Navi Mumbai, Panvel - 410210
Ph: 040 6833 4455, info@medicoverhospitals.in
www.medicoverhospitals.in

DEPARTMENT OF LABORATORY

Patient Name	: Mrs. NAINA VIVEK BAKHAL	**Age /Gender**	: 30 Y(s)/Female
Bill No/ UMR No	: NMBC64107/NMU0049370	**Referred By**	: Dr. DMO
Received Dt	: 29-Mar-24 08:45 am	**Report Date**	: 29-Mar-24 10:22 am

FINAL REPORT

Parameters	Specimen	Result	Biological Reference Intervals	Method
SERUM ELECTROLYTES				
SERUM SODIUM		141	136 - 145 mmol/L	ISE INDIRECT
SERUM POTASSIUM		4.5	3.5 - 5.1 mmol/L	ISE INDIRECT
SERUM CHLORIDES		104	98 - 107 mmol/L	ISE INDIRECT
HBA1C (GLYCOSYLATED HAEMOGLOBIN)				
HBA1C		5.4	< 5.7 Normal Prediabetic 5.7 - 6.4 & >/=6.5 Diabetic %	TINIA
MPG(Mean Plasma Glucose)		108	Excellent Control : 90 - 120 mg/dL Good Control : 121 - 150 mg/dL	
FBS (FASTING BLOOD GLUCOSE WITH URINE GLUCOSE)				
FASTING BLOOD GLUCOSE		96	Normal Range : 70 - 99 mg/dL	Hexokinase
SERUM CREATININE				
CREATININE		0.71	0.6 - 1.2 mg/dl	Method : jaffe
BUN / CREATININE RATIO				
BUN (Blood Urea Nitrogen.)		6	7.0 - 21.0 mg/dL	Calculated
SERUM CREATININE		0.71	0.6 - 1.2 mg/dL	
BUN / CREATININE RATIO		8.4	10 - 20	
LFT(LIVER FUNCTION TEST)				
TOTAL BILIRUBIN		0.2	< 1.2 mg/dL	Method : Diazo Method
DIRECT BILIRUBIN		0.1	<= 0.20 mg/dL	Method: Diazo Method
INDIRECT BILIRUBIN		0.1	<= 1.0 mg/dL	
SGPT (ALT)		16	<= 33 U/L	Method : UV without P5P
SGOT (AST)		18	<= 32 U/L	Method : UV without P5P
ALKALINE PHOSPHATASE (ALP)		72	40 - 129 U/L 35 - 105 U/L	Method : PNPP, AMP Buffer - IFCC Ref.
TOTAL PROTEINS		7.2	6.0 - 8.0 g/dL	Method : Biuret method
SERUM ALBUMIN		4.0	3.5 - 5.2 g/dL	Method : Bromcresol Green (BCG)
GLOBULINS		3.2	2.5 - 3.5 g/dL	
A/G RATIO		1.25	1.2 - 2.5	

DEPARTMENT OF LABORATORY

Patient Name	: Mrs. NAINA VIVEK BAKHAL	**Age /Gender**	: 30 Y(s)/Female
Bill No/ UMR No	: NMBC64107/NMU0049370	**Referred By**	: Dr. DMO
Received Dt	: 29-Mar-24 08:45 am	**Report Date**	: 29-Mar-24 11:18 am

Parameters	Specimen	Result	Biological Reference In	Method
GAMMA GLUTAMYL TRANSFERASE(GGT)		8	6 - 42 U/L	Method : G-glutamyl-carboxy-nitroanilide - IFCC Ref.
BUN(BLOOD UREA NITROGEN)				
BUN (Blood Urea Nitrogen.)		6	7.0 - 21.0 mg/dL	Calculated
TOTAL PROTEIN				
TOTAL PROTEINS		7.2	6.0 - 8.0 g/dL	Method : Biuret method
LIPID PROFILE				
TOTAL CHOLESTEROL		102	Desirable : : < 200 mg/dL Borderline High : : 200 - 239 mg/dL High risk : > 240 mg/dL	METHOD : Enzymatic colorimetric
HDL CHOLESTEROL		28	Low : : < 40 mg/dL High : : > 60 mg/dL	Homogeneous enzymatic colorimetric
LDL CHOLESTEROL		55	Optimal : - < 100 mg/dL Near Optimal : 100 - 129 mg/dL Borderline High : 130 - 159 mg/dL High : 160 - 189 mg/dL Very High : - > 190 mg/dL	Direct-Enzymatic colorimetric
VLDL		35		
SERUM TRYGLYCERIDES		176	< 150 mg/dL Borderline High : 150 - 199 mg/dL High : 200 - 499 mg/dL	METHOD: Enzymatic colorimetric
CHO/HDL RATIO		3.64	Normal : - < 3.5 High Risk : - > 5.0	
LDL/HDL RATIO		1.96		
SERUM URIC ACID		4.1	2.4 - 5.7 mg/dL	uricase
T3,T4 AND TSH				
T3		156.8	70 - 204 ng/dL	
T4		7.74	5.1 - 14.1 ug/dL	Method : ECLIA
TSH(THYROID STIMULATING HORMONE)		1.55	0.270 - 4.20 uIU/mL	Method : ECLIA
PLBS (POST LUNCH BLOOD SUGAR WITH URINE SUGAR)				
PLBS (POST LUNCH BLOOD GLUCOSE)		89	110 - 180 mg/dL	Hexokinase
URINE SUGAR		NIL		Dipstick

*** End Of Report ***

Sector 10, Opp. Elite Enclave CHS, Kharghar, Navi Mumbai, Panvel - 410210
Ph: 040 6833 4455, info@medicoverhospitals.in
www.medicoverhospitals.in

MEDICOVER HOSPITALS
NAVI MUMBAI

DEPARTMENT OF LABORATORY

Patient Name	: Mrs. NAINA VIVEK BAKHAL	**Age /Gender**	: 30 Y(s)/Female
Bill No/ UMR No	: NMBC64107/NMU0049370	**Referred By**	: Dr. DMO
Received Dt	: 29-Mar-24 12:00 pm	**Report Date**	: 29-Mar-24 04:52 pm

Parameter	Specimen	Result Values	Biological Reference	Method

Lab Incharge

Dr. VISHAL MEHROTRA, MD Pathology
Head- Laboratory Services
Consultant Hematopathologist

Verified By : : 022443

Test results related only to the item tested.

Sector 10, Opp. Elite Enclave CHS, Kharghar, Navi Mumbai, Panvel - 410210
Ph: 040 6833 4455, info@medicoverhospitals.in
www.medicoverhospitals.in

MEDICOVER
HOSPITALS

Patient ID:	*NMU0049370*	*Patient Name:*	*NAINA VIVEK BAKHAL*
Age:	*30 Years*	*Sex:*	*F*
Accession Number:	*NMBC64107*	*Modality:*	*US*
Referring Physician:	*DR.DMO*	*Study:*	*USG ABDOMEN WHOLE*
Study Date:	*29-Mar-2024*	*Study Time:*	*09:11:15*

USG WHOLE ABDOMEN (TAS)

LIVER is normal in size, normal in shape and echotexture. No evidence of any focal lesion. The portal vein appears normal & shows normal hepato-petal flow. No evidence of intra-hepatic biliary duct dilatation.

GALL BLADDER appears partially distended with normal wall thickness. There is no obvious calculus or pericholecystic collection. CBD appears normal.

Visualised parts of head & body of PANCREAS appear normal.

SPLEEN is normal in size and echotexture. No focal lesion seen. Splenic vein is normal.

Both kidneys are normal in size, shape and echotexture with normal parenchymal reflectivity and maintained cortico-medullary differentiation. No hydronephrosis or calculi or mass seen.

URINARY BLADDER is adequately distended; no e/o wall thickening or mass or calculi seen. Post-void residue is not significant.

UTERUS is retroverted and is normal in size, shape and echotexture; No focal lesion seen. ET measures 10 mm.

Both ovaries are normal in size, shape and position.
Dominant follicle measuring 2.3 x1.6 cm is seen in right ovary.

Visualised bowel loops appear normal. There is no free fluid seen.

NB:- This scan does not rule out all pathologies related to bowel and appendix.

IMPRESSION –

- **No significant abnormality detected.**

Dr. Ashwin Y.
M.D. (Radio-Diagnosis)

MEDICOVER
HOSPITALS

Patient ID:	*NMU0049370*	*Patient Name:*	*NAINA VIVEK BAKHAL*
Age:	*30 Years*	*Sex:*	*F*
Accession Number:	*NMBC64107*	*Modality:*	*DX*
Referring Physician:	*DR.DMO*	*Study:*	*CHEST*
Study Date:	*29-Mar-2024*	*Study Time:*	*09:01:47*

X RAY CHEST PA VIEW

Both lungs are clear.

The frontal cardiac dimensions are normal.

The pleural spaces are clear.

Both hilar shadows are normal in position and density.

No diaphragmatic abnormality is seen.

The soft tissues and bony thorax are normal.

Impression:

No significant abnormality is seen.

Dr. Ashwin Y.
M.D. (Radio-Diagnosis)

NMU0049370 NAINA BAKHAL 3/29/2024 10:18:03 AM
30 Years Female

Rate	79	. Sinus rhythm.....normal P axis, V-rate 50- 99
		. Low voltage, precordial leads.....precordial leads <1.0mV
PR	132	. Borderline repolarization abnormality.....ST dep & abnormal T
QRSD	88	
QT	399	
QTc	458	

--AXIS--
P 41
QRS 63
T 6

- BORDERLINE ECG -

12 Lead; Standard Placement

Unconfirmed Diagnosis

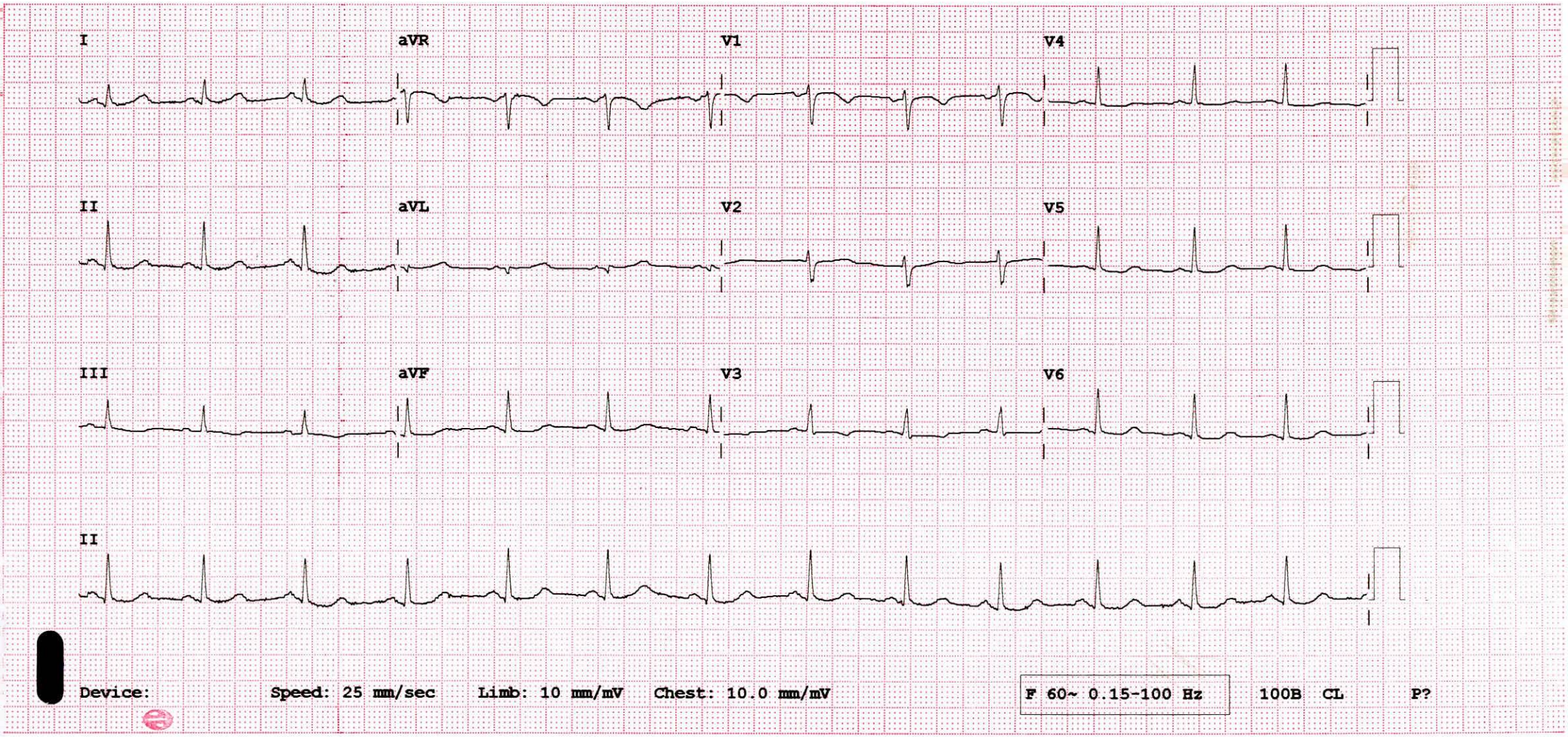

Device: Speed: 25 mm/sec Limb: 10 mm/mV Chest: 10.0 mm/mV F 60~ 0.15-100 Hz 100B CL P?

MEDICOVER
HOSPITALS
NAVI MUMBAI

Naina Bakhal

S/B :- Dr. Mandira Kamble

O/E :- Caries - 18

Advice :- Restoration with 18

Dr Mandira Sushil Kamble
MDS In Conservative Dentistry And Endodontics
Reg. No. A-43282

MEDICOVER HOSPITALS
NAVI MUMBAI

2D ECHO CARDIOGRAPHY WITH COLOR DOPPLER

Name	: Mrs. Naina Bakhal	Date:-29/03/2024
Age / Sex	: 30 Yrs / Female	UMR No. 0049370
Referred By	: Health check up	

FINDINGS:

- No left ventricle regional wall motion abnormality.
- Normal left ventricle systolic function. LVEF = 60%.
- No left ventricle diastolic dysfunction.
- Trivial mitral regurgitation.
- No aortic regurgitation. No aortic stenosis.
- No tricuspid regurgitation. No pulmonary hypertension.
- No left ventricle clot / vegetation/pericardial effusion.
- Intact IAS and IVS.
- Normal left atrium and left ventricle dimensions.
- Normal right atrium and right ventricle dimensions.
- Normal right ventricle systolic function. No hepatic congestion.

IMP:

- **No RWMA.**
- **Trivial MR.**
- **Normal LV and RV systolic function.**

DR. SAMEER VANKAR
MD DM CARDIOLOGY

MEDICOVER HOSPITALS
NAVI MUMBAI

M-MODE MEASURMENTS:

LA	35	mm
AO root	29	mm
AO CUSP SEP	18	mm
LVID(s)	31	mm
LVID(d)	43	mm
IVS(d)	11	mm
LVPW(d)	10	mm
RVID(d)	29	mm
RA	31	mm
LVEF	60	%

	PEAK	MEAN	Vmax	Gradient of Regurgitation
MITRAL	N			Trivial
AORTIC	7			Nil
TRICUSPID	N			Nil
PULMONERY	4.4			Nil

DEPARTMENT OF OPHTHALMOLOGY

MEDICOVER HOSPITALS
NAVI MUMBAI

DATE: 29/03/24

PATIENT NAME: Mrs Naina Bachal AGE / SEX 30/F

UMR NO : NMU0049370.

	RE	LE
VA (DISTANCE)	6/6 sph.	6/6 sph.
VA(NEAR)	N6 sph	N6 sph.
COLOUR VISION	Normal	Normal

			SPHERE	CYLINDER	AXIS	VA
MRx	O (R)	D	-4.75	———		6/6, N6
	O (L)	S	-4.25	-0.50	170°	6/6, N6

HISTORY :

- H/O using spectacle. CDistance) - 10Yrs.
- NO H/O. systemic illness. (DM, HTN, thyroid)

OCULAR FINDINGS : NO H/O Ocular trauma. Atlesis & surgeries.

(BE) - Ant seg WNL

(undilated) Disc (BE) — 0.3

ADVICE:

- Yearly Eye Examination.
- Fundoscopy (BE) i/v/o myopia.

Dr. ANUSHREE VANKAR

Sector 10, Opp. Elite Enclave CHS, Kharghar, Navi Mumbai, Panvel - 410210
Ph: 040 6833 4455, info@medicoverhospitals.in
www.medicoverhospitals.in

MEDICOVER HOSPITALS

MEDICOVER HOSPITALS

MEDICAL HEALTH CHECK- UP ASSESMENT FORM

NAME : Mr / Mrs ✓ Naina Bakhal DATE: 29/3/24

AGE : 30yrs SEX: Male/(Female)

NMU: NMU000 49370 DOCTOR'S NAME: Health - Package

TEMP :	97.6 °f	BP :	110/75 mmHg
PULSE :	90 b/m	HEIGHT :	165.5 cm
RR :	21 b/m	WEIGHT :	63.3 kg
SPO2 :	100 % RA	HGT:	—

REMARK: