



Name : Mrs. NABANITA ROY (34 /F)

Date : 30/01/2024  
**AHC MEDICAL SUMMARY**

Address : H.NO-9,NABAGRAHA ROAD SILPUKHURI GUWAHATI, GUWAHATI, KAMRUP(M), ASSAM, INDIA

Examined by: Dr .PRABIN KUMAR SAIKIA

UHID : AHLG2.0000037094

Package : MediWheel Full Body Health Check up-Female below 40Yrs

AHC No : APHCAH21185



### CHIEF COMPLAINTS

Package Name: MediWheel Full Body Health  
Check up-Female below 40Yrs  
Back pain on and off

### PRESENT KNOWN ILLNESS

Diabetes mellitus - type 2; Since -  
Gestational  
Thyroid disease - hypothyroidism;  
Medication - regular



### DRUG ALLERGY

sulfa :09/02/2024



### SYSTEMIC REVIEW

#### Cardiovascular system

- Nil Significant

#### Respiratory system

- Nil Significant

#### Gastrointestinal system

Appetite - normal; Abdominal pain - no; Dyspepsia -  
yes; Bowel habits - regular, constipation; Piles - no

#### Genitourinary system

- Nil Significant

#### Gynaec history

Last menstrual period - 05-02-24

#### Central nervous system

Concentration - good; Sleep - inadequate

#### Musculoskeletal system

Spine and joints

Back (upper) - pain

#### Weight

- stable



### Present medications

- Thyronorm 25 mcg



### Surgical history

Caesarian section - 2021



### Personal history

Marital status - Married

No. of children - 1

Diet - Non Vegetarian

Alcohol - does not consume alcohol

Smoking - No

Chews tobacco - No

Physical activity - Mild



### Family history

Father - alive

Aged - 67 years

Mother - alive

Aged - 65 years

Diabetes - father

Coronary artery  
disease - father

Cancer - None

CVA - uncle

### PHYSICAL EXAMINATION



#### General

Height - 150

Weight - 52

BMI - 23.11

Waist circumference - 81


Hip - 95

Waist/ Hip ratio - 0.85

Pallor - No

Oedema - no

SpO2 - 100% RA

 **Head and ENT**


Nose - Deviation of septum to right  
Others - Nose Bilateral HIT +

 **Cardiovascular system**

Heart rate (Per minute) - 92  
Rhythm - Regular  
- B.P. Sitting  
Systolic(mm of Hg) - 100  
Diastolic(mm of Hg) - 70  
Heart sounds - S1S2+

**Respiratory system**

Rate of respiration(per minute) - 20  
Breath sounds - Normal vesicular breath sounds

 **Abdomen**

Organomegaly - No  
Tenderness - No

Printed By : SAMIMA YASMIN

Executive Summary



- 1. Subclinical hypothyroid (TSH 4.65 uIU/ml)
- 2. Normochromic normocytic anaemia (Hb 10.8 g/dl)
- 3. Uterine fibroids (larger one 24 x 14 mm)
- 4. Nabothian cyst (7 mm)

Wellness Prescription

Advice On Diet :-



Dietician consultation

Advice On Physical Activity :-



Regular exercise

Recommended Follow-up Tests

Test Name	Test Schedule	Repeat Frequency	Remarks
VITAMIN D-SERUM	Immediate/Urgent		
HB ELECTROPHORESIS	Immediate/Urgent		

Follow-up and Review Plan



Referred to Gynaecologist.



Scan the QR code in AskApollo App to book your follow-up appointments and investigations

*Dr. Prabin Kumar Saikia*

Dr.PRABIN KUMAR SAIKIA

AHC Physician / Consultant Internal Medicine

Printed By : HEALTH CHECK REPORT

Dr. Prabin Kumar Saikia  
 MD (Gen Medicine), FCGP, FICP, PGDHHM  
 Registration No.-7523, Assam  
 Consultant Physician, APHC  
 Apollo Hospitals Guwahati-781005



Name : Mrs. NABANITA ROY Age : 33Yr 11Mth 26Days Gender : Female  
 UHID : AHLG2.0000037094 / APHCAH21185 W/BNo/RefNo : AHC  
 SIN \ LRN : 123186507 \ 123186514 \ 123186509 \ 10264227  
 Specimen : Serum  
 Ref Doctor : Dr. Prabin Kumar Saikia



Collected on : 30-JAN-2024 11:18:16 AM Received on : 30-JAN-2024 11:54:30 AM Reported on : 30-JAN-2024 01:06:58 PM

**MediWheel Full Body Health Check up-Female below 40Yrs**

TEST NAME	RESULT	BIOLOGICAL REFERENCE INTERVALS	UNITS
ALT(SGPT) - SERUM (UV With P5P-IFCC)	29	Healthy Females:14-59 U/L	U/L
ALBUMIN - SERUM (Brom Cresol Green)	3.8	Healthy Adults-3.5-5.2	g/dL
GLOBULIN-SERUM(Calculated)	3.7 *	Healthy Adults: 1.8 - 3.6	
ALBUMIN:GLOBULIN-SERUM(RATIO)(Calculated)	1 *	0 - 0	
ALKALINE PHOSPHATASE - SERUM PNPP,AMP Buffer-IFCC	83	Healthy Adults:40-150	U/L
AST (SGOT) - SERUM (UV With P5P-IFCC)	25	Healthy Adults:15 - 37	U/L
BILIRUBIN, TOTAL - SERUM (Modified Doumas Ref. method/Jendrassik & Grof.)	0.3	Healthy Adults:<=1.0	mg/dL
CHOLESTEROL - SERUM (Cholesterol Oxidase)	181	Desirable:<200 Borderline:200 - 240 High Risk:>=240	mg/dL
GGTP: GAMMA GLUTAMYL TRANSPEPTIDASE - SERUM (L-gamma-glutamyl-3-carboxy-4-nitranilide)	18	Healthy Women:5 - 55	U/L

**CONSULTANTS**

- DR. I. KALITA, MD
- DR. T. SARMA, DCP
- DR. P. GOSWAMI, MD
- DR. M. SAIKIA, MD(BIOCHEMISTRY)
- DR. A. VERMA, DCP
- DR. M. BARMAN, MD
- DR. D.J. LAHON, MD (MICRO)
- DR. M. SARMA, MD (MICRO)

\* The results relate to sample tested only. Partial reproduction of reports is prohibited.

Name : Mrs. NABANITA ROY Age : 33Yr 11Mth 26Days Gender : Female MC-3480  
 UHID : AHLG2.0000037094 / APHCAH21185 W/BNo/RefNo : AHC  
 SIN \ LRN : 123186507 \ 123186514 \ 123186509 \ 10264227  
 Specimen : Serum  
 Ref Doctor : Dr. Prabin Kumar Saikia



Collected on : 30-JAN-2024 11:18:16 AM Received on : 30-JAN-2024 11:54:30 AM Reported on : 30-JAN-2024 01:06:58 PM

**GLUCOSE -PLASMA (FASTING)**

Hexokinase **85** Non-Diabetic: <=100 mg/dL  
 Pre-Diabetic: 100-125  
 Diabetic: >=126

**HDL CHOLESTEROL - SERUM / PLASMA (Direct Measurement)**

**53** Low: <40 mg/dL  
 High: >=60

**TOTAL CHOLESTEROL/HDL CHOLESTEROL RATIO(Calculated)**

**3.4** Desirable : < 4.5

**LDL CHOLESTEROL - SERUM(DIRECT LDL) (Homogenous Method)**

**117 \*** Optimal:<100 mg/dL  
 Near Optimal:100-129  
 Borderline High:130-159  
 High:160-189  
 Very High:>=190

**PROTEIN, TOTAL - SERUM (Biuret)**

**7.5** Healthy Adults:6.4-8.3 mg/dl

**TRIGLYCERIDES - SERUM (Glycerol Phosphate Oxidase)**

**59** Normal : <150 mg/dL  
 Borderline High :150-199  
 High : 200-499  
 Very High : >=500

**UREA - SERUM (Enzymatic,Urease-GLDH) (Urease)**

**20** <50 years:15-40 mg/dL

**URIC ACID - SERUM (Modified Uricase)**

**4.2** Healthy Women:2.6 - 6.0 mg/dL

**CONSULTANTS**

DR. I. KALITA, MD

DR. T. SARMA, DCP

DR. P. GOSWAMI, MD

DR. M. SAIKIA, MD(BIOCHEMISTRY)

DR. A. VERMA, DCP

DR. M. BARMAN, MD

DR. D.J. LAHON, MD (MICRO)

DR. M. SARMA, MD (MICRO)

\* The results relate to sample tested only. Partial reproduction of reports is prohibited.

Name : Mrs. NABANITA ROY  
UHID : AHLG2.0000037094 / APHCAH21185  
SIN \ LRN : 123186507 \ 123186514 \ 123186509 \ 10264227  
Specimen : Serum  
Ref Doctor : Dr. Prabin Kumar Saikia

Age : 33Yr 11Mth 26Days  
Gender : Female  
W/BNo/RefNo : AHC



Collected on : 30-JAN-2024 11:18:16 AM  
Received on : 30-JAN-2024 11:54:30 AM  
Reported on : 30-JAN-2024 01:06:58 PM

VLDL CHOLESTEROL - SERUM CALCULATED.	12	Desirable:<30	
BILIRUBIN CONJUGATED (DIRECT) - SERUM (Jendrassik & Grof)	0.1	Healthy Adults:0.0-0.5	mg/dL
CREATININE - SERUM JAFFE METHOD	0.6	Healthy Women: 0.57 - 1.11	mg/dL
TOTAL T3: TRI IODOTHYRONINE - SERUM (Eclia)	1.7	Healthy Adults Euthyroid:1.3-3.1	nmol/L
TOTAL T4: THYROXINE - SERUM (Eclia)	100	Healthy Adults Euthyroid: 66-181	nmol/L
TSH: THYROID STIMULATING HORMONE - SERUM (Eclia)	4.65 *	Healthy Adults Euthyroid: 0.270-4.20	uIU/mL
GLUCOSE - PLASMA (POST PRANDIAL) Hexokinase	65 *	Normal: <140 Pre-Diabetic: 140-199 Diabetic :->=200	mg/dL

Report Status:Final

\* END OF REPORT \*

CHECKED BY 1078429  
1078550

Printed On : 31-JAN-2024 10:42:22 AM

*M. Saikia*  
Dr. MOUSHUMI SAIKIA,  
MBBS,MD  
REG NO.14979 AMC  
CONSULTANT BIOCHEMIST

Page 3 of 3

**CONSULTANTS**

DR. I. KALITA, MD

DR. T. SARMA, DCP

DR. P. GOSWAMI, MD

DR. M. SAIKIA, MD(BIOCHEMISTRY)

DR. A. VERMA, DCP

DR. M. BARMAN, MD

DR. D.J. LAHON, MD (MICRO)

DR. M. SARMA, MD (MICRO)

\* The results relate to sample tested only. Partial reproduction of reports is prohibited.



Name : Mrs. NABANITA ROY Age : 33Yr 11Mth 26Days Gender : Female MC-3480  
 UHID : AHLG2.0000037094 / APHCAH21185 W/BNo/RefNo : AHC  
 SIN \ LRN : 123186512 \ 10264227  
 Specimen\* : Whole blood  
 Ref Doctor : Dr. Prabin Kumar Saikia



Collected on : 30-JAN-2024 11:18:16 AM Received on : 30-JAN-2024 12:11:20 PM Reported on : 30-JAN-2024 01:37:15 PM

MediWheel Full Body Health Check up-Female below 40Yrs

TEST NAME	RESULT	BIOLOGICAL REFERENCE INTERVALS	UNITS
GLYCOSYLATED HEMOGLOBIN (HBA1C) - WHOLE BLOOD	5.1	GOAL:<6.5% Prediabetic:5.7-6.4%	%
GLYCOSYLATED HEMOGLOBIN (HbA1C) - WHOLE BLOOD		Diabetic:>6.5% Non-diabetic:<5.7%	
		Uncontrolled-diabetics>8%	
Mean Plasma Glucose (MPG) Estimate:	99.6700		mg/dL

Report Status:Final

\* END OF REPORT \*

CHECKED BY 1078443  
1078553

Printed On : 31-JAN-2024 10:42:42 AM

DR. TRIDIB SARMA, D.C.P  
CONSULTANT PATHOLOGIST

Page 1 of 1

CONSULTANTS

DR. I. KALITA, MD

DR. T. SARMA, DCP

DR. P. GOSWAMI, MD

DR. M. SAIKIA, MD(BIOCHEMISTRY)

DR. A. VERMA, DCP

DR. M. BARMAN, MD

DR. D.J. LAHON, MD (MICRO)

DR. M. SARMA, MD (MICRO)

\* The results relate to sample tested only. Partial reproduction of reports is prohibited.



Name : Mrs. NABANITA ROY      Age : 33Yr 11Mth 26Days      Gender : Female  
 UHID : AHLG2.0000037094 / APHCAH21185      W/BNo/RefNo : AHC  
 SIN \LRN : 123186508 \ 123186511 \ 10264227  
 Specimen : Urine  
 Ref Doctor : Dr. Prabin Kumar Saikia



Collected on : 30-JAN-2024 11:18:16 AM      Received on : 30-JAN-2024 04:09:52 PM      Reported on : 30-JAN-2024 04:16:21 PM

**MediWheel Full Body Health Check up-Female below 40Yrs**

TEST NAME	RESULT	BIOLOGICAL REFERENCE INTERVALS	UNITS
<b>HEMOGRAM(CBC+ESR+RECTIC+PS)</b>			
Hemoglobin	10.8 *	12.0 - 15.0	g/dl
RBC COUNT	3.92	3.8 - 4.8	Million/ul
MCV	86	82.0 - 92.0	fl
MCH	27.6	26.0 - 32.0	pg
MCHC	32	31.0 - 36.0	g/dl
RDW-CV	14.5 *	11.6 - 14	%
RETICULOCYTE COUNT	1.47	Healthy Adult -0.5-2.5%	%
Platelet Count	303	150 - 400	10 <sup>3</sup> /mm <sup>3</sup>
TLC/WBC Count	7.14	4.0 - 11.0	10 <sup>3</sup> /mm <sup>3</sup>
ERYTHROCYTE SEDIMENTATION RATE (ESR)	51 *	0 - 20	mm/1st hr
<b>Differential Count</b>			
Neutrophils	72.6 *	40 - 70	%
Lymphocytes	23.7	20 - 40	%
Eosinophils	1.4	1 - 6	%
Monocytes	2	2 - 10	%
Basophils	0.3	0 - 2	%
<b>PERIPHERAL SMEAR</b>			
RBC:	Normocytic with hypochromia +		
WBC:	Total and Differential counts are within normal limits		
Platelets:	Adequate on the smear		
Hemoparasites	No hemoparasites		
PACKED CELL VOLUME [PCV]	33.7 *	36 - 46	%

**CONSULTANTS**

DR. I. KALITA, MD

DR. T. SARMA, DCP

DR. P. GOSWAMI, MD

DR. M. SAIKIA, MD(BIOCHEMISTRY)

DR. A. VERMA, DCP

DR. M. BARMAN, MD

DR. D.J. LAHON, MD (MICRO)

DR. M. SARMA, MD (MICRO)

\* The results relate to sample tested only. Partial reproduction of reports is prohibited.





Name : Mrs. NABANITA ROY Age : 33Yr 11Mth 26Days Gender : Female  
 UHID : AHLG2.0000037094 / APHCAH21185 W/BNo/RefNo : AHC  
 SIN \LRN : 123186508 \ 123186511 \ 10264227  
 Specimen : Urine  
 Ref Doctor : Dr. Prabin Kumar Saikia



Collected on : 30-JAN-2024 11:18:16 AM Received on : 30-JAN-2024 04:09:52 PM Reported on : 30-JAN-2024 04:16:21 PM

URINE- BENCE JONES PROTEINS	Negative	Negative	
URINE ROUTINE (CUE)			
Color,:	Pale yellow	Pale Yellow/amber	
Transparency:	Clear	Clear	
Specific Gravity(Strip Method)	1.015 *	1.016 - 1.026	
pH(Strip Method+ Ph Paper)	6.0	4.6 - 8	
Glucose:(Benedicts+Strip Method)	Nil	Negative	
Protein :(Strip+Heat Method)	Nil	Negative	
DEPOSITS:(Microscopy)			
RBC	Not seen	Upto 3 Cells/hpf	
WBC/Pus Cells	1-2/HPF	Upto to 5 Cells/hpf	
Squamous epithelial cells	+	Up to 20	
Casts:(Microscopy)	Not Detected	Absent	/lpf
Crystals:	Not Detected	Absent	/lpf
Nitrite	Negative	Negative	
URINE SUGAR	Nil		
Report Status:Final			

\* END OF REPORT \*



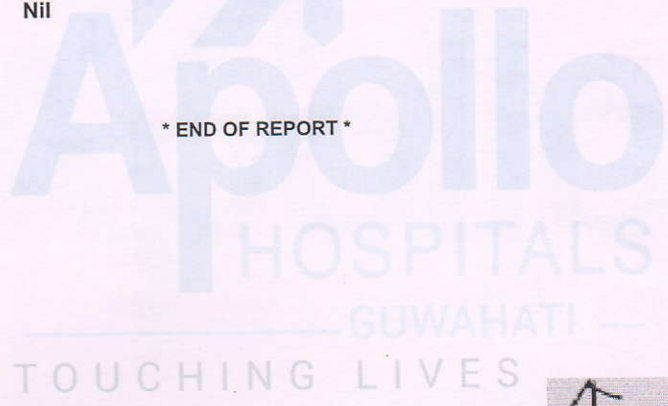

CHECKED BY : 1078438

*Pooja Keshan*

Dr.Pooja Keshan MBBS,MD  
Reg No 21460 AMC

Printed On : 31-JAN-2024 10:43:02 AM

**CONSULTANTS**

- DR. I. KALITA, MD
- DR. T. SARMA, DCP
- DR. P. GOSWAMI, MD
- DR. M. SAIKIA, MD(BIOCHEMISTRY)
- DR. A. VERMA, DCP
- DR. M. BARMAN, MD
- DR. D.J. LAHON, MD (MICRO)
- DR. M. SARMA, MD (MICRO)

\* The results relate to sample tested only. Partial reproduction of reports is prohibited.

Name : Mrs. NABANITA ROY  
UHID : AHLG2.0000037094 / APHCAH21185  
SIN \LRN : 123186513 \ 10264227  
Specimen : Blood  
Ref Doctor : Dr. Prabin Kumar Saikia

Age : 33Yr 11Mth 26Days Gender : Female  
W/BNo/RefNo : AHC



Collected on : 30-JAN-2024 11:18:16 AM Received on : 30-JAN-2024 12:35:41 PM Reported on : 30-JAN-2024 01:38:57 PM

TEST NAME	RESULT
BLOOD GROUPING AND TYPING	
ABO Group:	B
Rh (D) Type:	POSITIVE
Report Status:Final	

\* END OF REPORT \*



CHECKED BY : 1077885

Printed On : 30-JAN-2024 02:10:07 PM

*Deepa Bhuyan*  
**CONSULTANTS**  
DR. DEEPA BHUYAN  
MOIC, BLOOD BANK

\* The results relate to sample tested only. Partial reproduction of reports is prohibited.

**DEPARTMENT OF RADIOLOGY & IMAGING**

Division of Colour Doppler & Ultrasonography

<b>Patient ID:</b>	AHLG20000037094	<b>Patient Name:</b>	NABANITA ROY
<b>Age:</b>	33 Years	<b>Sex:</b>	F
<b>Accession Number:</b>	17002.124025738	<b>Modality:</b>	DX
<b>Referring Physician:</b>	Prabin Kumar Saikia	<b>Study:</b>	Chest PA
<b>Study Date:</b>	30-Jan-2024		

**CHEST PA VIEW**

- No active parenchymal lesion is seen in the lung fields.
- Hilar shadows are normal.
- Cardiac size is normal.
- Hemidiaphragms are normal. CP angles are normal.
- Bony thorax is intact.
- Rudimentary cervical rib noted in right side.

*Utpal Das*

Dr. Utpal Das, MD (Radiodiagnosis)  
Senior Consultant Radiologist  
Reg No-13621 (AMC)

Date: 30-Jan-2024 11:33:30

S Hazarika, MD R. Baruah, DMRD P. Hatimota, MD R. Sarmah, MD A. Agarwal, MD M. Gohain, MD, S. Choudhury, MD Zohaib Hussain MD DNB  
*Discrepancy or transcription error if detected should be sent for correction*

**DEPARTMENT OF RADIOLOGY & IMAGING**

Division of Colour Doppler & Ultrasonography

<b>Patient ID:</b>	0000037094	<b>Patient Name:</b>	NABANITA ROY
<b>Age:</b>	33 Years	<b>Sex:</b>	F
<b>Accession Number:</b>		<b>Modality:</b>	US
<b>Referring Physician:</b>	DR P KR SAIKIA	<b>Study:</b>	W/A
<b>Study Date:</b>	30-Jan-2024		

**USG OF WHOLE ABDOMEN**

**LIVER**

The liver is normal in size with homogenous midlevel parenchymal echotexture. No focal lesion is seen. The intrahepatic portal and hepatic venous system are normal. The intrahepatic bile ducts are not dilated.

**GALL BLADDER**

The gall bladder is normally distended and shows smooth contour. There is no obvious echoreflective calculus in the gall-bladder. GB wall thickness is within normal limit.

**CBD**

The CBD is normal in course and calibre. No obvious luminal pathology in visualized portion.

**SPLEEN**

The spleen is normal in size and echotexture. No focal lesion is noted.

**PANCREAS**

The pancreas is normal in size and echotexture. No focal lesion is seen. Pancreatic duct is not dilated.

**KIDNEYS**

Both the kidneys are normal in size, shape, position and echotexture. Cortico-medullary differentiation is maintained. No evidence of calculi or calyceal dilatation on either side. Ureters are not dilated.

Right kidney measures – 87 mm

Left kidney measures – 95 mm

**URINARY BLADDER**

The urinary bladder is partially distended. No intraluminal calculus or mass is seen.

**UTERUS**

The uterus is not well evaluated due to partial bladder distension. The uterus is mildly bulky in size and is anteverted in position. The midline endometrial echo appears normal. few intramural heterogeneous hypoechoic fibroids noted, larger one seen in anterior mid body towards left side measuring about 24 x 14 mm. Cervix shows nabothian cyst measuring about 7 mm. Uterus measures about 95 x 58 x 44 mm.

**ADNEXAE**

Both the ovaries are normal in size and echoanatomy. There is no evidence of any abnormal solid or cystic lesion in the ovaries.

No ascites is seen.

**Impression:**

- **Mildly bulky uterus with few intramural fibroids.**
- **Tiny nabothian cyst in cervix.**

*Utpal Das*

Dr. Utpal Das, MD (Radiodiagnosis)  
Senior Consultant Radiologist  
Reg No-13621 (AMC)  
Date: 30-Jan-2024 13:05:17

S Hazarika, MD R. Baruah, DMRD P. Hatimota, MD R. Sarmah, MD A. Agarwal, MD M. Gohain, MD, S. Choudhury, MD Zohaib Hussain MD DNB  
*Discrepancy or transcription error if detected should be sent for correction*

APOLLO HOSPITALS GHY  
 RG BARUAH ROAD  
 GUWAHATI

Station  
 Telephone:

### EXERCISE STRESS TEST REPORT

Patient Name: MRS. NABANITA, ROY  
 Patient ID: 45602  
 Height:  
 Weight:

DOB: 04.02.1990  
 Age: 33yrs  
 Gender: Female  
 Race: Indian

Study Date: 30.01.2024  
 Test Type: --  
 Protocol: BRUCE

Referring Physician: --  
 Attending Physician: --  
 Technician: --

Medications:  
 --

Medical History:  
 --

Reason for Exercise Test:  
 --

#### Exercise Test Summary

Phase Name	Stage Name	Time in Stage	Speed (km/h)	Grade (%)	HR (bpm)	BP (mmHg)	Comment
PRETEST	SUPINE	01:43	0.00	0.00	77	120/80	
	STANDING	00:05	0.00	0.00	76	120/80	
	HYPERV.	00:01	0.00	0.00	77		
	WARM-UP	00:08	0.90	0.00	76		
EXERCISE	STAGE 1	03:00	2.70	10.00	107	120/80	
	STAGE 2	03:00	4.00	12.00	125	130/80	
	STAGE 3	03:00	5.50	14.00	155	160/84	
	STAGE 4	00:01	5.50	14.00	155		
RECOVERY		03:05	0.00	0.00	96	130/80	

The patient exercised according to the BRUCE for 9:00 min:s, achieving a work level of Max. METS: 10.20. The resting heart rate of 75 bpm rose to a maximal heart rate of 157 bpm. This value represents 83 % of the maximal, age-predicted heart rate. The resting blood pressure of 120/80 mmHg, rose to a maximum blood pressure of 160/84 mmHg. The exercise test was stopped due to Target heart rate achieved.

#### Interpretation

Summary: Resting ECG: normal.  
 Functional Capacity: normal.  
 HR Response to Exercise: appropriate.  
 BP Response to Exercise: normal resting BP - appropriate response.  
 Overall impression: Normal stress test.

#### Conclusions

TMT IS NEGATIVE FOR INDUCIBLE MYOCARDIAL ISCHAEMIA

DR. MOTREYEE BARUAH  
 MBBS, PGDCC  
 Jr. Consultant Cardiologist  
 Apollo Hospitals, Guwahati  
 Unit: International Heart

Physician \_\_\_\_\_ Technician \_\_\_\_\_

**Patient Details** : Mrs. NABANITA ROY | Female | 33Yr 11Mth 26Days

**UHID** : AHLG2.0000037094

**Patient Location:** AHC

**Patient Identifier:** APHCAH21185



**DRN** : 100018840


**Completed on :** 30-JAN-2024 11:42

**Ref Doctor** : Dr. Prabin Kumar Saikia

ECG

IMPRESSION .:

ECG TRACING IS WITHIN NORMAL LIMITS

  
DR. MAITREYEE BARUA  
MBBS, PGDCC  
Jr. Consultant Cardiologist  
Apollo Hospitals, Guwahati

END OF THE REPORT ----